Role of temporal artery resection in Horton's arteritis (Review)

DANIELA VRINCEANU^{1*}, MIHAI DUMITRU^{1*}, BOGDAN BANICA¹, IOANA-SILVIA EFTIME¹, OANA PATRASCU², ADRIAN COSTACHE², MATEI POPA CHERECHEANU^{3*} and MADALINA GABRIELA GEORGESCU⁴

¹ENT Department, Emergency University Hospital, 010271 Bucharest; ²Department of Pathology, 'Carol Davila' University of Medicine and Pharmacy, 020021 Bucharest; ³Department of Cardiovascular Surgery, 'Prof. Dr. Agrippa Ionescu' Emergency Clinical Hospital, 011356 Bucharest; ⁴Clinical and Hearing Aid Department, 'Carol Davila' University of Medicine and Pharmacy, 050474 Bucharest, Romania

Received May 10, 2021; Accepted June 9, 2021

DOI: 10.3892/etm.2021.10533

Abstract. Horton's arteritis is found in the literature under various names, such as temporal arteritis, Horton's disease senile arteritis, granulomatous arteritis or giant cell arteritis (GCA). The pathogenic mechanism is the result of an inflammatory cascade triggered by a still unknown factor that causes dendritic cells in vessels to recruit T cells and macrophages, which form granulomatous infiltrates. The clinical picture consists of a daily headache with temporal localization, with moderate to severe intensity, unilateral or bilateral, with a history of months, years. Other changes may include pain in the cheek or tongue during chewing (claudication), weight loss, generalized fatigue, low-grade fever, and frequent pain in the limbs, in the context of coexisting rheumatic polymyalgia. Visual symptoms represent a special category, involving blurred vision, scotomas, and even sudden blindness. Histopathological examination of the temporal artery biopsy reveals focal thickening of the intima, with interruption of the lamina propria, with transmural inflammatory infiltrates, sometimes with multinucleated giant cells. In this article, we aim to review the role of temporal artery resection in the diagnosis of Horton's arteritis, but we also discuss the hypothesis of a potential therapeutic benefit of this procedure. However, there are also clinical situations in which there has been a considerable improvement in clinical symptoms and especially in vision deficit, with the improvement of the visual field after surgery performed for biopsy. It is difficult to estimate the influence of temporal artery resection alone, given that most

Correspondence to: Dr Adrian Costache, Department of Pathology, 'Carol Davila' University of Medicine and Pharmacy, 37 Dionisie Lupu Street, 020021 Bucharest, Romania E-mail: adriancostacheeco@yahoo.com

*Contributed equally

Key words: giant cell arteritis, temporal artery, resection, Horton's arteritis

patients also have concomitant cortisone treatment. However, in some cases, the rapid improvement of symptoms immediately after surgery, with the improvement of visual acuity and visual field, along with the disappearance of the headaches, can create the premises for future studies on a therapeutic contribution of temporal artery resection in GCA.

Contents

- 1. Introduction
- 2. Pathogenesis of Horton's arteritis
- 3. Clinical picture of temporal GCA
- 4. Positive diagnosis in GCA
- 5. Principles of treatment in Horton's arteritis
- 6. Resection of the temporal artery in Horton's arteritis
- 7. Conclusions

1. Introduction

Horton's arteritis is found in the literature under various names, such as temporal arteritis, Horton's disease senile arteritis, granulomatous arteritis or giant cell arteritis (GCA). The term GCA refers to the type of inflammatory cells present in the wall of the affected vessel, and the term of 'temporal arteritis' refers to the frequent involvement of the temporal artery. GCA is a vasculitis that affects large vessels. Vasculitis is defined by the inflammation of the vascular wall (arteries, veins, and capillaries) with consecutive vascular thrombosis, causing ischemia and necrosis in the related tissue territories. The cause is unknown, with changes in the immune response, such as autoimmunity, trigger infections, and genetic susceptibility. Smoking is a negative prognostic factor. The classification of vasculitis is made according to several criteria with clinical implications: The type of vessel affected, etiology, and location. Takayasu arteritis, Horton temporal arteritis, rheumatic polymyalgia are described as large vessel vasculitis. Horton's arteritis is often associated with rheumatic polymyalgia (50% of cases); in essence, it seems that they are different manifestations of the same disease (1,2).

The underlying mechanism is the inflammation of the vasa vasorum in the wall of the large arteries. The most affected are the arteries in the head and neck, but large thoracic arteries can also be affected. GCA can affect the aorta and cause an aneurysm or dissection. Up to 67% of the patients with GCA may experience an inflammation of the aorta that can lead over time to an aneurysm or a dissection of this large artery. Varicella-zoster virus antigens have been identified in 74% of the temporal artery biopsies that have identified giant cells, suggesting that this type of viral infection can trigger the inflammatory cascade (3,4).

GCA affects 1 in 15,000 individuals over the age of 50 years. Although this type of arteritis most commonly affects patients over the age of 50, it is much more common over the age of 70 and it predominantly affects women (5,6).

In this article, we aim to review the role of temporal artery resection in the diagnosis of Horton's arteritis, but we also discuss the hypothesis of a potential therapeutic benefit of this procedure.

2. Pathogenesis of Horton's arteritis

The pathogenic mechanism of Horton's arteritis is the result of an inflammatory cascade triggered by a still unknown factor that causes dendritic cells in vessels to recruit T cells and macrophages that form granulomatous infiltrates. The activation of T helper 17 (Th17) lymphocytes causes the release of IL-6, IL-17, IL-21 and IL-23 interleukins. The activation of Th17 lymphocytes leads to their continuous activation in positive feedback via IL-6. This vicious circle can be disrupted by glucocorticoids and, more recently, by IL-6 inhibitors (7-10).

3. Clinical picture of temporal GCA

The clinical picture in temporal GCA consists of a daily, intermittent or continuous headache with temporal localization, with moderate to severe intensity, as a burn or as a pulsation, unilateral or bilateral with a history of months, years. Other charges may include pain in the cheek or tongue during chewing (claudication), weight loss, generalized fatigue, low-grade fever, and frequent pain in the limbs in the context of coexisting rheumatic polymyalgia (11,12).

Visual symptoms represent a special category of symptoms, involving blurred vision, scotomas, and even sudden blindness. This symptomatology is explained by the progression of GCA-type vascular lesions in the ophthalmic artery. Sometimes, the impaired vision is the reason for the first presentation to the doctor. The eye can be involved in 76% of cases, by involving the ophthalmic artery that causes anterior ischemic optic neuropathy. Other ophthalmological symptoms in GCA may be diplopia, acute tinnitus (13,14).

The physical examination reveals thickened temporal arteries, sensitive to palpation, with absent or low pulse. The palpation of the temporalis muscle does not reveal trigger points for the painful crisis, and the consistency of the muscle is normal. However, the temporalis muscle may be sensitive to palpation. Vascular murmurs in the subclavian and axillary arteries may be auscultated. A complete or incomplete inflammatory biological syndrome may be present, but ESR

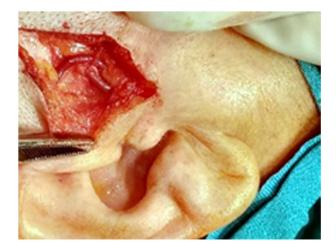

Figure 1. Intraoperative aspects during sampling of a right temporal artery biopsy in a patient with clinical symptoms suggestive of giant cell arteritis.

is constantly increased over 50-60 mm/1 h, as is C-reactive protein (CRP). We also observe thrombocytosis, but also hepatic cytolysis syndrome and other cutaneous manifestations are noted (15-17).

4. Positive diagnosis in GCA

If the clinical suspicion of temporal arteritis is raised, a temporal artery biopsy is required for confirmation (Fig. 1). Arterial inflammation is most commonly segmental, so in our experience, it is necessary to excise a segment approximately 5 cm long in the artery, in order to avoid a false-negative result (Fig. 2). Histopathological examination reveals jumping microscopic lesions, with variations in histological aspects, and focal thickening of the intima can be observed, with interruption of the lamina propria, with transmural inflammatory infiltrates, sometimes with giant multinucleated cells-representative, but not mandatory (Figs. 3 and 4) or with panvasculitis at the vasa vasorum level, the latter with mixed inflammatory infiltrates, including lymphoplasmocytic cells and neutrophils (Fig. 5). However, a negative result does not exclude the diagnosis. Given that the vascular wall is infiltrated into plaques, the biopsy may be taken from arterial segments, where the lesions are missing. Unilateral biopsy of a 1.5-3 cm long segment has a sensitivity of 85-90%, the excision of a temporal artery segment of at least 1 cm being mandatory. Temporal artery biopsy may confirm a clinical diagnosis or is a diagnostic criterion (18-20).

Color Doppler ultrasound is a non-invasive diagnostic method with the potential to replace biopsy by identifying the halo sign. Brain magnetic resonance imaging (MRI) examination is mandatory to rule out a brain pathology that causes symptoms such as headache or sudden visual loss (Fig. 6) (21,22).

The differential diagnosis includes other causes of headache with common clinical features such as cluster headache, migraine, carotid artery pain secondary to spontaneous carotid artery dissection or after endarterectomy, ischemic stroke. Idiopathic carotidodynia is also described, a self-limiting inflammation of the carotid sheath or adventitia possibly virally induced. Other differential diagnoses, such as

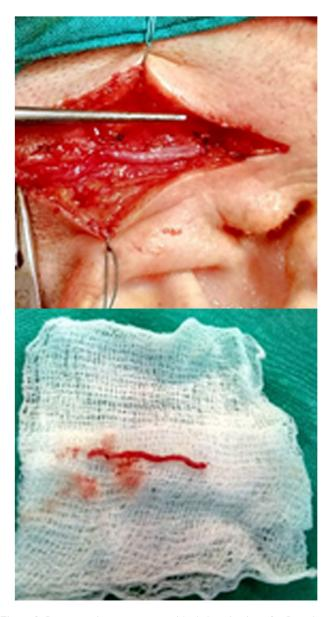

Figure 2. Intraoperative appearance with skeletonization of a 5-cm long segment with obvious inflammatory lesions in the arterial wall.

chronic inflammatory diseases, include Takayasu's arteritis and primary amyloidosis (23-25).

5. Principles of treatment in Horton's arteritis

Treatment for Horton's arteritis should be initiated early after diagnosis in order to avoid sudden blindness, a complication found in 30% of the untreated patients, due to the involvement of the ophthalmic artery. Considering this particular aspect, GCA is considered a medical emergency (26-28).

Prednisone or prednisolone is the treatment of choice and should be given in high daily doses of 60 mg. It should be started from clinical suspicion, even before confirmation by biopsy, although initiation of steroid treatment may change the histopathological appearance. Pain is dramatically reduced in a few days. Once the pain subsides and the ESR value is corrected, prednisone can be reduced in a few weeks to a dose of 5-10 mg with continuous monitoring of ESR for 12-18 months.

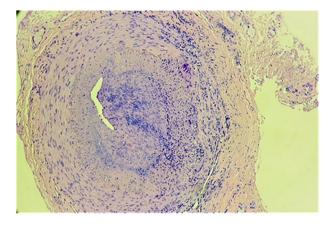

Figure 3. The temporal artery at the level of which a focal thickening of the intima is observed, with the narrowing of the vascular lumen, inflammatory infiltrated with the giant multinucleated cell. Hematoxylin and eosin staining, magnification, x40.

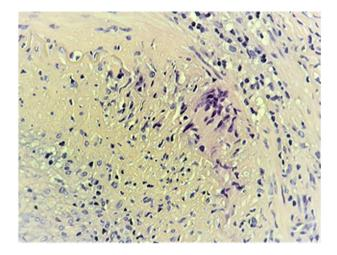

Figure 4. Multinuclear giant cell, detail. Hematoxylin and eosin staining, magnification, x40.

The administration of IV corticosteroids becomes necessary for the acute occurrence of acute visual loss (29-31).

In addition, tocilizumab and other immunological modifiers seem a promising therapeutic option in refractory cases or patients developing long term complications of corticoid treatment (32,33).

6. Resection of the temporal artery in Horton's arteritis

In general, patients with clinical suspicion of GCA should have a temporal artery biopsy to confirm the diagnosis, especially if corticosteroid therapy is to be instituted. The decision to start corticosteroid therapy without a biopsy seems easy, but difficulties may occur a few months after treatment, when the side effects of corticosteroids become prominent, and it is difficult to reduce the dose. In addition, performing the biopsy after the initiation of cortisone therapy can influence the lesions in the vascular wall, as previously mentioned (34).

A small number of patients with GCA (perhaps 8-10%) have clinically obvious inflammation of the large vessels; therefore, it is easy to choose the site of the vascular biopsy. The biopsy

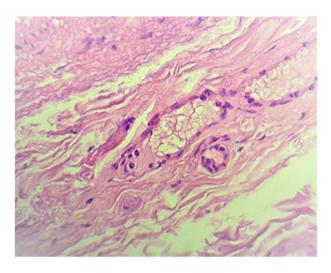

Figure 5. Aspects of mixed inflammatory infiltrate, with perivascular neutrophil polymorphonuclear cells, with focal panvasculitis. Hematoxylin and eosin staining, magnification, x40.

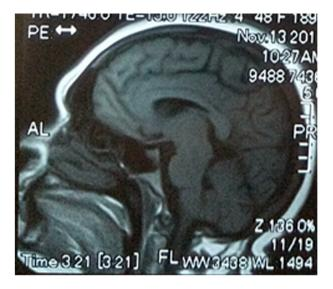

Figure 6. Brain magnetic resonance imaging performed in a patient with a clinical suggestion of Horton's arteritis and visual disturbances on the right eye that did not detect specific brain pathology corresponding to the clinical picture.

should be conducted on the most symptomatic side first. In most cases, a single biopsy is required. When the temporal artery involved has classic physical features of inflammation with sensitivity, swelling, and erythema above, a small part of the abnormal segment should be sufficient to confirm the diagnosis, but this favorable situation is quite rare. In patients with less pronounced abnormalities, a larger sample, such as 4 to 6 cm, should be obtained and examined microscopically at several levels with the extemporaneous histological examination if possible, for and subsequently with the use of paraffin-embedded sections (Fig. 7). In order to diagnose as many cases as possible, a specimen from the second temporal artery should be taken in the same session if the frozen sections of the first specimen are normal (35,36).

Undoubtedly, temporal artery resection has diagnostic benefits in Horton's arteritis. However, there are also some particular clinical situations in which we could see an

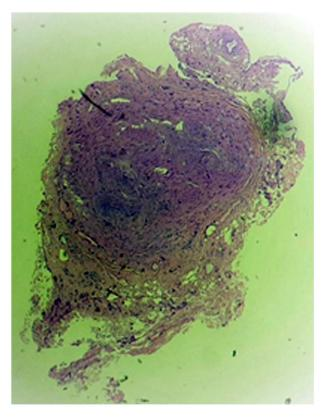

Figure 7. Section of the temporal artery without inflammatory aspects, with thickening of the vascular wall and narrowing of the lumen, in a patient with suggestive clinical symptomatology.

improvement in clinical symptoms, especially in vision deficit, with the improvement of the visual field after surgery performed for biopsy. In particular, we observed a considerable improvement of the visual field in the right eye 24 h after performing the right temporal artery biopsy in a 57-year-old female patient with a clinical picture of GCA with severe vision impairment in the right eye, only partially improved after corticosteroids; intraocular pressure was normal in both eves at the time of visual field determination. It is difficult to estimate the impact of temporal artery resection alone, considering most patients also have concomitant cortisone treatment, but the rapid improvement of symptoms immediately after surgery with the improvement of visual acuity and visual field, along with the disappearance of headache, can create the premises for future studies on the therapeutic contribution of temporal artery resection in GCA. The clinical results of the resection are more obvious if the intervention is performed quickly after the appearance of ocular symptoms, before the appearance of irreversible lesions on the optic nerve by distal lesions on the vasa nervorum.

7. Conclusions

The segmental excision of the temporal artery has definite diagnostic benefits as a confirmatory element of a suggestive clinical picture or a diagnostic element in Horton's arteritis; nonetheless, there are also clinical data that may argue for a therapeutic contribution of this intervention. Thus, segmental arterial resection sometimes results in the disappearance of temporal pain and, in some cases, even the improvement of vision, if practiced quickly after the onset of visual disturbances. Future studies are needed in order to support this clinical hypothesis. Even in cases where temporal artery resection is followed by an improvement in the clinical picture, cortisone treatment remains mandatory, given the systemic autoimmune pathogenesis.

Acknowledgements

Professional editing, linguistic and technical assistance performed by Irina Radu, Individual Service Provider.

Funding

No funding was received.

Availability of data and materials

All data generated or analyzed during this study are included in this published article.

Authors' contributions

DV, MD and MPC contributed substantially to the conception and design of the review, the acquisition, analysis, and interpretation of the literature findings, and were involved in the drafting of the manuscript. BB, OP and AC contributed substantially to the acquisition, analysis and interpretation of the literature findings and were involved in the drafting of the manuscript. ISE and MGG contributed substantially to the acquisition of the literature findings and were involved in the critical revisions of the manuscript for important intellectual content. All authors agreed to be accountable for all aspects of the work in ensuring that questions related to the accuracy or integrity of any part of the work are appropriately investigated and resolved. All the authors read and approved the final version of the manuscript.

Ethics approval and consent to participate

Not applicable.

Patient consent for publication

Patient informed consent for publication of the data/images associated with the review was obtained. The authors followed the international regulations in accordance with the Declaration of Helsinki and all identifying information was removed.

Competing interests

The authors declare that they have no competing interests.

References

- 1. Dinkin M and Johnson E: One giant step for giant cell arteritis: Updates in diagnosis and treatment. Curr Treat Options Neurol 23: 6, 2021.
- Robinette ML, Rao DA and Monach PA: The immunopathology of giant cell arteritis across disease spectra. Front Immunol 12: 623716, 2021.

- 3. Serling-Boyd N and Stone JH: Recent advances in the diagnosis and management of giant cell arteritis. Curr Opin Rheumatol 32: 201-207, 2020.
- Ciccia F, Rizzo A, Ferrante A, Guggino G, Croci S, Cavazza A, Salvarani C and Triolo G: New insights into the pathogenesis of giant cell arteritis. Autoimmun Rev 16: 675-683, 2017.
- Sharma A, Mohammad AJ and Turesson C: Incidence and prevalence of giant cell arteritis and polymyalgia rheumatica: A systematic literature review. Semin Arthritis Rheum 50: 1040-1048, 2020.
- Breuer GS, Poltorak V and Nesher G: Survival of patients with giant cell arteritis: A controversial issue. Clin Exp Rheumatol 38 (Suppl 124): S210-S213, 2020.
- Ralli M, Campo F, Angeletti D, Minni A, Artico M, Greco A, Polimeni A and de Vincentiis M: Pathophysiology and therapy of systemic vasculitides. EXCLI J 19: 817-854, 2020.
- Choy EH, De Benedetti F, Takeuchi T, Hashizume M, John MR and Kishimoto T: Translating IL-6 biology into effective treatments. Nat Rev Rheumatol 16: 335-345, 2020.
- Berghi NO, Dumitru M, Vrinceanu D, Ciuluvica RC, Simioniuc-Petrescu A, Caragheorgheopol R, Tucureanu C, Cornateanu RS and Giurcaneanu C: Relationship between chemokines and T lymphocytes in the context of respiratory allergies (Review). Exp Ther Med 20: 2352-2360, 2020.
- 10. Arias M, Heydari-Kamjani M and Kesselman MM: Giant cell arteritis and cardiac comorbidity. Cureus 13: e13391, 2021.
- 11. González-Gay MÁ, Ortego-Jurado M, Ercole L and Ortego-Centeno N: Giant cell arteritis: Is the clinical spectrum of the disease changing? BMC Geriatr 19: 200, 2019.
- Gualtierotti R, Marzano AV, Spadari F and Cugno M: Main oral manifestations in immune-mediated and inflammatory rheumatic diseases. J Clin Med 8: 21, 2018.
- 13. Hayreh SS: Giant cell arteritis: Its ophthalmic manifestations. Indian J Ophthalmol 69: 227-235, 2021.
- 14. Albarrak AM, Mohammad Y, Hussain S, Husain S and Muayqil T: Simultaneous bilateral posterior ischemic optic neuropathy secondary to giant cell arteritis: A case presentation and review of the literature. BMC Ophthalmol 18: 317, 2018.
- Rinden T, Miller E and Nasr R: Giant cell arteritis: An updated review of an old disease. Cleve Clin J Med 86: 465-472, 2019.
- Rotaru M, Iancu GM, Gheucă Solovăstru L, Glaja RF, Grosu F, Bold A and Costache A: A rare case of multiple clear cell acanthoma with a relatively rapid development of the lower legs. Rom J Morphol Embryol 55 (Suppl 3): S1171-S1179, 2014.
- 17. van der Geest KSM, Sandovici M, van Sleen Y, Sanders JS, Bos NA, Abdulahad WH, Stegeman CA, Heeringa P, Rutgers A, Kallenberg CGM, *et al*: Review: What is the current evidence for disease subsets in giant cell arteritis? Arthritis Rheumatol 70: 1366-1376, 2018.
- Aghdam KA, Sanjari MS, Manafi N, Khorramdel S, Alemzadeh SA and Navahi RAA: Temporal artery biopsy for diagnosing giant cell arteritis: A ten-year review. J Ophthalmic Vis Res 15: 201-209, 2020.
- Brooks PJ, Glogauer M and McCulloch CA: An overview of the derivation and function of multinucleated giant cells and their role in pathologic processes. Am J Pathol 189: 1145-1158, 2019.
- 20. Michailidou D, Mustelin T and Lood C: Role of neutrophils in systemic vasculitides. Front Immunol 11: 619705, 2020.
- 21. Guggenberger K and Bley T: Imaging in large vessel vasculitides. Rofo 191: 1083-1090, 2019.
- Schäfer VS, Jin L and Schmidt WA: Imaging for diagnosis, monitoring, and outcome prediction of large vessel vasculitides. Curr Rheumatol Rep 22: 76, 2020.
- 23. Harky A, Fok M, Howard C and Bashir M: Current controversies in large-vessel inflammatory vasculitis and thoracic aortic aneurysm disease. Int J Angiol 28: 215-225, 2019.
- Baig IF, Pascoe AR, Kini A and Lee AG: Giant cell arteritis: Early diagnosis is key. Eye Brain 11: 1-12, 2019.
 Lensen KD, Voskuyl AE, Comans EF, van der Laken CJ and
- Lensen KD, Voskuyl AE, Comans EF, van der Laken CJ and Smulders YM: Extracranial giant cell arteritis: A narrative review. Neth J Med 74: 182-192, 2016.
- Lyons HS, Quick V, Sinclair AJ, Nagaraju S and Mollan SP: A new era for giant cell arteritis. Eye (Lond) 34: 1013-1026, 2020.
- 27. Mackie SL, Brouwer E, Conway R, van der Geest KSM, Mehta P, Mollan SP, Neill L, Putman M, Robinson PC and Sattui SE: Clinical pathways for patients with giant cell arteritis during the COVID-19 pandemic: An international perspective. Lancet Rheumatol 3: e71-e82, 2021.
- De Smit E, O'Sullivan E, Mackey DA and Hewitt AW: Giant cell arteritis: Ophthalmic manifestations of a systemic disease. Graefes Arch Clin Exp Ophthalmol 254: 2291-2306, 2016.

- 29. Pfeil A, Oelzner P and Hellmann P: The treatment of giant cell arteritis in different clinical settings. Front Immunol 9: 3129, 2019.
- 30. Strehl C, Ehlers L, Gaber T and Buttgereit F: Glucocorticoidsall-rounders tackling the versatile players of the immune system. Front Immunol 10: 1744, 2019.
- Uribe JA, Aggarwal I, Witthayaweerasak J, Liao YJ, Berry GJ, Sab UK and Weyand CM: Refractory giant cell arteritis complicated by vision loss from optic atrophy and maculopathy associated with pachymeningitis. J Neuroophthalmol 38: 17-23, 2018
- 32. Mollan SP, Horsburgh J and Dasgupta B: Profile of tocilizumab and its potential in the treatment of giant cell arteritis. Eye Brain 10: 1-11, 2018.
- 33. Harrington R, Al Nokhatha SA and Conway R: Biologic therapies for giant cell arteritis. Biologics 15: 17-29, 2021.

- 34. Ing EB, Wang DN, Kirubarajan A, Benard-Seguin E, Ma J, Farmer JP, Belliveau MJ, Sholohov G and Torun N: Systematic review of the yield of temporal artery biopsy for suspected giant cell arteritis. Neuroophthalmology 43: 18-25, 2018.
- 35. Berger CT, Sommer G, Aschwanden M, Staub D, Rottenburger C and Daikeler T: The clinical benefit of imaging in the diagnosis and treatment of giant cell arteritis. Swiss Med Wkly 148: W14661, 2018.
- 36. Ghinai RA, Mahmood S, Mukonoweshuro P, Webber S, Wechalekar AD and Moore SE: Diagnosing light chain amyloidosis on temporal artery biopsies for suspected giant cell arteritis. J Neuroophthalmol 37: 34-39, 2017.



This work is licensed under a Creative Commons Attribution-NonCommercial-NoDerivatives 4.0 International (CC BY-NC-ND 4.0) License.