LETTER TO THE EDITOR

Osteomyelitis: An Uncommon Complication of BCG Vaccination



This is an open-access article distributed under the terms of the Creative Commons Attribution License, which permits unrestricted use, distribution, and reproduction in any medium, provided the original work is properly cited

Date of submission: 12th February 2021 Date of acceptance: 05 February 2021

Dear editor,

Musculoskeletal tuberculosis (TB) in infants is an important challenge that is often neglected or misdiagnosed due to non-specific clinical presentations and its radiographic appearance is similar to pyogenic osteomyelitis¹. The difficulty and delay in diagnosis is further compounded by the difficulty in assessing pain in infants.

Recently we came across two children under the age of oneyear-old that presented with localised swellings of the left knee and right proximal tibia with reduced movement of the affected limb. Both children were active and feeding well, while one patient had pyrexia.

Both patients presented to us only after two weeks of symptoms. None of the family members had a history of pulmonary TB or consumption of raw cow's milk and both patients had received Bacille Calmette- Guerin (BCG) vaccination at birth. Radiographs revealed well-defined radiolucent metaphyseal bone lesions with reactive periosteal thickening (Fig. 1). One patient had distal femur involvement that extends to physeal plate (Fig. 2).

Therapeutic and diagnostic surgical intervention was carried out for both patients. Samples were taken from the affected area (Fig. 3) and sent for TB PCR and culture which grew *Mycobacterium bovis*. Histopathology examination showed evidence of chronic necrotising granulomatous inflammation. Oral antituberculous therapy was commenced after establishing the diagnosis and will be completed after 12 months.

The BCG vaccination was first used in 1921 and aims at achieving active immunisation via administration of a live bovine TB strain rendered apathogenic by special culture methods^{1,2}. In Malaysia, all neonates are immunised at birth

with the BCG vaccine as part of the national childhood immunisation programme to reduce the spread of pulmonary TB and the development of extrapulmonary TB2. Koyama et al reported the incidence of BCG osteomyelitis to be 0.2 cases per 100000 vaccinations³. The interval between BCG vaccination and the development of BCG osteomyelitis is usually five months to five years². The patients were relatively well, had a short duration of pyrexia and their radiographical and histological results were typical of TB². Tissue biopsy is the only method to exclude other diagnoses such as infection and malignancy while the gold standard for checking strain type is by TB PCR testing and culture. Huang et al reported that the commonest sites of bone involvement are the extremities especially the lower limb (60%) and the average delay in diagnosis was eight months4. Wang et al showed excellent results and complete bone healing in their patients who were treated for 12 months with anti TB medications and surgical intervention1.

A high index of suspicion of BCG osteomyelitis should be considered in BCG immunised infants who develop localised chronic symptoms such pain and discrete swellings on the extremities. Tissue biopsy, culture and sensitivity, and TB PCR is vital in diagnosis. Early surgical debridement along with appropriate antituberculous therapy has been shown to provide excellent outcome.

Pancharatnam D1

Yong SM²

Tan SC³

¹Department of Orthopaedic Surgery, University of Malaya, Kuala Lumpur, Malaysia

²Department of Orthopaedic Surgery, Tung Shin Hospital, Kuala Lumpur, Malaysia

³Department of Paediatric, Tung Shin Hospital, Kuala Lumpur, Malaysia

Author: Devarani Pancharatnam, Department of Orthopaedic Surgery, Faculty of Medicine, University of Malaya, 50603 Kuala Lumpur, Malaysia

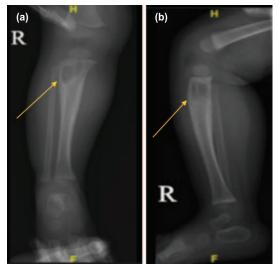

Fig. 1: Well-defined radiolucent bone lesions at metaphysis with reactive periosteum thickening seen on (a) right tibia AP view, (b) right tibia lateral view.

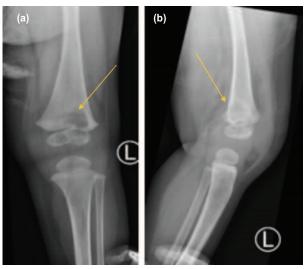

Fig. 2: Metaphyseal involvement with extension across the physeal plate with knee swelling seen on (a) left femur AP view, (b) left femur lateral view.

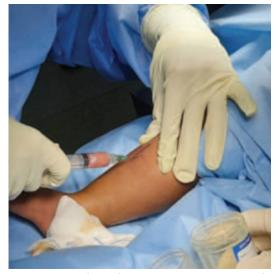

Fig. 3: Aspiration of pus from subcutaneous abscess of right proximal tibia region.

REFERENCES

- Wang MN, Chen WM, Lee KS, Chin LS, Lo WH. Tuberculous osteomyelitis in young children. *J Pediatr Orthop*. 1999; 19(2): 151-5. doi: 10.1097/00004694-199903000-00003
- Tsai YL, Chen YJ, Lai YC. Long-term follow-up of osteomyelitis caused by Bacille Calmette-Guérin vaccination in immunocompetent children. *Sci Rep.* 2020; 10:4072. doi: 10.1038/s41598-020-61152-6
- 3. Koyama A, Toida I, Nakata S. Osteitis as a complication of BCG vaccination. *Kekkaku*. 2009; 84(3): 125-32.
- Huang CH. Extra-articular tuberculous osteomyelitis. *Int Orthop.* 1996; 20(3): 169-71. doi: 10.1007/s002640050056