## Images in Clinical Tropical Medicine Lymphocutaneous Sporotrichosis

Alvaro Schwalb,<sup>1</sup>\* Paloma M. Carcamo,<sup>2</sup> and Carlos Seas<sup>1,2</sup>

<sup>1</sup>Instituto de Medicina Tropical Alexander von Humboldt, Universidad Peruana Cayetano Heredia, San Martín de Porres, Lima, Peru; <sup>2</sup>School of Medicine, Universidad Peruana Cayetano Heredia, San Martín de Porres, Lima, Peru

A 58-year-old male farmer from the Ancash region in the Peruvian highlands presented to the outpatient clinic with an ulcerated lesion on the left thumb and several nodular lesions on the left forearm. He sustained minor trauma from a wood splinter in his left thumb a month before presentation. Later, the wound ulcerated and started to drain serous fluid (Figure 1A), with the subsequent appearance of multiple small, erythematous, and painless nodules in his left forearm (Figure 1B). Some had undergone spontaneous suppuration with ensuing crusting. Culture of the aspirate from the nodular lesions was positive for *Sporothrix schenckii* by demonstrating dimorphism on enriched media.<sup>1</sup> The colonies showed the characteristic bouquet-like microconidia in microscopy (Figure 1C). The patient was started on itraconazole 200 mg daily for 3 months.

Lymphocutaneous spread is the most common clinical manifestation of sporotrichosis, with most cases occurring among individuals with occupational exposure to the *S. schenckii* 

Α







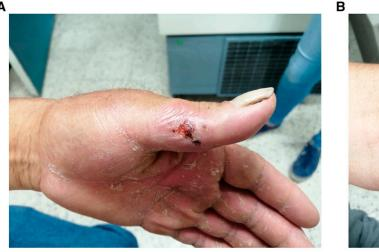

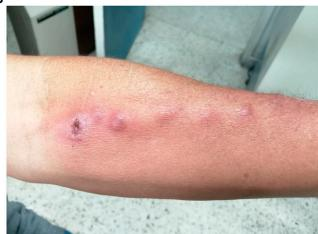

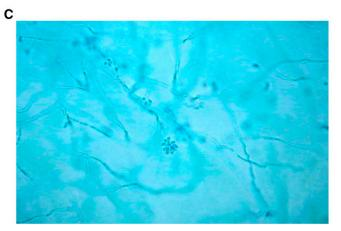

FIGURE 1. (A) Small, ulcerated lesion with surrounding erythema and edema in the left thumb where minor trauma with a spike occurred. (B) Multiple erythematous subcutaneous nodules following lymphatic spread in anterior left forearm. One nodule appears crusted. (C). Sporothrix schenckii colonies showing branching narrow hyphae and the characteristic bouquet-like appearance of the microconidia. This figure appears in color at www.ajtmh.org.

fungus.<sup>2</sup> Vulnerable occupations generally include farming, gardening, beekeeping, and carpentry.<sup>3</sup> Furthermore, sporotrichosis is frequently found in the Andean provinces of Peru. One province in particular—Abancay in Apurimac—has

<sup>\*</sup>Address correspondence to Alvaro Schwalb, Instituto de Medicina Tropical Alexander von Humboldt, Universidad Peruana Cayetano Heredia. Av. Honorio Delgado 430, San Martín de Porres, Lima, Peru. E-mail: alvaro.schwalb@upch.pe

been identified as a hyperendemic region for sporotrichosis, with a mean annual incidence of 98 cases per 100,000 inhabitants.<sup>4</sup> Ancash, the region in which our patient lives, only reports a few isolated cases per year.<sup>4</sup> Although lymphocutaneous sporotrichosis is not usually life-threatening, lesions will not resolve without treatment.<sup>5</sup> With appropriate treatment, they usually remit within 1 month, although factors such as suboptimal dosing of antifungals, nonadherence to treatment, or use of antacid medications may extend the duration of illness.<sup>6</sup> The treatment outcome for this patient is unknown as his follow-up was done at the local medical center in his hometown.

Received November 20, 2021. Accepted for publication November 29, 2021.

## Published online January 24, 2022.

Authors' addresses: Alvaro Schwalb, Instituto de Medicina Tropical Alexander von Humboldt, Universidad Peruana Cayetano Heredia, San Martín de Porres, Lima, Peru, E-mail: alvaro.schwalb@upch.pe. Paloma M. Carcamo, School of Medicine, Universidad Peruana Cayetano Heredia, San Martín de Porres, Lima, Peru, E-mail: paloma.carcamo@upch.pe. Carlos Seas, Instituto de Medicina Tropical Alexander von Humboldt, Universidad Peruana Cayetano Heredia, San Martín de Porres, Lima, Peru, and School of Medicine, Universidad Peruana Cayetano Heredia, San Martín de Porres, Lima, Peru, E-mail: carlos.seas@upch.pe. This is an open-access article distributed under the terms of the Creative Commons Attribution (CC-BY) License, which permits unrestricted use, distribution, and reproduction in any medium, provided the original author and source are credited.

## REFERENCES

- Barros MBL, de Almeida Paes R, Schubach AO, 2011. Sporothrix schenckii and sporotrichosis. Clin Microbiol Rev 24: 633– 654.
- Orofino-Costa R, de Macedo PM, Rodrigues AM, Bernardes-Engemann AR, 2017. Sporotrichosis: an update on epidemiology, etiopathogenesis, laboratory and clinical therapeutics. *An Bras Dermatol 92:* 606–620.
- da Rosa ACM, Scroferneker ML, Vettorato R, Gervini RL, Vettorato G, Weber A, 2005. Epidemiology of sporotrichosis: a study of 304 cases in Brazil. J Am Acad Dermatol 52: 451– 459.
- Ramírez Soto MC, Malaga G, 2017. Subcutaneous mycoses in Peru: a systematic review and meta-analysis for the burden of disease. *Int J Dermatol* 56: 1037–1045.
- Pappas PG, Tellez I, Deep AE, Nolasco D, Holgado W, Bustamante B, 2000. Sporotrichosis in Peru: description of an area of hyperendemicity. *Clin Infect Dis* 30: 65–70.
- de Lima Barros MB, Schubach AO, de Vasconcellos Carvalhaes de Oliveira R, Martins EB, Teixeira JL, Wanke B, 2011. Treatment of cutaneous sporotrichosis with itraconazole: study of 645 patients. *Clin Infect Dis 52*: e200–e206.