Intra-arterial Melphalan for Neurologic Non-Langerhans Cell Histiocytosis

Jasmine H. Francis, MD, Y. Pierre Gobin, MD, Ruham Alshiekh Nasany, MD, Jared Knopman, MD, Gary A. Ulaner, MD, Katherine S. Panageas, DrPH, Vaios Hatzoglou, MD, Kim Salvaggio, MSN, FNP, David H. Abramson, MD, Athos Patsalides, MD, and Eli L. Diamond, MD

Neurology® 2021;96:1091-1093. doi:10.1212/WNL.000000000012070

Correspondence Dr. Diamond diamone1@mskcc.org

Histiocytic neoplasms are rare hematologic disorders characterized by pathologic infiltration of activated histiocytes in affected tissues. The treatment of histiocytic neoplasms, including Langerhans cell histiocytosis (LCH) and non-LCH, has advanced in recent years owing to targeted kinase inhibitors (BRAF and MEK) as patients with somatic mutations in the mitogen activated protein kinase (MAPK) pathway derive robust and durable responses with these therapies. However, there are patients with non-LCH who do not benefit from targeted therapies, particularly those with histiocytic infiltration of the nervous system, which is associated with mortality in 1 non-LCH disorder. BRAF and MEK inhibitors have limited penetration into the nervous system and worsening neurologic disease despite targeted therapy has been observed. These treatments can be limited or contraindicated by disease-related organ dysfunction or comorbidities. The subset of patients without MAPK alterations may not benefit from targeted therapies.

Melphalan is an alkylating agent of mustard gas derivation and small case reports/series suggest histiocytic disease is sensitive to melphalan and similar agents.³ Here we describe an innovative treatment strategy using melphalan intra-arterially delivered to neurologic foci of patients with non-LCH.

Methods

This study was Institution Review Board–approved, exempt for informed consent for retrospective research by Memorial Sloan Kettering Cancer Center. Patients gave informed consent for treatment. Three patients with neurologic or ocular sites of histiocytic disease treated with intra-arterially delivered melphalan were included. Intraarterial melphalan was delivered, as has been previously described, infused to one or multiple sites per treatment. The determination of target arterial vasculature and dose per infusion was a subjective process determined by anatomic site of the lesions, the hemodynamics of that site, and volume of tumorous disease. The total dose of melphalan was limited to 0.5 mg/kg based on prior experience with hematologic toxicity (standard single agent IV dose is 1 mg/kg). Treatment was repeated at 4–6 week intervals, timed with recovery of blood counts. Response to treatment was evaluated by MRI, fluorodeoxyglucose (FDG) PET/CT, and functional ophthalmic assessments.

Results

The full treatment plan (dosing, vascular access, and schedule) and treatment-emergent toxicities are available from Dryad at doi.org/10.5061/dryad.m63xsj418 (tables e1 and e2). There were no procedural adverse events. Patient 1 is a 35-year-old man with heavily pretreated Rosai-

From the Ophthalmic Oncology Service (J.H.F., D.H.A.) and Departments of Neurology (R.A.N., E.L.D.), Radiology (G.A.U., V.H.), and Epidemiology and Statistics (K.P.), Memorial Sloan Kettering Cancer Center; Department of Neurosurgery (Y.P.G., J.K., K.S., A.P.), Weill Cornell Medical Center, New York; and Molecular Imaging and Therapy (G.A.U.), Hoag Family Cancer Institute, Newport Beach, CA.

Go to Neurology.org/N for full disclosures. Funding information and disclosures deemed relevant by the authors, if any, are provided at the end of the article.

The Article Processing Charge was funded by Frame Family Fund.

This is an open access article distributed under the terms of the Creative Commons Attribution-NonCommercial-NoDerivatives License 4.0 (CC BY-NC-ND), which permits downloading and sharing the work provided it is properly cited. The work cannot be changed in any way or used commercially without permission from the journal.

Dorfman disease (RDD) of the brain, ophthalmic structures including optic nerves, and no identifiable somatic mutation. His disease progressed despite systemic treatment with both chemotherapy and low-dose MEK inhibition. He received 3 infusions of intra-arterial melphalan to the vertebral and ophthalmic arteries with marked improvement in vision and radiologic lesions (figure, A; data available from Dryad [tables e1 and e2A]). Patient 2 is a 51-year-old woman with RDD of the orbital-craniofacial structures resulting in optic neuropathy, with no somatic mutation identified, refractory to corticosteroids and radiotherapy, with retinopathy contraindicating

Figure Three Patients With Histiocytosis Treated With Intraarterial Melphalan

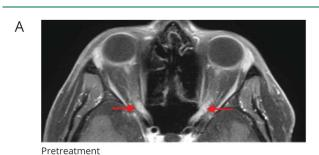

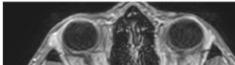

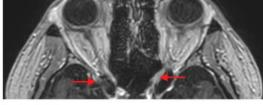

On treatment

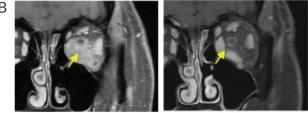

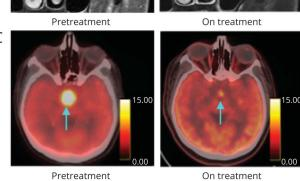

(A) Axial postgadolinium MRI of patient 1 shows resolution of optic nerve thickening and enhancement (red arrows) after treatment with 3 intraarterial infusions. (B) Coronal postgadolinium MRI of patient 2 shows regression of left orbital tumor (yellow arrows) after treatment with 6 intraarterial infusions (C) Axial-fused PET-CT imaging of patient 3 shows resolution of hypermetabolic hypothalamic lesion (blue arrows) after treatment with 3 intraarterial infusions.

empiric MEK inhibition. She received intra-arterial melphalan to several arteries over 10 infusions with regression of lesions and resolution of profound visual impairment (figure, B; data available from Dryad [tables e1 and e2B]). Patient 3 is a 41-year-old woman with isolated MAP2K1-mutated, non-LCH of the hypothalamus who could not access targeted therapy due to insurance denial. She received 3 infusions of intra-arterial melphalan to the basilar artery with dramatic tumoral regression (figure, C; data available from Dryad [tables e1 and e2C]).

Discussion

The premise of intra-arterial chemotherapy is to deliver a therapeutic dose to the target lesion while minimizing systemic exposure. This approach has been implemented for the treatment of primary and metastatic brain and spinal tumors using a number of agents. Melphalan is particularly appealing for local administration because it is rapidly eliminated and has no neurotoxicity. Melphalan is myelosuppressive in a dose-dependent manner and myelosuppression may occur following intra-arterial delivery for this patient population.

We report a novel implementation of intra-arterial chemotherapy for neurologically severe and treatment-refractory non-LCH. In our patients, this therapy was both feasible and safe, consistent with its implementation in children. Even in the era of targeted therapies for histiocytosis, this approach holds promise for mutation-negative histiocytosis or neurohistiocytosis unmanaged by targeted therapy for a variety of reasons (i.e., poor brain penetration, contraindication, or lack of access). RDD may be particularly suited for this therapy as a substantial subset of patients do not harbor MAPK pathway mutations⁶ and neurologic RDD is an especially morbid disease manifestation. Limitations of this treatment include restriction of this specialized technique to few centers and the fact that intra-arterial treatment is best suited for a limited number of vascular territories and therefore less practical for multifocal disease. In our patients, we observed successful intra-arterial delivery with robust clinical and radiologic response. This treatment approach would benefit from systematic evaluation of its feasibility and safety across a variety of tumor sites and arterial targets, as well as its efficacy.

Acknowledgment

The authors thank Radiology Informatics and the MSKCC Advanced Imaging Lab (SAIL) for assistance in the multimedia content of this publication; and Sue-Weil Kazzaz, Design Creative Services, Department of Marketing and Communications, Memorial Sloan Kettering Cancer Center, for her artistic work.

Study Funding

This study was supported by philanthropic funding from The Fund for Ophthalmic Knowledge (J.H.F., D.H.A.) and the Cancer Center Support Grant (P30 CA008748) (J.H.F.,

R.A.N., G.A.U., K.P., D.H.A., E.L.D.), the Frame Family Fund (E.L.D.), Joy Family West Foundation (E.L.D.), and Applebaum Foundation (E.L.D.). The sponsor or funding organization had no role in the design or conduct of this research.

Disclosure

Dr. Francis reports no disclosures. Dr. Gobin discloses stock ownership in and is chief executive officer of Serenity Medical, Inc., outside the submitted work. Drs. Nasany and Knopman report no disclosures. Dr. Ulaner is a consultant for Sanofi and reports grant support from Sanofi, Novartis, Genentech, and Puma Biotechnology. Dr. Panageas discloses stock ownership in Johnson & Johnson, Viking Therapeutics, Catalyst, and Pfizer, outside the submitted work. Dr. Hatzoglou, K. Salvaggio, Dr. Abramson, and Dr. Patsalides report no disclosures. Dr. Diamond discloses editorial support from Pfizer Inc., outside the submitted work. Go to Neurology.org/N for full disclosures.

Publication History

Received by *Neurology* November 12, 2020. Accepted in final form March 4, 2021.

Appendix Authors		
Name	Location	Contribution
Jasmine H. Francis, MD	Memorial Sloan Kettering Cancer Hospital, New York, NY	Designed and conceptualized study, interpreted the data, analyzed the data, drafted the manuscript for intellectual content
Y. Pierre Gobin, MD	Weill Cornell Medical Center, New York, NY	Acquisition of data, revised the manuscript for intellectual content
Ruham Alshiekh Nasany, MD	Memorial Sloan Kettering Cancer Hospital, New York, NY	Acquisition of data, revised the manuscript for intellectual content
Jared Knopman, MD	Weill Cornell Medical Center, New York, NY	Acquisition of data, revised the manuscript for intellectual content

Appendix (continued)		
Name	Location	Contribution
Gary A. Ulaner, MD	Memorial Sloan Kettering Cancer Hospital, New York, NY; Molecular Imaging and Therapy, Hoag Family Cancer Institute, Newport Beach, CA	Acquisition of data, revised the manuscript for intellectual content
Katherine S. Panageas, DrPD	Memorial Sloan Kettering Cancer Hospital, New York, NY	Interpreted the data, revised the manuscript for intellectual content
Vaios Hatzoglou, MD	Memorial Sloan Kettering Cancer Hospital, New York, NY	Acquisition of data, revised the manuscript for intellectual content
Kim Salvaggio, MSN, FNP	Weill Cornell Medical Center, New York, NY	Acquisition of data, revised the manuscript for intellectual content
David H. Abramson, MD	Memorial Sloan Kettering Cancer Hospital, New York, NY	Interpreted the data, revised the manuscript for intellectual content
Athos Patsalides, MD	Weill Cornell Medical Center, New York, NY	acquisition of data, revised the manuscript for intellectual content

References

NY

Eli L.

MD

Diamond,

 Diamond EL, Durham BH, Ulaner GA, et al. Efficacy of MEK inhibition in patients with histiocytic neoplasms. Nature 2019;567(7749):521-524.

Designed and conceptualized

study, interpreted the data,

analyzed the data, drafted the manuscript for intellectual content

Memorial Sloan Kettering

Cancer Hospital, New York,

- Mazor RD, Weissman R, Luckman J, et al. Dual BRAF/MEK blockade restores CNS responses in BRAF-mutant Erdheim-Chester disease patients following BRAF inhibitor monotherapy. Neurooncol Adv 2020;2(1):1033.
- Sheehan MP, Atherton DJ, Broadbent V, Pritchard J. Topical nitrogen mustard: an effective treatment for cutaneous Langerhans cell histiocytosis. J Pediatr 1991;119(2): 317-321
- Gobin YP. Technique of intra-arterial chemotherapy for retinoblastoma. In: Francis JH, Abramson DH, eds. Advances in Vision Research, Volume I [online]. Springer; 2015:
- Gobin YP, Cloughesy TF, Chow KL, et al. Intraarterial chemotherapy for brain tumors by using a spatial dose fractionation algorithm and pulsatile delivery. *Radiology* 2001;218(3):724-732.
- Durham BH, Lopez Rodrigo E, Picarsic J, et al. Activating mutations in CSF1R and additional receptor tyrosine kinases in histiocytic neoplasms. *Nat Med* 2019;25(12): 1830-1842

Access the 2021 Annual Meeting Anytime, Anywhere

Access 300+ hours of content, 140+ programs with syllabi, 25+ exclusive bonus presentations, and integrated CME testing—anytime and anywhere through March 31, 2022—with 2021 Annual Meeting On Demand! Visit AAN.com/AMOD to order yours today.