

Magnetic resonance imaging in the assessment of pancreatic cancer with quantitative parameter extraction by means of dynamic contrast-enhanced magnetic resonance imaging, diffusion kurtosis imaging and intravoxel incoherent motion diffusion-weighted imaging

Vincenza Granata, Roberta Fusco , Mario Sansone, Roberto Grassi, Francesca Maio, Raffaele Palaia, Fabiana Tatangelo, Gerardo Botti, Robert Grimm, Steven Curley, Antonio Avallone, Francesco Izzo and Antonella Petrillo

Abstract

Background: Despite great technical advances in imaging, such as multidetector computed tomography and magnetic resonance imaging (MRI), diagnosing pancreatic solid lesions correctly remains challenging, due to overlapping imaging features with benign lesions. We wanted to evaluate functional MRI to differentiate pancreatic tumors, peritumoral inflammatory tissue, and normal pancreatic parenchyma by means of dynamic contrast-enhanced MRI (DCE-MRI)-, diffusion kurtosis imaging (DKI)-, and intravoxel incoherent motion model (IVIM) diffusion-weighted imaging (DWI)-derived parameters.

Methods: We retrospectively analyzed 24 patients, each with histopathological diagnosis of pancreatic tumor, and 24 patients without pancreatic lesions. Functional MRI was acquired using a 1.5 MR scanner. Peritumoral inflammatory tissue was assessed by drawing regions of interest on the tumor contours. DCE-MRI, IVIM and DKI parameters were extracted. Nonparametric tests and receiver operating characteristic (ROC) curves were calculated.

Results: There were statistically significant differences in median values among the three groups observed by Kruskal–Wallis test for the DKI mean diffusivity (MD), IVIM perfusion fraction (fp) and IVIM tissue pure diffusivity (Dt). MD had the best results to discriminate normal pancreas plus peritumoral inflammatory tissue *versus* pancreatic tumor, to separate normal pancreatic parenchyma *versus* pancreatic tumor and to differentiate peritumoral inflammatory tissue *versus* pancreatic tumor, respectively, with an accuracy of 84%, 78%, 83% and area under ROC curve (AUC) of 0.85, 0.82, 0.89. The findings were statistically significant compared with those of other parameters (p value < 0.05 using McNemar's test). Instead, to discriminate normal pancreas *versus* peritumoral inflammatory tissue or pancreatic tumor and to differentiate normal pancreatic parenchyma *versus* peritumoral inflammatory tissue, there were no statistically significant differences between parameters' accuracy ($p > 0.05$ at McNemar's test).

Conclusions: Diffusion parameters, mainly MD by DKI, could be helpful for the differentiation of normal pancreatic parenchyma, perilesional inflammation, and pancreatic tumor.

Keywords: diffusion, magnetic resonance imaging, pancreatic cancer, perfusion

Received: 19 June 2019; revised manuscript accepted: 7 October 2019.

Ther Adv Gastroenterol

2020, Vol. 13: 1–14

DOI: 10.1177/
1756284819885052

© The Author(s), 2020.
Article reuse guidelines:
sagepub.com/journals-
permissions

Correspondence to:

Roberta Fusco
Department of Radiology,
Istituto Nazionale Tumori
Fondazione G. Pascale, via
Mariano Semmola, Naples
80131, Italy
r.fusco@istitutotumori.
na.it

Vincenza Granata
Antonella Petrillo
Radiology Unit, Istituto
Nazionale Tumori – IRCCS
– Fondazione G. Pascale,
Naples, Italy

Mario Sansone
Department of Electrical
Engineering and
Information Technologies
(DIETI), University of
Naples Federico II, Naples,
Italy

Roberto Grassi
Radiology Unit, Università
della Campania Luigi
Vanvitelli, Naples, Italy

Francesca Maio
Radiology Unit, University
of Naples Federico II,
Naples, Italy

Raffaele Palaia
Francesco Izzo
Hepatobiliary Surgical
Oncology Unit, Istituto
Nazionale Tumori – IRCCS
– Fondazione G. Pascale,
Naples, Italy

Fabiana Tatangelo
Gerardo Botti
Diagnostic Pathology Unit,
Istituto Nazionale Tumori
– IRCCS – Fondazione G.
Pascale, Naples, Italy

Robert Grimm
Siemens Healthcare
GmbH, Erlangen, Bayern,
Germany

Steven Curley
Department of Surgery,
Baylor College of
Medicine, Houston, TX,
USA

Antonio Avallone
Abdominal Oncology Unit,
Istituto Nazionale Tumori
– IRCCS – Fondazione G.
Pascale, Naples, Italy

Introduction

Diagnosis of pancreatic cancer remains challenging, due to overlapping imaging features with benign lesions notwithstanding great advances with multidetector computed tomography and magnetic resonance imaging (MRI).^{1,2} However, a proper detection and characterization of pancreatic lesions is mandatory because the prognosis is linked to tumor type and grade,³ and correct staging on accurate imaging; in fact, a pancreatic cancer that infiltrates lymphatic vessels can be manifest as infiltration of peripancreatic tissue. This local invasion can determine underestimation of real extension and grade of the disease.⁴ Thus, an imaging modality that provides higher tumor conspicuity would be desirable to improve staging and clinical outcomes.^{5,6} Quantitative analysis of perfusion parameters by using dynamic contrast-enhanced magnetic resonance imaging (DCE-MRI) has been considered. Moreover, diffusion-weighted imaging (DWI) is another magnetic resonance modality that is able to objectively and quantitatively assess perfusion and diffusion to aid detection of malignancies.^{7–10} DWI can provide additional information to identify focal pancreatic lesions, verifying more restricted diffusion in solid malignant tumors *versus* benign inflammatory ones.^{11–14} However, the diffusion-weighted signal and the apparent diffusion coefficient (ADC) values can be influenced both by molecular diffusion and by microcirculation, or blood perfusion, and, therefore, ADC values may be polluted from perfusion effects, reducing the ADC reliability to characterize pancreatic lesions.^{15,16} Microcirculation or perfusion effects can be separated by diffusion water motion biexponential curve fit analysis with the intravoxel incoherent motion (IVIM) model.^{15–19}

Previous studies with the IVIM approach have demonstrated that the reduced ADC in pancreatic adenocarcinomas (PDACs) possibly relates to a difference in perfusion fraction (fp), which is reduced in PDACs;¹⁸ therefore, fp is the best factor among DWI-derived parameters to differentiate pancreatitis from PDACs.¹⁹ Until now, however, there have been only a few studies in which the value of IVIM was explored to differentiate malignant pancreatic tumors from benign lesions. Moreover, the conventional DWI model is based on the hypothesis that water diffusion motion follows a Gaussian behavior.^{16,17} However, due to the presence of microstructures, water diffusion motion exhibits non-Gaussian behavior,²⁰

and Jensen and coworkers suggested a non-Gaussian diffusion model, known as diffusion kurtosis imaging (DKI).²⁰ This model showed better performance than conventional ADC in tumor detection and staging.^{21–27}

The purpose of this study was to assess MRI capability in the differentiation of pancreatic tumors, peritumoral inflammatory tissue, and normal pancreatic parenchyma by means of DCE-MRI-, DKI-, and IVIM-derived parameters.

Materials and methods

Study population

The ethical local review board of the National Cancer Institute of Naples Pascale Foundation approved this retrospective study (deliberation no. 482/2014) and written informed consent for each patient was obtained. We searched the surgical database at our institution from January 2014 to October 2017 and selected 42 patients with pancreatic cancer who underwent surgical resection. The inclusion criteria for the study population were as follows: (a) patients who had pathologically proven pancreatic ductal adenocarcinomas; (b) patients who had undergone both DCE-MRI and DWI; (c) patients who had less than a 1-month interval between imaging and pathologic diagnosis; and (d) availability of diagnostic quality pictures of the cut sections of the resected specimens in patients who underwent surgical resection for matching of imaging and pathology findings. The exclusion criteria were as follows: (a) conflict between the imaging-based diagnosis and the pathologically confirmed diagnosis; (b) limitation of pathologic imaging correlation owing to poor image quality; and (c) no available DCE-MRI and DWI.

Thirty-seven patients with pancreatic adenocarcinomas during the study period were selected. Among them, 13 patients were excluded for the following reasons: (a) 8 patients had no available DCE-MRI and DWI study; and (b) 5 patients had more than a 1-month interval between imaging and pathologic diagnosis. Thus, the study group consists of 24 patients [14 men and 10 women, median age 71 years (age range, 53–85 years)]. Characteristics of the study group are summarized in Table 1.

We also searched the radiological database of our institute during the study period and selected a

Table 1. Characteristics of the patients (24 pancreatic cancer and 24 control group patients).

Description	Numbers (%) / range
Pancreatic cancer patients (<i>n</i> = 24)	
Sex	Men 14 (58.3%) Women 10 (41.7%)
Age	71 years (range, 53–85 years)
Histotype	Adenocarcinoma 100% (24/24)
Location	
Head	14 (58.3%)
Body/tail	10 (41.6%)
Largest diameter	28.0 mm; range 12–52 mm
Control group patients (<i>n</i> = 24)	
Sex	Men 13 (54.2%) Women 11 (45.8%)
Age	56 years; range, 33–78 years
Previous neoplastic history	
Yes	9 (37.5%); colorectal cancer (100%)
No	15 (62.5%); hepatic benign lesions
Previous Chemotherapy	No one
Previous history of pancreatitis	No one

control group of patients without pancreatic lesions, confirmed by imaging and without history of increased amylases and carbohydrate antigen 19–9 (CA19–9), to reduce spectrum bias. A total of 24 patients [13 men, 11 women; median age, 56 years (age range, 33–78 years)] that underwent DCE-MRI and DWI upper abdomen studies were enrolled. Characteristics of the study control group are summarized in Table 1.

Lesion confirmation: reference standard

A pathologist specialized in pancreatic diseases performed histopathologic analysis of resected specimens. Twenty-four patients with pathologically proven pancreatic adenocarcinomas who underwent surgical resection (mean tumor size, 28.0 mm; range 12–52 mm) constituted the study group. Lesion confirmation was based on the pathologic diagnosis of surgically resected

pancreatic specimens. Ductal adenocarcinoma composed of epithelial neoplastic cells embedded in a fibrous stroma. Neoplastic cells expressed a specific pattern of immunohistochemically detectable markers: cytokeratins (cytokeratin 7, 8, 13, 18, and 19) and CA19–9.

MR protocol

The MR protocol consisted of morphological and functional imaging, including DCE-MRI and DWI sequences. Imaging was performed with a 1.5 T scanner (MAGNETOM Symphony, Siemens Healthcare, Erlangen, Germany) equipped with a phased-array body coil. Patients were placed in a supine, head-first position. A free-breathing axial single-shot echo-planar DWI pulse sequence was performed with tridirectional diffusion gradients with *b* values of 0, 50, 100, 150, 400, 800, and 1000 s/mm². With regards the DCE-MR

Table 2. MRI sequence parameters.

Sequence	Orientation	TR/TE/FA (ms/ms/deg.)	FOV (mm ²)	Acquisition matrix	Slice thickness/gap (mm)
HASTE T2-w	Axial	1500/90/180	380 × 380	320 × 320	5/0
FLASH T1-w In-out phase	Axial	160/4.87/70	285 × 380	192 × 256	5/0
FLASH T1-w out phase	Axial	178/2.3/80	325 × 400	416 × 412	3/0
DWI	Axial	7500/91/90	340 × 340	192 × 192	3/0
VIBE T1-w	Axial	4.89/2.38/10	325 × 400	320 × 260	3/0
TWIST T1-w Pre- and postcontrast-agent injection	Axial	3.01/1.09/25	300 × 300	256 × 256	2/0

AT, acquisition time; deg., degree; DWI, diffusion-weighted imaging; FA, flip angle; FLASH, fast low-angle shot; FOV, field of view; HASTE, half-Fourier acquisition single-shot turbo spin-echo; TE, echo time; TR, repetition time; VIBE, volumetric interpolated breath-hold examination; -w, weighted.

imaging, we obtained 1 sequence before and 120 sequences (without any delay) after intravenous injection of 2 ml/kg of a positive, gadolinium-based paramagnetic contrast medium (Gadobutrol Gd-DTPA, Bayer Pharma AG, Berlin, Germany). The contrast medium was injected using a Spectris Solaris® EP MR pump (MEDRAD Inc., Indianola, PA), with a flow rate of 2 ml/s, followed by a 10 ml saline flush at the same rate. DCE-MRI T1-weighted time-resolved angiography with stochastic trajectories (TWIST) three-dimensional (3D) axial images were acquired to improve temporal resolution (3 s). MRI sequence parameters were reported in Table 2.

MR image analysis

Two expert radiologists, in consensus, simultaneously avoiding encircling any distortion artifacts, manually drew regions of interest (ROIs). One radiologist with over 20 years of clinical experience, and one with 8 years of clinical experience in interpreting abdominal MR imaging studies drew ROIs on DCE images with virtual 'fat suppression' obtained, subtracting the pre-contrast from the postcontrast image and then verifying these on the DWI image at the highest *b* value. For patients with pancreatic cancer, the tumor was contoured slice by slice to obtain the neoplastic volume of interest and we also selected four regions of interest in the contours of the tumor, according to the National Comprehensive Cancer Network guidelines version 3.2017, for

pathologic analysis of margins,²⁸ to obtain the median value of peritumoral inflammatory tissue. For the pancreatic head cancer we drew ROIs inside the superior mesenteric margin (SMA margin) corresponding to the soft tissue directly adjacent to the proximal 3–4 cm of the superior mesenteric artery, and posterior margin corresponding to the tissue between the posterior caudad aspect of the pancreatic head that merges with the SMA margin. For distal lesions, we drew ROIs inside the proximal pancreatic margin corresponding to the pancreatic body along the plane of the section, and the anterior and posterior peri-pancreatic margin corresponding to the tissue between the tumor and adjacent soft tissue.^{1,28} For patients without pancreatic cancer, we selected four ROIs in the pancreas parenchyma (head, neck, body, and tail) to obtain the median value of pancreatic parenchyma tissue. Features have been computed pixel by pixel to obtain the median value of ROIs.

DCE-MRI features. For each voxel, eight time-intensity-curve shape descriptors were computed using an approach previously reported in:²⁹ maximum signal difference (MSD), the time to peak (TTP), the wash-in slope (WIS), the wash-out slope (WOS), the wash-in intercept (WII), the wash-out intercept (WOI), the WOS/WIS ratio, and the WOI/WII ratio.

DCE-MRI parameters were obtained using in-house prototype software developed in MATLAB R2007a (MathWorks Inc., Natick, MA, US).

DWI features. Per each voxel, six features were extracted from DWI data using the monoexponential model, the DKI model and the IVIM model;^{7,8,15,16,30–38}

DWI signal decay is most commonly analyzed using the monoexponential model:^{15,16}

$$ADC = \frac{\ln\left(\frac{S_0}{S_b}\right)}{b} \quad (1)$$

where S_b is the MRI signal intensity with diffusion weighting b , S_0 is the nondiffusion-weighted signal intensity.

For a voxel with a large vascular fraction, the MRI data decay can deviate from a monoexponential form, in particular showing a fast decay in the range of low b values generated by the IVIM effect.^{15,16,32} Thus, in addition to the monoexponential model, a biexponential model was used to estimate the IVIM-related parameters of pseudodiffusivity (D_p , also indicated by D^*), f_p and tissue pure diffusivity (D_t) using the VARIABLE PROjection approach.³⁸

$$\frac{S_0}{S_b} = f_p \exp(-b \cdot D_p) + (1 - f_p) \cdot \exp(-b \cdot D_t) \quad (2)$$

Moreover, DKI was included in the analysis to obtain the final fitted images [MD and mean of diffusional kurtosis (MK)].

Multi- b diffusion-weighted images were obtained fitting voxel by voxel, using the diffusion kurtosis signal decay Equation (3) by a two-variable linear least-squares algorithm as used in previous study.²⁰

$$S(b) = S_0 \exp(-b \cdot MD) + \frac{1}{6} b^2 \cdot D^2 \cdot MK \quad (3)$$

In this equation, D is a corrected D_t ; and K is the excess diffusion kurtosis coefficient. K describes the degree that molecular motion deviates from the perfect Gaussian distribution.

The difference between D and ADC is that D is a corrected form of ADC for use in non-Gaussian circumstances.

The parameters of conventional DWI (ADC), IVIM [f_p , D_t , pseudodiffusivity (D_p)] and DKI (MK and MD) were obtained from the multi- b DWI data with all measured b values using the prototype postprocessing software Body Diffusion Toolbox (Siemens Healthcare, Erlangen, Germany).

Statistical analysis

Continuous variables were presented as the median \pm standard deviation (SD). All parameters subdivided into the three groups (normal pancreatic parenchyma, peritumoral inflammatory tissue, pancreatic tumor) were compared with each other using the nonparametric Kruskal–Wallis test. The Kruskal–Wallis test was also performed to assess differences statistically significant of the extracted parameters between head and body/tail region of the pancreas.

Receiver operating characteristic (ROC) curves were calculated to characterize each parameter value for evaluating the capability to differentiate pancreatic tumors *versus* peritumoral inflammatory tissue or pancreatic parenchyma tissue. The optimal cut-off values (obtained according to the maximal Youden index = sensitivity + specificity – 1), the corresponding sensitivity, specificity, positive predictive value, negative predictive value, and accuracy were calculated. McNemar's test was used to verify statistically significant difference accuracy among parameters. Bonferroni correction was applied for multiple comparisons. A p value < 0.05 was considered statistically significant. The Statistics Toolbox of MATLAB R2007a (MathWorks Inc., Natick, MA, US) was used to perform statistical analysis.

Results

Table 3 reports the median value and SD value for pancreatic tumor, peritumoral inflammatory tissue and pancreatic parenchyma tissue.

There were statistically significant differences in median values among the three groups observing the Kruskal–Wallis test for MD, f_p , and D_p , while there were no significant differences among these groups for dynamic parameters (see also Figure 1). WIS showed no statically significant difference for median values in three groups (p value = 0.06): 3.75 ± 17.84 in pancreatic parenchyma tissue; 13.14 ± 20.17 in peritumoral

Table 3. Median and standard deviation (SD) value for each extracted MR parameter in three groups: normal pancreatic parenchyma, peritumoral inflammatory tissue, pancreatic tumor.

	MSD (AU)	TTP (AU)	WOS (AU)	WOI (AU)	WIS (AU)	WII (AU)	WOS ₋ (AU)	WOS ₊ (AU)	WII ₋ (AU)	WII ₊ (AU)	ADC (×10 ⁻⁶ mm ² /s)	MK (×10 ⁻³)	MD (×10 ⁻⁶ mm ² /s)	Fp (×10 ⁻¹ %)	Dt (×10 ⁻⁶ mm ² /s)	Dp (×10 ⁻⁵ mm ² /s)
Normal pancreatic parenchyma tissue	Median	36.25	-0.42	60.27	3.75	35.95	-0.03	1.04	1397.50	1193.85	2843.20	225.00	1263.00	135.60		
	SD	31.99	17.81	48.96	17.84	58.94	13.85	4.06	309.75	1393.73	728.35	90.42	357.21	57.30		
Peritumoral inflammatory tissue	Median	38.07	-1.65	61.68	13.14	35.72	-0.01	-0.56	1429.90	1237.40	3211.10	277.10	1119.50	172.30		
	SD	30.65	19.87	48.86	20.17	66.95	13.57	5.32	521.65	409.80	1966.28	154.64	525.72	87.07		
Pancreatic cancer	Median	42.70	-1.10	38.43	20.91	15.47	-0.01	-0.94	1196.50	1399.30	1849.50	144.20	1018.60	112.80		
	SD	27.60	52.06	84.78	25.49	97.71	3.31	10.40	281.18	384.69	603.95	81.53	328.62	56.62		
<i>p</i> value at Kruskal-Wallis test	0.71	0.97	0.99	0.10	0.57	0.15	0.82	0.21	0.17	0.33	0.00	0.00	0.75	0.02		

ADC, apparent diffusion coefficient; AU, Arbitrary unit; Dp, pseudodiffusivity; Dt, tissue pure diffusivity; fp, perfusion fraction; MD, mean diffusivity; MK, mean of diffusional kurtosis; MSD, maximum signal difference; SD, standard deviation; TTP, time to peak; WII, wash-in intercept; WIS, wash-in slope; WOS, wash-out slope; WOI, wash-out intercept.

inflammatory tissue; and 20.91 ± 25.49 in pancreatic tumor. MD had a median value of $2843.20 \pm 728.35 \times 10^{-3} \text{mm}^2/\text{s}$ in normal pancreatic parenchyma while had a median value of $3211.10 \pm 796.28 \times 10^{-3} \text{mm}^2/\text{s}$ for peritumoral inflammatory tissue and of $1849.50 \pm 603.95 \times 10^3 \text{mm}^2/\text{s}$ in pancreatic tumor. fp had a median value of $22.50 \pm 9.04\%$ in normal pancreatic parenchyma, while having a median value of $27.71 \pm 15.46\%$ for peritumoral inflammatory tissue, and $14.42 \pm 8.15\%$ in pancreatic tumor. Dp had a median value of $135.60 \pm 57.30 \times 10^{-5} \text{mm}^2/\text{s}$ in normal pancreatic parenchyma while had a median value of $172.30 \pm 87.07 \times 10^{-5} \text{mm}^2/\text{s}$ for peritumoral inflammatory tissue and of $112.80 \pm 56.6 \times 10^{-5} \text{mm}^2/\text{s}$ in pancreatic tumor.

No statistically significant differences were observed in median values of extracted parameters between head and body/tail region of the pancreas using the Kruskal–Wallis test (*p* value > 0.05).

Table 4 reports the diagnostic accuracy of MRI-extracted parameters in discriminating normal pancreatic parenchyma plus peritumoral inflammatory tissue *versus* pancreatic tumor. The bolded parameters having high accuracy and area under ROC curve (AUC) are WOI, WII, ADC, MD, fp, and Dp, showing an accuracy $\geq 65\%$ and $\text{AUC} > 0.6$. MD had the best results with an accuracy of 84% (*p* value < 0.05 using McNemar’s test) and $\text{AUC} = 0.85$.

Table 4 also reports the diagnostic accuracy of MR-extracted parameters in discriminating normal pancreatic parenchyma *versus* peritumoral inflammatory tissue or pancreatic tumor. The parameters having high accuracy and AUC are again emphasized in bold. WII and WOI/WII showed an accuracy $\geq 63\%$ and $\text{AUC} \geq 0.6$. There were no statistically significant differences (*p* value > 0.05 using McNemar’s test) between parameter accuracy, however DCE-MRI WII had the highest accuracy (68%) and $\text{AUC} (0.60)$.

Table 5 reports the diagnostic accuracy of MR-extracted parameters in discriminating normal pancreatic parenchyma *versus* pancreatic tumor and those with high accuracy and AUC are bolded. WII, MD, fp, and Dp showed an accuracy > 70% and $\text{AUC} > 0.6$. MD had the best accuracy of 78% (*p* value < 0.05 using McNemar’s test) and AUC of 0.82.

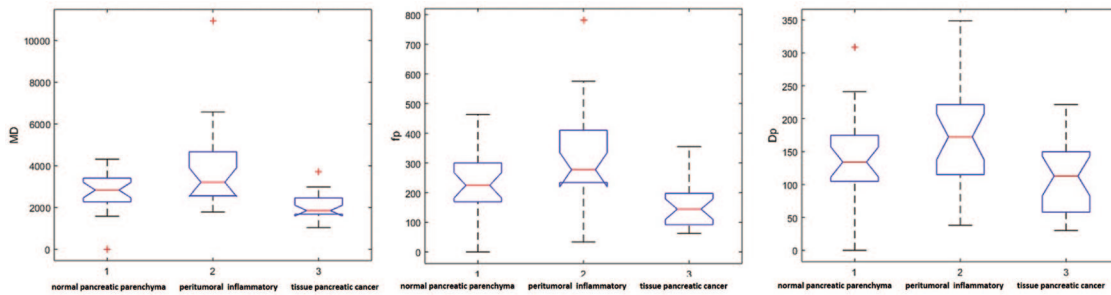

Figure 1. Boxplot of WIS, MD, fp and Dp parameters. Dp, pseudodiffusivity; fp, perfusion fraction; MD, mean diffusivity; WIS, wash-in slope.

Moreover, Table 5 reports the diagnostic accuracy of MR-extracted parameters in discrimination of normal pancreatic parenchyma *versus* peritumoral inflammatory tissue. There were no statistically significant differences between parameter accuracy (p value > 0.05 using McNemar's test); however, DCE-MRI WOI/WII had the best accuracy (67%) and AUC (0.67).

Finally, Table 5 reports the diagnostic accuracy of MR-extracted parameters in discriminating peritumoral inflammatory tissue *versus* pancreatic tumor. WII, MD, fp, and Dp showed an accuracy $\geq 72\%$ and AUC > 0.6 . MD had the best accuracy at 83% (p value < 0.05 at McNemar test) and AUC of 0.89.

Figures 2 and 3 show representative cases of pancreatic tumor with hyperintense signal on T2-weighted sequence, isohypointense signal during the portal phase of the contrast study, restricted diffusion on DWI at $b = 1000$ s/mm² and hypointense signal on the ADC map.

Discussion

DCE-MRI accuracy in the evaluation of pancreatic cancer remains unclear. In pancreatic adenocarcinoma, poorly represented microvascular components could be clarified by vessel functional impairment often observed in tumors, and by the presence of a prominent stromal matrix that embeds vessels. In addition, activated pancreatic stellate cells yield increasing fibrous stroma in tumor central areas, compressing blood vessels, leading to changes in vascularity and perfusion.^{39,40} Several studies evaluated the feasibility of DCE-MRI for the characterization of solid pancreatic diseases.^{39,40-9}

Kim and colleagues³⁹ evaluated 24 patients with pancreatic cancers; 8 with pancreatic neuroendocrine tumors (PNETs), 3 with chronic pancreatitis, and 10 with a normal pancreas. They showed that K_{trans} [transfer constant by extravascular extracellular space (EES) to plasma], kep (transfer constant by plasma *versus* EES), and $iAUC$ (initial AUC) values in patients with pancreatic cancer were significantly lower than in patients with a normal pancreas. In addition, kep values of PNETs and normal pancreas and K_{trans} , kep , and $iAUC$ values of pancreatic cancers and PNETs differed significantly. Bali and colleagues⁴⁰ evaluated 28 patients with surgically resectable pancreatic lesions. They showed that K_{trans} values were significantly lower in primary malignant tumors compared with benign lesions and nontumoral pancreatic tissue; plasma volume fraction was significantly higher in primary malignant tumors compared with nontumoral pancreatic tissue. Sensitivity and specificity for fibrosis detection were 65% and 83%, and 76% and 83% for the K_{trans} one-compartment two-compartment models, respectively.

We evaluated semiquantitative descriptors of the contrast-agent time course such as MSD, TTP, WIS, WOS, WII, WOI, the WOS/WIS ratio, and the WOI/WII ratio. Our findings showed that there were no differences among three groups for dynamic parameters except a statistically nonsignificant difference for WIS comparable with K_{trans} .³⁰

Diffusion parameters can be assessed by DWI.³⁸ The IVIM approach allows separating blood volume fraction (perfusion) by diffusion and microstructural information.^{35,36} Several studies reported that IVIM is a promising tool in

Table 4. Diagnostic accuracy of MRI-extracted parameters.

	AUC	SEN	SPEC	PPV	NPV	Accuracy	Cut off
Discriminating normal pancreatic parenchyma plus peritumoral inflammatory tissue <i>versus</i> pancreatic tumor							
MSD	0.45	0.09	1.00	1.00	0.36	0.40	95.51
TTP	0.53	0.62	0.52	0.72	0.41	0.59	25.01
WOS	0.51	0.78	0.35	0.70	0.44	0.63	-5.88
WOI	0.67	0.67	0.65	0.79	0.50	0.66	48.83
WIS	0.35	1.00	0.04	0.67	1.00	0.68	-44.80
WII	0.65	0.53	0.91	0.92	0.50	0.66	33.47
WOS/WIS	0.50	0.33	0.74	0.71	0.36	0.47	0.08
WOI/WII	0.53	0.64	0.52	0.73	0.43	0.60	-0.92
ADC	0.63	0.58	0.78	0.84	0.49	0.65	1330.97
MK	0.40	0.76	0.30	0.68	0.39	0.60	996.76
MD	0.85	0.91	0.70	0.85	0.80	0.84	2168.31
fp	0.83	0.80	0.78	0.88	0.67	0.79	199.85
Dt	0.57	0.44	0.78	0.80	0.42	0.56	1253.63
Dp	0.70	0.93	0.39	0.75	0.75	0.75	68.92
Discriminating normal pancreatic parenchyma <i>versus</i> peritumoral inflammatory tissue or pancreatic tumor							
MSD	0.50	0.09	1.00	1.00	0.70	0.71	104.04
TTP	0.52	0.50	0.70	0.44	0.74	0.63	38.01
WOS	0.50	0.64	0.50	0.38	0.74	0.54	-1.57
WOI	0.60	0.86	0.37	0.40	0.85	0.53	33.56
WIS	0.43	0.82	0.28	0.35	0.76	0.46	-5.19
WII	0.60	0.50	0.76	0.50	0.76	0.68	36.70
WOS/WIS	0.45	0.36	0.80	0.47	0.73	0.66	0.28
WOI/WII	0.63	0.73	0.59	0.46	0.82	0.63	0.17
ADC	0.52	0.55	0.61	0.40	0.74	0.59	1331.67
MK	0.47	0.82	0.30	0.36	0.78	0.47	996.76
MD	0.58	0.86	0.41	0.41	0.86	0.56	2214.80
fp	0.55	0.82	0.39	0.39	0.82	0.53	167.83
Dt	0.57	0.59	0.63	0.43	0.76	0.62	1147.04
Dp	0.53	1.00	0.26	0.39	1.00	0.50	68.92

Diagnostic accuracy of MRI-extracted parameters in discriminating normal pancreatic parenchyma plus peritumoral inflammatory tissue *versus* pancreatic tumor, and in discrimination of normal pancreatic parenchyma *versus* peritumoral inflammatory tissue or pancreatic tumor. Parameters having high accuracy and AUC are in bold type.

ACC, accuracy; AUC, area under curve; Dp, pseudodiffusivity; Dt, tissue pure diffusivity; fp, perfusion fraction; MD, mean diffusivity; MK, mean of diffusional kurtosis; MRI, magnetic resonance imaging; MSD, maximum signal difference; NPV, negative predictive value; PPV, positive predictive value; SEN, sensitivity; SPEC, specificity; TTP, time to peak; WII, wash-in intercept; WIS, wash-in slope; WOS, wash-out slope; WOI, wash-out intercept.

Table 5. Diagnostic accuracy of MRI-extracted parameters.

	To discriminate normal pancreatic parenchyma versus pancreatic tumor						
	AUC	SEN	SPEC	PPV	NPV	Accuracy	Cut off
MSD	0.47	0.14	0.96	0.75	0.54	0.56	92.21
TTP	0.54	0.59	0.61	0.59	0.61	0.60	31.02
WOS	0.51	0.64	0.48	0.54	0.58	0.56	-1.54
WOI	0.68	0.86	0.48	0.61	0.79	0.67	30.87
WIS	0.36	1.00	0.04	0.50	1.00	0.51	-44.80
WII	0.67	0.55	0.91	0.86	0.68	0.73	33.49
WOS/WIS	0.47	0.36	0.78	0.62	0.56	0.58	0.17
WOI/WII	0.59	0.77	0.52	0.61	0.71	0.64	-0.92
ADC	0.61	0.55	0.78	0.71	0.64	0.67	1330.99
MK	0.42	0.82	0.30	0.53	0.64	0.56	997.00
MD	0.82	0.86	0.70	0.73	0.84	0.78	2168.48
fp	0.79	0.82	0.70	0.72	0.80	0.76	167.81
Dt	0.59	0.55	0.74	0.67	0.63	0.64	1197.58
Dp	0.67	1.00	0.39	0.61	1.00	0.69	68.91
Discriminating normal pancreatic parenchyma versus peritumoral inflammatory tissue							
MSD	0.53	0.73	0.43	0.55	0.63	0.58	30.24
TTP	0.51	0.50	0.70	0.61	0.59	0.60	38.01
WOS	0.50	0.64	0.52	0.56	0.60	0.58	-1.63
WOI	0.53	0.27	0.91	0.75	0.57	0.60	105.40
WIS	0.50	0.82	0.35	0.55	0.67	0.58	-5.20
WII	0.52	0.73	0.43	0.55	0.63	0.58	8.50
WOS/WIS	0.44	0.36	0.83	0.67	0.58	0.60	0.28
WOI/WII	0.67	0.73	0.61	0.64	0.70	0.67	0.18
ADC	0.43	0.73	0.35	0.52	0.57	0.53	1139.20
MK	0.53	1.00	0.13	0.52	1.00	0.56	600.80
MD	0.35	1.00	0.00	0.49	-	0.49	1479.50
fp	0.30	1.00	0.04	0.50	1.00	0.51	33.76
Dt	0.54	0.59	0.61	0.59	0.61	0.60	1147.04
Dp	0.39	1.00	0.13	0.52	1.00	0.56	67.22

(Continued)

Table 5. (Continued)

	To discriminate normal pancreatic parenchyma versus pancreatic tumor						
	AUC	SEN	SPEC	PPV	NPV	Accuracy	Cut off
Discriminating peritumoral inflammatory tissue versus pancreatic tumor							
MSD	0.43	0.09	1.00	1.00	0.52	0.54	95.53
TTP	0.52	0.61	0.52	0.56	0.57	0.57	25.00
WOS	0.51	0.83	0.35	0.56	0.67	0.59	-5.88
WOI	0.66	0.70	0.65	0.67	0.68	0.67	48.84
WIS	0.34	1.00	0.04	0.51	1.00	0.52	-44.80
WII	0.63	0.52	0.91	0.86	0.66	0.72	33.47
WOS/WIS	0.53	0.91	0.22	0.54	0.71	0.57	-1.74
WOI/WII	0.47	1.00	0.09	0.52	1.00	0.54	-30.07
ADC	0.66	0.61	0.78	0.74	0.67	0.70	1330.97
MK	0.38	1.00	0.00	0.50	-	0.50	367.20
MD	0.89	0.96	0.70	0.76	0.94	0.83	2168.31
fp	0.86	0.91	0.78	0.81	0.90	0.85	199.85
Dt	0.54	0.39	0.78	0.64	0.56	0.59	1253.63
Dp	0.74	0.61	0.83	0.78	0.68	0.72	154.83
Diagnostic accuracy of MRI-extracted parameters in discriminating normal pancreatic parenchyma versus pancreatic tumor, of normal pancreatic parenchyma versus peritumoral inflammatory tissue, and of peritumoral inflammatory tissue versus pancreatic tumor. Parameters having high accuracy and AUC are in bold type. ACC, accuracy; AUC, area under curve; Dp, pseudodiffusivity; Dt, tissue pure diffusivity; fp, perfusion fraction; MD, mean diffusivity; MK, mean of diffusional kurtosis; MRI, magnetic resonance imaging; MSD, maximum signal difference; NPV, negative predictive value; PPV, positive predictive value; SEN, sensitivity; SPEC, specificity; TTP, time to peak; WII, wash-in intercept; WIS, wash-in slope; WOS, wash-out slope; WOI, wash-out intercept.							

pancreatic cancer.^{20,41,42} Kang and colleagues⁴¹ evaluated the diagnostic performance of ADC- and IVIM-derived parameters to distinguish pancreatic tumors, chronic pancreatitis, and normal pancreas and to characterize intraductal papillary mucinous neoplasms (IPMNs). They reported that incoherent microcirculation (Dfast) and fp values of PDACs were significantly lower than those of normal pancreas, chronic pancreatitis, and NETs. In differentiating PDACs from NETs, fp and Dfast showed a significant difference. Malignant IPMNs had significantly lower ADC and slow component of diffusion values, while benign IPMNs had significantly higher Dfast and fp values. In ROC analysis, fp showed the highest ROC AUC in distinguishing malignant from benign IPMNs.⁴¹ They concluded that perfusion

might be a more important factor than diffusion in discriminating PDAC from normal pancreas, chronic prostatitis and NETs. In addition, fp showed the highest AUC by ROC analysis in differentiating malignant from benign IPMNs among ADC- and IVIM-derived parameters.⁴¹ Klau and colleagues⁴² investigated the correlation between IVIM-derived parameters and histologically determined microvasculature in PDACs and PNETs. They showed that blood volume fraction fp was significantly lower in PDACs compared with PNETs, and that the Dt was significantly higher in PDAC.⁴²

In our study, we evaluated ADC and the IVIM-related parameters (Dp, fp and Dt), so the kurtosis coefficient that is linked to the deviation of

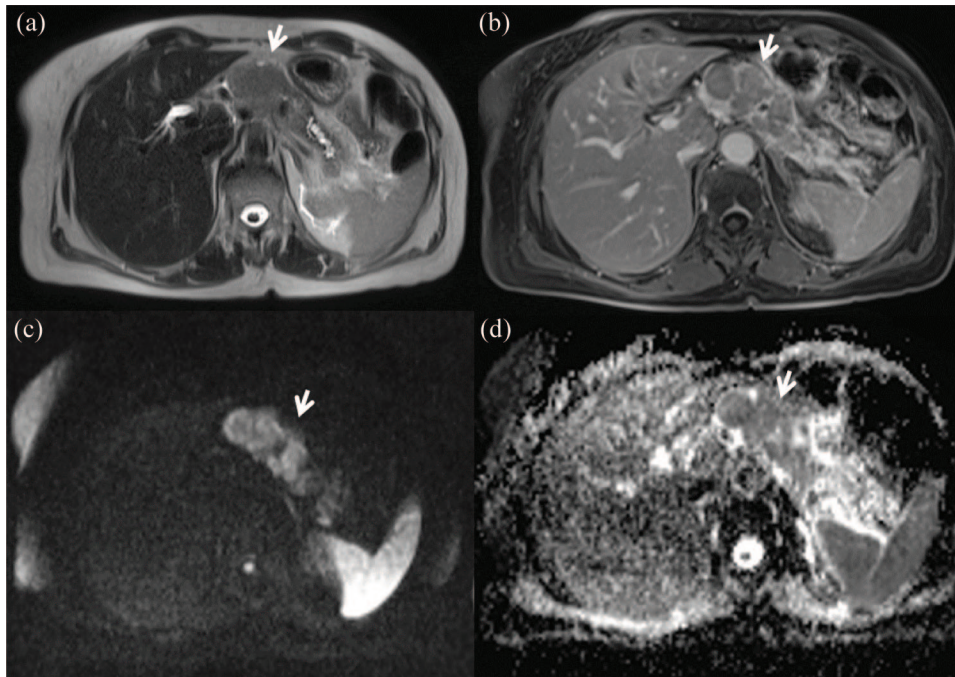

Figure 2. Female, 43 years, body pancreatic adenocarcinoma.

The lesion shows hyperintense signal in T2-w sequence: (a) HASTE T2-w in axial plane with isohypointense signal during portal phase of contrast study; (b) VIBE FS in axial plane. In DWI (c) $b = 1000 \text{ s/mm}^2$; the lesion shows restricted diffusion with hypointense signal on the ADC map (d).

ADC, apparent diffusion coefficient; DWI, diffusion-weighted imaging; HASTE, half-Fourier acquisition single-shot turbo spin-echo; T2-w, T2 weighted; VIBE FS, volumetric interpolated breath-hold examination fat saturated.

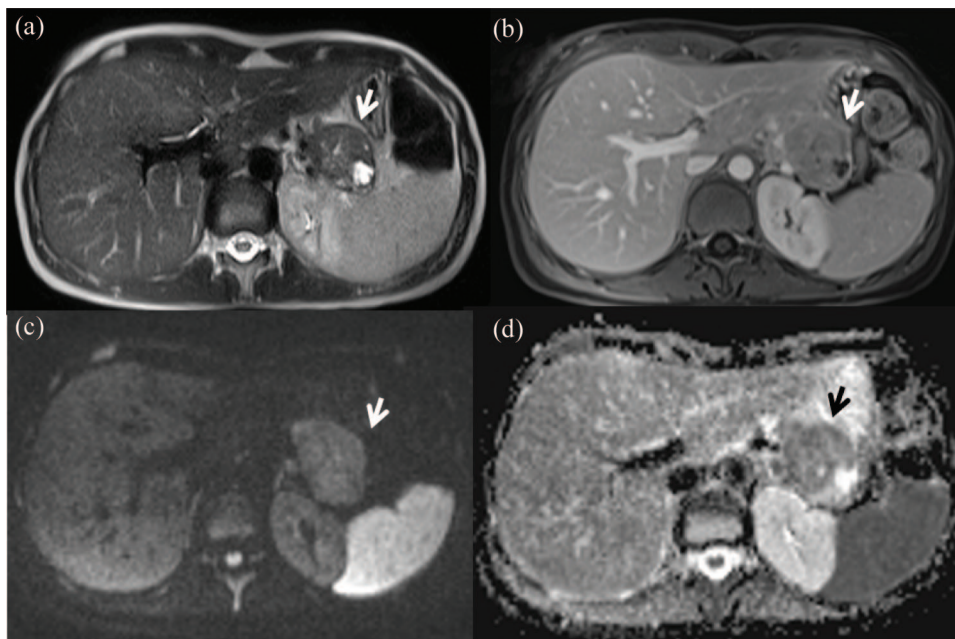

Figure 3. Female, 45 years, tail pancreatic adenocarcinoma.

The lesion shows hyperintense signal in T2-w sequence (a) HASTE T2-w in axial plane with isohypointense signal during portal phase of contrast study; (b) VIBE FS in axial plane. In DWI (c) $b = 1000 \text{ s/mm}^2$; the lesion shows restricted diffusion with hypointense signal on the ADC map (d).

ADC, apparent diffusion coefficient; DWI, diffusion-weighted imaging; HASTE, half-Fourier acquisition single-shot turbo spin-echo; T2-w, T2 weighted; VIBE FS, volumetric interpolated breath-hold examination fat saturated.

tissue diffusion from a Gaussian model, and the Dt with the correction of non-Gaussian bias by DKI. Recently, DKI was used to assess therapy response in different kinds of tumors.^{43–45} According to our results, there was a statistically significant difference in median values among the three groups observed by Kruskal–Wallis test for MD, fp and Dp . In our study, the perfusion-related factors of PDAC, fp and Dp , and MD of DKI, differed from those seen in patients with normal pancreatic parenchyma and in peritumoral tissue, and showed better diagnostic performance than did ADC. Although the differential diagnosis of PDAC and normal pancreatic parenchyma is usually considered straightforward, overlap in imaging features can make this differentiation difficult. Therefore, the significantly different perfusion-related factors of PDAC and normal pancreatic parenchyma might be helpful for determining the most accurate diagnosis. Increased fp and MD in peritumoral inflammation seem to suggest that DWI-derived parameters fit in the anticipated physiologic phenomena. Our results support the hypothesis that the kurtosis effect could have a better performance in differentiating pancreatic tumors, peritumoral inflammatory tissue, and normal pancreatic parenchyma, although our data were acquired with a maximum b value of 1000 s/mm². In general, in brain applications, very high b values are recommended for the assessment of a non-Gaussian kurtosis effect;^{1,20} while in abdominal applications, for the lower signal-to-noise ratio and lower T2-relaxation times, very high b values are not usually applied. Recently, various authors have shown that kurtosis effects could be detectable in abdominal and whole-body applications also using, as maximum, b values of 800 s/mm² or less at 3T.^{1,7,24,27} We applied multiple b values with a maximum of 1000 s/mm² that, coupled with the use of a parallel imaging factor, resulted in images with acceptable signal-to-noise ratio (SNR) at 1.5T.

Some limits in our study must be highlighted. First, the retrospective nature of this study. A larger number of patients will be needed to confirm our results. We believe further studies with a larger study population are warranted for its validation. Second, we did not assess the interobserver variability regarding the drawing of ROIs. However, we used median values both for DCE-MRI and for DWI-derived parameters. Third, we used only 4 b values < 200 s/mm² to estimate IVIM diffusion parameters, which could be seen

as a weakness; however, we used a robust algorithm, the VARIABLE PROjection approach, superior to the conventional Levenberg–Marquardt algorithm for curve fitting and diffusion parameters estimation of intravoxel incoherent motion method.

Conclusion

IVIM and DKI-derived parameters could be helpful in the discrimination of normal pancreatic parenchyma tissue, perilesional inflammation, and pancreatic tumor. Overall, MD of DKI is the parameter that allows the best classification among normal pancreatic parenchyma tissue, perilesional inflammation, and pancreatic tumor.

Funding

The authors received no financial support for the research, authorship, and/or publication of this article.

Conflict of interest statement

Robert Grimm is an employee of Siemens Healthcare.

ORCID iD

Roberta Fusco  <https://orcid.org/0000-0002-0469-9969>

References

1. Siegel RL, Miller KD and Jemal A. Cancer statistics, 2017. *CA Cancer J Clin* 2017; 67: 7–30.
2. Granata V, Fusco R, Catalano O, *et al.* Multidetector computer tomography in the pancreatic adenocarcinoma assessment: an update. *Infect Agent Cancer* 2016; 11: 57.
3. Brennan DD, Zamboni GA, Raptopoulos VD, *et al.* Comprehensive preoperative assessment of pancreatic adenocarcinoma with 64-section volumetric CT. *Radiographics* 2007; 27: 1653–1666.
4. Fukukura Y, Shindo T, Hakamada H, *et al.* Diffusion-weighted MR imaging of the pancreas: optimizing b-value for visualization of pancreatic adenocarcinoma. *Eur Radiol* 2016; 26: 3419–3427.
5. Baek JH, Lee JM, Kim SH, *et al.* Small (<3cm) solid pseudopapillary tumors of the pancreas at multiphasic multidetector CT. *Radiology* 2010; 257: 97–106.

6. Casneuf VF, Delrue L, Van Damme N, *et al.* Noninvasive monitoring of therapy-induced microvascular changes in a pancreatic cancer model using dynamic contrast-enhanced magnetic resonance imaging with P846, a new low-diffusible gadolinium-based contrast agent. *Radiat Res* 2011; 175: 10–20.
7. Kartalis N, Lindholm TL, Aspelin P, *et al.* Diffusion-weighted magnetic resonance imaging of pancreas tumors. *Eur Radiol* 2009; 19: 1981–1990.
8. Inan N, Arslan A, Akansel G, *et al.* Diffusion-weighted imaging in the differential diagnosis of cystic lesions of the pancreas. *AJR Am J Roentgenol* 2008; 191: 1115–1121.
9. Choi SY, Kim SH, Kang TW, *et al.* Differentiating mass-forming autoimmune pancreatitis from pancreatic ductal adenocarcinoma on the basis of contrast-enhanced MRI and DWI findings. *AJR Am J Roentgenol* 2016; 206: 291–300.
10. Wang Y, Miller FH, Chen ZE, *et al.* Diffusion-weighted MR imaging of solid and cystic lesions of the pancreas. *RadioGraphics* 2011; 31: E47–E64.
11. Lee SS, Byun JH, Park BJ, *et al.* Quantitative analysis of diffusion-weighted magnetic resonance imaging of the pancreas: usefulness in characterizing solid pancreatic masses. *J Magn Reson Imaging* 2008; 28: 928–936.
12. Ma C, Guo X, Liu L, *et al.* Effect of region of interest size on ADC measurements in pancreatic adenocarcinoma. *Cancer Imaging* 2017; 17: 13.
13. Muraoka N, Uematsu H, Kimura H, *et al.* Apparent diffusion coefficient in pancreatic cancer: characterization and histopathological correlations. *J Magn Reson Imaging* 2008; 27: 1302–1308.
14. Ma C, Liu L, Li J, *et al.* Apparent diffusion coefficient (ADC) measurements in pancreatic adenocarcinoma: a preliminary study of the effect of region of interest on ADC values and interobserver variability. *J Magn Reson Imaging* 2016; 43: 407–413.
15. Le Bihan D, Breton E, Lallemand D, *et al.* Separation of diffusion and perfusion in intravoxel incoherent motion MR imaging. *Radiology* 1988; 168: 497–505.
16. Le Bihan D, Breton E, Lallemand D, *et al.* MR imaging of intravoxel incoherent motions: application to diffusion and perfusion in neurologic disorders. *Radiology* 1986; 161: 401–407.
17. Koh DM, Collins DJ and Orton MR. Intravoxel incoherent motion in body diffusion-weighted MRI: reality and challenges. *AJR Am J Roentgenol* 2011; 196: 1351–1361.
18. Lemke A, Laun FB, Klauss M, *et al.* Differentiation of pancreas carcinoma from healthy pancreatic tissue using multiple b-values: comparison of apparent diffusion coefficient and intravoxel incoherent motion derived parameters. *Invest Radiol* 2009; 44: 769–775.
19. Klauss M, Lemke A, Grünberg K, *et al.* Intravoxel incoherent motion MRI for the differentiation between mass forming chronic pancreatitis and pancreatic carcinoma. *Invest Radiol* 2011; 46: 57–63.
20. Jensen JH and Helpert JA. MRI quantification of non-Gaussian water diffusion by kurtosis analysis. *NMR Biomed* 2010; 23: 698–710.
21. Sun K, Chen X, Chai W, *et al.* Breast cancer: diffusion kurtosis MR imaging—diagnostic accuracy and correlation with clinical-pathologic factors. *Radiology* 2015; 277: 46–55.
22. Suo S, Chen X, Wu L, *et al.* Non-Gaussian water diffusion kurtosis imaging of prostate cancer. *Magn Reson Imaging* 2014; 32: 421–427.
23. Nogueira L, Brandão S, Matos E, *et al.* Application of the diffusion kurtosis model for the study of breast lesions. *Eur Radiol* 2014; 24: 1197–1203.
24. Rosenkrantz AB, Sigmund EE, Winnick A, *et al.* Assessment of hepatocellular carcinoma using apparent diffusion coefficient and diffusion kurtosis indices: preliminary experience in fresh liver explants. *Magn Reson Imaging* 2012; 30: 1534–1540.
25. Van Cauter S, Veraart J, Sijbers J, *et al.* Gliomas: diffusion kurtosis MR imaging in grading. *Radiology* 2012; 263: 492–501.
26. Raab P, Hattingen E, Franz K, *et al.* Cerebral gliomas: diffusional kurtosis imaging analysis of microstructural differences. *Radiology* 2010; 254: 876–881.
27. Rosenkrantz AB, Sigmund EE, Johnson G, *et al.* Prostate cancer: feasibility and preliminary experience of a diffusional kurtosis model for detection and assessment of aggressiveness of peripheral zone cancer. *Radiology* 2012; 264: 126–135.
28. National Comprehensive Cancer Network Clinical Practice Guidelines in Oncology on Pancreatic Cancer. Version 3., <http://www.nccn.org>. (2017)

29. Fusco R, Petrillo A, Petrillo M, *et al.* Use of tracer kinetic models for selection of semi-quantitative features for DCE-MRI data classification. *Appl Magn Reson* 2013; 44: 1311–1324.
30. Luciani A, Vignaud A, Cavet M, *et al.* Liver cirrhosis: intravoxel incoherent motion MR imaging—pilot study. *Radiology* 2008; 249: 891–899.
31. Wirestam R, Borg M, Brockstedt S, *et al.* Perfusion-related parameters in intravoxel incoherent motion MR imaging compared with CBV and CBF measured by dynamic susceptibility contrast MR technique. *Acta Radiol* 2001; 42: 123–128.
32. Moteki T and Horikoshi H. Evaluation of hepatic lesions and hepatic parenchyma using diffusion-weighted echo-planar MR with three values of gradient b-factor. *J Magn Reson Imaging* 2006; 24: 637–645.
33. Callot V, Bennett E, Decking UKM, *et al.* In vivo study of microcirculation in canine myocardium using the IVIM method. *Magn Reson Med* 2003; 50: 531–540.
34. Yao L and Sinha U. Imaging the microcirculatory proton fraction of muscle with diffusion-weighted echo-planar imaging. *Acad Radiol* 2000; 7: 27–32.
35. Granata V, Fusco R, Catalano O, *et al.* Intravoxel incoherent motion (IVIM) in diffusion-weighted imaging (DWI) for hepatocellular carcinoma: correlation with histologic grade. *Oncotarget* 2016; 7: 79357–79364.
36. Fusco R, Sansone M and Petrillo A. A comparison of fitting algorithms for diffusion-weighted MRI data analysis using an intravoxel incoherent motion model. *MAGMA* 2017; 30: 113–120.
37. Granata V, Fusco R, Catalano O, *et al.* Early assessment of colorectal cancer patients with liver metastases treated with antiangiogenic drugs: the role of intravoxel incoherent motion in diffusion-weighted imaging. *PLoS One* 2015; 10: e0142876.
38. Fusco R, Sansone M and Petrillo A. The use of the Levenberg–Marquardt and variable projection curve-fitting algorithm in intravoxel incoherent motion method for DW-MRI data analysis. *Appl Magn Reson* 2015; 46: 551–558.
39. Kim JH, Lee JM, Park JH, *et al.* Solid pancreatic lesions: characterization by using timing bolus dynamic contrast-enhanced MR imaging assessment—a preliminary study. *Radiology* 2013; 266: 185–196.
40. Bali MA, Metens T, Denolin V, *et al.* Tumoral and nontumoral pancreas: correlation between quantitative dynamic contrast-enhanced MR imaging and histopathologic parameters. *Radiology* 2011; 261: 456–466.
41. Kang KM, Lee JM, Yoon JH, *et al.* Intravoxel incoherent motion diffusion weighted MR imaging for characterization of focal pancreatic lesions. *Radiology* 2014; 270: 444–453.
42. Klau M, Mayer P, Bergmann F, *et al.* Correlation of histological vessel characteristics and diffusion-weighted imaging intravoxel incoherent motion-derived parameters in pancreatic ductal adenocarcinomas and pancreatic neuroendocrine tumors. *Invest Radiol* 2015; 50: 792–797.
43. Chen Y, Ren W and Zheng D. Diffusion kurtosis imaging predicts neoadjuvant chemotherapy responses within 4 days in advanced nasopharyngeal carcinoma patients. *J Magn Reson Imaging* 2015; 42: 1354–1361.
44. Yu J, Xu Q, Song JC, *et al.* The value of diffusion kurtosis magnetic resonance imaging for assessing treatment response of neoadjuvant chemoradiotherapy in locally advanced rectal cancer. *Eur Radiol* 2017; 27: 1848–1857.
45. Goshima S, Kanematsu M, Noda Y, *et al.* Diffusion kurtosis imaging to assess response to treatment in hypervascular hepatocellular carcinoma. *AJR Am J Roentgenol* 2015; 204: W543–W549.