RESEARCH

Open Access

Anakinra in pediatric acute fulminant myocarditis



Louise Maunier¹, Ramy Charbel¹, Virginie Lambert^{2,3} and Pierre Tissières^{1,4*}¹ on behalf of the CLOVIS study group

Abstract

Background: Acute fulminant myocarditis in children is associated with elevated mortality and morbidity with few advances in its medical management. Here we report a preliminary experience of children treated with IL-1 receptor antagonist associated with rapid myocardial function recovery.

Methods: A retrospective case series of children admitted in the Pediatric Intensive Care Unit of the Bicêtre Hospital (AP–HP Paris Saclay University) between April 2020 and January 2022 with acute myocarditis. Children were treated with subcutaneous anakinra (an IL-1 receptor antagonist). Patients characteristics, and outcome are reported.

Results: Of 10 children admitted with acute fulminant myocarditis, eight were treated with sub-cutaneous anakinra. Seven children had SARS-CoV-2 post-infective myocarditis associated with multisystem inflammatory syndrome in children (MIS-C) and one child Parvovirus B19 myocarditis. In all patients a rapid (< 24 h) improvement in myocardial function was observed with concomitant decrease in myocardial enzymes. All patients survived with full myocardial recovery.

Conclusions: In this pilot study, use of IL-1 receptor antagonist in the initial treatment of acute fulminant myocarditis in children seems to be associated with rapid stabilization and recovery.

Keywords: Myocarditis, Children, COVID-19, B19 parvovirus, PIMS–TS, MIS-C, Anakinra, IL-1 receptor antagonist

Introduction

Acute fulminant myocarditis is among the most severe condition in critically ill children for which supportive therapy remain the mainstay. However, aetiologytargeted treatment of myocarditis are missing and may prove to radically improve short and long-term prognosis [1]. Myocarditis has been defined as an inflammatory disease of the myocardium, established with histological, immunological criteria, with or without cardiac failure [2]. In children, myocarditis diagnosis is based on clinical

¹ Pediatric Intensive Care and Neonatal Medicine, AP-HP Paris Saclay University, Bicetre Hospital, 78, Rue du Général Leclerc, 94275 Le Kremlin-Bicêtre France

⁵ FHU Sepsis Inserm/AP-HP/Paris Saclay University, Le Kremlin-Bicetre, France

Full list of author information is available at the end of the article

presentation, biological markers (including Troponin T (TnT), NT-pro BNP), cardiac magnetic resonance imaging (MRI), and myocardial biopsy [1]. Myocarditis aetiologies are multiple, but post-infective mechanisms are well-identified as central trigger of the disease. Since the global pandemic of SARS-CoV-2 infection, post-infective myocarditis as part of the multi-inflammatory syndrome in children (MIS-C) was largely described in children and raised the possibility of immunomodulatory therapies with immunoglobulins (IVIg) and steroids [3, 4]. Carter et al., in severe MIS-C with myocarditis, observed high serum concentrations of IL-1 β , suggesting a potential role of IL-1 pathways in its pathogenesis [5]. In adults with acute myocarditis, activation of the inflammasome through the production of pro-inflammatory mediators such IL-1 β , IL-18 is widely recognized [6]. The benefic effect of an IL-1 receptor antagonist in the treatment



© The Author(s) 2022. **Open Access** This article is licensed under a Creative Commons Attribution 4.0 International License, which permits use, sharing, adaptation, distribution and reproduction in any medium or format, as long as you give appropriate credit to the original author(s) and the source, provide a link to the Creative Commons licence, and indicate if changes were made. The images or other third party material in this article are included in the article's Creative Commons licence, unless indicated otherwise in a credit line to the material. If material is not included in the article's Creative Commons licence and your intended use is not permitted by statutory regulation or exceeds the permitted use, you will need to obtain permission directly from the copyright holder. To view a copy of this licence, visit http://creativecommons.org/licenses/by/4.0/.

^{*}Correspondence: pierre.tissieres@aphp.fr

of acute myocarditis has been recently suggested [7, 8]. Anakinra, a recombinant human IL-1 receptor antagonist, neutralizes the biological activity of interleukin-1 alpha and beta (IL-1ß) by competitive inhibition of IL-1 binding to its type I receptor (IL-1RI). Thus we report our experience of eight children with acute fulminant myocarditis who received anakinra.

Case series

Between April 2020 and January 2022, eight children with acute fulminant myocarditis were admitted to the Paediatric Intensive Care Unit (PICU) of the Bicêtre Hospital and were treated with sub-cutaneous Anakinra. Acute fulminant myocarditis was diagnosed using conventional criteria used in children: acute myocardial dysfunction identified by echocardiography in a previously healthy child without known cardiopathy associated with increased troponin and confirmed by cardiac MRI using revised Lake Louis criterion for diagnosis of myocarditis. Endomyocardial biopsy were not performed. During the same period, two additional children with acute fulminant myocarditis (Covid-19, Mediterranean fever) did not received anakinra. Patients characteristics are described in Table 1. The mean age was 7 years, ranging from 13 months to 14 years. Four of eight children were in cardiogenic shock and needed vasopressor drugs for a median of 1,5 days (1–4 days), one required central extracorporeal membrane oxygenation (ECMO). All but one patient had a Left Ventricular Ejection Fraction (LVEF) of less than 50% at admission in the PICU. The one patient who didn't have left ventricular (LV) dysfunction was a 1-year-old boy with surgically corrected Tetralogy of Fallot with positive cardiac enzymes (TnT and NT-pro BNP) in the course of an active COVID-19 infection (positive SARS-CoV-2 PCR) associated with hematologically diagnosed macrophage activation syndrome. Two of the six children had ventricular arrhythmia, one evolving toward malignant ventricular fibrillation. Seven patients had post-infective myocarditis, six secondary to SARS-CoV-2 (positive IgG and negative PCR) and one following B19 parvovirus (positive IgG, negative IgM, negative PCR) infection. All six patients with MIS-C experienced a rapid (within 24 h following Anakinra first injection) LVEF improvement, decreased of TnT (Fig. 1) concomitantly to a decrease of blood C-reactive protein (Additional file 1: Figure S1).

The 1-year-old boy with B19 parvovirus acute fulminant myocarditis demonstrated cardiogenic shock and malignant refractory ventricular fibrillation requiring central ECMO. Anakinra was administered on day 0 of ECMO and continued for 4 days in total. ECMO was successfully weaned after 10 days. 2 weeks following the initiation of anakinra, repeat transthoracic echocardiogram (TTE) demonstrated marked improvement in LVEF, from 13 to 55%, with a decrease in left end-diastolic ventricular diameter from 39.9 mm (Z-score 6.47) to 33 mm (Z-score 2.71). A cardiac MRI was performed 27 days following anakinra treatment and showed only a discrete basal and mid-lateral linear subepicardial enhancement. Four of the eight patients (3 MIS-C, 1 B19 parvovirus) had 5 months follow-up. All had normal LVEF and left ventricle longitudinal strain. No treated patients showed any recognized adverse events related to anakinra therapy.

Discussion

Hereby, we report the use of anakinra in eight patients with acute fulminant myocarditis and its benefit on LV function recovery. The possible outcomes of myocarditis in children are sudden death, arrhythmias, myocardial infarcts and heart failure with dilated cardiomyopathy phenotype [1]. An analysis of the Pediatric Cardiomyopathy Registry (PCMR), including 369 children with myocarditis, found that 3 years after presentation approximately 7% of patients had died, 18% had undergone heart transplantation and 53% had normal left ventricular structure and systolic function [10]. In the current case series none of the patient died or were transplanted. All of them had achieved echocardiographic normalization and only two of six children had arrhythmia. Profibrotic cytokines including interleukin IL-1 β play an essential role in tissue remodeling by stimulating fibroblast proliferation resulting in greater collagen synthesis and fibrosis [11]. In adults with acute myocarditis, formation of the inflammasome is a well-recognized pathogenic mechanism. Inflammasomes are a group of protein complexes which recognize a diverse set of inflammation-inducing stimuli, including Pathogen- and Damage-Associated Molecular Patterns, and control the production of several proinflammatory cytokines, such as IL-1 β [6]. The use of early IL-1 receptor antagonist in patients identified with an inflammatory cardiomyopathy might further reduce progression to chronic dilated cardiomyopathy. In our series, all patient had high C-reactive protein suggestive of significant systemic inflammatory process. A randomized study in adults is currently underway comparing anakinra versus placebo for the treatment of acute myocarditis (ARAMIS, ClinicalTrials.gov Identifier: NCT03018834). Anakinra is a recognized therapy targeting the inflammasome in various systemic inflammatory disease, such as rheumatoid arthritis and juvenile polyarthritis [9]. In children, it is a therapy under investigation for Kawasaki disease that shows many clinical similarities with MIS-C [12, 13]. In our series, in most patients LVEF improvement was noted in the first hours following anakinra injection.

atients	al Patier
	_

	Patient 1	Patient 2	Patient 3	Patient 4	Patient 5	Patient 6	Patient 7	Patient 8
Demographics								
Age (years)	14	13	,	4	-	6	10	Ŋ
Weight (kg)	62	86	8.2	17	7.9	38.9	38	24.5
Sex	Male	Female	Male	Male	Male	Female	Male	Male
Comorbidity	No	Obesity	Fallot tetralogy	No	No	No	No	No
Clinical condition								
Cardiogenic shock	Yes	Yes	No	No	Yes	Yes	No	No
Ventricular arrythmia	Yes	No	No	No	Yes	No	No	No
MAS	No	Yes	Yes	Yes	No	No	No	No
Cardiac evaluation at admission	at admission							
LVEF (%)	37	30	I	45	37	29	32	40
Subaortic VTI (cm)	13	18	I	14	Ø	12	13	14
LV dilatation	No	No	No	No	No	No	No	No
MI (grade)	Grade I	Grade I	I	Grade I	Grade III	Grade II	Grade II	Grade I
RV dysfunction	Yes	No	No	No	No	No	No	No
ECG	Fleeting ventricular arrhythmia	Normal	Normal	Normal	Vf bursts, st seg- ment elevation	Normal	Normal	Normal
ratory finding:	Laboratory findings at admission							
CRP (mg/l)	310	333	150	94	10	288	248	196
PCT (µg/l)	84.87	15.8	28.7	2.63	0.26	6.19	161.29	3.81
Wbcs (/mm ³)	19,900	4870	16,690	11,230	10,260	17,090	5980	20,000
Lymphocytes (/mm ³)	1350	370	1670	1680	2870	1590	950	1280
Neutrophils (/ mm ³)	17,270	4270	12,520	7640	6870	14,520	4800	18,260
Serum creati- nine (µmol/l)	133	62	31	32	37	59	39	30
NT pro BNP (ng/l)	16,931	20,865	4269	2231	61,079	2591	7444	4105
PCR SARS- CoV-2 (blood)	Negative	Negative	Positive	Positive	Negative	Negative	Negative	Positive
lgG SARS- CoV-2	Positive	Positive	Negative	Positive	Negative	Positive	Positive	Negative
Other virus (blood)	No	No	No	No	PB19 (IgG+, IgM - PCR -)	No	No	No

Treatment Immuno- Anakinra therapy +INIg Reason for Poor hemodynamic initiating tolerance of Mg anakinra Time to start anakinra after admission (days) Total anakinra total anakinra total anakinra	Anakinra + N1g + CS amic Poor hemody-						
nuno- rapy son for ating kinra e to start kinra after nission ssinra ent time							
son for ating kinra e to start kinra after nission ys) nakinra ient time		Anak- inra + Mg+ CS	Anakinra + IVIg + CS	Anakinra + IVIg	Anakinra + CS	Anakinra + CS	Anakinra + CS
e to start kinra after nission 45) nakinra ent time		MAS (bone mar- row analysis, high blood ferritin and triglycerides)	Poor hemody- namic tolerance of IVIg	Severity of clinical picture	Severity of clinical picture	Major inflammatory state	Major inflammatory state
nakinra Ient time	-	ω	0	m	-	0	2
(ddys)	15	11	7	4	F	m	m
Anakinra dos- 200 mg age per day	200 mg	6 mg/kg	4 mg/kg	4 mg/kg	2 mg/kg	4 mg/kg	4 mg/kg
Max VIS score 55	5	160	0	1275	20	0	0
Total inotropic/ 1 vasopressor support duration (days)	-	4	0	4	2	0	0
Diuretic Yes	Yes	No	No	Yes	Yes	No	No
Other car-No diovascular therapy	0 Z	Milrinone	N	Milrinone; amiodarone; levosimendan	ON	Q	OZ
Length of stay 6 in ICU (days)	7	19	Ω	23	9	-	S
Length (days) 0 of non-invasive ventilation	4	0	0	٢	0	0	0
Length (days) 0 of invasive ventilation	0	Q	0	18	0	0	0

Table 1 (continued)

(poilo

BMI body mass index, MI mitral insufficiency, TTE transthoracic echocardiogram, LVEF left venticular ejection fraction, VTI aortic velocity time integral, ECG electrocardiogram, VF ventricular fibrillation, CRP C-reactive protein, PCT procalcitonin, WBCs white blood cells, MAS Macrophage Activation Syndrome, PB19 Parvovirus, IVIg, immunoglobulins, CS corticosteroids

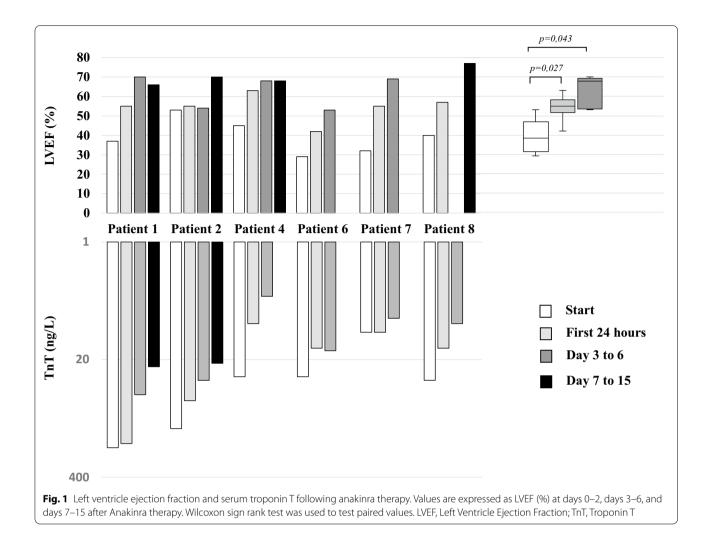

The effect of other treatments such as corticosteroids cannot be excluded. Effect of IVIg is questionable. A systematic review of IVIg therapy in presumed viral myocarditis included only one randomized pediatric study of 86 children and found that IVIg did not significantly improve survival or left ventricular function [14]. Three patients did not hemodynamically tolerate large volume load secondary to IVIg infusion and treatment was interrupted. Altogether, currently neither corticosteroids nor IVIg ever showed such immediate recovery of contractile function during acute fulminant myocarditis. As for the treatment of MIS-C, use of IVIg, glucocorticoids, showed conflicting results. The US Overcoming Covid consortium [15] determined that initial treatment of MIS-C with immunoglobulin plus glucocorticoids was associated with a lower risk of cardiovascular dysfunction, requirement of adjunct therapies and vasopressors than with IVIg alone. In contrast, the international Best Available Treatment Study (BATS) consortium found no statistically significant difference for ventilation, inotropic support, death or for improvement on an ordinal clinical severity scale for any of the three treatments: immunoglobulin alone, a combination of immunoglobulin and glucocorticoids, or glucocorticoids alone [16]. This discrepency may be explained by different patient severity, different SARS-CoV-2 variants, but neither of these studies definitively answered the question about effective single or combination of immunomodulatory treatment including steroids, IVIg and biotherapies with monoclonal antibodies, such as anakinra and infliximab [17]. Although it is becoming increasingly clear that rapid immunomodulatory therapies can be lifesaving in patients with MIS-C, the underlying change in the therapeutic paradigm of acute fulminant myocarditis is changing and warrant randomized, controlled trials to evaluate the safety and efficacy of biotherapies in acute myocarditis.

In conclusion, our retrospective case series supports further investigation of the role for IL-1 receptor antagonist in the treatment of pediatric acute and fulminant myocarditis. All patients had rapid response to anakinra on contractile dysfunction and cardiac enzymes. Given its safety [18] and rapid onset of action, anakinra may have a place in the pediatric myocarditis treatment.

Take-home message

Anakinra, an IL-1 receptor antagonist, is shown to be safe and may provide a novel approach to treat fulminant acute myocarditis in children.

Supplementary Information

The online version contains supplementary material available at https://doi.org/10.1186/s13613-022-01054-0.

Additional file 1: Figure S1. Blood C-reactive protein response to anakinra.

Acknowledgements

Consortia for The COVID-19 Immune Suppression (CLOVIS) study group: Simon Barreault, Mélissa Beggaz, Emre Belli, Ramy Charbel, Caroline Claude, Philippe Durand, Caroline Galeotti, Sébastien Hascoet, Virginie Lambert, Alice Maltret, Clémence Marais, Louise Maunier, Jordi Miatello, Luc Morin, Louise Othoniel, Bastien Provot, Adrien Schvartz, Pierre Tissieres, Isabelle Van Aershot, Joy Zogby.

Author contributions

Design of the work: LM, VL, PT. Acquisition, analysis, or interpretation of data for the work: LM, RC, VL, PT. Drafting the manuscript: LM, PT. Revising it critically for important intellectual content: all authors. All authors read and approved the final manuscript.

Funding

No funding.

Availability of data and materials

Upon request to corresponding author.

Declarations

Ethical approval and consent to participate

The study (French study classification: MR004) was approved by the local IRB and French Data Protection Authority (CNIL Registration Number: 2219981) waiving the need of written consent. The study was registered at ClinicalTrial. gov Identifier: NCT04544878 registered on September 10, 2020, https://clinicaltrials.gov/ct2/show/NCT04544878.

Consent for publication

All authors approved the final version submitted for publication and agreed to be accountable for all aspects of the work in ensuring that questions related to the accuracy or integrity of any part of the work are appropriately investigated and resolved.

Competing interests

All authors disclose any competing interest related to the manuscript.

Author details

¹Pediatric Intensive Care and Neonatal Medicine, AP-HP Paris Saclay University, Bicetre Hospital, 78, Rue du Général Leclerc, 94275 Le Kremlin-Bicêtre, France.
²Paediatric Radiology, AP-HP Paris Saclay University, Bicetre Hospital, Le Kremlin-Bicêtre, France.
³Paediatric Cardiology, Institut Mutualiste Montsouris, Paris, France.
⁴Institute of Integrative Biology of the Cell, Paris Saclay University, CNRS, CEA, Gif sur Yvette, France. ⁵FHU Sepsis Inserm/AP-HP/Paris Saclay University , Le Kremlin-Bicetre, France.

Received: 23 May 2022 Accepted: 8 August 2022 Published online: 26 August 2022

References

- Canter CE, Simpson KE. Diagnosis and treatment of myocarditis in children in the current era. Circulation. 2014;129(1):115–28. https://doi. org/10.1161/CIRCULATIONAHA.113.001372.
- Richardson P, McKenna W, Bristow M, Maisch B, Mautner B, O'Connell J, Olsen E, Thiene G, Goodwin J, Gyarfas I, Martin I, Nordet P. Report of the 1995 world health organization/international society and federation of cardiology task force on the definition and classification of cardiomyopathies. Circulation. 1996;93(5):841–2. https://doi.org/10.1161/01.CIR. 93.5.841.
- Belhadjer Z, et al. Acute heart failure in multisystem inflammatory syndrome in children in the context of global SARS-CoV-2 pandemic. Circulation. 2020. https://doi.org/10.1161/CIRCULATIONAHA.120. 048360.(3).
- Grimaud M, Starck J, Levy M, et al. Acute myocarditis and multisystem inflammatory emerging disease following SARS-CoV-2 infection in critically ill children. Ann Intensive Care. 2020;10(1):69. https://doi.org/ 10.1186/s13613-020-00690-8.
- Carter MJ, Fish M, Jennings A, et al. Peripheral immunophenotypes in children with multisystem inflammatory syndrome associated with SARS-CoV-2 infection. Nat Med. 2020;26(11):1701–7. https://doi.org/10. 1038/s41591-020-1054-6.
- Strowig T, Henao-Mejia J, Elinav E, Flavell R. Inflammasomes in health and disease. Nature. 2012;481(7381):278–86. https://doi.org/10.1038/ nature10759.
- Cavalli G, et al. Treating life-threatening myocarditis by blocking interleukin-1*. Crit Care Med. 2016. https://doi.org/10.1097/CCM.00000 00000001654.
- Trpkov C, et al. Rapid response to cytokine storm inhibition using Anakinra in a patient with COVID-19 Myocarditis. CJC Open. 2020. https://doi.org/10.1016/j.cjco.2020.10.003.
- Furst DE. Anakinra: review of recombinant human interleukin-l receptor antagonist in the treatment of rheumatoid arthritis. Clin Ther. 2004;26(12):1960–75. https://doi.org/10.1016/j.clinthera.2004.12.019.
- Foerster SR, Canter CE, Cinar A, et al. Ventricular remodeling and survival are more favorable for myocarditis than for idiopathic dilated cardiomyopathy in childhood: an outcomes study from the pediatric cardiomyopathy registry. Circ Heart Fail. 2010;3(6):689–97. https://doi. org/10.1161/CIRCHEARTFAILURE.109.902833.
- Fairweather D, Frisancho-Kiss S, Yusung SA, et al. Interferon-γ protects against chronic viral myocarditis by reducing mast cell degranulation, fibrosis, and the profibrotic cytokines transforming growth factor-β1, Interleukin-1β, and interleukin-4 in the heart. Am J Pathol. 2004;165(6):1883–94. https://doi.org/10.1016/S0002-9440(10)63241-5.
- 12. Toubiana J, Poirault C, Corsia A, et al. Kawasaki-like multisystem inflammatory syndrome in children during the covid-19 pandemic in Paris, France: prospective observational study. BMJ. 2020. https://doi.org/10. 1136/bmj.m2094.
- Koné-Paut I, Tellier S, Belot A, et al. Phase II open label study of Anakinra in intravenous immunoglobulin-resistant kawasaki disease. Arthritis Rheumatol. 2021;73(1):151–61. https://doi.org/10.1002/art. 41481.
- Robinson J, Hartling L, Vandermeer B, Sebastianski M, Klassen TP. Intravenous immunoglobulin for presumed viral myocarditis in children and adults. Cochrane Database Syst Rev. 2020. https://doi.org/10.1002/ 14651858.CD004370.pub4.
- 15. Son MBF, Murray N, Friedman K, et al. Multisystem inflammatory syndrome in children—initial therapy and outcomes. N Engl J Med. 2021;385(1):23–34. https://doi.org/10.1056/NEJMoa2102605.
- McArdle AJ, Vito O, Patel H, et al. Treatment of multisystem inflammatory syndrome in children. N Engl J Med. 2021;385(1):11–22. https:// doi.org/10.1056/NEJMoa2102968.

- DeBiasi RL. Immunotherapy for MIS-C IVIG, glucocorticoids, and biologics. N Engl J Med. 2021;385(1):74–5. https://doi.org/10.1056/NEJMe 2108276.
- Singh JA, Wells GA, Christensen R, et al. Adverse effects of biologics: a network meta-analysis and Cochrane overview. Cochrane Database Syst Rev. 2011. https://doi.org/10.1002/14651858.CD008794.pub2.

Publisher's Note

Springer Nature remains neutral with regard to jurisdictional claims in published maps and institutional affiliations.

Submit your manuscript to a SpringerOpen[⊗] journal and benefit from:

- Convenient online submission
- ► Rigorous peer review
- ► Open access: articles freely available online
- ► High visibility within the field
- ▶ Retaining the copyright to your article

Submit your next manuscript at ► springeropen.com