CASE REPORT

Open Access



Relapse of chronic melioidosis in a paediatric cystic fibrosis patient: first case report from Malaysia

Vanitha Mariappan^{1*†}, Surendran Thavagnanam^{2†}, Kumutha Malar Vellasamy¹, Cindy Ju Shuan Teh¹, Nadia Atiya¹, Sasheela Ponnampalavanar³ and Jamuna Vadivelu^{1*}

Abstract

Background: *Burkholderia pseudomallei* is the causative agent of melioidosis, which is a potentially life threatening disease endemic in Southeast Asian countries. In Malaysia, cystic fibrosis (CF) is an uncommon condition. The association between CF and *B.pseudomallei* infections has been reported previously. However, this is the first case report of a pediatric melioidosis relapse and co-infection with other Gram-negative bacteria in Malaysia.

Case presentation: A 14-year-old Chinese Malaysian boy presented with a history of recurrent pneumonia, poor growth and steatorrhoea since childhood, and was diagnosed with CF. *B. pseudomallei* was cultured from his sputum during three different admissions between 2013 and 2016. However, the patient succumbed to end stage of respiratory failure in 2017 despite antibiotics treatment against *B.pseudomallei*. The isolates were compared using multilocus-sequence typing and repetitive-element polymerase chain reaction (PCR), and confirmed that two of the isolates were of same sequence type, which may indicate relapse.

Conclusions: CF patients should be aware of melioidosis in endemic regions, as it is an emerging infectious disease, especially when persistent or recurrent respiratory symptoms and signs of infection occur. The high prevalence rates of melioidosis in Malaysia warrants better management options to improve quality of life, and life expectancy in patients with CF. Travel activities to endemic regions should also be given more consideration, as this would be crucial to identify and initiate appropriate empiric treatment.

Background

Cystic fibrosis (CF) is the most common genetic disorder among Caucasians, associated with bacterial lung infection. Authors have reported on *Burkholderia pseudomallei* infection among the CF patients [1]. It is however notable that CF is a rare disease in Malaysia. Melioidosis is a potentially fatal infection that is endemic in the tropical and subtropical regions especially in Southeast Asia and Northern Australia [2]. *B.pseudomallei*, the causative agent of melioidosis, is commonly found in soil and contaminated water and the mode of transmission can be through inhalation, ingestion, inoculation or direct entry

* Correspondence: vanitha.ma@gmail.com; jamuna@ummc.edu.my

Full list of author information is available at the end of the article

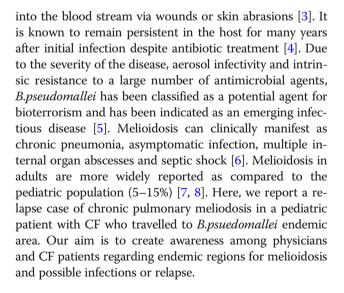

© The Author(s). 2018 **Open Access** This article is distributed under the terms of the Creative Commons Attribution 4.0 International License (http://creativecommons.org/licenses/by/4.0/), which permits unrestricted use, distribution, and reproduction in any medium, provided you give appropriate credit to the original author(s) and the source, provide a link to the Creative Commons license, and indicate if changes were made. The Creative Commons Public Domain Dedication waiver (http://creativecommons.org/publicdomain/zero/1.0/) applies to the data made available in this article, unless otherwise stated.

[†]Vanitha Mariappan and Surendran Thavagnanam contributed equally to this work.

¹Department of Medical Microbiology Faculty of Medicine, University of Malaya, 50603 Kuala Lumpur, Malaysia

Case presentation

A 14-year-old Chinese Malaysian boy presented to University Malaya Medical Centre, Kuala Lumpur in September 2013 with history of recurrent pneumonia, poor growth and steatorrhoea since childhood. He had finger clubbing and bronchiectasis. Later, he was diagnosed with CF and Pseudomonas aeruginosa was isolated from his sputum. He received 3 weeks of intravenous ceftazidime (50 mg/kg/dose, QDS) and gentamicin (5 mg/kg/dose, OD). He was discharged with azithromycin (5 mg/kg EOD), nebulised gentamicin (80 mg BD) amongst other CF-related medications. In November 2013, he was readmitted with a pulmonary exacerbation and his sputum sample grew methicillin-resistant Staphylococcus aureus (MRSA) and he received intravenous vancomycin, oral rifampicin (300 mg BD) and sodium fusidate (500 mg TDS) with significant clinical improvement. During a follow-up visit in December 2013, he had a productive cough but was apyrexic. He was empirically treated with oral ciprofloxacin (750 mg BD) and the sputum sample later isolated B.pseudomallei. As he clinically improved, the treatment regimen remained unchanged. Subsequently, the repeat sputum samples were negative for B.pseudomallei and he continued to remain active with good exercise tolerance and relatively stable lung function. It is noteworthy that he had been residing in an urban area of non-endemicity for melioidosis and there were no other known risk factors identified.

In August 2014, he was admitted with another pulmonary exacerbation and his cultured sputum grew *B.pseudomallei* and *Pseudomonas* spp. His chest radiograph showed diffused interstitial changes with bronchiectasis throughout both lungs with minimal pleural effusions. He received 2 weeks of intravenous ceftazidime (2 g; 6hourly) and amikacin (720 mg; 15 mg/kg/ OD). Upon completion of antibiotics, he remained afebrile and the chest auscultatory findings improved. He was discharged with 6 months of oral doxycycline, and co-trimoxazole to treat the *B.pseudomallei* and 3 months of nebulized amikacin for chronic *P.aeruginosa*. He still continued on his alternate day of azithromycin (250 mg).

A detailed travel history revealed that in June 2014, he visited recreational parks in Sabah, Malaysia. During the visit, he went jungle trekking, snorkeling and dipped in a hot-water spring. It is noteworthy that melioidosis is endemic in Sabah, one of the two East Malaysian states on the island of Borneo, where *B.pseudomallei* prominently occurs in soil and water. Later then, he was admitted 3 monthly for antibiotic tuning and his sputum culture had no specific bacterial growth.

In August 2015, there was a decline in his lung function tests with deterioriorating cough. A bronchoscopy was performed and *Burkholderia cepacia* was isolated from his bronchoalveoloar lavage specimen, while acid-fast bacillus (AFB) smear was weakly positive. Initially, the patient was treated with intravenous imipenem and ceftazidime for 3 weeks but had recurrence of fever. However, the sputum AFB smears remained positive although the suspected nontuberculous mycobacterium could not be isolated despite various culturing techniques. Therefore, the antibiotics were changed to intravenous meropenem, doxycycline, amikacin and oral clarithromycin to treat both the *B.cepacia* and the suspected nontuberculous mycobacterium.

Upon discharge, he had been continuing with amoxicillin-clavulanate and doxycycline for 6 months, which helped with weight gain and secretion reduction. Repeat AFB smear remained negative for the subsequent 5 months. However, in January 2016, further decline in his lung function was observed with worsening respiratory symptoms. A chest computed tomography showed worsening bronchiectasis, tree in bud appearance in the lung peripheries, patchy consolidation and several enlarged lymph nodes at the right paratracheal region (Fig. 1). His sputum sample grew *P.aeruginosa* and was also strongly positive for AFB. Intravenous meropenem and ceftazidime (for P.aeruginosa) and combination therapy of rifampicin, ethambutol, azithromycin and nebulized amikacin (for nontuberculous mycobacterium) was started. He improved clinically and was discharged with the above oral medications for 6 months.

B.pseudomallei was isolated once again in April 2016 and he was treated with intravenous amoxicillin-clavulanate and ceftazidime for 3 weeks. He was then discharged with 6 months of oral amoxicillin-clavulanate. However, in May 2016, his antibiotics were changed to levofloxacin (750 mg) and clarithromycin (500 mg). Following that, for the next

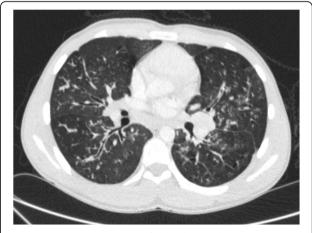

Fig. 1 Computed tomography of chest showing bronchiectasis changes and peribronchovascular thickening seen throughout both lung fields. Tree in bud appears in the periphery predominantly in the right middle and lower lobe and lingular segment of the left upper lobe

Organism	Source / Date	Antibiotic susceptibility test			Other data
		Resistant	Intermediate	Sensitive	
Burkholderia pseudomallei	Sputum (December 2013)	• Amoxicilin-clavulanate		 Ceftazidime Doxycycline Imipenem Co-timoxazole 	*Pus cell: > 25/lpf *Epithelial cell: 3/lpf
Burkholderia pseudomallei	Sputum (August 2014)			 Amoxicilin-clavulanate Ceftazidime Doxycycline Imipenem Co-timoxazole 	*Pus cell: > 25/lpf *Epithelial cell: 5/lpf
Pseudomonas	Sputum (August 2014)	• Gentamicin		• Ceftazidime • Piperacillin-tazobactam	*Pus cell: > 25/lpf *Epithelial cell: 15/lpf
Burkholderia cepacia	Bronchoalveolar lavage (August 2015)	 Amoxicilin-clavulanate Amikacin Azithromycin Ciprofloxacin Gentamicin Imipenem Piperacillin-tazobactam 		• Co-trimoxazole • Meropenem • Ceftazidime	*No virus detected *AFB weakly positive *No Mycobacterium
Burkholderia cepacia	Sputum (November 2015)	ImipenemCo-trimoxazole		MeropenemCeftazidime	*Pus cell: 0/lpf *Epithelial cell: 1/lpf *AFB negative
Pseudomonas aeruginosa	Sputum (January 2016)	• Azithromycin		 Amikacin Ceftazidime Ciprofloxacin Gentamicin Meropenem 	-
Burkholderia pseudomallei	Sputum (March 2016)	• Co-trimoxazole			*Pus cell: 15/lpf *Epithelial cell: 0/lpf *AFB positive
Burkholderia pseudomallei	Sputum (April 2016)	Co-trimoxazole			*AFB positive
Burkholderia pseudomallei	Sputum (May 2016)		• Doxycycline	• Ceftazidime • Imipenem Amoxicilin-clavulanate	*AFB positive *Acute duodenitis *No malignancy *Neutrophilic infiltration *OGDS - Pangastritis *Rapid urease test negative
Burkholderia pseudomallei	Sputum (May 2016)	• Co-trimoxazole		Amoxicillin-clavulanate	
Burkholderia pseudomallei	Sputum (May 2016)			Sensitive to all antibiotics	
Burkholderia pseudomallei	Sputum (June 2016)			 Amoxicillin-clavulanate Doxycycline	*AFB positive
Burkholderia cepacia	Sputum (December 2016)	• Ciprofloxacin • Imipenem • Co-trimoxazole		CeftazidimeMeropenem	
Burkholderia pseudomallei	Bronchoalveolar lavage (February 2017)				* <i>Candida parapsilosis</i> (10 ⁴ –10 ⁵) *AFB negative
Burkholderia pseudomallei	Sputum (February 2017)	DoxyccylineCo-trimoxazole		 Amoxi-clavunate Ceftazidime Imipenem 	

Table 1 Documented exacerbations with Gram-negative organisms reported to be Burkholderia pseudomallei, Pseudomonas sp.,

 Pseudomonas aeruginosa, or Burkholderia cepacia (December 2013 – February 2017)

8 months, his sputum sample continued to grow *B.pseudo-mallei* but was negative for AFB. Despite many admissions for intravenous antibiotics against *B.pseudomallei*, the patient passed away from end stage respiratory failure in February 2017. Bacteriological reports were reviewed, and over the 3 years, the patient had several infective exacerbations and his sputum samples grew Gram-negative organisms that were later identified to be *B.pseudomallei*, *Pseudomonas* spp., *P.aeruginosa*, or *B.cepacia* (Table 1).

All the isolates were found to have different susceptibility patterns (resistant to co-trimoxazole; intermediate to doxycycline and susceptible to all other antibiotics). The *B.pseudomallei* isolated in 2013, 2014 and 2016 (UMC083, UMC 082 and UMC114, respectively), were also further confirmed as *B.pseudomallei* using API 20NE (Biomerieux, France), Ashdown agar and also an in-house polymerase chain reaction (PCR) using specific primers [9]. However, we were not able to obtain the *B.pseudomallei* isolated in 2017.

The isolates were characterized by multilocus sequence typing (MLST), a method of molecular subtyping that compares sequences of seven housekeeping genes [10], and repetitive-element PCR (rep-PCR). It appeared that these isolates were of two different sequence type (ST); ST51 (UMC083 and UMC114), which is a common ST found widely in Malaysia, Thailand, Singapore, Hong Kong and China, and ST1644, (UMC082) a new ST. The STs were deposited in the *B.pseudomallei* MLST database (https://pubmlst.org/bpseudomallei/).

Discussion and conclusions

Colonisation and infection with *B.cepacia* complex is a well-known issue in CF patients and associated with declining lung function [11]. Similarly, speculation as to whether alterations in CF lungs predispose individuals to infection with *B.pseudomallei* has always existed. Over time, many researchers have reported the association between CF patients and *B.pseudomallei* infections, especially those who traveled to the melioidosis endemic regions [12, 13]. However, not many groups have described melioidosis relapse cases among the CF patients. It is noteworthy to mention that to date, no vaccine is available to prevent the disease [14]. Asiah et al. [15] was the first to report case of a CF pediatric patient in Malaysia.

In our case, the patient was having relapse of *B.pseu*domallei infections and we postulate that UMC114 may be a relapse strain of UMC083, despite 120 weeks of treatment. However, the UMC082 was a new infection, which was probably acquired during his vacation in Sabah. Cases have been reported in adults from Sabah, and a sero-prevalence study of military personnel in Sabah found that almost 60% had antibodies to *B.pseudomallei* [16]. Or it could also be possible that the patient was infected with two (or possibly more) strains sampling and culturing efforts, this mixture was not detected until ST1644 was identified one year later. We can also postulate that the patient acquired a new infection with ST1644 from his hometown, but this clone has not been previously identified in Malaysia. We cannot completely rule out this possibility of a primary infection from his area of residence, as prevalence of *B.pseudomallei* in the Malaysian environment is still quite poorly understood. However, it is also likely that there are many undiscovered STs in the Malaysian environment.

In general, the diagnosis of pulmonary melioidosis in patients with CF could be complicated for several reasons including over growth of other organisms, presence of non-culturable B.pseudomallei and cross-reaction with other closely related organisms. As for better management options, quality of life and life expectancy, melioidosis should be considered as a differential diagnosis in patients with CF presenting with chronic pneumonia, especially in those residing or have travelled to a melioidosis endemic area, although it is not possible to quantify the level of risk for individual travelers. If respiratory health of the CF patient deteriorates following a trip to these areas, the patient should immediately consult the CF team and ensure to give full details of clinical and travel history. At the same time, the physicians should also be keen in taking detail travel history. This is crucial to identify and initiate appropriate empiric treatment.

We suggest that the CF pediatric patients in endemic regions should reduce activities that may have close contact with soil or water as it may aid in decreasing the chances of *B.pseudomallei* infections. They should also be aware of *B. pseudomallei* infections especially when persistent or recurrent respiratory symptoms and signs of infection occur and there is an unexpected poor response to standard antibiotic therapy. In view of the chronicity of the underlying disease, further understanding of the virulence factors of infective organisms, may help to decide on the optimal treatment regimen.

Abbreviations

AFB: Acid-fast bacillus; BD: Bis in die – twice a day; CF: Cystic fibrosis; MLST: Multilocus sequence typing; MRSA: Methicillin-resistant *Staphylococcus aureus*; OD: Omne in die – once a day; PCR: Polymerase chain reaction; QDS: Quater die sumendum - 4 times a day; rep-PCR: Repetitive-element PCR; ST: Sequence type; TDS: Ter die sumendum – 3 times a day

Acknowledgments

We would like to thank staff the Department of Medical Microbiology, University Malaya Medical Centre. Our sincere appreciation and thank you to the patient's family members for providing detailed travel information.

Funding

This study was supported by Ministry of Higher Education (MOHE), Malaysia under the High Impact Research (HIR)-MOHE project (E000013–20001) and University of Malaya Research Grant (UMRG) (RP013C-13HTM). The funders had no role in study design, data collection and analysis, decision to publish, or preparation of the manuscript.

Authors' contributions

Overall coordination: VM, KMW. Medical data retrieving: VM, KMV, ST, SP, NA. Clinical diagnosis: ST, SP, NA. Performed experiments: VM, CTSJ. Analysed the data: CTSJ, VM, KMV. Contributed reagents/materials/analysis tools: CTSJ, JV. Drafted the paper: VM, KMW, ST, SP, NA. Final manuscript: VM, ST, KMV, CTSJ, NA, SP, JV. All authors read and approved the final manuscript.

Ethics approval and consent to participate

Ethical approval to conduct this study was obtained from the Medical Ethics Committee of University Malaya Medical Center (UMMC) (Ethics reference number: 1198.45).

Consent for publication

Consent for publication was obtained from the parents.

Competing interests

The authors declare that they have no competing interests

Publisher's Note

Springer Nature remains neutral with regard to jurisdictional claims in published maps and institutional affiliations.

Author details

¹Department of Medical Microbiology Faculty of Medicine, University of Malaya, 50603 Kuala Lumpur, Malaysia. ²University Malaya Pediatric and Child Health Research Group, Faculty of Medicine, University of Malaya, 50603 Kuala Lumpur, Malaysia. ³Department of Medicine, Faculty of Medicine, University of Malaya, 50603 Kuala Lumpur, Malaysia.

Received: 22 June 2018 Accepted: 31 August 2018 Published online: 05 September 2018

References

- Radhakrishna N, Morton J. Burkholderia pseudomallei in cystic fibrosis and treatment complications. Respirol Case Rep. 2015;3(1):1–2. https://doi.org/10. 1002/rcr2.86.
- Currie BJ, Dance DA, Cheng AC. The global distribution of *Burkholderia* pseudomallei and melioidosis: an update. Trans R Soc Trop Med Hyg. 2008; 102(Suppl 1):S1–4.
- Barnes JL, Ketheesan N. Route of infection in melioidosis. Emerg Infect Dis. 2005;11:638–9.
- 4. White NJ. Melioidosis. Lancet. 2003;361:1715-22.
- Rotz LD, Khan AS, Lillibridge SR, Ostroff SM, Hughes JM. Public health assessment of potential biological terrorism agents. Emerg Infect Dis. 2002; 8:225–30.
- Cheng AC, Currie BJ. Melioidosis: epidemiology, pathophysiology, and management. Clin Microbiol Rev. 2005;18:383–416.
- Sanderson C, Currie BJ. Melioidosis: a pediatric disease. Pediatr Infect Dis J. 2014;33(7):770–1.
- McLeod C, Morris PS, Bauert PA, Kilburn CJ, Ward LM, Baird RW, et al. Clinical presentation and medical management of melioidosis in children: a 24-year prospective study in the Northern Territory of Australia and review of the literature. Clin Infect Dis. 2015;60(1):21–6.
- Suppiah J, Thimma J, Cheah SH, Vadivelu J. Development and evaluation of polymerase chain reaction assay to detect *Burkholderia* genus and to differentiate the species in clinical specimens. FEMS Microbiol Lett. 2010; 306:9–14.
- Zulkefli NJ, Mariappan V, Vellasamy KM, Chong CW, Thong KL, Ponnampalavanar S, Vadivelu J, Teh CSJ. Molecular evidence of *Burkholderia pseudomallei* genotypes based on geographical distribution. Peer J. 2016; 15(4):e1802. https://doi.org/10.7717/peerj.1802.
- Scoffone VC, Chiarelli LR, Trespidi G, Mentasti M, Riccardi G, Buroni S. Burkholderia cenocepacia infections in cystic fibrosis patients: drug resistance and therapeutic approaches. Front Microbiol. 2017;8:1592. https://doi.org/10. 3389/fmicb.2017.01592.
- Holland DJ, Wesley A, Drinkovic D, Currie BJ. Cystic fibrosis and Burkholderia pseudomallei infection: an emerging problem? Clin Infect Dis. 2002;35:e138–40. https://doi.org/10.1086/344447.
- Schülin T, Steinmetz I. Chronic Melioidosis in a patient with cystic fibrosis. J Clin Microbiol. 2001;39(4):1676–7. https://doi.org/10.1128/JCM.39.4.1676-1677.2001.

- Choh LC, Ong GH, Vellasamy KM, Kalaiselvam K, Kang WT, et al. *Burkholderia* vaccines: are we moving forward? Front Cell Infect Microbiol. 2013; https:// doi.org/10.3389/fcimb.2013.00005.
- Asiah K, Hanifah YA, Norzila MZ, Hasniah L, Rusanida A. Unrecognised infection in a cystic fibrosis patient. J Paed Child Health. 2006;42:217–8.
- Embi N, Suhaimi A, Mohamed R, Ismail G. Prevalence of antibodies to *Pseudomonas pseudomallei* exotoxin and whole cell antigens in military personnel in Sabah and Sarawak, Malaysia. Microbiol Immunol. 1992;36:899–904.

Ready to submit your research? Choose BMC and benefit from:

- fast, convenient online submission
- · thorough peer review by experienced researchers in your field
- rapid publication on acceptance
- support for research data, including large and complex data types
- gold Open Access which fosters wider collaboration and increased citations
- maximum visibility for your research: over 100M website views per year

At BMC, research is always in progress.

Learn more biomedcentral.com/submissions

