

Intraneural Hemangioma: Case Report of a Rare Tibial Nerve Lesion

Steven Kwong¹, Leanne L. Seeger², Kambiz Motamedi², Scott D. Nelson³, Behrad Golshani²

1. Radiology, University of California Los Angeles Medical Center, Los Angeles, USA 2. Radiology, David Geffen School of Medicine at University of California Los Angeles, Los Angeles, USA 3. Pathology, David Geffen School of Medicine at University of California Los Angeles, Los Angeles, USA

✉ **Corresponding author:** Steven Kwong, stevenkwong6@gmail.com

Disclosures can be found in Additional Information at the end of the article

Abstract

An intraneural hemangioma is a rare, benign mesodermal lesion. We present a case of a three-year-old female with the inability to straighten her right knee and fullness over the right popliteal fossa for one year. Magnetic resonance imaging (MRI) demonstrated a T2 hyperintense lesion of the popliteal fossa, within the tibial nerve. The patient underwent an uncomplicated right knee excisional biopsy, which confirmed the diagnosis of an intraneural hemangioma. Although rare, an intraneural hemangioma should be considered in the differential diagnosis of a soft tissue lesion located in the expected course of a peripheral nerve.

Categories: Pathology, Radiology, Orthopedics

Keywords: intraneural hemangioma, intraneural capillary hemangioma, tibial nerve, peripheral nerve, mesodermal lesion, benign soft tissue lesion, popliteal fossa

Introduction

An intraneural hemangioma is a rare, benign mesodermal lesion [1-4]. The first case was reported by Sommer in 1922 [5]. Since then, several other case studies have been reported involving various peripheral nerves [2]. There are currently no established treatment guidelines, although surgical excision with nerve graft, when possible, is curative. Intraoperatively, these lesions are adherent to the nerve fibers and may arise from either the nerve or nerve sheath. There is a risk of recurrence with subtotal resection [1,3]. We report a case of a three-year-old female with an intraneural hemangioma of the tibial nerve.

Case Presentation

A three-year-old female presented with the inability to straighten her right knee and fullness over the right popliteal fossa for one year. There was no history of trauma or other pertinent past medical history. The patient denied significant activity-related or night pain, fevers, chills, night sweats, or weight loss. She had no reported sensory or motor nerve deficit.

Upon presentation, vital signs and laboratory tests were within normal limits. On physical exam, the right knee was held in flexed position at rest with visible fullness in the popliteal fossa. The right lower extremity also appeared larger than the contralateral side. The patient's gait revealed decreased right stride length and the inability to extend her right knee.

Magnetic resonance imaging (MRI) of the right knee demonstrated a 1.8 x 1.2 x 1.3 cm

Received 11/14/2018

Review began 11/23/2018

Review ended 12/22/2018

Published 12/27/2018

© Copyright 2018

Kwong et al. This is an open access article distributed under the terms of the Creative Commons Attribution License CC-BY 3.0., which permits unrestricted use, distribution, and reproduction in any medium, provided the original author and source are credited.

How to cite this article

Kwong S, Seeger L L, Motamedi K, et al. (December 27, 2018) Intraneural Hemangioma: Case Report of a Rare Tibial Nerve Lesion. Cureus 10(12): e3784. DOI 10.7759/cureus.3784

(craniocaudal x transverse x anteroposterior (AP)) lobulated lesion within the popliteal fossa in direct continuity with the tibial nerve. The lesion was T1 isointense to muscle (Figure 1A) and was heterogeneously hyperintense on proton density fat-saturated (Figure 1B) sequences. Gadolinium was not administered during the study.

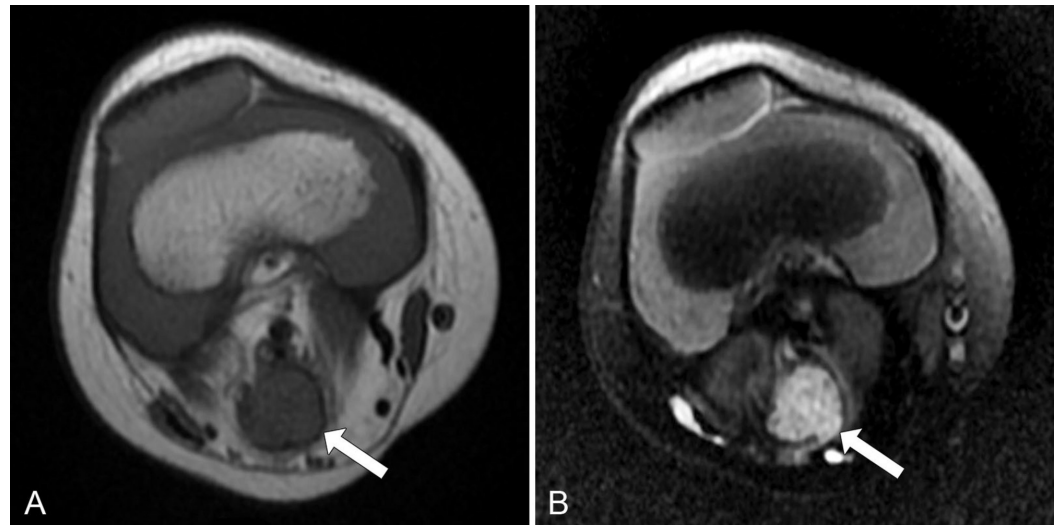

FIGURE 1: Lobulated lesion in the popliteal fossa

(A) Axial T1-weighted image demonstrates a lesion in the popliteal fossa (arrow) isointense to surrounding muscle. (B) Axial proton density fat-saturated image shows that the same lesion (arrow) is heterogeneously hyperintense.

More proximally, there were additional lesions within the right inguinal subcutaneous soft tissues (Figure 2A) and the gluteus maximus muscle belly (Figure 2B), which demonstrated signal characteristics similar to the lesion within the popliteal fossa with the exception of high intrinsic T1 signal (Figure 2C).

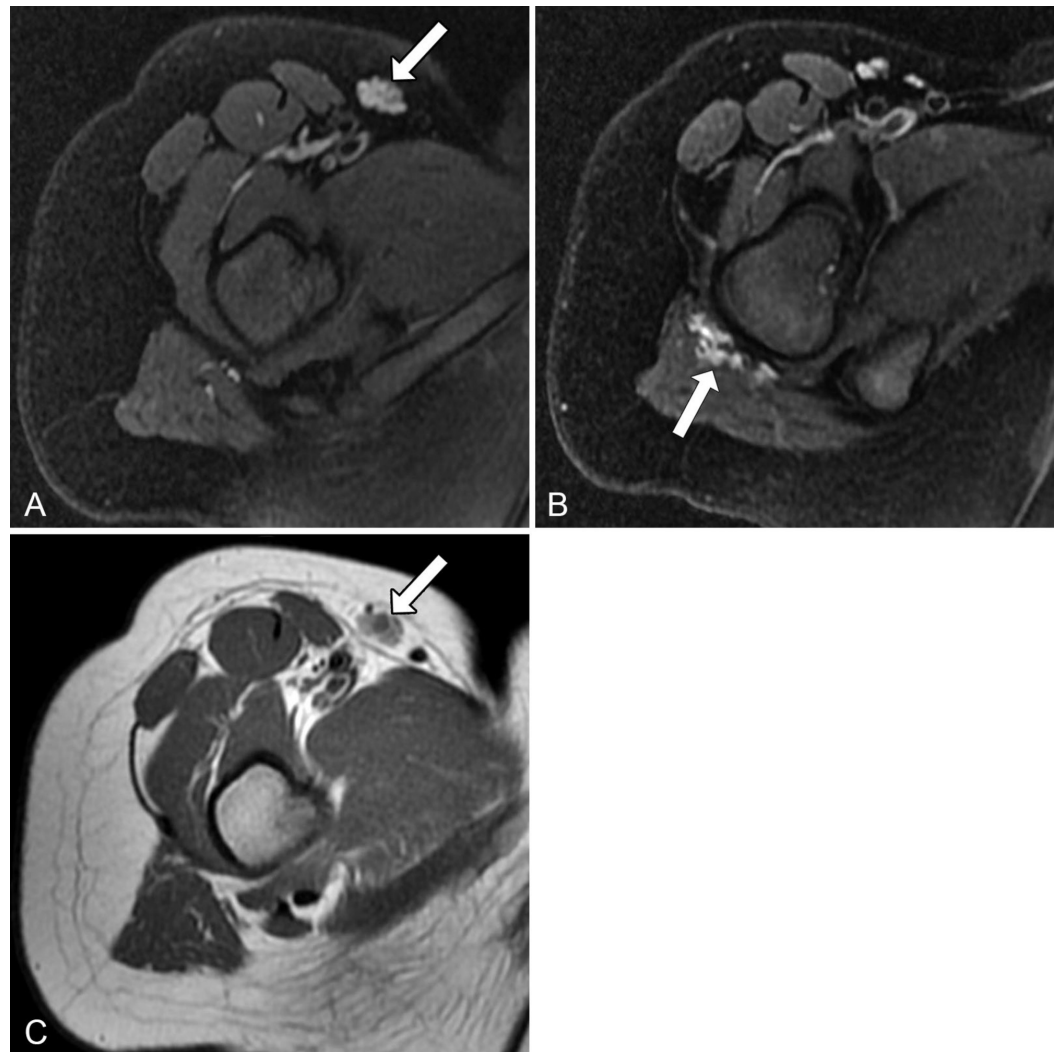

FIGURE 2: Similar-appearing lesions in the right inguinal subcutaneous soft tissues and gluteus maximus muscle belly

(A, B) Axial proton density fat-saturated images demonstrate additional lesions (arrows) in the right inguinal subcutaneous soft tissues and gluteus maximus muscle belly with similar signal characteristics compared to the lesion in the popliteal fossa. However, (C) T1-weighted axial image demonstrates that, unlike the lesion in the popliteal fossa, the lesion in the right inguinal subcutaneous soft tissues (arrow) has a high intrinsic T1 signal.

The patient underwent an uncomplicated right knee mass excisional biopsy. Intraoperatively, the mass was noted to be adherent to the nerve with dark coloration and as much of the lesion as possible was removed without putting the tibial nerve at risk. A hematoxylin and eosin (H and E) stain demonstrated nerve tissue with intervening vascular spaces of varying sizes lined by bland epithelium (Figure 3A), and CD31 immunohistochemistry positively stained the epithelial cells (Figure 3B).

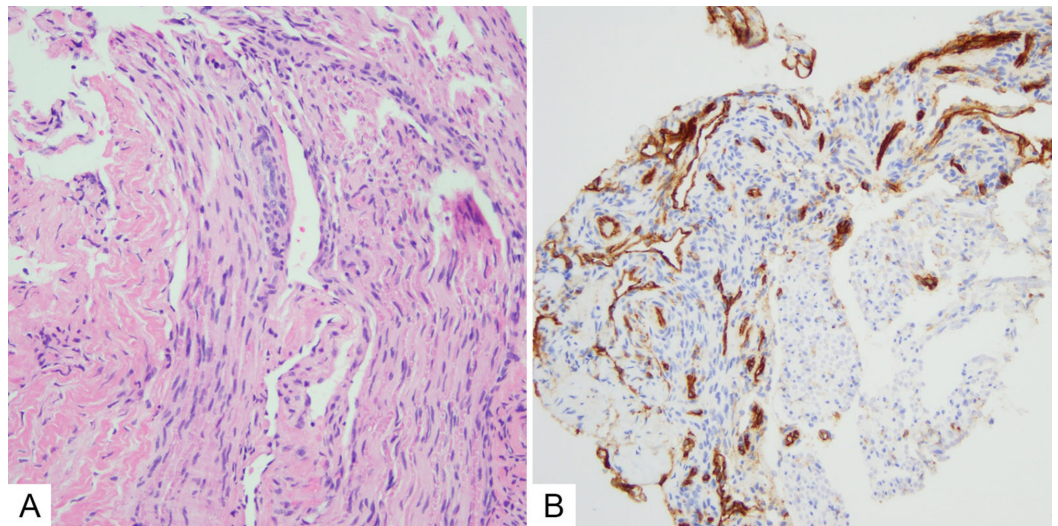

FIGURE 3: Histologic images consistent with an intraneural hemangioma

(A) Hematoxylin and eosin demonstrated nerve tissue with intervening vascular spaces of varying sizes lined by bland epithelium. (B) CD31 immunohistochemistry positively stained the epithelial cells.

Postoperatively, the patient did not have any major complaints or side effects. She continues to be under close surveillance by the orthopedic oncology department.

Discussion

Intraneural hemangiomas have been described involving several different peripheral nerves; however, the involvement of the median nerve has been the most commonly reported [2-3]. Patients generally present with sensory or motor deficits related to the involved nerve [1-3]. In most, a palpable mass was reported along the expected course of a nerve. To the best of our knowledge, our case is the fourth reported case in the literature of an intraneural hemangioma involving the tibial nerve [2].

The differential diagnoses of these lesions include schwannomas, neurofibromas, lipofibromas, hamartomas, and malignant peripheral nerve sheath tumors [1,3].

On ultrasound, intraneural hemangiomas appear as well-defined hypoechoic structures with posterior acoustic enhancement. Although ultrasound was not used to evaluate our patient, it may be useful for providing real-time, dynamic information on the tumor's vascularity and relationship to the surrounding soft tissue structures [1-3].

MRI provides preoperative information regarding the anatomic location, size, and relationship of the tumor to the nerve and surrounding structures. These tumors classically show areas that are hyperintense on T1-weighted and T2-weighted fat-suppressed sequences, although the T1 appearance may be variable with the flow voids, feeding veins, and draining vessels occasionally seen. There is, classically, gadolinium enhancement on post-contrast images [1-3].

In our case, the multiplicity of the lesions helped narrow the differential diagnosis, with the more proximal lesions demonstrating signal characteristics suggestive of a hemangioma. A possible explanation of the lack of intrinsic T1 signal of the lesion of interest within the

popliteal fossa may be due to its size and subsequent internal architectural distortion.

Conservative management of these lesions is often unsuccessful. Total surgical excision along with nerve graft, when possible, is curative. However, this may not be feasible depending on the involved nerve and relationship with the surrounding structures. In these cases, partial resection may relieve symptoms, although recurrence is possible [1-4]

Chatillion et al. reported the first case of radiotherapy for the treatment of intraneural hemangioma. His study demonstrated symptomatic relief and radiologic shrinkage in size of an intraneural hemangioma involving the inferior trunk of the brachial plexus [6]. Additional case reports have reported symptom relief with radiotherapy for unresectable hemangiomas [7].

Conclusions

Intraneural hemangiomas, while rare, should be kept in the differential for intraneural lesions. Presenting symptoms may vary and the multiplicity of hemangiomas elsewhere may help narrow the differential.

Additional Information

Disclosures

Human subjects: Consent was obtained by all participants in this study. **Conflicts of interest:** In compliance with the ICMJE uniform disclosure form, all authors declare the following: **Payment/services info:** All authors have declared that no financial support was received from any organization for the submitted work. **Financial relationships:** Leanne L. Seeger declare(s) personal fees from Amgen. Consulting radiologist for Amgen, clinical trials of Denosumab for treating giant cell tumor of bone. **Other relationships:** All authors have declared that there are no other relationships or activities that could appear to have influenced the submitted work.

References

1. Dogramaci Y, Kalaci A, Sevinc TT, Yanat NA: Intraneural hemangioma of the median nerve: a case report. *J Brachial Plex Peripher Nerve*. 2008, 3:5. [10.1186/1749-7221-3-5](https://doi.org/10.1186/1749-7221-3-5)
2. Bacigaluppi S, Fiaschi P, Prior A, Bragazzi NL, Meriadri P, Gennaro S: Intraneural haemangioma of peripheral nerves [Epub]. *Brit J Neurosurg*. 2018, 1-7. [10.1080/02688697.2018.1449803](https://doi.org/10.1080/02688697.2018.1449803)
3. Al-Garnawee M, Najjar M: Case report: median nerve cavernous hemangioma . *Basic Clin Neurosci*. 2017, 8:255-259. [10.18869/nirp.bcn.8.3.255](https://doi.org/10.18869/nirp.bcn.8.3.255)
4. Duzgun S, Ozdemir A, Unlu E, Pekdemir I, Yilanci S, Alhan B: The intraneural hemangioma of the digital nerve: case report. *J Hand Microsurg*. 2013, 5:27-29. [10.1007/s12593-011-0059-2](https://doi.org/10.1007/s12593-011-0059-2)
5. Sommer R: Angioma in peripheral nervous system [Article in German] . *Deutsche Zeitschrift f Chirurgie*. 1922, 173:65-77. Accessed: October 16, 2018: <https://link.springer.com/article/10.1007%2FBF02815674>.
6. Chatillon CE, Guiot MC, Jacques L: Lipomatous, vascular, and chondromatous benign tumors of the peripheral nerves: representative cases and review of the literature. *Neurosurg Focus*. 2007, 22:18. [10.3171/foc.2007.22.6.19](https://doi.org/10.3171/foc.2007.22.6.19)
7. Schild SE, Buskirk SJ, Frick LM, Cupps RE: Radiotherapy for large symptomatic hemangiomas. *Int J Radiat Oncol Biol Phys*. 1991, 21:729-735. [10.1016/0360-3016\(91\)90693-X](https://doi.org/10.1016/0360-3016(91)90693-X)