https://doi.org/10.6065/apem.2142022.011 Ann Pediatr Endocrinol Metab 2022;27:148-152



Annals of Pediatric Endocrinology & Metabolism

Tailored management of life-threatening complications related to severe obesity in a young adult with Prader-Willi syndrome

Min-Sun Kim¹, Jiyeon Kim¹, Joongbum Cho², Sung Yoon Cho¹, Dong-Kyu Jin¹

¹Department of Pediatrics, Samsung Medical Center, Sungkyunkwan University School of Medicine, Seoul, Korea

²Department of Critical Care Medicine, Samsung Medical Center, Sungkyunkwan University School of Medicine, Seoul, Korea

Received: 28 January, 2021 Revised: 15 March, 2021 Accepted: 22 March, 2021

Address for correspondence: Sung Yoon Cho

Department of Pediatrics, Samsung Medical Center, Sungkyunkwan University School of Medicine, 81 Irwon-ro, Gangnam-gu, Seoul 06351, Korea Email: nadri1217@naver.com https://orcid.org/0000-0003-2913-059X

Address for co-correspondence:

Dong-Kyu Jin Department of Pediatrics, Samsung Medical Center, Sungkyunkwan University School of Medicine, 81 Irwon-ro, Gangnam-gu, Seoul, 06351, Korea Email: jindk@samsung.com https://orcid.org/0000-0003-4162-2706 Prader-Willi syndrome (PWS) is characterized by hypotonia, distinctive facial features, hyperphagia, obesity, short stature, hypogonadism, intellectual disability, and behavior problems. Uncontrolled hyperphagia can lead to dangerous food-seeking behavior and with life-threatening obesity. Severe obesity is prone to obstructive sleep apnea (OSA) and can lead to cor pulmonale. This study reports on a case involving a 21-year-old man with PWS who developed OSA due to severe obesity, which led to cor pulmonale, a life-threatening complication. Multidisciplinary care provided in the intensive care unit included weight reduction, ventilation support, antipsychotics, sedative drugs, rehabilitation, and meticulous skin care. The patient did recover. To prevent severe obesity in adults with PWS, hyperphagia must be controlled, and the patient must also be managed by an endocrinologist throughout childhood.

Keywords: Prader-Willi syndrome, Hyperphagia, Obesity, Pulmonary heart disease, Heart failure, Obstructive sleep apnea

Highlights

• PWS patients with severe obesity are predisposed to have cor pulmonale, an alteration in the structure. To prevent severe obesity in adults with PWS, hyperphagia must be controlled through diet, and an endocrinologist must navigate care throughout childhood.

Introduction

Prader-Willi syndrome (PWS) is a multisystem genetic disorder caused by a lack of expression of paternal alleles in the PWS region of chromosome 15q11–13.¹⁾ It has an estimated prevalence of 1 in 10,000–30,000 live births, and the main clinical features are neonatal hypotonia, distinctive facial features, and poor growth in infancy followed by hyperphagia with severe obesity, short stature, hypogonadism, intellectual disability, and behavior problems.²⁾ Weight development in PWS is unique. Body weight is slightly reduced at birth but low or normal during the first 2 years of life due to poor feeding. This period is followed by rapid weight gain, resulting in a weight-for-height index that exceeds the normal range at the age of 10 years in nearly all patients with PWS.^{3,4)}

Obesity-related complications include metabolic syndrome, type 2 diabetes mellitus (DM), septicemia due to skin infections, obstructive sleep apnea (OSA), and hypoventilation.⁵ Morbid obesity often causes OSA, which can reduce oxygen levels in the blood, necessitating supportive devices to increase oxygenation during sleep.⁶ PWS patients with severe obesity are predisposed to have cor pulmonale, an alteration in the structure (e.g., hypertrophy or dilatation) and function of the right ventricle (RV) of the heart caused by a primary disorder

This is an Open Access article distributed under the terms of the Creative Commons Attribution Non-Commercial License (http:// ISSN: 2287-1012[Print] creativecommons.org/licenses/by-nc/4.0) which permits unrestricted non-commercial use, distribution, and reproduction in any medium, provided the original work is properly cited.

of the respiratory system resulting in pulmonary hypertension.⁷⁾ Therefore, severe obesity is the most serious and most common problem that contributes to morbidity and mortality in adults with PWS.²⁾

We describe a case of a 21-year-old male with PWS who presented with the life-threatening complication of cor pulmonale due to marked obesity and OSA whose condition improved with multidisciplinary management, including weight reduction through calorie restriction, diuretics, respiratory support, skin care, and rehabilitation.

Case report

The patient was born by cesarean section at the gestational age of 39 weeks with a birth weight of 3.3 kg (50th –75th). There was no family history of PWS. The patient did not cry at birth and demonstrated poor feeding; he was also diagnosed with bilateral undescended testicles. He became obese at age 4 and showed hyperphagia at age 5. At the age of 8 years old, he visited our hospital and was diagnosed with PWS by methylation polymerase chain reaction. His height and weight were 151 cm (1.06 standard deviation score [SDS]) and 75 kg (3.74 SDS), respectively. He started to receive recombinant growth hormone (rGH) treatment and methylphenidate for attention deficit hyperactivity disorder. Polysomnography revealed OSA, and he underwent a tonsillectomy at the age of 9.

At the age of 15 years old, a cocktail test revealed gonadotropinreleasing hormone deficiency and growth hormone deficiency. However, his parents did not want him to undergo sex hormone treatment. He presented with an uncontrolled glycemic status and osmotic symptoms (polyuria, polydipsia, and polyphagia). He was diagnosed with DM and therefore stopped the rGH therapy and began taking metformin. His body mass index (BMI) was 50.87 kg/m² (weight, 134.5 kg; height, 162.6 cm). At the age of 19 years, he began taking glipizide and long-acting insulin (glargine). Because the patient's oxygen saturation decreased to 50% when he was sleeping, he was advised to apply positive pressure ventilation. However, the patient showed poor compliance. Two-dimensional echocardiography revealed a normal ventricle size and normal systolic function.

At 21 years of age, the patient presented with dyspnea and loss of consciousness. His height and weight were 164 cm and 185.7 kg, respectively (BMI, 69.04 kg/m²). His vitals were as follows: blood pressure, 96/25 mmHg; body temperature, 39 °C; heart rate, 93 beats per minute; respiratory rate, 28 per minute; and oxygen saturation, 63%. According to his mother, he had gained 40 kg in one week and exhibited dyspnea, oliguria (<100 mL/ day), and abdominal distension. On examination, we observed periorbicular cyanosis, respiratory distress, skin ulcers (1×3 cm in size on the left thigh [Fig. 1A] and 0.5×1 cm in size on the right lower arm), and a macular rash on his entire body. Chest x-ray showed cardiomegaly and haziness in the right lung (Fig. 2A). Arterial blood gas analysis revealed a pH of 6.9, PCO₂ of 147, PO₂ of 72.1, and HCO₃ of 29.3. The patient was admitted to the intensive care unit (ICU) after intubation with synchronized intermittent mandatory ventilation (SIMV). Laboratory tests revealed a hemoglobin level of 15 g/dL (13.6-17.4 g/dL), a white blood cell level of 19,620/µL (3,800–10,580/µL), an erythrocyte sedimentation rat of 49 mm/hr (0-22 mm/hr), a C-reactive protein of 2.37 mg/dL (0-0.5 mg/dL), lactic acid of 10.37 mmol/L (0.5-2.2 mmol/L), albumin of 3.8 g/dL (3.5-5.2 g/dL), aspartate aminotransferase/alanine aminotransferase of 51 U/L (0-40 U/L)/59 U/L (0-41 U/L), blood urea nitrogen/creatinine of 34.9 mg/dL (6-23 mg/dL)/0.93 mg/dL (0.7-1.2 mg/dL), a fasting glucose level of 141 mg/dL, a glycosylated hemoglobin (HbA1c) of 8.2%, thyroid stimulating hormone/free T4 of 2.576 uIU/mL (0.55-4.78 uIU/mL)/1.01 ng/dL (0.89-1.8 ng/dL), a Troponin I level of 0.844 ng/mL (0-0.040 ng/mL), creatine kinase-MB of 3.73 ng/mL (0-5 ng/mL), and a pro-B-type natriuretic peptide (proBNP) of 1,904 pg/mL (0-88 pg/mL).

Chest computed tomography revealed bilateral pleural effusion and peribronchial opacity (Fig. 1B). We provided normal saline and noradrenalin for hemodynamic restoration, cefotaxime for septic shock, midazolam and fentanyl for sedation, and physiotherapy. Testing for any respiratory virus was negative. Transesophageal echocardiography revealed a normalsized left ventricle and normal systolic function; however, we noted a dilated RV cavity, decreased RV systolic function, and pulmonary hypertension (RV pressure of 52 mmHg), which suggested right heart failure (RHF). Cor pulmonale

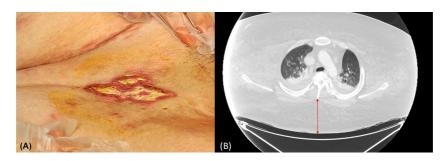

Fig. 1. (A) A skin ulcer on the left thigh. The inguinal area was folded, and a 1×3 -cm-sized ulcer demonstrated a yellowish discharge. (B) Chest contrast computed tomography (CT) at admission. The CT revealed bilateral pleural effusion and peribronchial opacity. The subcutaneous fat (arrow) under the skin on CT was 82.7mm.

was diagnosed. We started a continuous infusion (3 mg/hr) of furosemide to reach a negative balance of input/output (I/O) (negative 1,000–1,500 mL/day) and caloric restriction (1,500 kcal/day). The patient was placed in a special ICU bed with a pressure-relieving mattress and a weighing machine. His positioning was changed every 2 hours for skin care from the first day of hospitalization (HD). We added clindamycin and dressed his wounds daily. On HD 4, we began total parenteral nutrition because of a large volume of gastric regurgitation.

On HD 7, the ventilator mode was changed from volume control (VC) SIMV to pressure-control (PC) SIMV due to repeated bronchoconstriction. By HD 10, the patient had lost 5.8 kg (3.1%) (Fig. 2A). However, pulmonary congestion and pleural effusion did not improve; therefore, the target balance of I/O was adjusted to -1,500-2,000 mL/day. The patient lost 1.8 kg per day, and his lung congestion improved (Fig. 2A). On HD 14, we started enteral nutrition via a nasogastric tube at a rate of 100 mL/day to 1,500 mL/day over 4 weeks (goal: 1,500 kcal/ day, 1,500 mL/day, and 70 g/day of protein) (Fig. 2B). Fluids and electrolytes were corrected daily according to body weight. On HD 28, the patient's weight was 150.6 kg (-35.1 kg), and he was successfully extubated. Oxygen was delivered at a high flow rate of 50 L/min, and the fraction of inspired oxygen (FiO2) was 0.4 via a nasal cannula. As the patient's lung congestion gradually improved, the high flow rate was decreased to 20 L/min.

By HD 35, the high flow was turned off, and biphasic positive airway pressure (BiPAP) was applied only during sleep. The patient was able to receive rehabilitation training while awake to retrain his body to perform basic movements. From this point on, the skin ulcers healed, and any dry crust was removed. On HD 36, the patient was transferred to the general ward, and his weight had decreased to 133 kg (-52.7 kg). On HD 42, oral feeding (1,000 kcal/day) began, and the patient was discharged at a weight of 131.4 kg (-54.3 kg) on HD 49. Before discharge, we educated the patient and his parents regarding drug adherence, diet, oxygen therapy with BiPAP only during sleep, and exercise training for muscle stretching and an active range of motion. He was discharged on the following medications: furosemide at 0.3 mg/kg/day, spironolactone at 0.19 mg/kg/day, metformin at 15.2 mg/kg/day, and insulin at 0.83 IU/kg/day (degludec at 50 IU/day and aspart at 59 IU/day). For 3 years after discharge, the patient has visited the outpatient clinic every 3 months, and he has not been hospitalized. His HbA1c level has been maintained at 8%-9% with metformin (13.3 mg/kg/day) and insulin (degludec at 76 IU/day and aspart at 60 IU/day). He has been continuing oxygen therapy with BiPAP during sleep without congestive hepatopathy or elevation of the proBNP level.

Discussion

This report details a young adult with PWS who suffered from cor pulmonale due to severe obesity. This patient had several obesity-related health problems, including type 2 DM, dyslipidemia, skin ulcers, and OSA. OSA should be suspected when a patient shows excessive daytime sleepiness associated with chronic heavy nocturnal snoring. During sleep, pulmonary arterial pressure is elevated due to an increase in pulmonary resistance resulting from hypoxic vasoconstriction.⁸⁾ Daytime hypoxemia also plays a major role in permanent daytime pulmonary arterial hypertension and RHF, as was the case for

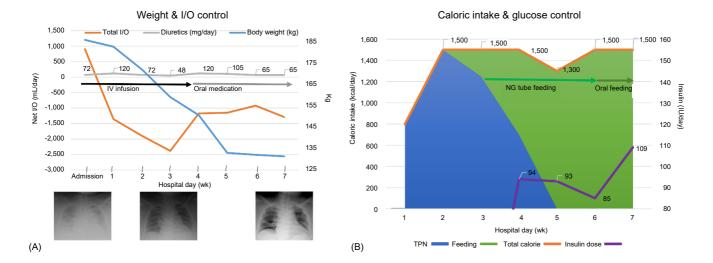

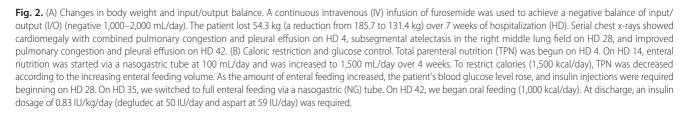

this patient. Cor pulmonale may develop if this is not reversed.⁹⁹ Rapid weight gain, swelling of the ankles, marked shortness of breath, cyanosis, and decreased activity are signs of cardiac decompensation.⁶⁰ Our patient had all these symptoms when he presented to the emergency department. Unrecognized RHF can contribute to pneumonia, reactive airway disease, and sudden death in obese patients with PWS.¹⁰⁾ RHF treatment involves diuretics (most often furosemide) and oxygen therapy.¹¹⁾ We did not use digitalis because our patient did not show left heart failure or arrhythmia.

Our patient was admitted to the ICU and received respiratory support, I/O control, calorie restriction, skin care, rehabilitation training, and nursing assistance. Although his ideal body weight for his height was 60.5 kg, we targeted a 45-kg body weight reduction because he had not experienced any respiratory problems when his body weight was 140 kg 2 years earlier. According to the Harris-Benedict equation,¹²⁾ the basal energy expenditure of a 150-cm tall, 19-year-old male at 100 kg and 47.8 kg should be 3,244 and 1,566 kcal, respectively. Therefore, we set a calorie intake of 1,500 kcal/day for this patient. Extreme caution was used to assure a safe reduction in body weight using laboratory tests and daily body weight measurements. Enteral feeding was initiated according to the relevant guidelines.¹³⁾

In the early phase of the patient's ICU stay, ventilation support for very high airway pressure was a problem in the full sedative state. During mechanical ventilation, the airway pressure tended to be very high due to low respiratory system compliance associated with morbid obesity and repeated bronchoconstriction.¹⁴⁾ On day 7 of mechanical ventilation, the ventilatory mode was changed from VC to PC due to repeated bronchoconstriction. After that, the patient's bronchoconstriction improved.

The patient's severe obesity and accompanying behavioral problems made ICU care difficult. At least 4 nursing staff members were required to control his agitation and irritability, including biting the endotracheal tube, hitting a bed rail, and self-extubation. A sedative drug should be tapered to wean a patient from a ventilator. However, we could not reduce the amount of sedative drugs due to the patient's agitation and irritability. To control aggressive behavior without a sedative effect, we applied aripiprazole (0.1 mg/kg/day). When the patient was aggressive towards the medical staff, we administered a haloperidol (2.5 mg) intramuscular injection. The patient was extubated on HD 28. Collaboration between the pulmonologist, cardiologist, psychiatrist, nurse, nutritionist, and endocrinologist is typically required to manage a severely obese adult patient with PWS.

Research¹¹ on the causes of death in PWS patients reports that respiratory failure (73%) is the main cause in those under 3 years of age. Respiratory failure (49%), choking (12%), and neurologic conditions (12%) are the main causes of death in patients aged 3–12 years. Respiratory failure (25%), cardiac incidents (15%), accidents (15%), and infection (15%) are responsible for death in those aged 12–18 years old. In patients over the age of 18, respiratory failure (26%), cardiac problems (19%), gastrointestinal issues (10%), infection (10%), and obesity

(9%) were noted as causes of death. The annual mortality rate of adults with PWS is approximately 3%, and the average age at death is 33 years.¹⁾ Patients with PWS are being diagnosed at an earlier age, especially during the neonatal period, which allows for the application of early interventions, including rGH therapy and diet control. However, a family should pay attention to the patient's food access during daily life. A comprehensive multidisciplinary approach is needed to avoid obesity through the introduction of a low-calorie and wellbalanced diet together with appropriate psychological and behavioral counselling for the family. Controlling food access does not manage the preoccupation with food-related behaviors in PWS.²⁾ Regular recreational activities are also recommended to distract the patient from the search for food. Rigorous supervision along with restriction of access to food and money and regular exercise can sometimes achieve adequate weight control. However, this approach is ineffective in older PWS patients that were diagnosed after becoming obese. Currently, several clinical trials (e.g., GLP-1 agonists, oxytocin and analogs, diazoxide, and unacylated ghrelin etc.) in PWS patients are ongoing.¹⁵⁾ Above all, each patient requires an individualized approach.

In conclusion, we report on the successful treatment of lifethreatening cor pulmonale due to morbid obesity in a young adult patient with PWS. The multidisciplinary care offered included weight reduction through calorie restriction and diuretics, respiratory support, skin care, and rehabilitation in the ICU. To prevent severe obesity in adults with PWS, hyperphagia must be controlled through diet, and an endocrinologist must navigate care throughout childhood.

Ethical statement

We obtained informed consent from the patient's parents.

Notes

Conflicts of interest: No potential conflict of interest relevant to this article was reported.

Funding: This study was supported by a grant from Samsung Medical Center (GFO3200061#).

Author contribution: Conceptualization: MK, SYC; Data curation: MK; Formal analysis: MK; Methodology: MK, JK; Visualization: MK; Writing - original draft: MK, SYC, DKJ; Writing - review & editing: MK, SYC, DKJ

ORCID

Min-Sun Kim: 0000-0002-7799-3229 Jiyeon Kim: 0000-0002-6612-1732 Joongbum Cho: 0000-0001-5931-7553 Sung Yoon Cho: 0000-0003-2913-059X Dong-Kyu Jin: 0000-0003-4162-2706

References

- 1. Butler MG, Manzardo AM, Heinemann J, Loker C, Loker J. Causes of death in Prader-Willi syndrome: Prader-Willi Syndrome Association (USA) 40-year mortality survey. Genet Med 2017;19:635-42.
- 2. Heymsfield SB, Avena NM, Baier L, Brantley P, Bray GA, Burnett LC, et al. Hyperphagia: current concepts and future directions proceedings of the 2nd international conference on hyperphagia. Obesity (Silver Spring) 2014;22 Suppl 1:S1-17.
- 3. Eiholzer U, l'Allemand D, Zipf WB. Prader-Willi Syndrome as a Model for Obesity. Basel: Karger, 2003.
- 4. Wollmann HA, Schultz U, Grauer ML, Ranke MB. Reference values for height and weight in Prader-Willi syndrome based on 315 patients. Eur J Pediatr 1998;157: 634-42.
- 5. Angulo MA, Butler MG, Cataletto ME. Prader-Willi syndrome: a review of clinical, genetic, and endocrine findings. J Endocrinol Invest 2015;38:1249-63.
- 6. Butler MG, Lee PDK, Whitman BY. Management of Prader-Willi syndrome. 3rd ed. New York: Springer, 2006.
- 7. Vieira JL, Tavora FRF, Sobral MGV, Vasconcelos GG, Almeida GPL, Fernandes JR, et al. Chagas cardiomyopathy in Latin America review. Curr Cardiol Rep 2019;21:8.
- 8. Stoohs R, Guilleminault C. MESAM 4: an ambulatory device for the detection of patients at risk for obstructive sleep apnea syndrome (OSAS). Chest 1992;101:1221-7.

- 9. Jones JB, Wilhoit SC, Findley LJ, Suratt PM. Oxyhemoglobin saturation during sleep in subjects with and without the obesity-hypoventilation syndrome. Chest 1985;88:9-15.
- Brent BN, Berger HJ, Matthay RA, Mahler D, Pytlik L, Zaret BL. Physiologic correlates of right ventricular ejection fraction in chronic obstructive pulmonary disease: a combined radionuclide and hemodynamic study. Am J Cardiol 1982;50:255-62.
- 11. MacNee W, Wathen CG, Flenley DC, Muir AD. The effects of controlled oxygen therapy on ventricular function in patients with stable and decompensated cor pulmonale. Am Rev Respir Dis 1988;137:1289-95.
- 12. Roza AM, Shizgal HM. The Harris Benedict equation reevaluated: resting energy requirements and the body cell mass. Am J Clin Nutr 1984;40:168-82.
- 13. Stroud M, Duncan H, Nightingale J; British Society of Gastroenterology. Guidelines for enteral feeding in adult hospital patients. Gut 2003;52 Suppl 7(Suppl 7):vii1-12.
- 14. Acute Respiratory Distress Syndrome Network, Brower RG, Matthay MA, Morris A, Schoenfeld D, Thompson BT, et al. Ventilation with lower tidal volumes as compared with traditional tidal volumes for acute lung injury and the acute respiratory distress syndrome. N Engl J Med 2000;342:1301-8.
- Crinò A, Fintini D, Bocchini S, Grugni G. Obesity management in Prader-Willi syndrome: current perspectives. Diabetes Metab Syndr Obes 2018;11:579-93.