#### **REVIEW ARTICLE**

# NEOPLASM SEEDING IN BIOPSY TRACT OF THE MUSCULOSKELETAL SYSTEM. A SYSTEMATIC REVIEW

# MARCELO PARENTE OLIVEIRA<sup>1</sup>, PABLO MOURA DE ANDRADE LIMA<sup>2</sup>, HILTON JUSTINO DA SILVA<sup>2</sup>, ROBERTO JOSÉ VIEIRA DE MELLO<sup>2</sup>

## ABSTRACT

To identify, through a systematic literature review, the characteristics of neoplasm seeding in biopsy performed on the musculoskeletal system. We performed a search on PubMed, MEDLINE, LILACS and SciELO from August to October 2010. We included articles that addressed the neoplasm seeding in biopsy performed on the musculoskeletal system. The search was limited to English, Spanish and Portuguese as publication languages, but it was not limited by year of publication. We retrieved 2858 articles, but only seven were selected based on inclusion and exclusion criteria. Other four papers were found in the references of selected articles, totalizing 11 articles that were used to perform this systematic review. Issues may be raised in the literature: age and gender don't seem to influence the occurrence of neoplasm seeding; without resection of the biopsy tract, the possibility of local recurrence is very real; the influence of the type of tumor in the occurrence of neoplasm seeding is uncertain; it is impossible to conclude whether the closed biopsy technique has a lower chance of neoplasm seeding; it is likely that adjuvant chemotherapy has a protective effect against neoplasm seeding; an unfavorable prognosis is expected according to neoplasm seeding results.

**Keywords:** Neoplasm seeding. Biopsy. Sarcoma. Bone neoplasms. Recurrence. Musculoskeletal system.

Citation: Oliveira MP, Lima PMA, Silva HJ, Mello RJV. Neoplasm seeding in biopsy tract of the musculoskeletal system. A systematic review. Acta Ortop Bras. [online]. 2014;22(2):106-10. Available from URL: http://www.scielo.br/aob.

#### INTRODUCTION

The approach to tumors of the musculoskeletal system requires the integration of clinical, laboratory, radiographic and histological aspects for accurate diagnosis and management leading to successful treatment. In this regard, the biopsy is pointed out as a fundamental step, being essential for the definitive diagnosis and to identify the histological pattern of tumor.<sup>1-3</sup> Biopsy must offer adequate and representative tissue samples for accurate diagnosis, without however manipulate excessively the lesion in order to avoid modifying the tumor relationship between anatomical compartments and contamination of surrounding tissues with tumor cells.<sup>2</sup>

Most authors experienced in the treatment of musculoskeletal tumors advocate removal of the biopsy tract at the time of surgical resection of the tumor, arguing that this path is potentially contaminated by tumor cells.<sup>1,4-15</sup> The resection practice along biopsy proves to be much more grounded in an empirical sense than backed up by scientific studies. Still, vague questions are raised in various studies, untested hypotheses emerging. Among them, that the attempt to obtain multiple samples of tissue at biopsy would be associated with increased dissemi-

nation and consequently higher probability of contamination of the biopsy tract.<sup>7</sup> Another empirically widespread issue is that the percutaneous biopsy technique, by involving less manipulation of the tumor tissue, also implies a lower contamination of the biopsy tract.<sup>4,7,16-18</sup> It has also been observed that the contamination of the biopsy path is more frequent in soft tissue sarcomas than in cartilaginous and osseous lesions.<sup>13</sup> it is also believed that neoadjuvant chemotherapy has a protective effect in the control of tumor infiltration in the biopsy site,<sup>17,19</sup> and that this contamination has a negative value in the prognosis of affected patients.<sup>20</sup>

The aim of this systematic literature review is to identify the characteristics of tumor contamination in biopsy path of the musculoskeletal system.

#### **METHODS**

A literature search was performed in PubMed, MEDLINE (1966-1996), MEDLINE (1997-2010), LILACS (Latin American and Caribbean Literature on Health Sciences) and SciELO (Scientific Electronic Library Online) databases from August to October 2010. The search was performed using the intersection of

All the authors declare that there is no potential conflict of interest referring to this article.

1. Universidade Federal do Cariri, Juazeiro do Norte, CE, Brazil.

2. Universidade Federal de Pernambuco, Recife, PE, Brazil.

Work developed at Program of Graduate Studies in Pathology, Health Science Center, Universidade Federal de Pernambuco, Recife, PE, Brazil. Correspondence: Prédio da Pós-Graduação do Centro de Ciências da Saúde (CCS), Av. Prof. Moraes Rego, 1235, térreo, Cidade Universitária, 50670-901, Recife, PE, Brazil. marceloparente03@hotmail.com

Article received in 12/10/2010, approved in 11/16/2011.

keywords found in DeCS (Descriptors in Health Sciences) and MeSH (Medical Subject Headings): neoplasm seeding and biopsy with their counterparts in English and Spanish at all bases. In addition to these descriptors, we carried out a search with the following intersections of free terms, used because of their relevance to the topic studied: biopsy tract AND musculoskeletal tumors; biopsy tract AND musculoskeletal cancer; and biopsy tract AND musculoskeletal neoplasm, with their corresponding terms in English and Spanish on all databases. Were also consulted the references of selected articles for the search of relevant articles. All articles that addressed tumor contamination in the biopsy tract in musculoskeletal system were also included. Articles that addressed tumoral contamination tumor in tract biopsy performed on systems other than the musculoskeletal, and articles that addressed contamination occurred in tumor sites other than the biopsy tract were excluded. Limits were used for articles in English. Spanish and Portuguese languages. No limits on publication date were used.

### RESULTS

A total of 2,858 articles were retrieved, of which 2,684 were excluded by their title, since they were not adequate to the subject under study or by being duplicated in the databases, leaving 174 papers selected for summary reading. From reading the abstract, 35 articles were selected for full text reading. Of these 35 articles, only seven were selected by inclusion and exclusion criteria. Additional four articles not retrieved through the databases were also selected, but were found in the references of included articles and selected due to their relevance to the study. (Figure 1) Thus, 11 articles were selected to this systematic review. (Tables 1 and 2) Of the 11 articles, seven are case reports.<sup>16,19-24</sup> (Table 1) and four articles are retrospective, cohort or prospective studies.<sup>13,17,18,25</sup> (Table 2)

For a better presentation of the results, the articles were divided into two tables. In Table 1 the variables presented are: author, year of publication, number of cases, age, gender, tumor site, type of tumor, biopsy technique, definition of contamination criteria, the time interval between biopsy and contamination diagnosis, and follow up. In Table 2 are presented the variables author, year of publication, number of cases in the sample, type of tumor, biopsy technique, chemotherapy applied, total sample contamination, contamination according to the biopsy technique, contamination according to chemotherapy and definition of contamination criteria.

#### DISCUSSION

The first thing to note is the low number of studies in the literature studying the contamination of the biopsy tract by tumor cells in the musculoskeletal system. The heterogeneity of articles does not allow the application of statistical analysis (meta-analysis). In an attempt to trace the profile of patients with contamination of the biopsy tract, it is observed that the case reports addressed 10 cases of contamination of the biopsy tract in the musculoskeletal system. For these cases, the age ranged from 7<sup>23</sup> to 74 years old.<sup>22</sup> Eight male patients<sup>16,19-24</sup> and two female patients<sup>19</sup> have been reported. In cohort studies, it is observed that it is not possible to explore the epidemiological characteristics regarding to age and gen-Acta Ortop Bras. 2014;22(2):106-10

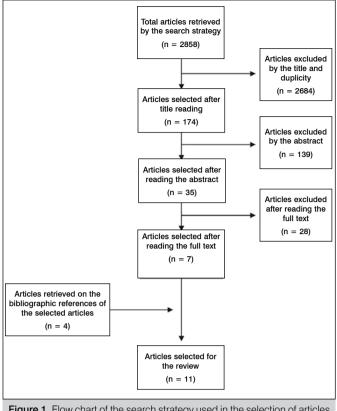

Figure 1. Flow chart of the search strategy used in the selection of articles for the systematic review.

der, since the authors report these data only for the overall group, not being possible to distinguish between patients who did show and those who showed no contamination of the biopsy tract. These observations reinforce what is perceived in the orthopedic oncology clinical practice, as the literature does not support the possibility of the variables gender or age to influence the occurrence of contamination in the biopsy tract. The perception that the biopsy tract may be contaminated seems to have been reinforced among the orthopedic community with the work of Cannon and Dyson<sup>15</sup>, who reported a statistically significant lower occurrence of local tumor recurrence where the biopsy tract performed by open technique technical was resected, compared with cases in which it was not resected. It is observed that in none of the 10 cases reported in the selected articles the biopsy tract had been resected. All cases evolved to local relapses.<sup>16,19-24</sup> In articles on cohort studies, the work of Kaffenberg et al.<sup>18</sup> and Saghieh et al.<sup>25</sup> the biopsy tract was not removed in any of the patients studied, and there was no local tumor recurrence. In the works of Mohana et al.<sup>17</sup> and Ribeiro et al.<sup>13</sup> all biopsy tracts were removed, and presence or absence of local recurrence was not reported. However, in the work of Mohana et al.<sup>17</sup> five of 26 patients (19.2%) were contaminated in the biopsy tract. On the other hand, on the work by Ribeiro et al.<sup>13</sup> contamination occurred in 25 patients (32%). It is observed by analyzing the literature, that the possibility of local recurrence on unremoved biopsy tract is guite real, the practice of not resecting the biopsy tract appearing not at all safe, despite otherwise shown by Kaffenberg et al.<sup>18</sup> and Saghieh et al.<sup>25</sup>

Author/year Reference	Nº of cases	Age in years	Gender	Tumor location	Type of tumor	Biopsy technique	Criteria for definition of contamination	СТ	ΔΤ	Follow up
Citron <i>et al.</i> , <sup>21</sup> 1984	01	53	М	Lung	Small cell lung carcinoma	Percutaneous <sup>a</sup>	Histology of subcutaneous lesion in biopsy site	Yes⁵	14 months	Disseminated disease
Ginaldi e Williams, <sup>22</sup> 1985	01	74	М	Lymphatic system	non-Hodgkin Lymphoma	Percutaneous <sup>a</sup>	Histology of lesion in biopsy site	No	11 months	Disseminated disease
Davies, et al.,16 1993	01	18	М	Femur distal	Osteosarcoma	Percutaneous Histology of nodular lesion in biopsy site		Yes	18 months	NI
Schwartz e Spengler, <sup>19</sup> 1997	03	49	F	Pelvis	Fibro sarcoma	Percutaneous	Tumor histology in the biopsy tract region	No	37 months	NI
		44	F	L4	Pleomorphic skeletal sarcoma	Percutaneous	Histology de satellite tumors along the biopsy tract	Yes℃	15 months	NI
		56	М	L2	Chordoma	Percutaneous	Histology of relapse tumor on biopsy tract	Yes <sup>d</sup>	21 months	NI
lemsawatdikul <i>et al.,<sup>23</sup></i> 2005	01	7	М	Multifocal	Osteosarcoma	Open	Histology of recurring tumor along the biopsy tract	No	NI	Disseminated disease
Fowler, <i>et al.</i> , <sup>24</sup> 2008	02	48	М	Lymphatic system	Follicular Lymphoma	NIª	Edema and pain in biopsy site. Biopsy revealed follicular lymphoma	No	10 days	Death
		57	М	Lymphatic system	B cell Lymphoma	NIª	Histology of lesion in biopsy site	NIe	6 months	NI
Zoccali <i>et al.</i> , <sup>20</sup> 2009	01	47	М	L4	Chondrosarcoma	Percutaneous	Infiltration in the tract detected by NMR	No	1 month	Disseminated disease

CT: Chemotherapy; At: time interval between biopsy and tract contamination diagnosis; NI: Not informed; M: Male; F: Female; NMR: Nuclear magnetic resonance; L2: second lumbar vertebra; L4: fourth lumbar vertebra; CT: computed tomography. <sup>a</sup> Bone biopsy for staging performed. <sup>b</sup> Underwent CT for treatment of small cell lung carcinoma. <sup>c</sup> Underwent radiotherapy and CT for misdiagnosed adenocarcinoma. <sup>e</sup> Underwent CT for treatment of lymphoma. Patient had two biopsies, one before and one after CT, not being clear which one caused tract contamination.

Table 2. Cohort studies regarding contamination of the biopsy tract of the musculoskeletal system according to the literature.									
Author/year Reference	№ of cases	Type of tumor	Biopsy technique	Ct	Total contamination in sample	Contamination according to biopsy technique	Contamination according to ct	Criteria to define contamination	
Mohana <i>et al.</i> , 2007 <sup>17</sup>	26	Osteosarcoma	Open 6	Yes <sup>a</sup> 24	5 / 26	Open 2/6 (33.3%)	Yes 3/24 (12.5%)	Histological study of biopsy tract routinely removed	
			Percutaneous 20	No 2	(19,2%)	Percutaneous 3/20 (15%)	No 2/2 (100%)	during tumor resection	
Ribeiro <i>et al.</i> , 2009 <sup>13</sup>	25	Bone and soft part tumors	Open 7	NI	8 / 25 (32%)	Open 4/7 (57.1%)	-	Histological study of biopsy tract routinely removed during tumor resection	
			Percutaneous 18 <sup>b</sup>			Percutaneous 4/18 (22.2%)			
Kaffenberg, Wakely Jr and Mayerson, 2010 <sup>18</sup>	20	Bone and soft part tumors	Open 0	Data does not allow	0	Open -	. <u>-</u>	No local remission in non- removed biopsy tract	
			Percutaneous 20	analysis <sup>c</sup>		Closed 0			
Saghieh <i>et al.</i> , 2010 <sup>25</sup>	10	Osteosarcoma and Ewing´s Tumor	Open	Yes		Open	Yes	No local remission in non- removed biopsy tract	
			Percutaneous 10	10 No 0	0	Closed 0	0 No -		

CT: Neoadjuvant chemotherapy; NI: Not informed. <sup>a</sup> Of five cases with contamination, two did not receive neoadjuvant CT due to large tumor extension; 3 were given chemotherapy, but showed poor response. There was no contamination in any case with good response to CT.<sup>b</sup> All bone tumors underwent percutaneous biopsy and all soft tissue tumors open biopsy by mini-incisions.<sup>c</sup> authors did not provide clear information about CT, just claim that 16 (80%) of 20 patients received adjuvant and / or neoadjuvant CT

Some authors believe that the percutaneous biopsy technique, by involving less manipulation of tumor tissue, implies in a lower occurrence of contamination in the tract.<sup>4,7,9</sup> When analyzing the studies surveyed for this systematic review, it is observed that of 10 reported cases, percutaneous biopsy was performed in seven, <sup>16,19-22</sup> open in one case<sup>23</sup> and in two others the biopsy technique was not informed.<sup>24</sup> Regarding cohort studies, the work of Mohana et al.<sup>17</sup> reported the occurrence

of two cases of contamination in six open biopsies (33.3%) and three contaminations in 20 cases of percutaneous biopsy (15%). No reference was made to the criteria for choosing the biopsy technique, as it was not informed whether the two groups were homogenous. Although many authors believe that the percutaneous biopsy technique has a lower risk of contamination of its path when compared to the open technique, no statistical method was used to test this hypothesis.

In the study by Ribeiro et al.13 four contaminations occurred in seven open biopsies (57.1%) and four in 18 percutaneous (22.2%). The authors also did not perform statistical tests to assess the significance of these differences. It is emphasized that in this work bone tumors and soft tissue tumors were studied, and all bone tumors underwent percutaneous biopsy and all soft tissue tumors underwent open biopsy through mini incisions. Thus, comparing the incidence of contamination between open and percutaneous techniques in this study, it should be noted that the biopsy technique of choice was different for the different types of tumor, making two very heterogeneous groups. In the study of Kaffenberg et al.<sup>18</sup> and in Saghieh et al.<sup>25</sup> all biopsies were performed by percutaneous technique. In these two studies there has been no contamination in the biopsy tract. Although there is a perception that with the percutaneous technique the chance of contamination is lower, the heterogeneity between studies and the possibility of methodological flaws prevent an accurate conclusion. The main aspect shown in the literature is that tumor contamination in biopsy tract is real even in biopsies performed by percutaneous techniques, reinforcing the need for removal of the path during tumor resection.

Another issue raised in the literature is the influence of tumor type on the occurrence of tumor contamination in the biopsy tract.<sup>13,26</sup> In the ten reported cases, there is a very wide variety in the types of tumors: two cases of osteosarcoma, 13,26 one case of chondrosarcoma,20 one case of fibrosarcoma,19 one case of pleomorphic sarcoma,<sup>19</sup> one case of chordoma,<sup>19</sup> three cases of linfoma<sup>22,24</sup> and a case of small cell lung carcinoma<sup>21</sup>. In these last four types, a bone biopsy for staging the primary tumor was performed. Regarding the cohort articles, Mohana et al.,17 studied osteosarcoma cases and found five contaminations (19.2%) in 26 cases. Moreover, the study of Saghieh et al., in which 25 cases of osteosarcoma and Ewing's sarcoma were analyzed, no contamination occurred. In the work of Kaffenberg et al.,<sup>18</sup> who analyzed various soft tissue and bone tumors reported no contamination. Ribeiro et al.,13 who also studied bone and soft tissue tumors, found four contaminations (57.1%) in seven soft tissue tumors; and four contaminations (22.2%) in 18 bone tumors. The latter authors suggest that the greater cellularity and smaller amount of matrix, characteristics of soft tissue sarcomas, are related to greater cell spreading compared with bone tumors. It is noteworthy, however, that no statistical test was performed to evaluate the significance of this difference. From the foregoing, it is clear the uncertainty about the influence of the type of tumor on the occurrence of tumor contamination in the biopsy tract in the musculoskeletal system. The great heterogeneity among the studies does not allow a more detailed comparison.

Over the last decades, the treatment of tumors of the musculoskeletal system has been greatly influenced by adjuvant methods. Chemotherapy has been shown to be an effective method in the treatment of some bone tumors, particularly osteosarcoma and Ewing's sarcoma, accounting for a historic change in the prognosis of these tumors, which became more favorable after the introduction of this therapeutic modality.<sup>14,27,28</sup> The neoadjuvant chemotherapy administered before surgical resection of the tumor aims to induce tumor regression, allowing a surgical treatment with a lower functional impairment,<sup>27,29</sup> and reduce tumor spread at surgery. Some authors believe that chemotherapy has a protective effect in the control of tumor infiltration in the biopsy site.<sup>17,19</sup> On this issue, the first aspect to be considered is the time that chemotherapy would be administered to have a protective effect. The second issue is that not all tumor types benefit from this therapy. Thus, the study of this protective effect would be unique for tumors amenable to chemotherapy. Furthermore, the sensitivity to chemotherapy is a complex issue with wide variation in the response to each individual patient and for each chemotherapy approach.<sup>26-28,30</sup> Another issue is that at different times studies used different chemotherapy protocols, also effectively different, making dificult the analysis and comparison between studies.

By observing this effect of chemotherapy by evaluation of the work selected in this systematic review, we find it extremely difficult to extract the information from the articles. In the seven case reports, in general, the authors did not provide clear information on the administration of chemotherapy. In the 10 cases reported, chemotherapy was not administered in the period between biopsy and the contamination diagnosis in five patients.<sup>19,20,22-24</sup> In two cases treatment chemotherapy for the primary tumor was done, being one case of osteossarcoma<sup>16</sup> and one case of small cell lung carcinoma.<sup>21</sup> In two other cases, chemotherapy was administered in order to treat a tumor which was misdiagnosed.<sup>19</sup> Thus, given the imprecise efficacy of the chemotherapy protocol employed in these two cases it is impossible to conclude on the possible role of chemotherapy in protecting - or not the tumor contamination . Finally, it is not possible to analyze the role of chemotherapy in one case reported by Fowler et al.<sup>24</sup> because the patient underwent two biopsies, one before and one after chemotherapy treatment, being not clear in which of them tract contamination occurred. Thus, effectively, only two of the 10 cases reported could likely benefit from chemotherapy protective effect.<sup>16</sup> In cohort studies, the paper from Ribeiro et al.<sup>13</sup> does not report on the administration of chemotherapy or not, and data from Kaffenberg et al.<sup>18</sup> does not allow any analysis, since the authors state that only 16 (80%) of 20 patients received adjuvant and/ or neoadjuvant chemotherapy, without further details . Mohana et al.<sup>17</sup> observed that the occurrence of tumor contamination in patients receiving neoadjuvant chemotherapy was 12.5% (three of 24 cases). In this study, the two only cases which did not receive neoadjuvant chemotherapy, due to their large tumors, presented with contamination on the biopsy tract. It is noteworthy, however, that the three patients who received neoadjuvant chemotherapy and presented contamination showed a poor response to chemotherapy. In the study of Saghieh et al.,<sup>25</sup> in which neoadjuvant chemotherapy was given to all patients, there was no contamination in the biopsy tract. The studies reveal that although limitations may hinder the assessment of the protective effect of chemotherapy against tumor contamination, the observations of the outcomes of Mohana et al.<sup>17</sup> and Saghieh et al.<sup>25</sup> seem to reinforce the idea that this therapy modality exerts some protective effect against the occurrence of this complication, although other not controlled variables in these studies may jeopardize this conclusion.

Regarding the prognosis, of 10 cases reported five did not inform follow up.<sup>16,19,24</sup> One patient died<sup>24</sup> and four evolved with spreading of the disease.<sup>20-23</sup> Of the cohort studies, the two

studies in which occurred contamination do not mention follow up.<sup>13,17</sup> Although cohort papers do not reinforce this hypothesis, not because they oppose to it, but they do not provide the information, the cases reported in the literature show a strong tendency to the belief that contamination the biopsy tract implies an unfavorable prognosis.

Regarding the criteria for defining contamination, it is observed that most authors used histopathology methods.<sup>13,16,17,19,21-24</sup> Well recalled by Ribeiro *et al.*,<sup>13</sup> when studying biopsy tracts by histopathology methods, a major issue is whether it is possible to pinpoint the location where the biopsy instrument has previously passed through. For this, the authors have suggested the use of local histology alterations, secondary to the aggression promoted by biopsy to the tissue as a marker of the site of biopsy histology. One aspect that deserves to be recalled is that none of the studies analyzed points out tumor staging as an important factor for contamination in the biopsy tract. Moreover, the range of variables that can interfere with presence or absence of contamination were not or could not be controlled in these studies, making difficult to draw further conclusions.

Several points can be considered regarding the selected works, including the lack of studies with better methodological design. The difficulties seem to be related to the fact that the relati-

ve rarity of tumors of the musculoskeletal system and thus, the limitation of samples, the heterogeneity of these tumors and the large number of variables that may interfere with the contamination of biopsy tract by tumor cells. Certainly, these are issues that hinder studies with better methodologies, with standardization of samples and variables control.

#### FINAL CONSIDERATIONS

The characteristics of tumor contamination in the biopsy tract in the musculoskeletal system are quite inaccurate according to the literature, although some questions may be raised:

- Age and gender seem to have no influence on the occurrence of this complication;
- In the absence of resection in the biopsy tract, the possibility of local recurrence is quite real;
- It is uncertain the influence of the tumor type on the occurrence of contamination;
- It is not possible to conclude with certainty whether the percutaneous biopsy technique has a lower chance of contamination;
- It is likely that chemotherapy has a protective effect against tumor contamination in the biopsy tract;
- It is expected that patients presenting contamination along biopsy tract evolve with an unfavorable prognosis.

#### REFERENCES

- Chojniak R, Isberner RK, Viana LM, Yu LS, Aita AA, Soares FA. Computed tomography guided needle biopsy: experience from 1,300 procedures. São Paulo Med J. 2006;124(1):10-4.
- Siqueira KL, Viola DCM, Jesus-Garcia R, Gracitelli GC. Correlação do tipo de biópsia e sua validade diagnóstica nos tumores músculo-esqueléticos em distintas topografias. Rev Bras Ortop. 2008;43(1/2):7-14.
- Ilaslan H, Schils J, Nageotte W, Lietman SA, Sundaram M. Clinical presentation and imaging of bone and soft-tissue sarcomas. Cleve Clin J Med. 2010;77(Suppl):S2-7.
- Moore TM, Meyers MH, Patzakis MJ, Terry R, Harvey JP Jr. Closed biopsy of musculoskeletal lesions. J Bone Joint Surg Am. 1979;61(3):375-80.
- Enneking WF. The issue of the biopsy. J Bone Joint Surg Am. 1982;64(8): 1119-20.
  Mankin HJ, Lange TA, Spanier SS. The hazards of biopsy in patients with malignant
- Mankin HJ, Lange TA, spanler SS. The nazaros of biopsy in patients with malignant primary bone and soft-tissue tumors. J Bone Joint Surg Am. 1982;64(8):1121-7.
- Simon MA, Biermann JS. Biopsy of bone and soft-tissue lesions. J Bone Joint Surg Am. 1993;75(4):616-21.
- Cassone AE, Barbi-Gonçalves JC, Aguiar S. Eficácia da biópsia com agulha nos tumores ósseos. Rev Bras Ortop. 1996;31(11): 891-4.
- 9. David A, Rios AR, Tarrago RP, Dalmina V. Biópsia com agulha nos tumores ósseos. Rev Bras Ortop. 1996;31(1):89-92.
- Mankin HJ, Mankin CJ, Simon MA. The hazards of the biopsy, revisited. Members of the Musculoskeletal Tumor Society. J Bone Joint Surg Am. 1996;78(5):656-63.
- Skrzynski MC, Biermann JS, Montag A, Simon MA. Diagnostic accuracy and charge-savings of outpatient core needle biopsy compared with open biopsy of musculoskeletal tumors. J Bone Joint Surg Am. 1996;78(5):644-9.
- Etchebehere M, Camargo OP, Croci AT, Oliveira CRCM, Baptista AM. O papel da biópsia percutânea prévia no diagnóstico histológico definitivo na suspeita de lesões cartilaginosas malignas do esqueleto. Rev Bras Ortop. 1999;34(1):77-80.
- Ribeiro MB, Oliveira CRG, Filippi RZ, Baptista AM, Caiero MT, Saito CF, et al. Estudo histopatológico do trajeto de biópsia de tumores musculoesqueléticos malignos. Acta Ortop Bras. 2009;17(5):279-81.
- Lietman SA, Joyce MJ. Bone sarcomas: Overview of management, with a focus on surgical treatment considerations. Cleve Clin J Med. 2010;77(Suppl 1):S8-12.
- Cannon SR, Dyson PHP. Relationship of the site of open biopsy of malignant bone tumours to local recurrence following resection and prosthetic replacement. J Bone Joint Surg Br. 1987;69:492.
- 16. Davies NM, Livesley PJ, Cannon SR. Recurrence of an osteosarcoma in a

needle biopsy track. J Bone Joint Surg Br. 1993;75(6):977-8.

- Mohana R, Faisham W, Zulmi W, Nawfar AS, Effat O, Salzihan MS. The incidence of malignant infiltration in the biopsy tract of osteosarcoma. Malays Orthop J. 2007;1:7-10.
- Kaffenberger BH, Wakely PE Jr, Mayerson JL. Local recurrence rate of fine--needle aspiration biopsy in primary high-grade sarcomas. J Surg Oncol. 2010;101(7):618-21.
- Schwartz HS, Spengler DM. Needle tract recurrences after closed biopsy for sarcoma: three cases and review of the literature. Ann Surg Oncol. 1997;4(3):228-36.
- Zoccali C, Prencipe U, Erba F, Vidiri A, Filippo F. Biopsy can determinate tumoral contamination: a case report of chondrosarcoma. Eur J Radiol Extra. 2009;72:79-81.
- Citron ML, Krasnow SH, Grant C, Cohen MH. Tumor seeding associated with bone marrow aspiration and biopsy. Arch Intern Med. 1984;144(1):177.
- Ginaldi S, Williams CD. Seeding of malignant lymphoma along the tract after bone marrow biopsy. South Med J. 1985;78(8):1007-8.
- Iemsawatdikul K, Gooding CA, Twomey EL, Kim GE, Goldsby RE, Cohen I, et al. Seeding of osteosarcoma in the biopsy tract of a patient with multifocal osteosarcoma. Pediatr Radiol. 2005;35(7):717-21.
- 24. Fowler N, Asatiani E, Cheson B. Needle tract seeding after bone marrow biopsy in non-Hodgkin lymphoma. Leuk Lymphoma. 2008;49(1):156-8.
- 25. Saghieh S, Masrouha KZ, Musallam KM, Mahfouz R, Abboud M, Khoury NJ, et al. The risk of local recurrence along the core-needle biopsy tract in patients with bone sarcomas. Iowa Orthop J. 2010;30:80-3.
- 26. Jesus-Garcia Filho R. Tumores osteoblásticos: Osteossarcoma. In: Diniz T e Jesus-Garcia Filho R. Clínica ortopédica da SBOT: tumores ósseos e sarcomas dos tecidos moles. Rio de Janeiro: Guanabara; 2009. p. 32-41.
- Heck Jr RK, Carnesale PG. Princípios gerais de tumores. In: Canale ST, editor. Cirurgia Ortopédica de Campbell. 10<sup>a</sup> ed. Barueri, SP: Manole, 2006. p.733-91.
- Wesolowski R, Budd GT. Use of chemotherapy for patients with bone and soft-tissue sarcomas. Cleve Clin J Med. 2010;77(Suppl 1):S23-6.
- 29. Malawer M, Buch R, Reaman G, Priebat D, Potter B, Khurana J, et al. Impact of two cycles of preoperative chemotherapy with intraarterial cisplatin and intravenous doxorubicin on the choice of surgical procedure for high-grade bone sarcomas of the extremities. Clin Orthop Relat Res. 1991;(270):214-22.
- 30. Huvos AG, Rosen G, Marcove RC. Primary osteogenic sarcoma: pathologic aspects in 20 patients after treatment with chemotherapy en bloc resection, and prosthetic bone replacement. Arch Pathol Lab Med. 1977;101(1):14-8.