

REVIEW

Open Access

Functional tissue engineering of ligament healing

Shan-Ling Hsu^{1,2}, Rui Liang^{†1} and Savio LY Woo^{*1}

Abstract

Ligaments and tendons are dense connective tissues that are important in transmitting forces and facilitate joint articulation in the musculoskeletal system. Their injury frequency is high especially for those that are functional important, like the anterior cruciate ligament (ACL) and medial collateral ligament (MCL) of the knee as well as the glenohumeral ligaments and the rotator cuff tendons of the shoulder. Because the healing responses are different in these ligaments and tendons after injury, the consequences and treatments are tissue- and site-specific. In this review, we will elaborate on the injuries of the knee ligaments as well as using functional tissue engineering (FTE) approaches to improve their healing. Specifically, the ACL of knee has limited capability to heal, and results of non-surgical management of its midsubstance rupture have been poor. Consequently, surgical reconstruction of the ACL is regularly performed to gain knee stability. However, the long-term results are not satisfactory besides the numerous complications accompanied with the surgeries. With the rapid development of FTE, there is a renewed interest in revisiting ACL healing. Approaches such as using growth factors, stem cells and scaffolds have been widely investigated. In this article, the biology of normal and healing ligaments is first reviewed, followed by a discussion on the issues related to the treatment of ACL injuries. Afterwards, current promising FTE methods are presented for the treatment of ligament injuries, including the use of growth factors, gene delivery, and cell therapy with a particular emphasis on the use of ECM bioscaffolds. The challenging areas are listed in the future direction that suggests where collection of energy could be placed in order to restore the injured ligaments and tendons structurally and functionally.

Introduction

Ligaments and tendons are important structures that are designed to transmit forces and facilitate joint articulation in the musculoskeletal system. As such, these tissues are frequently injured during sports and work related activities. In the case when the anterior cruciate ligament (ACL) and medial collateral ligament (MCL) of the knee as well as the glenohumeral ligaments and the rotator cuff tendons of the shoulder are torn, the respective joints can become functionally disabled while the soft tissue in and around the joints including the cartilage, menisci, and others can be predisposed to damage. In severe cases, ligament and tendon injuries can bring on the early symptoms of osteoarthritis.

The healing responses following injuries to different ligaments and the consequences can vary greatly. The ACL of knee has limited capability to heal, and the results of non-surgical management of its midsubstance rupture have

been poor[1,2]. Consequently, surgical reconstruction of the ACL using tissue autografts, such as the bone-patellar tendon-bone (BPTB) or hamstrings tendon (HTs), and soft tissue allografts is regularly performed to gain knee stability. However, there are complications coming with these reconstruction surgeries that include the donor site morbidity, extensor deficit of the knee, degeneration of tissue replacement graft, hamstring muscle weakness, bone tunnel enlargement and other side effects[3-12]. In spite of significant efforts being made to improve the surgical procedures for ACL reconstruction during the last twenty years, many patients still develop osteoarthritis early in the long term[13,14].

Extra-articular ligaments such as the MCL of the knee have a high propensity for healing without surgical management[15-20]. Their structural properties based on tensile testing of the femur-MCL-tibia complex (FMTC), can be restored within weeks, and as a result, patients can return to work and sports quickly with functional treatment using splints or braces. Nevertheless, laboratory studies has discovered that the mechanical properties, histomorphological appearance, and biochemical composition of these healed MCL remain poor when compared

* Correspondence: ddecenzo@pitt.edu

¹ Musculoskeletal Research Center, Department of Bioengineering, Swanson School of Engineering, University of Pittsburgh, Pittsburgh, PA, USA

[†] Contributed equally

Full list of author information is available at the end of the article

to those of the normal MCL[18,21-25]. With the availability of functional tissue engineering (FTE) and the promising use of growth factors, stem cells, and bioscaffolds, research work to improve the tissue quality has been done, especially by means of good animal models such as the rabbit, dog and goat[26]. Much has been learnt about the healing process as well as the potential for extending the novel methods to the healing of other ligaments and tendons including the ACL. Consequently, there is a renewed interest in revisiting ACL healing in order to avoid some of the complications resulted from surgical reconstruction.

In this article, we will first briefly review the biology of normal and healing ligaments and tendons, and then focus on the issues related to the treatment of ACL injuries. Afterwards, we move on to the presentation of promising FTE methods for the treatment of ligament injuries, including the use of growth factors, gene delivery, and cell therapy, but a particular emphasis will be placed on the use of ECM bioscaffolds. To conclude, we will outline some challenging areas and suggest where we should put our energy in order to closely restore the structure and function of injured ligaments and tendons to their pre-injury levels.

Normal and Healing Ligaments and Tendons

Ligaments and tendons are dense connective tissue that connect bone to bone and bone to muscle, respectively. These tissues are relatively hypocellular, as well as hypovascular[27-30]. Collagen fibers are the primary matrix structure, and approximately 70% to 80% of the dry weight of normal tendon or ligament is composed of type I collagen, which is primarily responsible for the stiffness and strength of these tissues. The collagen fibrils that are subunits of collagen fibers are surrounded by extrafibrillar matrix, such as water (65% to 70% of the total weight), elastin (5% to 7% of the dry weight), proteoglycans, and glycolipids[31,32]. Fibroblasts are the predominant cell type and are arranged in rows between bundles of parallel arranged collagen fibrils (Fig. 1). There are also minor types of collagen, including types III, V, X, XI, and XII[33-36]. Type III collagen is responsible for ligament and tendon repair [35] whereas type V collagen is believed to exist in association with type I collagen to regulate the collagen fibril diameter[37,38]. Other collagens such as types XII and XIV, called fibril-associated collagens with interrupted triple helices (FACITs), are localized to the surface of the fibrils[34]. Type XII collagen is thought to provide specific bridges between fibrils and other matrix components, such as decorin and fibromodulin[36] while type XIV collagen is involved in linear fibril growth[39]. Other molecules involved in collagen fibril assembly are a group of small leucine-rich proteoglycans (SLRPs), such as decorin, lumican, biglycan, and fibromodulin[37,40-

44]. On the other hand, even though the morphological appearances of ligaments and tendons are similar to each other, there are substantial and important differences in terms of their biochemistry, hence their biomechanical properties[30,45-47].

Generally, ligaments and tendons are metabolically active with incessant cell renewal and matrix turnover albeit at a relatively slow rate[47]. Therefore, after injury, ligaments and tendons heal at a slower rate than most other soft tissue because of their hypovascularity as well as hypocellularity. Further, their environment would have profound effects on their healing capabilities. For extra-articular ligaments, such as the MCL, the healing is spontaneous and classical. It can be divided into 4 overlapping phases: Phase I is featured by initial bleeding and blood filled into the gap with hemostasis during the initial 72 hours. A hematoma is developed to bridge the torn ends. This area is then infiltrated by inflammatory cells including monocytes, leukocytes, and macrophages that secrete cytokines and growth factors to start the healing process. Phase II, the cellular proliferation phase, is featured by inflammation reaction and granulation tissue formation with the arrival of fibroblasts that slowly populate the injured area and synthesize type III collagen and, to a lesser extent, type I collagen. Phase III has cell proliferation and matrix deposition forming a vascular neo-ligament, while phase IV is featured by the organization of collagenous tissue to be arranged along the functional axis of the ligament as well as synthesis of higher proportion of type I collagen and then long-term remodeling[21].

Investigators have discovered that various cytokines are produced by the infiltrating cells. These endogenous growth factors such as platelet-derived growth factor (PDGF) and transforming growth factor beta (TGF- β) are present in high concentrations during Phase I and II. Studies found that after the initial surge, the level of growth factors started to decrease to baseline level from 2 to 3 weeks of healing[48,49]. Such temporal growth factor responses at the initial phases of ligament healing are critical for the filling of tissue defect with neo-tissue and thereafter the restoration of function.

Knowledge on the mechanisms of ligamentous tissue healing has been accruing rapidly through intense studies, which will no doubt benefit the treatment of injured ligaments through properly designed functional tissue engineering approaches.

Issues Relating to Healing of the Anterior Cruciate Ligament (ACL)

In the case of the ACL, however, the manner of its healing is entirely different from those described above. Following injury, the thin synovial sheath of ACL is disrupted, and blood dissipates in the synovial fluid, making the for-

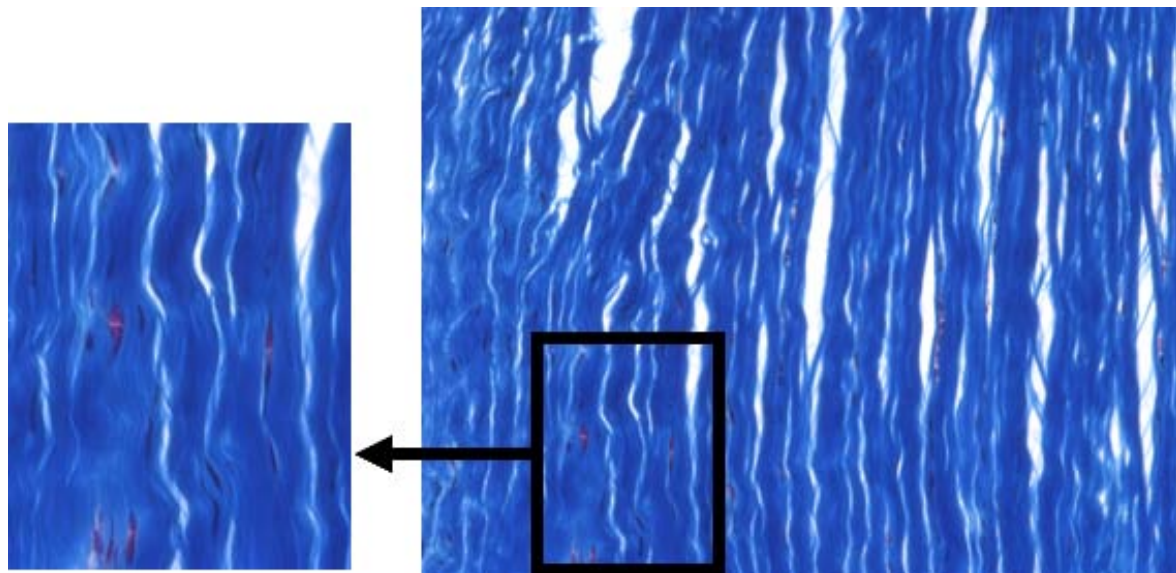

Figure 1 Histological image of rabbit medial collateral ligament showing highly organized collagen fibers and the spindle shaped fibroblasts (Masson's Trichrome staining at a magnification of 200 \times).

mation of a localized hematoma difficult. With such a lack of supply of cytokines and growth factors and a low supply of reparative cells at the injury site, the ability for a torn ACL to heal becomes limited[50-52]. In addition, its torn ends retract significantly because of the high residual strain existed in the intact ACL, making the bridging of the gap even more difficult[52]. Biologically, it is also found that the properties of ACL fibroblasts are different from those derived from other ligaments. They have comparatively low mobility, low proliferation and metabolic activities as well as low matrix production tendencies[53-55]. The cells actually further exhibit higher matrix metalloproteinases (MMPs) activities and poor adhesive strength[56,57]. With all these factors added to the local environmental constraints, the intra-articular ACL rupture, especially at midsubstance, failed to heal on its own.

Clinically, primary repair of ACL using sutures began with A.W. Mayo in 1903 and then followed by O'Donoghue, Feagin, and many others[58-61]. Overall, the results had not been encouraging as they were not different from conservative treatment[59,62-67]. As much as 70% of the patients had knee instability[59,65,67]. Therefore, ACL reconstruction using autografts and allografts has become popular for a treatment. It is estimated that over 100,000 ACL reconstructions are performed in the United States annually with the majority of which using either hamstrings or bone-patellar tendon-bone autografts[68-73]. Although the use of the latter offers

the advantage of direct bone to bone fixation for better initial knee stability, the associated problems such as donor site morbidity, knee pain, extensor deficit, and other side effects have led many surgeons to use the hamstrings autograft[10,66,74-80]. Nevertheless, there are problems associated with bone-soft tissue healing, less knee stability, tunnel enlargement, graft motion in the bone tunnels, etc.[9-11,14]. In either case, many patients had good knee stability and after a period of rehabilitation following surgery, they could return to work or sports. However, in the long term, 20-25% of the patients showed less than satisfactory results with some progressing to knee osteoarthritis[81-87].

Functional Tissue Engineering for ACL Healing

More recently, efforts have begun to focus on alternative approaches that can avoid the problems that associated with ACL reconstruction. A healed ACL has many advantages including the preservation of its native insertion sites as well as its proprioceptive function. Clinical techniques like the 'healing response' by making microfracture holes in the femur close to the ACL insertion was pioneered by Steadman. It aims to introduce blood clot to the injured ACL encouraging hematoma formation and bring in more reparative cells to heal the torn ACL[51,88,89]. For patients over 40 years of age that have proximal ACL tears, this procedure has successful results[88]. On the other hand, there are also experimental evidences showing that a transected ACL might heal

with exogenous aids, such as the supplementation of growth factors or use of a scaffold[90-94]. It has been shown that the ACL cells can proliferate and make matrix following FTE treatment[95,96].

FTE is a new field that combines morphology, molecular biology, biochemistry, biomechanics, and other areas. For ligaments, it is particularly important to consider their functional roles in the design and development of novel FTE approaches including the use of growth factors, gene transfer/gene therapy, cell therapy, and extracellular matrix bioscaffolds. Specifically, besides the encouragement for cell proliferation and matrix production, the unique characteristics of the dense regular connective tissue, the natural anatomical insertions to the bones as well as the structural and mechanical properties that are critical for the function of ligaments to sustain and transfer loads, should also be the targets of an optimal FTE treatment. Previous works had reported the use of hyaluronic acid (HA), basic fibroblast growth factor (bFGF), collagen-platelet rich plasma (C-PRP) as well as stem cells to heal the central ACL defects[90-94], and all have shown an increased vascularization, increased tissue formation as well as improvements in some of the biomechanical properties. The following is a brief review of more recent available approaches aiding in the healing of ACL in the laboratory. These methods are the major biological augmentations used in the field of tissue engineering.

Growth factors

Due to their important physical functions in the regulation of cell responses to injury, the use of growth factors can be advantageous to heal injured ligaments. In the literature, different growth factors such as FGF, TGF- β , PDGF, epidermal growth factor (EGF), insulin-like growth factor (IGF), growth and differentiation factor (GDF) and nerve growth factor (NGF) have been shown to improve vascularization and new tissue formation that resulted in improved structural properties of ligament-bone complex[97-101]. These growth factors also exhibited positive effects on improving ACL healing. In an ACL central defect model in dogs, the bFGF pellets caused healing tissue formation with increased vascularity at early stage compared to little or no tissue formation in the control[94]. In addition, the application of PRP, which contains increased presence of various growth factors, was also reported. It was found that the collagen-PRP complex could significantly increase the tissue formation of an ACL central defect in a canine model and enhance the structural properties of the femur-ACL-tibia complex (FATC) of a completely transected ACL after primary repair in a porcine model[92,102,103].

The potential of synergistic effects of two or more growth factors has also been explored. A combination of PDGF-BB/TGF- β 1 did not enhance the structural properties of

the healing FMTC compared to the use of PDGF-BB alone[104]. Clearly, the healing process of ligaments is much more complex than simply supplementing certain growth factors. Considering the milieu around the healing tissue differs in location and changes with time, strategies of treatment could be more specific. Further, growth factors have short half-lives, which have limited their efficacy. Therefore, safe and reproducible delivery systems that would allow sustained delivery of growth factors to the injury site need to be vigorously investigated[105-107]. Potential of using synthetic PLGA microspheres, fibrin-heparin delivery system, and metallic porous materials and so on as well as refinement of these systems are being investigated[108].

Gene transfer/Therapy

Gene transfer using carriers including both retroviral and adenoviral vectors as well as liposomes have been used to induce DNA fragments into healing ligaments by promoting or depressing the expression of certain genes[109]. An *in situ* gene transfer of TGF- β 1 using an adenoviral vector in a collagen hydrogel placed between the stumps of a ruptured ACL resulted in an increase in the cellularity and the deposition of type III collagen[110]. Similarly, transfer of IGF-1 cDNA by using an adenovirus vector led to the synthesis and deposition of increased amounts of types I and III collagen, elastin, tenascin, and vimentin in the same model[111]; thus confirming the potential of using vector-laden hydrogels for the *in situ* delivery of genes to damaged ligaments for potential biological repair of the ACL.

Cell therapy

Mesenchymal progenitor cells (MPCs) and mesenchymal stem cells (MSCs) have shown tremendous potential in tissue engineering[112,113]. MSCs isolated from a variety of adult tissues including the bone marrow (BM) have the capacity to differentiate into different cell types and therefore are attractive to be used as a potential therapeutic tool for tissue repair. In our research center, it was found that MSCs implanted in the injured rat MCL differentiated into fibroblasts[114]. Further, when an MSC-seeded implant was delivered to an Achilles tendon with 1cm gap injury, the healing tissue was grown with a significantly larger cross-sectional area, and the collagen fibers appeared to be better aligned than those in the controls[115]. Similarly, an autologous MSC collagen graft could accelerate the healing as well as improve the quality of healing tissue of patellar tendon in rabbits[116]. Knowing these positive findings, an intra-articular injection of bone marrow derived mesenchymal cells in a rat model with partially transected ACL was done and the formation of healing tissue was found. Consequently, the ultimate failure load of FATC was increased when compared

to non-treated control[117]. These results are encouraging because the MSCs have the potential to serve as a vehicle for delivering therapeutic molecules as well as directly enhance the healing of ligaments.

Although it is an appealing property that the MPC/MSCs have the potential to differentiate into many kinds of cell types, how to differentiate these multi-pluripotent cells into a desired specific cell type are still under investigation. Thus, research in the field presents new challenging opportunities in developing novel techniques for optimizing the stem cell system as well as their application in the regeneration of ACL.

Extracellular matrix bioscaffolds

Bioscaffolds derived from extracellular matrix (ECM), such as the porcine small intestinal submucosa (SIS) and urinary bladder membrane (UBM), have been found to support tissue regeneration and repair of ligaments and tendons[118-129]. SIS is mainly composed of collagen (90% of dry weight) and contains cytokines and growth factors such as FGF and TGF- β [130,131]. It is a resorbable bioscaffold that can provide a collagenous structure for the healing cells to reside as well as hold nutrients necessary for healing[118].

We have applied the SIS bioscaffold to treat a central third defect of patellar tendon in a rabbit model, which is commonly the donor site of autografts for ACL reconstruction. It was found that the bioscaffold could encourage neo-tissue formation in the defect and consequently, the structural properties of the bone-patellar tendon-bone construct were significantly improved[132]. Further, with a single layer of SIS applied to a 6mm gap injury of the rabbit MCL, the quality of the healing tissue was significantly improved. The morphology showed aligned collagen fibers, while the gene expressions of the fibrillogenesis-related molecules such as collagen V and some SLRPs were down-regulated with concomitant increases in the collagen fibril diameters (Fig. 2). Correspondingly,

the tangent modulus and the stress at failure of the healing MCL were increased by about 50%[123-126]. With these successes, we have used the SIS bioscaffolds for ACL healing. Using a goat stifle joint as a model, we combined the SIS bioscaffold with SIS hydrogel to heal a transected ACL following primary repair[133]. After 12 weeks, the gap was filled with continuity of neo-tissue formation with a similar cross-sectional area and shape as the sham-operated ACL. The neo-tissues were slightly reddish in color and less opaque than the sham-operated control ACLs which indicated that the fibers in the neo-tissue was still not as dense (Fig. 3). Histologically, the collagen fibers were aligned with spindle shaped fibroblasts at 12 weeks. Functional measurements on knee kinematics and in-situ forces were done using a novel robotic/universal force-moment sensor (UFS) testing system developed in our research center[25,134,135]. When an external 67 N anterior-posterior (A-P) tibial load was applied to the stifle joint at flexion angles of knee 30°, 60°, and 90°, the resulting A-P joint instability in the ECM-treated group were significantly reduced to 63%, 49%, and 47% of those for the ACL-deficient joints, respectively. Meanwhile, in-situ forces of the neo-ACL were similar to those of the intact ACL. Together, these data suggest that the ECM treated healing ACLs could contribute positively to knee function. Uniaxial testing of the FATC also showed that the tensile stiffness of the ECM-treated ACL reached 42% of the normal ACL at 12 weeks post-surgery, which was comparable to the results of ACL reconstruction. These findings indicate that the application of ECM bioscaffolds plus ECM hydrogel should have the potential to be a good candidate tool for ACL healing.

Future directions

Research to enhance ligamentous tissue healing and regeneration has reached an exciting time as new developments on both biological and biomechanical augmentation can be used to improve their outcome. With

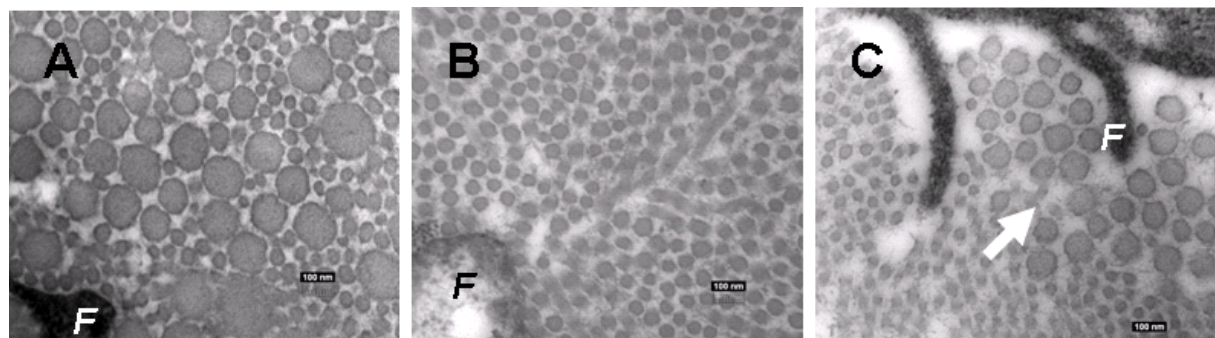

Figure 2 Transmission electron microscopy images of cross sectional view of collagen fibrils in (A) Normal MCL; (B) Healing MCL at 6 weeks; and (C) SIS-treated healing MCL at 6 weeks. F indicates fibroblasts. Arrow points to the large newly formed collagen fibrils.

A. Sham-operated ACL



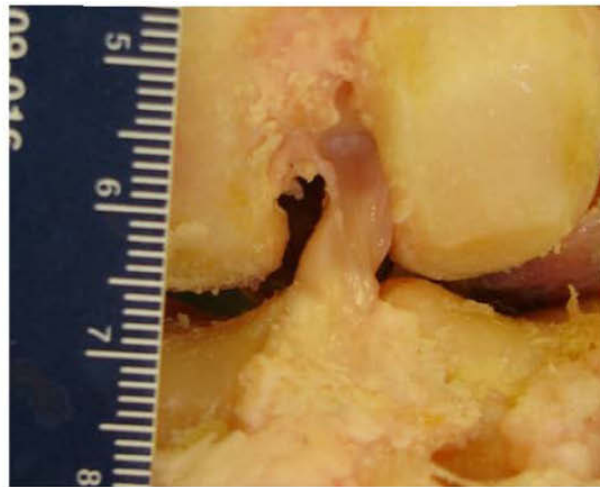

B. ECM-treated healing ACL

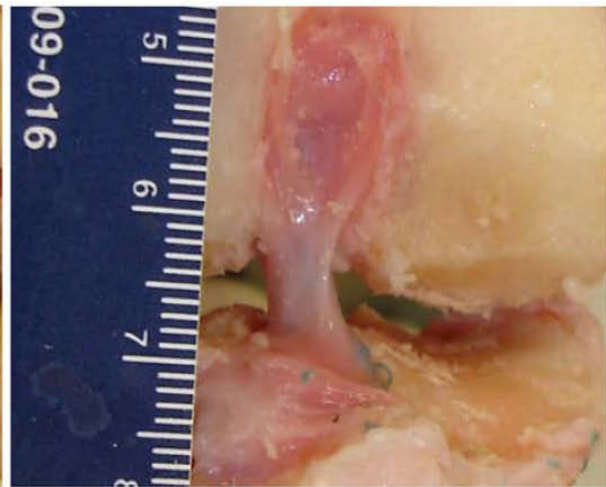

Figure 3 Gross morphology of (A) Sham-operated ACL; and (B) ECM-treated healing ACL at 12 weeks (permission requested from Woo et al. [133]).

functional tissue engineering, the ECM bioscaffolds could be further improved via mechanical stimuli and cell seeding to alter their ultrastructure to be closer to that of the highly aligned collagen fiber network of native ligaments [136-139]. Another area for future studies will involve the use of the ECM bioscaffolds derived from genetically modified pigs, such as those with the galactose α 1,3-galactose (α Gal) deficiency, to reduce hyperacute rejection of the xenograft in humans [140]. With the reduction or elimination of the immunogenicity from the ECM bioscaffolds, its usage will be more widely acceptable [141-144].

Studies should also be done to control the release of growth factor. New delivery system will be needed such that the sustained release of growth factors could stimulate the healing process over time in order to mimic the expression of growth factors *in vivo* that last long time after tissue injury.

Finally, there is another class of scaffolds that will be available in the field, i.e., biodegradable metallic materials such as porous magnesium or magnesium oxide, that have the potential to facilitate ligament and tendon healing and regeneration [145-147]. The advantages of these "smart" scaffolds include their initial stiffness and controllable degradation rate as they are replaced by the neo-tissue formation. It is also possible to protein-coat these metals for better tissue integration and control release of growth factors and cytokines to sustain tissue healing as well as to guide tissue regeneration.

Conclusions

Clearly, much work remains but there are exciting possibilities. All will require much interdisciplinary and multidisciplinary research. We believe that when biologists, biochemists, clinicians, and bioengineers are teaming together with other experts, it will be possible to make positive advances on ligament and tendon regeneration. In the end, more complete recovery of these tissues will allow patients to resume their daily activities as well as sports.

Competing interests

The authors declare that they have no competing interests.

Authors' contributions

SH, RL and SLYW participated in the review design, literature search, coordination and drafting the manuscript. All authors read and approved the final manuscript.

Acknowledgements

Financial support for the cited studies performed in the our research center was provided by the National Institute of Health Grants AR41820 and AR39683, National Science Foundation/Engineering Research Centers (NSF/ERC) award, as well as funding from Commonwealth of Pennsylvania through McGowan Institute for Regenerative Medicine.

Author Details

¹Musculoskeletal Research Center, Department of Bioengineering, Swanson School of Engineering, University of Pittsburgh, Pittsburgh, PA, USA and ²Department of Orthopaedic Surgery, Chang Gung Memorial Hospital - Kaohsiung Medical Center, Chang Gung University College of Medicine, Kaohsiung, Taiwan

Received: 18 February 2010 Accepted: 21 May 2010

Published: 21 May 2010

References

- Andersson AC: Knee laxity and function after conservative treatment of anterior cruciate ligament injuries. A prospective study. *Int J Sports Med* 1993, **14**(3):150-153.
- Meunier A, Odensten M, Good L: Long-term results after primary repair or non-surgical treatment of anterior cruciate ligament rupture: a randomized study with a 15-year follow-up. *Scand J Med Sci Sports* 2007, **17**(3):230-237.
- Aune AK, Holm I, Risberg MA, Jensen HK, Steen H: Four-strand hamstring tendon autograft compared with patellar tendon-bone autograft for anterior cruciate ligament reconstruction. A randomized study with two-year follow-up. *Am J Sports Med* 2001, **29**(6):722-728.
- Marder RA: Arthroscopic-assisted reconstruction of the anterior cruciate ligament. *West J Med* 1991, **155**(2):172.
- Kartus J, Magnusson L, Stener S, Brandsson S, Eriksson BI, Karlsson J: Complications following arthroscopic anterior cruciate ligament reconstruction. A 2-5-year follow-up of 604 patients with special emphasis on anterior knee pain. *Knee Surg Sports Traumatol Arthrosc* 1999, **7**(1):2-8.
- Paulos LE, Rosenberg TD, Drawbert J, Manning J, Abbott P: Infrapatellar contracture syndrome. An unrecognized cause of knee stiffness with patella entrapment and patella infera. *Am J Sports Med* 1987, **15**(4):331-341.
- Sachs RA, Daniel DM, Stone ML, Garfein RF: Patellofemoral problems after anterior cruciate ligament reconstruction. *Am J Sports Med* 1989, **17**(6):760-765.
- Shelbourne KD, Wilckens JH, Mollabashy A, DeCarlo M: Arthrofibrosis in acute anterior cruciate ligament reconstruction. The effect of timing of reconstruction and rehabilitation. *Am J Sports Med* 1991, **19**(4):332-336.
- Clatworthy MG, Annear P, Bulow JU, Bartlett RJ: Tunnel widening in anterior cruciate ligament reconstruction: a prospective evaluation of hamstring and patella tendon grafts. *Knee Surg Sports Traumatol Arthrosc* 1999, **7**(3):138-145.
- Feller JA, Webster KE: A randomized comparison of patellar tendon and hamstring tendon anterior cruciate ligament reconstruction. *Am J Sports Med* 2003, **31**(4):564-573.
- Jansson KA, Harilainen A, Sandelin J, Karjalainen PT, Aronen HJ: Bone tunnel enlargement after anterior cruciate ligament reconstruction with the hamstring autograft and endobutton fixation technique. A clinical, radiographic and magnetic resonance imaging study with 2 years follow-up. *Knee Surg Sports Traumatol Arthrosc* 1999, **7**(5):290-295.
- Nebelung W, Becker R, Merkel M, Ropke M: Bone tunnel enlargement after anterior cruciate ligament reconstruction with semitendinosus tendon using Endobutton fixation on the femoral side. *Arthroscopy* 1998, **14**(8):810-815.
- Keays SL, Bullock-Saxton JE, Keays AC, Newcombe PA, Bullock MI: A 6-year follow-up of the effect of graft site on strength, stability, range of motion, function, and joint degeneration after anterior cruciate ligament reconstruction: patellar tendon versus semitendinosus and Gracilis tendon graft. *Am J Sports Med* 2007, **35**(5):729-739.
- Pinczewski LA, Lyman J, Salmon LJ, Russell VJ, Roe J, Linklater J: A 10-year comparison of anterior cruciate ligament reconstructions with hamstring tendon and patellar tendon autograft: a controlled, prospective trial. *Am J Sports Med* 2007, **35**(4):564-574.
- Indelicato PA: Non-operative treatment of complete tears of the medial collateral ligament of the knee. *J Bone Joint Surg Am* 1983, **65**(3):323-329.
- Jokl P, Kaplan N, Stovell P, Keggi K: Non-operative treatment of severe injuries to the medial and anterior cruciate ligaments of the knee. *J Bone Joint Surg Am* 1984, **66**(5):741-744.
- Kannus P: Long-term results of conservatively treated medial collateral ligament injuries of the knee joint. *Clin Orthop Relat Res* 1988:103-112.
- Scheffler SU, Clineff TD, Papageorgiou CD, Debski RE, Benjamin C, Woo SL: Structure and function of the healing medial collateral ligament in a goat model. *Ann Biomed Eng* 2001, **29**(2):173-180.
- Woo SL, Inoue M, McGurk-Burleson E, Gomez MA: Treatment of the medial collateral ligament injury. II: Structure and function of canine knees in response to differing treatment regimens. *Am J Sports Med* 1987, **15**(1):22-29.
- Weiss JA, Woo SL, Ohland KJ, Horibe S, Newton PO: Evaluation of a new injury model to study medial collateral ligament healing: primary repair versus nonoperative treatment. *Journal of Orthopaedic Research* 1991, **9**(4):516-528.
- Frank C, Woo SL, Amiel D, Harwood F, Gomez M, Akeson W: Medial collateral ligament healing. A multidisciplinary assessment in rabbits. *Am J Sports Med* 1983, **11**(6):379-389.
- Frank C, McDonald D, Bray D, Bray R, Rangayyan R, Chimich D, Shrive N: Collagen fibril diameters in the healing adult rabbit medial collateral ligament. *Connective Tissue Research* 1992, **27**(4):251-263.
- Frank C, McDonald D, Shrive N: Collagen fibril diameters in the rabbit medial collateral ligament scar: a longer term assessment. *Connective Tissue Research* 1997, **36**(3):261-269.
- Niyibizi C, Kavalkovich K, Yamaji T, Woo SL: Type V collagen is increased during rabbit medial collateral ligament healing. *Knee Surg Sports Traumatol Arthrosc* 2000, **8**(5):281-285.
- Abramowitch SD, Papageorgiou CD, Debski RE, Clineff TD, Woo SL: A biomechanical and histological evaluation of the structure and function of the healing medial collateral ligament in a goat model. *Knee Surg Sports Traumatol Arthrosc* 2003, **11**(3):155-162.
- Auer JA, Goodship A, Arnoczky S, Pearce S, Price J, Claes L, von Rechenberg B, Hofmann-Amttenbrinck M, Schneider E, Muller-Terpitz R, Thiele F, Rippe KP, Grainger DW: Refining animal models in fracture research: seeking consensus in optimising both animal welfare and scientific validity for appropriate biomedical use. *BMC Musculoskelet Disord* 2007, **8**:72.
- Bray RC, Rangayyan RM, Frank CB: Normal and healing ligament vascularity: a quantitative histological assessment in the adult rabbit medial collateral ligament. *Journal of Anatomy* 1996, **188**(Pt 1):87-95.
- Lo IK, Ou Y, Rattner JP, Hart DA, Marchuk LL, Frank CB, Rattner J: The cellular networks of normal ovine medial collateral and anterior cruciate ligaments are not accurately recapitulated in scar tissue. *J Anat* 2002, **200**(Pt 3):283-296.
- Tozer S, Duprez D: Tendon and ligament: development, repair and disease. *Birth Defects Res C Embryo Today* 2005, **75**(3):226-236.
- Woo S, An K-N, Frank C, Livesay G, Ma C, Zeminski J, American Academy of Orthopaedic Surgeons: **Anatomy, Biology and Biomechanics of Tendon and Ligaments**. In *Orthopaedic basic science: biology and biomechanics of the musculoskeletal system* Edited by: Einhorn TA, Simon SR. Rosemont, Ill.: American Academy of Orthopaedic Surgeons; 2000:581-616.
- Bray RC, Salo PT, Lo IK, Ackermann P, Rattner JB, Hart DA: Normal ligament structure, physiology and function. *Sports Medicine and Arthroscopy Review* 2005, **13**(3):127-135.
- Frank CB: Ligament structure, physiology and function. *J Musculoskelet Neuronal Interact* 2004, **4**(2):199-201.
- Niyibizi C, Visconti CS, Kavalkovich K, Woo SL: Collagens in an adult bovine medial collateral ligament: immunofluorescence localization by confocal microscopy reveals that type XIV collagen predominates at the ligament-bone junction. *Matrix Biol* 1995, **14**(9):743-751.
- Walchli C, Koch M, Chiquet M, Odermatt BF, Trub B: Tissue-specific expression of the fibril-associated collagens XII and XIV. *J Cell Sci* 1994, **107**(Pt 2):669-681.
- Liu SH, Yang RS, al-Shaikh R, Lane JM: Collagen in tendon, ligament, and bone healing. A current review. *Clin Orthop Relat Res* 1995, **318**:265-278.
- Font B, Eichenberger D, Rosenberg LM, Rest M van der: Characterization of the interactions of type XII collagen with two small proteoglycans from fetal bovine tendon, decorin and fibromodulin. *Matrix Biol* 1996, **15**(5):341-348.
- Birk DE, Mayne R: Localization of collagen types I, III and V during tendon development. Changes in collagen types I and III are correlated with changes in fibril diameter. *European Journal of Cell Biology*. *European Journal of Cell Biology* 1997, **72**(4):352-361.
- Linsenmayer TF, Gibney E, Igloe F, Gordon MK, Fitch JM, Fessler LI, Birk DE: Type V collagen: molecular structure and fibrillar organization of the chicken alpha 1(V) NH2-terminal domain, a putative regulator of corneal fibrillogenesis. *J Cell Biol* 1993, **121**(5):1181-1189.
- Ruehl M, Erben U, Schuppan D, Wagner C, Zeller A, Freise C, Al-Hasani H, Loesekann M, Natter M, Wittig BM, Zeitz M, Dieterich W, Somasundaram R: The elongated first fibronectin type III domain of collagen XIV is an inducer of quiescence and differentiation in fibroblasts and preadipocytes. *J Biol Chem* 2005, **280**(46):38537-38543.
- Hakkinen H, Strassburger S, Kahari VM, Scott PG, Eichstetter I, Lozzo RV, Larjava H: A role for decorin in the structural organization of periodontal ligament. *Lab Invest* 2000, **80**(12):1869-1880.

41. Iozzo RV: The family of the small leucine-rich proteoglycans: key regulators of matrix assembly and cellular growth. *Crit Rev Biochem Mol Biol* 1997, **32**(2):141-174.
42. Liu X, Wu H, Byrne M, Krane S, Jaenisch R: Type III collagen is crucial for collagen I fibrillogenesis and for normal cardiovascular development. *Proc Natl Acad Sci USA* 1997, **94**(5):1852-1856.
43. Svensson L, Aszodi A, Reinholt FP, Fassler R, Heinegard D, Oldberg A: Fibromodulin-null mice have abnormal collagen fibrils, tissue organization, and altered lumican deposition in tendon. *J Biol Chem* 1999, **274**(14):9636-9647.
44. Vogel KG, Trotter JA: The effect of proteoglycans on the morphology of collagen fibrils formed in vitro. *Coll Relat Res* 1987, **7**(2):105-114.
45. Woo SL: Mechanical properties of tendons and ligaments. I. Quasi-static and nonlinear viscoelastic properties. *Biorheology* 1982, **19**(3):385-396.
46. Woo SL, Abramowitch SD, Kilger R, Liang R: Biomechanics of knee ligaments: injury, healing, and repair. *J Biomech* 2006, **39**(1):1-20.
47. Amiel D, Frank C, Harwood F, Fronek J, Akeson W: Tendons and ligaments: a morphological and biochemical comparison. *J Orthop Res* 1984, **1**(3):257-265.
48. Lee J, Harwood FL, Akeson WH, Amiel D: Growth factor expression in healing rabbit medial collateral and anterior cruciate ligaments. *Iowa Orthop J* 1998, **18**:19-25.
49. Sciore P, Boykiw R, Hart DA: Semiquantitative reverse transcription-polymerase chain reaction analysis of mRNA for growth factors and growth factor receptors from normal and healing rabbit medial collateral ligament tissue. *J Orthop Res* 1998, **16**(4):429-437.
50. Murray MM, Martin SD, Martin TL, Spector M: Histological changes in the human anterior cruciate ligament after rupture. *J Bone Joint Surg Am* 2000, **82-A**(10):1387-1397.
51. Steadman JR, Cameron-Donaldson ML, Briggs KK, Rodkey WG: A minimally invasive technique ("healing response") to treat proximal ACL injuries in skeletally immature athletes. *J Knee Surg* 2006, **19**(1):8-13.
52. Boynton MD, Fadale PD: The basic science of anterior cruciate ligament surgery. *Orthop Rev* 1993, **22**(6):673-679.
53. Nagineni CN, Amiel D, Green MH, Berchuck M, Akeson WH: Characterization of the intrinsic properties of the anterior cruciate and medial collateral ligament cells: an in vitro cell culture study. *J Orthop Res* 1992, **10**(4):465-475.
54. Bray RC, Leonard CA, Salo PT: Vascular physiology and long-term healing of partial ligament tears. *J Orthop Res* 2002, **20**(5):984-989.
55. McKean JM, Hsieh AH, Sung KL: Epidermal growth factor differentially affects integrin-mediated adhesion and proliferation of ACL and MCL fibroblasts. *Biorheology* 2004, **41**(2):139-152.
56. Sung KL, Kwan MK, Maldonado F, Akeson WH: Adhesion strength of human ligament fibroblasts. *J Biomech Eng* 1994, **116**(3):237-242.
57. Zhou D, Lee HS, Villarreal F, Teng A, Lu E, Reynolds S, Qin C, Smith J, Sung KL: Differential MMP-2 activity of ligament cells under mechanical stretch injury: an in vitro study on human ACL and MCL fibroblasts. *J Orthop Res* 2005, **23**(4):949-957.
58. O'Donoghue DH, Rockwood CA, Frank GR Jr, Jack SC, Kenyon R: Repair of the anterior cruciate ligament in dogs. *J Bone Joint Surg Am* 1966, **48**(3):503-519.
59. Feagin JA Jr, Curl WW: Isolated tear of the anterior cruciate ligament: 5-year follow-up study. *Am J Sports Med* 1976, **4**(3):95-100.
60. Marshall JL, Warren RF, Wickiewicz TL, Reider B: The anterior cruciate ligament: a technique of repair and reconstruction. *Clin Orthop Relat Res* 1979:97-106.
61. O'Donoghue DH: Treatment of ligament injuries of the knee joint. *Wis Med J* 1955, **54**(12):593-598.
62. O'Donoghue DH, Frank GR, Jeter GL, Johnson W, Zeiders JW, Kenyon R: Repair and reconstruction of the anterior cruciate ligament in dogs. Factors influencing long-term results. *J Bone Joint Surg Am* 1971, **53**(4):710-718.
63. Andersson C, Odensten M, Good L, Gillquist J: Surgical or non-surgical treatment of acute rupture of the anterior cruciate ligament. A randomized study with long-term follow-up. *J Bone Joint Surg Am* 1989, **71**(7):965-974.
64. Sandberg R, Balkfors B, Nilsson B, Westlin N: Operative versus non-operative treatment of recent injuries to the ligaments of the knee. A prospective randomized study. *J Bone Joint Surg Am* 1987, **69**(8):1120-1126.
65. Kaplan N, Wickiewicz TL, Warren RF: Primary surgical treatment of anterior cruciate ligament ruptures. A long-term follow-up study. *Am J Sports Med* 1990, **18**(4):354-358.
66. Drogset JO, Gronqvist T, Robak OR, Molster A, Viset AT, Engebretsen L: A sixteen-year follow-up of three operative techniques for the treatment of acute ruptures of the anterior cruciate ligament. *J Bone Joint Surg Am* 2006, **88**(5):944-952.
67. Strand T, Molster A, Hordvik M, Krukhaug Y: Long-term follow-up after primary repair of the anterior cruciate ligament: clinical and radiological evaluation 15-23 years postoperatively. *Arch Orthop Trauma Surg* 2005, **125**(4):217-221.
68. Jones KG: Reconstruction of the anterior cruciate ligament using the central one-third of the patellar ligament. *J Bone Joint Surg Am* 1970, **52**(4):838-839.
69. Fetto JF, Marshall JL: The natural history and diagnosis of anterior cruciate ligament insufficiency. *Clin Orthop Relat Res* 1980:29-38.
70. Hirshman HP, Daniel DM, Miyasaka K: The fate of the unoperated knee ligament injuries. In *Knee ligaments: structure, function, injury, and repair* Edited by: Daniel DM, Akeson WH, O'Connor JJ. New York: Raven Press; 1990:481-503.
71. Kannus P, Jarvinen M: Conservatively treated tears of the anterior cruciate ligament. Long-term results. *J Bone Joint Surg Am* 1987, **69**(7):1007-1012.
72. Noyes FR, Moar PA, Matthews DS, Butler DL: The symptomatic anterior cruciate-deficient knee. Part I: the long-term functional disability in athletically active individuals. *J Bone Joint Surg Am* 1983, **65**(2):154-162.
73. Beatty J: Knee and leg: soft tissue trauma. In *OKU orthopaedic knowledge update* Edited by: Arendt EA, Rosemont, IL: American Academy of Orthopaedic Surgeons; 1999. xix, 442
74. Mastrokalos DS, Springer J, Siebold R, Paessler HH: Donor site morbidity and return to the preinjury activity level after anterior cruciate ligament reconstruction using ipsilateral and contralateral patellar tendon autograft: a retrospective, nonrandomized study. *Am J Sports Med* 2005, **33**(1):85-93.
75. Aglietti P, Buzzi R, Zacccherotti G, De Biase P: Patellar tendon versus doubled semitendinosus and gracilis tendons for anterior cruciate ligament reconstruction. *Am J Sports Med* 1994, **22**(2):211-217. discussion 217-8
76. Svensson M, Kartus J, Christensen LR, Movin T, Papadogiannakis N, Karlsson J: A long-term serial histological evaluation of the patellar tendon in humans after harvesting its central third. *Knee Surg Sports Traumatol Arthrosc* 2005, **13**(5):398-404.
77. Rubinstein RA Jr, Shelbourne KD, VanMeter CD, McCarroll JC, Rettig AC: Isolated autogenous bone-patellar tendon-bone graft site morbidity. *Am J Sports Med* 1994, **22**(3):324-327.
78. Breitfuss H, Frohlich R, Povacz P, Resch H, Wicker A: The tendon defect after anterior cruciate ligament reconstruction using the midthird patellar tendon—a problem for the patellofemoral joint? *Knee Surg Sports Traumatol Arthrosc* 1996, **3**(4):194-198.
79. Roe J, Pinczewski LA, Russell VJ, Salmon LJ, Kawamata T, Chew M: A 7-year follow-up of patellar tendon and hamstring tendon grafts for arthroscopic anterior cruciate ligament reconstruction: Differences and similarities. *American Journal of Sports Medicine* 2005, **33**(9):1337-1345.
80. Hertel P, Behrend H, Cierpinski T, Musahl V, Widjaja G: ACL reconstruction using bone-patellar tendon-bone press-fit fixation: 10-Year clinical results. *Knee Surgery, Sports Traumatology, Arthroscopy* 2005, **13**(4):248-255.
81. Oiestad BE, Engebretsen L, Storheim K, Risberg MA: Knee osteoarthritis after anterior cruciate ligament injury: a systematic review. *Am J Sports Med* 2009, **37**(7):1434-1443.
82. Ait Si Selmi T, Fithian D, Neyret P: The evolution of osteoarthritis in 103 patients with ACL reconstruction at 17 years follow-up. *Knee* 2006, **13**(5):353-358.
83. Kessler MA, Behrend H, Henz S, Stutz G, Rukavina A, Kuster MS: Function, osteoarthritis and activity after ACL-rupture: 11 years follow-up results of conservative versus reconstructive treatment. *Knee Surg Sports Traumatol Arthrosc* 2008, **16**(5):442-448.
84. Liden M, Sernert N, Rostgard-Christensen L, Kartus C, Ejerhed L: Osteoarthritic changes after anterior cruciate ligament reconstruction

- using bone-patellar tendon-bone or hamstring tendon autografts: a retrospective, 7-year radiographic and clinical follow-up study. *Arthroscopy* 2008, **24**(8):899-908.
85. Neuman P, Kostogiannis I, Friden T, Roos H, Dahlberg LE, Englund M: **Patellofemoral osteoarthritis 15 years after anterior cruciate ligament injury—a prospective cohort study.** *Osteoarthritis Cartilage* 2009, **17**(3):284-290.
86. Salmon LJ, Russell VJ, Refshauge K, Kader D, Connolly C, Linklater J, Pinczewski LA: **Long-term outcome of endoscopic anterior cruciate ligament reconstruction with patellar tendon autograft: minimum 13-year review.** *Am J Sports Med* 2006, **34**(5):721-732.
87. von Porat A, Roos EM, Roos H: **High prevalence of osteoarthritis 14 years after an anterior cruciate ligament tear in male soccer players: a study of radiographic and patient relevant outcomes.** *Ann Rheum Dis* 2004, **63**(3):269-273.
88. Steadman JR, Cameron ML, Briggs KK, Rodkey WG: **Healing-response treatment for ACL injuries.** *Orthopedic Technology Review* 2002, **3**(3):.
89. Gobbi A, Bathan L, Boldrini L: **Primary repair combined with bone marrow stimulation in acute anterior cruciate ligament lesions: results in a group of athletes.** *Am J Sports Med* 2009, **37**(3):571-578.
90. Kobayashi K, Healey RM, Sah RL, Clark JJ, Tu BP, Goomer RS, Akeson WH, Moriya H, Amiel D: **Novel method for the quantitative assessment of cell migration: a study on the motility of rabbit anterior cruciate (ACL) and medial collateral ligament (MCL) cells.** *Tissue Eng* 2000, **6**(1):29-38.
91. Wiig ME, Amiel D, VandeBerg J, Kitabayashi L, Harwood FL, Arfors KE: **The early effect of high molecular weight hyaluronan (hyaluronic acid) on anterior cruciate ligament healing: an experimental study in rabbits.** *J Orthop Res* 1990, **8**(3):425-434.
92. Murray MM, Spindler KP, Abreu E, Muller JA, Nedder A, Kelly M, Frino J, Zurakowski D, Valenza M, Snyder BD, Connolly SA: **Collagen-platelet rich plasma hydrogel enhances primary repair of the porcine anterior cruciate ligament.** *J Orthop Res* 2007, **25**(1):81-91.
93. Sakai T, Yasuda K, Tohyama H, Azuma H, Nagumo A, Majima T, Frank CB: **Effects of combined administration of transforming growth factor-beta1 and epidermal growth factor on properties of the in situ frozen anterior cruciate ligament in rabbits.** *J Orthop Res* 2002, **20**(6):1345-1351.
94. Kobayashi D, Kurosaka M, Yoshiya S, Mizuno K: **Effect of basic fibroblast growth factor on the healing of defects in the canine anterior cruciate ligament.** *Knee Surg Sports Traumatol Arthrosc* 1997, **5**(3):189-194.
95. Murray MM, Spector M: **The migration of cells from the ruptured human anterior cruciate ligament into collagen-glycosaminoglycan regeneration templates in vitro.** *Biomaterials* 2001, **22**(17):2393-2402.
96. Meaney Murray M, Rice K, Wright RJ, Spector M: **The effect of selected growth factors on human anterior cruciate ligament cell interactions with a three-dimensional collagen-GAG scaffold.** *J Orthop Res* 2003, **21**(2):238-244.
97. Kondo E, Yasuda K, Yamanaka M, Minami A, Tohyama H: **Effects of administration of exogenous growth factors on biomechanical properties of the elongation-type anterior cruciate ligament injury with partial laceration.** *Am J Sports Med* 2005, **33**(2):188-196.
98. Wei XL, Lin L, Hou Y, Fu X, Zhang JY, Mao ZB, Yu CL: **Construction of recombinant adenovirus co-expression vector carrying the human transforming growth factor-beta1 and vascular endothelial growth factor genes and its effect on anterior cruciate ligament fibroblasts.** *Chin Med J (Engl)* 2008, **121**(15):1426-1432.
99. Spindler KP, Murray MM, Detwiler KB, Tarter JT, Dawson JM, Nanney LB, Davidson JM: **The biomechanical response to doses of TGF-beta 2 in the healing rabbit medial collateral ligament.** *J Orthop Res* 2003, **21**(2):245-249.
100. Spindler KP, Dawson JM, Stahlman GC, Davidson JM, Nanney LB: **Collagen expression and biomechanical response to human recombinant transforming growth factor beta (rhTGF-beta2) in the healing rabbit MCL.** *J Orthop Res* 2002, **20**(2):318-324.
101. Hildebrand KA, Woo SL, Smith DW, Allen CR, Deie M, Taylor BJ, Schmidt CC: **The effects of platelet-derived growth factor-BB on healing of the rabbit medial collateral ligament. An in vivo study.** *Am J Sports Med* 1998, **26**(4):549-554.
102. Murray MM, Spindler KP, Devin C, Snyder BS, Muller J, Takahashi M, Ballard P, Nanney LB, Zurakowski D: **Use of a collagen-platelet rich plasma scaffold to stimulate healing of a central defect in the canine ACL.** *J Orthop Res* 2006, **24**(4):820-830.
103. Joshi SM, Mastrangelo AN, Magarian EM, Fleming BC, Murray MM: **Collagen-platelet composite enhances biomechanical and histologic healing of the porcine anterior cruciate ligament.** *Am J Sports Med* 2009, **37**(12):2401-2410.
104. Woo SL, Smith DW, Hildebrand KA, Zeminski JA, Johnson LA: **Engineering the healing of the rabbit medial collateral ligament.** *Med Biol Eng Comput* 1998, **36**(3):359-364.
105. Zhang Y, Wang Y, Shi B, Cheng X: **A platelet-derived growth factor releasing chitosan/coral composite scaffold for periodontal tissue engineering.** *Biomaterials* 2007, **28**(8):1515-1522.
106. Galiano RD, Tepper OM, Pelo CR, Bhatt KA, Callaghan M, Bastidas N, Bunting S, Steinmetz HG, Gurtner GC: **Topical vascular endothelial growth factor accelerates diabetic wound healing through increased angiogenesis and by mobilizing and recruiting bone marrow-derived cells.** *Am J Pathol* 2004, **164**(6):1935-1947.
107. Kimura Y, Hokugo A, Takamoto T, Tabata Y, Kurosawa H: **Regeneration of anterior cruciate ligament by biodegradable scaffold combined with local controlled release of basic fibroblast growth factor and collagen wrapping.** *Tissue Eng Part C Methods* 2008, **14**(1):47-57.
108. Anitua E, Sanchez M, Orive G, Andia I: **Delivering growth factors for therapeutics.** *Trends Pharmacol Sci* 2008, **29**(1):37-41.
109. Gerich TG, Kang R, Fu FH, Robbins PD, Evans CH: **Gene transfer to the rabbit patellar tendon: potential for genetic enhancement of tendon and ligament healing.** *Gene Ther* 1996, **3**(12):1089-1093.
110. Pascher A, Steinert AF, Palmer GD, Betz O, Gouze JN, Gouze E, Pilapil C, Ghivizzani SC, Evans CH, Murray MM: **Enhanced repair of the anterior cruciate ligament by in situ gene transfer: evaluation in an in vitro model.** *Mol Ther* 2004, **10**(2):327-336.
111. Steinert AF, Weber M, Kunz M, Palmer GD, Noth U, Evans CH, Murray MM: **In situ IGF-1 gene delivery to cells emerging from the injured anterior cruciate ligament.** *Biomaterials* 2008, **29**(7):904-916.
112. Caplan AL: **Mesenchymal stem cells.** *J Orthop Res* 1991, **9**(5):641-650.
113. Caplan AL: **Adult mesenchymal stem cells for tissue engineering versus regenerative medicine.** *J Cell Physiol* 2007, **213**(2):341-347.
114. Watanabe N, Woo SL, Papageorgiou C, Celechovsky C, Takai S: **Fate of donor bone marrow cells in medial collateral ligament after simulated autologous transplantation.** *Microsc Res Tech* 2002, **58**(1):39-44.
115. Young RG, Butler DL, Weber W, Caplan AL, Gordon SL, Fink DJ: **Use of mesenchymal stem cells in a collagen matrix for Achilles tendon repair.** *J Orthop Res* 1998, **16**(4):406-413.
116. Butler DL, Juncosa-Melvin N, Shearn J, Galloway M, Boivin G, Gooch C: **Evaluation of an MSC-based tissue engineered construct to improve patellar tendon repair.** *Summer Bioengineering Conference; Vail, Colorado* 2005.
117. Kanaya A, Deie M, Adachi N, Nishimori M, Yanada S, Ochi M: **Intra-articular injection of mesenchymal stromal cells in partially torn anterior cruciate ligaments in a rat model.** *Arthroscopy* 2007, **23**(6):610-617.
118. Badylak S, Arnoczky S, Plouhar P, Haut R, Mendenhall V, Clarke R, Horvath C: **Naturally occurring extracellular matrix as a scaffold for musculoskeletal repair.** *Clin Orthop Relat Res* 1999;S333-S343.
119. Badylak SF, Park K, Peppas N, McCabe G, Yoder M: **Marrow-derived cells populate scaffolds composed of xenogeneic extracellular matrix.** *Exp Hematol* 2001, **29**(11):1310-1318.
120. Badylak SF, Tullius R, Kokini K, Shelbourne KD, Klootwyk T, Voytik SL, Kraine MR, Simmons C: **The use of xenogeneic small intestinal submucosa as a biomaterial for Achilles tendon repair in a dog model.** *J Biomed Mater Res* 1995, **29**(8):977-985.
121. Dejardin LM, Arnoczky SP, Clarke RB: **Use of small intestinal submucosal implants for regeneration of large fascial defects: an experimental study in dogs.** *J Biomed Mater Res* 1999, **46**(2):203-211.
122. Dejardin LM, Arnoczky SP, Ewers BJ, Haut RC, Clarke RB: **Tissue-engineered rotator cuff tendon using porcine small intestine submucosa. Histologic and mechanical evaluation in dogs.** *Am J Sports Med* 2001, **29**(2):175-184.
123. Liang R, Woo SL, Nguyen TD, Liu PC, Almarza A: **Effects of a bioscaffold on collagen fibrillogenesis in healing medial collateral ligament in rabbits.** *J Orthop Res* 2008, **26**(8):1098-1104.
124. Liang R, Woo SL, Takakura Y, Moon DK, Jia F, Abramowitch SD: **Long-term effects of porcine small intestine submucosa on the healing of medial collateral ligament: a functional tissue engineering study.** *J Orthop Res* 2006, **24**(4):811-819.

125. Musahl V, Abramowitch SD, Gilbert TW, Tsuda E, Wang JH, Badylak SF, Woo SL: **The use of porcine small intestinal submucosa to enhance the healing of the medial collateral ligament--a functional tissue engineering study in rabbits.** *J Orthop Res* 2004, **22**(1):214-220.
126. Woo SL-Y, Takakura Y, Liang R: **Treatment with bioscaffold enhances the collagen composition and fibril morphology of the healing medial collateral ligament in rabbits.** *Tissue Eng* 2006, **12**(1):159-166.
127. Badylak SF, Kochupura PV, Cohen IS, Doronin SV, Saltman AE, Gilbert T W, Kelly DJ, Ignatz RA, Gaudette GR: **The use of extracellular matrix as an inductive scaffold for the partial replacement of functional myocardium.** *Cell Transplant* 2006, **15**(Suppl 1):S29-S40.
128. Franklin ME Jr, Gonzalez JJ Jr, Glass JL Jr: **Use of porcine small intestinal submucosa as a prosthetic device for laparoscopic repair of hernias in contaminated fields: 2-year follow-up.** *Hernia* 2004, **8**(3):186-189.
129. Knoll LD: **Use of porcine small intestinal submucosal graft in the surgical management of tunical deficiencies with penile prosthetic surgery.** *Urology* 2002, **59**(5):758-761.
130. Voytik-Harbin SL, Brightman AO, Kraine MR, Waisner B, Badylak SF: **Identification of extractable growth factors from small intestinal submucosa.** *J Cell Biochem* 1997, **67**(4):478-491.
131. McDevitt CA, Wildey GM, Cutrone RM: **Transforming growth factor-beta1 in a sterilized tissue derived from the pig small intestine submucosa.** *J Biomed Mater Res A* 2003, **67**(2):637-640.
132. Karaoglu S, Celik C, Korkusuz P: **The effects of bone marrow or periosteum on tendon-to-bone tunnel healing in a rabbit model.** *Knee Surg Sports Traumatol Arthrosc* 2009, **17**(2):170-178.
133. Woo SLY, Liang R, Fisher MB: **Future of Orthopaedic Sports Medicine and Soft Tissue Healing: The Important Role of Engineering.** *Cellular and Molecular Bioengineering* 2009, **2**(3):448-461.
134. Fujie H, Livesay GA, Woo SL, Kashiwaguchi S, Blomstrom G: **The use of a universal force-moment sensor to determine in-situ forces in ligaments: a new methodology.** *J Biomech Eng* 1995, **117**(1):1-7.
135. Papageorgiou CD, Ma CB, Abramowitch SD, Clineff TD, Woo SL: **A multidisciplinary study of the healing of an intraarticular anterior cruciate ligament graft in a goat model.** *Am J Sports Med* 2001, **29**(5):620-626.
136. Nirmalanandhan VS, Dressler MR, Shearn JT, Juncosa-Melvin N, Rao M, Gooch C, Bradica G, Butler DL: **Mechanical stimulation of tissue engineered tendon constructs: effect of scaffold materials.** *J Biomech Eng* 2007, **129**(6):919-923.
137. Checa S, Prendergast PJ: **Effect of cell seeding and mechanical loading on vascularization and tissue formation inside a scaffold: A mechanobiological model using a lattice approach to simulate cell activity.** *J Biomech* 2009, **43**(5):961-968.
138. Dado D, Levenberg S: **Cell-scaffold mechanical interplay within engineered tissue.** *Semin Cell Dev Biol* 2009, **20**(6):656-664.
139. Nirmalanandhan VS, Rao M, Shearn JT, Juncosa-Melvin N, Gooch C, Butler DL: **Effect of scaffold material, construct length and mechanical stimulation on the in vitro stiffness of the engineered tendon construct.** *J Biomech* 2008, **41**(4):822-828.
140. Phelps CJ, Koike C, Vaught TD, Boone J, Wells KD, Chen SH, Ball S, Specht SM, Polejaeva IA, Monahan JA, Jobst PM, Sharma SB, Lamborn AE, Garst AS, Moore M, Demetris AJ, Rudert WA, Bottino R, Bertera S, Trucco M, Starzl TE, Dai Y, Ayares DL: **Production of alpha 1,3-galactosyltransferase-deficient pigs.** *Science* 2003, **299**(5605):411-414.
141. McPherson TB, Liang H, Record RD, Badylak SF: **Galalpha(1,3)Gal epitope in porcine small intestinal submucosa.** *Tissue Eng* 2000, **6**(3):233-239.
142. Wotton FT, Akoh JA: **Rejection of Permacol mesh used in abdominal wall repair: a case report.** *World J Gastroenterol* 2009, **15**(34):4331-4333.
143. Iannotti JP, Codsí MJ, Kwon YW, Derwin K, Ciccone J, Brems JJ: **Porcine small intestine submucosa augmentation of surgical repair of chronic two-tendon rotator cuff tears. A randomized, controlled trial.** *J Bone Joint Surg Am* 2006, **88**(6):1238-1244.
144. Sciamberg SG, Tibone JE, Itamura JM, Kasraeian S: **Six-month magnetic resonance imaging follow-up of large and massive rotator cuff repairs reinforced with porcine small intestinal submucosa.** *J Shoulder Elbow Surg* 2004, **13**(5):538-541.
145. Thomopoulos S, Zampiakos E, Das R, Kim HM, Silva MJ, Havlioglu N, Gelberman RH: **Use of a magnesium-based bone adhesive for flexor tendon-to-bone healing.** *J Hand Surg Am* 2009, **34**(6):1066-1073.
146. Gulotta LV, Kovacevic D, Ying L, Ehteshami JR, Montgomery S, Rodeo SA: **Augmentation of tendon-to-bone healing with a magnesium-based bone adhesive.** *Am J Sports Med* 2008, **36**(7):1209-1207.
147. Waselau M, Samii VF, Weisbrode SE, Litsky AS, Bertone AL: **Effects of a magnesium adhesive cement on bone stability and healing following a metatarsal osteotomy in horses.** *Am J Vet Res* 2007, **68**(4):370-378.

doi: 10.1186/1758-2555-2-12

Cite this article as: Hsu et al., Functional tissue engineering of ligament healing *Sports Medicine, Arthroscopy, Rehabilitation, Therapy & Technology* 2010, **2**:12

Submit your next manuscript to BioMed Central and take full advantage of:

- Convenient online submission
- Thorough peer review
- No space constraints or color figure charges
- Immediate publication on acceptance
- Inclusion in PubMed, CAS, Scopus and Google Scholar
- Research which is freely available for redistribution

Submit your manuscript at
www.biomedcentral.com/submit

