#### CASE REPORT

# COVID-19 pneumonia and pulmonary microembolism in a patient with B-thalassemia major

Marco Marziali<sup>1</sup> | Michela Ribersani<sup>1</sup> | Anna Annunziata Losardo<sup>2</sup> |
Fabrizio Taglietti<sup>3</sup> | Pellegrina Pugliese<sup>2</sup> | Alessandra Micozzi<sup>4</sup> | Giuseppe Gentile<sup>4</sup> |
Antonio Angeloni<sup>5</sup>

## Correspondence

3138

Marco Marziali, Hematology, Policlinico Umberto 1, "Sapienza" University, Rome, Italy, via Benevento 6, 00161 Rome Italy. Email: m.marziali@policlinicoumberto1.it

### Abstract

We think that thalassemia is not necessarily a cause of aggravation of the clinical course in COVID-19; however, certain key factors must be considered, such as the anemic condition, the likely pathogenic role of the virus on hemoglobin, and the hypercoagulable state to prevent any complications.

#### KEYWORDS

COVID-19, pneumonia, thalassemia

## 1 | INTRODUCTION

Few data are available regarding cases of COVID-19 in patients with thalassemia. We describe a case of a 46-year-old man with thalassemia with COVID-19 pneumonia complicated at illness day 17 by severe plurisegmentary pulmonary microembolism, treated with lopinavir/ritonavir, hydroxychloroquine, ceftriaxone, low-loss heparin, tocilizumab, and C-PAP Oxygen therapy.

A novel coronavirus disease (COVID-19) caused by severe acute respiratory syndrome coronavirus (SARS-CoV-2) has now become a pandemic with COVID-19 affecting a large number of people worldwide.

It has not been showed that patients affected by hemoglobinopathies have a significantly different development of disease and few data are available regarding cases of COVID-19 in patients with thalassemia. Preliminary data from Italian experience reported 11 cases (as late as 20 April 2020) showing a clinical course not significantly different from the general population. Three of these patients were asymptomatic, one, on treatment with deferiprone, was admitted with fever and agranulocytosis, six were hospitalized but did not require mechanical ventilation. The only patient with more severe symptoms had a history of diffuse large B-cell lymphoma.<sup>1</sup>

B-thalassemia major is a hereditary disorder caused by mutations in the  $\beta$  globin gene that lead to erythroid expansion in

This is an open access article under the terms of the Creative Commons Attribution-NonCommercial-NoDerivs License, which permits use and distribution in any medium, provided the original work is properly cited, the use is non-commercial and no modifications or adaptations are made.

© 2020 The Authors. Clinical Case Reports published by John Wiley & Sons Ltd.

<sup>&</sup>lt;sup>1</sup>Hematology, Policlinico Umberto 1, Sapienza Università di Roma, Roma, Italy

<sup>&</sup>lt;sup>2</sup>Immunohematology and Transfusion Medicine Unit, Policlinico Umberto 1, Sapienza Università di Roma, Roma, Italy

<sup>&</sup>lt;sup>3</sup>Systemic and Immunocompromised Host Infection Unit, National Institute for Infectious Diseases "L. Spallanzani", IRCCS, Rome, Italy

<sup>&</sup>lt;sup>4</sup>Department of Translational and Precision Medicine, Sapienza Università di Roma, Roma, Italy

<sup>&</sup>lt;sup>5</sup>Department of Experimental Medicine, Sapienza Università di Roma, Roma, Italy

the bone marrow and severe anemia in patients with transfusion-dependent thalassemia (TDT). Splenectomy, iron overload, and stress erythropoiesis may contribute to increased susceptibility to infections, which are common causes of mortality in patients with thalassemia. Splenectomy promotes a hypercoagulable state because of the decreased ability to scavenge procoagulant red blood cells and activated platelets.<sup>2</sup> In severe patients with COVID-19, in addition to respiratory symptoms, both thrombosis and pulmonary embolism have been observed. This is in line with the findings that elevated d-dimer and fibrinogen levels were observed in severe COVID-19 cases.<sup>3</sup>

# 2 | CASE PRESENTATION

We describe a case of a 46-year-old man with TDT (IVS-I 110/IVS-I 6 mutated; blood group A RH+) from our center where 105 patients with thalassemia, 53 males and 52 females, are followed.

The patient received diagnosis at the age of 3, when he started regular transfusion therapy and chelation, first with deferoxamine, then, at 23, with deferiprone and from the age of 40 with deferasirox. The patient showed regular psychophysical development. At 27 years old, he underwent splenectomy and at 37 cholecystectomy in an emergency. He does not present significant alterations in cardiac and endocrine function. The patient has excellent control of serum and instrumental iron deposits. He received 2 blood units every 2 weeks (pretransfusion hemoglobin mean 10.3 gr/dL) and deferasirox 12 mg/kg/die.

On 9th March, the patient received scheduled transfusion and at examination showed no significant symptoms. The blood count showed hemoglobin value of 10.2 g/dL, white cell count of 8020/mL, with normal leukocyte formula. The following day, he presented fever at home. Given the progressive worsening of symptoms, fever, dry cough, headache, dyspnea, and myalgia, after 3 days he was hospitalized and diagnosed with COVID-19. The nasopharyngeal swab later performed was positive. Table 1 shows clinical laboratory results during illness (ID) and hospitalization days (HD).

On HD 3, the patient performed a chest CT scan that showed a picture compatible with bilateral interstitial pneumonia. (Figure 1).

The patient was treated with lopinavir/ritonavir, hydroxy-chloroquine, ceftriaxone, low-loss heparin, and, given the continuation of respiratory symptoms and hemogram analysis alterations, he received 2 administrations of tocilizumab. Oxygen therapy with continuous positive airway pressure (C-PAP) was performed, with slow but progressive improvement of clinical symptoms.

On HD 3, 7, 13, and 26, the patient underwent transfusion therapy with a pretransfusion hemoglobin value of

9.5 gr/L. On HD 3 and 12, a significative increase of ferritin and of d-dimer test, respectively, was observed (Table 1). On HD 14, the patient presented leg pain and started therapy with low-loss heparin. Chest CT scan showed a picture of plurisegmentary pulmonary microembolism. After 27 days of hospitalization, he was discharged with anticoagulant therapy that the patient continues until now (2 months after discharge) for the persistence of alterations shown by Doppler ultrasound lower right limbs.

# 3 | CONCLUSION

Few data are available regarding cases of COVID-19 in patients with thalassemia. Motta I et al report the experience of 11 cases of patients with thalassemia from the Centers of Italian Hemoglobinopathies Network and conclude that, although preliminary, the data do not indicate increased severity of COVID-19 in patients with thalassemia. We, on the other hand, describe a case of a 46-yearold man with thalassemia with COVID-19 pneumonia complicated at illness day 17 by severe plurisegmentary pulmonary microembolism, treated with a combination of drugs and oxygen therapy with C-PAP. During hospitalization, the patient had an increase in transfusion requirement as typically occurs in patients with TDT during infectious process, in fact from HD 1 to HD 3 a decrease of about two grams of hemoglobin is observed. We think that thalassemia is not necessarily a cause of aggravation of the clinical course in COVID-19; however, certain key factors must be considered, such as the anemic condition, the likely pathogenic role of the virus on hemoglobin, and the hypercoagulable state to prevent any complications in patients with TDT. A recent study showed that the viral proteins orf1ab, ORF3a, and ORF10 could attack the heme group on the beta chain of hemoglobin, forcing the heme iron to dissociate. The authors hypothesize that this effect could play a role in development of severe pneumonia.<sup>4</sup> Also Chen N et al observed that hemoglobin levels of most COVID-19-infected patients decreased, and that index values of serum ferritin and heme increased.<sup>5</sup> In addition, specific side effects of chelator drugs like agranulocytosis, increased risk of infection and of acute kidney injury must be considered. Furthermore, thalassemia patients with cardiac iron overload have an additional risk of cardiac complications during severe infections. Adequate transfusion therapy, chelator discontinuation, and starting early anticoagulant therapy are necessary in patient with thalassemia, given the highest risk of severe anemia and thromboembolic complications. A larger number of cases need to be collected to know the impact of COVID-19 in patients with hemoglobinopathies, yet they need to be considered especially vulnerable.

TABLE 1 Clinical laboratory results during illness days (ID) and hospitalization days (HD)

Measure	Range	ID -1	ID 3 HID 1	ID6 HD 3	ID 10 HD 7	ID 15 HD 12	ID17 HD 14	ID 25 HD 22	ID 29 HD 26	ID 30 HD 27 Discharge
White cell count (μL)	3800-11 000	8020	9420	9590	4390	0098	7490	5470	2860	6570
-Red cell count (µL)	4.2-5.7 millions	3.73	4.03	3.42	3.35	3.74	3.38	3.69	3.88	
Absolute neutrophil count µL)	1900-7400	3700	4970	2890	1580	3140	1870	630	970	722
Absolute lymphocyte count $1000-3900$ ( $\mu$ L)	1000-3900	3140	3550	3080	1760	3940	4200	3450	3270	4065
Platelet count	150 000-400 000	000 806	694 000	461 000	627 000	512 000	791 000	684 000	744 000	721 000
Hemoglobin (g/dL)	13.2-17	10.3	11.3	9.5	9.5	10.5	5,6	10.3	10.6	12.7
Hematocrit %	39-50	31.3	33.2	28.5	28.5	31.7	28.4	32.5	33.4	38
Ferritin (µL)	300-400	465		1337	1	1	1	893	1	893
Blood urea nitrogen (mg/dL)	10.2-49.8	40	21	30	17	26	1	24	25	33
Creatinine (mg/dL)	0.7-1.2	1.1	1.26	1.1	0.84	69.0	1	0.76	0.79	0.8
Total bilirubin (mg/dL)	0.3-1.2	3.5	1.88	1.24	1.53		1	2.65	1.74	ı
Alanine aminotransferase U/L	10-40	20	1	32	58	1		77	55	72
Aspartate aminotransferase U/L	9-45	20	1	16	40	1	1	159	125	150
Fibrinogen	150-450	1	424	1	1		1	1	114	ı
Dimer	50-450	ı	595	ı	ı	3668	4312	470	321	340
Transfusion/units		Yes/2		Yes/1	Yes/1		Yes/1		Yes/2	

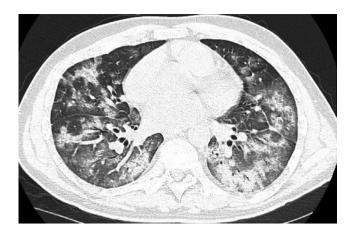

**FIGURE 1** Shows a chest CT scan of the patient indicating severe interstitial pneumonia performed at hospitalization day 3

## **ACKNOWLEDGMENTS**

The authors thank all the staff members involved in this case. Published with written consent of the patient.

## CONFLICT OF INTEREST

The other authors declare no conflicts of interest.

# **AUTHOR CONTRIBUTIONS**

MM and MR: wrote the manuscript; AAL, FT, and PP: contributed to clinical follow-up; AM, GG, and AA: revised the manuscript.

#### ORCID

*Marco Marziali* https://orcid.org/0000-0003-0565-7303

## REFERENCES

- Motta I, De Amicis MM, Pinto VM, et al. SARS-CoV-2 infection in beta thalassemia: preliminary data from the Italian experience. Am J Hematol. 2020;95(8):E198-E199.
- Taher AT, Weatherall DJ, Cappellini MD. Thalassaemia. Lancet. 2018;391(10116):155-167.
- 3. Fogarty H, Townsend L, Ni Cheallaigh C, et al. COVID-19 coagulopathy in caucasian patients. *Br J Haematol*. 2020;189(6):1044-1049.
- 4. Liu W, Li H. COVID-19: attacks the 1-beta chain of hemoglobin and captures the porphyrin to inhibit human heme metabolism. *ChemRxiv*. https://doi.org/10.26434/chemestry.11938173
- 5. Chen N, Zhou M, Dong X, et al. Epidemiological and clinical characteristics of 99 cases of 2019 novel coronavirus pneumonia in Wuhan, China: a descriptive study. *Lancet*. 2020;395(10223):507-513.

How to cite this article: Marziali M, Ribersani M, Losardo AA, et al. COVID-19 pneumonia and pulmonary microembolism in a patient with B-thalassemia major. *Clin Case Rep.* 2020;8:3138–3141. https://doi.org/10.1002/ccr3.3275