ADVANCED

JACC: CASE REPORTS © 2020 THE AUTHORS. PUBLISHED BY ELSEVIER ON BEHALF OF THE AMERICAN COLLEGE OF CARDIOLOGY FOUNDATION. THIS IS AN OPEN ACCESS ARTICLE UNDER THE CC BY-NC-ND LICENSE (http://creativecommons.org/licenses/by-nc-nd/4.0/).

## MINI-FOCUS ISSUE: CHEST WOUNDS

#### CASE REPORT: CLINICAL CASE

# Multivessel Traumatic Coronary Artery Dissection After a Motor Vehicle Accident With Successful Percutaneous Coronary Intervention

Yagya Pandey, MD,\* Brittany Owen, MD,\* Gilad Birnbaum, MD, Rashed Tabbaa, MD, Ihab Hamzeh, MD, Nasser Lakkis, MD, Waleed Kayani, MD

#### ABSTRACT

Coronary artery dissection is a rare complication of blunt chest wall trauma. We report a case of acute left anterior descending and right coronary artery dissections after a motor vehicle accident. The musculoskeletal injuries obscured the cardiac symptoms. Electrocardiogram and bedside echocardiogram revealed cardiac pathology, which prompted urgent coronary angiography and intervention. (Level of Difficulty: Advanced.) (J Am Coll Cardiol Case Rep 2020;2:2295-8) © 2020 The Authors. Published by Elsevier on behalf of the American College of Cardiology Foundation. This is an open access article under the CC BY-NC-ND license (http://creativecommons.org/licenses/by-nc-nd/4.0/).

## **HISTORY OF PRESENTATION**

A 63-year-old man presented to our level I trauma center after a motor vehicle collision. On the scene, he was found conscious, in the driver's seat, and had his right knee forcibly flexed to his chest. He was transported to the emergency department after a

#### LEARNING OBJECTIVES

- To recognize that blunt chest wall trauma may cause coronary artery dissections and cardiac ischemia.
- To evaluate patients with blunt chest wall trauma for cardiac ischemia by performing a screening ECG and point-of-care echocardiography.
- To coordinate with the trauma surgery team to prioritize coronary angiography and interventions if cardiac ischemia is suspected.

prolonged 45-min extrication. On arrival, the patient was hemodynamically stable. He was not in visible distress, but he did endorse diffuse pain throughout his chest wall and all extremities. Physical examination was significant for limb deformities and reproducible chest wall tenderness. An electrocardiogram (ECG) performed in the emergency department (Figure 1) showed sinus rhythm and ST-segment elevations in the lateral and anterior leads.

#### MEDICAL HISTORY

The patient's medical history was significant for hypertension and hyperlipidemia.

### INVESTIGATIONS

The patient's initial troponin level was 0.94 ng/dl (normal <0.04 ng/dl). Thoracic imaging with chest radiograph and computed tomography (CT) scan of

Manuscript received August 13, 2020; revised manuscript received September 8, 2020, accepted September 18, 2020.

From the Baylor College of Medicine, Ben Taub General Hospital, Houston, Texas, USA. \*Drs. Pandey and Owen contributed equally to this work.

The authors attest they are in compliance with human studies committees and animal welfare regulations of the authors' institutions and Food and Drug Administration guidelines, including patient consent where appropriate. For more information, visit the Author Center.

#### ABBREVIATIONS AND ACRONYMS

CT = computed tomography

ECG = electrocardiogram LAD = left anterior descending

coronary artery

RCA = right coronary artery

TIMI = Thrombolysis In Myocardial Infarction the thorax with contrast revealed numerous bilateral rib fractures, no sternal fracture, and no evidence of aortic dissection or transection. A bedside echocardiogram showed apical wall hypokinesis with moderately reduced left ventricular ejection fraction and a small pericardial effusion.

#### DIFFERENTIAL DIAGNOSIS

The initial differential diagnosis included ST-segment elevation myocardial infarction, cardiac contusion, and stress-induced cardiomyopathy.

## MANAGEMENT

Emergent angiography was initially deferred in the context of polytrauma and suspected cardiac contusion. However, evidence of evolving infarction on a subsequent ECG prompted us to proceed with urgent coronary angiography after a bedside closed reduction of his dislocated right hip by orthopedic surgery to avoid femoral head necrosis.

Coronary angiography (Figure 2, Video 1) showed the following: 1) an acute dissection of the proximal left anterior descending (LAD) artery with Thrombolysis In Myocardial Infarction (TIMI) flow grade 0; 2) dissection of the right coronary artery (RCA) with TIMI flow grade 3; and 3) a patent anomalous left circumflex coronary artery arising from the right coronary cusp. Successful percutaneous coronary intervention of the LAD with balloon dilation and 2 overlapping everolimus-eluting stents was performed with restoration of TIMI flow grade 3. The RCA was medically managed.

### FOLLOW-UP

Repeat echocardiogram (Video 2) showed a left ventricular ejection fraction of 30% and an apical left ventricular thrombus. The patient was discharged on aspirin, ticagrelor, and warfarin. He was doing well at his follow-up appointment.

## DISCUSSION: ASSOCIATION WITH CURRENT GUIDELINES/POSITION PAPERS/ CURRENT PRACTICE

Cardiac complications of blunt chest wall trauma are increasingly seen in trauma centers as emergency medical services become more efficient in stabilizing and transporting patients. Potential cardiac complications include cardiac contusions, arrhythmias, pericardial tamponade, ventricular wall lacerations from sternal fractures, valvular lesions, and torsion or dissection of the great vessels (1). Traumatic coronary artery dissection is a less common complication described in only a few case reports. This literature suggests that the LAD is more commonly affected than the RCA and circumflex coronary arteries due to its anterior position (76% vs. 12% and 6%, respectively) (2,3). Per our review, this is 1 of 3 cases

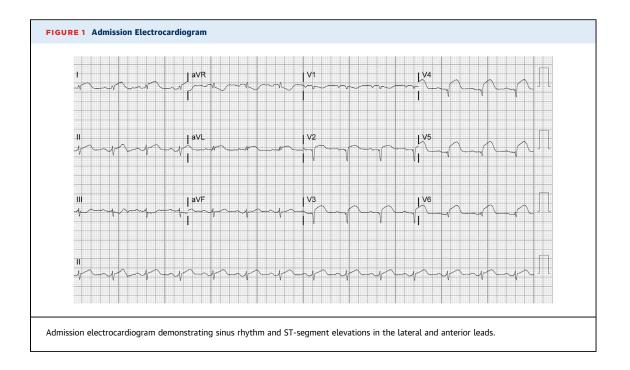

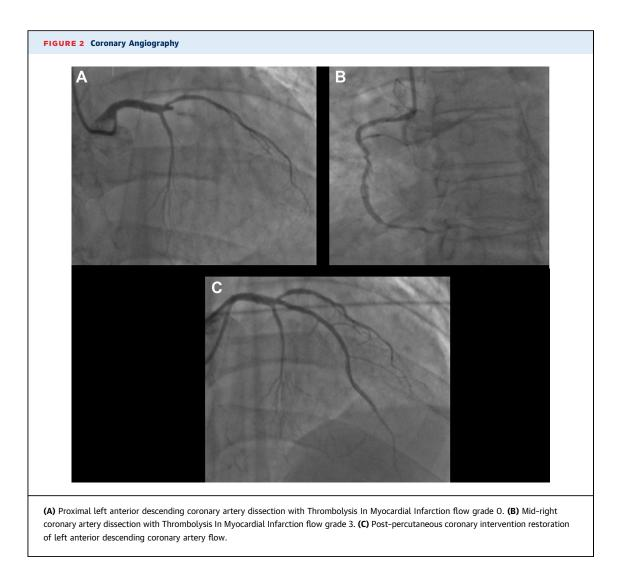

described in which simultaneous traumatic dissection occurred in multiple coronary arteries. Traumatic coronary dissections pose a diagnostic and therapeutic challenge given vague symptoms, concurrent injuries needing emergent noncardiac surgery, and the risk of worsening trauma-related bleeding with anticoagulation.

Blunt trauma causes coronary dissection by inducing rapid deceleration and shearing forces, which rupture the endothelium. The dissection is aggravated by tachycardia and hypertension stimulated by stress and pain from trauma. As in other forms of coronary artery disease, rupture of the endothelial wall induces platelet aggregation that can form a thrombus and cause acute myocardial infarction. Blunt chest trauma may also cause infarction by rupturing existing atherosclerotic coronary plaques (3). Further investigation is needed to understand whether pre-existing atherosclerosis increases the risk of a traumatic myocardial infarction.

Multiple factors may obscure the diagnosis of traumatic acute coronary dissection, and recognition requires a high index of suspicion. Review of prior data suggests that neither the mechanism nor severity of injury is predictive, as coronary dissections have been reported from severe motor vehicle accidents as well as minor sports injuries (4). Common signs and symptoms of cardiac ischemia such as chest pain, diaphoresis, and tachycardia may be attributed to significant musculoskeletal trauma, and cardiac etiologies may be overlooked. Cardiac enzyme levels have limited diagnostic utility in this scenario. Troponin enzyme levels rise to detectable amounts in the serum 4 to 6 h after myocardial injury (5), well after most patients with blunt chest trauma are initially triaged. Furthermore, cardiac enzyme levels

may rise due to nonischemic causes of myocardial damage as well as skeletal muscle injury.

All patients who present with blunt chest wall trauma should be assessed for hemodynamic stability and have a screening ECG to assess for arrhythmias and ischemic changes. Any patient with persistent chest pain or ECG changes should be admitted for close cardiac monitoring with serial measurement of troponin levels. Although echocardiogram is readily available and frequently used, its role as a risk stratification tool in blunt cardiac trauma has been questioned by some investigators (6).

Patients with persistent signs of coronary ischemia even in the setting of significant trauma should be evaluated by using coronary angiography. However, interventions should be performed in close collaboration with the cardiothoracic surgery team.

CT scan of the thorax is commonly obtained for triaging patients with blunt chest wall trauma. In one case report, a traumatic coronary dissection was seen on initial CT imaging when retrospectively reviewed (7). Furthermore, there is growing evidence that CT angiography is an effective method of visualizing coronary arteries and spontaneous coronary artery dissections (8-10). In patients with suspected traumatic coronary artery dissection, CT imaging should be closely reviewed to assess for coronary abnormalities. It may evolve as an effective method to quickly assess for traumatic coronary artery dissection if initial clinical suspicion is high. However, further studies are needed to assess the efficacy of CT angiograms in this clinical scenario, particularly because ECG gating is not typically performed in the setting of trauma.

#### CONCLUSIONS

This case highlights the challenges of diagnosing acute coronary dissection in patients with blunt chest wall trauma and underscores the importance of having a low threshold for further cardiac evaluation if findings suggestive of coronary ischemia are present.

#### AUTHOR DISCLOSURES

The authors have reported that they have no relationships relevant to the contents of this paper to disclose.

ADDRESS FOR CORRESPONDENCE: Dr. Waleed Kayani, Section of Cardiology, Baylor College of Medicine, Ben Taub General Hospital, 1504 Taub Loop, Houston, Texas 77030, USA. E-mail: kayani@bcm.edu. Twitter: @WKayaniMD.

#### REFERENCES

**1.** Prêtre R, Chilcott M. Blunt trauma to the heart and great vessels. N Engl J Med 1997;336: 626-32.

2. Abdolrahimi SA, Sanati HR, Ansari-Ramandi MM, Heris SO, Maadani M. Acute myocardial infarction following blunt chest trauma and coronary artery dissection. J Clin Diagn Res 2016;10:0D14–5.

**3.** Lobay KW, MacGougan CK. Traumatic coronary artery dissection: a case report and literature review. J Emerg Med 2012;43: e239-43.

**4.** Atalar E, Açil T, Aytemir K, et al. Acute anterior myocardial infarction following a mild non-penetrating chest trauma: a case report. Angiology 2001;52:279-82.

**5.** Babuin L, Jaffe AS. Troponin: the biomarker of choice for the detection of cardiac injury. CMAJ 2005;173:1191-202.

**6.** Nagy KK, Krosner SM, Roberts RR, Joseph KT, Smith RF, Barrett J. Determining which patients require evaluation for blunt cardiac injury following blunt chest trauma. World J Surg 2001; 25:108-11.

**7.** Allemeersch GJ, Muylaert C, Nieboer K. Traumatic coronary artery dissection with secondary acute myocardial infarction after blunt thoracic trauma. J Belg Soc Radiol 2018;102:4.

**8.** Vural M, Aksit Z, Kovanlikaya I, Degertekin M, Demirtas E. Can multidetector CT angiography detect coronary artery dissection? Tex Heart Inst J 2007;34:388-9. **9.** Torres-Ayala SC, Maldonado J, Bolton JS, Bhalla S. Coronary computed tomography angiography of spontaneous coronary artery dissection: a case report and review of the literature. Am J Case Rep 2015:16:130–5.

 Roura G, Ariza-Solé A, Rodriguez-Caballero IF, et al. Noninvasive follow-up of patients with spontaneous coronary artery dissection with CT angiography. J Am Coll Cardiol Img 2016;9:896-7.

**KEY WORDS** acute coronary syndrome, coronary angiography, dissection

**APPENDIX** For supplemental videos, please see the online version of this paper.