



Since January 2020 Elsevier has created a COVID-19 resource centre with free information in English and Mandarin on the novel coronavirus COVID-19. The COVID-19 resource centre is hosted on Elsevier Connect, the company's public news and information website.

Elsevier hereby grants permission to make all its COVID-19-related research that is available on the COVID-19 resource centre - including this research content - immediately available in PubMed Central and other publicly funded repositories, such as the WHO COVID database with rights for unrestricted research re-use and analyses in any form or by any means with acknowledgement of the original source. These permissions are granted for free by Elsevier for as long as the COVID-19 resource centre remains active.



Clinical cystoisosporosis associated to porcine cytomegalovirus (PCMV, *Suid herpesvirus 2*) infection in fattening pigs



Walter Basso^{a,b,c,*}, Hanna Marti^d, Monika Hilbe^d, Titus Sydler^d, Anina Stahel^e, Esther Bürgi^a, Xaver Sidler^a

^a Department of Farm Animals, Division of Swine Medicine, Vetsuisse-Faculty, University of Zurich, Winterthurerstrasse 260, CH-8057 Zurich, Switzerland

^b Institute of Parasitology, Vetsuisse-Faculty, University of Zurich, Winterthurerstrasse 266a, CH-3057 Zurich, Switzerland

^c Institute of Parasitology, Vetsuisse-Faculty, University of Bern, Länggassstrasse 122, CH-3012 Bern, Switzerland

^d Institute of Veterinary Pathology, Vetsuisse-Faculty, University of Zurich, Winterthurerstrasse 268, CH-8057 Zurich, Switzerland

^e Institute of Virology, Vetsuisse-Faculty, University of Zurich, Winterthurerstrasse 266a, CH-8057 Zurich, Switzerland

ARTICLE INFO

Keywords:

Cystoisospora (*Isoospora*) *suis*
Coccidiosis
Inclusion body rhinitis
Diarrhoea
Growing pigs

ABSTRACT

Cystoisospora (syn. *Isoospora*) *suis* is the causative agent of neonatal porcine coccidiosis and one of the main causes of diarrhoea in suckling piglets worldwide. Infection with porcine cytomegalovirus (PCMV, *Suid herpesvirus 2*) causes inclusion body rhinitis in pigs. In a Swiss pig herd ($n = 2$ boars, 7 sows, 2 gilts, 18 finishing pigs, 30 fattening pigs, 54 suckling piglets), an outbreak of PCMV infection with high morbidity in all age categories, characterized by fever, anorexia, reduced general condition, respiratory signs and increased piglet mortality, was diagnosed by histopathology and molecular methods. Five fattening pigs (age ~ 17 weeks) additionally showed diarrhoea, not typical for PCMV infections, and one fattener had to be euthanized due to poor condition. Histopathologically, severe fibrinopurulent jejunoileitis with extensive atrophy and fusion of intestinal villi, loss of goblet cells and crypt abscesses associated to *C. suis* infection were present. In the liver, herpesvirus intranuclear inclusion bodies were observed and PCMV was confirmed by PCR/sequencing. No further infectious causes of diarrhoea (i.e. Rotavirus A; TGEV; PEDV; PCV-2; enterotoxigenic *Escherichia coli* or *Lawsonia intracellularis*) were detected in the euthanized fattener. Coproscopically, *C. suis* oocysts were identified in the faeces from further fatteners with diarrhoea. While *C. suis* usually produces disease only in suckling piglets, its association with severe intestinal lesions and diarrhoea in ~17-week-old fatteners was surprising. It is supposed that the underlying PCMV infection might have contributed to the presentation of clinical cystoisosporosis in fattening pigs. The interaction mechanisms between these two pathogens are unknown.

1. Introduction

Cystoisospora (syn. *Isoospora*) *suis* is the causative agent of cystoisosporosis or neonatal porcine coccidiosis. This protozoan parasite is regarded as one of the main causes of diarrhoea in suckling piglets worldwide and it is also widely distributed in Switzerland [1,2]. It is associated with big economic losses due to high morbidity, slower growth rates, reduced post-weaning performance and high costs of prophylaxis and treatment [3–5]. Piglets get infected after ingestion of sporulated oocysts from the contaminated environment. The parasite multiplies in the enterocytes of the small intestine, producing catarrhal to fibrinonecrotic enteritis associated with shortening and fusion of intestinal villi, non-haemorrhagic diarrhoea and decreased weight gain. Interestingly, while pigs of all age groups may excrete oocysts after infection, usually only suckling piglets during the first weeks of age

develop the typical intestinal lesions and signs of disease [5,6]. It was hypothesized that this could be due to a functional immaturity of the immune system of the piglets during the first weeks of age [7]. Studies in gnotobiotic piglets suggested that *C. suis* is a primary pathogen [8,9], however, co-infections with bacterial (e.g. *E. coli*, *Clostridium*) or viral (e.g. Rota-, Coronavirus) agents may be associated with more severe clinical signs and higher mortality rates [10,11].

Porcine cytomegalovirus (PCMV, *Suid herpesvirus 2*, SuHV2) is a herpesvirus (Family *Herpesviridae*) belonging to the subfamily *Betaherpesvirinae* [12], extensively prevalent in pig populations worldwide. Infection with PCMV causes inclusion body rhinitis. This denomination was based on the typical basophilic intranuclear inclusion bodies (8–12 µm) that can be observed at the histopathological examination in cells of the nasal mucosa of infected pigs with rhinitis, associated to an enlargement of the infected cells (cytomegaly) and

* Corresponding author at: Institute of Parasitology, Vetsuisse-Faculty, University of Bern, Länggassstrasse 122, CH-3012 Bern, Switzerland.
E-mail address: walter.basso@vetsuisse.unibe.ch (W. Basso).

their nuclei (karyomegaly), but inclusion bodies can be also present in other tissues [13,14]. PCMV is shed with nasal and ocular secretions, urine, and cervical fluids and is transmitted by the oronasal route and congenitally [15]. PCMV causes acute to subacute disease characterized by fever, reduced general condition, apathy, anorexy, respiratory (sneezing, coughing, dyspnoea), neurological signs and death in suckling piglets. The morbidity can reach 100% and the mortality is higher in very young piglets and in piglets receiving few or no maternal antibodies. In weaned and older pigs, the infection is usually subclinical to mild and self-limiting if uncomplicated, but it can lead to reproductive failure in pregnant sows [13–15]. A low level immunity against PCMV in the herd (e.g. naïve herds) could predispose to an outbreak and more severe clinical outcome [14,16].

2. Materials and methods

In a Swiss pig herd ($n = 2$ boars, 7 sows, 2 gilts, 18 finishing pigs, 30 fattening pigs and 54 suckling piglets: 15 born shortly before and 39 during the outbreak), a disease characterized by fever (up to 41 °C), anorexia and reduced general condition with very high morbidity was first detected in finishing pigs (weight ~ 100 kg), extending to all age categories within few days. The pigs were housed in indoor pens with straw bedding, access to an outdoor yard with concrete floor and very good hygiene (i.e., thorough disinfection of the pen before admission of new animals; daily removal of faeces and wet straw; daily washing of the outdoor paddock). Initially, four days after observing the first clinical signs, nasal swabs were taken from five finishing pigs with reduced general condition and analysed for Swine Influenza Virus (SIV) by real time PCR (ADIAVET SIV REAL TIME, ADIAGENE, Biomérieux, Saint-Brieuc, France), with negative results.

Three to four days after the first signs of fever, apathy and loss of appetite appeared in fattening pigs, five of the animals (aged 17–18 weeks) began to show severe diarrhoea and faecal samples were collected for parasitological analysis. One of the fattening pigs (breed: Large White × Swiss Landrace cross; age: 17 weeks; weight: 32 kg; length: 84 cm) that was presenting diarrhoea for two days was apathetic, dehydrated, had elevated rectal temperature (39.7 °C), pale mucous membranes, cold ears and sunken flanks. The animal was euthanized due to poor condition. At euthanasia, blood samples for routine haematological and biochemical analyses were collected. A standard necropsy was performed and samples from several organs (i.e. heart, lungs, kidneys, spleen, liver, brain, small and large intestines, inguinal and mediastinal lymph nodes and tonsils) were collected, fixed in 10% buffered-formalin, embedded in paraffin, cut at 5 µm sections and microscopically examined after staining with hematoxylin and eosin (H & E). Faeces from the euthanized pig and from further fatteners with diarrhoea were processed for coproscopy by both a combined sedimentation/flotation technique using zinc chloride solution (specific gravity 1.45) for detection of coccidian oocysts and helminth eggs [6] and by the SAFc technique, a sedimentation method using a sodium acetate - acetic acid - formalin solution, and diethyl-ether for fat extraction to detect vegetative and cystic stages of further protozoa (i.e. *Giardia duodenalis*, *Balantidium coli* and amoebae) [6]. Faecal samples collected at necropsy were also tested for Rotavirus A and porcine Coronaviruses (Transmissible Gastroenteritis Virus [TGEV] and Porcine Epidemic Diarrhoea [PED]) antigens by immunochromatography using commercial kits (FASTest® ROTA Strip Megacor, Hörbranz, Austria and Anigen Rapid TGE/PED Ag Test kit BioNote, Gyeonggi-do, Korea, respectively). Additionally, a bacteriological investigation mainly directed to detect enterotoxigenic *Escherichia coli* (ETEC) was performed as described by Schubnell et al. [2]. Ileum sections were examined histopathologically for *Lawsonia intracellularis* infection using the Warthin-Starry silver nitrate-based stain, and tonsils, mediastinal and mesenteric lymph nodes sections were analysed by immunohistochemistry for Porcine Circovirus Type 2 (PCV-2) infection using the monoclonal antibody F217 [17].

Liver sections with suggestive lesions were analysed for herpesvirus detection by nested-PCR [18]. For DNA extraction, 200 µl of xylene were added to a tube containing three (20 µm) formalin-fixed, paraffin-embedded (FFPE) liver sections. After vortexing for 1 min and centrifugation at 13,000 rpm for 5 min the supernatant was discarded. The samples were washed with 200 µl of absolute ethanol and after further centrifugation the supernatant was discarded. This step was repeated twice. The tubes were incubated open at 37 °C for 15 min to allow ethanol evaporation. Afterwards, the DNA extraction was performed with the QiAamp DNA Mini Kit (QIAGEN, Hombrechtikon, Switzerland) according to the manufacturer's instructions. The samples were tested by a nested-PCR with primers targeting highly conserved regions of the herpesviral DNA polymerase gene ("Panherpes PCR") [18]. The first PCR-round included three degenerate primers (DFA, ILK and KG1) in a multiplex format and the second PCR-round two degenerate primers (TGV and IYG) [18]. The 25 µl reaction mixtures included 1 µM of each primer, 2 U of Taq DNA Polymerase, 200 µM of each dNTP and 2.5 µl 10 × PCR Buffer containing 1.5 mM of MgCl₂. Five microliters of extracted DNA served as template for the first PCR round, 1 µl product was used for the second PCR. Cycling and analysis was performed as previously described [19]. Positive products were further sequenced using specific primers (TGVseq and IYGseq) [18] by an external laboratory (Microsynth, Switzerland). The obtained sequences were analysed by a BLAST search (NCBI BLAST, <http://blast.ncbi.nlm.nih.gov/Blast.cgi>).

3. Results

Coprocologically, a moderate amount of *Cystoisospora suis* oocysts and *Balantidium coli* cysts were detected in the faeces from the 17–18 week-old fattening pigs with diarrhoea. Blood analysis from the euthanized fattening pig showed neutrophilic leucocytosis with left shift and lymphopenia, increased serum levels of urea (14.8 mmol/l; normal: 1.9–6.5 mmol/l) creatinine (258 mmol/l; normal: 99–164 mmol/l), ASAT (GOT) (94 U/l; normal: 23–50 U/l) and GLDH (2.7 U/l; normal 0.3–2.1 U/l) and hypoalbuminemia (16.2 g/l; normal: 23–42 g/l; albumin/globulin 0.51; normal: 0.68–1.4). At necropsy, pale mucous membranes and subcutaneous tissues and a moderate body condition were noticed. Histologically, a severe acute fibrinopurulent jejunoileitis with extensive loss of intestinal villi, loss of goblet cells and crypt abscesses were observed and in some zones, fusion of intestinal villi was present (Fig. 1A). Abundant *C. suis* stages (mainly typical merozoite pairs within enterocytes) were associated with these severe lesions (Fig. 1B–C). In the liver, intranuclear inclusion bodies typical for a herpesvirus infection, moderate leukocyte stasis and a mixed-cell infiltration were detected (Fig. 1D). Additionally, a peracute neutrophilic interstitial pneumonia and leukocyte stasis were observed in lung sections. The lesions in lung and liver suggested the beginning of a septic process. The remaining examined organs did not show any histopathological alterations. Performed analyses for PCV-2, Rotavirus A, TGEV, PED and *L. intracellularis* detection yielded negative results. Bacteriological studies revealed growth of *E. coli* (non-haemolytic F4 and F5 negative), which was considered irrelevant. FFPE liver sections were tested for herpesvirus by nested-PCR and subsequent sequencing, which revealed 100% identity with PCMV GenBank sequences.

4. Discussion

Co-infection with *C. suis* and PCMV was diagnosed in a fattening pig with reduced body condition and severe diarrhoea by histopathological examination and molecular methods. Although many merozoites were identified in jejunum and ileum sections, no *C. suis* oocysts or further parasites could be detected in faecal samples from this animal by coproscopy. Histologically, mostly merozoite pairs typical for *C. suis* (and not for *Eimeria* spp.) [6], but no multinucleate meronts or oocysts were identified, suggesting a recent infection during the prepatent period. In

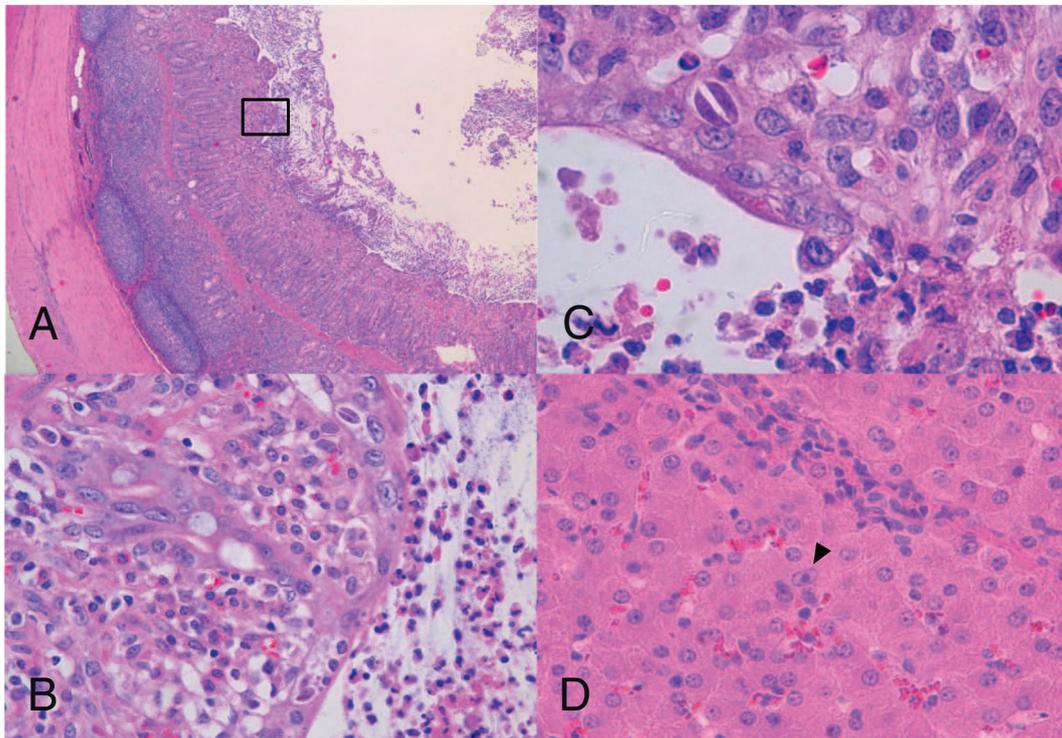

Fig. 1. A–C: Ileum from a 17-week-old pig with diarrhoea and *C. suis* and PCMV co-infection (H & E).

A: Note almost complete loss of intestinal villi; B: Greater magnification from Fig. 1A. Note *C. suis* merozoites in the intestinal mucosa (arrowheads); C: Typical *C. suis* merozoites pair (arrowhead).

D: Liver from the same pig as Fig. A–C. Note typical intranuclear herpesvirus inclusion body in hepatocyte (arrowhead) (H & E).

experimental infections of suckling piglets, it was observed that the peaks of diarrhoea and oocyst shedding frequently do not occur simultaneously. While in many experimental infections the peak of oocyst shedding occurred before the peak of diarrhoea [20–22], in some experiment using high oocysts doses, diarrhoea was observed during the prepatent period, before oocyst shedding started [23]. Also the high amount of water in diarrhoeic faeces could produce a dilution of putatively shed oocysts, thus lowering the diagnostic sensitivity of coproscopy [2]. Therefore, when diagnosing cystoisosporosis in a herd, false negative results could be obtained if only individual animals with diarrhoea are sampled. Consequently, the analysis of pooled faecal samples from several animals is recommended [2,6]. Accordingly, in this study, *C. suis* oocysts were detected in the faeces from further 17–18 week-old fattening pigs with diarrhoea of the group. Diarrhoea persisted for a few days and two weeks later, sneezing and dyspnoea were observed in 10 of the remaining fatteners, providing further clinical evidence of the underlying PCMV infection in the herd.

While very young suckling piglets may develop fatal systemic disease after PCMV infection, severe signs and death are rare in older pigs. However; in naïve herds, a more severe outcome and clinical signs may occur in all age categories after the first contact with the virus [16,24]. Besides, bacterial or viral secondary infections may increase morbidity and mortality in PCMV infections [15]. Here, the lesions observed in the lungs, liver and intestine of the euthanized fattener suggested the beginning of a septic process that might have contributed to the clinical presentation. Secondary bacterial infection in pigs with systemic herpesvirus infection has been also observed during a PCMV outbreak in Hungary [25]. After an acute outbreak and establishing of immunity, the infection has generally a latent course, but pigs might remain infected life-long [24].

The PCMV infection was diagnosed based on the findings in the reported fattener but also based on the clinical signs, necropsies, histopathological and virological studies performed to further 21 pigs of the herd that died or had to be euthanized during the outbreak

(including piglets delivered during the outbreak and older animals) [26]. Details about the PCMV outbreak and pathological aspects not directly associated with *C. suis* infection will not be considered here.

While *C. suis* generally produces clinical disease only in suckling piglets [7], it was surprisingly associated with severe intestinal lesions and diarrhoea in a 17 week-old fattening pig co-infected with PCMV. Furthermore, *C. suis* is likely the cause of diarrhoea for the other fattening pigs in this group since no other potential aetiological agents could be detected, and PCMV is not known as a primary cause of diarrhoea. Moreover, diarrhoea was not among the common clinical signs reported in PCMV outbreaks [16,25]. It has been suggested that PCMV infection might exacerbate porcine respiratory disease complex (PRDC) [27] and other diseases in growers due to its immunosuppressive effect [25,28,29]. PCMV mainly affects the immune function of T lymphocytes and macrophages [28,29] and it is assumed that resistance to *C. suis* and other coccidia is mainly based on cell-mediated immunity [7,30]. Recent research has shown that PCMV induces changes in the transcriptome of the porcine thymus involving immune-related signalling pathways [29] and the micro-RNA expression of infected macrophages, mainly involved in immune and metabolic processes [28]. In experimentally infected piglets, it was observed that several immune-related genes were differentially expressed respect to uninfected animals, including the genes for T-cell receptor (TCR), TLR, NF- κ B, B-cell receptor, TNF- α , p53, and TGF- β , suggesting an influence of PCMV infection on the immune processes of the host [29]. Here, we assume that PCMV might have enhanced *C. suis* infection and enabled the presentation of clinical cystoisosporosis in fattening pigs through the suppression of the host's cell mediated immune response and deterioration of the pigs' general condition. This suggests that under determined circumstances, *C. suis* is also capable of producing clinical disease in older pigs. However; the particular interaction mechanisms between PCMV and *C. suis* are unknown.

Funding

This research did not receive any specific grant from funding agencies in the public, commercial, or not-for-profit sectors.

Conflicts of interest

None.

Acknowledgements

We would like to thank Prof. Bruno Gottstein (Institute of Parasitology Bern) for the critical reading of the manuscript and his valuable suggestions.

References

- [1] H.-C. Mundt, A. Cohnen, A. Dausgchies, A. Joachim, H. Prosl, R. Schmäschke, B. Westphal, Occurrence of *Isoospora suis* in Germany, Switzerland and Austria, *J. Veterinary Med. Ser. B* 52 (2005) 93–97.
- [2] F. Schubnell, S. von Ah, R. Graage, T. Sydler, X. Sidler, D. Hadorn, W. Basso, Occurrence, clinical involvement and zoonotic potential of endoparasites infecting Swiss pigs, *Parasitol. Int.* 65 (2016) 618–624.
- [3] T. Kreiner, H.L. Worliczek, A. Tichy, A. Joachim, Influence of toltrazuril treatment on parasitological parameters and health performance of piglets in the field—an Austrian experience, *Vet. Parasitol.* 183 (2011) 14–20.
- [4] A. Aliaga-Leyton, E. Webster, R. Friendship, C. Dewey, K. Vilaça, A.S. Peregrine, An observational study on the prevalence and impact of *Isoospora suis* in suckling piglets in southwestern Ontario, and risk factors for shedding oocysts, *Can. J. Vet. Res.* 52 (2011) 184–188.
- [5] H.L. Worliczek, A. Joachim, Neonatal Porcine Coccidiosis, in: H. Mehlhorn (Ed.), *Progress in Parasitology*, Parasitol. Res. Monographs, Vol. 2 Springer, Berlin Heidelberg, 2011, pp. 79–91.
- [6] P. Deplazes, J. Eckert, G.V. Samson-Himmelstjerna, H. Zahner, *Lehrbuch der Parasitologie für die Tiermedizin*, 3rd ed, Enke, Stuttgart, 2013.
- [7] S. Gabner, H.L. Worliczek, K. Witter, F.R.L. Meyer, W. Gerner, A. Joachim, Immune response to *Cystoisospora suis* in piglets. Local and systemic changes in T-cell subsets and selected mRNA transcripts in the small intestine, *Parasite Immunol.* 36 (2014) 277–291.
- [8] J.H. Harleman, R.C. Meyer, Life cycle of *Isoospora suis* in gnotobiotic and conventionalized piglets, *Vet. Parasitol.* 17 (1984) 27–39.
- [9] J.H. Harleman, R.C. Meyer, Pathogenicity of *Isoospora suis* in gnotobiotic and conventionalized piglets, *Vet. Rec.* 116 (1985) 561–565.
- [10] H. Mengel, M. Krüger, M.U. Krüger, B. Westphal, A. Swidsinski, S. Schwarz, H.-C. Mundt, K. Dittmar, A. Dausgchies, Necrotic enteritis due to simultaneous infection with *Isoospora suis* and clostridia in newborn piglets and its prevention by early treatment with toltrazuril, *Parasitol. Res.* 110 (2012) 1347–1355.
- [11] J. Vitovec, B. Koudela, M. Kudweis, J. Stěpánek, B. Smíd, R. Dvorák, Pathogenesis of experimental combined infections with *Isoospora suis* and rotavirus in conventional and gnotobiotic piglets, *Zbl. Vet. Med. B.* 38 (1991) 215–226.
- [12] A.J. Davison, Herpesvirus systematics, *Vet. Microbiol.* 143 (2010) 52–69.
- [13] T.C. Mettenleiter, B. Ehlers, T. Müller, K.J. Yoon, J.P. Teifke, Herpesviruses, in: J.J. Zimmerman, L.A. Kariker, A. Ramirez, K.J. Schwartz, G.W. Stevenson (Eds.), *Diseases of Swine*, 10th ed., Wiley-Blackwell, West Sussex, 2012, pp. 434–437.
- [14] K. Heinritz, Atemwegserkrankungen, in: K. Heinritz, H.R. Gindele, G. Reiner, U. Schnurrbusch (Eds.), *Schweinekrankheiten*, 1st ed, Eugen Ulmer, Stuttgart, 2006, pp. 133–134.
- [15] K.J. Yoon, N. Edington, Porcine cytomegalovirus, in: B.E. Straw, J. Zimmerman, S. D'Allaire, D.J. Taylor (Eds.), *Diseases of Swine*, 9th ed., Blackwell Publishing Company, Ames, 2006, pp. 323–329.
- [16] J.P. Orr, E. Althouse, G.C. Dulac, P.J. Durham, Epizootic infection of a minimal disease swine herd with a herpesvirus, *Can. J. Vet. Res.* 29 (1988) 45–50.
- [17] F. McNeilly, I. McNair, D.P. Mackie, B.M. Meehan, S. Kennedy, D. Moffett, J. Ellis, S. Krakowka, G.M. Allan, Production, characterisation and applications of monoclonal antibodies to porcine circovirus 2, *Arch. Virol.* 146 (2001) 909–922.
- [18] D.R. Van Devanter, P. Warrener, L. Bennett, E.R. Schultz, S. Coulter, R.L. Garber, T.M. Rose, Detection and analysis of diverse herpesviral species by consensus primer PCR, *J. Clin. Microbiol.* 34 (1996) 1666–1671.
- [19] B. Ehlers, K. Borchers, C. Grund, K. Frölich, H. Ludwig, H.J. Buhk, Detection of new DNA polymerase genes of known and potentially novel herpesviruses by PCR with degenerate and deoxyinosine-substituted primers, *Virus Genes* 18 (1999) 211–220.
- [20] A. Joachim, L. Schwarz, B. Hinney, B. Ruttkowski, C. Vogl, H.-C. Mundt, Which factors influence the outcome of experimental infection with *Cystoisospora suis*? *Parasitol. Res.* 113 (2014) 1863–1873.
- [21] H.-C. Mundt, A. Joachim, M. Becka, A. Dausgchies, *Isoospora suis*. An experimental model for mammalian intestinal coccidiosis, *Parasitol. Res.* 98 (2006) 167–175.
- [22] H.L. Worliczek, H.-C. Mundt, B. Ruttkowski, A. Joachim, Age, not infection dose, determines the outcome of *Isoospora suis* infections in suckling piglets, *Parasitol. Res.* 105 (Suppl. 1) (2009) S157–62.
- [23] B. Koudela, S. Kucerová, Role of acquired immunity and natural age resistance on course of *Isoospora suis* coccidiosis in nursing piglets, *Vet. Parasitol.* 82 (1999) 93–99.
- [24] W. Zimmermann, H. Plonait, *Einschlusskörperhinitis*, in: K.H. Waldmann, M. Wendt (Eds.), *Lehrbuch der Schweinekrankheiten*, 4th ed, Parey, Stuttgart, 2004, pp. 121–123.
- [25] Z. Deim, R. Glávits, I. Biksi, L. Dencso, A.M. Raczne, Inclusion body rhinitis in pigs in Hungary, *Vet. Rec.* 158 (2006) 832–834.
- [26] H. Marti, A. Stahel, K. Hoffmann, K. Wäsle, M. Engels, T. Sydler, E. Bürgi, M. Hilbe, Epizootic infection of a Swiss swine herd with cytomegalovirus, *J. Comp. Pathol.* 152 (2015) 42.
- [27] M.S. Hansen, S.E. Pors, H.E. Jensen, V. Bille-Hansen, M. Bisgaard, E.M. Flachs, O.L. Nielsen, An investigation of the pathology and pathogens associated with porcine respiratory disease complex in Denmark, *J. Comp. Pathol.* 143 (2010) 120–131.
- [28] X. Liu, S. Liao, Z. Xu, L. Zhu, F. Yang, W. Guo, Identification and analysis of the porcine microRNA in porcine cytomegalovirus-infected macrophages using deep sequencing, *PLoS One* 11 (2016) e0150971.
- [29] X. Liu, Z. Xu, L. Zhu, S. Liao, W. Guo, Transcriptome analysis of porcine thymus following porcine cytomegalovirus infection, *PLoS One* 9 (2014) e113921.
- [30] H.L. Worliczek, W. Gerner, A. Joachim, H.-C. Mundt, A. Saalmüller, Porcine coccidiosis—investigations on the cellular immune response against *Isoospora suis*, *Parasitol. Res.* 105 (Suppl. 1) (2009) S151–5.