

www.bjcancer.com

PROXI is a predictor of survival for gliomas WHO grade II

T Elsir^{1,6}, M Qu^{1,2,5,6}, SG Berntsson², A Orrego¹, T Olofsson³, MS Lindström¹, M Nistér¹, A von Deimling⁴, C Hartmann⁴, D Ribom² and A Smits^{*,2}

Department of Oncology-Pathology, Karolinska Institutet, CCK R8:05, Karolinska University Hospital, S-17176 Stockholm, Sweden; ²Department of Neuroscience, Neurology, Uppsala University, S-75185 Uppsala, Sweden; ³National Board of Forensic Medicine, S-75140 Uppsala, Sweden; ⁴Department of Neuropathology, Institute of Pathology, Ruprecht-Karls-University Heidelberg, and Clinical Cooperation Unit Neuropathology, German Cancer Research Center, 69120 Heidelberg, Germany

BACKGROUND: The clinical course of World Health Organisation grade II gliomas remains variable and their time point of transformation into a more malignant phenotype is unpredictable. Identification of biological markers that can predict prognosis in individual patients is of great clinical value. PROXI is a transcription factor that has a critical role in the development of various organs. PROXI has been ascribed both oncogenic and tumour suppressive functions in human cancers. We have recently shown that PROXI may act as a diagnostic marker for high-grade gliomas. The aim of this study was to address the prognostic value of PROXI in grade II gliomas.

METHODS: A total of 116 samples were evaluated for the presence of PROX1 protein. The number of immunopositive cells was used as a variable in survival analysis, together with established prognostic factors for this patient group.

RESULTS: Higher PROXI protein was associated with poor outcome. In the multivariate analysis, PROXI was identified as an independent factor for survival (P = 0.024), together with the presence of mutated isocitrate dehydrogenase I R132H protein, and with combined losses of chromosomal arms Ip/19q in oligodendrocytic tumours.

CONCLUSION: PROXI is a novel predictor of survival for grade II gliomas.

British Journal of Cancer (2011) 104, 1747-1754. doi:10.1038/bjc.2011.162 www.bjcancer.com

Published online 10 May 2011 © 2011 Cancer Research UK

Keywords: low-grade glioma; astrocytoma; oligodendroglioma; PROX1; prognosis; survival

Adult low-grade gliomas (LGG) are poorly circumscribed diffusely infiltrative brain tumours localised mainly in the cerebral hemispheres. They affect otherwise healthy individuals with an average age of ~40 years at the time of diagnosis. Low-grade gliomas in adults are classified as grade II gliomas according to the World Health Organisation (WHO) classification of brain tumours and consist mainly of astrocytomas, oligodendrogliomas and oligoastrocytomas (Louis et al, 2007). The median survival for LGG is 5-10 years, but clinical outcome varies considerably (Lote et al, 1997). For some patients the disease has an indolent course for many years, whereas others experience rapid tumour progression from the time of diagnosis. Treatment is unsatisfactory and there is no cure for LGG (Soffietti et al, 2010). There is consensus but no evidence that maximal surgical resection prolongs survival in LGG (Keles et al, 2001; Duffau, 2009). A large randomised trial designed to define the optimal timing of radiotherapy showed a prolonged symptom-free survival for patients with LGG receiving adjuvant radiotherapy compared with those irradiated at progression, but no difference in overall survival (Karim et al, 2002; van den Bent et al, 2005).

Received 7 March 2011; revised 14 April 2011; accepted 17 April 2011; published online 10 May 2011

For optimal patient management, clinical parameters with an impact on survival have to be taken into account (Pignatti et al, 2002; Soffietti et al, 2010). Negative prognostic factors for survival are old age, astrocytoma histology, neurological deficit at presentation, large tumour diameter, contrast enhancement and tumours crossing midline (Pignatti et al, 2002). The presence of two or less unfavourable factors identifies low-risk groups, and for these low-risk patients it is probably a good strategy to defer radiotherapy until tumour progression (Pignatti et al, 2002). Many treatment decisions, however, remain unsolved. The clinical management of patients with LGG will benefit from prognostic and predictive biomarkers that can guide therapeutic decisions. One such example is the combined loss of chromosomal arms 1p/19q, the molecular hallmark of oligodendrogliomas and a strong prognostic and predictive marker in these tumours (Ohgaki and Kleihues, 2005).

PROX1 is a transcription factor expressed in the heart, liver, lens, skeletal muscles, pancreas, kidney and in the CNS (Zinovieva et al, 1996). The Drosophila homologue of PROX1, prospero, resembles a tumour suppressor gene by preventing neuroblast self-renewal. In the absence of prospero, cells accumulate forming brain tumours (Betschinger et al, 2006). It has been suggested that PROX1 has a similar role in human malignancies. Decreased expression of PROX1 was found in hepatocellular carcinomas, sporadic breast cancer and carcinomas of the biliary system (Shimoda et al, 2006; Laerm et al, 2007; Versmold et al, 2007). In contrast, PROX1 was overexpressed in colorectal cancer and found to have a role in promoting cancer progression (Petrova et al,

^{*}Correspondence: Dr A Smits; E-mail: anja.smits@neuro.uu.se

⁵ Current address: Department of Neurosurgery, 2nd Affiliated Hospital, Suzhou University, Suzhou 215004, China

⁶These authors contributed equally to this work.



1748

2008). We have recently shown that PROX1 protein is over-expressed in human astrocytic tumours, with highest levels in grade III and IV astrocytomas (Elsir *et al*, 2010). These findings suggest that PROX1 may act as a prognostic factor in human gliomas. In the present study, we have studied the presence of PROX1 protein in correlation with patient survival in a cohort of patients with LGG.

MATERIALS AND METHODS

Tumour samples

Tumour samples with primary histopathological diagnosis of supratentorial WHO grade II glioma were collected from patients aged ≥16 years operated between January 1982 and December 1999 at neurosurgery, Uppsala University Hospital. The ethics committee approved the study protocol and recruitment of patients was based on informed consent. A total number of 152 paraffin-embedded tumour blocks were identified and preexamined by a neuropathologist (TO) to verify representative tumour material. Samples were then sectioned and evaluated by the review neuropathologist (AO), who had not been involved in the primary diagnosis. Tumours were classified as astrocytomas (including gemistocytic astrocytomas), oligodendrogliomas and oligoastrocytomas grade II according to the WHO classification of brain tumours (Louis et al, 2007). Representative areas in the tumour bulk, consisting of predominantly tumour cells (>80%) compared with normal cells, were marked on each slide. Pilocytic astrocytomas, gangliogliomas, pleomorphic xanthoastrocytomas and tumours with signs of anaplasia were excluded (n = 23). Nine samples were of poor technical quality, leaving 120 tumours.

Collection of clinical data

A retrospective chart review was performed for all 120 cases. In four cases, medical files were incomplete and clinical data could not be evaluated, and a total of 116 cases were included in the present study. The following data were collected from the patient records and from CT or MRI scans of the brain: time point of first symptoms, patient age at disease onset, date of operation, date of death, tumour size, tumour location (specific lobe and (sub)-cortical or central location), the presence of contrast enhancement, preoperative performance status according to Karnofsky Performance Status, date and extent of diagnostic surgery (biopsy, subtotal or gross total resection). The extent of tumour resection was based on postoperative CT scans or on the surgeon's operative notes.

Survival was defined as the time point between first symptoms and date of death or end of the study (20 September 2009). Data concerning time of death and the cause of death were collected from central health authorities (the National Cause of Death Register Data).

Validation of PROX1 antibodies

For expression analysis, we evaluated two commercially available anti-PROX1 antibodies, one goat (R&D Systems, Minneapolis, MN, USA; diluted 1:100) and one rabbit polyclonal (ab11941; Abcam, Cambridge, UK; diluted 1:100), raised against the N-terminus and C-terminus of PROX1, respectively. Validation of the sensitivity and specificity of the antibodies was tested previously (Elsir *et al*, 2010). In summary, we tested the antibodies by using SW480 colon carcinoma cells, known to express PROX1, and U2OS osteosarcoma cells, used as a negative control (Petrova *et al*, 2008). Immunostaining by the immunofluorescence technique showed negative staining for the U2OS cells and an identically strong nuclear PROX1 staining in SW480 cells for both antibodies. We then used PROX1 siRNA to knock out gene expression from the SW480 cells

and overexpressed PROX1 cDNA in the negative cell line U2OS. Immunostaining subsequent to these techniques further confirmed the specificity of the antibodies, in agreement with published findings on PROX1 protein (Petrova *et al*, 2008).

PROX1 immunostaining

Immunostaining with anti-PROX1 antibodies was performed on formalin-fixed and paraffin-embedded sections using the Ventana Discovery Automated Stainer (Ventana Medical Systems, Tucson, AZ, USA), following Vendor's instructions. Deparaffinisation took place in the Ventana machine and the heat-induced epitope retrieval incubation was performed in Tris-Borate EDTA buffer pH 8.0. Primary antibody was a goat anti-PROX1 antibody (R&D System), purchased commercially and diluted 1:100 in 1% BSA, 0.1% Tween-20 in PBS. A streptavidin-biotin horseradish peroxidase based DAB kit provided by Ventana was used for detection of immunoreactivity. Secondary antibody was a polyclonal biotinylated rabbit anti-goat (Dako E0466, Dako Sweden AB, Stockholm, Sweden) diluted at 1:500 in Ab-diluent (Ventana Medical Systems). Sections were counterstained with haematoxylin. Finally, slides were subjected to graded ethanol rinses, cleared in Xylene and mounted in Pertex. Sections from a glioblastoma case, known to express high levels of PROX1, were added as a positive control in each Ventana run.

Detection of mutated IDH1 R132H protein

Mutated isocitrate dehydrogenase 1 (IDH1) R132H protein was detected using a monoclonal mouse antibody targeting the mutated IDH1 R132H protein, known as mIDH1R132, as described previously (Capper *et al.*, 2009).

Evaluation of immunostaining

Each section stained by anti-PROX1 antibodies was examined under $\times 100$ –400 magnifications using an Olympus light microscope (UPMTVC, Olympus, Tokyo, Japan) and a coupled Leica camera (DFC320, Leica Microsystems GmbH, Wetzlar, Germany). Representative tumour areas, marked on each section by the neuropathologist, were used for counting PROX1 immunopositive cells. Areas with the highest density of immunopositive cells were chosen. At least 200 cells were counted for each section and the proportion of PROX1 immunopositive tumour cells was calculated. The counts were performed independently by two of the authors (TE and AS). All cases were anonymised before scoring and the authors had no access to the clinical data before counting.

Both authors (TE and AS) also evaluated immunostainings by the MIB-1 antibody, which was performed as part of the diagnostic review. The MIB-1 antibody recognises the Ki-67 protein, which is strongly associated with cell proliferation (Johannessen and Torp, 2006). Samples with the highest amount of Ki-67 immunopositive tumour cells were identified and separated from samples with lower amount of positive cells.

Evaluation of immunostaining with mIDH1R132 was performed by one of the neuropathologists (AvD) as previously reported, and samples were classified as either positive or negative for mutated IDH1 protein (Capper *et al*, 2009).

Fluorescent in situ hybridisation

Fluorescent *in situ* hybridisation analysis (FISH) on paraffin sections to study losses of the chromosomal arms 1p and 19q was performed as described previously (Broholm *et al*, 2008). The commercially purchased probes used for hybridisation were Zytolight SPEC 1p36/1q25 and 19q13/19p13 dual colour probes (Nordic BioSite, Täby, Sweden). Slides were assessed under a fluorescence microscope (Olympus BX50, Olympus Deutschland

GmbH, Hamburg, Germany), and a minimum of 100 non-overlapping nuclei of cells located in the tumour bulk were evaluated for numbers of green (reference probe) and red signals (target probe) in each hybridisation. A tumour was considered deleted when >50% of the nuclei harboured only one red signal of the target probe and the two green signals of the reference probe.

Statistical analysis

The statistical calculations were performed in JMP, version 5.0.1a (SAS Institute Inc., Cary, NC, USA). Survival curves were plotted according to the Kaplan-Meier method (product-limit method) and the log-rank probability test (Mantel-Cox) estimated the prognostic value of the PROX1 expression in the univariate analysis. The Cox proportional hazard model was used to calculate the impact of PROX1 expression in the multivariate analysis together with established prognostic factors. Established clinical prognostic factors for LGG were used in the model (Pignatti et al, 2002), as well as contrast enhancement, extent of resection, radiotherapy and the molecular markers Ki-67, mutated IDH1 R132H protein and combined loss of 1p/19q. The level for confounders to be removed from the model when adjusted for variables already in the model (p-to-remove) was set to > 0.1. The natural logarithm (ln) cumulative hazard plots were made to confirm the assumption of the proportional hazard functions. The significant prognostic factors in the stepwise model were also analysed as products to minimise the possibility of interaction.

RESULTS

Patient characteristics

Clinical characteristics of the 116 patients are presented in Table 1. The mean age at the time of disease onset was 40 years. Patients mostly presented with seizures, others with headaches and cognitive disturbances. The majority of patients had duration of symptoms <6 months and a good preoperative clinical status at the time of surgery. Most common type of surgery was subtotal tumour resection. Almost all patients had radiotherapy. Chemotherapy was given in 22 cases and ruled out in 7 cases, but the exact number of patients receiving chemotherapy could not be evaluated due to insufficient follow-up data at local hospitals (not shown).

Tumour characteristics

The characteristics of the tumours are presented in Table 2. Histopathological diagnoses comprised astrocytomas (including gemistocytic), oligoastrocytomas and oligodendrogliomas WHO grade II. Most tumours were located in the frontal lobe. Others had temporal, parietal, occipital or central location, or involved more than one lobe. The majority of tumours was <6 cm in diameter, showed no contrast enhancement and did not cross midline structures.

Molecular characteristics

Table 3 shows the molecular tumour profiles, summarising the results of PROX1 protein expression, mutated IHD1 R132 protein, combined losses of chromosomal arms 1p and 19q, that is, loss of heterozygosity (LOH) 1p/19q, and Ki-67.

Detection of PROX1 protein PROX1 was detected in all 116 cases and manifested as a well-defined nuclear staining. There was an evident variability between the numbers of PROX1 immunopositive tumour cells in the different samples (Figure 1). We also found some intra-tumoral variability in distribution of PROX1-positive

Table I Clinical characteristics of the patients with WHO grade II gliomas included in the study (n = 116)

Parameter	Number of patients (%)
Gender	7/ // []
Male Female	76 (65.5) 40 (34.5)
Age	40.0
Mean (years)	40.0 years
< 20 20 – 29	3 (2.6) 22 (19.0)
30–39	39 (33.6)
40-49	23 (19.8)
50-59	17 (14.7)
≥60	12 (10.3)
Presenting symptoms	
Seizures	95 (81.9)
Headache	8 (6.9)
Cognitive dysfunction Others	6 (5.2) 7 (6.0)
Preoperative KPS	
> 80	78 (67.3)
≤80	38 (32.7)
Duration of symptoms before operation (months)	
≤6	72 (62.1)
7–12	12 (10.3)
13–24 > 24	12 (10.3) 20 (17.3)
	20 (17.5)
Surgery Biopsy only	37 (31.9)
Subtotal resection	54 (46.5)
Gross total resection	25 (21.6)
Radiotherapy	
Yes	104 (89.7)
No	11 (9.5)
Uncertain	I (0.8)

Abbreviations: WHO = World Health Organisation; KPS = Karnofsky Performance Status.

cells, as well as a minor variation in staining intensity between different tumour cells within the same sample. We counted only clearly positive nuclear stained cells and consequently counted cells in tumour areas with highest number of immunopositive cells. Results of the two independently performed counts showed agreement (i.e., $\leq \! 10\%$ difference in the proportion of positive tumour cells assessed by the two observers) for 89 samples. For 27 cases, the inter-observer variability was $> \! 10\%$. We recounted these samples and grouped them into three categories ($< \! 10\%$ positive cells, $10 \! - \! 30\%$ positive cells and $> \! 30\%$ positive cells). This way we came to a consensus for all samples.

The mean percentage of positive cells for all 116 samples was 15%. Oligoastrocytomas showed a mean of 17.7%, astrocytomas of 16.5%, gemistocytic astrocytomas of 10.6% and oligodendrogliomas of 12.5% PROX1 immunopositive tumour cells. The proportional distribution of PROX1 immunopositive tumour cells was found similar for all three histological groups. Most samples showed PROX1 protein in <10% of the tumour cells, the remaining had between 10 and 30% or >30% immunopositive tumour cells (Table 2).

Detection of mutated IDH1 R132 protein Ninety tumour samples were found to stain for the mutated IDH1 R132H protein (Table 3). In general, most cells stained positively for mIDH1R132 in



Table 2 Tumour characteristics of the WHO grade II gliomas included in the study (n = 116)

Parameter	Number of patients (%)			
Location				
Frontal	56 (48.3)			
Temporal	17 (14.7)			
Parietal	4 (3.4)			
Occipital	I (0.9)			
Central	2 (1.7)			
Corpus callosum	I (0.9)			
Multi-lobular	35 (30.1)			
Histology				
Astrocytoma	32 (27.6)			
Gemistocytic astrocytoma	11 (9.5)			
Oligoastrocytoma	34 (29.3)			
Oligodendroglioma	39 (33.6)			
Largest diameter (cm)				
<6	84 (72.4)			
≽ 6	32 (27.6)			
Contrast enhancement				
Yes	52 (44.8)			
No	64 (55.2)			
Crossing midline				
Yes	34 (29.3)			
No	82 (70.7)			
PROX1 expression (% positive cells)				
<10%	76 (65.5)			
10-30	24 (20.7)			
> 30	16 (13.8)			
Mutated IDH1 protein				
Yes	90 (77.6)			
No	26 (22.4)			
LOH 1p/19q				
Yes	33 (28.4)			
No	83 (Tl.6)			

Abbreviations: IDHI = isocitrate dehydrogenase 1; LOH = loss of heterozygosity.

tumours that harboured the mutated IDH1 R132H protein. It has been reported that this antibody has a high specificity to tumour cells (Capper *et al*, 2009). Therefore, cells within IDH1-positive tumours that are not stained by mIDH1R132 are considered to be non-tumour cells.

Analysis of LOH 1p/19q by FISH Twenty-five oligodendrogliomas showed combined losses of chromosomal arms 1p/19q. One oligodendroglioma had 1p deletion only without loss of 19q, and was considered as LOH 1p/19q negative. Eight oligoastrocytomas showed combined 1p/19q loss. None of the astrocytomas in our series was found with this chromosomal abnormality (Table 3).

Univariate survival analysis

In all, 102 of the 116 identified patients (87%) died at the end of the study. The median follow-up time for the 14 censored patients was 14.5 years (range 10.0–22.5 years). The 5-year survival for the whole patient sample was 58% and the 10-year survival was 32%. Median survival was 6.2 years.

Analysis of the prognostic significance of PROX1 using the Kaplan-Meier model showed that high PROX1 expression (>30% of the tumour cells) correlated with shorter overall survival, compared with lower PROX1 expression (10-30%, respectively, <10% of the tumour cells) (Figure 2A). Dichotomisation of the

Table 3 Molecular profiles of the tumour samples (n = 116)

		Gemistocytic astro (n = 11)	U		Total (n = 116)
≥ 10% PROX1- positive cells	11	3	15	11	40
Mutated IDH1 R132 protein	22	9	28	31	90
LOH 1p/19q Ki-67≅4%	0 5	0 	8 5	25 12	33 23

Abbreviations: IDHI = isocitrate dehydrogenase 1; LOH = loss of heterozygosity.

variable PROX1 expression into \leq 10% and >10% positive cells showed that PROX1 expression >10% was associated with statistically significant shorter overall survival (P=0.0183, logrank test) (Figure 2B).

Multivariate survival analysis (n = 116)

Due to limited sample size in relation to the large number of established prognostic markers, the stepwise exclusion of variables was used to achieve a model with as few variables as possible in the multivariate analyses. Both models (the 'full model' and the 'stepwise model') are presented in Table 4.

Clinical variables and survival Radiotherapy as a variable had an inverse relation to survival that was considered to be a selection bias, and was therefore removed from the Cox model. The variables tumour crossing midline, contrast enhancement and astrocytoma histology were all significant factors for poor overall survival in the multivariate analysis. The variables higher age at disease onset and large tumour size were not associated with shorter overall survival.

Molecular variables and survival Multivariate analysis using the Cox's proportional hazard model identified the variable PROX1 expression as an independent predictor for poor overall survival, in the full model ($P\!=\!0.0310$) as well as in the stepwise model ($P\!=\!0.0237$) (Table 4). The variable IDH1 mutation was identified as an independent predictor for longer overall survival in the full model. Statistical analysis of Ki-67 expression (\cong 4% vs <4%) did not reveal any significant difference in total survival between the two groups. Since all astrocytomas had wild-type 1p/19q status, the impact of LOH 1p/19q as a prognostic factor was not analysed in the whole sample, but used in a separate Cox model including tumours with oligodendrocytic histology only (Table 5).

Survival analysis in oligodendrocytic tumours (n = 73) Multivariate analysis using the Cox's proportional hazard model identified the variable PROX1 expression as an independent predictor for poor survival in the full model (P = 0.0275), as well as in the stepwise model (P = 0.0269) (Table 5). As shown, the clinical variables of younger age at disease onset together with the absence of contrast enhancement had significantly favourable impact on survival in this group. The variable LOH 1p/19q was identified as a strong independent predictor for longer survival in the full model, as well as in the stepwise model. The variable IDH1 mutation was not identified as an independent predictor for longer survival in the oligodendrocytic tumour group.

DISCUSSION

In the present study, we investigated the presence of PROX1 protein and its association with survival in a series of gliomas WHO grade II. We found a correlation between high number of PROX1 immunopositive tumour cells and poor outcome of

Molecular Diagnostics

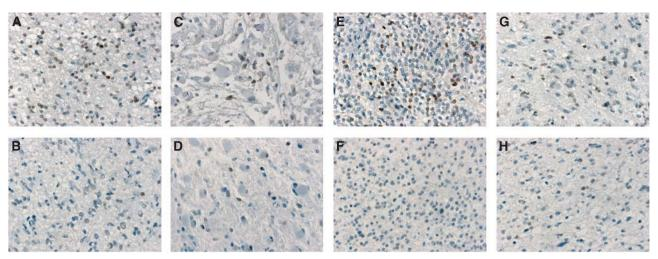

PROXI protein expression in WHO grade II gliomas. Immunohistochemical staining of PROXI (brown colour) demonstrating the variability in Figure I the amount of PROXI immunopositive cells between the different tumours samples. (A and B) Fibrillary astrocytoma with a relatively high respectively low number of PROX1 expressing tumour cells. (C and D) Gemistocytic astrocytoma with a relatively high respectively low number of PROX1 expressing tumour cells. (E and F) Oligodendroglioma with a relatively high respectively low number of PROXI expressing tumour cells. (G and H) Oligoastrocytoma with a relatively high respectively low number of PROX1 expressing tumour cells.

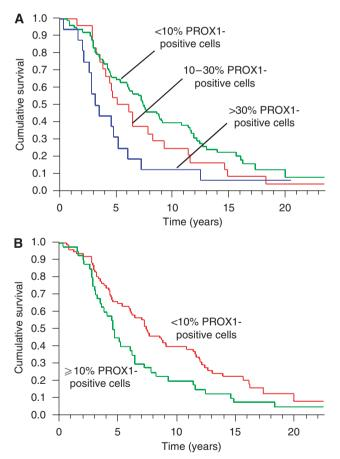

Figure 2 (A) Kaplan-Meier estimates of postoperative survival by the variable PROX1 protein expression for all samples with <10%, 10-30% and > 30% immunopositive tumour cells. (B) Kaplan-Meier estimates of survival by the variable PROXI protein expression after dichotomisation of PROX1 into < 10% and $\ge 10\%$ immunopositive tumour cells (P = 0.0183, log-rank test).

patients. PROX1 emerged as an independent marker for survival in the multivariate analysis, together with established molecular prognostic factors such as LOH 1p/19q and mutated IDH1 R132H

protein. Our results suggest that PROX1 protein expression is a new molecular marker for survival in patients with grade II gliomas.

Low-grade gliomas in adults have a highly variable course of disease. The most common presenting symptoms are epileptic seizures. Epilepsy is often the only symptom during early disease (Smits and Duffau, 2011). It is well known though that LGG grow continuously and lead to neurological disability and ultimately to death (Mandonnet et al, 2003; Schiff et al, 2007; Rees et al, 2009). Clinical parameters correlating with prognosis such as tumour histology, patient age, performance status, tumour size and the presence of contrast enhancement have been used to guide treatment decisions (Pignatti et al, 2002; Soffietti et al, 2010). In essence, we confirmed the prognostic impact of these clinical parameters in the present study, although evaluation by retrospective review of medical files is not optimal. For example, chemotherapy (mostly used as second-line treatment in patients with oligodendrogliomas) could not be included as a variable in the survival analysis due to missing data. Also, contrast enhancement was found more often than expected but we could not discriminate nodular from non-nodular type of contrast enhancement. Only the nodular type of contrast leaking into the tumour has been associated with poor outcome (Pallud et al, 2009).

We found a strong correlation between favourable outcome and LOH 1p/19q in oligodendrocytic tumours, confirming the importance of this biomarker for survival. All astrocytomas in our sample were found to be wild type for 1p and 19q, which is consistent with previous studies on LGG (Pouratian and Schiff, 2010). In addition, the presence of mutated IDH R132H protein was identified as an independent marker for longer survival in our study sample (Yan et al, 2009). Mutations in IDH1 and the clinical implications of this biomarker for gliomas have received considerable attention lately (Von Deimling et al, 2011). Heterozygous point mutations in codon 132 are frequently present in LGG, anaplastic gliomas and secondary glioblastomas, that is, highly malignant tumours that evolve from previously confirmed LGG. In the vast majority of cases, IDH1 mutations affect codon 132 and in 93% of all cases they are of the R132H type (Von Deimling et al, 2011). The development of an IDH1 R132H mutation-specific antibody suitable for immunohistochemistry has largely facilitated detection of mutated IDH1 protein in clinical practice (Capper et al, 2009). As both PROX1 protein expression and mutated IDH1 R132 protein were identified as prognostic factors in our study, we searched for a possible correlation between



Table 4 Cox's proportional hazard model estimating the prognostic impact of PROX1 expression and of established prognostic factors for LGG on survival (n = 116)

		Full model			Stepwise model		
Prognostic factor		Risk ratio	Confidence limits	P-value	Risk ratio	Confidence limits	P-value
Clinical variables							
Age at onset	<40 vs ≥40 years	1.24	0.87-187	0.3167	_	_	_
Performance status	KPS >80 vs ≤80	0.95	0.58-1.60	0.8380	_	_	_
Tumour size	≥6 vs <6 cm	1.37	0.83-2.21	0.2184	_	_	_
Tumour crossing midline	Yes vs no	1.71	1.09-2.67	0.0211	1.71	1.11-2.61	0.0161
Contrast enhancement	Yes vs no	1.62	1.06-2.47	0.0248	1.52	1.01 - 2.28	0.0446
Histology	A vs OA/O	1.22	0.99 – 1.51	0.0624	1.22	1.00-1.50	0.0557
Extent of resection	GTR vs not	0.75	0.43-1.27	0.2951	_	_	_
Molecular variables							
Ki-67 expression	<4% vs ≅4%	0.93	0.51 – 1.65	0.8143	_	_	_
IDH1 mutation	Yes vs no	0.57	0.35 - 0.95	0.0313	0.61	0.39 - 1.02	0.0575
PROX1-positive cells	≥10% vs <10%	1.61	1.04 - 2.47	0.0310	1.63	1.07 - 2.45	0.0237

Abbreviations: KPS = Karnofsky performance status; A = astrocytoma; OA = oligoastrocytoma; O = oligodendroglioma; GTR = gross total resection; IDH = isocitrate dehydrogenase; LGG = low-grade gliomas. Factors removed from the model using the backwards exclusion method (p-to-remove > 0.10): Performance status (at step 1, P = 0.8380), Ki-67 expression (at step 2, P = 0.8627), age at onset (at step 3, P = 0.3101), extent of resection (at step 4, P = 0.2742), tumour size (at step 5, P = 0.1057).

Table 5 Cox's proportional hazard model estimating the prognostic impact of PROX1 expression and of established prognostic factors on survival in patients with oligodendrogliomas and oligoastrocytomas WHO grade II (n=73)

	Full model			Stepwise model			
Prognostic factor		Risk ratio	Confidence limits	P-value	Risk ratio	Confidence limits	P-value
Clinical variables							
Age at onset	<40 vs ≥40 years	2.09	1.14-3.83	0.0177	2.11	1.13-3.85	0.0144
Performance status	KPS > 80 vs ≤ 80	0.76	0.38 - 1.56	0.4474	_	_	_
Tumour size	≥6 vs <6 cm	1.79	0.91 – 3.41	0.0892	1.81	0.95 - 3.37	0.0712
Tumour crossing midline	Yes vs no	1.78	0.95 - 3.27	0.0720	1.76	0.95 – 3.21	0.0722
Contrast enhancement	Yes vs no	2.37	1.32-4.31	0.0040	2.28	1.28-4.09	0.0052
Histology	OA vs O	1.39	1.02-1.92	0.0395	1.32	0.98-1.79	0.0683
Extent of resection	GTR vs not	0.86	0.40-1.71	0.6689	_	_	_
Molecular variables							
Ki-67	<4% vs ≅4%	1.97	0.90-4.11	0.0883	2.02	0.95 - 4.07	0.0662
IDH1 mutation	Yes vs no	0.72	0.36-1.53	0.3786	_	_	_
LOH lp/19q	Yes vs no	1.62	1.15-2.31	0.0052	1.77	1.31 – 2.44	0.0002
PROXI-positive cells	≥10% vs <10%	2.00	1.08-3.70	0.0275	1.98	1.08-3.63	0.0269

Abbreviations: KPS = Kamofsky performance status; OA = Oligoastrocytoma; O = Oligoaendroglioma; CA = Oligoaendroglio

the two biomarkers but did not find any evidence for this (data not shown).

Statistical analysis of Ki-67 expression, with a cutoff of 4%, was not identified as a prognostic marker in our study. This finding is also consistent with previous reports. MIB-1 labelling has been shown particularly useful for differentiating between diffuse and anaplastic astrocytomas, but there is considerable overlap between the labelling index in these different tumours and diverging cutoff values have been proposed (Johannessen and Torp, 2006).

PROX1 is a transcription factor and a key player in the development of the lymphatic system (Wigle and Oliver, 1999). In the mammalian CNS, PROX1 regulates gene expression and is involved in neurogenesis (Wigle et al, 1999; Misra et al, 2008). Inactivation of PROX1 in the developing eye lens leads to the downregulation of the cell cycle inhibitors p27 and p57 and deregulation of E-cadherin (Wigle et al, 1999). Recently, we reported on the expression patterns of PROX1 in astrocytic gliomas. We found overexpression of PROX1 protein in high-grade compared with low-grade gliomas and demonstrated that the

percentage of tumour cells expressing PROX1 correlated with the malignancy grade of the tumour, which prompted further studies with focus on the expression of PROX1 in relation to clinical parameters and patient survival (Elsir *et al*, 2010).

We chose to evaluate PROX1 protein levels by scoring cells as either positive or negative, based on our findings of relatively little variation in staining intensity. In our previous report, we graded immunostaining as strong positive, weak positive or negative. In that study, samples from high-grade gliomas showed a larger variation in staining intensity. The majority of the LGG in the present study contained relatively few PROX1 expressing cells, consistent with our previous findings that PROX1 protein expression was generally higher in high-grade than in low-grade gliomas. One could hypothesise that those tumours in the present study with a higher proportion of immunopositive cells represent a more advanced, less differentiated phenotype than their counterparts with relatively low PROX1 expression. Although still consistent with the histopathological diagnosis of WHO grade II glioma, such tumours displaying a high proportion of

Molecular Diagnostics



PROX1-positive cells may be further advanced on the evolution to anaplastic gliomas compared with tumours with few PROX1 expressing tumour cells. Although the histology of LGG is far less heterogeneous than in high-grade gliomas, LGG are likely to represent clinically different stages of evolution ranging from indolent to more aggressive variants. To be able to foresee early progression of these tumours would help extensively in clinical practice, where more aggressive treatment should be postponed for patients with low risk for tumour progression (Piepmeier, 2009; Soffietti et al, 2010)

Within the limitations of the study design, we made an effort to provide reproducible results and to avoid flaws that commonly occur in retrospective data collection. Samples were identified by searching clinical records of patients operated between 1982 and 1999, and were selected on the basis of the availability of good quality paraffin-embedded tumour blocks only. Samples were reviewed by independent neuropathologists who marked representative tumour areas on the back of the slides to be used for evaluation of immunostaining. Follow-up time of the cohort was long, with a minimum of 10 and up to 25 years.

In conclusion, the present findings support our previous work showing that higher PROX1 protein expression in gliomas reflects a more malignant phenotype. Our study also promotes PROX1 as a prognostic marker for WHO grade II gliomas. Further studies on the functional role of PROX1 as a biomarker in gliomas are warranted.

ACKNOWLEDGEMENTS

This work has been supported by funds from the Uppsala University (AS), the Uppsala University Hospital (AS), the Hanna Eklunds Fond (AS) and the Lions Cancer Foundation at the Uppsala University Hospital (AS), the King Gustav V Jubilee Fund, Stockholm (MN and AS), the Swedish Cancer Society (MN) and the Swedish Research Council (MN). The immunostainings were performed in the context of a KI/Karolinska University Hospital - supported core facility for mouse tissue analysis MTA (MN).

Conflict of interest

The authors declare no conflict of interest.

REFERENCES

- Betschinger J, Mechtler K, Knoblich JA (2006) Asymmetric segregation of the tumor suppressor brat regulates self-renewal in Drosophila neural stem cells. Cell 124: 1241 - 1253
- Broholm H, Born PW, Guterbaum D, Dyrbye H, Laursen H (2008) Detecting chromosomal alterations at 1p and 19q by FISH and DNA fragment analysis - a comparative study in human gliomas. Clin Neuropathol 27: 378 - 387
- Capper D, Zentgraf H, Balss J, Hartmann C, von Deimling A (2009) Monoclonal antibody specific for IDH1 R132H mutation. Acta Neuropathol 118: 599-601
- Duffau H (2009) Surgery of low-grade gliomas: towards a 'functional neurooncology'. Curr Opin Oncol 21: 543 - 549
- Elsir T, Eriksson A, Orrego A, Lindström MS, Nistér M (2010) Expression of PROX1 Is a common feature of high-grade malignant astrocytic gliomas. J Neuropathol Exp Neurol 69: 129-138
- Johannessen AL, Torp SH (2006) The clinical value of Ki-67/MIB-1 labeling index in human astrocytomas. Pathol Oncol Res 12: 143-147
- Karim AB, Afra D, Cornu P, Bleehan N, Schraub S, De Witte O, Darcel F, Stenning S, Pierart M, Van Glabbeke M (2002) Randomized trial on the efficacy of radiotherapy for cerebral low-grade glioma in the adult: European Organization for Research and Treatment of Cancer Study 22845 with the Medical Research Council study BRO4: an interim analysis. Int J Radiat Oncol Biol Phys 52: 316-324
- Keles GE, Lamborn KR, Berger MS (2001) Low-grade hemispheric gliomas in adults: a critical review of extent of resection as a factor influencing outcome. J Neurosurg 95: 735 - 745
- Laerm A, Helmbold P, Goldberg M, Dammann R, Holzhausen HJ, Ballhausen WG (2007) Prospero-related homeobox 1 (PROX1) is frequently inactivated by genomic deletions and epigenetic silencing in carcinomas of the biliary system. J Hepatol 46: 89-97
- Lote K, Egeland T, Hager B, Stenwig B, Skullerud K, Berg-Johnsen J, Storm-Mathisen I, Hirschberg H (1997) Survival, prognostic factors, and therapeutic efficacy in low-grade glioma: a retrospective study in 379 patients. J Clin Oncol 15: 3129-3140
- Louis DN, Ohgaki H, Wiestler OD, Cavenee WK, Burger PC, Jouvet A, Scheithauer BW, Kleihues P (2007) The 2007 WHO classification of tumours of the central nervous system. Acta Neuropathol 114: 97 - 109
- Mandonnet E, Delattre JY, Tanguy ML, Swanson KR, Carpentier AF, Duffau H, Cornu P, Van Effenterre R, Alvord Jr EC, Capelle L (2003) Continuous growth of mean tumor diameter in a subset of grade II gliomas. Ann Neurol 53: 524-528
- Misra K, Gui H, Matise MP (2008) Prox1 regulates a transitory state for interneuron neurogenesis in the spinal cord. Dev Dyn 237: 393-402

- Ohgaki H, Kleihues P (2005) Population-based studies on incidence, survival rates, and genetic alterations in astrocytic and oligodendroglial gliomas. J Neuropathol Exp Neurol 64: 479-489
- Pallud J, Capelle L, Taillandier L, Fontaine D, Mandonnet E, Guillevin R, Bauchet L, Peruzzi P, Laigle-Donadey F, Kujas M, Guyotat J, Baron MH, Mokhtari K, Duffau H (2009) Prognostic significance of imaging contrast enhancement for WHO grade II gliomas. Neuro Oncol 11: 176-182
- Petrova TV, Nykanen A, Norrmen C, Ivanov KI, Andersson LC, Haglund C, Puolakkainen P, Wempe F, von Melchner H, Gradwohl G, Vanharanta S, Aaltonen LA, Saharinen J, Gentile M, Clarke A, Taipale J, Oliver G, Alitalo K (2008) Transcription factor PROX1 induces colon cancer progression by promoting the transition from benign to highly dysplastic phenotype. Cancer Cell 13: 407-419
- Piepmeier JM (2009) Current concepts in the evaluation and management of WHO grade II gliomas. J Neurooncol 92: 253-259
- Pignatti F, van den Bent M, Curran D, Debruyne C, Sylvester R, Therasse P, Afra D, Cornu P, Bolla M, Vecht C, Karim AB (2002) Prognostic factors for survival in adult patients with cerebral low-grade glioma. J Clin Oncol 20: 2076 - 2084
- Pouratian N, Schiff D (2010) Management of low-grade glioma. Curr Neurol Neurosci Rep 10: 224-231
- Rees J, Watt H, Jäger HR, Benton C, Tozer D, Tofts P, Waldman A (2009) Volumes and growth rates of untreated adult low-grade gliomas indicate risk of early malignant transformation. Eur J Radiol 72: 54 - 64
- Schiff D, Brown PD, Giannini C (2007) Outcome in adult low-grade glioma: the impact of prognostic factors and treatment. Neurology 69: 1366 - 1373
- Shimoda M, Takahashi M, Yoshimoto T, Kono T, Ikai I, Kubo H (2006) A homeobox protein, prox1, is involved in the differentiation, proliferation, and prognosis in hepatocellular carcinoma. Clin Cancer Res 12:
- Smits A, Duffau H (2011) Seizures and the natural history of WHO grade II gliomas: a review. Neurosurgery 68: 1326-1333
- Soffietti R, Baumert BG, Bello L, von Deimling A, Duffau H, Frénay M, Grisold W, Grant R, Graus F, Hoang-Xuan K, Klein M, Melin B, Rees J, Siegal T, Smits A, Stupp R, Wick W (2010) Guidelines on management of low-grade gliomas: report of an EFNS-EANO* Task Force. Eur J Neurol 17: 1124 - 1133
- van den Bent MJ, Afra D, de Witte O, Ben Hassel M, Schraub S, Hoang-Xuan K, Malmström PO, Collette L, Piérart M, Mirimanoff R, Karim AB (2005) Long-term efficacy of early versus delayed radiotherapy



1754

- for low-grade astrocytoma and oligodendroglioma in adults: the EORTC 22845 randomised trial. *Lancet* **366**: 985 990
- Versmold B, Felsberg J, Mikeska T, Ehrentraut D, Köhler J, Hampl JA, Röhn G, Niederacher D, Betz B, Hellmich M, Pietsch T, Schmutzler RK, Waha A (2007) Epigenetic silencing of the candidate tumor suppressor gene PROX1 in sporadic breast cancer. *Int J Cancer* 121: 547 554
- Von Deimling A, Korshunov A, Hartmann C (2011) The next generation of glioma biomarkers: MGMT methylation, BRAF fusions and IDH1 mutations. *Brain Pathol* 21: 74-87
- Wigle JT, Chowdhury K, Gruss P, Oliver G (1999) Prox1 function is crucial for mouse lens-fibre elongation. *Nat Genet* 21: 318-322
- Wigle JT, Oliver G (1999) Prox1 function is required for the development of the murine lymphatic system. *Cell* 98: 769–778
- Yan H, Bigner DD, Velculescu V, Parsons DW (2009) Mutant metabolic enzymes are at the origin of gliomas. Cancer Res 69: 9157-9159
- Zinovieva RD, Duncan MK, Johnson TR, Torres R, Polymeropoulos MH, Tomarev SI (1996) Structure and chromosomal localization of the human homeobox gene Prox 1. *Genomics* 35: 517-522