### **REVIEW**



# Total knee arthroplasty in valgus knee deformity: is it still a challenge in 2021?

D. Alesi<sup>1</sup> · A. Meena<sup>3</sup> · S. Fratini<sup>1</sup> · V. G. Rinaldi<sup>1</sup> · E. Cammisa<sup>1</sup> · G. Lullini<sup>4</sup> · V. Vaccari<sup>1</sup> · S. Zaffagnini<sup>1,2</sup> · G. M. Marcheggiani Muccioli<sup>1,2</sup>

Received: 12 October 2020 / Accepted: 2 January 2021 / Published online: 15 February 2021 © The Author(s) 2021

#### **Abstract**

Total knee arthroplasty in valgus knee deformities continues to be a challenge for a surgeon. Approximately 10% of patients who undergo total knee arthroplasty have a valgus deformity. While performing total knee arthroplasty in a severe valgus knee, one should aware with the technical aspects of surgical exposure, bone cuts of the distal femur and proximal tibia, medial and lateral ligament balancing, flexion and extension gap balancing, creating an appropriate tibiofemoral joint line, balancing the patellofemoral joint, preserving peroneal nerve function, and selection of the implant regarding constraint. Restoration of neutral mechanical axis and correct ligament balance are important factors for stability and longevity of the prosthesis and for good functional outcome. Thus, our review aims to provide step by step comprehensive knowledge about different surgical techniques for the correction of severe valgus deformity in total knee arthroplasty.

**Keywords** Valgus knee · Total knee arthroplasty · Surgical approach · Soft tissue balance

### Introduction

Total knee arthroplasty (TKA) in valgus knee deformities continues to be a challenge in prosthetic surgery. Approximately 10% of patients undergoing total knee arthroplasty have a valgus deformity, i.e., valgus of > 10° [1]. Osteoarthritis is the most common cause of valgus deformity, even though other events and diseases such as post-traumatic arthritis, rheumatoid arthritis, rickets, and renal osteodystrophy can lead to a valgus knee [2]. The valgus arthritic knee is often a complex deformity characterized by hypoplastic lateral condyle, lateral tibial plateau bone loss, external rotation deformity of the tibia, femoral and tibial metaphyseal valgus remodeling, and patellar malalignment [3, 4]. Moreover,

- ☐ G. M. Marcheggiani Muccioli marcheggianimuccioli@me.com
- <sup>1</sup> 2nd Orthopedic and Traumatologic Clinic, IRCCS Istituto Ortopedico Rizzoli, Via G.B. Pupilli 1, 40136 Bologna, Italy
- University of Bologna, Bologna, Italy
- <sup>3</sup> VMMC and Safdarjung Hospital, Central Institute of Orthopedics, New Delhi 110029, India
- <sup>4</sup> UO Medicina Riabilitativa e Neuroriabilitazione, IRCCS Istituto delle Scienze Neurologiche, Via Altura 3, 40139 Bologna, Italy

tightening of lateral soft tissue structures including ilio-tibial band (ITB), lateral collateral ligament (LCL), posterolateral capsule (PLC), posterior cruciate ligament (PCL), and popliteus tendon (POP) and concomitant instability can be found in valgus knee deformity. In rare cases, the lateral head of the gastrocnemius and the long head of the biceps femoris are also affected. These soft tissue contractures are responsible for lateral patellar subluxation, patellofemoral maltracking symptoms and represent the prevalent cause of postoperative knee instability [5]. Tightening of lateral soft tissue structures may be associated with attenuation of Medial Collateral Ligament (MCL), and sometimes MCL is incompetent when the deformity is severe. Thus, attaining a well-balanced TKA can be extremely difficult and challenging.

Many classifications are given for valgus deformity of the knee and these are typically based on the severity of the deformity and the extent of soft tissue involvement. Ranawat et al. [6], Krackow et al. [7], Lombardi et al. [3] described a similar classification of valgus malalignment. Ranawat described three grades for valgus deformity (Grade I, Grade II, and Grade III valgus knee). In Grade I, valgus deviation is less than 10°, it is correctable by varus stress test and the MCL is functional and intact. This type accounts for 80% of all valgus knees. In Grade II (15% of valgus knees), the axis



deviation ranges between  $10^\circ$  and  $20^\circ$  and MCL is functionally elongated. Grade III, accounting for the remaining 5% of valgus knees, includes an axis deviation higher than  $20^\circ$ , with severe impairment of medial stabilizing elements. In these cases, a constrained implant should be required.

While performing total knee arthroplasty in a severe valgus knee, the technical aspects of surgical procedure, i.e., bone cuts of the distal femur and proximal tibia, medial and lateral ligament balancing, flexion and extension gap balancing, creating an appropriate tibiofemoral joint line, balancing the patellofemoral joint, preserving peroneal nerve function, and selection of the implant regarding constraint should be taken in particular account. Restoration of neutral mechanical axis and correct ligament balance are important factors for stability and longevity of the prosthesis and for good functional outcome.

Thus, our review aims at providing a step by step comprehensive analysis of different surgical techniques for the correction of severe valgus deformity in total knee arthroplasty.

## **Surgical considerations**

## **Preoperative evaluation**

Preoperative planning is strongly recommended before all total knee arthroplasties and surgeon must inform treated patients about potential peroneal palsy in cases of severe valgus deformity. Surgical management depends on the extent of deformity.

Preoperatively, every candidate should be clinically evaluated for weight-bearing alignment, flexion contracture, and ligamentous instability along with preoperative radiological assessment including weight-bearing anteroposterior, lateral, and sunrise radiographs as well as measurement of the limb axis deviation with long-standing views of the knee for overall coronal alignment. Radiographs should be evaluated for osseous deformity, patellar thickness and position, alignment of the ipsilateral hip, soft tissue laxity such as medial—lateral opening and/or tibial subluxation, appropriate angles of femoral and tibial resection and the need for augmentation of osseous deficiencies. On the lateral radiograph, any posterior osteophytes should be identified and then removed during surgery as they may hinder the range of motion as well as the soft tissue balance.

## Surgical approach

### Medial parapatellar approach

In TKA for both varus and valgus knees, medial parapatellar approach is the standard approach and most surgeons prefer this technique. Satisfactory long-term results with this

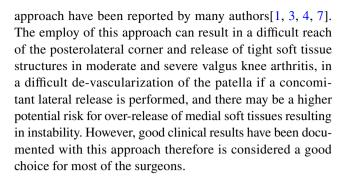

#### Lateral parapatellar approach

The use of a medial parapatellar approach in moderate and severe valgus arthritic knee may present more difficulties in the reach of the posterolateral corner for the releases. However, Buechel [8], Fiddian [9], and Keblish [10] suggested the lateral parapatellar approach (LPA) reporting a better clinical outcome compared to the medial one when performing a TKA for a valgus knee. LPA has been advocated as an alternative to the medial one as it facilitates direct access for the release of tight lateral ligamentous structures with preservation of the medial structures, optimizes patellar tracking, and preserves medial blood supply to the patella, reducing the use of constrained implants [11].

LPA may be associated with technical difficulties and complications, including the possible need of a tibial tubercle osteotomy to achieve an adequate exposure and difficulties in the soft tissue closure after alignment correction. To overcome these complications, other authors introduced a modified LPA [11–14] reporting satisfactory clinical results. However, the lateral approach is still considered a second choice due to its technical difficulties.

## Mechanical alignment and bone resection

In mechanically aligned TKAs, there should be a neutral coronal plane alignment and bone cut should be orthogonal to the mechanical axis. In a valgus knee, both femoral and tibial pathology should be addressed with respective bone cuts to achieve this goal. The normal knee typically has  $6^{\circ}$  of valgus angle; however, in some cases, after surgical correction and despite achieving this desired  $6^{\circ}$  of femoro-tibial valgus angle, there may be a residual valgus malalignment [15]. Hence, distal femoral resection should be performed with  $2^{\circ}$  of over-correction to maximize restoration of the mechanical axis. Therefore  $3^{\circ}$  of valgus is used to prevent under-correction of the underlying deformity as opposed to the typical  $5^{\circ}$  to  $7^{\circ}$  of valgus used for a varus knee [1, 3].

Some authors have reported that under-corrected knees do not behave differently from well-aligned knees, while over-corrected knees with varus deformity showed a statistically higher rate of complications and lower Knee Society



Score (KSS). In case of a fixed severe valgus knee, an overcorrection of the Hip–Knee–Ankle angle (HKA) should be avoided, especially regarding the tibial mechanical angle. However, a residual valgus angle of more than 6° can induce patellar maltracking [16, 17].

For distal femoral resection, the medial femoral condyle represents a reference point. A minimal amount of bone should be removed from the lateral femoral condyle because of wear and atrophy of this condyle. This will allow restoration of the joint line [3].

In the valgus malaligned knee, the posterior lateral femoral condyle is often deficient and so relying on the posterior condylar axis can result in malrotation of the femoral component. Instead, the anteroposterior (AP) axis (Whiteside's line), the trans-epicondylar axis, and the tibial shaft axis should be used as reference to achieve correct femoral component rotation [18].

The tibial cut should be orthogonal to the tibial mechanical axis. Before the tibial cuts are made, alignment should be confirmed with the alignment guide because if the planned tibial cut is based on proximal tibial anatomy, this may result in under-correction of the deformity if there is unrecognized extra-articular tibial valgus [19].

## Soft tissue balancing

Soft tissue balancing is not only the key component in achieving good functional results and knee stability following knee arthroplasty but also the most challenging aspect of primary total knee arthroplasty in a valgus knee. Although over the three decades several approaches and soft tissue procedures have been advocated, there is no consensus regarding the structures that need to be addressed during TKR and the order of their release. However, an adequate lateral soft tissue release should be performed to prevent residual valgus deformity and patellofemoral alignment problems [20] avoiding extensive releases that may lead to a high incidence of complications, i.e., residual instability. Partial releases were then introduced as a safe procedure [21] to guarantee a correct soft tissue balancing during TKR. All described technique and clinical outcomes are resumed in Table 1.

A very high rate of late-onset instability is reported when the ITB is divided transversely above the joint line, and the LCL and the POP are released from the lateral femoral condyle. Peroneal nerve palsy and/or late-onset instability are reported with large lateral release [22]. Peroneal palsy is the most serious possible complication. Keeping the knee in slight flexion in immediate postoperative period may help to prevent this complication.

In 1979, Insall et al. [23] described a soft tissue balancing technique in which the ITB, lateral capsule, LCL, POP tendon, and posterior capsule were released along with lateral

retinaculum; this technique led to a very high rate of lateonset instability.

Whiteside [24] recommended sequential releases of the ITB, POP, LCL, and lateral head of the gastrocnemius even though such release may not be adequate because of lateonset instability. He noticed that the POP tendon needed to be released only in cases of extreme tightness. Moreover, he performed a tibial tubercle transfer when the Q angle (the angle subtended by the quadriceps and patellar tendons) was > 20° although this procedure can lead to non-union and subsequent extensor mechanism problems.

In 2004, Clarke et al. described the "pie crust" technique, in which they release PLC and ITB using multiple horizontal stab cuts, which leads to possible indirect stretching of the LCL. They reported a good range of motion and good functional results according to the Knee Society Scores in 19 knees with correction of the deformity to a mean of 5° (range 2 to 7) at 24 and 69 months follow-up [25, 26].

In 2005, Ranawat et al. [6] developed a less extensive "inside-out" technique of soft tissues release. In this technique, the soft tissues are balanced by using electrocautery in extension to achieve a rectangular gap after resection of femur and tibia. First, they removed marginal osteophytes and PCL was released. Then, the posterior capsule and posterolateral capsular complex was released along the proximal tibial border. POP was not usually released. If the ITB was tight, they performed a "pie crusting" technique by creating multiple small cuts in the ITB to increase the length preserving continuity. Once extension gap was balanced, they achieved equal flexion gap by resection of posterior femoral condyle parallel to the tibial cut. In 35 patients, no cases of delayed instability were reported while implant survivorship was 100% at ten years and 83% at 15 years after implantation of a posterior stabilized or constrained TKA. This technique was used by others with good functional results and correction of the deformity [27].

Aglietti et al. [28] performed "inside-out" release sequence with additional release of LCL by using Pie crusting technique for knee arthroplasty in valgus deformity. They reported good range of motion and good functional outcome in 53 knees at 5 and 12 years follow-up and concluded that selective multiple puncture release of the lateral soft tissues of the knee joint can correct moderate to severe valgus deformities independently from the implant. Peroneal nerve may be at risk when puncturing the posterolateral corner of the knee at the level of the joint line. Clarke et al. [29], in an MRI study, reported that the distance between peroneal nerve and tibial corner was 0.9 to 2.2 cm and that the nerve was always separated from the bone by the interposition of the lateral gastrocnemius so pie crusting should then be safe enough to avoid nerve injuries.

McAuley et al. [30] retrospectively reviewed the results of 100 knees with a valgus deformity of 8° or more treated



iable i Soit ussue release K	day according	iabie i son ussue ferease techniques described for vargus rifee confection in a ray and then chinical outcomes		
Author	No. of patients	Years of follow-up	Soft tissue release technique	Clinical outcomes
Insall (1979) [21]	220	3–5 years	ITB, lateral capsule, LCL, POP, and posterior capsule along with lateral retinaculum	Postoperative HSS score: (62%) excellent; (28%) good; (4.5%) fair; (5.5%) poor
Whiteside (1999) [24]	231	6 years	LCL, POP, ITB, Posterior capsule	None
Clarke (2004) [26]	24	24–69 months	Pie crust technique of the posterolateral capsule and ITB	mKSS: 97 (range 87–100) mROM: 121° (range 100°–145°)
Ranawat (2005) [6]	35	5 years	"Inside-out" technique PCL, Pie crust technique of the posterolateral capsule and ITB	Modified mKSSc score: 93 points postoperatively mKSSf: 81 points mROM: 110° both preoperatively and postoperatively The mean coronal alignment was corrected from 15° of valgus preoperatively to 5° of valgus postoperatively
Aglietti (2007) [28]	48	5 years	Posterolateral capsule, LCL, ITB	KSSc: 90 points KSSf: 83 points
McAuley (2008) [30]	100 knees	Mean 8.2 years; range 0.1–18.2 years	"Outside-in" releases (LCL and popliteus from the lateral epicondyle followed by deeper structures) in 46 knees "Inside-out" like Ranawat technique in 32 knees	KSS (89 $\pm$ 13) when LCL and popliteus tendon preserved KSS (76 $\pm$ 24) when both released LCL and POP release increased the revision by 19.9 times LCL and POP release had lower KSS mediolateral laxity (more laxity) than those that had release of neither or one of the two structures
Politi and Scott (2004) [31] 35 knees	35 knees	Averaged 41.6 months (range 24–67 months)	41.6 months (range 24–67 months) Cruciform release of lateral retinaculum, PCL partially release only if excessive tight in flexion, release of the ITB and posterolateral capsule	Preoperative valgus averaged 17°, and ROM averaged 10°–107° Postoperative valgus averaged 4.8°, average postoperative ROM was 2° to 110° Stable flexion and extension gaps were achieved in all cases
Mayer (2012) [32]	47 patients (51 knees)	47 patients (51 knees) Mean follow-up time was 42±23 months (range 19–107 months)	Excision of the menisci and cruciate ligaments, Posterolateral capsular release as the sole method of lateral release	Preoperative Valgus angle $17.5 \pm 4.6$ (range $11-31$ degrees) Postoperative $6.3 \pm 2.2$ (range $2-11$ degrees) $(p < 0.0001)$ Knee score improved from $5.4 \pm 17.7$ (range $20-61$ points) preoperatively to $88.2 \pm 15.8$ (range $45-100$ points) $(p < 0.0001)$ Functional score improved from $24.8 \pm 24.7$ (range $20-80$ points) preoperatively to $70 \pm 30$ (range $20-100$ points) $(p < 0.0001)$



lable 1 (continued)				
Author	No. of patients	Years of follow-up	Soft tissue release technique	Clinical outcomes
Peters (2013) [33]	238 valgus knees		Selective release of the popliteus and PCL. Selective release of the ITB. Rarely release tral or varus knees ( <i>p</i> < 0.001) of the lateral posterior capsule and release of the LCL KSS values in valgus knees with zero releases with one or two releases with one or two releases	Selective release of the popliteus and PCL. Valgus knees required more releases than neu-Selective release of the ITB. Rarely release tral or varus knees (\$\rho < 0.001\$) of the lateral posterior capsule and release Greater preoperative deformity required a of the LCL greater number of releases KSS values in valgus knees with zero releases were greater compared with valgus knees with one or two releases

TB llio-tibial band, LCL Lateral collateral ligament, PCL Posterior cruciate ligament, POP Popliteus tendon, HSS Hospital for special surgery score, KSS Knee Society Score, KSSc Knee Society ety Score clinical, KSSf Knee Society Score functional, mKSS mean Knee Society Score with different implants and lateral release techniques and reported that resection of the LCL and POP during surgery was associated with high rates of reoperation, possibly due to instability.

Politi and Scott [31] described a technique for posterolateral capsular release in a cruciform pattern using a vertical cut followed by a horizontal cut. The PCL of all the knees was preserved. All knees had a valgus deformity of 15° or more and they reported good stability and deformity correction. They emphasized the need for minimal bone cuts even when almost no bone was resected from the lateral femoral condyle.

Mayer et al. [32] reported results of TKA in valgus deformity using a posterolateral capsular release as the sole method of lateral release. They retrospectively reviewed 42 patients and, in all cases, knees were successfully balanced without the need for further release of other structures.

Peters et al. [33] found that an increase in valgus deformity required more soft tissue releases. Xie K et al.[5] reported that increased severity of preoperative deformity correlated with the need for more soft tissue release but, it did not correlate with the need for lateral retinacular release. Selective soft tissue release for primary valgus TKA was effective without increasing prosthetic constraint.

Medial reconstruction is also an effective approach to deal with the severe valgus knee deformity. Healy et al. [34] and Krackow et al. [7, 35] recommended medial soft tissue advancement combined with lateral soft tissue releases. Currently, the techniques for medial reconstruction consist of MCL advancement by ligament suture and screw-washer combination and MCL advancement with bone plug recession by ligament suture, with a complete prior release of the lateral soft tissue. However, different levels of medial laxity were reported in the post-op due to the ligament suture that was woven into the MCL in the direction of the tendon fibers and to the fact that patients were often affected by osteoporosis, which resulted in failed ligament loading, poor fixation and contributed to the medial instability and recurrent valgus deformities [36]. Considering these facts in 2018, Mou et al. recommended medial femoral epicondyle up-sliding osteotomy to up-slide the osteotomized epicondyle with the MCL origin to provide medial tightening. After medial and lateral balance was achieved, the bone fragment was fixed using hollow screws augmented by washers for bony union. They found this technique as a safe and effective method for the correction of valgus knees, particularly for severe valgus knees.

In cases of severe or rigid valgus deformity, lateral soft tissue release may not adequately balance the knee; therefore, the division of LCL and POP may be required even though this may lead to postoperative instability. Conventional lateral epicondylar osteotomy for the release of LCL and POP tendon can be not enough controlled



and may result imprecise [37]. Due to these limitations, sliding osteotomy of the lateral femoral condyle can be performed without computer navigation [38] or with computer navigation [37, 39]. This is a useful technique for soft tissue balancing in TKA with severe valgus deformity where transfer of the femoral condyle with its ligamentous insertions, provides an indirect release of the LCL, POP tendon, and part of the PLC.

Brilhault et al. [38] described a sliding osteotomy of the lateral epicondyle for rigid valgus deformities but this approach can improve the risk of subsequent pseudoarthrosis. Mullaji et al. [37] used navigation for lateral femoral epicondylar osteotomy during valgus TKAs, allowing precise, controlled and quantitative lengthening of the tight lateral soft tissue structures and a proper restoration of soft tissue balance. They used internal fixation with compression screws coupled with large contact surfaces of cancellous bone at the osteotomy site which allowed early postoperative rehabilitation and good union at the osteotomy site. Hadjicostas et al. [39] reported that condylar transfer allows the use of smaller polyethylene inserts since the need of PCL release is minimum and bone stock is preserved for eventual future revision surgery. Moreover, rotation of the femoral component, determined by balancing of the femoral flexion gap, improves patellofemoral tracking and produces collateral ligaments balance. Li et al. [40] reported that lateral femoral sliding osteotomy is an effective and safe technique for TKA with severe valgus deformity over 20° and satisfactory outcomes were achieved without the use of constrained implants and with a low risk of common peroneal nerve injury. However, drawbacks such as non-union, malunion of the osteotomized fragments, increased surgery time, and delayed mobilization are associated with medial and lateral condyle osteotomy.

Computer-assisted surgery can provide the correct positioning of the lateral epicondyle in order to balance the knee on the lateral side without ligament release. It also provides information for the correct balancing of flexion, extension, and rotational alignment and records of mediolateral laxity in flexion and extension can be obtained with the navigation system. However, repeated measurements during surgery add more time to the procedure [39].

There is not enough evidence in the literature to conclude which is the best technique for lateral soft tissues release. There are neither prospective nor controlled studies on this issue; however, there has been a trend toward minimal release over the past few years, with extensive release being associated with higher instability, loosening, and reoperations. Soft tissues should be carefully released, with the goal of retaining partial integrity of the lateral soft tissue stabilizers.



## Implant choice

There is no consensus on the degree of implant constraint that should be used in valgus knee arthroplasty. Both cruciate-retaining (CR) and cruciate-sacrificing TKA implants have been used with satisfactory clinical results. On one hand, some authors [1, 3, 22, 41] suggest PCL-substituting implant designs to avoid concerns with PCL balancing and deal with a potentially abnormal native ligament. On the other hand, other authors [3, 4, 7, 30, 31] believe cruciate-retaining designs are to prefer to preserve condylar bone in the event of further revision surgery especially among younger patients. Moreover, some authors employed primary constrained components both with and without stem extensions [22, 41].

The choice of implant, however, must be based on the degree of joint instability and the presence of bone defects.

For Grade I valgus knees, CR implants can be used, but proper bony resections with adequate soft tissue balancing are necessary for TKA long-term survival.

In presence of laxity on the coronal plane, due to MCL insufficiency, a greater constraint such as posterior-stabilized (PS), condylar constrained knee (CCK) or hinged implants should be used instead of CR implants to achieve appropriate stability and deformity correction [42]. When the coronal deformity is mild (< 10°) but the MCL tension is inadequate, PS implant can be used. However, in the case of more severe deformities, the mechanical stresses absorbed by the polyethylene cam can lead to premature implant wear and early loosening. For this reason, many surgeons rely on a CCK implant, which has a larger cam and can adopt stems that distribute and dissipate joint stresses along the metaphysis and the diaphysis, with the drawback that it is necessary to remove a larger portion of femoral intercondylar bone to accommodate the femoral box, which decreases the remaining bone stock available for revisions.

CCK implants, when used in the arthritic valgus knee, show good results at mid-term follow-up, with a survival rate of around 97% [22, 43, 44], also without the use of stem extension [41], but little is known about their performance beyond 10 years.

In the case of elderly patients with severe ligamentous insufficiency and multiplanar instability, major bone defects, hyperlaxity, valgus deformity greater than 20° or rheumatoid arthritis, a hinged implant should be the choice, preferably coupled with a fixed bearing because, as suggested by Gehrke et al., the latter improves patellar tracking in the valgus knee [45, 46].

Unfortunately, although hinged implants provide optimal stability in severe valgus deformities with multiplanar instability, they are subject to several limitations, including the need to cement long stems into the tibia and femur, which

can be an obstacle to removing them during revisions, and the not negligible risk of loosening or rupture of the implant.

Regarding outcomes, hinged implants in patients with valgus deformity showed a survival rate of 79% at 13 years follow-up [46]. Furthermore, the combination of a valgus deformity with an age at the time of surgery of less than 60 years showed a survival rate of only 64% after 13 years of follow-up comparing to patients with pre-existing varus deformity and age over 60 years at the time of surgery, where it was 95% after the same period of time [45].

When possible, therefore, it is advisable to use the lowest possible degree of constraint to achieve optimal stability.

#### Conclusion

The surgical treatment of valgus knee deformity can still present a number of unique challenges. Multiple surgical techniques have been described to treat this dysfunction with satisfactory clinical results; moreover, the adherence to a stepwise approach to deformity correction and implant choice is recommended.

**Funding** Open Access funding provided by Alma Mater Studiorum - Università di Bologna. This research received no specific grant from any funding agency in the public, commercial, or not-for-profit sectors.

## Compliance with ethical standards

Conflict of interest The authors declare that they have no conflict of interest.

Open Access This article is licensed under a Creative Commons Attribution 4.0 International License, which permits use, sharing, adaptation, distribution and reproduction in any medium or format, as long as you give appropriate credit to the original author(s) and the source, provide a link to the Creative Commons licence, and indicate if changes were made. The images or other third party material in this article are included in the article's Creative Commons licence, unless indicated otherwise in a credit line to the material. If material is not included in the article's Creative Commons licence and your intended use is not permitted by statutory regulation or exceeds the permitted use, you will need to obtain permission directly from the copyright holder. To view a copy of this licence, visit http://creativecommons.org/licenses/by/4.0/.

### References

- Elkus M, Ranawat CS, Rasquinha VJ et al (2004) Total knee arthroplasty for severe valgus deformity. Five to fourteen-year follow-up. J Bone Joint Surg Am 86:2671–2676. https://doi. org/10.2106/00004623-200412000-00013
- Nikolopoulos D, Michos I, Safos G, Safos P (2015) Current surgical strategies for total arthroplasty in valgus knee. World J Orthop 6:469–482. https://doi.org/10.5312/wjo.v6.i6.469

- Lombardi AV, Dodds KL, Berend KR et al (2004) An algorithmic approach to total knee arthroplasty in the valgus knee. J Bone Joint Surg Am 86(2):62–71. https://doi.org/10.2106/00004623-200412002-00010
- Rajgopal A, Dahiya V, Vasdev A et al (2011) Long-term results of total knee arthroplasty for valgus knees: soft-tissue release technique and implant selection. J Orthop Surg (Hong Kong) 19:60–63. https://doi.org/10.1177/230949901101900114
- Xie K, Lyons ST (2017) Soft tissue releases in total knee arthroplasty for valgus deformities. J Arthroplasty 32:1814–1818. https://doi.org/10.1016/j.arth.2017.01.024
- Ranawat AS, Ranawat CS, Elkus M et al (2005) Total knee arthroplasty for severe valgus deformity. J Bone Joint Surg Am 87(1):271–284. https://doi.org/10.2106/JBJS.E.00308
- Krackow KA, Jones MM, Teeny SM, Hungerford DS (1991) Primary total knee arthroplasty in patients with fixed valgus deformity. Clin Orthop Relat Res 273:9–18
- Buechel FF (1990) A sequential three-step lateral release for correcting fixed valgus knee deformities during total knee arthroplasty. Clin Orthop Relat Res 260:170–175
- Fiddian NJ, Blakeway C, Kumar A (1998) Replacement arthroplasty of the valgus knee. A modified lateral capsular approach with repositioning of vastus lateralis. J Bone Joint Surg Br 80:859–861. https://doi.org/10.1302/0301-620x.80b5.7626
- Keblish PA (1991) The lateral approach to the valgus knee.
   Surgical technique and analysis of 53 cases with over two-year follow-up evaluation. Clin Orthop Relat Res 271:52–62
- Li H, Ponzio DY, Ong A et al (2019) Total knee arthroplasty for fixed valgus deformity correction using a modified lateral parapatellar approach. J Knee Surg. https://doi. org/10.1055/s-0039-1677821
- Satish BRJ, Ganesan JC, Chandran P et al (2013) Efficacy and mid term results of lateral parapatellar approach without tibial tubercle osteotomy for primary total knee arthroplasty in fixed valgus knees. J Arthroplasty 28:1751–1756. https://doi. org/10.1016/j.arth.2013.04.037
- Jiang J, Fernandes JC (2015) A lateral approach defect closure technique with deep fascia flap for valgus knee TKA. J Orthop Surg Res 10:173. https://doi.org/10.1186/s13018-015-0316-3
- Gunst S, Villa V, Magnussen R et al (2016) Equivalent results of medial and lateral parapatellar approach for total knee arthroplasty in mild valgus deformities. Int Orthop 40:945–951. https://doi.org/10.1007/s00264-015-2893-5
- Cherian JJ, Kapadia BH, Banerjee S et al (2014) Mechanical, anatomical, and kinematic Axis in TKA: concepts and practical applications. Curr Rev Musculoskelet Med 7:89–95. https://doi. org/10.1007/s12178-014-9218-y
- Boyer B, Pailhé R, Ramdane N et al (2018) Under-corrected knees do not fail more than aligned knees at 8 years in fixed severe valgus total knee replacement. Knee Surg Sports Traumatol Arthrosc 26:3386–3394. https://doi.org/10.1007/s0016 7-018-4906-6
- Lee S-S, Lee H, Lee D-H, Moon Y-W (2018) Slight under-correction following total knee arthroplasty for a valgus knee results in similar clinical outcomes. Arch Orthop Trauma Surg 138:1011–1019. https://doi.org/10.1007/s00402-018-2957-2
- Lange J, Haas SB (2017) Correcting severe valgus deformity taking out the knock. Bone Joint J. https://doi.org/10.1302/0301-620X.99B1.BJJ-2016-0340.R1
- Alghamdi A, Rahmé M, Lavigne M et al (2014) Tibia valga morphology in osteoarthritic knees: importance of preoperative full limb radiographs in total knee arthroplasty. J Arthroplasty 29:1671–1676. https://doi.org/10.1016/j.arth.2014.03.001
- Karachalios T, Sarangi PP, Newman JH (1994) Severe varus and valgus deformities treated by total knee arthroplasty. J Bone Joint Surg Br 76:938–942



- Insall JN, Easley ME (2001) Surgical techniques and instrumentation in total knee arthroplasty. In: Insall JN, Scott WN (eds) Surgery of the Knee, 3rd edn. Churchill Livingstone, New York, NY, pp 1717–1738
- Easley ME, Insall JN, Scuderi GR, Bullek DD (2000) Primary constrained condylar knee arthroplasty for the arthritic valgus knee. Clin Orthop Relat Res. https://doi.org/10.1097/00003086-200011000-00008
- Insall J, Scott WN, Ranawat CS (1979) The total condylar knee prosthesis. A report of two hundred and twenty cases. J Bone Joint Surg Am 61:173–180
- Whiteside LA (1999) Selective ligament release in total knee arthroplasty of the knee in valgus. Clin Orthop Relat Res 367:130–140
- Clarke HD, Fuchs R, Scuderi GR et al (2005) Clinical results in valgus total knee arthroplasty with the "pie crust" technique of lateral soft tissue releases. J Arthroplasty 20:1010–1014. https:// doi.org/10.1016/j.arth.2005.03.036
- Clarke HD, Scuderi GR (2004) Correction of valgus deformity in total knee arthroplasty with the pie-crust technique of lateral soft-tissue releases. J Knee Surg 17:157–161. https://doi. org/10.1055/s-0030-1248215
- Liu J, Sun Z, Zhang Y et al (2009) Treatment of valgus deformity by total knee arthroplasty with modified Ranawat soft tissue balance technique. Zhongguo Xiu Fu Chong Jian Wai Ke Za Zhi 23:1034–1037
- Aglietti P, Lup D, Cuomo P et al (2007) Total knee arthroplasty using a pie-crusting technique for valgus deformity. Clin Orthop Relat Res 464:73–77. https://doi.org/10.1097/BLO.0b013e3181 591c48
- Clarke HD, Schwartz JB, Math KR, Scuderi GR (2004) Anatomic risk of peroneal nerve injury with the "pie crust" technique for valgus release in total knee arthroplasty. J Arthroplasty 19:40–44. https://doi.org/10.1016/j.arth.2003.09.004
- McAuley JP, Collier MB, Hamilton WG et al (2008) Posterior cruciate-retaining total knee arthroplasty for valgus osteoarthritis. Clin Orthop Relat Res 466:2644–2649. https://doi.org/10.1007/ s11999-008-0436-8
- Politi J, Scott R (2004) Balancing severe valgus deformity in total knee arthroplasty using a lateral cruciform retinacular release. J Arthroplasty 19:553–557. https://doi.org/10.1016/j. arth.2003.12.083
- Chechik O, Mayer C, Drexler M et al (2012) Posterolateral capsular release for correction of valgus deformity. J Knee Surg 25:355–360. https://doi.org/10.1055/s-0031-1299668
- Peters CL, Jimenez C, Erickson J et al (2013) Lessons learned from selective soft-tissue release for gap balancing in primary total knee arthroplasty: an analysis of 1216 consecutive total knee arthroplasties: AAOS exhibit selection. J Bone Joint Surg Am 95:e152. https://doi.org/10.2106/JBJS.L.01686
- Healy WL, Iorio R, Lemos DW (1998) Medial reconstruction during total knee arthroplasty for severe valgus deformity. Clin Orthop Relat Res. https://doi.org/10.1097/00003086-19981 1000-00023
- Krackow KA, Mihalko WM (1999) Flexion-extension joint gap changes after lateral structure release for valgus

- deformity correction in total knee arthroplasty: a cadaveric study. J Arthroplasty 14:994–1004. https://doi.org/10.1016/s0883 -5403(99)90016-5
- 36. Mou P, Zeng Y, Yang J et al (2018) The effectiveness of medial femoral epicondyle up-sliding osteotomy to correct severe valgus deformity in primary total knee arthroplasty. J Arthroplasty 33:2868–2874. https://doi.org/10.1016/j.arth.2018.04.045
- Mullaji AB, Shetty GM (2010) Lateral epicondylar osteotomy using computer navigation in total knee arthroplasty for rigid valgus deformities. J Arthroplasty 25:166–169. https://doi. org/10.1016/j.arth.2009.06.013
- 38. Brilhault J, Lautman S, Favard L, Burdin P (2002) Lateral femoral sliding osteotomy lateral release in total knee arthroplasty for a fixed valgus deformity. J Bone Joint Surg Br 84:1131–1137. https://doi.org/10.1302/0301-620x.84b8.12824
- Hadjicostas PT, Soucacos PN, Thielemann FW (2008) Computer-assisted osteotomy of the lateral femoral condyle with non-constrained total knee replacement in severe valgus knees. J Bone Joint Surg Br 90:1441–1445. https://doi.org/10.1302/0301-620X.90B11.20092
- Li F, Liu N, Li Z et al (2019) Lateral femoral sliding osteotomy in total knee arthroplasty with valgus deformity greater than twenty degrees. Int Orthop 43:2511–2517. https://doi.org/10.1007/s0026 4-019-04295-0
- Anderson JA, Baldini A, MacDonald JH et al (2006) Primary constrained condylar knee arthroplasty without stem extensions for the valgus knee. Clin Orthop Relat Res 442:199–203. https:// doi.org/10.1097/01.blo.0000185675.99696.29
- 42. Koskinen E, Remes V, Paavolainen P et al (2011) Results of total knee replacement with a cruciate-retaining model for severe valgus deformity—a study of 48 patients followed for an average of 9 years. Knee 18:145–150. https://doi.org/10.1016/j.knee.2010.04.001
- Lachiewicz PF, Soileau ES (2006) Ten-year survival and clinical results of constrained components in primary total knee arthroplasty. J Arthroplasty 21:803–808. https://doi.org/10.1016/j. arth.2005.09.008
- Feng X-B, Yang C, Fu D-H et al (2016) Mid-term outcomes of primary constrained condylar knee arthroplasty for severe knee deformity. J Huazhong Univ Sci Technolog Med Sci 36:231–236. https://doi.org/10.1007/s11596-016-1572-0
- Kendoff D, Haasper C, Gehrke T et al (2020) Management of Gonarthrosis with a rotating hinge prosthesis: minimum 10-year follow-up. Clin Orthop Surg 12:464

  469. https://doi.org/10.4055/ cios19153
- Gehrke T, Kendoff D, Haasper C (2014) The role of hinges in primary total knee replacement. Bone Joint J 96:93–95. https:// doi.org/10.1302/0301-620X.96B11.34143

**Publisher's Note** Springer Nature remains neutral with regard to jurisdictional claims in published maps and institutional affiliations.

