



## The Safety and Efficacy of Tofacitinib in 24 Cases of Pediatric Rheumatic Diseases: Single Centre Experience

Mikhail M. Kostik<sup>1\*</sup>, Rinat K. Raupov<sup>1,2</sup>, Evgeny N. Suspitsin<sup>1,3</sup>, Eugenia A. Isupova<sup>1</sup>, Ekaterina V. Gaidar<sup>1</sup>, Tatyana V. Gabrusskaya<sup>1</sup>, Maria A. Kaneva<sup>1</sup>, Ludmila S. Snegireva<sup>1</sup>, Tatyana S. Likhacheva<sup>1</sup>, Rimma S. Miulkidzhan<sup>3</sup>, Artem V. Kosmin<sup>3</sup>, Anastasia V. Tumakova<sup>1</sup>, Vera V. Masalova<sup>1</sup>, Margarita F. Dubko<sup>1</sup>, Olga V. Kalashnikova<sup>1</sup>, Ivona Aksentijevich<sup>4</sup> and Vyacheslav G. Chasnyk<sup>1</sup>

<sup>1</sup> Hospital Pediatry, Saint-Petersburg State Pediatric Medical University, Saint-Petersburg, Russia, <sup>2</sup> Saint Petersburg State Health Care Establishment the City Hospital No 40 of the Resort District, Saint-Petersburg, Russia, <sup>3</sup> Laboratory of the Molecular Oncology, N.N. Petrov's Institute of Oncology, Saint-Petersburg, Russia, <sup>4</sup> Inflammatory Disease Section, National Human Genome Research Institute, Bethesda, MD, United States

#### **OPEN ACCESS**

#### Edited by:

Deborah Levy, Hospital for Sick Children, Canada

#### Reviewed by:

Natasa Toplak, Univerzitetnega Kliničnega Centra Ljubljana, Slovenia Toni Hospach, Klinikum Stuttgart, Germany

#### \*Correspondence:

Mikhail M. Kostik kost-mikhail@yandex.ru; mikhail.kostik@gmail.com

#### Specialty section:

This article was submitted to Pediatric Rheumatology, a section of the journal Frontiers in Pediatrics

Received: 23 November 2021 Accepted: 03 January 2022 Published: 08 February 2022

#### Citation:

Kostik MM, Raupov RK, Suspitsin EN, Isupova EA, Gaidar EV, Gabrusskaya TV, Kaneva MA, Snegireva LS, Likhacheva TS, Miulkidzhan RS, Kosmin AV, Tumakova AV, Masalova VV, Dubko MF, Kalashnikova OV, Aksentijevich I and Chasnyk VG (2022) The Safety and Efficacy of Tofacitinib in 24 Cases of Pediatric Rheumatic Diseases: Single Centre Experience. Front. Pediatr. 10:820586. doi: 10.3389/fped.2022.820586 JAK-inhibitors are small molecules blocking the JAK-STAT pathway that have proven effective in the treatment of different immune-mediated diseases in adults and juvenile idiopathic arthritis (JIA).

**Aim of Study:** To evaluate the safety and efficacy of tofacitinib in children with different rheumatic diseases.

**Material and Methods:** We extracted information from 24 children with the following diagnosis: JIA (n = 15), undifferentiated systemic autoinflammatory diseases (SAIDs) (n = 7), and juvenile dermatomyositis (JDM) (n = 2) who have been treated with tofacitinib for a period of longer than 6 months. The treatment outcomes were classified according to the opinion of the attending physicians as having a complete response (CR), i.e., the absence of disease activity, or a partial response (PR)—a significant improvement of symptoms and disease activity, or no response (NR)—no changes in disease activity.

**Results:** CR was achieved in 10/24 patients; 7/15 among JIA patients, 1/2 among JDM patients, 4/7 among SAID patients, and PR in 5/15 of JIA, 1/2 of JDM, and 3/7 of SAID patients. Three non-responders with JIA discontinued tofacitinib. Corticosteroids were successfully tapered off in 11/14 patients and discontinued in 2/14 patients. Four patients had side effects not requiring treatment discontinuation: liver enzyme elevation (n = 2), hypercholesterolemia (n = 1), lymphadenitis (n = 1).

**Conclusion:** JAK-inhibitors are effective new therapies for the treatment of multiple immune-mediated diseases. Our experience has shown the best results in patients with JIA and JIA-associated alopecia, and type I interferonopathies. More data from randomized controlled clinical trials are needed to use JAK-inhibitors safely in pediatric rheumatic diseases.

Keywords: juvenile idiopathic arthritis, juvenile dermatomyositis, tofacitinib, JAK-inhibitors, interferonopathy, interferon type-I, alopecia

1

## INTRODUCTION

A JAK-STAT signaling pathway is involved in the regulation of cell proliferation and differentiation, apoptosis, and immune signaling (1). Dysregulation in the JAK-STAT pathway has been implicated in the pathogenesis of a number of diseases: infections and sepsis, chronic arthritis, inflammatory bowel disease, multiple sclerosis, tumors, and others (2, 3). Therapies targeting the JAK-STAT pathway have been promising in the treatment of various immunological and inflammatory conditions (3). The success of the use of kinases-blockers in oncology (4) has paved the way for the use of JAK-inhibitors in rheumatic diseases, especially in rheumatoid arthritis: ruxolitinib (5), tofacitinib (6) and baricitinib (7). Food and Drug Administration (FDA) has approved tofacitinib for the treatment of rheumatoid arthritis (8), psoriatic arthritis, ulcerative colitis, and since 2020 for polyarticular juvenile idiopathic arthritis<sup>1</sup> There are data from RCT in JIA available (9). Clinical trials of JAK-inhibitors for systemic lupus erythematosus, dermatomyositis, alopecia areata, atopic dermatitis, Crohn's disease, and uveitis are still ongoing (10). The indications of JAK-inhibitors for pediatric rheumatic diseases other than juvenile idiopathic arthritis, the optimal dosage, and safety have not been fully evaluated and recommendations are still pending.

## PATIENTS AND METHODS

#### **Ethics**

The Ethic Committee of Saint-Petersburg Sate Pediatric Medical University approved the study (protocol # 1/3 or 11.01.2021). Written consent of legal representatives for inclusion of the data and using of the pictures was obtained.

Attending physicians who participated in patients' treatment and evaluations are all pediatric rheumatologists with over 10 years of experience in this field.

#### **Patient Recruitment**

The clinical and laboratory data from 24 children, who had been treated with tofacitinib for longer than 6 months were included in this retrospective case series study. Patients were divided into three groups: juvenile idiopathic arthritis (JIA), juvenile dermatomyositis (JDM), and undifferentiated systemic autoinflammatory diseases (SAIDs). Indications for tofacitinib were persistently high disease activity despite the treatment with corticosteroids and/or biologics treatment in most cases. In JIA patients the disease activity was assessed with calculation of JADAS-71 (11). Whole exome sequence (WES) and an interferon signature score were performed in 14/24 children (all children with systemic autoinflammatory disease (n = 7), children with JDM (n = 2) and sJIA (n = 4), and one with polyarticular JIA (multiple autoimmune features). An IFN-signature was measured by real-time PCR quantitation of five IFN I-regulated transcripts (IFI44, IFI44L, IFIT3, LY6E, MX1); median expression of  $\geq 2$  units was considered as a threshold. The treatment outcome was classified according to the opinion of the attending physicians as having a complete response (CR) i.e., the absence of disease activity (for JIA as defined by Wallace criteria) (12), or a partial response (PR)—a significant improvement of symptoms and disease activity (at least 50% improvement in active joints, ESR (erythrocyte sedimentation rate), CRP (Creactive protein), VAS (visual analog scale) for JIA; improvement in muscle strength, skin rashes, and normalization of the muscle enzymes, ESR, CRP for JDM; a decrease in the number, duration and intensity of fever and rash episodes, improvement of CRP, ESR at least on 50%), or no response (NR)—no changes in disease activity.

#### **Statistics**

Statistical analysis was performed with the software STATISTICA, version 10.0 (StatSoft Inc., USA). All continuous variables were checked by the Kolmogorov-Smirnov test, with no normal distribution identified. Continuous variables are presented as median and interquartile ranges (IQRs). Categorical variables are presented as proportions. Missing data were not imputed or included in the analyses. A comparison of two dependent quantitative variables was carried out using the Wilcoxon test. P < 0.05 was considered statistically significant.

#### RESULTS

The safety and efficacy of treatment with tofacitinib were analyzed in three separate groups: JIA, JDM and SAIDs.

#### **Juvenile Idiopathic Arthritis**

The main indications for tofacitinib were inefficacy of previous biologic treatment (etanercept, adalimumab, abatacept, tocilizumab, canakinumab), presence of alopecia, and a strong desire of parents and patients to treat alopecia due to psychosocial distress. The data about baseline characteristics on 15 patients with JIA and changes in their disease activity during tofacitinib treatment are shown in **Tables 1**, **2**.

#### **Patient Characteristics**

Patients had moderate-severe JIA; the JADAS-71 ranged from 4.5 to 27.7, most of the patients had JADAS-711 > 0 (63.6%). The number of preceding biologics were: four biologics in 3 patients (20%), three biologics in 8 (53.3%), two biologics in 1 (6.7%), one biologic in 2 (13.3%) Table 2. Two patients were receiving a combination of tofacitinib and methotrexate. Corticosteroid dose was successfully tapered. Four patients received a combined treatment of tofacitinib with biologics: two sJIA with canakinumab and two patients (one systemic and one polyarticular) with tocilizumab. In patient 1 and patient 13, the previous treatment with tocilizumab and tofacitinib alone was ineffective, and after adding tofacitinib to tocilizumab, patients had a better outcome compared to the previous treatment arms. After achieving the remission in patient 13, the interval between tocilizumab was extended to 6 weeks, and tofacitinib dose decreased from 10 mg two times a day (BID) to 5 mg BID. In two sJIA patients (patient 14 and patient 15) tofacitinib was added to canakinumab due to the relapse of macrophage activation syndrome and the inability to taper corticosteroids.

 $<sup>^{1}</sup>https://www.accessdata.fda.gov/drugsatfda\_docs/label/2020/203214s026lbl.pdf$ 

JIA baseline characteristics	Results				
Sex: girls/boys, n (%)	12 (80) / 3 (20)				
JIA onset age, years, median (IQR)	4.0 (2.9; 7.1).				
Uveitis, n (%)		2 (13.3)			
Rheumatoid factor positivity, n (%)	2 (13.3)				
Disease duration, years, median (IQR)	6.8 (3.7; 11.8)				
Time to tofacitinib, years, median (IQR)	6.0 (1.9; 10.2)				
Age of tofacitinib initiation, years, median (IQR)	12.0 (8.5; 14.5)				
Duration of tofacitinib treatment, years, median (IQR)	1.9	9 (0.8; 3.2)			
JIA characteristics	Before tofacitinib	Last visit	р		
Active joints, median (IQR)	3.0 (1.0; 8.0)	0.0 (0.0; 4.0)	0.013		
CRP, mg/l, median (IQR)	0.0 (0.0; 6.2)	0.0 (0.0; 0.0)	0.069		
ESR, mm/h, median (IQR)	2.0 (0.0; 1.0)	1.0 (0.0; 0.0)	0.069		
PGA-VAS, cm, median (IQR)	4.6 (4.1; 5.2)	1.3 (0.0; 3.9)	0.008		
VAS physician, cm, median (IQR)	3.1 (1.8; 3.2)	0.5 (0.0; 2.1)	0.003		
JADAS-71	15.0 (8.2; 17.2)	1.3 (0.0; 8.3)	0.003		
Corticosteroid treatment, n (%)	5 (33)	4 (26.7)	0.109		
Corticosteroids, mg/kg, median (IQR)	0.25 (0.11; 0.5)	0.05 (0.00; 0.35)	0.003		

JIA, juvenile idiopathic arthritis; cm, centimeters, CRP, C-reactive protein; ESR, erythrocyte sedimentation rate; IQR, interquartile range; Me, median, PGA-VAS, patient global assessment visual analog scale; JADAS-71, juvenile arthritis disease activity score.

In all sJIA patients, clinical whole exome sequencing (WES) did not revealed known gene variants associated with auto-inflammatory conditions.

#### **Treatment Outcomes**

Seven patients (46.7%) achieved complete response (remission according to Wallace criteria), 5 patients (33.3%) had improvement (PR), and 3 (20%) patients were non-responders (NR), and tofacitinib was subsequently discontinued. Twelve patients have continued on tofacitinib. Patient 7 had a partial response, and tofacitinib was switched for an IL-17 inhibitor secukinumab.

# Juvenile Idiopathic Arthritis With Total Alopecia

We identified three JIA patients with total alopecia. All patients had autoimmune thyroiditis; however, thyroxine replacement therapy did not influence alopecia, neither did the long-term use of topical corticosteroids.

Patient JIA2 has had severe RF (+) polyarthritis, alopecia subtotalis (**Figure 1A**), a single uveitis episode, autoimmune thyroiditis, and interstitial lung disease (**Figure 1B**). Her RF was more than 7,700 IU/ml (n.v. <20 IU/ml). She did not achieve remission on etanercept, adalimumab, abatacept, tocilizumab and required treatment with corticosteroids. Her alopecia was steroid-dependent. After the tofacitinib treatment with 1.25 mg of prednisolone every other day her arthritis has been under control. She has had a complete resolution of lung disease

(Figure 1C) on a chest CT scan, and she has had remarkable hair growth (Figure 1D). Clinical exome sequencing detected one rare variant of unknown clinical significance (VUS) *IL1RN*: NM\_173841: c.10G>C; p.A4P and a likely benign variant in the *MEFV* gene: *NM\_000243.3*: c.1105C>T; p.P369S.

Patient JIA4 has had RF-negative polyarthritis since the age of 4 years and developed alopecia areata at the age of 13 following 5 years of treatment with etanercept and methotrexate. She did not respond to scalp steroid injection, she had persistent arthritis, and tofacitinib was initiated after excluding lupus-like syndrome. She required an increased dose of tofacitinib from 5 mg two times every day (BID) to 5 mg three times every day (TID).

Patient JIA10 had oligoarthritis and alopecia areata since the age of 4 years. After 4 years of remission and methotrexate discontinuation, she presented with arthritis flare, developed alopecia totalis, and autoimmune thyroiditis, and both conditions were steroid-dependent (**Figure 1E**). Treatment with tofacitinib 5 mg BID was started to limit her alopecia and arthritis with complete resolution of both conditions (**Figure 1F**).

#### **Juvenile Dermatomyositis**

In this cohort of patients, we identified only two cases with juvenile dermatomyositis (JDM). Patient JDM1 is an 8-year-old girl who presented with severe muscle (CMAS=10) and skin involvement. She was treated with methylprednisolone pulse therapy, intravenous immunoglobulin, prednisone 2mg/kg, and methotrexate 15 mg/m<sup>2</sup>/week. Her muscle strength has completely recovered in 3 months, but her skin rash deteriorated on steroid tapering. Mycophenolic acid, followed by methotrexate and topical agents were used without efficacy. Interstitial lung disease was diagnosed on CT 2 years after the disease onset (Figure 1G). Tofacitinib was initiated 2 years after the disease onset. Her facial erythema improved however, Gottrone's papules did not disappear. Ground glass opacities disappeared (Figure 1H). Therapy with tofacitinib allowed for tapering prednisone to 0.1 mg/kg. Her IFN-scores before tofacitinib and one year after the treatment were 33.75 U and 10.25 U (nv <2 U), respectively. Whole exome sequence detected a non-sense variant in the Leukocyte Tyrosine Kinase (LTK) gene: NM\_002344.6: c.1393\_1394del; p.P465\* (rs780209477) inherited from her asymptomatic father, and VUS in the IL21R gene NM\_181078.3: c.128A>C; p.H43P (rs757749249) inherited from her asymptomatic mother. Also, a rare VUS in *PTPN5*: NM\_032781: c.1216G>A; p.E406K (rs139371305) was identified.

Patient JDM2 is a 6-year-old girl who has had JDM for 2 years presenting with muscle weakness, heliotrope rash, Gottron papules, livedo reticularis, and necrotizing skin changes above the knees, elbows, clavicula and in bilateral axillae (**Figures 1I,J**). Tofacitinib was initiated after one year from the disease onset with complete resolution of all symptoms (**Figures 1K,L**). Her IFN-scores before and 6 months after the treatment with tofacitinib were 10.8 U and 1.2 U (nv < 2 U), respectively. Clinical exome sequence revealed a rare VUS in the *NLRP12* gene: NM\_144687:c.154G>A; p.G52S (rs369053968).

TABLE 2   Treatment modalities in patients with juvenile idiopathic arthritis.
--

#	Sex/age of TOF initiation (years)	JIA subtype	Previous treatment	Current treatment	TOF dosage, mg/kg	TOF duration, mo	<b>Efficacy</b> PR
1	F/14	Poly	MTX, ETA, TCZ, ADA	TOF, TCZ	0.27		
2	F/9	Poly (RF+) alopecia	CS, ETA, ABC, TCZ, ADA	ICS, TOF	0.3	37	CR
3	F/14	Poly	MTX, ABC, ETA			38	CR
4	F/16	Poly alopecia	MTX, ETA	TOF	0.15	31	CR
5	F/17	Poly	MTX, INX, ETA, ADA, TCZ	TOF	0.2	24	PR
6	F/14	ERA	MTX, ETA, ADA, TOF	SEC	0.25	21	PR
7	F/17	Poly	MTX, ADA, TCZ, ETA	TOF	0.15	39	CR
8	M/8	Poly	MTX, ADA, TCZ, TOF	GOL	0.25	6	NR
9	F/10	Poly (RF+)	MTX, CsA, TCZ, ETA, ABC	TOF	0,4	8	CR
10	F/11	Oligo alopecia	ICS, MTX	TOF	0.25	8	CR
11	F/8	Poly	ETA, TCZ, ADA	MTX, TOF	0.5	11	PR
12	F/15	Systemic	hCS, MTX, TCZ, CAN, ETA, TOF	ICS, RTX	0.5	38	NR
13	M/10	Systemic	hCS, TCZ, ABC, CAN, ETA	TOF, TCZ	0.4	23	PR
14	F/12	Systemic	hCS, MTX, CsA, ANA, TCZ, CAN	TOF, CAN	0.25	10	CR
15	M/4	Systemic	hCS, CAN, TOC	ICS, TOF,CAN	0.5	6	PR

ABC, abatacept, ADA, adalimumab, ANA, anakinra, CR, complete response, CS, glucocorticosteroids (h-high dose, I-low dose), ERA, enthesitis-related arthritis, ETA, etanercept, GOL, golimumab, INX, infliximab, JIA, juvenile idiopathic arthritis, MTX, methotrexate, NR, no response, poly, polyarthritis, PR, partial response, RF, rheumatoid factor, RTX, rituximab, SEC, Secucinumab, TCZ, tocilizumab, TOF, tofacitinib.

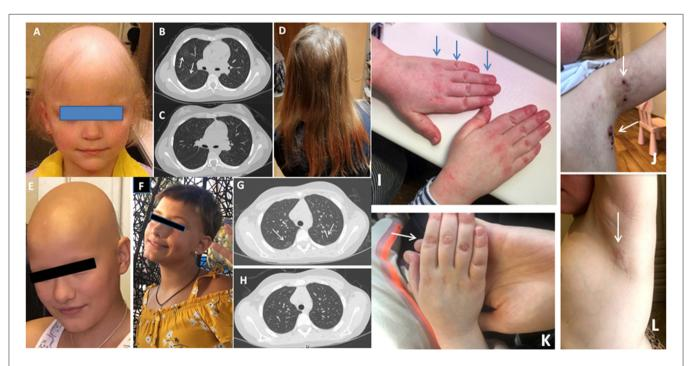

FIGURE 1 | (A) Alopecia in JIA2 patient (before tofacitinib); (B) Chest CT from patient JIA2 (interstitial thickness and ground-glass opacities - arrows); (C) Chest CT from patient JIA2 following 3 years of tofacitinib therapy (resolution of interstitial thickness and ground glass opacities); (D) Hair growth in JIA2 patient (3years on tofacitinib); (E) Alopecia in patient JIA10 before tofacitinib treatment and after 6 months of treatment (F); (G) Ground-glass opacities in patient JDM1 before tofacitinib (arrows) and 2 years on tofacitinib (H); (I) The hands with Gottron papules before tofacitinib treatment in JDM2 patient and the left axillary area (arrows) with necrotizing changes (J); (K) the right hand 16 weeks after tofacitinib treatment and the left axillary area (L) after 6 months of tofacitinib treatment of the same patient.

No variants in interferon-pathway related genes were identified. In both cases, tofacitinib allowed for tapering steroids and improved the disease's course.

#### Systemic Autoinflammatory Diseases

Tofacitinib was prescribed to patients with autoinflammatory diseases in the following cases: i) patient has a genetically

TABLE 3   The clinical	characteristics and a	enetic findinas in	patients with SAIDs.

#	Sex/age of TOF onset	Symptoms	Previous treatment	Current treatment	Duration	Efficacy	Rare DNA variants
1	F/13	Severe inflammation, aortitis, colitis (Crohn's like), phlebitis	INX, TCZ, ADA	CS (0.1 mg/kg), TOF (0.5 mg/kg)	12	CR	NOD2;NM_022162: c.2578G>A; p.Ala860Thr; NOD2;NM_022162: c.2722G>C; p.Gly908Arg
2	F/7	Skin rash, recurrent inflammation, failure to thrive	CAN, TCZ	CS (0.1 mg/kg); TOF (0.5 mg/kg); CAN	38	PR (Episodes of fever)	None detected
3	F/15	CANDLE-like interferonopathy	ETA, RTX, CAN	CS (0.15 mg/kg); TOF (0.5 mg/kg)	43	CR	<i>PSMD5;</i> NM_005047.3: A splice-region variant
4	F/17	Systemic inflammation, nodular erythema, panniculitis, sialadenitis, hepatitis, headaches, growth failure. High IFN-score before tofacitinib initiation	AZA, MMF	CS (0.15 mg/kg); TOF (0.5 mg/kg)	10	PR; PR (Fever on prednisone tapering)	IFIH1;NM_022168: c.2035_20 36del; p.Leu679llefs*3 and c.1795delG; p.Val599FLeufs*10
5	F/12	Systemic inflammation, scleroderma/lupus like skin disease, pancytopenia, arthritis	TCZ	CS (0.1 mg/kg); TOF (0.5 mg/kg	21	PR	STAT3;NM_139276.2: c.1343A>C; p.Gln448Pro
6	F/9	Systemic inflammation, distal necrosis of finger, livedo, erythema, arthritis	CYC, ETA	CS (0.05 mg/kg); TOF (0.5 mg/kg)	19	CR	None detected
7	F/17	Systemic inflammation, panniculitis, polyneuropathy	hCS, CsA, ETA, IVIG	TCZ, TOF (0.3 mg/kg)	6	PR	<i>IFIHI</i> ;NM_022168: c.1558A>G; p.Thr520Ala

confirmed interferonopathy or disease likely mediated by STATpathway; ii) patient has clinical features of interferonopathy without genetic confirmation (early disease onset, recurrent fever, skin rash, lipoatrophy, neuropathy); iii) previous treatment with other biologics failed, and a literature search suggested the possibility of successful use of JAK-inhibitors. Patients' characteristics are shown in **Table 3**.

Patient SAID1 is a 13-year-old girl from consanguineous marriage (second cousins). She initially presented with features suggestive of Crohn's disease and was successfully treated with corticosteroids, azathioprine, and mesalamine. After 11/2 years, she suddenly developed fever, high inflammatory markers, and intensive lumbar pain. CT-angiography revealed severe aortitis, and she was diagnosed with Takayasu arteritis. Increased doses of corticosteroids and infliximab (10 mg/kg) improved her systemic inflammation, but after tapering of steroids to 1 mg/kg, the signs of disease re-appeared. Furthermore, the patient developed claudication and multiple phlebitis, she tested positive for the HLAB51 allele, and Bechet's disease was considered in differential diagnosis, although she did not have oral or genital ulcers. We started adalimumab in the induction regimen, but this treatment failed as well as therapy with tocilizumab followed by canakinumab. Whole-exome sequence revealed two rare variants in NOD2, one of which has been associated with susceptibility Crohn's disease (Table 3). The patient responded well only to an increased dose of tofacitinib (10 mg BID), while the initial dose5-mg BID was partially effective.

Patient SAID2 presented with clinical features (fever, extensive panniculitis, and severe systemic inflammation) suggesting an

interferonopathy, at the age of 6 months. She presented at our clinic at the age 6 years with severe growth delay, failure to thrive, and signs of steroid toxicity (she received high doses of steroids throughout her life). Initial treatment was with canakinumab that was gradually increased from 4 mg/kg to 12 mg/kg (150 mg per injection every 4 weeks) with partial response; however, it allowed tapering methylprednisolone to 2–4 mg/day. Overall, this therapy did not suppress her disease activity. Initially, tofacitinib was not available but after 2 years and exacerbation of her symptoms on canakinumab, we added tofacitinib. The patient still had an active disease on 5 mg BID, while her symptoms were ameliorated on 5 mg TID without need to increase steroids. Her clinical WES did not reveal any pathogenic or likely pathogenic variants.

Patient SAID3 had a classical feature of interferonopathy, a CANDLE-like phenotype, with early disease onset, failure to thrive, recurrent fever, short stature, peripheral lipoatrophy, hepatomegaly, erythematosus, livedoid and nodular skin rash with  $\ll$ punched scars $\gg$  formation, and necrotizing vasculitis. Before tofacitinib, she failed therapy with etanercept, rituximab, and canakinumab. She developed ischemic lesions with gangrene, severe Cushing's syndrome, dysmorphic features, panniculitis, and hepatosplenomegaly. On tofacitinib, she has had impressive clinical improvement, corticosteroids were tapered off to 0.15 mg/kg, and she additionally received IVIG for control of vasculitis. Her disease flared following COVID-19 infection. We increased the dose of tofacitinib from 5 mg BID to 10 mg BID with monthly IVIG. Her WES identified a novel putative splice site variant in the *PSMD5* gene that warrants further investigation. PSMD5 is a non-ATPase regulatory subunit that promotes 26S proteasome assembly (13).

Patient SAID4 had clinical features suggestive of interferonopathy: fever, inflammation, panniculitis, sialadenitis, nodular rash, hepatitis, migraine headaches, and growth failure. Her IFN-score was 11.25 U (nv <2 U) before tofacitinib initiation. Her previous treatment with corticosteroids and azathioprine or mycophenolate mofetil was ineffective, and she required high doses of corticosteroids. Treatment with tofacitinib for 3 months only partially controlled her disease (no fever flares, and rash) and allowed tapering corticosteroids to 0.15 mg/kg. Unfortunately, following tapering, her disease flared with highly increased CRP. Her IFN-score was still high at 6 months after the tofacitinib initiation (IFN-score 11.3). She was found to be a carrier for compound-heterozygous loss of function mutations in the IFIH1 gene, encoding a cytoplasmic viral RNA receptor MDA5 that activates type I interferon signaling. The presence of both variants has been confirmed by Sanger sequencing. Pathogenic variants in this gene have been associated with Aicardi-Goutières syndrome-7 (AGS7) (14).

Patient SAID5 (female, 12 years) presented with scleroderma/lupus like disease (facial features, skin thickness), accompanied with fever, livedoid rash, impressive lymphadenopathy, pleuritis, pancytopenia, increased CRP>200 mg/l (nv<5). Initial treatment with steroids and tocilizumab was partially effective. Following a switch to tofacitinib, her disease was under control, and corticosteroids were given at a minimal dose, 0.1 mg/kg. Tofacitinib was used initially in the doses of 5 mg BID, but her dose was increased to 15 mg/day due to persistent moderate activity, which led to control of her disease activity. She was found to carry a novel VUS variant in STAT3 NM\_139276.2: c.1343A>C; p.Q448P. Heterozygous pathogenic variants in this gene have been associated with hyper IgE syndrome, however this patient did not present with immunodeficiency or eczema.

Patient SAID6 (female, 9 years) presented with features of polyarteritis nodosa (PAN): systemic inflammation, distal tip fingers and tongue necrosis, livedoid rash, erythema nodosum, and arthritis. She was treated with prolonged course of high dose steroids and cyclophosphamide at her local hospital. Deficiency of adenosine deaminase 2 (DADA2) was suspected and she was treated with etanercept for 6 months without efficacy. DADA2 was ruled out as her ADA2 enzymatic level was normal and clinical exome sequencing revealed no ADA2 pathogenic variants. She remained steroid-dependent and switching etanercept to tofacitinib led to complete control of her disease, and corticosteroids were discontinued.

Patient SAID7 is a 16-year-old-girl. She had fever, pancytopenia, petechial rash, hepatomegaly, edema of the lower extremities and systemic inflammation: CRP 201 mg/l, (n.v. <5), ferritin 300,000 ng/ml, (n.v. 13-150), ALT 80 U/l, (n.v. 55) and AST 324 U/l, (n.v. 34). Hematological malignances and autoimmune disorders were ruled out. She was initially treated with pulse methylprednisolone, cyclosporine A in her local hospital. She developed panniculitis nodules in the back, the abdomen and the lower extremities with muscle weakness. Pancytopenia, inflammation had recurred. Biopsy of

nodules reveled adipocytes and xanthoma cells and infiltrating lymphocytes. The exudate of nodules contained neutrophils and was sterile. The further treatment with cyclosporine A and etanercept resolved fever and decreased the size and number panniculitis nodules, but cytopenia persisted. Her IFN-score was mildly elevated -5.5 U (nv < 2). Cyclosporine A was stopped. Tofacitinib was started with panniculitis and rash resolving. Due to pancytopenia etanercept was switched for tocilizumab, and 6 months of combined treatment with tofacitinib and tocilizumab resolved all clinical and laboratory manifestations. A rare heterozygous variant in the *IFIH1* gene was identified NM\_022168: c.1558A>G; p.T520A (rs145641024), however, current prediction algorithms disagree on the potential impact of this variant on the protein function, and thus this variant is defined as VUS.

#### **Overall Efficacy and Corticosteroid Tapering**

Complete response was achieved in 10/24 (41.7%) patients; 5/12 (41.7%) among JIA patients, 1/2 (50%) among JDM patients, 4/7 (57.1%) among SAID patients. Partial response was achieved in 5/15 of JIA (33.3), 1/2 of JDM (50%) and 3/7 (42.9%) of SAID patients. There were three non-responders, both diagnosed with JIA.

During the observation period corticosteroids were successfully tapered in 11/14 (78.6%) patients and median dose of corticosteroids was reduced from 0.25 (0.2; 0.5) to 0.1 (0.05; 0.125) mg/kg (p=0.005) and discontinued in 2/14 (14.3%) patients, who received steroids before tofacitinib.

The median tofacitinib dose in JIA patients was 0.25 (0.2; 0.4) mg/kg, which was lower than in patients with primary interferonopathies (AID and JDM) -0.5 (0.5; 0.5) mg/kg (p=0.003).

#### Safety

Four patients had side effects not requiring treatment discontinuation: liver enzymes elevation (n = 2), hypercholesterolemia (n = 1), lymphadenitis (n = 1). None has had severe infections, including no cases of new VZV infection were observed during the observation period.

## DISCUSSION

JAK-inhibitors are new targeted small molecule based-therapies in pediatric rheumatology. They have shown efficacy in adult rheumatic conditions and are included in clinical guidelines of rheumatoid arthritis (15), psoriatic arthritis (16), ankylosing spondylitis (17). Currently, the experience of JAK-inhibitors in the pediatric population is scarce and limited to a single randomized placebo-controlled study in JIA and several studies in small groups of patients with immune-mediated diseases (18, 19). The largest randomized, double-blind, placebo-controlled withdrawal study of tofacitinib in JIA showed that patients with polyarticular course of JIA treated with tofacitinib have significantly lower rate of disease flare at 44 weeks compared to placebo-group (29% vs 52.9%, p=0.0031). JIA ACR30/50/70 response rates were higher in tofacitinib group (70.8% vs 47.1%, p=0.003; 66.7% vs 47.1%, p=0.017; 54.2% vs 37.1%, p=0.039) (20). In our group, 5/11 patients with non-systemic JIA had a complete response with 100% improvement in JADAS-71, while only 1 patient with ERA did not respond to tofacitinib and required a change in treatment. The remaining 5/11 patients had a partial response with a median improvement of JADAS-71 at 43.3%. Despite the ongoing disease activity, the treatment with tofacitinib was continued due to improved arthritis course and quality of life and lack of other options for disease control. JAK-inhibitors are recommended in patients with rheumatoid arthritis who don't respond to methotrexate (15, 21), but the place of JAK-inhibitors in the management of JIA has not been yet defined.

Adult-onset Still's disease (AOSD) and systemic JIA (sJIA) are two autoinflammatory diseases with similar clinical presentation and treatment strategies. Interleukin-1 and interleukin-6 cytokines contribute to disease pathogeneses, and anti-IL1 and anti-IL-6 biologics have comparable efficacy in the treatment of these patients (22). JAK-inhibitors block signal transduction downstream of many cytokine receptors, so theoretically they might be more efficacious to control sJIA than classical biologics, especially in the resistant cases (3). Seven of 14 patients (50%) with AOSD achieved complete remission in a Chinese single-center study, whereas partial response was noticed in 6 patients. Four patients discontinued treatment due to partial response or non-response and side effects (23). We have found in the literature only 2 cases of systemic JIA that were treated with JAK-inhibitors. The first is a 13-year-old girl with refractory steroid-dependent disease and six-month treatment with tofacitinib led to the resolution of systemic and articular symptoms and allowed for discontinuation of corticosteroid therapy (24). The second is a 6-year-old girl with fever, polyarthritis and rash who received ruxolitinib for 23 months. Previously, she did not respond to treatment with anakinra, tocilizumab, canakinumab, and infliximab. The efficacy was assessed as partial response, and corticosteroids were reduced from 3 mg/kg to 1 mg/kg on ruxolitinib treatment (25). In this report, we describe our experience with four patients with systemic JIA. Only in 1 case was this treatment ineffective, despite increasing doses up to 10 mg BID, neither this patient responded to previous treatments with multiple biologics. The remaining three patients were receiving combination treatments with biologics (2 patients - tocilizumab and 1 patient canakinumab) showed good clinical and laboratory control of the disease activity. Despite the possibility to block several cytokines, these two patients required combination treatment of tofacitinib with biologics.

The prevalence of alopecia in JIA is scarce. In the Italian cohort of 79 JIA patients one patient (1.3%) had alopecia (26), while in 3,510 patients with alopecia areata JIA was registered in 0.14% of cases (27). Several publications support the evidence of the efficacy of JAK-inhibitors in alopecia treatment. Ying-Xiu Dai et al., reported three cases of alopecia in children successfully treated with tofacitinib (28). In another study, more than 6 months of treatment with tofacitinib improved SALT (Severity of Alopecia Tool) in 9/11 of patients (29). Topical JAK-inhibitors might be another treatment option for alopecia areata. Half of six children with alopecia areata had hair overgrowth on topical

JAK-inhibitors treatment (30). In our study, all three patients with JIA and alopecia had impressive hair growth and complete response to therapy regarding their arthritis.

The role of the IFN-I pathway has been reported in the pathogenesis of dermatomyositis. Overexpression of IFNstimulated genes has been found in the muscle, skin and blood of patients with dermatomyositis. IFN-signature is considered as possible disease activity biomarker and flare predictor (31). Ding and colleges reported successful management of 24/25 children refractory JDM with JAK-inhibitors (18 patients were treated with ruxolitinib and seven patients with tofacitinib). Complete skin rash resolution was achieved in 67% cases, 28% of patients discontinued steroids, and 7/10 patients with decreased muscle strength had improved CMAS score (18). The prospective, openlabel clinical trial of tofacitinib in 10 adults with refractory dermatomyositis demonstrated efficacy of JAK-inhibitors in all patients (32).

In our study, two patients with JDM had elevated IFN-score before tofacitinib. Patient JDM1 had a partial skin response without normalization of her IFN-score. Patient JDM2 had complete muscle and skin response with normalization of IFN-score level. The role of IFN-score and JAK-inhibitors in the management of JDM has not been defined, and further investigations are required.

Type I interferonopathy comprises autoinflammatory syndromes characterized by activation of type I interferon signaling. To date, there are more than 20 monogenic types of interferonopathies (33). Clinical classification criteria have been recently developed for interferonopathies, helping to select candidates for genetic testing (34). Baricitinib has been studied in patients with CANDLE (n = 10), SAVI (n= 4), and undifferentiated interferonopathy (n = 4). The remission was achieved in half the patients with CANDLE, but primary response measured by disease-specific daily score and corticosteroid response was reached in 12/18 and 10/14 of patients (19). The efficacy of baricitinib has been demonstrated in a case report of CANDLE syndrome (35) and several cases of SAVI, however to a lesser degree (36, 37). In case series including patients with Aicardi-Goutieres syndrome, which carry mutations in the IFIH1 gene, the efficacy of JAK-inhibitors in ameliorating skin and systemic manifestations have been reported (38, 39).

The last review of P.G. Gomez-Arias and colleagues, including 24 patients with type I interferonopathies showed that JAKinhibitors improved clinical symptoms and decreased the number of flares and inflammatory markers (40). Besides, an open-label study of baricitinib (LY3009104) in adult and pediatric Japanese participants with NNS/CANDLE, SAVI, and AGS is ongoing<sup>2</sup>.

Adverse events were observed in 153/225 (68%) children with JIA receiving tofacitinib, while serious adverse events were registered in seven patients. Discontinuations due to adverse events required 26 patients to discontinue this treatment in 26 (11.6%) (9).

Short half-life (3 hours) of JAK inhibitors compared to biologics with a longer half-life time, might be an additional

<sup>&</sup>lt;sup>2</sup>https://clinicaltrials.gov/ct2/show/NCT04517253

benefit for children in preventing susceptibility to infections. In case of infection, the discontinuation of tofacitinib leads to rapid wash-out of medication from the blood (41). Other benefits for children who are destined for life-long therapies, include the lack of immunogenicity and oral administration (9, 42). We have to note about potential significant risks of using JAK inhibitors in combination with biologics and about the potential risks of using tofacitinib dose greater than 5mg two times a day.

#### CONCLUSION

JAK-inhibitors are effective new therapies for the treatment of multiple immune-mediated diseases. Our experience has shown the best outcomes in patients with JIA and JIA-associated alopecia, and type I interferonopathies, compared to JDM, although we had observed only two patients diagnosed with JDM. More data from systematic real world studies are needed to assess the use of JAK-inhibitors safely in pediatric rheumatic diseases.

## DATA AVAILABILITY STATEMENT

The original contributions presented in the study are included in the article/supplementary material, further inquiries can be directed to the corresponding author.

## REFERENCES

- Xin P, Xu X, Deng C, Liu S, Wang Y, Zhou X, et al. The role of JAK/STAT signaling pathway and its inhibitors in diseases. *Int Immunopharmacol.* (2020) 80:106210. doi: 10.1016/j.intimp.2020.106210
- O'Shea JJ, Schwartz DM, Villarino AV, Gadina M, McInnes IB, Laurence A. The JAK-STAT pathway: impact on human disease and therapeutic intervention. *Annu Rev Med.* (2015) 66:311–28. doi: 10.1146/annurev-med-051113-024537
- Schwartz DM, Kanno Y, Villarino A, Ward M, Gadina M, O'Shea JJ, et al. JAK inhibition as a therapeutic strategy for immune and inflammatory diseases. *Nat Rev Drug Discov*. (2017) 16:843–62. doi: 10.1038/nrd.2017.201
- Druker BJ, Talpaz M, Resta DJ, Peng B, Buchdunger E, Ford JM et al. Efficacy and safety of a specific inhibitor of the BCR-ABL tyrosine kinase in chronic myeloid leukemia. N Engl J Med. (2001) 344:1031– 7. doi: 10.1056/NEJM200104053441401
- Verstovsek S, Mesa RA, Gotlib J, Levy RS, Gupta V, DiPersio JF et al. A doubleblind, placebo-controlled trial of ruxolitinib for myelofibrosis. *N Engl J Med.* (2012) 366:799–807. doi: 10.1056/NEJMoa1110557
- Fleischmann R, Kremer J, Cush J, Schulze-Koops H, Connell CA, Bradley JD et al. Placebo-controlled trial of tofacitinib monotherapy in rheumatoid arthritis. N Engl J Med. (2012) 367:495–507. doi: 10.1056/NEJMoa1109071
- Keystone EC, Taylor PC, Drescher E, Schlichting DE, Beattie SD, Berclaz PY et al. Safety and efficacy of baricitinib at 24 weeks in patients with rheumatoid arthritis who have had an inadequate response to methotrexate. *Ann Rheum Dis.* (2015) 74:333–40. doi: 10.1136/annrheumdis-2014-206478
- 8. Jamilloux Y, El Jammal T, Vuitton L, Gerfaud-Valentin M, Kerever S, Sève P, et al. inhibitors for the treatment of autoimmune and inflammatory diseases. *Autoimmun Rev.* (2019) 18:102390. doi: 10.1016/j.autrev.2019.102390
- Ruperto N, Brunner HI, Synoverska O, Ting TV, Mendoza CA, Spindler A et al. Tofacitinib in juvenile idiopathic arthritis: a double-blind, placebocontrolled, withdrawal phase 3 randomised trial. *Lancet.* (2021) 398:1984–96.
- Fragoulis GE, McInnes IB, Siebert S. JAK-inhibitors. New players in the field of immune-mediated diseases, beyond rheumatoid arthritis. Rheumatology (Oxford). (2019) 58:i43–i54. doi: 10.1093/rheumatology/key276

#### ETHICS STATEMENT

The study involving human participants was reviewed and approved by the Ethic Committee of Saint-Petersburg State Pediatric Medical University (protocol # 1/3 from 11.01.2021). Written informed consent to participate in this study was provided by the participants' legal guardian/next of kin. Written informed consent was obtained from the minor(s)' legal guardian/next of kin for the publication of any potentially identifiable images or data included in this article.

## **AUTHOR CONTRIBUTIONS**

MK, RR, ES, and IA designed the study and wrote the manuscript. MK, RR, ES, EI, EG, TG, MK, LS, TL, RM, AK, AT, VM, MD, OK, and VC collected and analyzed data. All authors contributed to manuscript revision, read, and approved the submitted version.

#### FUNDING

The work was supported by Russian Science Foundation grant 20-45-01005.

- Consolaro A, Ruperto N, Bazso A, Pistorio A, Magni-Manzoni S, Filocamo G et al. Development and validation of a composite disease activity score for juvenile idiopathic arthritis. *Arthritis Rheum.* (2009) 61:658– 66. doi: 10.1002/art.24516
- Wallace CA, Giannini EH, Huang B, Itert L, Ruperto N. Childhood Arthritis Rheumatology Research Alliance et al. American College of Rheumatology provisional criteria for defining clinical inactive disease in select categories of juvenile idiopathic arthritis. *Arthritis Care Res (Hoboken)*. (2011) 63:929– 36. doi: 10.1002/acr.20497
- Levin A, Minis A, Lalazar G, Rodriguez J, Steller H. PSMD5 inactivation promotes 26S proteasome assembly during colorectal tumor progression. *Cancer Res.* (2018). 78:3458–68. doi: 10.1158/0008-5472.CAN-17-2296
- Rice GI, Del Toro Duany Y, Jenkinson EM, Forte GM, Anderson BH, Ariaudo G et al. Gain-of-function mutations in IFIH1 cause a spectrum of human disease phenotypes associated with upregulated type I interferon signaling. *Nat Genet.* (2014) 46:503–9. doi: 10.1038/ng.2933
- Smolen JS, Landewé RBM, Bijlsma JWJ, Burmester GR, Dougados M, Kerschbaumer A et al. EULAR recommendations for the management of rheumatoid arthritis with synthetic and biological disease-modifying antirheumatic drugs: 2019 update. *Ann Rheum Dis.* (2020) 79:685– 99. doi: 10.1136/annrheumdis-2019-216655
- Gossec L, Baraliakos X, Kerschbaumer A, de Wit M, McInnes I, Dougados M et al. EULAR recommendations for the management of psoriatic arthritis with pharmacological therapies: 2019 update. *Ann Rheum Dis.* (2020) 79:700– 12. doi: 10.1136/annrheumdis-2020-217159
- Ward MM, Deodhar A, Gensler LS, Dubreuil M, Yu D, Khan MA et al. (2019). Update of the American College of Rheumatology/Spondylitis Association of America/Spondyloarthritis Research and treatment network recommendations for the treatment of ankylosing spondylitis and nonradiographic axial spondyloarthritis. *Arthritis Care Res (Hoboken)*. (2019) 71:1285–99. doi: 10.1002/acr.24025
- Ding Y, Huang B, Wang Y, Hou J, Chi Y, Zhou Z et al. Janus kinase inhibitor significantly improved rash and muscle strength in juvenile dermatomyositis. *Ann Rheum Dis.* (2020) 80:543–5. doi: 10.1136/annrheumdis-2020-218582

- Sanchez GAM, Reinhardt A, Ramsey S, Wittkowski H, Hashkes PJ, Berkun Y et al. JAK1/2 inhibition with baricitinib in the treatment of autoinflammatory interferonopathies. J Clin Invest. (2018) 128:3041–52. doi: 10.1172/JCI98814
- 20. Brunner H, Synoverska O, Ting T, Abud Mendoza C, Spindler A, Vyzhga Y et al. Y, V. Tofacitinib for the Treatment of Polyarticular Course Juvenile Idiopathic Arthritis: Results of a Phase 3 Randomized, Double-blind, Placebo-controlled Withdrawal Study [abstract]. Arthritis Rheumatol. (2019). p. 71. Available online at: https://acrabstracts.org/abstract/tofacitinib-for-the-treatment-of-polyarticular-course-juvenile-idiopathic-arthritis-results-of-a-phase-3-randomized-double-blind-placebo-controlled-withdrawal-study/ (accessed January 5, 2022).
- Fraenkel L, Bathon JM, England BR, St Clair EW, Arayssi T, Carandang K et al. (2021). American College of Rheumatology Guideline for the Treatment of Rheumatoid Arthritis. *Arthritis Rheumatol.* (2021) 73:1108–23. doi: 10.1016/S0140-6736(21)01255-1
- Ma Y, Meng J, Jia J, Wang M, Teng J, Zhu D et al. Current and emerging biological therapy in adult-onset Still's disease. *Rheumatology (Oxford)*. (2021) 60:3986–4000. doi: 10.1093/rheumatology/keab485
- Hu Q, Wang M, Jia J, Teng J, Chi H, Liu T et al. Tofacitinib in refractory adult-onset Still's disease: 14 cases from a single centre in China. *Ann Rheum Dis.* (2020) 79:842–4. doi: 10.1136/annrheumdis-2019-216699
- Huang Z, Lee PY, Yao X, Zheng S, Li T. Tofacitinib Treatment of Refractory Systemic Juvenile Idiopathic Arthritis. *Pediatrics*. (2019) 143:e20182845. doi: 10.1542/peds.2018-2845
- Gillard L, Mitrovic S, Pouchot J, Cohen F, Michaud M, Reumaux H et al. JAK Inhibitors in Refractory Adult and Childhood-Onset Still's Disease [abstract]. Arthritis Rheumatol. (2021). p. 73. Available onlilne at: https://acrabstracts. org/abstract/jak-inhibitors-in-refractory-adult-and-childhood-onset-stillsdisease/. (accessed January 5, 2022).
- Tronconi E, Miniaci A, Pession A. The autoimmune burden in juvenile idiopathic arthritis. *Ital J Pediatr.* (2017) 43:56. doi: 10.1186/s13052-017-0373-9
- Conic RR, Tamashunas NL, Damiani G, Fabbrocini G, Cantelli M, Bergfeld WF. Comorbidities in pediatric alopecia areata. *J Eur Acad Dermatol Venereol.* (2020). doi: 10.1111/jdv.16727
- Dai YX, Chen CC. Tofacitinib therapy for children with severe alopecia areata. J Am Acad Dermatol. (2019) 80:1164–6. doi: 10.1016/j.jaad.2018. 12.041
- Jerjen R, Meah N, Trindade de. Carvalho L, Wall D, Eisman S, Sinclair R. Treatment of alopecia areata in pre-adolescent children with oral tofacitinib: A retrospective study. *Pediatr Dermatol.* (2020) 00:1– 6. doi: 10.1111/pde.14422
- Bayart CB, DeNiro KL, Brichta L, Craiglow BG, Sidbury R. Topical Janus kinase inhibitors for the treatment of pediatric alopecia areata. J Am Acad Dermatol. (2017) 77:167–70. doi: 10.1016/j.jaad.2017. 03.024
- Baechler EC, Bilgic H, Reed AM. Type I interferon pathway in adult and juvenile dermatomyositis. *Arthritis Res Ther.* (2011) 13:249. doi: 10.1186/ar3531
- Paik JJ, Casciola-Rosen L, Shin JY, Albayda J, Tiniakou E, Leung DG et al. Study of tofacitinib in refractory dermatomyositis: an open-label pilot study of ten patients. *Arthritis Rheumatol.* (2021) 73:858–65. doi: 10.1002/art. 41602
- Yu ZX, Song HM. Toward a better understanding of type I interferonopathies: a brief summary, update and beyond. *World J Pediatr.* (2020) 16:44– 51. doi: 10.1007/s12519-019-00273-z

- Sönmez HE, Karaaslan C, de Jesus AA, Batu ED, Anlar B, Sözeri B et al. A clinical score to guide in decision making for monogenic type I IFNopathies. *Pediatr Res.* (2020) 87:745–52. doi: 10.1038/s41390-019-0614-2
- Boyadzhiev M, Marinov L, Boyadzhiev V, Iotova V, Aksentijevich I, Hambleton S. Disease course and treatment effects of a JAK inhibitor in a patient with CANDLE syndrome. *Pediatr Rheumatol Online J.* (2019) 17:19. doi: 10.1186/s12969-019-0322-9
- 36. Clarke SLN, Robertson L, Rice GI, Seabra L, Hilliard TN, Crow YJ et al. Type 1 interferonopathy presenting as juvenile idiopathic arthritis with interstitial lung disease: report of a new phenotype. *Pediatr Rheumatol Online J.* (2020) 18:37. PMID: 32398023; PMCID: PMC7218611. doi: 10.1186/s12969-020-00425-w
- Balci S, Ekinci RMK, de Jesus AA, Goldbach-Mansky R, Yilmaz M. Baricitinib experience on STING-associated vasculopathy with onset in infancy: A representative case from Turkey. *Clin Immunol.* (2020) 212:108273. doi: 10.1016/j.clim.2019.108273
- Briand C, Frémond ML, Bessis D, Carbasse A, Rice GI. Bondet Vet al. Efficacy of JAK1/2 inhibition in the treatment of chilblain lupus due to TREX1 deficiency. Ann Rheum Dis. (2019) 78:431–3. doi: 10.1136/annrheumdis-2018-214037
- McLellan KE, Martin N, Davidson JE, Cordeiro N, Oates BD, Neven B et al. JAK 1/2 Blockade in MDA5 Gain-of-Function. J Clin Immunol. (2018) 38:844–6. doi: 10.1007/s10875-018-0563-2
- Gómez-Arias PJ, Gómez-García F, Hernández-Parada J, Montilla-López AM, Ruano J, Parra-Peralbo E. Efficacy and safety of janus kinase inhibitors in type I interferon-mediated monogenic autoinflammatory disorders: a scoping review. *Dermatol Ther (Heidelb)*. (2021) 11:733– 50. doi: 10.1007/s13555-021-00517-9
- Berends SE, Strik AS, Löwenberg M, D'Haens GR, Mathôt RAA. Clinical Pharmacokinetic and Pharmacodynamic Considerations in the Treatment of Ulcerative Colitis. *Clin Pharmacokinet*. (2019) 58:15–37. doi: 10.1007/s40262-018-0676-z
- López-Sanromán A, Esplugues JV, Domènech E. Pharmacology and safety of tofacitinib in ulcerative colitis. *Gastroenterol Hepatol.* (2021) 44:39– 48. doi: 10.1016/j.gastre.2020.04.007

**Conflict of Interest:** The authors declare that the research was conducted in the absence of any commercial or financial relationships that could be construed as a potential conflict of interest.

**Publisher's Note:** All claims expressed in this article are solely those of the authors and do not necessarily represent those of their affiliated organizations, or those of the publisher, the editors and the reviewers. Any product that may be evaluated in this article, or claim that may be made by its manufacturer, is not guaranteed or endorsed by the publisher.

Copyright © 2022 Kostik, Raupov, Suspitsin, Isupova, Gaidar, Gabrusskaya, Kaneva, Snegireva, Likhacheva, Miulkidzhan, Kosmin, Tumakova, Masalova, Dubko, Kalashnikova, Aksentijevich and Chasnyk. This is an open-access article distributed under the terms of the Creative Commons Attribution License (CC BY). The use, distribution or reproduction in other forums is permitted, provided the original author(s) and the copyright owner(s) are credited and that the original publication in this journal is cited, in accordance with accepted academic practice. No use, distribution or reproduction is permitted which does not comply with these terms.