

Since January 2020 Elsevier has created a COVID-19 resource centre with free information in English and Mandarin on the novel coronavirus COVID-19. The COVID-19 resource centre is hosted on Elsevier Connect, the company's public news and information website.

Elsevier hereby grants permission to make all its COVID-19-related research that is available on the COVID-19 resource centre - including this research content - immediately available in PubMed Central and other publicly funded repositories, such as the WHO COVID database with rights for unrestricted research re-use and analyses in any form or by any means with acknowledgement of the original source. These permissions are granted for free by Elsevier for as long as the COVID-19 resource centre remains active.

# Immunocytochemical Evidence of *Listeria, Escherichia coli,* and *Streptococcus* Antigens in Crohn's Disease

YING LIU,\* HERBERT J. VAN KRUININGEN,\* A. BRIAN WEST,<sup>†</sup> RICHARD W. CARTUN,<sup>§</sup> ANTOINE CORTOT,<sup>||</sup> and JEAN-FRÉDÉRIC COLOMBEL<sup>||</sup>

\*Department of Pathobiology, University of Connecticut, Storrs, Connecticut; <sup>†</sup>Department of Pathology, Yale University, New Haven, Connecticut; <sup>§</sup>Department of Pathology, Hartford Hospital, Hartford, Connecticut; and <sup>II</sup>Registre des Maladies Inflammatoires du Tube Digestif du Nord-Ouest de la France, Centre Hospitalier Régional et Universitaire de Lille, Lille, France

#### See editorial on page 1589.

Background/Aims: Infectious agents have long been suspected of playing a role in the initiation of Crohn's disease. The objective of this study was to search for likely microbial agents in diseased tissues using immunocytochemical techniques. Methods: Intestines and mesenteric lymph node specimens of 21 patients from two French families with a high frequency of Crohn's disease and from Connecticut were studied. The microbial agents searched for included Bacteroides vulgatus, Borrelia burgdorferi, Escherichia coli, Listeria monocytogenes, Streptococcus spp., bovine viral diarrhea virus, influenza A virus, measles virus, parainfluenza virus, and respiratory syncytial virus. Results: Seventy-five percent of the patients with Crohn's disease (12 of 16) were positively labeled with the antibody to Listeria. Macrophages and giant cells immunolabeled for this antigen were distributed underneath ulcers, along fissures, around abscesses, within the lamina propria, in granulomas, and in the germinal centers of mesenteric lymph nodes. In addition, 57% (12 of 21) of the cases contained the E. coli antigen, and 44% (7 of 16) contained the streptococcal antigen. The immunolabeling for the latter two agents also occurred within macrophages and giant cells, distributed in a pattern similar to that of Listeria antigen. Conclusions: The results suggest that Listeria spp., E. coli, and streptococci, but not measles virus, play a role in the pathogenesis of Crohn's disease.

Infectious agents have been suspected in the initiation of Crohn's disease (CD) since this disorder was first recognized.<sup>1</sup> A variety of microbial agents including Yersinia,<sup>2,3</sup> Brucella,<sup>2</sup> Campylobacter,<sup>2,4</sup> mycobacteria,<sup>2,5-8</sup> chlamydias,<sup>3,9,10</sup> cytomegalovirus,<sup>11</sup> and herpesvirus<sup>12</sup> have been considered putative agents; however, there is no convincing evidence for the etiologic involvement of any. Several approaches have been used in the attempt to show that microbial agents play a role in the etiology

of CD. They include (1) demonstration of the presence of organisms or specific antigens in affected tissues; (2) culture of the microbes from the affected tissues; (3) demonstration of serological responses to the agent; and (4) localization and detection of individual pathogenspecific nucleic acid sequences in affected tissues by in situ hybridization and polymerase chain reaction. The objective of the present study was to use immunocytochemistry to seek selected infectious agents or antigens in diseased tissues. Intestinal tissues and mesenteric lymph nodes from 21 patients were studied. Twelve of the patients were from two French families with an extraordinarily high frequency of CD<sup>13</sup>, and 9 patients were from Connecticut. Tissues of the French patients were previously examined by immunocytochemistry for the antigens of mycobacteria and Yersinia and were found to contain none.13

Cartun et al.<sup>11</sup> reported that, of 16 cases of CD, Escherichia coli and streptococcal antigens were identified in 11 (69%) and 10 (63%), respectively. They suggested that E. coli and streptococcal antigens may contribute in a secondary way to the pathogenesis. In the current study, antibodies to these two agents were applied to tissues of a new series of patients. Gump<sup>14</sup> found that the levels of circulating antibodies against Bacteroides vulgatus were elevated in patients with CD. This is the same species of Bacteroides shown by Breeling et al.<sup>15</sup> to provide immune enhancement of experimentally induced disease in a guinea pig model of inflammatory bowel disease. Therefore, evidence of in situ participation by B. vulgatus was examined in the present study. Listeria monocytogenes has been occasionally found in the gastrointestinal tract of healthy persons<sup>16</sup> and has been implicated in causing granulomatous hepatitis in animals<sup>17</sup> and humans.<sup>18</sup> Because granulomas are an important feature of CD, L.

Abbreviations used in this paper: BVDV, bovine viral diarrhea virus; RSV, respiratory syncytial virus.

<sup>© 1995</sup> by the American Gastroenterological Association 0016-5085/95/\$3.00

*monocytogenes* was also sought. Antibody against *Borrelia burgdorferi* was used because of an anecdotal report of the coexistence of CD and Lyme disease in 1 patient.

Multifocal inflammation of the intestinal microvasculature has recently been shown in CD.<sup>19,20</sup> Wakefield et al.<sup>20</sup> suggested that vasculitis is an early event and hypothesized that the disease is caused by a persistent viral infection of the mesenteric microvascular endothelium. An electron microscopic study by the same group showed paramyxovirus-like particles in tissues of CD, and further studies using in situ hybridization and immunocytochemistry suggested that the organism may be measles virus.<sup>21</sup> In the present immunocytochemical study, antibodies against three paramyxoviruses, measles, parainfluenza, and respiratory syncytial virus (RSV), were used.

The aphthous ulcer, a necrosis of M cells in the epithelium overlying intestinal lymphoid follicles, is regarded as the earliest lesion of  $CD^{22}$  and the first lesion to recur after surgery.<sup>23</sup> Bovine viral diarrhea virus (BVDV), an RNA virus belonging to the Togaviridae, genus pestivirus, has a high affinity for lymphoid tissues, especially those of the tonsils and Peyer's patches. Moreover, pestivirus antigen has been found in the feces of children.<sup>24</sup> Therefore, antibody against BVDV was included in the present study. Because influenza virus infection represents a risk factor for  $CD^{25}$  and its antibody titer has been shown to be elevated in association with flare-ups of inflammatory bowel disease,<sup>26</sup> antiserum against influenza virus was also used.

## **Materials and Methods**

## **Tissue Sources**

Thirty-eight fixed tissue blocks from 21 patients with CD were studied. Of 29 formalin-fixed tissue blocks from 16 patients, 20 were from 7 patients in two French families and 9 blocks were from 9 patients from the files of the Department of Pathology, Yale University. In each of the 7 French family patients, 3 tissue blocks were examined as follows: (1) the junction between normal and diseased regions was chosen as representative of an early lesion; (2) a region containing important diagnostic elements such as mucosal ulceration, transmural lymphocytic inflammation, fissures, abscesses, and granulomas was chosen as an advanced lesion; and (3) mesenteric lymph nodes were also included, except for 1 case in which they were not available. Nine blocks of intestine and mesenteric lymph nodes fixed in Bouin's solution were from 5 additional affected members of the two French families. Because positive control tissues of E. coli, parainfluenza virus, and RSV with the same fixation were available, studies were also performed using tissues fixed in Bouin's solution to search for these antigens. Some antigens are rendered undetectable by immunocytochemistry when stored for a long time in formalin, a change that could produce false negative results. It BACTERIA IN CROHN'S DISEASE 1397

Table 1. Primary Antibodies

		Code				
Organism	Туре	no.	Source	Dilution		
B. vulgatus	PAb		Onderdonk <sup>a</sup>	1:30,000		
B. burgdorferi	PAb	0301	ViroStat <sup>b</sup>	1:20,000		
Enterococcus	PAb	2743-50	DIFC0°	1:10,000		
E. coli	PAb	B357	DAKO <sup>d</sup>	1:5000		
E. coli (H7)	PAb	2159-47	DIFCO	1:10,000		
L. monocytogenes	PAb	2302-50	DIFCO	1:50,000		
Streptococcus						
(group F)	PAb	2697-50	DIFCO	1:7000		
BVDV	MAb		Dubovi <sup>e</sup>	1:30,000		
Influenza A	PAb		NVSL <sup>/</sup>	1:20,000		
Measles (NP)	PAb		Wakefield <sup>g</sup>	1:2000		
Measles (NP)	MAb	16BB8	Norrby <sup>h</sup>	1:10,000		
Parainfluenza (types						
2 and 3)	PAb	AB1070	Chemicon <sup>/</sup>	1:5000		
RSV	PAb	AB1128	Chemicon	1:30,000		

NP, nucleocapsid protein; PAb, polyclonal antibody; MAb, monoclonal antibody.

<sup>a</sup>Dr. A. Onderdonk, Harvard Medical School, Boston, MA.

<sup>b</sup>Virostat, Portland, ME. <sup>c</sup>DIFCO, Detroit, MI.

<sup>d</sup>DAKO, Carpintreria, CA.

<sup>e</sup>Dr. E. Dubovi, Cornell University, Ithaca, NY.

National Veterinary Services Laboratory, Ames, IA.

<sup>g</sup>Dr. A. Wakefield, Royal Free Hospital, London, England.

<sup>h</sup>Dr. E. Norrby, Karolinska Institute, Stockholm, Sweden.

<sup>i</sup>Chemicon, Temecula, CA.

is our understanding that all the tissues studied in this study, from patients and from controls, were promptly processed into paraffin blocks at the time of initial diagnostic pathological studies.

The background of two French families with an extraordinarily high frequency of CD was previously reported by Van Kruiningen et al.<sup>13</sup> Briefly, in the first family, both husband and wife and their 4 children were affected. In addition, a spouse of one of the children has recently contracted CD after a 7-year relationship. In the second family, 7 of 11 children have CD. There was neither history of CD in antecedent generations nor consanguinity or linkage to HLA haplotypes in either family.

Formalin-fixed control tissues were either (1) intestinal tissues from patients undergoing colectomy for ulcerative colitis (UC) with either active disease or complications requiring surgery (n = 8); (2) intestinal tissues from patients undergoing surgery for active indeterminate colitis (n = 2); (3) normal intestinal tissues from patients undergoing surgery for intestinal adenocarcinoma (n = 6), accidental trauma (n = 1), radiation colitis (n = 1), surgical adhesion (n = 1), or volvulus (n = 1); or (4) tissues from patients with active inflammatory or ischemic intestinal conditions other than CD and UC (n = 8). All control tissues were from the files of the Department of Pathology, Yale University.

## **Primary Antibodies**

Thirteen polyclonal or monoclonal antibodies against antigens, including those of *B. vulgatus*, *B. burgdorferi*, *E. coli*, *Enterococcus, L. monocytogenes* types 1 and 4, *Streptococcus* group F, BVDV, influenza A virus, measles virus, parainfluenza virus, and RSV, were used. The optimal dilution and source of each antibody are summarized in Table 1. The antibodies against *E. coli, Enterococcus,* and *Streptococcus* group F were the same as those previously applied by Cartun et al. in a different series of patients.<sup>11</sup> The antibody to *Listeria* was raised against the O antigen, and the antibodies to *E. coli* and *Streptococcus* group F were raised against polysaccharides.

## **Positive Control Tissues**

Control tissues containing specific pathogens were chosen from naturally infected animals or humans. The presence of bacteria in the control tissues was confirmed by culture and presence of virus by clinical and pathological features. For bacterial pathogens for which naturally infected tissues were not available, suspensions of cultured bacteria were injected into pieces of normal tissues (intestine or lung) or mixed with minced pieces of normal kidney or lung before routine fixation, paraffin embedding, and sectioning. Brown–Hopps modified Gram stain or modified Steiner's silver stains were used to confirm the presence of bacteria in these tissues. For the viruses, commercially available virus-infected cultured cells were fixed in formalin or Bouin's solution, embedded in paraffin, and sectioned as positive controls. Source details for each of these positive controls are shown in Table 2.

## **Confirmation of Antibody Specificity**

All antibodies used in this study were tested by immunocytochemistry for cross-reactivity. Each antiviral or antibacterial antibody was applied to cells or tissues that included all the positive controls for each group (viruses or bacteria). In addition, polyclonal *L. monocytogenes* antibody was also evaluated for cross-reactivity against *Brucella, Mycobacterium paratuberculosis, Salmonella, Streptococcus* group B, and *Yersinia pseudotuberculosis.* All antibodies against viruses used in this study were also tested for possible cross-reaction to coronavirus and canine distemper virus. There were no immunocytochemical crossreactions among bacterial antibodies examined. Among antibodies against viruses, cross-reaction occurred only between antibodies against measles virus and canine distemper virus.

### **Detection System**

Indirect and the labeled streptavidin-biotin-peroxidase immunocytochemical techniques were similar to those used by Cartun et al.<sup>27</sup> Paraffin sections were cut by microtome at 5  $\mu$ m and placed on slides coated with poly-L-lysine or aminoalkylsilane to promote section adherence.<sup>28,29</sup> Tissue sections were deparaffinized in xylene, rehydrated through graded alcohols, and rinsed in tap water. Endogenous peroxidase activity was quenched with 3% hydrogen peroxide for 5 minutes. The tissue was then rinsed with tap water and incubated in phosphate-buffered saline (pH 7.4) for 5 minutes, and the primary antibody at predetermined optimal dilution was applied. Slides were placed in humidity chambers and incubated for 16 hours at 4°C. For the labeled streptavidin-biotin-peroxidase method,

Table 2	Positive	Control	Tissues
---------	----------	---------	---------

Organism	Source of organisms and tissues						
B. vulgatus	Minced human kidney mixed with organisms (BV 40G2-33) provided by Dr. A. Onderdonk at Harvard Medical School						
B. burgdorferi	Minced human kidney mixed with organisms from Dr. S. Buchmich at University of Connecticut						
E. coli	Normal colon from a surgical resection of adenocarcinoma, injected with organisms (ATCC 25922)						
E. coli (H7)	Normal colon from a surgical resection of adenocarcinoma, injected with organisms (ATCC 43888)						
L. monocytogenes	Infected ovine brain confirmed by pathological features and microbiological culture						
Mycobacteria	Intestine from a cow with Johne's disease ( <i>M. paratuberculosis</i> ) confirmed by clinical signs, pathological features, and acid-fast staining						
Salmonella	Normal colon from a surgical resection of adenocarcinoma, injected with <i>Salmonella</i> <i>enteritidis</i> (ATCC 29628)						
Streptococcus	, , , , , , , , , , , , , , , , , , ,						
spp.	Normal colon from a surgical resection of adenocarcinoma, injected with organisms (ATCC 19433, ATCC 9809, and ATCC 12393)						
Yersinia	Lung injected with Y. pseudotuberculosis (ATCC 907)						
BVDV	Experimentally infected bovine brain						
CDV	Naturally infected raccoon brain and intestine confirmed by pathological features						
Coronavirus	Naturally infected bovine intestine confirmed by clinical signs, pathological features, and electron microscopy						
Influenza A	Naturally infected avian lung, kidney, and trachea confirmed by clinical signs and immunocytochemistry by Dr. E. Swayne at Ohio State University						
Measles	<ul> <li>a. Virus-infected HEP-2 cell from Bion Inc., Park Ridge, IL</li> <li>b. Subacute sclerosing panencephalitis: paraffin sections of human brain from autopsy of clinically and serologically proven case</li> </ul>						
Parainfluenza (types 2 and 3) RSV	Virus-infected Vero cells from Bion Inc. Virus-infected Vero cells from Bion Inc.						

CDV, canine distemper virus.

biotinylated secondary antibody appropriate to the primary was added and incubated at room temperature for 30 minutes. The sections were further covered with streptavidin horseradish peroxidase conjugate after the excess secondary antibody was rinsed off. After additional washings, the sections were covered with amino-ethylcarbazole chromogen and incubated at room temperature for 20 minutes. The chromogen was rinsed from the slides in running tap water for 1 minute, and the tissues were counterstained with Lerner-2 hematoxylin for 45 seconds, coated with Crystal Mount (Biomeda Corp., Foster City, CA), and heated for 15 minutes. The slides were coverslipped after cooling. For the indirect method, horseradish peroxidase-conjugated secondary antibody was used. After a 30-minute incubation at room temperature, sections were treated with aminoethylcarbazole chromogen as in the former method.

Normal serum (5%, vol/vol) from the species of animal in which the secondary antibody was produced was applied to block nonspecific reactivity. Appropriate positive controls and negative controls, with no primary antibody applied, were run in parallel. The immunostained slides were initially examined by one investigator with knowledge of the case histories, and then all positive slides were reexamined with a second and sometimes third investigator using a multiheaded microscope.

# Results

### **Bacterial Antigens**

No immunolabeling for B. vulgatus, B. burgdorferi, or E. coli H7 was present in any of the tissues studied. In contrast, 12 of the 16 CD cases (75%) were immunolabeled by Listeria antiserum (Figure 1). The positive labeling for this antigen occurred in the cytoplasm of macrophages, most in granulomas, which were distributed underneath ulcers (8 of 12), along fissures (5 of 12), in the lamina propria (1 of 12), around abscesses (1 of 12), and in the germinal centers of mesenteric lymph nodes (1 of 12). In addition, giant cells were labeled in 3 of these 12 cases; they were distributed along fissures, beside an abscess, or in granulomas. None of the 10 normal control cases, 2 indeterminate colitis cases, and 8 cases with other forms of enterocolitis showed positive immunolabeling with L. monocytogenes antibody. One of 8 UC cases had positively labeled macrophages in the lamina propria. Despite intensive searching, Gram-positive rods could not be shown in the areas where positive L. monocytogenes immunolabeling occurred. When Listeria antiserum was first neutralized by incubation with cultured Listeria organisms and then applied to serial sections of all antigen-positive CD tissues, no positive staining was found in any of these tissues.

In 12 of 21 cases of CD (57%), tissues were positively labeled by polyclonal *E. coli* antibody. All 12 had positively labeled macrophages underneath ulcers, along fissures, and in the mucosal lamina propria, and 4 cases had positively labeled giant cells along fissures, underneath ulcers, and in granulomas in the submucosa and subserosa (Figure 2). Moreover, some immunolabeling was also distributed on the surface of ulcers and fissures. None of the tissues from the four groups of controls had positive labeling with polyclonal *E. coli* antibody.

Group F Streptococcus immunoreactivity occurred in 7 of 16 (44%) CD cases. Of these, 1 had positively labeled macrophages underneath ulcers, 2 showed positive macrophages and giant cells along fissures (Figure 3A), 1 had positive macrophages in an abscess, 2 had positive

macrophages in the lamina propria, and 1 had positive macrophages and giant cells in the germinal centers of a mesenteric lymph node (Figure 3B). Group F Streptococcus immunoreactivity was present in the lamina propria in 1 of 10 normal (10%), and 2 of 8 UC controls (25%). One of 2 (50%) indeterminate colitis cases had labeled macrophages along fissures. None of the 8 cases with other forms of enterocolitis had immunoreactivity with group F Streptococcus antibody. Positive staining for Enterococcus was found in 2 of 16 (13%) CD cases, with the positive macrophages occurring along fissures. No immunoreactivity to Enterococcus was found in any of the control cases.

In general, the distribution of *Listeria* antigen was more aggregated than that of *E. coli* and streptococci. In the 16 CD cases from which formalin-fixed tissues were available, 2 had positive labeling for only one bacterial antigen, 11 had multiple antigens labeled but not in the same cells, and 3 were negative for all bacterial antigens. Results of immunocytochemistry from each case are shown in Table 3. Results are compared with control groups in Table 4.

## Viral Antigens

No immunolabeling of BVDV, influenza A, parainfluenza, or RSV was present in any case examined. In all the cases studied, including 16 patients with CD, 10 normal controls, and 8 patients with UC, tissues were nonspecifically labeled by polyclonal measles nucleocapsid protein antibody. The immunolabeling occurred in the nuclei of macrophages, fibroblasts, giant cells, smooth muscle cells, and nerves. The labeled cells were distributed in the lamina propria, submucosa, muscle layers, subserosa, and granulomas (except that neither granulomas nor giant cells occurred in the normal or UC tissues). Of 16 patients with CD, 3 showed similar labeling of nuclei in endothelial cells of small vessels. In contrast to these results with polyclonal antibody, none of the CD, UC, and normal control tissues were labeled by monoclonal measles nucleocapsid protein antibody, although highly specific staining with this antibody was observed in control tissue of subacute sclerosing panencephalitis.

#### Discussion

In the present study, antibody to *L. monocytogenes* seemed to identify antigen in 75% of CD cases studied. To our knowledge, this is the first suggestion that *Listeria* may occur in intestinal tissues of patients with CD. The demonstration of positively labeled macrophages and giant cells underneath ulcers, along fissures, in the lamina propria, in abscesses, and in the mesenteric lymph nodes suggests that the antigen labeled is important in CD.

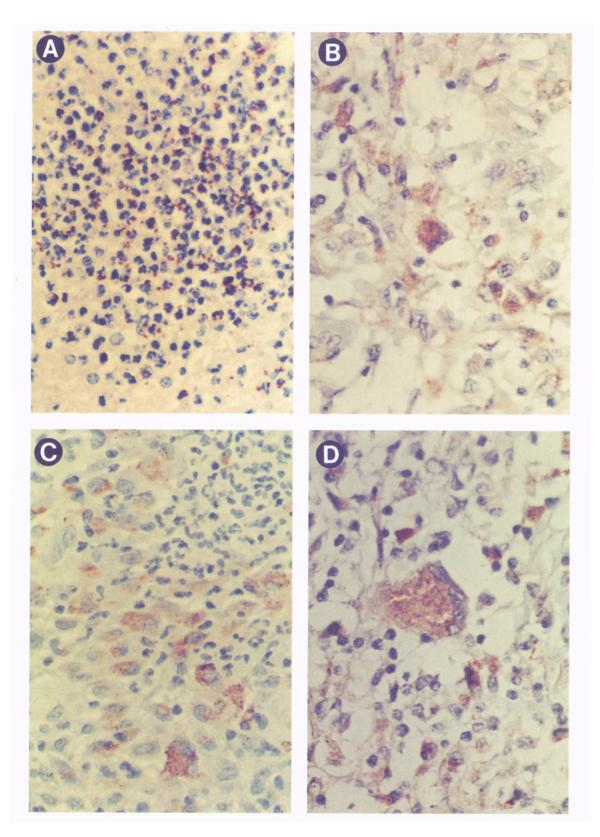

**Figure 1.** Immunocytochemical labeling with *L. monocytogenes* antibody using streptavidin-biotin-peroxidase technique. (*A*) Immunolabeled *Listeria* organisms (rust red) in a microabscess of positive control tissue from an ovine brain. (*B*) Immunoreactivity in macrophages (rust red) along a fissure in the colon from a patient with CD (case 9). (*C*) Positively labeled macrophages surrounding a microabscess in the colon from a patient with CD (case 9). (*C*) Positively labeled macrophages surrounding a microabscess in the colon from a patient with CD (case 9). (*C*) Positively labeled macrophages at the base of a transmural fissure in the terminal ileum from a patient with CD (case 9) (Lerner-2 hematoxylin counterstain; original magnification  $640 \times$ ).

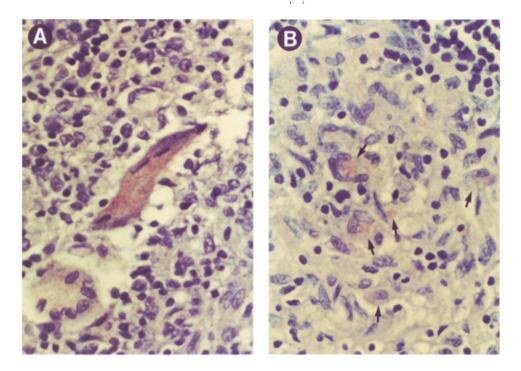

**Figure 2.** *E. coli* immunoreactivity in tissues from patients with CD, labeled by streptavidin-biotin-peroxidase technique. (*A*) Two multinucleated giant cells along a fissure in the terminal ileum (case 4). (*B*) Immunolabeled multinucleated giant cells and macrophages (*arrows*) in a subserosal granuloma in the terminal ileum (case 4) (Lerner-2 hematoxylin counterstain; original magnification  $640 \times$ ).

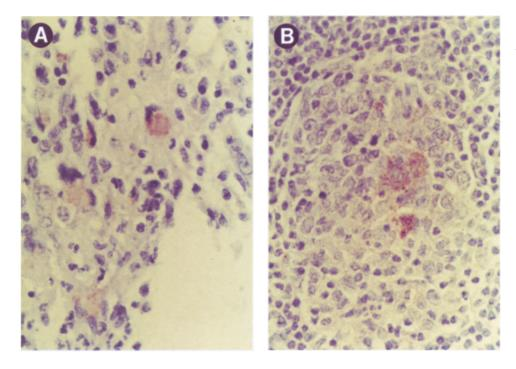

**Figure 3.** Group F streptococcal immunoreactivity in tissues from patients with CD, labeled by streptavidin-biotin-peroxidase technique. (*A*) Immunoreactivity within giant cells and macrophages along a fissure in terminal ileum (case 9). (*B*) Immunolabeled histiocytes in the germinal center of a mesenteric lymph node (case 6) (Lerner-2 hematoxylin counterstain; original magnification 640×).

	Case <sup>a</sup>																				
Antigens	1	2	3	4	5	6	7	8	9	10	11	12	13	14	15	16	17	18	19	20	21
E. coli Streptococcus	+		_	+		+	+	+	+	+	-	+	+	-	+	-	-	-	+	+	_
group F	+	NI		-	NI	+	+	NI	+	NI	Nł	+	-	_	-		+		-	+	
Enterococcus	-	NI	-	-	Nł		_	NI	+	NI	NI	+					-	-			-
L. monocytogenes	+	Nİ	+	+	NI	+		NI	+	NI	NI	+	+	-	+	+	+		+	+	-

Table 3. Bacterial Antigens Shown in CD

<sup>a</sup>Cases 1–7 are from French family no. 1; cases 8–12 are from French family no. 2; and cases 13–21 are from Connecticut. NI, not investigated.

Although it is possible that the *L. monocytogenes* antiserum used may cross-react with some intestinal microflora, other pathogenic bacteria, or other species of *Listeria*, our results clearly exclude any cross-reaction with *E. coli*, *B. vulgatus*, *B. burgdorferi*, *Brucella*, *Enterococcus*, *M. paratuberculosis*, *Salmonella*, group B and F Streptococcus, and Y. pseudotuberculosis.

Listeria are widely distributed in nature and have been isolated from fecal specimens of healthy ferrets, chinchillas, ruminants, and humans. Human and animal populations can be healthy gastrointestinal carriers of this organism.<sup>16</sup> In an animal model, *L. monocytogenes* was able to colonize the gastrointestinal tract of germ-free mice, cross the gut mucosa, and cause systemic infection.<sup>30</sup> *L. monocytogenes* are facultative intracellular pathogens, capable of producing granulomatous reactions. Granulomas and microabscesses have been shown in a liver biopsy specimen from an adult patient with listeriosis.<sup>18</sup>

MacDonald and Carter<sup>31</sup> reported that the oral administration of *L. monocytogenes* consistently initiated infection in the Peyer's patches of the small intestine of SPF B6D2F1 mice. The Peyer's patches appeared to be the only site where *L. monocytogenes* made an initial invasion and survived in the intestinal tissues. It is tempting to suggest that on interacting with the host mucosa, *Listeria* may induce the aphthous ulcer, regarded as the earliest lesion of CD<sup>22</sup> and the first to recur after surgery.<sup>23</sup> On the other hand, *L. monocytogenes* antigen was coexistent with *E. coli* or streptococcal antigen in 83% of the patients with CD containing labeled antigen (10 of 12),

 
 Table 4. Immunoreactivity With Antibacterial Antibodies in CD and Control Tissues

Case	n	E. coli (%)	Streptococcus F (%)	Enterococcus (%)	L. monocytogenes (%)
CD	16	57°	44	13	75
UC	8	0	25	0	13
Indeterminate					
colitis	2	0	50	0	0
Enterocolitis <sup>a</sup>	8	0	0	0	0
Normal control	10	0	10	0	0

<sup>8</sup>Active enterocolitis other than CD, UC, and indeterminate colitis  ${}^{b}n = 21$  for the *E. coli* group only.

suggesting that *L. monocytogenes* may act as a secondary invader. *Listeria* antigen was not colocalized in the same cells or aggregates of cells. Gram staining of foci of immunoreactivity did not show intact bacterial forms, raising the possibility that organisms responsible for the immunolabeling have been degraded within phagocytic cells, or perhaps occur in L-form. Blaser et al. found no significant increase in the mean of anti-*Listeria* antibody titers in patients with CD (n = 40) compared with age- and sexmatched healthy controls (n = 40).<sup>2</sup> Further serological studies as well as assays of cellular immunity, polymerase chain reaction, and microbiologic culture are needed to elucidate the role of *L. monocytogenes* in this disease.

In the present study, E. coli antigen was shown in 57% (12 of 21) of patients with CD. The immunoreactivity was observed in both macrophages and giant cells, distributed underneath ulcers, along fissures, in granulomas, and in the lamina propria. This is consistent with the work of Cartun et al.<sup>11</sup> who found *E. coli* antigen in 69% of 16 CD cases. Our results are also in agreement with the serological findings of Brown and Lee<sup>32</sup> and Tabaqchali et al.<sup>33</sup> who showed that *E. coli* antibody titers were higher in patients with CD than in controls. In addition, E. coli and other potentially pathogenic bacteria were isolated more frequently from the intestinal serosa and mesenteric nodes of patients with CD (27% and 33%) than in controls.<sup>34</sup> In the study of Tabaqchali et al.,<sup>33</sup> sera from 30 patients with inflammatory bowel disease including 16 with CD and 14 with UC were assayed for the presence of antibodies against 159 E. coli O antigens and compared with sera from 16 matched control subjects. The patients with inflammatory bowel disease had higher titers of antibody than the control group, but there was no single serotype that was associated with the disease, suggesting that the E. coli participation was secondary.

Group F *Streptococcus* immunolabeling was found in 44% of patients with CD, another finding consistent with the results of Cartun et al.<sup>11</sup> Injection of streptococcal cell wall fragments into the small intestine and cecum

has been shown to induce granulomatous enterocolitis in rats.<sup>35</sup> Streptococcal lipoteichoic acid can be carried by the blood to other body sites.<sup>36</sup> Streptococci may have an important role in inducing extraintestinal features of CD. Streptococcal immunoreactivity was also found in 25% of UC cases, 10% of normal intestine, and 1 of 2 indeterminate colitis cases. Streptococci more than likely act as secondary rather than primary agents.

On the basis of immunolabeling of formalin-fixed tissues, 11 of 16 patients with CD had antigen of more than one kind of bacteria. The involvement of multiple bacteria can be explained in the following ways. First, the disease may be caused by several microbial agents acting in sequence. Second, a predisposing genetic susceptibility, an environmental agent, or a specific virus infection may cause increased intestinal permeability that results in invasion by more than one bacterium. Third, this may represent colonization and invasion of ulcerated bowel by several members of the resident flora.

In this study, nonspecific immunoreactivity to polyclonal measles antibody occurred in all CD, UC, and normal control tissues, with almost all of the immunolabeling occurring in the nucleus. In contrast, none of the tissues were immunolabeled by monoclonal measles nucleocapsid protein antibody, even though the positive controls (cell cultures containing measles virus and tissues from a patient with subacute sclerosing panencephalitis) were clearly and specifically labeled by the latter, both in the nucleus and in the cytoplasm. Because the polyclonal measles antiserum was not affinity purified, it appears that it may contain some antibody that is reactive with normal cellular components. Measles virus phosphoprotein is known to have immunologic cross-reactivity with an intermediate filament protein of human cells, probably vimentin.<sup>37</sup> The lack of immunolabeling of all the CD and control intestinal tissues with monoclonal antimeasles nucleocapsid protein antibody suggests that either measles virus is not present or that the amount of antigen is insufficient to be detectable by the present methods. Therefore, our results do not confirm the data of Wakefield et al. regarding the presence of measles virus in CD.<sup>21</sup> Electron microscopic studies by Wakefield et al.<sup>21</sup> and our group<sup>38</sup> have shown the presence of viruslike particles in endothelial cells and giant cells of CD tissues, particles that have the size and morphology of paramyxoviruses. Because we could not show evidence of measles virus, we used immunocytochemistry to search for other paramyxoviruses and found no evidence of parainfluenza or RSV. The identity of the viruslike particles remains to be determined. Additional immunocytochemistry and immunoelectron microscopy are needed to further explore the role of viruses in the initiation of CD.

In summary, our results do not support a role for measles virus, parainfluenza virus, RSV, BVDV, *B. vulgatus*, or *B. burgdorferi* in the etiology or pathogenesis of CD. They confirm the presence of antigens of one or more bacteria in most cases of CD, typically that *E. coli* and *Streptococcus* spp. are consistently present. In addition, we have shown for the first time that the lesions of a majority of patients (75%) with CD, from two separate populations in Europe and North America, contain important antigen-bearing macrophages and giant cells that have immunoreactivity with antibody to *L. monocytogenes*. The specificity and significance of this latter finding remain to be determined.

## References

- Crohn BB, Ginzburg L, Oppenheimer GD. Regional ileitis: a pathogenic and clinical entity. JAMA 1932;99:1323–1328.
- Blaser MJ, Miller RA, Lacher J, Singleton JW. Patients with active Crohn's disease have elevated serum antibodies to antigens of seven enteric bacterial pathogens. Gastroenterology 1984;87: 888–894.
- Swarbrick ET, Kingham JGC, Price HL, Blackshaw AJ, Griffiths PD. Chlamydia, cytomegalovirus, and *Yersinia* in inflammatory bowel disease. Lancet 1979;2:11–12.
- Blaser MJ, Hoverson D, Ely IG, Duncan DJ, Wang W-L, Brown WR. Studies of *Campylobacter jejuni* in patients with inflammatory bowel disease. Gastroenterology 1984;86:33–38.
- Chiodini RJ, Van Kruiningen HJ, Thayer WR, Merkal RS, Coutu JA. Possible role of mycobacteria in inflammatory bowel disease.
   I. An unclassified *Mycobacterium* species isolated from patients with Crohn's disease. Dig Dis Sci 1984;29:1073–1079.
- Sanderson JD, Moss MT, Tizard MLV, Hermon-Taylor J. *Mycobac*terium paratuberculosis DNA in Crohn's disease tissue. Gut 1992;33:890–896.
- Van Kruiningen HJ, Chiodini RJ, Thayer WR, Coutu JA, Merkal RS, Runnels PL. Experimental disease in infant goats induced by *Mycobacterium* isolated from a patient with Crohn's disease. Dig Dis Sci 1986;31:1351–1360.
- Wayne LG, Hollander D, Anderson B, Sramek HA, Vadheim CM, Rotter JI. Immunoglobulin A (IgA) and IgG serum antibodies to mycobacterial antigens in Crohn's disease patients and their relatives. J Clin Microbiol 1992; 30:2013–2018.
- Elliott PR, Forsey T, Darougar S, Treharne JD, Lennard-Jones JE. Chlamydiae and inflammatory bowel disease. Gut 1981;22:25– 27.
- Schuller JL, Picket-van Ulsen J, Veeken IVD, Michel MF, Stolz E. Antibodies against chlamydia of lymphogranuloma-venereum type in Crohn's disease. Lancet 1979;1:19–20.
- 11. Cartun RW, Van Kruiningen HJ, Pedersen CA, Berman MM. An immunocytochemical search for infectious agents in Crohn's disease. Modern Pathol 1993;6:212–219.
- Wakefield AJ, Fox JD, Sawyerr AM, Taylor JE, Sweenie CH, Smith M, Emery VC, Hudson M, Tedder RS, Pounder RE. Detection of herpesvirus DNA in the large intestine of patients with ulcerative colitis and Crohn's disease using the nested polymerase chain reaction. J Med Virol 1992;38:183–190.
- Van Kruiningen HJ, Colombel JF, Cartun RW, Whitlock RH, Koopmans M, Kangro HO, Hoogkamp-Korstanje JAA, Lecomte-Houcke M, Devred M, Paris JC, Cortot A. An in-depth study of Crohn's disease in two French families. Gastroenterology 1993;104: 351–360.
- 14. Gump D. Lymphocytotoxic and microbial antibodies in Crohn's

disease and matched controls. Antonie Van Leeuwenhoek 1981;47:455-464.

- 15. Breeling JL, Onderdonk AB, Cisneros RL. *Bacteroides vulgatus* outer membrane antigens associated with carrageenan-induced colitis in guinea pigs. Infect Immun 1988;56:1754–1759.
- 16. Muller HE. *Listeria* isolations from feces of patients with diarrhea and from healthy food handlers. Infection 1990;18:97–100.
- 17. Heymer B, Wirsing von Konig CH, Finger H, Hof H, Emmerling P. Histomorphology of experimental listeriosis. Infection 1988;16 (Suppl 2):S106–S111.
- Gebauer K, Hall JC, Donlon JB, Herrmann R, Rofe S, Platell C. Hepatic involvement in listeriosis. Aust NZ J Med 1989;19:486– 487.
- Wakefield AJ, Sawyerr AM, Dhillon AP. Pathogenesis of Crohn's disease: multifocal gastrointestinal infarction. Lancet 1989;2: 1057–1062.
- Wakefield AJ, Sankey EA, Dhillon AP, Sawyerr AM, More L, Sim R, Pittilo RM, Rowles PM, Hudson M, Lewis AM, Pounder RE. Granulomatous vasculitis in Crohn's disease. Gastroenterology 1991;100:1279–1287.
- Wakefield AJ, Pittilo RM, Cosby SL, Stephenson JR, Dhillon AP, Pounder RE. Evidence of persistent measles virus infection in Crohn's disease. J Med Virol 1993;39:345–353.
- Rickert RR, Carter HW. The ''early'' ulcerative lesion of Crohn's disease: correlative light- and scanning electron-microscopic studies. J Clin Gastroenterol 1980;2:11–19.
- Rutgeerts P, Gboes K, Peeters M, Hiele M, Penninckx F, Aerts R, Kerremans R, Vantrappen G. Effect of faecal stream diversion on recurrence of Crohn's disease in the neoterminal ileum. Lancet 1991; 338:771–774.
- Yolken R, Dubovi E, Leister F, Reid R, Almeido-Hill J, Santosham M. Infantile gastroenteritis associated with excretion of pestivirus antigens. Lancet 1989;1:517–519.
- Ekbom A, Adami HO, Helmick CG, Jonzon A, Zack MM. Perinatal risk factors for inflammatory bowel disease: a case-control study. Am J Epidemiol 1990;132:1111–1119.
- Kangro HO, Chong SKF, Hardiman A, Heath RB, Walker-Smith JA. A prospective study of viral and mycoplasma infections in chronic inflammatory bowel disease. Gastroenterology 1990;98:549– 553.
- Cartun RW, Pedersen CA. An immunocytochemical technique offering increased sensitivity and lowered cost with a streptavidinhorseradish peroxidase conjugate. J Histotechnol 1989;12: 273–277.
- Huang WM, Gibson SJ, Facer P, Gu J, Polak JM. Improved section adhesion for immunocytochemistry using high molecular weight polymers of L-lysine as a slide coating. Histochemistry 1983;77:275–279.
- 29. Rentrop M, Knapp B, Winter H, Schweizer J. Aminoalkylsilane-

treated glass slides as support for *in situ* hybridization of keratin cDNA to frozen tissue sections under varying fixation and pre-treatment conditions. Histochem J 1986;18:271–276.

- 30. Zachar Z, Savage DC. Microbial interference and colonization of the murine gastrointestinal tract by *Listeria monocytogenes*. Infect Immun 1979;23:168–174.
- MacDonald TT, Carter PB. Cell-mediated immunity to intestinal infection. Infect Immun 1980;28:516–523.
- Brown WR, Lee E. Radioimmunological measurements of naturally occurring bacterial antibodies. I. Human serum antibodies reactive with *Escherichia coli* in gastrointestinal and immunologic disorders. J Lab Clin Med 1973;82:125–136.
- Tabaqchali S, O'Donoghue DP, Bettelgeim KA. Escherichia coli antibodies in patients with inflammatory bowel disease. Gut 1978;19:108–113.
- Ambrose NS, Johnson M, Burdon DW, Keighly MRB. Incidence of pathogenic bacteria from mesenteric lymph nodes and ileal serosa during Crohn's disease. Br J Surg 1984;71:623–625.
- Sartor RB, Cromatie WJ, Powell DW, Schwab JH. Granulomatous entrocolitis induced in rats by purified bacterial cell wall fragments. Gastroenterology 1985;89:587–595.
- Hyzy J, Sciotti V, Albini B, Stinson M. Deposition of circulating streptococcal lipoteichoic acid in mouse tissues. Microb Pathog 1992;13:123–132.
- Fujinami RS, Oldstone MBA, Wroblewska Z, Frankel ME, Koprowski HK. Molecular mimicry in virus infection: crossreaction of measles virus phosphoprotein or of herpes simplex virus protein with human intermediate filaments. Proc Natl Acad Sci USA 1983;80:2346–2350.
- Knibbs DR, Van Kruiningen HJ, Colombel JF, Cortot A. Ultrastructural evidence of paramyxovirus in two French families with Crohn's disease (abstr). Gastroenterology 1993;104:A726.

#### Received June 24, 1994. Accepted February 1, 1995.

Address requests for reprints to: Herbert J. Van Kruiningen, M.D., Department of Pathobiology, University of Connecticut, Box U-89, 61 North Eagleville Road, Storrs, Connecticut 06269. Fax: (203) 486-2794.

Supported partly by the Association F. Aupetit, the Caisse Régionale d'Assurance Maladie de Nord-Picardie, the Ministère de la Santé et de l'Action Humanitaire (Direction Générale de la Santé), the IN-SERM, and the Ferring Company.

The authors thank Dr. A. Onderdonk for providing *B. vulgatus* organisms and the antibody, Dr. S. Bushmich for *B. burgdorferi* organisms, Dr. E. Dubovi for BVDV antibody, Dr. E. Swayne for influenza positive control tissue, Dr. A. Wakefield for polyclonal measles N protein antibody, and Dr. E. Norrby for monoclonal measles N protein antibody.