



Perforated Meckel's Diverticulum in a 3-day-old Neonate; A Case Report

Mehdi Frooghi¹, Ali Bahador², Alireza Golchini³, Mahmood Haghghat⁴,
Maryam Ataollahi^{5*}, Hazhir Javaherizadeh⁶

1. Fellow of Pediatric Surgery, Department of Pediatric Surgery, Nemazee Teaching Hospital, Shiraz University of Medical Sciences, Shiraz, Iran
2. Professor, Department of Pediatric Surgery, Nemazee Teaching Hospital, Shiraz University of Medical Sciences, Shiraz, Iran
3. Resident, Department of Pediatric Surgery, Nemazee Teaching Hospital, Shiraz University of Medical Sciences, Shiraz, Iran
4. Professor, Department of Pediatric Gastroenterology, Nemazee Teaching Hospital, Shiraz University of Medical Sciences, Shiraz, Iran
5. Fellow of Pediatric Gastroenterology, Department of Pediatric Gastroenterology, Nemazee Teaching Hospital, Shiraz University of Medical Sciences, Shiraz, Iran
6. Assistant Professor of Pediatric Gastroenterology, Abuzar Children's Hospital, Ahvaz Jundishapur University of Medical Sciences, Ahvaz, Iran

* Corresponding Author:

Maryam Ataollahi, MD
Fellow of Pediatric Gastroenterology,
Department of Pediatric Gastroenterology,
Nemazee Teaching Hospital, Shiraz University of Medical Sciences, Shiraz, Iran
Postal code: 71939-11351
Tel: +98 7136125401
Fax: +98 7136125402
Email: Maryam.ataollahi@yahoo.com

Received: 06 Jun. 2016
Accepted: 06 Sep. 2016

ABSTRACT

Perforation of Meckel's diverticulum is a rare complication in neonatal period. A 3-day-old term male neonate was transferred to our emergency room due to bowel perforation. Surgical exploration was done and perforated Meckel's diverticulum was detected. Pathological report of the tissue showed inflamed diverticulum with heterotopic gastric mucosa. This is the first report of Meckel's diverticulum perforation in a neonate in our country

KEYWORDS: Bowel perforation, Meckel's diverticulum, Heterotopic gastric mucosa

Please cite this paper as:

Frooghi M, Bahador A, Golchini AR, Haghghat M, Ataollahi M, Javaherizadeh H. Perforated Meckel's Diverticulum in a 3-day-old neonate; A Case Report. *Middle East J Dig Dis* 2016;8:323-326. DOI :10.15171/mejdd.2016.43

INTRODUCTION

Meckel's diverticulum (MD) is the most common congenital anomaly of the gastrointestinal tract.¹ Symptomatic MD in the neonatal period is quite rare. Complication rate is about 4%.² Intestinal perforation is a less common complication of MD in children that occurs in 10% of patients.³ It rarely occurs in neonatal period and only few cases have been reported until now in the literature.⁴

CASE REPORT

A 3-day-old male neonate was referred to our hospital because of repeated vomiting after breastfeeding. Vomiting was bilious and was associated with abdominal distention.

The neonate's birth weight was 3200 gr and he was born from a 28-year-old mother gravid 1 with uncomplicated pregnancy course and normal vaginal delivery with APGAR score 9 at min 1, and 10 at min 5.

On admission, careful physical exam was done, which revealed tachycardia, hypotension, and severe abdominal distention, while the neonate was lethargic. Laboratory assessment was done in the first day of admission. White blood cell count was 8600. Hemoglobin was 17.1 g/dL. Platelet count was 237000 (table 1). Blood urea nitrogen was 21 mg/dL. Due to bilious vomiting, thoraco-abdominal radiography was done (figure 1).

After physical examination and radiological evaluation the patient underwent exploratory laparotomy with the impression of bowel perforation. Free air was observed in abdomen. Bowel content was discovered

Table 1: Laboratory investigation during hospital admission

Lab data	1st day	2d/o	3d/o	4d/o	5d/o	6d/o	7d/o
White blood cell (cells/mcL)	8600	10600	4700	-	-	-	-
Hemoglobin (gr/dL)	17.1	16.7	10.3	-	-	-	-
MCV (fL)	-	100.4	101	-	-	-	-
MCH (pg/cell)	-	34.9	23.3	-	-	-	-
PLT (/μL)	237000	216000	319000	-	-	-	-
BUN (mg/dL)	21	25	15	-	-	-	2
Cr (mg/dL)	1.2	1	0.1	-	-	-	0.1
Na (meq/L)	139	-	142	138	-	-	144
K (meq/L)	4.6	-	4.6	6.8	4.7	-	5.4
Blood sugar (mg/dL)	-	49	90	41	67	-	74
Total bilirubin (mg/dL)	-	10.3	8.5	12.8	12.2	8.1	10.6
pH	-	7.47	7.43	-	-	-	-
PCo ₂ (mmHg)	-	23	31.6	-	-	-	-
Po ₂ (mmHg)	-	68	89	-	-	-	-
Hco ₃ (mEq/L)	-	16.9	21.4	-	-	-	-



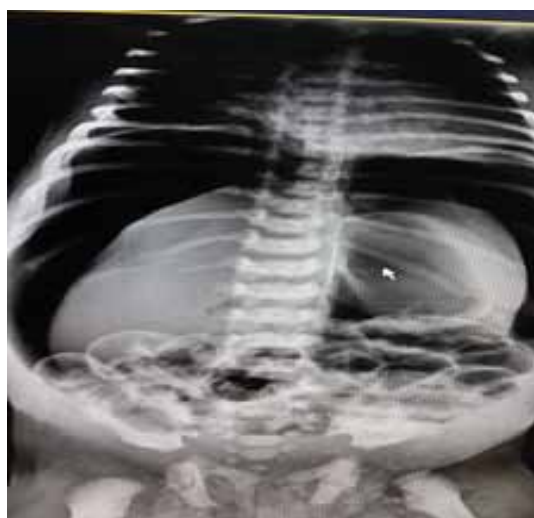

Fig.1: Significant amount of air was seen below the diaphragm. Both sides of bowel wall were well defined (Rigler's sign).

in abdomen too and perforated MD was diagnosed. Resection and irrigation with 1 liter normal saline was done.

Pathological report of tissue specimen was inflamed MD with heterotopic gastric mucosa. Five days after operation, nasogastric tube was discontinued and oral feeding with formula was started without any complication. Two days later (7 days of hospital admission) the neonate left the hospital with good condition.

DISCUSSION:

MD is a 3-6 cm outpouching from the antimesenteric border of the ileum at 50-75 cm from the ileocecal valve. Failure of involution of the omphalomesenteric duct during the 5th and 7th week of gestation, results in MD. MD contains four layers of intestine and may have different ectopic tissues such as gastric, pancreatic, colonic, duodenal, or endometrial in about 30% to 50% of patients. The omphalomesenteric artery that arises from an ileal branch of the superior mesenteric artery provides the blood supply of diverticulum.

Although MD is the most common congenital anomaly of the gastrointestinal tract, its symptomatic manifestation in the neonatal period is rare. Common presentations of neonatal Meckel's diverticulum that have been reported in the literature include perforation, intussusception, segmental ileal dilatation, and ileal volvulus.⁴⁻⁸ Perforation was one of our findings in the current report.

Most of the symptomatic MD occurs by the age of 3 years. It is more common in boys (male to female ratio 2:1).⁹ In our report, a male neonate was affected.

Heterotopic gastric mucosa was reported in our patient. In other reports, heterotopic tissue was not found in some cases.¹⁰

Table 2: Reported cases of symptomatic neonatal Meckel's diverticulum in the literature

Reference	Presentation	Age (day)	Sex	Heterotopic Tissue	Histology	Associated Abnormalities	Outcome
Hunter ¹⁰	Pneumoperitoneum	4	Male	None	Inflammation	None	Died
Ford et al. ¹¹	Pneumoperitoneum	1	?	Pancreatic	Inflammation & necrosis	VATER	Died
Yeh et al. ¹²	Bowel obstruction	8	Male	None	Inflammation & necrosis	None	Discharged to home
Gandy et al. ⁸	Bowel obstruction	4	Male	Pancreatic	Acute inflammation	None	Discharged to home
Zahraa et al. ⁶	Sepsis	3	Male	None	Inflammation	None	Discharged to home
Chang et al. ⁴	Pneumoperitoneum	1	Male	None	Muscular defect	None	Discharged to home
Oyachi et al. ¹⁵	Bowel obstruction	14	Male	None	Inflammation	None	Discharged to home

Pneumoperitoneum was reported in the literature^{10,11} Pneumoperitoneum was seen in our case.

Bowel obstruction is the most common presenting feature in neonates.¹² In our report, bowel obstruction with bilious vomiting was the first presentation. In the study by Bertozzi and colleagues bowel obstruction (58.3%) and pneumoperitoneum (33.3%) were the most common clinical manifestations of symptomatic MD among neonates.¹³

Mild hypochloremic alkalosis was reported by Bertozzi and co-workers.¹³ In our case, mild alkalosis was found in the blood gas analysis. Incidence of perforated MD in neonates is very rare and this case is the first report from our country.

It should be considered that other causes of intestinal perforation in neonatal period include necrotizing enterocolitis (NEC), Hirschsprung's disease, meconium ileus in neonates with cystic fibrosis, intestinal atresia, and intestinal volvulus.³

MD perforation can be occurred due to either diverticulitis or heterotopic mucosa within the diverticulum. This has been proven in the last 25-year overview of MD perforation, which shows that about 75% of cases have acute inflammation and/or heterotopic mucosa in their specimens. Other than the present patient only in three other patients, pancreatic heterotopic mucosa was identified, but it may occur spontaneously. In our report, inflamed MD with heterotopic gastric mucosa was found.

Other predisposing factors for MD perforation

are: corticosteroid therapy in antenatal and post-natal period, maternal use of corticosteroids or cocaine, perinatal asphyxia or hypoxia, exchange transfusion, trauma due to feeding by nasogastric tube, congenital absence of muscle in gastrointestinal wall, and decreased intrauterine blood flow.¹⁴ None of these factors were detected in our patient.

There are only two mortality reports from perforated MD. The first one happened in 1927 when a 4-day-old neonate with abdominal distention and shock died and during autopsy evaluation perforated MD was diagnosed.¹⁰ The second case was a neonate with multiple congenital anomalies (esophageal atresia, tracheoesophageal fistula, and imperforate anus who died due to cardiorespiratory failure).¹¹

Perforated MD in neonates can mimic several diseases such as NEC, perforated appendicitis, and solitary ileal perforation. Treatment is different, but confirming a preoperative diagnosis of MD in cases with signs of perforation is not necessary because prompt surgical intervention is mandatory if an intra-abdominal pathology is suspected. If diagnosis and management is done at proper time, good prognosis with about 100% survival will be expected for neonates with isolated perforated MD.

CONFLICT OF INTEREST

The authors declare no conflict of interest related to this work.

REFERENCES

1. Mackey WC, Dineen P. A fifty year experience with Meckel's diverticulum. *Surg Gynecol Obstet* 1983,**156**:56-64.
2. Shalaby RY, Soliman SM, Fawy M, Samaha A. Laparoscopic management of Meckel's diverticulum in children. *J Pediatr Surg* 2005,**40**:562-7.
3. Aguayo P, Fraser JD, Peter SDS, Ostlie DJ. Perforated Meckel's diverticulum in a micropremature infant and review of the literature. *Pediatr Surg Int* 2009,**25**:539-41. doi:10.1007/s00383-009-2378-y
4. Chang YT, Lin JY, Huang YS. Spontaneous perforation of Meckel's diverticulum without peritonitis in a newborn: report of a case. *Surg Today* 2006,**36**:1114-7. doi:10.1007/s00595-006-3317-3
5. Sy ED, Shan YS, Yang YR, Tsai HM, Lin CH. Hirschsprung's disease, a rare precipitating factor in neonatal perforated Meckel's diverticulum. *J Pediatr Surg* 2006,**41**:1319-21. doi: 10.1016/j.jpedsurg.2006.03.041
6. Zahraa J, Abu-Ekteish F, Al Bassam AR, Nosir AA. Perforated Meckel's diverticulum in a neonate mimicking necrotizing enterocolitis. *Pediatr Emerg Care* 2003,**19**:418-9.
7. Sy ED, Shan YS, Tsai HM, Lin CH. Meckel's diverticulum associated with ileal volvulus in a neonate. *Pediatr Surg Int* 2002,**18**:529-31. doi:10.1007/s00383-002-0784-5
8. Gandy J, Byrne P, Lees G. Neonatal Meckel's diverticular inflammation with perforation. *J Pediatr Surg* 1997,**32**:750-1. doi :10.1016/S0022-3468(97)90024-5
9. Yahchouchy EK, Marano AF, Etienne J-CF, Fingerhut AL. Meckel's diverticulum. *J Am Coll Surg* 2001,**192**:658-62.
10. Hunter WC. Perforated Gangrenous Meckel's Diverticulum in a New-Born Infant: Report of a Case. *Am J Dis Child* 1928,**35**:438-42. doi:10.1001/archpedi.1928.01920210083009
11. Ford EG, Woolley MM. Tracheoesophageal fistula associated with perforated Meckel's diverticulum. *J Pediatr Surg* 1992,**27**:1223-4. doi:10.1016/0022-3468(92)90793-7
12. Yeh JT, Lai HS, Duh YC. Perforated Meckel's diverticulum in a neonate. *J Formos Med Assoc* 1996,**95**:644-5.
13. Bertozzi M, Melissa B, Radicioni M, Magrini E, Ap-pignani A. Symptomatic Meckel's diverticulum in newborn: two interesting additional cases and review of literature. *Pediatr Emerg Care* 2013,**29**:1002-5. doi: 10.1097/PEC.0b013e3182a315e5
14. Kumar P, Ojha P, Singh UK. Spontaneous perforation of Meckel's diverticulum in a neonate. *Indian Pediatr* 1998,**35**:906-8.
15. Oyachi N, Takano K, Hasuda N, Arai H, Koshizuka K, Matsumoto M. Perforation of Meckel's diverticulum manifesting as aseptic peritonitis in a neonate: report of a case. *Surg Today* 2007,**37**:881-3. doi:10.1007/s00595-007-3519-3