

POSTER PRESENTATION

Open Access

Defining late onset occult asymptomatic cardiotoxicity in childhood cancer survivors exposed to anthracycline therapy: a cardiac magnetic resonance imaging study

Olga H Toro-Salazar^{1,8*}, Kan N Hor², Michael O'Loughlin³, Georgine Burke⁴, Jeff A Stainsby⁶, Eileen Gillan^{7,8}, Bruce T Liang⁵, Michael Taylor²

From 16th Annual SCMR Scientific Sessions
San Francisco, CA, USA. 31 January - 3 February 2013

Background

There are over 270,000 childhood cancer survivors in the US. Of these survivors, more than 50% have been treated with anthracyclines and are at risk of developing progressive cardiotoxicity. Novel cardiac magnetic resonance imaging (CMRI) techniques are now able to reliably detect diffuse myocardial fibrosis and changes in regional myocardial function. We hypothesized that these novel CMRI techniques will identify occult asymptomatic cardiotoxicity in a cohort of childhood cancer survivors with normal global systolic function.

Methods

Twenty seven long-term childhood cancer survivors between 11.8-28.8 years with a cumulative dose $>240\text{mg}/\text{m}^2$ (mean 363 ± 89) and normal systolic function ($\text{SF}>29\%$) were studied 2.4-24 years after exposure to anthracycline therapy. Patients underwent CMRI techniques to characterize changes in T1 relaxation time, left ventricular myocardial peak circumferential and longitudinal strain parameters and were analyzed using the 17-segment model. Extracellular volume (ECV) was measured in 13 subjects all of whom were late gadolinium enhancement (LGE) negative. We performed standard CMRI assessment and quantification of myocardial mass, end-systolic and end-diastolic volumes, ejection fraction, and end systolic fiber stress.

Results

Twenty seven of 60 planned subjects have been imaged. End systolic fiber stress was significantly increased with higher cumulative anthracycline dose ($R^2=0.18$, $p<0.03$) and younger age at diagnosis ($R^2=0.20$, $p<0.02$). Lower average circumferential strain magnitude (ϵ_{cc}) and regional changes in peak circumferential strain were seen in multiple segments despite normal values of global systolic function by echocardiography and CMRI (Figure 1). T1 maps are depicted in Figure 1. The mean T1 values of the myocardium were not significantly different between patients and controls at 4 min ($375\pm 67\text{ms}$ vs. 389 ± 36 , $p<0.07$) and 10 min (433 ± 52 ms vs. 435 ± 36 , $p<0.39$), but were significantly lower at 20 minutes ($455\pm 50\text{ms}$ vs. 487 ± 44 , $p<0.003$) (Figure 2). Low myocardial T1 at 20 minutes was significantly associated with increases in end systolic fiber stress ($R^2=0.7$, $p<0.002$). Higher mean ECV was observed in patients with cumulative dose $\geq 400\text{mg}/\text{m}^2$ (0.27 vs. 0.21 , $p<0.05$).

Conclusions

In this study we demonstrate that changes in T1 mapping-derived relaxation time and left ventricular myocardial peak circumference strain are present in asymptomatic post-chemotherapy childhood patients who have normal standard CMRI parameters. Circumferential strain analysis and measurement of the T1 myocardial relaxation time by CMRI may accurately identify occult cardiovascular dysfunction in patients exposed to high dose anthracyclines. Thus, this may aid in the evaluation of therapies aimed at reducing adverse cardiac remodeling and preventing heart failure in childhood cancer survivors exposed to anthracyclines.

¹Cardiology, Connecticut Children's Medical Center, Hartford, CT, USA
Full list of author information is available at the end of the article



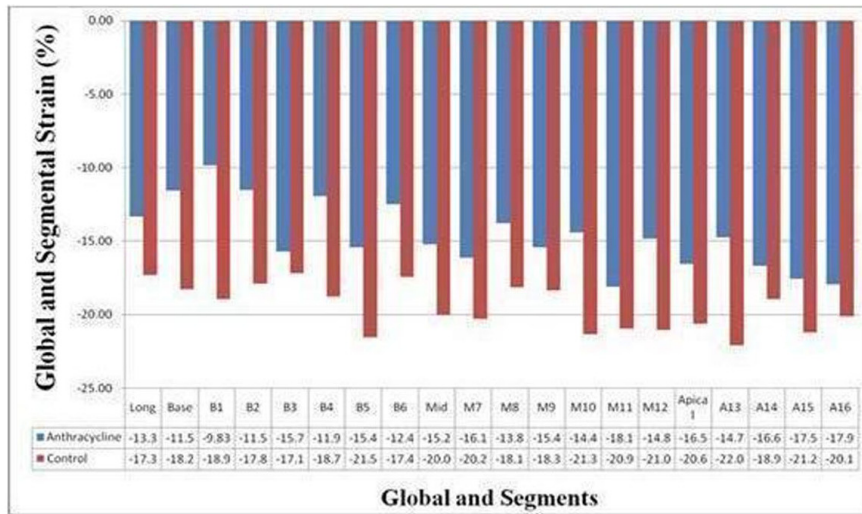

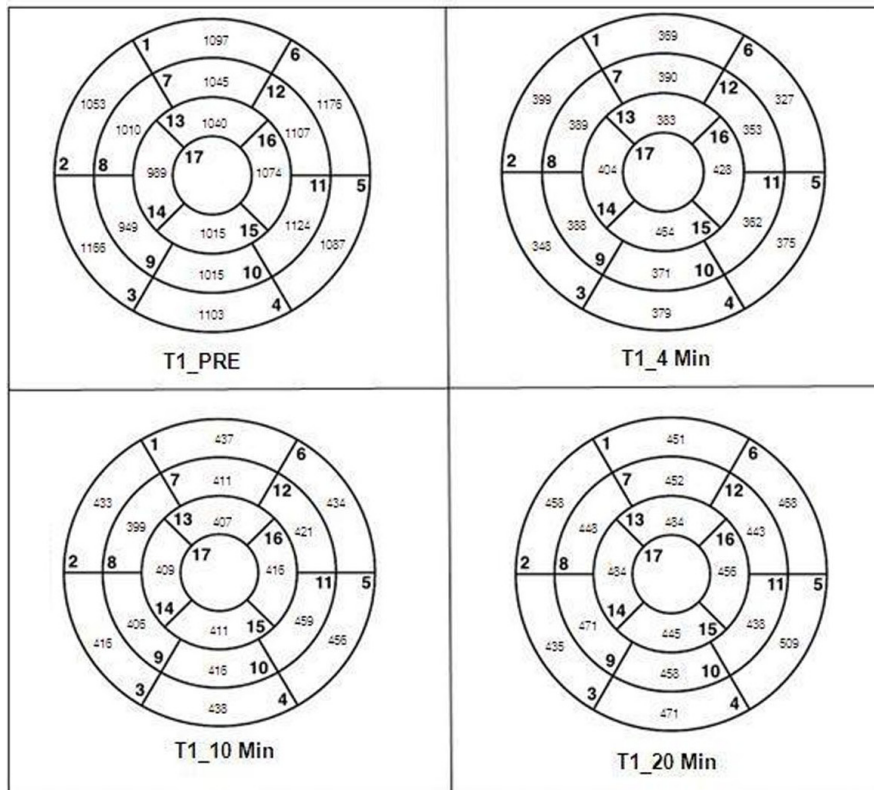

Legend: (1) basal anterior (2) basal anteroseptal (3) basal inferoseptal (4) basal inferior (5) basal inferolateral (6) basal anterolateral (7) mid anterior (8) mid anteroseptal (9) mid inferoseptal (10) mid inferior (11) mid inferolateral (12) mid anterolateral (13) apical anterior (14) apical septal (15) apical inferior (16) apical lateral (17) apex

Figure 1

CMRI Parameters	Mean ± SD	Z score	CMRI Parameters	Mean ± SD	Z score
LVEF (%)	53.7±11.5	-1.80±0.83	LV mass (gm)	116±31	0.07±1.04
LVEDV (mL)	150±38	0.17±0.09	LV mass/volume(g/mL)	0.8±0.23	0.26±1.36
LV ESV (mL/m ²)	67±19.7		End Systolic Fiber Stress (g/cm ²)	126±32	5.1±1.83
SV	83±19		ECV	0.23±0.05	
T1 -- 4 min (ms)	375±67 ¹		T1 --10 min (ms)	432.5±51 ²	
T1-- 20 min (ms)	455±50 ³				

¹(nl=389 ±36, p<0.07); ²(nl=435 ± 36, p<0.4); ³(nl=487 ± 44, p<0.003)

Figure 2 CMRI parameters

Funding

St. Baldrick's Foundation Supportive Care Research Grant

Author details

¹Cardiology, Connecticut Children's Medical Center, Hartford, CT, USA. ²Cardiology, Cincinnati Children's Hospital Medical Center, Cincinnati, OH, USA. ³Radiology, Hartford Hospital, Hartford, CT, USA. ⁴Research, Connecticut Children's Medical Center, Hartford, CT, USA. ⁵Cardiology, University of Connecticut Health Center, Farmington, CT, USA. ⁶Cardiac & Interventional Applications, GE Healthcare, Toronto, ON, Canada. ⁷Hematology/Oncology, Connecticut Children's Medical Center, Hartford, CT, USA. ⁸Pediatric, University of Connecticut, Farmington, CT, USA.

Published: 30 January 2013

doi:10.1186/1532-429X-15-S1-P163

Cite this article as: Toro-Salazar *et al.*: Defining late onset occult asymptomatic cardiotoxicity in childhood cancer survivors exposed to anthracycline therapy: a cardiac magnetic resonance imaging study. *Journal of Cardiovascular Magnetic Resonance* 2013 **15**(Suppl 1):P163.

Submit your next manuscript to BioMed Central and take full advantage of:

- Convenient online submission
- Thorough peer review
- No space constraints or color figure charges
- Immediate publication on acceptance
- Inclusion in PubMed, CAS, Scopus and Google Scholar
- Research which is freely available for redistribution

Submit your manuscript at
www.biomedcentral.com/submit

