

Images in medicine

A girl with a torticollis without trauma: Grisel's syndrome

Ozgur Sogut^{1, &}, Kenan Ahmet Turkdogan¹

¹Bezmialem Vakif University, Faculty of Medicine, Department of Emergency Medicine, Istanbul, Turkey

Corresponding author: Ozgur Sogut, Bezmialem Vakif University, Faculty of Medicine, Department of Emergency Medicine, Istanbul, Turkey

Key words: Grisel's syndrome, atlanto-axial subluxation, painful neck

Received: 30/11/2014 - Accepted: 09/12/2014 - Published: 11/12/2014

Pan African Medical Journal. 2014; 19:371 doi:10.11604/pamj.2014.19.371.5846

This article is available online at: http://www.panafrican-med-journal.com/content/article/19/371/full/

© Ozgur Sogut et al. The Pan African Medical Journal - ISSN 1937-8688. This is an Open Access article distributed under the terms of the Creative Commons Attribution License (http://creativecommons.org/licenses/by/2.0), which permits unrestricted use, distribution, and reproduction in any medium, provided the original work is properly cited.

Image in medicine

A 7 year-old girl patient was referred from pediatric emergency department (ED) to our emergency department due to cervical pain and neck stiffness. On her physical examination, torticollis was found in the neck. There was no history of trauma. Physical examination showed no focal neurological deficits. On further anamnestic evaluation the patient's parents revealed that she had presented to paediatric ED due to throat and neck pain and put on antibiotics therapy for 5 days. A computed tomography (CT) scan of the patient's neck was performed. A cervical lymphadenopathy associated with atlanto-axial subluxation shadow. The atlas was rotated on one articular process with 3-5 mm anterior displacement, compatible with Type II subluxation. Non-traumatic or inflammatory atlanto-axial subluxation is known as Grisel's syndrome. The subluxation was stabilized with external stabilization (rigid cervical collar). Skeletal muscle relaxants, antibiotics and nonsteroidal antiinflammatory medications with bed rest were given for further treatment. Early diagnosis of Grisel's syndrome is of crucial importance due to the neurological deficits suc as recurrence or permanent neck deformity. CT, magnetic resonance imaging (MRI) or other imaging tests are required to demonstrate fractures and displaced bone fragments (ie., atlanto-axial subluxation). The primary treatment of early detected Grisel's syndrome is conservative including antibiotic therapy, bed rest, muscle relaxants, external fixation and anti-inflammatory therapy.

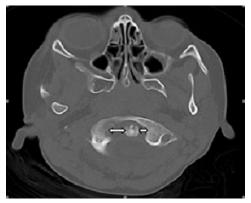

Figure 1: the atlas was rotated on one articular process with 3-5 mm anterior displacement, compatible with type II subluxation in patient's computed tomography

