openheart Greater aortic inflammation and calcification in abdominal aortic aneurysmal disease than atherosclerosis: a prospective matched cohort study

Nikhil V Joshi ^(b), ¹ Maysoon Elkhawad,² Rachael O Forsythe,¹ Olivia M B McBride,¹ Nikil K Rajani,² Jason M Tarkin,² Mohammed M Chowdhury,³ Emma Donoghue,¹ Jennifer M J Robson,¹ Jonathan R Boyle,³ Tim D Fryer,⁴ Yuan Huang,² Zhongzhao Teng,² Marc R Dweck,¹ Ahmed A Tawakol,⁵ Jonathan H Gillard,⁴ Patrick A Coughlin,³ Ian B Wilkinson,⁶ David E Newby,¹ James H F Rudd²

ABSTRACT

To cite: Joshi NV, Elkhawad M, Forsythe RO, *et al.* Greater aortic inflammation and calcification in abdominal aortic aneurysmal disease than atherosclerosis: a prospective matched cohort study. *Open Heart* 2020;**7**:e001141. doi:10.1136/ openhrt-2019-001141

NVJ and ME contributed equally.

Received 22 July 2019 Revised 6 January 2020 Accepted 21 January 2020

Check for updates

© Author(s) (or their employer(s)) 2020. Re-use permitted under CC BY. Published by BMJ.

¹Centre for Cardiovascular Science, University of Edinburgh, Edinburgh, UK ²Division of Cardiovascular Medicine, University of Cambridge, Cambridge, UK ³Department of Vascular Surgery, University of Cambridge, Cambridge, United Kingdom ⁴Wolfson Brain Imaging Centre, University of Cambridge, Cambridge, United Kingdom ⁵Harvard University, Cambridge, Massachusetts, USA ⁶Department of Medicine, University of Cambridge, Cambridge, United Kingdom

Correspondence to

Dr James H F Rudd; jhfr2@cam. ac.uk **Objective** Using combined positron emission tomography and CT (PET-CT), we measured aortic inflammation and calcification in patients with abdominal aortic aneurysms (AAA), and compared them with matched controls with atherosclerosis.

Methods We prospectively recruited 63 patients (mean age 76.1±6.8 years) with asymptomatic aneurysm disease (mean size 4.33±0.73 cm) and 19 age-and-sexmatched patients with confirmed atherosclerosis but no aneurysm. Inflammation and calcification were assessed using combined 18F-FDG PET-CT and quantified using tissue-to-background ratios (TBRs) and Agatston scores. **Results** In patients with AAA, 18F-FDG uptake was higher within the aneurysm than in other regions of the aorta (mean TBR_{max}2.23±0.46 vs 2.12±0.46, p=0.02). Compared with atherosclerotic control subjects, both aneurysmal and non-aneurysmal aortae showed higher 18F-FDG accumulation (total aorta mean TBR_{max}2.16±0.51 vs 1.70±0.22, p=0.001; AAA mean TBR____2.23±0.45 vs 1.68±0.21, p<0.0001). Aneurysms containing intraluminal thrombus demonstrated lower 18F-FDG uptake within their walls than those without (mean TBR_{max}2.14±0.43 vs 2.43±0.45, p=0.018), with thrombus itself showing low tracer uptake (mean TBR_{max} thrombus 1.30±0.48 vs aneurysm wall 2.23±0.46, p<0.0001). Calcification in the aneurysmal segment was higher than both non-aneurysmal segments in patients with aneurysm (Agatston 4918 (2901-8008) vs 1017 (139-2226), p<0.0001) and equivalent regions in control patients (442 (304-920) vs 166 (80-374) Agatston units per cm, p=0.0042).

Conclusions The entire aorta is more inflamed in patients with aneurysm than in those with atherosclerosis, perhaps suggesting a generalised inflammatory aortopathy in patients with aneurysm. Calcification was prominent within the aneurysmal sac, with the remainder of the aorta being relatively spared. The presence of intraluminal thrombus, itself metabolically relatively inert, was associated with lower levels of inflammation in the adjacent aneurysmal wall.

Key questions

What is already known about this subject?

Although the biology of aortic aneurysm and atherosclerosis remains incompletely understood, both diseases share common risk factors and pathological features. Inflammation and calcification of the aneurysm wall play a key role in initiation, progression and destabilisation in abdominal aortic aneurysm (AAA). Retrospective studies have been undertaken to assess inflammation and calcification in aneurysm subjects; however, prospective studies using state-of-the-art imaging protocols, and comparison with matched atherosclerotic controls is lacking.

What does this study add?

This is the first study to measure both inflammation and calcification in patients with aneurysm and to compare it with age-and sex matched controls with atherosclerosis. The study adds several important mechanistic insights into the pathobiology of AAA. We observed that both aortic inflammation and calcification are greater in patients with aortic aneurysm than those with atherosclerosis alone, that aortic inflammation typically extends beyond the aneurysmal sac to involve the entirety of the aorta and that greater thrombus burden is associated with less inflammation.

How might this impact on clinical practice?

► We have demonstrated heightened inflammation extending beyond the aneurysmal segment in those with small to medium sized aneurysms. Prospective studies are now needed to evaluate the (1) the prognostic value of measuring aortic inflammation and calcification to improve clinical decision-making in patients with asymptomatic AAA and (2) whether anti-inflammatory agents may reduce aneurysm formation and expansion.

BMJ

British Caroliovascular Society 1

Open Heart

INTRODUCTION

Abdominal aortic aneurysm (AAA) is a matrixdegenerative vascular disorder resulting in aortic dilatation (diameter >3 cm), with a prevalence of around 5% in adults aged 65–74 years. Patients tend to be asymptomatic until rupture, which is often fatal.¹

National ultrasound screening programmes for highrisk patients have significantly reduced deaths from rupture by identifying asymptomatic subjects with large aneurysms for elective surgical or endovascular repair. Once under surveillance, aneurysm diameter is monitored by serial ultrasound, the frequency of which is determined by baseline aneurysm size.² Repair is recommended when the diameter exceeds 5.5 cm or where expansion is rapid. Importantly, smaller aneurysms (3.0– 5.5 cm) still account for a fifth of all ruptures, and some aneurysms can greatly exceed 5.5 cm without rupture, suggesting aneurysm size is not the only determinant of rupture.^{2 3} To improve risk stratification in patients with AAA, a better understanding of the pathobiology of the disease is needed.²

Imaging techniques can measure arterial inflammation and calcification in atherosclerosis and have potential for use in aneurysm disease.^{4–7} 18-Fluorine-labelled 2-deoxy-2-fluoro-D-glucose (18F-FDG) positron emission tomography–CT (PET-CT) is commonly used for risk stratification in cancer. This technique has been adapted to measure vascular metabolic activity and provides a reproducible, non-invasive measure of arterial inflammation, reflecting glucose uptake by macrophages and other plaque cells.⁸⁹

Histologically, aneurysms are associated with inflammatory infiltration, smooth muscle cell apoptosis and matrix degradation.¹⁰ These changes lead to weakening of the aortic wall, allowing expansion and rupture to occur. Although aneurysms are most common in the abdominal aorta, it has been suggested that the entire arterial system is abnormal in susceptible subjects, with dilatation of the carotid arteries being frequent in these patients.¹¹Indeed, the incidence of popliteal aneurysms in patients with AAA is in the range of 10%–20%.¹²

Atherosclerosis and aneurysm disease frequently co-exist and share some underlying risk factors and pathologies, including calcification and inflammation, but the magnitude and regional distribution of these is not known. In addition, it is not clear what role thrombus plays, when present, within an aneurysm. Conflicting reports suggest both protective and deleterious effects.¹³¹⁴

It has been suggested that both inflammation and calcification of the aneurysm wall are risk factors for aneurysm expansion and destabilisation.^{4 15} Although some retrospective series have been published, what have been lacking are simultaneous, non-invasive measurements of inflammation and calcification in aneurysm subjects, using state-of-the-art imaging protocols, and comparison with matched atherosclerotic controls without aneurysms. To investigate these unanswered questions, this study aimed to determine the extent of inflammation and calcification in AAA and atherosclerosis using noninvasive imaging markers. We hypothesised that both aortic inflammation and calcification would be greater in aneurysm subjects than in matched controls with atherosclerosis, given that atherosclerosis is a disease largely confined to the intima, whereas AAA is a transmural disease. We also hypothesised that inflammation in aneurysms would not be restricted to the dilated region of aorta, but would instead demonstrate a global pattern throughout the entire aorta, and that thrombus would be associated with low levels of aneurysm inflammation.

METHODS

Subjects

Patients were recruited from Addenbrooke's Hospital, Cambridge and the Royal Infirmary of Edinburgh into two cohorts: (1) patients with asymptomatic AAA, and (2) age-and-sex-matched control patients with atherosclerosis but no aortic aneurysm disease (aneurysm was excluded using the non-contrast CT-derived aortic diameter). All control subjects were recruited in Cambridge, with patients with aneurysm recruited at both sites. The inclusion criteria for the study cohort were age >50 years and presence of an aneurysm between 3.0 and 5.5 cm on ultrasound. The inclusion criteria for the control cohort were clinically stable (>6 months) cardiovascular disease (defined as previous myocardial infarction, stroke or peripheral vascular disease). Exclusion criteria for both cohorts were type 1 or type 2 diabetes with a fasting glucose of >11 mmol/L, renal impairment (serum creatinine >250 µmol/L), contrast allergy or inability to provide informed consent.

PET and CT imaging

All patients underwent 18F-FDG PET-CT imaging of the entire aorta. In addition, patients in the aneurysm group underwent contrast-enhanced CT imaging of the aorta. We used validated, reproducible imaging protocols.^{7 16–18}

Patient preparation

Patients fasted for 6 hours prior to PET imaging.

Image acquisition and reconstruction

In Cambridge, a GE Discovery 690 PET-CT scanner was used. In Edinburgh, an equivalent Siemens machine was used (Biograph mCT, Siemens Medical Systems, Erlangen, Germany). A target dose of 240 MBq 18F-FDG was injected intravenously, after which patients rested in a quiet environment for 90 min before being transferred to the scanner. A non-contrast-enhanced attenuation correction CT scan (40 mAs per rotation (Care-Dose), 100 kV) was then performed followed by PET scan covering three bed positions from the arch of aorta to the aortic bifurcation over 30 min (10 min per bed position). Tracer circulation times were based on previous studies using 18F-FDG in atherosclerosis⁷¹⁶⁻¹⁸ and aimed

to produce optimal contrast between the aortic wall and the blood pool. In aneurysm subjects, with the patient in the same position, a CT aortogram from the diaphragm to the aortic bifurcation was performed using 75–100 mL of iodinated contrast (400 mgI/mL; Iomeron, Bracco, Milan, Italy), followed by 50 mL of 0.9% saline flush. The PET data were reconstructed using standard time of flight reconstruction algorithms. Corrections were applied for attenuation, dead time, scatter and random coincidences.

Image analysis

PET-CT

Anonymised PET-CT datasets were analysed using an OsiriX workstation (64 bit; OsiriX Imaging Software, Geneva, Switzerland).^{7 16–18} PET images were fused with corresponding CT datasets, and regions of interest (ROIs) drawn on serial axial slices. Within these regions, mean and maximum tracer activities were measured using standard uptake values (SUV; the decay corrected tissue concentration of the tracer divided by the injected dose per body weight) and corrected for blood pool activity in the superior vena cava to provide tissue-to-background ratios (TBRs).^{7 16–18} The average of the maximum TBR values within each slice was expressed as the mean TBR_{max}.

The aorta was divided into five segments for comparison: ascending aorta, descending thoracic aorta, abdominal non-aneurysmal aorta, aneurysm shoulder and aneurysm sac. The ascending aorta was defined as the segment of the aorta from the lower level of the right pulmonary artery up to the last slice where the aorta maintained its circular cross-sectional appearance. The descending thoracic aorta was defined as the region extending down from the circular slice below the arch of aorta to the slice where the diaphragm was first visible. The non-aneurysmal abdominal aorta was defined as the region between the descending aorta and the start of the aneurysm. The aortic aneurysm was defined as the region of abdominal aorta with all slices having a diameter of at least 3 cm. The aneurysm shoulder was defined as that segment of aorta bordering the first slice of aneurysmal aorta (two slices above and below the first 3 cm diameter slice). The aneurysm sac comprised the region between the aneurysm shoulder and the inferior aspect of the aneurysm.

Thrombus within the aneurysm was identified on the contrast CT aortogram using previously published Hounsfield unit definitions¹⁹ and sequential ROIs were drawn, avoiding overspill both from the lumen and aneurysm wall.

CT calcium scoring

Calcium scoring was performed using a CT workstation (Vital Images, Minnetonka, Minnesota, USA). Total Agatston scores were recorded for the entire aorta, using a threshold of 130 Hounsfield units for calcium on the non-contrast attenuation CT scan.²⁰ In addition, arterial calcium scores, corrected for length of artery evaluated (in Agatston units per centimetre), were generated to allow comparison of aneurysmal segments in the aneurysm group and equivalent length segments of nonaneurysmal aortae in control subjects.

Reproducibility studies

PET-CT data from 10 patients were selected at random to test the reproducibility of the 18F-FDG PET analyses. Two readers analysed the scans independently to provide a measure of the interobserver agreement for 18F-FDG uptake.

Statistical analysis

Statistical analysis was performed using GraphPad Prism V.6 (GraphPad Software, USA) or SPSS V.19.0 where appropriate. Continuous data were checked for normality using the D'Agostino-Pearson omnibus test. Parametric variables are expressed as means \pm SD and compared using Student's t-tests or repeat measure one-way analysis of variance with Tukey's multiple comparison test when appropriate. Non-parametric data are presented as medians and IQRs and compared with the Mann-Whitney test, Wilcoxon matched-pairs signed rank or Friedman test as appropriate. Interobserver reproducibility was estimated using the Bland-Altman method and presented as mean bias ± 2 SD, and intraclass correlation coefficients (ICC) with 95% CI. A two-sided p<0.05 was taken as statistically significant.

RESULTS

Sixty-three patients with AAA and 19 age-and-sexmatched subjects with atherosclerosis and no aneurysm were recruited. In one patient, PET-CT acquisition was not completed according to protocol—that subject was therefore excluded from analysis as the imaging data were incomplete.

The aneurysm and atherosclerosis groups were wellmatched for age, sex and other cardiovascular risk factors (table 1). The mean aneurysm diameter was 4.33±0.73 cm.

Inflammation results

Inflammation in aneurysm and atherosclerosis groups

Compared with age-and-sex-matched patients with atherosclerosis, patients with aneurysms had higher 18F-FDG uptake across their entire aorta (mean TBR_{max} 2.16±0.51 vs 1.70±0.22, p=0.001). Greater inflammation was also noted in all individual aortic regions of aneurysm subjects compared with atherosclerotic controls (table 2).

Regionality of inflammation within aneurysm subjects

Among the aneurysm group, 18F-FDG accumulation was greater within the aneurysm itself than in the non-aneurysmal segments of the aorta (mean TBR_{max} 2.23±0.46 vs 2.12±0.46, p=0.024, figures 1 and 2 and table 3). Exploring further, 18F-FDG uptake was consistently higher in both the sac and the shoulder regions of

Table 1Baseline characteristics of all aneurysm and control subjects				
	Aneurysm group (n=63)	Controls (n=19)		
Demographics				
Male/female	56/7	17/2		
Age, years	76.1±6.8	69.4±5.8		
Aneurysm diameter, cm	4.33±0.73	-		
Risk factors				
Current or ex-smoker	47 (75%)	14 (74%)		
Hypertension	26 (42%)	7 (37%)		
Type two diabetes mellitus	5 (8%)	1 (5%)		
Prior MI	14 (22%)	11 (58%)		
Prior stroke	8 (13%)	4 (21%)		
Prior PVD	9 (14%)	4 (21%)		
Medications				
Aspirin	48 (76%)	16 (84%)		
Statin	53 (84%)	19 (100%)		
Beta-blocker	21 (33%)	10 (53%)		
ACEI or ARB	30 (48%)	13 (68%)		

ACEI, ACE inhibitor; ARB, angiotensin-receptor blocker; MI, myocardial infarction; PVD, peripheral vascular disease.

the aneurysm than in any non-aneurysmal segment of the aorta (p=0.0004, table 4).

Association between inflammation and AAA size

There was no overall correlation between aneurysm size and 18F-FDG uptake within its wall (r=0.12, p=0.36).

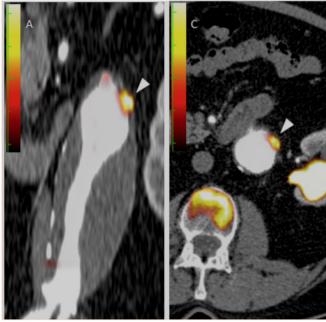

Figure 1 Coronal and transaxial fused positron emission tomography and contrast CT images demonstrating focal 18F-FDG uptake within the aneurysmal wall (white arrowheads). Note also the calcified lateral aspect of the aneurysm.

However, when divided into two groups by average aneurysm diameter (4.33 cm), there was a non-significant trend toward more 18F-FDG uptake in smaller compared with larger aneurysms (mean TBR $_{\rm max}$ 2.36±0.45 vs 2.14±0.45, n=32vs n=30, p=0.065).

Table 2 Comparison of inflammation and calcification in the aneurysm and matched control groups					
	Aneurysm subgroup (n=19)	Matched controls (n=19)	P value		
Ascending aorta					
Mean TBR _{max}	2.14±0.53	1.84 ± 0.27	0.038		
Agatston score (median (IQR))	18 (0–295)	0 (0–42)	0.246		
Agatston score/cm	6 (0–62)	0 (0–9)	0.218		
Descending aorta					
Mean TBR _{max}	2.15±0.58	1.70±0.24	0.005		
Agatston score (median (IQR))	267 (0–1230)	320 (170–842)	0.435		
Agatston score/cm	25 (0–72)	23 (16–67)	0.617		
Abdominal aorta (incl. aneurysm)					
Mean TBR _{max}	2.23±0.45	1.68±0.21	< 0.0001		
Agatston score (median (IQR))	4483 (3105–9430)	2879 (941–7270)	0.112		
Agatston score/cm of abdominal aorta	245 (148–408)	166 (80–374)	0.307		
Agatston score/cm in aneurysm and control equivalent	442 (304–920)	166 (80–374)	0.004		
Entire aorta					
Mean TBR _{max}	2.16±0.51	1.70±0.22	0.001		
Agatston score (median (IQR))	5136 (3297–9360)	3735 (1425–8261)	0.180		
Agatston score/cm	144 (87–266)	109 (49–219)	0.230		

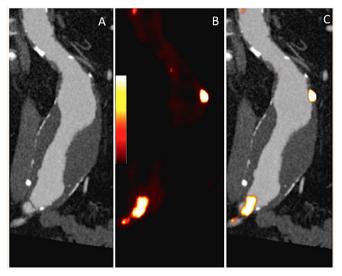

Figure 2 Coronal contrast CT, 18F-FDG positron emission tomography (PET) and fused images from a subject with a 4.5 cm aneurysm demonstrating focal 18F-FDG uptake within the aneurysmal wall (golden colour on the PET images). Note also the presence of intraluminal thrombus and calcification.

The effect of aneurysm thrombus

Intraluminal thrombus was present in 43 of patients with an eurysm (69%). Subjects with no thrombus had higher 18F-FDG uptake within their an eurysmal walls when compared with those with thrombus (mean TBR_{max} an eurysm 2.43±0.45 vs 2.14±0.43, p=0.018). 18F-FDG uptake within the thrombus itself was consistently lower than in any region of the aortic wall in these subjects (mean TBR_{max} within thrombus 1.30±0.48 vs an eurysm wall 2.23±0.46, p<0.0001).

Reproducibility of 18F-FDG measurements

The interobserver reproducibility of 18F-FDG measurements was excellent across all aortic regions, including the aneurysm. Across the aorta as a whole, the Bland-Altman limits of agreement for mean TBR_{max} were 0.04±0.07. Intraclass correlation coefficients were >0.90, with the shoulder and sac of the aneurysm having the lowest ICC values at 0.91 and 0.96, respectively.

Calcification results

Calcification in aneurysm and control subjects

In the aneurysm group, calcification was greater within the aneurysmal aortic wall than in the non-aneurysmal segments of aorta (4918 (2901–8008) vs 1017 (139–2226) Agatston units, p<0.0001). The extent of calcification was higher in the aneurysm sac than in all other aortic regions (p<0.0001, table 4). Consistent with these findings, aortic aneurysms were more calcified than the corresponding regions of abdominal aorta in atherosclerotic controls (442 Agatston units per cm (304–920) vs 166 (80–374), p=0.0042, table 2). Of note, no differences in calcification were noted between aneurysm subjects and controls in any other aortic region. No significant relationships were observed between aneurysm diameter and extent of calcification (r=0.08, p=0.53). No differences were observed in the extent of wall calcification in those with or without intraluminal aneurysm thrombus (5310 (2748–9165) vs 4903 (2952–7856), p=0.57).

Relationship between inflammation and calcification in AAA and atherosclerosis

There was no correlation between inflammation and calcification within aneurysms (r=-0.153, p=0.235). Similarly, in the control group with atherosclerosis, there was no correlation between aortic inflammation and calcification (total aorta: r=-0.19, p=0.45; abdominal aorta: r=-0.13, p=0.6).

DISCUSSION

PET imaging to measure inflammation within aortic aneurysm was first reported in 2002.⁶ Our study is the first to measure both inflammation and calcification in patients with aneurysm and to compare the results with well-matched controls with atherosclerosis.

We found that patients with asymptomatic aortic aneurysms had excessive inflammation within the aneurysmal segment of the aorta. Intriguingly, compared with matched controls with atherosclerosis, the entire aorta in those with an aneurysm was more highly inflamed. This suggests the presence of a global inflammatory aortopathy rather than a disease simply confined to the abdominal aorta. We also found that intraluminal thrombus, a frequent feature of aneurysms, was metabolically inert, with little 18F-FDG uptake in most of our cases.

Calcification was also greatest in the aneurysmal part of the aorta in the aneurysm group and far more prevalent in patients with aneurysm than matched atherosclerotic subjects. Interestingly, in contrast to the global increase in aortic inflammation demonstrated in patients with aneurysm, calcification was not exhibited more than in controls in non-aneurysmal regions of their aortae. Further, there was also no correlation between the degree of calcification and inflammation in either cohort. This suggests that, while inflammation and calcification are two important biological processes implicated

Table 3 Inflammation and calcification in aortic aneurysm (n=63), comparing aneurysmal and non-aneurysmal aortic regions				
Aneurysmal aorta (n=63) Non-aneurysmal aorta (n=63)			P value	
Mean TBR _{max}	2.23±0.46	2.12±0.46	0.024	
Agatston score (median(IQR))	4918 (2901–8008)	1017 (139–2226)	<0.0001	

Table 4 Inflammation and calcification in aortic aneurysm (n=63), with values for each individual region of the aorta						
	Shoulder	Sac	Ascending	Descending	Abdominal	P value
Mean TBR _{max}	2.26±0.49	2.25±0.46	2.12±0.41	2.15±0.38	2.13±0.38	0.0004
Agatston score (median(IQR))	342 (109–7441)	4436 (2554–7441)	50 (0–674)	549 (118–1606)	1575 (717–3275)	<0.0001

Inflammation (mean TBR_{max}) and calcification (Agatston score) distribution in aneurysm subjects.

in aneurysm disease, they are distinct elements. Perhaps the global inflammation seen throughout the aorta represents an abnormal vasculature prone to aneurysmal dilatation, whereas calcification is more specific to the aneurysmal and biologically active portion of the vessel. Certainly, there is a suggestion that inflammation and calcification occur at different stages of the atherosclerotic disease process.²¹

While there was no significant relationship observed between baseline aneurysm size and 18F-FDG uptake, consistent with a previous report²² smaller aneurysms appeared more 18F-FDG-avid than larger ones. This might be explained by a scenario where intense, early inflammation causes mechanical weakening of the aortic wall, allowing expansion to occur. Inflammation then reduces as the wall becomes more calcified. Indeed, there is good evidence that inflammation plays a crucial role in AAA development, and some have postulated that the anti-inflammatory actions of statins may be beneficial in reducing AAA growth.

What is the relationship between aortic aneurysm and atherosclerosis?

Aortic aneurysms frequently occur in patients with atherosclerosis. The two disease processes share several common risk factors, notably cigarette smoking.²³ The underlying pathologies of the two conditions overlap to an extent, with inflammation and calcification being common to both. Nevertheless, there are important differences. Diabetes seems to protect against aneurysm formation and growth.²³ While aneurysms are characterised by weakening of the media of the aorta by chronic inflammation and degradation of the extracellular matrix,²⁴ in atherosclerosis the main insult, at least initially, is to the intima of the artery. In atherosclerosis, a fibrous cap is typical over the necrotic core of the lesion, whereas in aneurysm, there is very often a large adherent thrombus, variously described as protective against expansion in some studies²⁵ and encouraging destabilisation in others.^{26 27} The role of calcification is also debated in both conditions.¹⁵ In atherosclerosis, macrocalcification is thought to be a healing response conferring plaque stability, but microcalcification appears to be associated with a risk of plaque rupture.²⁸

Although calcification within aneurysms was a common feature, its role is less well understood than in atherosclerosis. It is unclear whether aneurysm-associated macrocalcification is a high-risk feature, suggestive of active, intense, necrotic inflammation, or whether it represents a burned-out pacified process following previous inflammation. Data from the prospective SoFIA3 study highlighted the ability of 18F-fluoride PET to detect active aneurysmal microcalcification, with aneurysms with higher 18F-fluoride uptake having 2.5 times more rapid aneurysm expansion, and being nearly three times more likely to experience AAA repair or rupture, compared with patients with less aneurysmal microcalcification.²⁹ Whether the same holds true for macrocalcification remains unknown. Furthermore, the processes that govern calcification within the aneurysmal and the nonaneurysmal segments of aorta within aneurysm patients may well be distinct.

In terms of whether 18F-FDG uptake predicts future aneurysm behaviour, published work presents a mixed picture. There is evidence to suggest that 18F-FDG can discriminate between asymptomatic and symptomatic aneurysms, but its potential as a marker of aneurysm expansion and rupture has yet to be established.^{22 30–32} There do appear to be positive correlations between the extent of 18F-FDG uptake and the degree of mechanical wall stress within an aneurysm.³³ Considerably more work is needed to determine whether data derived from advanced imaging, such as the extent of inflammation and calcification, can improve clinical decision-making and our understanding of this common condition.

CONCLUSION

Our study adds several important mechanistic insights into the pathobiology of AAAs. We observed that both aortic inflammation and calcification are greater in patients with aortic aneurysm than those with atherosclerosis alone, that aortic inflammation typically extends beyond the aneurysmal sac to involve the entirety of the aorta and that greater thrombus burden is associated with less aneurysm inflammation. Future studies are needed to evaluate the prognostic value of measuring aortic inflammation and calcification to improve clinical decision-making in patients with asymptomatic AAA.

Twitter Nikhil V Joshi @nvjoshi00 and James H F Rudd @jhfrudd

Contributors All authors contributed to the study.

Funding Funding was provided by the British Heart Foundation, The Evelyn Trust and the Academy of Medical Sciences. JHFR is supported by the NIHR Cambridge Biomedical Research Centre, HEFCE, the British Heart Foundation, the Wellcome Trust and the EPSRC Cambridge Mathematics In Healthcare Centre.

Competing interests None declared.

Patient consent for publication Not required.

Ethics approval The study was performed in accordance with the protocol approved by the local research ethics committee and the Declaration of Helsinki.

Provenance and peer review Not commissioned; externally peer reviewed.

Data availability statement Study data are available on reasonable request, subject to ethics board approval.

Open access This is an open access article distributed in accordance with the Creative Commons Attribution 4.0 Unported (CC BY 4.0) license, which permits others to copy, redistribute, remix, transform and build upon this work for any purpose, provided the original work is properly cited, a link to the licence is given, and indication of whether changes were made. See: https://creativecommons.org/ licenses/by/4.0/.

Correction notice This paper has been updated since first published to update author name Jonathan R Boyle.

ORCID iD

Nikhil V Joshi http://orcid.org/0000-0003-4592-1025

REFERENCES

- Shimizu K, Mitchell RN, Libby P. Inflammation and cellular immune responses in abdominal aortic aneurysms. *Arterioscler Thromb Vasc Biol* 2006;26:987–94.
- 2 Ashton HA, Buxton MJ, Day NE, *et al*. The multicentre aneurysm screening study (mass) into the effect of abdominal aortic aneurysm screening on mortality in men: a randomised controlled trial. *Lancet* 2002;360:1531–9.
- 3 Filardo G, Powell JT, Martinez MA-M, et al. Surgery for small asymptomatic abdominal aortic aneurysms. *Cochrane Database Syst Rev* 2015:CD001835.
- 4 Courtois A, Nusgens BV, Hustinx R, et al. 18F-Fdg uptake assessed by PET/CT in abdominal aortic aneurysms is associated with cellular and molecular alterations prefacing wall deterioration and rupture. J Nucl Med 2013;54:1740–7.
- 5 Sakalihasan N, Hustinx R, Limet R. Contribution of PET scanning to the evaluation of abdominal aortic aneurysm. *Semin Vasc Surg* 2004;17:144–53.
- Sakalihasan N, Van Damme H, Gomez P, et al. Positron emission tomography (PET) evaluation of abdominal aortic aneurysm (AAA). *Eur J Vasc Endovasc Surg* 2002;23:431–6.
 McBride OMB, Joshi NV, Robson JMJ, et al. Positron emission
- 7 McBride OMB, Joshi NV, Robson JMJ, et al. Positron emission tomography and magnetic resonance imaging of cellular inflammation in patients with abdominal aortic aneurysms. Eur J Vasc Endovasc Surg 2016;51:518–26.
- 8 Rudd JHF, Myers KS, Bansilal S, et al. (18)Fluorodeoxyglucose positron emission tomography imaging of atherosclerotic plaque inflammation is highly reproducible: implications for atherosclerosis therapy trials. J Am Coll Cardiol 2007;50:892–6.
- 9 Rudd JHF, Warburton EA, Fryer TD, et al. Imaging atherosclerotic plaque inflammation with [18F]-fluorodeoxyglucose positron emission tomography. *Circulation* 2002;105:2708–11.
- Nordon IM, Hinchliffe RJ, Loftus IM, et al. Pathophysiology and epidemiology of abdominal aortic aneurysms. Nat Rev Cardiol 2011;8:92–102.
- 11 Makita S, Ohira A, Tachieda R, et al. Dilation and reduced distensibility of carotid artery in patients with abdominal aortic aneurysms. Am Heart J 2000;140:297–302.
- 12 Diwan A, Sarkar R, Stanley JC, et al. Incidence of femoral and popliteal artery aneurysms in patients with abdominal aortic aneurysms. J Vasc Surg 2000;31:863–9.
- 13 Vorp DA, Lee PC, Wang DH, et al. Association of intraluminal thrombus in abdominal aortic aneurysm with local hypoxia and wall weakening. J Vasc Surg 2001;34:291–9.

- 14 Wang DH, Makaroun M, Webster MW, et al. Mechanical properties and microstructure of intraluminal thrombus from abdominal aortic aneurysm. J Biomech Eng 2001;123:536–9.
- 15 Buijs RVC, Willems TP, Tio RA, et al. Calcification as a risk factor for rupture of abdominal aortic aneurysm. Eur J Vasc Endovasc Surg 2013;46:542–8.
- 16 Mäki-Petäjä KM, Elkhawad M, Cheriyan J, *et al*. Anti-Tumor necrosis factor-α therapy reduces aortic inflammation and stiffness in patients with rheumatoid arthritis. *Circulation* 2012;126:2473–80.
- 17 Joshi NV, Toor I, Shah ASV, et al. Systemic atherosclerotic inflammation following acute myocardial infarction: myocardial infarction begets myocardial infarction. J Am Heart Assoc 2015;4:e001956.
- 18 Joshi NV, Vesey AT, Williams MC, et al. 18F-fluoride positron emission tomography for identification of ruptured and high-risk coronary atherosclerotic plaques: a prospective clinical trial. Lancet 2014;383:705–13.
- 19 Golledge J, Wolanski P, Parr A, et al. Measurement and determinants of infrarenal aortic thrombus volume. *Eur Radiol* 2008;18:1987–94.
- 20 Criqui MH, Denenberg JO, McClelland RL, et al. Abdominal aortic calcium, coronary artery calcium, and cardiovascular morbidity and mortality in the multi-ethnic study of atherosclerosis. Arterioscler Thromb Vasc Biol 2014;34:1574–9.
- 21 Aikawa E, Nahrendorf M, Figueiredo J-L, et al. Osteogenesis associates with inflammation in early-stage atherosclerosis evaluated by molecular imaging in vivo. *Circulation* 2007;116:2841–50.
- 22 Kotze CW, Groves AM, Menezes LJ, *et al.* What is the relationship between ¹⁸F-FDG aortic aneurysm uptake on PET/CT and future growth rate? *Eur J Nucl Med Mol Imaging* 2011;38:1493–9.
- 23 Brady AR, Thompson SG, Fowkes FGR, et al. Abdominal aortic aneurysm expansion: risk factors and time intervals for surveillance. *Circulation* 2004;110:16–21.
- 24 Hellenthal FAMVI, Buurman WA, Wodzig WKWH, et al. Biomarkers of AAA progression. Part 1: extracellular matrix degeneration. Nat Rev Cardiol 2009;6:464–74.
- 25 Thubrikar MJ, Robicsek F, Labrosse M, et al. Effect of thrombus on abdominal aortic aneurysm wall dilation and stress. J Cardiovasc Surg 2003;44:67–77.
- 26 Hinnen J-W, Koning OHJ, Visser MJT, et al. Effect of intraluminal thrombus on pressure transmission in the abdominal aortic aneurysm. J Vasc Surg 2005;42:1176–82.
- 27 Fontaine V, Jacob M-P, Houard X, et al. Involvement of the mural thrombus as a site of protease release and activation in human aortic aneurysms. Am J Pathol 2002;161:1701–10.
- 28 New SEP, Goettsch C, Aikawa M, et al. Macrophage-Derived matrix vesicles: an alternative novel mechanism for microcalcification in atherosclerotic plaques. *Circ Res* 2013;113:72–7.
- 29 Forsythe RO, Dweck MR, McBride OMB, *et al.* F-Sodium Fluoride Uptake in Abdominal Aortic Aneurysms: The SoFIA(3) Study. *J Am Coll Cardiol* 2018;71:513–23.
- 30 Reeps C, Essler M, Pelisek J, et al. Increased 18Ffluorodeoxyglucose uptake in abdominal aortic aneurysms in positron emission/computed tomography is associated with inflammation, aortic wall instability, and acute symptoms. J Vasc Surg 2008;48:417–23.
- 31 Truijers M, Kurvers HAJM, Bredie SJH, et al. In vivo imaging of abdominal aortic aneurysms: increased FDG uptake suggests inflammation in the aneurysm wall. J Endovasc Ther 2008;15:462–7.
- 32 Reeps C, Bundschuh RA, Pellisek J, et al. Quantitative assessment of glucose metabolism in the vessel wall of abdominal aortic aneurysms: correlation with histology and role of partial volume correction. Int J Cardiovasc Imaging 2013;29:505–12.
- 33 Xu XY, Borghi A, Nchimi A, et al. High levels of 18F-FDG uptake in aortic aneurysm wall are associated with high wall stress. Eur J Vasc Endovasc Surg 2010;39:295–301.