Translational Medicine @ UniSa

Volume 23 | Issue 4 Article 13

October 2020

A case series of blastic plasmacytoid dendritic cell neoplasia

Valentina Giudice

Hematology and Transplant Center, University Hospital "San Giovanni di Dio e Ruggi d'Aragona", Italy, vgiudice@unisa.it

Follow this and additional works at: https://tmj.unisa.it/journal



Part of the Hematology Commons

Recommended Citation

Giudice, Valentina (2020) "A case series of blastic plasmacytoid dendritic cell neoplasia," Translational Medicine @ UniSa: Vol. 23: Iss. 4, Article 13.

Available at: https://doi.org/10.37825/2239-9747.1012

This Article is brought to you for free and open access by Translational Medicine @ UniSa. It has been accepted for inclusion in Translational Medicine @ UniSa by an authorized editor of Translational Medicine @ UniSa.

A case series of blastic plasmacytoid dendritic cell neoplasia

Serio B¹, Giudice V^{1,2,3}, D'Addona M¹, Guariglia R¹, Gorrese M¹, Bertolini A³, D'Alto F¹, Cuffa B¹, Pellegrino D¹, Langella M¹, Selleri C^{1,3}

¹Hematology and Transplant Center, University Hospital "San Giovanni di Dio e Ruggi D'Aragona", Italy. ²Clinical Pharmacology, University Hospital "San Giovanni di Dio e Ruggi D'Aragona", Italy. ³Department of Medicine, Surgery and Dentistry "Scuola Medica Salernitana", University of Salerno, Italy.

(email vgiudice@unisa.it)

Abstract - Blastic plasmacytoid dendritic cell neoplasm (BPDCN), an extremely rare and aggressive tumor, derives from plasmacytoid dendritic cell precursors and is characterized by CD4 and CD56 positivity accompanied by the expression of isolated myeloid, B- or T-cell lineage markers. Despite the recent introduction of specific targeted therapies, prognosis is still poor with a median overall survival of one year, and allogeneic bone marrow transplantation remains the only curative treatment in eligible patients. In this series, we described two cases of adult BPDCN treated with high dose cytarabine and methotrexate and autologous hematopoietic stem cell transplantation, or fludarabine, cytarabine, and idarubicin achieving the first a complete lasting remission, while the second only a transient improvement in skin lesions.

Keywords: blastic plasmacytoid dendritic cell neoplasm, flow cytometry, chemotherapy, transplant.

I. INTRODUCTION

Blastic plasmacytoid dendritic cell neoplasm (BPDCN), a rare and aggressive hematological disease, has been recognized as a distinct clinical entity in 2016 revision of the World Health Organization (WHO) classification of myeloid neoplasms and acute leukemia [1]. BPDCN mostly affects older males (mean age, 70 years) and is characterized by skin lesions with or without bone marrow (BM) involvement and leukemic cell dissemination in secondary lymphoid organs [1-6]. In addition, 10-20% of patients have a clinical history of other hematological malignancies, such as myelodysplastic syndrome (MDS) or chronic myeloid leukemia [1]. BPDCN cells are of plasmacytoid dendritic cell origins and typically express CD4, CD123 (interleukin-3 a receptor), HLA-DR, cTCL1 (cytoplasmic T-cell leukemia/lymphoma 1) at high levels, CD56, CD304, CD303, CD36, CD38, and CD45RA [7-8]. Chromosomal abnormalities, such as complex karyotype with deletions on chromosomes 5q21 or 5q34, and somatic mutations in genes like CDKN1B/2A, TET2 or TP53 are

also frequently reported [7-11]. To date, there are no guidelines for treatment of advanced BPDCN; however, conventional chemotherapy used for myeloid or lymphoid malignancies are employed with various efficacy [12-13]. Recently, a cytotoxin targeting CD123-expressing cells, tagraxofusp-erzs, has been approved for BPDCN with an overall response rate [ORR] of 90% as frontline therapy or 67% in relapsed/refractory patients [14-15]. However, available studies show that overall survival (OS) is similar between patients receiving conventional chemotherapy and those treated with tagraxofusp-erzs [4]. High dose cytarabine and methotrexate (CVAD) and hematopoietic stem cell transplantation (HSCT) remain the most effective therapies for BPDCN treatment in eligible subjects [4]. With the advances in diagnosis and the appliance of novel targeted regimen, the outcomes for patients with BPDCN may be improved in the future.

In this series, we presented two cases of BPDCN treated at the Hematology and Transplant Center, University Hospital "San Giovanni di Dio e Ruggi d'Aragona" of Salerno after informed consent obtained in accordance with the Declaration of Helsinki [16]. The authors retrospectively reviewed all available medical records.

II. CASE 1 PRESENTATION

Skin biopsy and immunophenotyping were performed in a 48-year-old female presented with progressive erythematous lesions of lower limbs not improving after a two-year treatment with steroids and colchicine, and a medical history of vitiligo and pityriasis versicolor. She received a diagnosis of BPDCN in April 2014, and leukemic cells were positive for CD4, CD2, CD38, CD56, CD123, and Ki67. No extracutaneous or BM involvements were found after PET-CT scanning and marrow biopsy. She started chemotherapy according to the hyper-CVAD scheme: cycle A with cyclophosphamide, doxorubicin, and vincristine; and four cycles B with methotrexate and subcutaneous cytarabine (Ara-C). Skin lesions gradually disappeared right after chemotherapy, and she was candidate to autologous HSCT. Peripheral blood stem cells (PBSCs) were collected at the end of the third cycle B, and conditioning regimen with busulfan 2 mg/m² and melphalan 130 mg/m² was started after seven months from diagnosis. Post-transplant complications were persistent diarrhea, herpes zoster reactivation, severe peripheral neuropathy, and recurrent bronchitis, all successfully treated. At the time of writing, after six years from HSCT, the patient is alive without signs and symptoms of BPDCN.

III. CASE 2 PRESENTATION

A 55-year-old man received a diagnosis of refractory anemia based on 2016 World Health Organization criteria with an International Prognostic Scoring System (IPSS) of 0 in January 2017 [1]. Peripheral blood and BM flow cytometry immunophenotype showed the presence of aberrant CD14+CD33+CD56+ monocytes. The patient was treated with supportive therapy (epoetin alfa 40.000 IU/weekly) until April 2020 when rapid progressive erythematous skin lesions appeared. Skin biopsy highlighted an infiltration of CD56+CD4+CD3+/pathological cells with focal expression of MUM1 posing for a diagnosis of BPDCN. No extracutaneous involvements were found after PET-CT scanning, while BM biopsy confirmed the diagnosis of MDS with trisomy 8. Because of low Eastern Cooperative Oncology Group Performance Status (ECOG PS = 1), the patient started a reduced intensity FLAG-IDA protocol (fludarabine, Ara-C, and idarubicin), and skin lesions immediately reduced in number and size (Figure 1). However, blood counts and clinical conditions rapidly worsened after one month, and he died because of disease progression with neurological and hepatic involvement and severe pancytopenia.

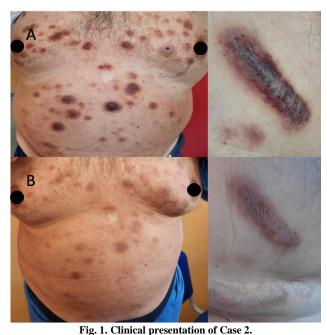

(A) The patient presented with erythematous infiltrated skin lesions all over the body that were disappearing (B) just after ten days of treatment.

IV. DISCUSSION

BPDCN is a rare disease that behaves like highrisk acute leukemia with poor prognosis because no specific therapies or consensus on frontline treatment are present, and because BPDCN frequently shows chemoresistance. In young patients, intensive induction regimens followed by consolidation and HSCT are considered the most effective treatment strategy, leading to lasting responses, while treatment of elderly patients is still challenging.

In our experience, we presented two adult BPDCN cases treated with hyper-CVAD and autologous HSCT or a FLAG-IDA protocol. The first patient who quickly received HSCT achieved a long-lasting complete remission; however, she had several transplant-related complications. The second case was treated with a reduced intensity FLAG-IDA because of low non-optimal performance status and progression of previously diagnosed MDS. This patient experienced a rapid but transient improvement in skin lesion; however, he died after one month because of disease progression. Therefore, our results confirmed that hyper-CVAD treatment followed by HSCT could be the most effective therapeutic strategy for long-lasting remission in BPDCN patients as previously reported [4]. In particular, allogeneic HSCT recipients have a 10-year OS of 40% with better outcomes when transplant is performed at the first remission [17-18]. In non-eligible patients, autologous HSCT can be an effective alternative, as shown in our case report. Tagraxofusp, bortezomib, azacytidine or venetoclax could also be a valid therapeutic option preliminary results show as significant improvements in ORR [14,19-24]. However, further studies are required to define the best strategy for treatment of BPDCN and to identify candidate biomarkers of responsiveness to therapies.

ACKNOWLEDGMENT

This research was supported by the Intramural Program of the Department of Medicine, Surgery and Dentistry, University of Salerno, Italy.

REFERENCES

[1] Arber DA, Orazi A, Hasserjian R, Thiele J, Borowitz MJ, Le Beau MM, Bloomfield CD, Cazzola M, Vardiman JW. The 2016 revision to the World Health Organization classification of myeloid neoplasms and acute leukemia. Blood. 2016;127(20):2391-2405.

[2] Sapienza MR, Pileri A, Derenzini E, Melle F, Motta G, Fiori S, Calleri A, Pimpinelli N, Tabanelli V, Pileri S. Blastic Plasmacytoid Dendritic Cell Neoplasm: State of the Art and Prospects. Cancers (Basel). 2019;11(5):595.

[3] Garnache-Ottou F, Vidal C, Biichlé S, Renosi F, Poret E, Pagadoy M, et al. How should we diagnose and treat blastic plasmacytoid dendritic cell neoplasm patients? Blood Adv. 2019;3(24):4238-4251.

- [4] Sullivan JM, Rizzieri DA. Treatment of blastic plasmacytoid dendritic cell neoplasm. Hematology Am Soc Hematol Educ Program. 2016;2016(1):16-23.
- [5] Yun S, Chan O, Kerr D, Vincelette ND, Idrees A, Mo Q, Sweet K, Lancet JE, Kharfan-Dabaja MA, Zhang L, Sokol L. Survival outcomes in blastic plasmacytoid dendritic cell neoplasm by first-line treatment and stem cell transplant. Blood Adv. 2020;4(14):3435-3442.
- [6] Julia F, Petrella T, Beylot-Barry M, Bagot M, Lipsker D, Machet L, Joly P, Dereure O, Wetterwald M, d'Incan M, Grange F, Cornillon J, Tertian G, Maubec E, Saiag P, Barete S, Templier I, Aubin F, Dalle S. Blastic plasmacytoid dendritic cell neoplasm: clinical features in 90 patients. Br J Dermatol. 2013;169(3):579-586.
- [7] Riaz W, Zhang L, Horna P, Sokol L. Blastic plasmacytoid dendritic cell neoplasm: update on molecular biology, diagnosis, and therapy. Cancer Control. 2014;21(4):279-289.
- [8] Julia F, Dalle S, Duru G, Balme B, Vergier B, Ortonne N, Vignon-Pennamen MD, Costes-Martineau V, Lamant L, Dalac S, Delattre C, Déchelotte P, Courville P, Carlotti A, De Muret A, Fraitag S, Levy A, Mitchell A, Petrella T. Blastic plasmacytoid dendritic cell neoplasms: clinico-immunohistochemical correlations in a series of 91 patients. Am J Surg Pathol. 2014;38(5):673-680.
- [9] Dijkman R, van Doorn R, Szuhai K, Willemze R, Vermeer MH, Tensen CP. Gene-expression profiling and array-based CGH classify CD4+CD56+ hematodermic neoplasm and cutaneous myelomonocytic leukemia as distinct disease entities. Blood. 2007;109(4):1720-1727.
- [10] Wiesner T, Obenauf AC, Cota C, Fried I, Speicher MR, Cerroni L. Alterations of the cell-cycle inhibitors p27(KIP1) and p16(INK4a) are frequent in blastic plasmacytoid dendritic cell neoplasms. J Invest Dermatol. 2010;130(4):1152-1157.
- [11] Sapienza MR, Fuligni F, Agostinelli C, Tripodo C, Righi S, Laginestra MA, Pileri A Jr, Mancini M, Rossi M, Ricci F, Gazzola A, Melle F, Mannu C, Ulbar F, Arpinati M, Paulli M, Maeda T, Gibellini D, Pagano L, Pimpinelli N, Santucci M, Cerroni L, Croce CM, Facchetti F, Piccaluga PP, Pileri SA; AIRC 5xMille consortium 'Genetics-driven targeted management of lymphoid malignancies and the Italian Registry on Blastic Plasmacytoid Dendritic Cell Neoplasm. Molecular profiling of blastic plasmacytoid dendritic cell neoplasm reveals a unique pattern and suggests selective sensitivity to NF-kB pathway inhibition. Leukemia. 2014;28(8):1606-1616
- [12] Pagano L, Valentini CG, Grammatico S, Pulsoni A. Blastic plasmacytoid dendritic cell neoplasm: diagnostic criteria and therapeutical approaches. Br J Haematol. 2016;174(2):188-202.
- [13] Pagano L, Valentini CG, Pulsoni A, Fisogni S, Carluccio P, Mannelli F, Lunghi M, Pica G, Onida F, Cattaneo C, Piccaluga PP, Di Bona E, Todisco E, Musto P, Spadea A, D'Arco A, Pileri S, Leone G, Amadori S, Facchetti F; GIMEMA-ALWP (Gruppo Italiano Malattie EMatologiche dell'Adulto, Acute Leukemia Working Party). Blastic plasmacytoid dendritic cell neoplasm with

- leukemic presentation: an Italian multicenter study. Haematologica. 2013;98(2):239-246.
- [14] Pemmaraju N, Lane AA, Sweet KL, Stein AS, Vasu S, Blum W, Rizzieri DA, Wang ES, Duvic M, Sloan JM, Spence S, Shemesh S, Brooks CL, Balser J, Bergstein I, Lancet JE, Kantarjian HM, Konopleva M. Tagraxofusp in Blastic Plasmacytoid Dendritic-Cell Neoplasm. N Engl J Med. 2019;380(17):1628-1637.
- [15] Pemmaraju N, Konopleva M. Approval of tagraxofusp-erzs for blastic plasmacytoid dendritic cell neoplasm. Blood Adv. 2020;4(16):4020-4027.
- [16] World Medical Association General Assembly. World Medical Association Declaration of Helsinki: ethical principles for medical research involving human subjects. J Int Bioethique. 2004;15(1):124-129.
- [17] Kharfan-Dabaja MA, Lazarus HM, Nishihori T, Mahfouz RA, Hamadani M. Diagnostic and therapeutic advances in blastic plasmacytoid dendritic cell neoplasm: a focus on hematopoietic cell transplantation. Biol Blood Marrow Transplant. 2013;19(7):1006-1012.
- [18] Laribi K, Baugier de Materre A, Sobh M, Cerroni L, Valentini CG, Aoki T, Suzuki R, Takeuchi K, Frankel AE, Cota C, Ghez D, Le Calloch R, Pagano L, Petrella T. Blastic plasmacytoid dendritic cell neoplasms: results of an international survey on 398 adult patients. Blood Adv. 2020;4(19):4838-4848.
- [19] Roos-Weil D, Dietrich S, Boumendil A, Polge E, Bron D, Carreras E, Iriondo Atienza A, Arcese W, Beelen DW, Cornelissen JJ, Kröger N, Milone G, Rossi G, Jardin F, Peters C, Rocha V, Sureda A, Mohty M, Dreger P; European Group for Blood and Marrow Transplantation Lymphoma, Pediatric Diseases, and Acute Leukemia Working Parties. Stem cell transplantation can provide durable disease control in blastic plasmacytoid dendritic cell neoplasm: a retrospective study from the European Group for Blood and Marrow Transplantation. Blood. 2013;121(3):440-6.
- [20] Wang S, Wang X, Liu M, Bai O. Blastic plasmacytoid dendritic cell neoplasm: update on therapy especially novel agents. Ann Hematol. 2018;97(4):563-572.
- [21] Montero J, Stephansky J, Cai T, Griffin GK, Cabal-Hierro L, Togami K, Hogdal LJ, Galinsky I, Morgan EA, Aster JC, Davids MS, LeBoeuf NR, Stone RM, Konopleva M, Pemmaraju N, Letai A, Lane AA. Blastic Plasmacytoid Dendritic Cell Neoplasm Is Dependent on BCL2 and Sensitive to Venetoclax. Cancer Discov. 2017;7(2):156-164
- [22] Yang C, Fu C, Feng Y, Zhao S, Weng H, Zhang L, Du H, Zou L. Clinical efficacy of bortezomib and lenalidomide in blastic plasmacytoid dendritic cell neoplasm. Ann Hematol. 2019;98(6):1525-1527.
- [23] Khwaja R, Daly A, Wong M, Mahé E, Cerquozzi S, Owen C. Azacitidine in the treatment of blastic plasmacytoid dendritic cell neoplasm: a report of 3 cases. Leuk Lymphoma. 2016;57(11):2720-2722.
- [24] Arranto C, Tzankov A, Halter J. Blastic plasmacytoid dendritic cell neoplasm with transient response to pralatrexate. Ann Hematol. 2017;96(4):681-682.