

Supplementation with a highly concentrated docosahexaenoic acid plus xanthophyll carotenoid multivitamin in nonproliferative diabetic retinopathy: prospective controlled study of macular function by fundus microperimetry

María Elena Rodríguez
González-Herrero¹

Marcos Ruiz¹

Francisco Javier López
Román²

José María Marín Sánchez¹

Joan Carles Domingo³

¹Service of Ophthalmology, Hospital Universitario Virgen de la Arrixaca, Murcia, Spain; ²Department of Exercise Physiology, Faculty of Health Sciences, San Antonio Catholic University of Murcia (UCAM), Murcia, Spain; ³Department of Biochemistry and Molecular Biomedicine, Faculty of Biology, University of Barcelona, Barcelona, Spain

Correspondence: María Elena Rodríguez González-Herrero
Service of Ophthalmology, Hospital Universitario Virgen de la Arrixaca, Ctra. Madrid-Cartagena s/n, E-30120 El Palmar, Murcia, Spain
Tel +34 968 369 207
Email mariaelenargh@gmail.com

Objective: There is little evidence of real-life outcomes of dietary supplementation with high-dose docosahexaenoic acid (DHA) and carotenoids in patients with diabetic retinopathy (DR). We assessed the effect of supplementation with DHA triglyceride (1,050 mg/d) + xanthophyll carotenoid multivitamin on macular function in nonproliferative DR.

Methods: Asymptomatic patients with nonproliferative DR were included in a prospective controlled study and assigned (1:1) to the DHA supplementation group or the control group. Macular sensitivity and macular integrity area were the main outcome measures. Functional vision measures (macular function [MAIA™ CenterVue], best-corrected visual acuity), structural retinal measures (central subfield macular thickness), and biochemical parameters (plasma total antioxidant capacity, DHA content of the erythrocyte membrane, and plasma IL-6) were evaluated at baseline and after 45 and 90 days of DHA supplementation.

Results: The study included 24 patients (48 eyes) (12 patients, 24 eyes in each group). Baseline clinical characteristics of patients in both groups were similar. Macular sensitivity increased from a mean (SD) of 25.9 (2.4) dB at baseline to 27.3 (2.3) dB at 90 days ($P=0.030$) in the DHA group only (between-group differences $P<0.19$). The macular integrity index decreased from 71.2 (33.2) at baseline to 63.5 (36.4) at 45 days and to 51.6 (35.9) at 90 days ($P=0.002$) in the DHA group only (between-group differences $P<0.05$). Best-corrected visual acuity and central subfield macular thickness did not vary significantly in any of the comparisons and in none of the groups. DHA content of erythrocyte membrane and total antioxidant capacity levels increased significantly only in the DHA group. Plasma IL-6 levels decreased significantly only in the DHA group.

Conclusion: In an early stage of DR, supplementation with high-dose DHA plus xanthophyll carotenoid multivitamin during 90 days was associated with a progressive and significant improvement of macular function measured by microperimetry. Biochemical changes supported the effect of DHA.

Keywords: microperimetry, nonproliferative diabetic retinopathy, macular function, docosahexaenoic acid, macular sensitivity, macular integrity index, prospective controlled study

Introduction

Diabetic retinopathy (DR) is a microangiopathic complication of diabetes and the leading cause of vision loss in working-age adults.¹ Approximately 1 in 3 people

living with diabetes have some degree of DR, and 1 in 10 will develop a vision-threatening form of the disease. Diabetes mellitus is becoming a global epidemic, with 415 million people having diabetes, and the number is expected to increase to 642 million by 2040.² Approximately 75% of the global diabetes burden occurs in low- and middle-income countries, and 46.5% of adults with the disease are underdiagnosed.² These alarming statistics urgently require effective strategies for prevention, early diagnosis, and appropriate treatment. Good glycemic control and treatment of modifiable risk factors have been extensively recognized as essential factors for the successful ophthalmic care of patients with diabetes.^{3–5}

The pathogenesis of DR is multifactorial, and a number of interconnecting events including capillary endothelial vascular dysfunction and retinal pericyte loss as a result of hyperglycemia; local inflammatory activity with upregulation of proinflammatory mediators, interleukins, and growth factors; cellular hypoxia; oxidative stress; breakdown of the blood–retinal barrier; and retinal neurodegeneration have been reported.^{6–11} Full understanding and the sequence of these underlying mechanisms remains unclear. The pleotropic mechanisms of action of long-chain polyunsaturated fatty acids (ω -3 PUFAs), particularly docosahexaenoic acid (DHA),^{12–22} as well as the xanthophylls, lutein and zeaxanthin,^{23–25} are involved in the molecular pathways implicated in DR (Figure 1)^{15,17,23–34} and support the rationale

of dietary supplementation with DHA and xanthophyll carotenoids in DR.

However, there is little evidence of real-life outcomes of dietary supplementation with DHA in patients with DR. In a randomized controlled study of patients with diabetic macular edema (DME) treated with intravitreal ranibizumab, the addition of a dietary supplement rich in DHA reduced macular thickness after 2 years of follow-up as compared with ranibizumab alone.³⁵ This anatomical improvement was accompanied by a trend for an amelioration of visual acuity.³⁵ In patients with DR and well-controlled diabetes, increasing PUFA intake was associated with a reduced likelihood of the presence and severity of DR.³⁶ Interestingly, in a study of lipidomic analyses on red blood cell membranes from controls and type 2 diabetes patients, a significant decrease in levels of DHA and arachidonic acid in erythrocytes of diabetic patients with and without retinopathy was observed.³⁷ These observations provide a good rationale to supplement the diet with DHA, although DHA is mainly used for its anti-inflammatory, antioxidant, and antiangiogenic effects.^{14–17,22}

The possibility that DHA supplementation could prevent the progression of DR acting on an early stage of the disease is an appealing hypothesis. To this end, a prospective controlled study was designed to assess the effectiveness of dietary supplementation with a high rich DHA oral nutraceutical formulation in patients with non-proliferative DR (NPDR). Microperimetry, a relatively new

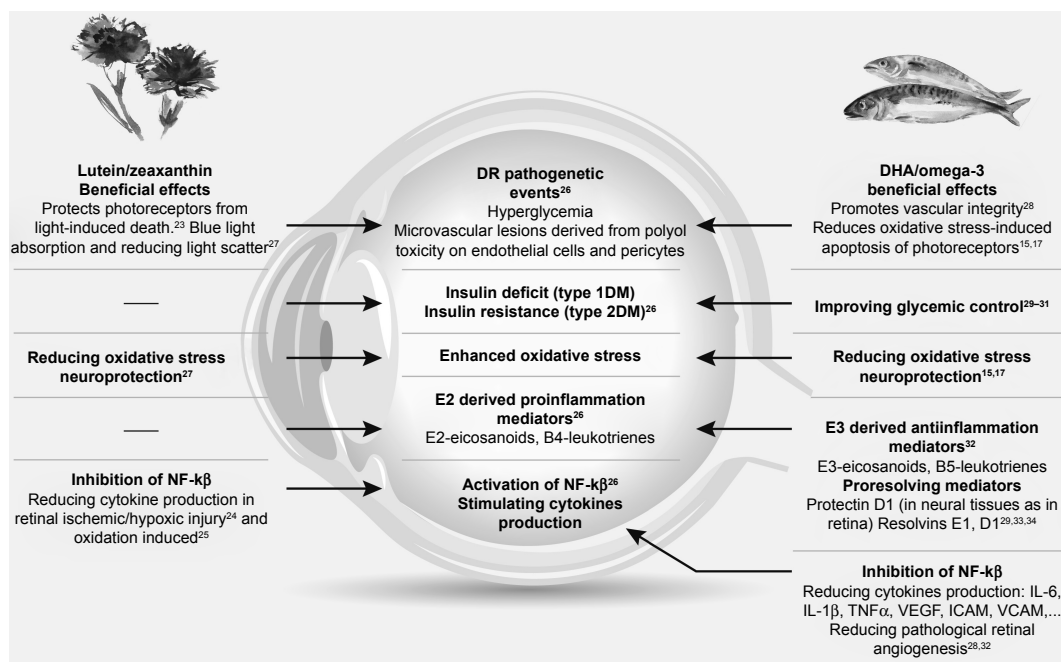

Figure 1 Effects of DHA/ ω -3 fatty acids and lutein/zeaxanthin on pathways leading to DR.

Abbreviations: DHA, docosahexaenoic acid; DR, diabetic retinopathy.

and extremely sensitive method for studying retinal and optic nerve diseases, was used to assess macular function. Evaluation of subtle changes in macular function with an objective method, such as microperimetry, may support the advantage of early DHA supplementation in diabetic subjects with incipient DR. To our knowledge, studies on macular function using microperimetry in asymptomatic patients with type 2 diabetes and NPDR have not been previously reported.

Methods

This study was approved by the Ethics Committee of Hospital Universitario Virgen de la Arrixaca (Murcia, Spain) and adhered to the tenets of the Declaration of Helsinki. All participants provided written informed consent. The study was registered in the European Clinical Trials Database (EudraCT) (EudraCT trial number 2017-000856-25 for the Sponsor's Protocol code number DHA/RDNP).

Study design and participants

A prospective controlled study was conducted at the out-patient clinics of the Service of Ophthalmology of an 860-bed acute care teaching hospital in Murcia, Spain. Patients of both sexes aged >18 years were invited to participate in the study during an ophthalmologic appointment at the study center. All patients had type 2 diabetes mellitus and were asymptomatic at the time of enrollment. They had been diagnosed with NPDR elsewhere and were referred to our service for a full vision evaluation between June 2014 and June 2016. The diagnosis of NPDR in all referred asymptomatic type 2 diabetes patients was confirmed, with fundus examination showing the presence of microaneurysms and some isolated hard exudate. Clinically significant macular edema was absent. Patients unable to participate in the study according to the criteria of the ophthalmologist and those who refused to sign the written consent were excluded from the study as were patients using vitamin/mineral or fatty acids supplements and those with hypersensitivity to these compounds.

Study intervention

Each participant contributed 2 study eyes to the protocol. The diagnosis of NPDR according to criteria of the Early Treatment Diabetic Retinopathy Study (ETDRS)³⁸ was confirmed before enrollment. The diagnosis was based on clinical examination and retinography and was made by 2 specialized ophthalmologists. Study patients were consecutively assigned with a 1:1 sequential allocation to the DHA supplementation (experimental) group or to the control group. The inclusion

criteria were identical for all study patients. Subjects in the control group received no treatment at all and were masked regarding the existence of the experimental group. Patients in the DHA group received a high rich DHA (1,050 mg/d) nutraceutical formulation (Brudyretina 1.5 g; Brudy Lab, S.L., Barcelona, Spain). This is a concentrated DHA triglyceride having a high antioxidant activity patented to prevent cellular oxidative damage.^{39,40} Table 1 shows the composition of the nutraceutical formulation, which includes a high dose of DHA (1 g), eicosapentaenoic acid, a mixture of B vitamins, vitamins C and E, lutein, zeaxanthin, and minerals. All fatty acids were present in the form of triglycerides (>95%) or ethyl esters (<5%). Patients were instructed to take 3 capsules of Brudyretina 1.5 g once daily. The treatment evaluator (M.E.R.G-H.) was masked of which subjects were receiving DHA supplementation.

Study procedures and outcome

The duration of the study was 90 days. All patients were evaluated at baseline and at 45 and 90 days thereafter. At each visit, best-corrected visual acuity (BCVA) and measurement of central subfield macular thickness (CSMT) by spectral-domain optical coherence tomography (Cirrus HD-OCT, Carl Zeiss Meditec, Dublin, CA, USA) were assessed. BCVA was assessed using the ETDRS optotype at 2 m distance from the observer. Other investigations included retinography (VISUCAM[®]PRO NM, Zeiss) and assessment of macular function by microperimetry (MAIA 1[™] CenterVue, Topcon España, S.A., Sant Just Desvern, Barcelona, Spain). Macular function included assessment of retinal sensitivity (10° diameter area) and macular integrity index. The MAIA sensitivity scale is 0–36 dB. The macular integrity index is a numerical value that describes the likelihood that a patient's responses are normal, suspect, or abnormal when compared to age-adjusted normative data. Higher numbers suggest a greater likelihood of abnormal findings, while lower values suggest a greater likelihood of normal findings.

At the beginning of the study and at 90 days, the following were measured: erythrocyte membrane DHA content, plasma total antioxidant capacity (TAC), and plasma levels of IL-6. The National Eye Institute Visual Function Questionnaire-25 (NEI-VFQ-25)⁴¹ was also evaluated at baseline and at 45 and 90 days. Total score of the NEI-VFQ-25 ranges between 0 and 100 (a high score represents better functioning).

At each visit, the nutraceutical formulation was delivered to the patient for 45-day treatment. Compliance with DHA

Table 1 Composition of Brudyretina 1.5 g (Brudy Lab S.L.), per capsule

Composition	Per capsule	Recommended daily amount (%)	Per 3 capsules	Recommended daily amount (%)
Concentrated oil in ω -3 fatty acids	500 mg		1,500 mg	
TG-DHA 70%	350 mg	–	1,050 mg	–
EPA 8.5%	42.5 mg	–	127 mg	–
DPA 6%	30 mg	–	90 mg	–
Xanthophylls				
Lutein	3 mg	–	9 mg	–
Zeaxanthin	0.3 mg	–	0.9 mg	–
Glutathione	2 mg	–	6 mg	–
Vitamins				
Vitamin B1 (thiamine)	0.37 mg	33	1.1 mg	100
Vitamin B2 (riboflavin)	0.47 mg	33	1.4 mg	100
Vitamin B3 (niacin/niacinamide)	5.3 mg NE	33	16 mg NE	100
Vitamin B6 (pyridoxine)	0.47 mg	33	1.4 mg	100
Vitamin B9 (folic acid)	66.7 μ g	33	200 μ g	100
Vitamin B12 (cobalamin)	0.83 μ g	33	2.5 μ g	100
Vitamin C (ascorbic acid)	26.7 mg	33	80 mg	100
Vitamin E (D- α -tocopherol)	4 mg α -TE	33	12 mg α -TE	100
Essential trace elements				
Zinc	1.66 mg	16.66	5 mg	50
Cooper	0.16 mg	16.66	0.5 mg	50
Selenium	9.16 μ g	16.66	27.5 μ g	50
Magnesium	0.33 mg	16.66	1 mg	50

Note: Patients in the supplementation group took 3 capsules a day.

Abbreviations: TG-DHA, triglyceride-bound DHA; DHA, docosahexaenoic acid; EPA, eicosapentaenoic acid; DPA, docosapentaenoic acid; NE, niacid equivalent; TE, tocopherol equivalent.

supplementation was assessed at the study visits by return of supplementation tablet counts and analytical data, especially erythrocyte membrane DHA content. Ophthalmologists paid special care to insist on the importance of compliance with the dietary supplement and the benefit that the patient may receive from the supplement.

TAC in plasma samples was measured using the OxiSelect Total Capacity Assay kit (STA-360, Cell Biolabs Inc., San Diego, CA, USA) following the manufacturer's instructions. High values in the TAC assay reflect high antioxidant capacity (ie, greater protection). Uric acid equivalent was used to calculate copper-reducing equivalent values (μ M copper-reducing equivalent). The composition of fatty acids on the erythrocyte membrane (ω -3 DHA) was determined using the method described by Lepage and Roy,⁴² analyzed by gas chromatography–mass spectrometry and identified by comparing the elution pattern and relative retention times of fatty acid (FA) methyl esters with a reference FA methyl esters mixture (GLC-744 Nu-Chek Prep. Inc., Elysian, MN, USA). The results were expressed in relative amounts (% of total FA). Plasma levels of IL-6 were measured by a solid-phase sandwich enzyme-linked immunosorbent assay with a commercial kit (Human IL-6 ELISA Kit, Cat. No 950.030 purchased from Diaclone SAS, Besancon Cedex, France).

This assay recognizes both natural and recombinant human IL-6. The instructions provided by the manufacturer were followed for the qualitative and quantitative determination of IL-6. The samples or standards were added in wells of the microtiter strip plate coated with anti-IL-6 monoclonal. Then, a biotin-conjugated monoclonal anti-IL-6 antibody was added and bonded to IL-6 captured by the first antibody. Later enzyme-linked secondary antibody (Streptavidin-HRP) was added, and bonded to detecting antibody. Ultimately, a chromogen substrate was added and enzymatically converted to detectable form by absorbance and measured at a wavelength of 450 nm with a microplate reader Synergy H1 Hybrid Multimode (BioTek Instruments, Winooski, VT, USA).

The primary outcome of the study was the changes in macular sensitivity and macular integrity index during the study period. Secondary outcome variables were BCVA, CSMT, plasma TAC, erythrocyte membrane DHA content, plasma IL-6 levels, and the NEI-VFQ-25 score.

Statistical analysis

The sample size calculation was based macular sensitivity as the main variable of the study. Considering a standard deviation of 2.3 dB as reported by Roisman et al⁴³ with a precision of 1.7 dB, an α risk of 5% and a power of 80%, the sample

size per group was 23 eyes. Assuming 5% losses at follow-up, 24 eyes per group were needed (total 48 eyes).

Analysis of visual function tests, including microperimetry, BCVA, and CSMT, was based on 48 eyes (24 eyes in each study group), whereas analysis of laboratory tests was based on 24 patients (12 patients in each study group). Categorical data are expressed as frequencies and percentages and continuous data as mean and standard deviation (\pm SD). Mixed linear model analysis was used to assess differences in the study variables between DHA supplementation and control groups over the 90-day study period (covariate: baseline data of variables; random factor: patients). Statistical significance was set at $P < 0.05$. Statistical analyses were performed with the Statistical Package for the Social Sciences, version 11.0 software (SPSS Inc., Chicago, IL, USA).

Results

A total of 62 eyes from 31 patients diagnosed with NPDR were referred for a full vision evaluation during the study period, but 7 patients (14 eyes) were excluded because of the presence of neovessels, high risk for proliferative retinopathy, or doubts regarding adherence to the study protocol. No drop outs were recorded, and results were based on analysis of the per-protocol data set. The study population included 24 patients (48 eyes) with type 2 diabetes. There were 17 men and 7 women, with a mean age of 60.6 years (range 36–79 years). As shown in Table 2, the clinical characteristics of patients were similar in the 2 study groups.

The mean \pm SD values of all study variables at baseline and at 45 and 90 days are shown in Table 3. In relation to the primary outcome of the study (Figure 2), macular sensitivity

Table 2 Demographics and clinical characteristics of the study population

Data	DHA group (n=12)	Controls (n=12)
Gender		
Men	9	8
Women	3	4
Age, years, mean (range)	58 (36–77)	63.3 (46–79)
Overweight, BMI ≥ 25 kg/m ²	3	4
Current smokers	0	3
Comorbidities		
Metabolic syndrome	2	2
Renal dysfunction	4	3
Hypertension	9	10
Dyslipidemia	5	6
Cardiac diseases	3	3
Chronic liver dysfunction	1	0
Peripheral artery disease	1	0
Obstructive sleep apnea	2	2

Note: Data expressed as number of patients unless otherwise stated.
Abbreviations: DHA, docosahexaenoic acid; BMI, body mass index.

Table 3 Changes of macular function variables, visual acuity, CSMT, biochemical markers, and vision-related quality of life from baseline to 90 days after treatment with DHA supplementation as compared with controls

Study variables	Baseline		45 Days		90 Days		P-value DHA vs controls
	DHA group (12 subjects, 24 eyes)	Controls (12 subjects, 24 eyes)	DHA group (12 subjects, 24 eyes)	Controls (12 subjects, 24 eyes)	DHA group (12 subjects, 24 eyes)	Controls (12 subjects, 24 eyes)	
Functional vision measures							
Macular sensitivity, dB	25.9 \pm 2.4 ^a	24.8 \pm 3.6	26.4 \pm 2.6	25.1 \pm 3.9	27.3 \pm 2.3 ^a	25.8 \pm 2.6	<0.030 ^a
Macular integrity index	71.2 \pm 33.2 ^a	73.1 \pm 35.0	63.5 \pm 36.4 ^b	72.1 \pm 33.7	51.6 \pm 35.9 ^{ab}	71.8 \pm 35.7	0.002 ^a ; 0.03 ^b
BCVA (ETDRS letters)	0.70 \pm 0.32	0.66 \pm 0.26	0.67 \pm 0.35	0.67 \pm 0.26	0.76 \pm 0.31	0.72 \pm 0.27	0.334
NEI-VFQ-25 score	87.0 \pm 9.6	77.2 \pm 16.3	88.2 \pm 7.8	76.3 \pm 15.3	91.4 \pm 5.3	73.6 \pm 20.6	0.22
Structural retina measures							
CSMT, μ m	281.9 \pm 20.9	295.1 \pm 50.5	280.0 \pm 22.8	298.3 \pm 53.3	279.2 \pm 23.5	295.8 \pm 43.3	0.932
Biochemical measures							
DHA erythrocyte membrane (% total fatty acids)	3.9 \pm 0.6 ^a	3.5 \pm 0.3	ND	ND	5.6 \pm 0.8 ^b	3.6 \pm 1.2	<0.001 ^a
Plasma TAC, μ M Cu-reducing equivalent	121.3 \pm 33.4 ^b	117.7 \pm 22.2	ND	ND	162.8 \pm 40.9 ^a	129.1 \pm 28.4	<0.001 ^a
Plasma IL-6, pg/mL	4.7 \pm 1.4 ^b	2.9 \pm 1.4	ND	ND	3.2 \pm 1.0 ^a	3.2 \pm 1.1	<0.005 ^a
							0.179
							<0.05
							0.987
							<0.037
							0.181
							<0.001
							<0.001
							<0.015

Notes: Data are expressed as mean \pm standard deviation. ^aP-values for pairwise comparisons of data. ^bP-values for pairwise comparisons of data.
Abbreviations: DHA, docosahexaenoic acid; BCVA, best-corrected visual acuity; NEI-VFQ-25, National Eye Institute Visual Function Questionnaire; near activities subscale score; CSMT, central subfield macular thickness; TAC, total antioxidant capacity; IL-6, interleukin 6; ND, not determined.

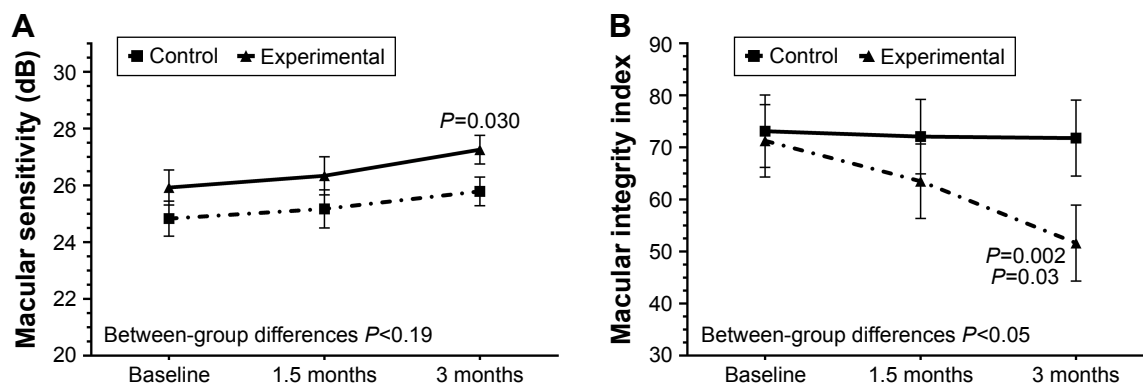

Figure 2 Changes of macular sensitivity (A) and macular integrity index (B) in the 2 study groups at 90 days as compared with baseline (n=24 eyes in each study group). **Notes:** Macular integrity index: $P=0.002$ as compared with baseline, $P=0.03$ as compared with 1.5 months.

increased from a mean of 25.9 ± 2.4 dB at baseline to 27.3 ± 2.3 dB at 90 days ($P=0.030$) only in the DHA supplementation group (between-group differences $P<0.19$). Also, in the DHA supplementation group, the macular integrity index decreased from 71.2 ± 33.2 at baseline to 51.6 ± 35.9 at 90 days ($P=0.002$); differences between values at 45 days (63.5 ± 36.4) and 90 days (51.6 ± 35.9) were also statistically significant ($P=0.03$) (between-group differences $P<0.05$).

Statistically significant changes in BCVA (Figure 3A) and CSMT (Figure 3B) throughout the study period were not found in any of the comparisons and in none of the study groups. In relation to ω -3 DHA on the erythrocyte membrane, a significant increase at 90 days as compared with baseline ($5.6\% \pm 0.8\%$ vs $3.9\% \pm 0.6\%$ total fatty acids, $P<0.001$) was only observed in the DHA supplementation group. In this case, between-group differences were also statistically significant ($P<0.05$).

Plasma TAC values increased significantly from baseline as compared with 90 days only in the DHA supplementation group (between-group differences $P<0.05$) (Figure 4A), whereas serum levels of IL-6 decreased significantly from baseline as compared to 90 days only in the DHA supplementation group (between-group differences $P<0.015$) (Figure 4B).

Vision-related quality of life showed a trend toward improvement in the DHA supplementation group at 45 and 90 days as compared with baseline, and a trend toward worsening in the control group (between-group differences $P=0.037$) (Figure 5).

The nutraceutical formulation was well tolerated and no adverse events were registered. In relation to compliance with the nutraceutical supplement, all patients in the DHA supplementation group reported having taking the three capsules each day of the study.

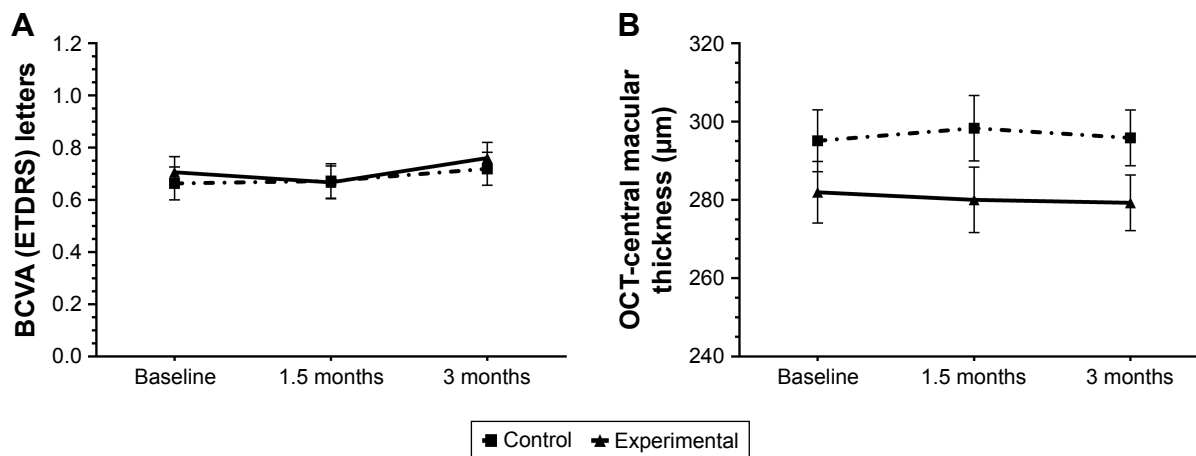

Figure 3 Changes of BCVA (ETDRs letters) (A) and CSMT (B) in the 2 study groups at 90 days as compared with baseline.

Note: Data expressed as mean values and 95% confidence interval (n=24 eyes in each study group).

Abbreviations: OCT, optical coherence tomography; BCVA, best-corrected visual acuity; ETDRS, Early Treatment Diabetic Retinopathy Study; CSMT, central subfield macular thickness.

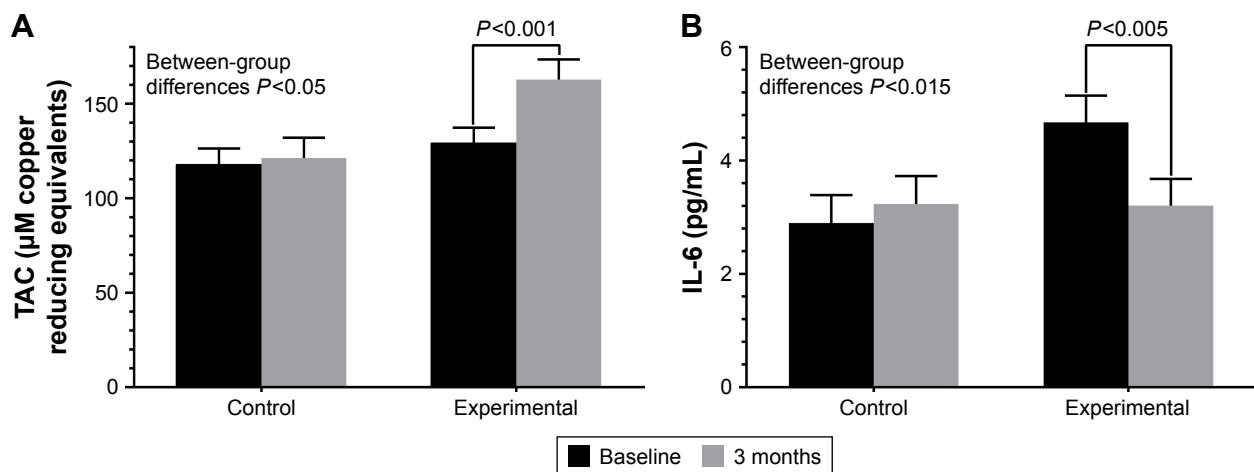

Figure 4 Changes of plasma TAC (A) and plasma levels of IL-6 (B) the study groups at 90 days as compared with baseline (n=12 patients in each study group). **Abbreviation:** TAC, total antioxidant capacity.

Discussion

Results of the present prospective controlled study performed in routine daily practice shows that oral supplementation based on a high-dose DHA formulation had a beneficial effect on macular function in asymptomatic patients with NPDR. After 3 months of oral supplementation with DHA, significant differences in macular sensitivity and macular integrity index as compared with baseline were observed only in the supplementation group. This finding is clinically relevant and may indicate that antioxidant and anti-inflammatory properties of DHA could play a contributing role on maintenance of macular function at early stages of DR. Also, maintenance and improvement of the quality of vision rather than simply visual acuity should be important in the prevention of visual loss in patients with diabetes.

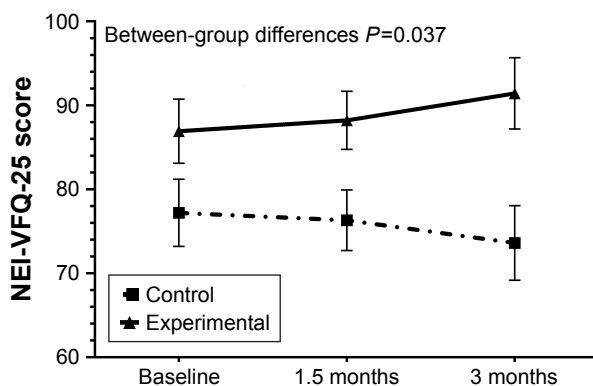

Figure 5 Changes in vision-related quality of life in the 2 study groups at 45 and 90 days as compared with baseline, with a clear trend toward improvement in the DHA supplementation group and toward worsening in the control group.

Note: Data expressed as mean values and 95% confidence interval (n=12 patients in each study group).

Abbreviations: NEI-VFQ-25, National Eye Institute Visual Function Questionnaire, near activities subscale score; DHA, docosahexaenoic acid.

The favorable results of macular function obtained in the DHA supplementation group are further enhanced by biochemical findings, including a significant decrease of plasma IL-6 levels and significant increases of plasma antioxidant protection and level of DHA in the erythrocyte membrane. In all cases, significant between-group differences were found. Although evidence of dietary supplementation with PUFAs to reduce the risk of age-related macular degeneration and the progression of the disease is based on numerous studies published in the literature,^{44,45} data on the use of DHA supplementation in DR is scarce,⁴⁶ particularly in asymptomatic patients with incipient retinopathy.

In a cross-sectional study of 51 patients with type 2 diabetes and NPDR, oxidative deregulation as compared with healthy volunteers was found, with increased levels of lipid peroxidation products, nitrites and nitrates, erythrocyte catalase activity, and glutathione peroxidase activity and decreased levels of TAC.⁴⁷ Other studies have shown that lipid peroxidation increases with the increase in severity and duration of diabetes.⁴⁸ In studies of experimental DR in rats, DHA and lutein were capable of normalizing all the diabetes-induced biochemical, histological, and functional modifications,^{49,50} which allowed their proposal as potential adjuvant therapies to help prevent vision loss in diabetic patients.⁵¹

Newer technologies, such as microperimetry, are aimed at earlier detection of subtle deficits and enhancing diagnostic accuracy. In the last 15 years, microperimetry has been successfully used in the diagnosis and follow-up of different macular disorders, including age-related macular degeneration, myopic maculopathy, macular dystrophies, and DME. Different studies have shown a correlation between macular

sensitivity determined by microperimetry and visual acuity in patients with clinically significant macular edema, as well as reduced macular sensitivity in relation to increasing macular thickness.⁵² Microperimetry has also been useful for detailed study of the macular region for the assessment of morphological and functional outcome after intravitreal ranibizumab in patients with clinically significant DME.⁵³ However, as far as we are aware, studies assessing macular function by microperimetry in early stages of DR have not been previously published. In this respect, our study demonstrates the usefulness of microperimetry in this disease setting.

The present results should be interpreted taking into account some limitations of the study, especially the few patients included in the study groups and the fact that duration of the study was limited to 90 days only. However, different studies have shown that 90 days is a sufficient period of time for incorporation of ω -3 PUFAs in the erythrocyte membrane.^{54,55} Also, in previous studies using the same nutraceutical formulation for 90 days in ocular surface disorders, reduced expression of inflammatory biomarkers (IL-6, IL-10, IL-1 β , and TNF α) in tear samples as well as improvements of dry eye symptoms as compared with the nonsupplemented groups were found.⁵⁶⁻⁵⁸ The study was not designed as a masked study because patients in the control group were not treated with placebo. Therefore, this situation could have influenced the results of variables that are more dependent on the subject's subjectivity, such as the results of the NEI-VFQ-25 questionnaire. Also, the small sample size of only 12 patients in each study group may account for baseline differences in the baseline scores of the NEI-VFQ-25 questionnaire.

Compliance with the nutraceutical formulation was checked at the study visits by asking the patient to bring the empty box, but control over dietary intake of participants was lacking. No measure of dietary DHA was contemplated in the study protocol as it would be very unlikely that the usual Mediterranean diet consumed in our country would have a high DHA content of 1,050 mg/d similar to that administered with the nutraceutical supplementation. However, the significant increase in DHA content of the erythrocyte membrane is a reliable measure of good compliance. It may be argued that the fixed DHA daily dose of 1,050 mg/d does not fill all depending of body weight. In a study of 64 youth (7–14 years) with a diagnosis of mood disorder, a linear relationships between body weight and body mass index percentile with ω -3 PUFA accumulation has been reported.⁵⁹ However, the daily dose of DHA of 200 mg was markedly lower to that used in our patients, and DHA levels were determined in blood samples rather than in the erythrocyte membrane.

On the other hand, the rationale for use of DHA triglyceride form is based on a higher bioavailability of the compound.^{60,61} In addition, IL-6 was chosen because this cytokine has been found elevated in the vitreous fluid of diabetic patients with DR and has been shown to be a main contributor to the pathogenesis of DR.^{62,63}

In a randomized, controlled clinical trial of patients with diabetes with no retinopathy or mild to moderate NPDR assigned to twice daily consumption of placebo (n=28) or a multi-component formula (n=39) containing vitamins, zinc oxide, eicosapentaenoic acid, DHA, α -lipoic acid, coenzyme Q10, mixed tocotrienols/tocopherols, zeaxanthin, lutein, benfotiamine, N-acetyl cysteine, and selected botanical extracts, visual function and macular pigment optical density improved significantly in the supplemented group after 6 months of treatment.⁶⁴ The authors suggest that, theoretically, multiple and overlapping mechanisms implicated in DR may have been targeted by the various components of the test formula, although synergistic or inhibitory constituent effects were not analyzed. In our study, the synergistic influence of carotenoids on microperimetry was not evaluated, which is an interesting area of research for further studies.

Conclusion

In asymptomatic patients with NPDR, dietary supplementation with a nutraceutical formulation based on high dose of DHA (1 g) plus antioxidant vitamins, minerals, and xanthophylls for 3 months was associated with a significant improvement of macular function as compared with controls. Changes of biochemical parameters were consistent with the antioxidant and anti-inflammatory effects of DHA and lutein/zeaxanthin. Further studies are needed to confirm these promising preliminary results. Replication of the present findings in a randomized trial could offer a new approach to prevention of progression of early-stage DR in subjects with diabetes.

Acknowledgments

The authors thank Jaume Borrás, MD, for his coordination and monitoring of the study and to Marta Pulido, MD, PhD, for editing the manuscript and for her editorial assistance. This study was presented at the XXI Congress of the Spanish Vitreo-Retinal Society (SERV), Madrid, Spain, March 3, 2017.

Disclosure

The authors report no conflicts of interest in this work.

References

- Cheung N, Mitchell P, Wong TY. Diabetic retinopathy. *Lancet*. 2010; 376(9735):124–136.
- Executive Summary. IFD Diabetes Atlas, 8th edition. Brussels, Belgium: International Diabetes Federation. Available from: <http://www.diabetesatlas.org/>. Accessed July 15, 2017.
- Zhang X, Zhao J, Zhao T, Liu H. Effects of intensive glycemic control in ocular complications in patients with type 2 diabetes: a meta-analysis of randomized clinical trials. *Endocrine*. 2015;49(1):78–89.
- Chew EY. There is level 1 evidence for intensive glycemic control for reducing the progression of diabetic retinopathy in persons with type 2 diabetes. *Endocrine*. 2015;49(1):1–3.
- Do DV, Wang X, Vedula SS, et al. Blood pressure control for diabetic retinopathy. *Cochrane Database Syst Rev*. 2015;1:CD006127.
- Ogura S, Kurata K, Hattori Y, et al. Sustained inflammation after pericyte depletion induces irreversible blood-retina barrier breakdown. *JCI Insight*. 2017;2(3):e90905.
- Ruia S, Saxena S, Prasad S, Sharma SR, Akduman L, Khanna VK. Correlation of biomarkers thiobarbituric acid reactive substance, nitric oxide and central subfield and cube average thickness in diabetic retinopathy: a cross-sectional study. *Int J Retina Vitreous*. 2016;2:8.
- Tarr JM, Kaul K, Chopra M, Kohner EM, Chibber R. Pathophysiology of diabetic retinopathy. *ISRN Ophthalmol*. 2013;2013:343560.
- Cai J, Boulton M. The pathogenesis of diabetic retinopathy: old concepts and new questions. *Eye (Lond)*. 2002;16(3):242–260.
- Hernández C, Simó-Servat A, Bogdanov P, Simó R. Diabetic retinopathy: new therapeutic perspectives based on pathogenic mechanisms. *J Endocrinol Invest*. 2017;40(9):925–935.
- Simó R, Hernández C; European Consortium for the Early Treatment of Diabetic Retinopathy (EUROCONDOR). Neurodegeneration is an early event in diabetic retinopathy: therapeutic implications. *Br J Ophthalmol*. 2012;96(10):1285–1290.
- Shindou H, Koso H, Sasaki J, et al. Docosahexaenoic acid preserves visual function by maintaining correct disc morphology in retinal photoreceptor cells. *J Biol Chem*. 2017;292(29):12054–12064.
- SanGiovanni JP, Chew EY. The role of omega-3 long-chain polyunsaturated fatty acids in health and disease of the retina. *Prog Retin Eye Res*. 2005;24(1):87–138.
- Chen W, Esselman WJ, Jump DB, Busik JV. Anti-inflammatory effect of docosahexaenoic acid on cytokine-induced adhesion molecule expression in human retinal vascular endothelial cells. *Invest Ophthalmol Vis Sci*. 2005;46(11):4342–4347.
- Rotstein NP, Politi LE, German OL, Girotti R. Protective effect of docosahexaenoic acid on oxidative stress-induced apoptosis of retina photoreceptors. *Invest Ophthalmol Vis Sci*. 2003;44(5):2252–2259.
- German OL, Insua MF, Gentili C, Rotstein NP, Politi LE. Docosahexaenoic acid prevents apoptosis of retina photoreceptors by activating the ERK/MAPK pathway. *J Neurochem*. 2006;98(5):1507–1520.
- Mukherjee PK, Marcheselli VL, Serhan CN, Bazan NG. Neuroprotectin D1: a docosahexaenoic acid-derived docosatriene protects human retinal pigment epithelial cells from oxidative stress. *Proc Natl Acad Sci U S A*. 2004;101(22):8491–8496.
- Decsi T, Minda H, Hermann R, et al. Polyunsaturated fatty acids in plasma and erythrocyte membrane lipids of diabetic children. *Prostaglandins Leukot Essent Fatty Acids*. 2002;67(4):203–210.
- Calder PC. Omega-3 fatty acids and inflammatory processes. *Nutrients*. 2010;2(3):355–374.
- Galli C, Calder PC. Effects of fat and fatty acid intake on inflammatory and immune responses: a critical review. *Ann Nutr Metab*. 2009; 55(1–3):123–139.
- Szymczak M, Murray M, Petrovic N. Modulation of angiogenesis by omega-3 polyunsaturated fatty acids is mediated by cyclooxygenases. *Blood*. 2008;111(7):3514–3521.
- Matesanz N, Park G, McAllister H, et al. Docosahexaenoic acid improves the nitroso-redox balance and reduces VEGF-mediated angiogenic signaling in microvascular endothelial cells. *Invest Ophthalmol Vis Sci*. 2010;51(12):6815–6825.
- Thomson LR, Toyoda Y, Langner A, et al. Elevated retinal zeaxanthin and prevention of light-induced photoreceptor cell death in quail. *Invest Ophthalmol Vis Sci*. 2002;43(11):3538–3549.
- Li SY, Fung FK, Fu ZJ, Wong D, Chan HH, Lo AC. Anti-inflammatory effects of lutein in retinal ischemic/hypoxic injury: in vivo and in vitro studies. *Invest Ophthalmol Vis Sci*. 2012;53(10):5976–5984.
- Mares J. Lutein and zeaxanthin isomers in eye health and disease. *Annu Rev Nutr*. 2016;36:571–602.
- Madonna R, Balistreri CR, Geng YJ, De Caterina R. Diabetic microangiopathy: pathogenetic insights and novel therapeutic approaches. *Vascul Pharmacol*. 2017;90:1–7.
- Chucuir AJ, Rotstein NP, Sangiovanni JP, During A, Chew EY, Politi LE. Lutein and zeaxanthin protect photoreceptors from apoptosis induced by oxidative stress: relation with docosahexaenoic acid. *Invest Ophthalmol Vis Sci*. 2007;48(11):5168–5177.
- Connor KM, SanGiovanni JP, Lofqvist C, et al. Increased dietary intake of omega-3-polyunsaturated fatty acids reduces pathological retinal angiogenesis. *Nat Med*. 2007;13(7):868–873.
- Lafuente M, Ortin L, Argente M, et al. Three-year in a randomized single-blind controlled trial of intravitreal ranibizumab and oral supplementation with docosahexaenoic acid and antioxidants for diabetic macular edema. *Retina*. Epub 2018 Feb 22.
- Bazan NG. Neuroprotectin D1 (NPD1): a DHA-derived mediator that protects brain and retina against cell injury-induced oxidative stress. *Brain Pathol*. 2005;15(2):159–166.
- Zurier RB. Fatty acids, inflammation and immune response. *Prostaglandins Leukot Essent Fatty Acids*. 1993;48(1):57–62.
- Fu Z, Lofqvist CA, Shao Z, et al. Dietary ω-3 polyunsaturated fatty acids decrease retinal neovascularization by adipose-endoplasmic reticulum stress reduction to increase adiponectin. *Am J Clin Nutr*. 2015;101(4):879–888.
- Hunt S. [Increased dietary intake of omega-3-PUFA reduces pathological retinal angiogenesis]. *Ophthalmologe*. 2007;104(8):727–729. German.
- Opreanu M, Lydic TA, Reid GE, McSorley KM, Esselman WJ, Busik JV. Inhibition of cytokine signaling in human retinal endothelial cells through downregulation of sphingomyelinases by docosahexaenoic acid. *Invest Ophthalmol Vis Sci*. 2010;51(6):3253–3263.
- Lafuente M, Ortin L, Argente M, et al. Combined intravitreal ranibizumab and oral supplementation with docosahexaenoic acid and antioxidants for diabetic macular edema. Two-year randomized single-blind controlled trial results. *Retina*. 2017;37(7):1277–1286.
- Sasaki M, Kawasaki R, Rogers S, et al. The associations of dietary intake of polyunsaturated fatty acids with diabetic retinopathy in well-controlled diabetes. *Invest Ophthalmol Vis Sci*. 2015;56(12):7473–7479.
- Koehler P, Saab S, Berdeaux O, et al. Erythrocyte phospholipid and polyunsaturated fatty acid composition in diabetic retinopathy. *PLoS One*. 2014;9(9):e106912.
- Early Treatment Diabetic Retinopathy Study Research Group. Grading diabetic retinopathy from stereoscopic color fundus photographs – an extension of the modified Airlie House classification: ETDRS report number 10. *Ophthalmology*. 1991;98(Suppl 5):786–806.
- Results shown in the European Patent EP 1 962 825 B1 (held by BRUDY TECHNOLOGY SL) related to the use of DHA for treating a pathology associated with cellular oxidative damage. European patent granted, date April 2, 2014.
- Bogdanov P, Gasso F, Domingo JC. Docosahexaenoic acid improves endogenous antioxidant defense in ARPE-19 cells. *Invest Ophthalmol Vis Sci*. 2008;49:5932.
- Mangione CM, Lee PP, Gutierrez PR, et al. Development of the 25-item National Eye Institute Visual Function Questionnaire (VFQ-25). *Arch Ophthalmol*. 2001;119:1050–1058.
- Lepage G, Roy CC. Direct transesterification of all classes of lipids in a one-step reaction. *J Lipid Res*. 1986;27(1):114–120.
- Roisman L, Ribeiro JC, Fechine FV, et al. Does microperimetry have a prognostic value in central serous chorioretinopathy? *Retina*. 2014;34(4): 713–718.
- Sin HP, Liu DT, Lam DS. Lifestyle modification, nutritional and vitamins supplements for age-related macular degeneration. *Acta Ophthalmol*. 2013;91(1):6–11.

45. Evans JR, Lawrenson JG. Antioxidant vitamin and mineral supplements for slowing the progression of age-related macular degeneration. *Cochrane Database Syst Rev*. 2012;11:CD000254.
46. Williams M, Hogg RE, Chakravarthy U. Antioxidants and diabetic retinopathy. *Curr Diab Rep*. 2013;13(4):481–487.
47. Rodríguez-Carrizalez AD, Castellanos-González JA, Martínez-Romero EC, et al. Oxidants, antioxidants and mitochondrial function in non-proliferative diabetic retinopathy. *J Diabetes*. 2014;6(2):167–175.
48. Gupta MM, Chari S. Lipid peroxidation and antioxidant status in patients with diabetic retinopathy. *Indian J Physiol Pharmacol*. 2005;49(2):187–192.
49. Arnal E, Miranda M, Johnsen-Soriano S, et al. Beneficial effect of docosahexanoic acid and lutein on retinal structural, metabolic, and functional abnormalities in diabetic rats. *Curr Eye Res*. 2009;34(11):928–938.
50. Miranda M, Muriach M, Johnsen S, et al. [Oxidative stress in a model for experimental diabetic retinopathy: treatment with antioxidants]. *Arch Soc Esp Oftalmol*. 2004;79(6):289–294. Spanish.
51. Kowluru RA, Kennedy A. Therapeutic potential of anti-oxidants and diabetic retinopathy. *Expert Opin Investig Drugs*. 2001;10(9):1665–1676.
52. Midena E, Vujosevic S. Microperimetry in diabetic retinopathy. *Saudi J Ophthalmol*. 2011;25(2):131–135.
53. Malagola R, Spinucci G, Cofone C, Pattavina L. Prospective microperimetry and OCT evaluation of efficacy of repeated intravitreal bevacizumab injections for persistent clinically significant diabetic macular edema. *Int Ophthalmol*. 2013;33(3):261–267.
54. Arterburn LM, Hall EB, Oken H. Distribution, interconversion, and dose response of n-3 fatty acids in humans. *Am J Clin Nutr*. 2006;83(Suppl 6):1467S–1476S.
55. Browning LM, Walker CG, Mander AP, et al. Incorporation of eicosapentaenoic and docosahexaenoic acids into lipid pools when given as supplements providing doses equivalent to typical intakes of oily fish. *Am J Clin Nutr*. 2012;96(4):748–758.
56. Pinazo-Durán MD, Galbis-Estrada C, Pons-Vázquez S, Cantú-Dibildox J, Marco-Ramírez C, Benítez-del-Castillo J. Effects of a nutraceutical formulation based on the combination of antioxidants and ω -3 essential fatty acids in the expression of inflammation and immune response mediators in tears from patients with dry eye disorders. *Clin Interv Aging*. 2013;8:139–148.
57. Galbis-Estrada C, Pinazo-Durán MD, Cantú-Dibildox J, Marco-Ramírez C, Díaz-Llópis M, Benítez-del-Castillo J. Patients undergoing long-term treatment with antihypertensive eye drops responded positively with respect to their ocular surface disorder to oral supplementation with antioxidants and essential fatty acids. *Clin Interv Aging*. 2013;8:711–719.
58. Ribelles A, Galbis-Estrada C, Parras MA, Vivar-Llopis B, Marco-Ramírez C, Díaz-Llopis M. Ocular surface and tear film changes in older women working with computers. *Biomed Res Int*. 2015;2015:467039.
59. Christian LM, Young AS, Mitchell AM, et al. Body weight affects ω -3 polyunsaturated fatty acid (PUFA) accumulation in youth following supplementation in post-hoc analyses of a randomized controlled trial. *PLoS One*. 2017;12(4):e0173087.
60. Dyerberg J, Madsen P, Møller JM, Aardestrup I, Schmidt EB. Bioavailability of marine n-3 fatty acid formulations. *Prostaglandins Leukot Essent Fatty Acids*. 2010;83(3):137–141.
61. Neubronner J, Schuchardt JP, Kressel G, Merkel M, von Schacky C, Hahn A. Enhanced increase of omega-3 index in response to long-term n-3 fatty acid supplementation from triacylglycerides versus ethyl esters. *Eur J Clin Nutr*. 2011;65(2):247–254.
62. Chen H, Zhang X, Liao N, Wen F. Increased levels of IL-6, sIL-6R, and sgp130 in the aqueous humor and serum of patients with diabetic retinopathy. *Mol Vis*. 2016;22:1005–1014.
63. Simó-Servat O, Simó R, Hernández C. Circulating biomarkers of diabetic retinopathy: an overview based on physiopathology. *J Diabetes Res*. 2016;2016:5263798.
64. Chous AP, Richer SP, Gerson JD, Kowluru RA. The Diabetes Visual Function Supplement Study (DiVFuSS). *Br J Ophthalmol*. 2016;100(2):227–234.

Clinical Ophthalmology

Publish your work in this journal

Clinical Ophthalmology is an international, peer-reviewed journal covering all subspecialties within ophthalmology. Key topics include: Optometry; Visual science; Pharmacology and drug therapy in eye diseases; Basic Sciences; Primary and Secondary eye care; Patient Safety and Quality of Care Improvements. This journal is indexed on

Submit your manuscript here: <http://www.dovepress.com/clinical-ophthalmology-journal>

Dovepress

PubMed Central and CAS, and is the official journal of The Society of Clinical Ophthalmology (SCO). The manuscript management system is completely online and includes a very quick and fair peer-review system, which is all easy to use. Visit <http://www.dovepress.com/testimonials.php> to read real quotes from published authors.