



Amiodarone-Induced Multi-Systemic Toxicity Involving the Liver, Lungs, Thyroid, and Eyes: A Case Report

Hye-Su You¹, Jae Hyun Yoon^{1*}, Sung Bum Cho², Yoo-Duk Choi³, Yung Hui Kim⁴, Wonsuk Choi⁵, Ho-Cheol Kang⁵ and Sung Kyu Choi¹

¹ Department of Gastroenterology and Hepatology, Chonnam National University Hospital and Medical School, Gwangju, South Korea, ² Department of Gastroenterology and Hepatology, Hwasun Chonnam National University Hospital and Medical School, Hwasun, South Korea, ³ Department of Pathology, Chonnam National University Hospital and Medical School, Gwangju, South Korea, ⁴ Department of Ophthalmology, Chonnam National University Hospital and Medical School, Gwangju, South Korea, ⁵ Department of Endocrinology, Hwasun Chonnam National University Hospital and Medical School, Hwasun, South Korea

Objectives: Amiodarone is widely used to treat arrhythmia. However, amiodarone is known for its severe toxicity to the liver, lungs, and thyroid. Amiodarone causes liver damage ranging from asymptomatic serum aminotransferase elevation to hepatic failure requiring liver transplantation. Although amiodarone toxicity has been reported, its simultaneous multi-organ toxicity is not well-known. Here, we introduce a novel case of multi-systemic amiodarone toxicity involving the liver, lungs, thyroid, and eyes.

OPEN ACCESS

Edited by:

Gian Marco Rosa, San Martino Hospital (IRCCS), Italy

Reviewed by:

Fausto Bogazzi, University of Pisa, Italy David Marti, University of Alcalá, Spain

*Correspondence: Jae Hyun Yoon zenmake14@gmail.com

Specialty section:

This article was submitted to General Cardiovascular Medicine, a section of the journal Frontiers in Cardiovascular Medicine

> Received: 20 December 2021 Accepted: 02 February 2022 Published: 28 February 2022

Citation:

You H-S, Yoon JH, Cho SB, Choi Y-D, Kim YH, Choi W, Kang H-C and Choi SK (2022) Amiodarone-Induced Multi-Systemic Toxicity Involving the Liver, Lungs, Thyroid, and Eyes: A Case Report. Front. Cardiovasc. Med. 9:839441. doi: 10.3389/fcvm.2022.839441

Case Presentation: A 61-year-old woman visited the emergency room due to general weakness, nausea, visual disturbance, heat intolerance, and a non-productive cough. The patient had been using clopidogrel and amiodarone due to underlying atrial fibrillation. The total level of bilirubin was 0.71 mg/dL, aspartate aminotransferase was 358 U/L, alanine aminotransferase was 177 U/L, and prothrombin time was 27.1 s. Computed tomography showed diffuse increased liver intensity and scattered hyperattenuated nodular consolidations in both lungs. Transthoracic needle lung biopsy revealed fibrinoid interstitial inflammation with atypical change of type II pneumocytes and intra-alveolar foamy macrophages. In addition, the thyroid-stimulating hormone level was <0.008 µIU/mL, and free thyroxine was 4.67 ng/dL. The thyroid scan showed diffuse homogenous intake of technetium-99 m pertechnetate in both thyroid lobes. The ophthalmologic exam detected bilateral symmetrical corneal deposits in a vortex pattern. With these findings, we could diagnose amiodarone-induced hepatic, pulmonary, thyroid, and ophthalmologic toxicity. Liver function was restored after cessation of amiodarone, and thyroid function was normalized with methimazole administration. However, due to aggravated lung consolidations, systemic steroid treatment was administered, and improvement was seen 1 week after, at the follow-up exam. As her symptoms improved, she was discharged with a plan of steroid administration for 3 to 6 months.

Conclusions: This case implies the possibility of multi-systemic amiodarone toxicity. Thus, the toxicity of amiodarone to multiple organs must be monitored. Prompt cessation of the drug should be considered upon diagnosis.

Keywords: amiodarone, toxicity, liver, lung, thyroid

INTRODUCTION

Amiodarone is an iodine-containing benzofuran derivative classified as a class III antiarrhythmic drug. It is clinically used for the treatment of tachyarrhythmias, including atrial fibrillation and reentrant tachyarrhythmias (1), which is one of the most prevalent types of arrhythmia (2). However, with the increasing use of amiodarone, there have been reports of side effects to various organs, including the lungs, liver, heart, thyroid gland, eyes, skin, and the nervous system (3).

Overall incidence of adverse effects can range from 30 to 90%, and serious side effects can take place in 10 to 26% of patients (1). Pulmonary toxicity is one of the fatal adverse effects of amiodarone, with mortality estimated between 1 and 33% and incidence of approximately 10% shown in previous studies (4). Patients with amiodarone-induced pulmonary toxicity usually present with dyspnea, non-productive cough, malaise, fever, and pleuritic chest pain (5). The most fatal manifestation of pulmonary toxicity is a rapidly progressing diffuse pneumonitis with acute respiratory distress requiring mechanical ventilation with mortality as high as 50 to 100% (6).

About 24% of patients taking amiodarone showed asymptomatic elevations of serum aminotransferase levels (7). Less than 1% of patients in various studies reported developing significant drug-induced liver injury ranging from symptomatic hepatitis and micronodular liver cirrhosis to hepatic failure requiring liver transplantation (8–14).

In addition, about 14–18% of patients taking amiodarone for a long period showed thyroid dysfunction, including hypothyroidism and thyrotoxicosis (15). However, a third of Korean patients developed thyroid dysfunction, and most cases involved hypothyroidism (16). Patients with amiodaroneinduced hypothyroidism usually present with fatigue, cold intolerance, and dry skin, similar to symptoms of classic hypothyroidism (17).

The most typical symptom of amiodarone-induced ocular toxicity is corneal microdeposits, 98% of which are found after 2 months of treatment (18). Asymptomatic corneal changes are observed in 50–60% of patients, and visual disturbance is rarely reported (19).

Although much is known about amiodarone toxicity, cases of simultaneous toxicity in various organs have rarely been reported. Here, we present a novel case of multi-systemic amiodarone toxicity, involving the liver, lungs, thyroid, and eyes.

CASE REPORT

A 61-year-old woman visited the emergency room due to general weakness, nausea, visual disturbance, heat intolerance, and a non-productive cough with dyspnea, which had persisted between 3 and 6 months. The patient had underlying ischemic heart disease and paroxysmal atrial fibrillation, for which she was being treated with clopidogrel, pitavastatin, valsartan, rivaroxaban, nicorandil, diltiazem, furosemide, and amiodarone. More specifically, amiodarone was prescribed for 34 months at an initial dose of 200 mg/day for 11 months, and then due to intermittent chest discomfort with palpitation, her cardiologist increased the maintenance dose to 400 mg/day for the next 23 months. The patient was not taking any other medications, including herbal agents, and did not have a history of alcohol consumption.

The laboratory workup showed that the level of the total bilirubin was 0.71 mg/dL (reference range, 0.22-1.3), the aspartate aminotransferase level was 358 U/L (reference range, 10-37), the alanine aminotransferase level was 177 U/L (reference range, 10-37), and the prothrombin time was 1.90 International Normalized Ratio (INR) (reference range, 0.8-1.2). Enhanced computed tomography (CT) showed diffusely increased liver intensity and scattered hyper attenuated nodular consolidations in the subpleural areas of both lungs (Figures 1A,B). To evaluate the possibility of malignancy, positron emission tomography-CT (PET-CT) was performed, and multiple hypermetabolic lesions (maximal standardized uptake values 7.3, Figure 1C) were examined. To confirm the diagnosis of the lung lesions, transthoracic needle biopsy was performed, and the pathologic examination showed fibrinoid interstitial inflammation with atypical change of type II pneumocytes and intra-alveolar foamy macrophages (Figure 2). Using both the CT and biopsy findings, we could diagnose the amiodarone-induced hepatic and pulmonary toxicity.

Further, to assess the possibility of amiodarone-induced thyroid dysfunction, we examined thyroid function tests. The thyroid-stimulating hormone level was less than 0.008 uIU/mL (reference range, 0.55-4.78), free thyroxine was 4.67 ng/dL (reference range, 0.89-1.76), triiodothyronine was 1.27 ng/mL (reference range, 0.6-1.81), thyroid binding inhibitor immunoglobulin (TBII) was 18.3 IU/L (reference range, 0-1.5), anti-microsome antibody was 139.0 U/mL (reference range, 0-60), and anti-thyroglobulin antibody was 125 U/L (reference range, 0-60). The PET-CT scan of the thyroid showed no metabolic lesion (Figure 3A). The thyroid scan (technetium-99 m pertechnetate scintigraphy) showed diffuse homogenous intake of technetium-99 m pertechnetate in both thyroid lobes (Figure 3B). Anti-microsomal antibody and anti-thyroglobulin antibody may be detected in Graves' disease (anti-microsomal antibody: 69.2%, anti-thyroglobulin antibody: 23-30%) (20); furthermore, with the results of TBII and the thyroid scan results, we diagnosed our patient as having type 1 amiodarone-induced thyrotoxicosis, a form of iodine-induced hyperthyroidism caused by excessive, uncontrolled biosynthesis of thyroid hormone by autonomously functioning thyroid tissue in response to iodine load, which typically develops in underlying latent Graves' disease (21). After consultation with the endocrinology department, methimazole (20 mg for 17 days followed by 5 mg/d) was used as treatment to manage excessive thyroid hormone synthesis.

The patient persistently complained of blurred vision, and the ophthalmologic exam detected bilateral symmetrical corneal deposits in a vortex pattern (**Figure 3C**), which was compatible with amiodarone-induced vortex keratopathy.

As amiodarone toxicity was considered as the possible cause of disease, amiodarone was discontinued from the first day of admission. As there was neither extensive lung involvement nor hypoxemia, steroid treatment was not immediately initiated. However, serial follow-up chest CT scans showed aggravation

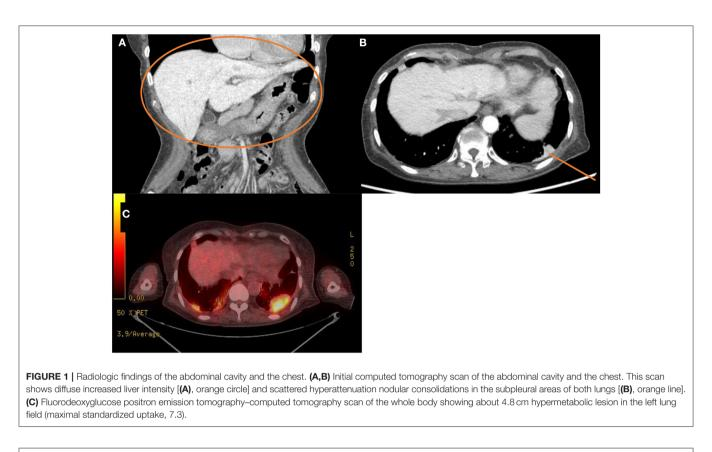

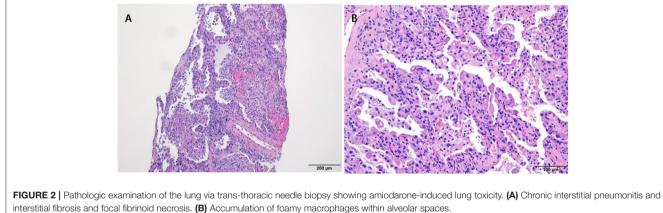

of previous lung lesions. After exclusion of lung malignancy via transthoracic needle biopsy, we decided on treatment with a systemic steroid regimen (methylprednisolone 40 mg) for pulmonary toxicity from day 29 of hospitalization. After 1 week of steroid medication, a follow-up CT showed an overall decreased extent of high attenuated subpleural mass-like consolidations and small nodules in both upper lung fields and the right middle lobe, suggesting an improved state of R/O amiodarone-induced pulmonary toxicity. After 4 months of steroid medication, a follow-up CT showed resolution of previous lung consolidations (**Figure 4A**). The laboratory examination showed that both aspartate aminotransferase and alanine aminotransferase levels were within the normal range

after cessation of amiodarone for 1 month without any treatment (**Figure 4B**). Free thyroxine and thyroid-stimulating hormone were within the normal range after 6 weeks of methimazole medication (**Figure 4C**). The patient recovered from her general weakness, cough, and hand tremor 1 month after amiodarone cessation and was discharged after most of the symptoms were resolved.

DISCUSSION

To the best of our knowledge, this is the first report demonstrating multi-systemic toxicity, involving four vital organs, induced by amiodarone. Amiodarone

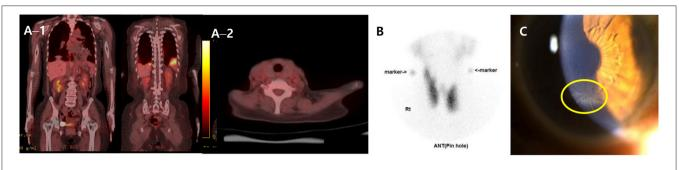

FIGURE 3 | FDG PET-CT, Thyroid scan and ophthalmologic exam. (A) FDG PET-CT scans of the whole body (A–1) and the thyroid (A–2) showing multiple hypermetabolic lesion in both lungs and no metabolic lesion in other organ including the thyroid. (B) Thyroid scan (technetium-99 m pertechnetate scintigraphy) presenting diffuse homogenous intake of technetium-99 m pertechnetate in both thyroid lobes. (C) Slit-lamp biomicroscopy showing numerous dense gray granular lines forming vortex patterns radiating from a median point at the junction of the middle and lower thirds of the cornea. FDG, fluorodeoxyglucose; PET-CT, positron emission tomography-computed tomography.

is a widely prescribed antiarrhythmic drug used to treat tachyarrhythmias, including atrial fibrillation and reentrant tachyarrhythmias of the accessory pathways. Amiodarone principally acts through multiple mechanisms, such as depressing the sinus and atrioventricular nodes and prolonging repolarization and refractoriness in the myocardium.

Amiodarone is a lipophilic drug, which accumulates mainly in adipose tissue and organs with high blood perfusion, such as the liver, lungs, and skin. Its long-term use leads to numerous adverse reactions, including photosensitivity, hypothyroidism, hyperthyroidism, hepatic dysfunction, bone marrow suppression, corneal microdeposits, and neuromotor defects (3). Due to its long biological half-life ranging up to 100 days, the drug activity may last more than 3 to 4 months after discontinuation (1).

Hepatotoxicity is a relatively uncommon adverse reaction to amiodarone. Amiodarone induces histological findings similar to alcohol-induced steatohepatitis, so differential diagnosis from alcoholic liver disease should be considered. Pathologic findings include macro- and microvesicular steatosis, Mallory bodies, polymorphonuclear leukocyte infiltration, ballooning degeneration of hepatocytes and phospholipidosis (22). The possible reason for hepatotoxicity is amiodarone, as its principal metabolite, desethylamidoarone induces production of reactive oxygen species and leads to hepatic triglyceride accumulation and microvesicular steatosis in hepatocytes (23). Pulmonary toxicity, an uncommon but serious adverse effect of amiodarone, reveals various patterns of lung involvement, including chronic interstitial pneumonia, bronchiolitis with or without organizing pneumonia, acute respiratory distress syndrome, diffuse alveolar hemorrhage, pleural effusion, and pulmonary nodules or masses. Especially, pulmonary mass and pulmonary nodules can mimic lung malignancy (24). The mechanism underlying the development of nodular pulmonary disease may be the inflammatory response to the accumulation of phospholipids in alveolar cells induced by the drug (25). Corticosteroid therapy should be considered in patients showing extensive lung involvement in imaging or those that develop hypoxemia, with a starting dose of 40 to 60 mg/day of prednisolone (26, 27). Due to the structural similarity between amiodarone and thyroid hormones, amiodarone causes thyroid dysfunction due to excessive iodine overload or due to its direct cytotoxicity to the thyroid gland (28). Amiodarone can induce both hypothyroidism and hyperthyroidism. The incidence of amiodarone-induced thyrotoxicosis is 2 to 10%, and it more commonly develops in areas of the world where iodine deficiency is common (29). The type of thyroid dysfunction caused by amiodarone treatment may depend on the presence of underlying thyroid disease or dietary iodine content (30). Moreover, amiodarone leads to drug-induced lipidosis, which leads to typical side-effects in the eyes, such as vortex keratopathy (31). Although the most common findings are corneal and lens opacities, optic neuropathy has also been reported (32). There have been reports of amiodarone toxicity to one or two vital organs. Cho et al. (33) reported a case of a 65-year-old man with amiodarone-induced hepatitis and hypothyroidism. Turk et al. (34) also reported a case of a 54year-old female with amiodarone toxicity to the skin, thyroid, and eyes.

In this study, we observed multi-systemic amiodarone toxicity involving the liver, lungs, thyroid, and eyes. The main mechanism of amiodarone-induced toxicity is known as direct cytotoxicity and immunologic reaction. Patients who have received a daily dose of 400 mg or more for more than 2 months or a lower dose for more than 2 years are considered at high risk (26). Our patient can be considered as high-risk, as she was on 400 mg/day amiodarone for nearly 2 years. The long duration and high dosage of amiodarone were combined with treatment that may interact pharmacologically with amiodarone metabolism. First of all, she had been taking a statin concurrently with amiodarone for 3 years. Many studies have reported an interaction between statins and amiodarone as the potential cause of hepatotoxicity due to inhibition of the mitochondrial enzyme CYP3A4, which metabolizes statins, by amiodarone (35-38). Additionally, the patient in this study took diltiazem, a recognized CYP3A4 inhibitor that may have jeopardized amiodarone metabolism. Furthermore, our patient showed significant improvement of

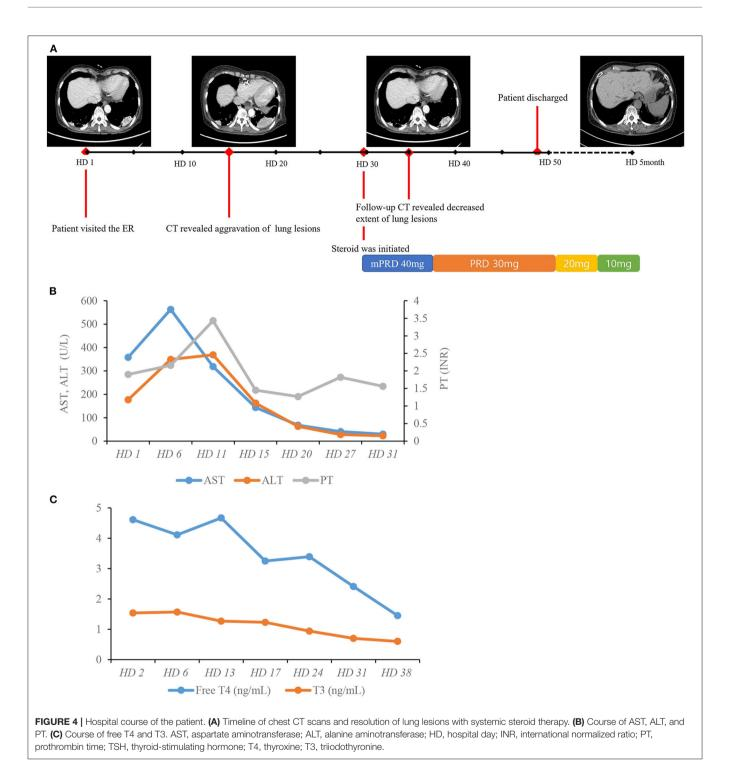

lung lesions with the use of systemic steroid therapy, suggesting the usefulness of corticosteroids in extensive lung involvement, as reported in previous studies (26, 27).

Our study has some limitations. First, although our report indicates multi-systemic amiodarone toxicity, the number of cases examined was very small. Second, the precise mechanism of amiodarone toxicity to multiple vital organs is not clearly verified. Lastly, the drug interactions associated with amiodarone metabolism, which may be the cause of amiodarone toxicity in our patient, had not been thoroughly examined. Further studies are warranted to elucidate the mechanism of multiorgan toxicity and classify high-risk patients to prevent amiodarone-induced toxicity. In conclusion, this case indicates that multi-systemic amiodarone organ toxicity is a cause of concern in high-risk patients. Amiodarone toxicity should be considered in patients receiving amiodarone with any new symptoms, because this may involve various organs. A multisystem approach to amiodarone toxicity is important, because adverse events may occur in various organs simultaneously. Guidelines for monitoring adverse events in patients taking amiodarone for a long time must be established. Once diagnosis is determined, amiodarone must be discontinued promptly, and the use of systemic steroids needs to be assessed.

DATA AVAILABILITY STATEMENT

The original contributions presented in the study are included in the article/supplementary material, further inquiries can be directed to the corresponding author/s.

REFERENCES

- Mason JW. Amiodarone. N Engl J Med. (1987) 316:455– 66. doi: 10.1056/NEJM198702193160807
- Doyle JF, Ho KM. Benefits and risks of long-term amiodarone therapy for persistent atrial fibrillation: a meta-analysis. *Mayo Clin Proc.* (2009) 84, 234–42. doi: 10.4065/84.3.234
- 3. Park HS, Kim YN. Adverse effects of long-term amiodarone therapy. *Korean J Intern Med.* (2014) 29:571. doi: 10.3904/kjim.2014.29.5.571
- Jackevicius CA, Tom A, Essebag V, Eisenberg MJ, Rahme E, Tu JV, et al. Population-level incidence and risk factors for pulmonary toxicity associated with amiodarone. *Am J Cardiol.* (2011) 108:705– 10. doi: 10.1016/j.amjcard.2011.04.024
- Dusman RE, Stanton MS, Miles WM, Klein LS, Zipes DP, Fineberg NS, et al. Clinical features of amiodarone-induced pulmonary toxicity. *Circulation*. (1990) 82:51–9. doi: 10.1161/01.CIR.82.1.51
- Iskandar SB, Abi-Saleh B, Keith RL, Byrd RP Jr, Roy TM. Amiodarone-induced alveolar hemorrhage. South Med J. (2006) 99:383–8. doi: 10.1097/01.smj.0000208971.43461.bb
- Lewis JH, Ranard RC, Caruso A, Jackson LK, Mullick F, Ishak KG, et al. Amiodarone hepatotoxicity: prevalence and clinicopathologic correlations among 104 patients. *Hepatology*. (1989) 9:679–85. doi: 10.1002/hep.1840090504
- Harris L, McKenna WJ, Rowland E, Krikler DM. Side effects and possible contraindications of amiodarone use. Am Heart J. (1983) 106:916– 23. doi: 10.1016/0002-8703(83)90016-9
- Greene HL, Graham EL, Werner JA, Sears GK, Gross BW, Gorham JP, et al. Toxic and therapeutic effects of amiodarone in the treatment of cardiac arrhythmias. J Am Coll Cardiol. (1983) 2:1114–28. doi: 10.1016/S0735-1097(83)80338-6
- Raeder EA, Podrid PJ, Lown B. Side effects and complications of amiodarone therapy. Am Heart J. (1985) 109:975–83. doi: 10.1016/0002-8703(85)90238-8
- Smith WM, Lubbe WF, Whitlock RM, Mercer J, Rutherford JD, Roche AH. Long-term tolerance of amiodarone treatment for cardiac arrhythmias. *Am J Cardiol.* (1986) 57:1288–93. doi: 10.1016/0002-9149(86)90206-7
- Heger JJ, Prystowsky EN, Jackman WM, Naccarelli GV, Warfel KA, Rinkenberger RL, et al. Amiodarone: clinical efficacy and electrophysiology during long-term therapy for recurrent ventricular tachycardia or ventricular fibrillation. N Engl J Med. (1981) 305:539–45. doi: 10.1056/NEJM198109033051002
- 13. Morady F, Sauve MJ, Malone P, Shen EN, Schwartz AB, Bhandari A, et al. Long-term efficacy and toxicity of high-dose amiodarone therapy for

AUTHOR CONTRIBUTIONS

H-SY and JY conceived and designed the study, reviewed the literature, and contributed to manuscript drafting. SBC and SKC contributed to manuscript drafting. JY reviewed the case and edited the manuscript. Y-DC reviewed the pathologic findings. YK reviewed the ophthalmologic findings. WC and H-CK contributed to interpretation of data and reviewed of the case regarding amiodaroneinduced thyrotoxicosis. All authors approved the final version to be submitted and approved the publication of the manuscript.

FUNDING

This study was supported by a grant from the Chonnam National University Hospital Biomedical Research Institute (BCRI21069) and National Research Foundation of Korea (2021R1F1A1061719).

ventricular tachycardia or ventricular fibrillation. Am J Cardiol. (1983) 52:975–9. doi: 10.1016/0002-9149(83)90515-5

- McGovern B, Garan H, Kelly E, Ruskin JN. Adverse reactions during treatment with amiodarone hydrochloride. *Br Med J.* (1983) 287:175– 80. doi: 10.1136/bmj.287.6386.175
- Tsang W, Houlden RL. Amiodarone-induced thyrotoxicosis: a review. Can J Cardiol. (2009) 25:421–4. doi: 10.1016/S0828-282X(09)70512-4
- Jin SW, Yoon HJ, Lee JM, Oh YS, Lee MY, Rho TH, et al. Incidence of amiodarone-induced thyroid dysfunction in Korean. *Korean J Med.* (2003) 64:664–9.
- Han T, Williams G, Vanderpump M. Benzofuran derivatives and the thyroid. *Clin Endocrinol.* (2009) 70:2–13. doi: 10.1111/j.1365-2265.2008.03350.x
- Ingram D, Jaggarao N, Chamberlain D. Ocular changes resulting from therapy with amiodarone. Br J Ophthalmol. (1982) 66:676– 9. doi: 10.1136/bjo.66.10.676
- Mäntyjärvi M, Tuppurainen K, Ikäheimo K. Ocular side effects of amiodarone. Surv Ophthalmol. (1998) 42:360– 6. doi: 10.1016/S0039-6257(97)00118-5
- Dham S, Anand A, Dhananjayan G, Shetty K. Microsomal and thyroglobulin antibodies in thyroid disorders. *Med J Armed Forces India*. (1995) 51:247– 50. doi: 10.1016/S0377-1237(17)30984-X
- Bartalena L, Bogazzi F, Chiovato L, Hubalewska-Dydejczyk A, Links TP, Vanderpump M. 2018 European thyroid association (ETA) guidelines for the management of amiodarone-associated thyroid dysfunction. *Eur Thyroid J.* (2018) 7:55–66. doi: 10.1159/000486957
- Raja K, Thung SN, Fiel MI, Chang C. Drug-induced steatohepatitis leading to cirrhosis: long-term toxicity of amiodarone use, seminars in liver disease. Semin Liver Dis Case Rep. (2009) 29:423–8. doi: 10.1055/s-0029-12 40011
- Fromenty B, Fisch C, Labbe G, Degott C, Deschamps D, Berson A, et al. Amiodarone inhibits the mitochondrial beta-oxidation of fatty acids and produces microvesicular steatosis of the liver in mice. *J Pharmacol Exp Ther.* (1990) 255:1371–6.
- Rodriguez-Garcia JL, Garcia-Nieto JC, Ballesta F, Prieto E, Villanueva MA, Gallardo J. Pulmonary mass and multiple lung nodules mimicking a lung neoplasm as amiodarone-induced pulmonary toxicity. *Eur J Intern Med.* (2001) 12:372–6. doi: 10.1016/S0953-6205(01)0 0127-3
- Piccione Jr W, Faber LP, Rosenberg MS. Amiodarone-induced pulmonary mass. Ann Thorac Surg. (1989) 47:918–9. doi: 10.1016/0003-4975(89)90037-4
- Wolkove N, Baltzan M. Amiodarone pulmonary toxicity. *Can Respir J.* (2009) 16:43–8. doi: 10.1155/2009/282540

- Schwaiblmair M, Berghaus T, Haeckel T, Wagner T, von Scheidt W. Amiodarone-induced pulmonary toxicity: an underrecognized and severe adverse effect? *Clin Res Cardiol.* (2010) 99:693–700. doi: 10.1007/s00392-010-0181-3
- Martino E, Bartalena L, Bogazzi F, Braverman LE. The effects of amiodarone on the thyroid. *Endocr Rev.* (2001) 22:240–54. doi: 10.1210/edrv.22.2.0427
- Bogazzi F, Bartalena L, Tomisti L, Rossi G, Brogioni S, Martino E. Continuation of amiodarone delays restoration of euthyroidism in patients with type 2 amiodarone-induced thyrotoxicosis treated with prednisone: a pilot study. *J Clin Endocrinol Metab.* (2011) 96:3374–80. doi: 10.1210/jc.2011-1678
- Danzi S, Klein I. Amiodarone-induced thyroid dysfunction. J Intensive Care Med. (2015) 30:179–85. doi: 10.1177/0885066613503278
- D'Amico DJ, Kenyon KR, Ruskin JN. Amiodarone keratopathy: drug-induced lipid storage disease. Arch Ophthalmol. (1981) 99:257-61. doi: 10.1001/archopht.1981.03930010259007
- Flach AJ, Dolan BJ, Sudduth B, Weddell J. Amiodaroneinduced lens opacities. Arch Ophthalmol. (1983) 101:1554– 6. doi: 10.1001/archopht.1983.01040020556010
- Cho YS, Han JH, Chae HB, Kim JS, Kang KM, Park SM, et al. A case of simultaneously occurred amiodarone-induced hepatitis and hypothyroidism. *Korean J Gastroenterol.* (2013) 62:59–63. doi: 10.4166/kjg.2013.62.1.59
- Turk U, Turk BG, Yilmaz SG, Tuncer E, Alioglu E, Dereli T. Amiodaroneinduced multiorgan toxicity with ocular findings on confocal microscopy. *Middle East Afr J Ophthalmol.* (2015) 22:258. doi: 10.4103/0974-9233.154411
- McKelvie PA, Dennett X. Myopathy associated with HMG-CoA reductase inhibitors (statins): a series of 10 patients and review of the literature. J Clin Neuromuscul Dis. (2002) 3:143–8. doi: 10.1097/00131402-200206000-00002

- Roten L, Schoenenberger RA, Krähenbühl S, Schlienger RG. Rhabdomyolysis in association with simvastatin and amiodarone. *Ann Pharmacother*. (2004) 38:978–81. doi: 10.1345/aph.1D498
- Wratchford P, Ponte CD. High-dose simvastatin and rhabdomyolysis. *Am J Health Syst Pharm.* (2003) 60:698–700. doi: 10.1093/ajhp/6 0.7.698
- Denus SD, Spinler SA. Amiodarone's role in simvastatinassociated rhabdomyolysis. Am J Health Syst Pharm. (2003) 60:1791–2. doi: 10.1093/ajhp/60.17.1791

Conflict of Interest: The authors declare that the research was conducted in the absence of any commercial or financial relationships that could be construed as a potential conflict of interest.

Publisher's Note: All claims expressed in this article are solely those of the authors and do not necessarily represent those of their affiliated organizations, or those of the publisher, the editors and the reviewers. Any product that may be evaluated in this article, or claim that may be made by its manufacturer, is not guaranteed or endorsed by the publisher.

Copyright © 2022 You, Yoon, Cho, Choi, Kim, Choi, Kang and Choi. This is an open-access article distributed under the terms of the Creative Commons Attribution License (CC BY). The use, distribution or reproduction in other forums is permitted, provided the original author(s) and the copyright owner(s) are credited and that the original publication in this journal is cited, in accordance with accepted academic practice. No use, distribution or reproduction is permitted which does not comply with these terms.