

SNI: Stereotactic

Original Article

Gamma knife radiosurgery for cerebellopontine angle epidermoid tumors

Amr M. N. El-Shehaby^{1,2}, Wael A. Reda^{1,2}, Khaled M. Abdel Karim^{1,3}, Reem M. Emad Eldin^{1,4}, Ahmed M. Nabeel^{1,5}

¹Gamma Knife Center Cairo, Departments of ²Neurosurgery, ³Clinical Oncology, Faculty of Medicine, Ain Shams University, ⁴Department of Radiation Oncology, National Cancer Institute, Cairo University, Cairo, ⁵Department of Neurosurgery, Faculty of Medicine, Benha University, Qalubya, Egypt

E-mail: *Amr M. N. El-Shehaby - amrelshehaby@yahoo.com; Wael A. Reda - waelareda@hotmail.com; Khaled M. Abdel Karim - khalidakm@yahoo.com; Reem M. Emad Eldin - reememad2004@yahoo.com; Ahmed M. Nabeel - brain_life_81@yahoo.com *Corresponding author

Received: 06 June 17 Accepted: 05 September 17 Published: 24 October 17

Abstract

Background: Intracranial epidermoid tumors are commonly found in the cerebellopontine angle where they usually present with either trigeminal neuralgia or hemifacial spasm. Radiosurgery for these tumors has rarely been reported. The purpose of this study is to assess the safety and clinical outcome of the treatment of cerebellopontine epidermoid tumors with gamma knife radiosurgery.

Methods: This is a retrospective study involving 12 patients harboring cerebellopontine angle epidermoid tumors who underwent 15 sessions of gamma knife radiosurgery. Trigeminal pain was present in 8 patients and hemifacial spasm in 3 patients. All cases with trigeminal pain were receiving medication and still uncontrolled. One patient with hemifacial spasm was medically controlled before gamma knife and the other two were not. Two patients had undergone surgical resection prior to gamma knife treatment. The median prescription dose was 11 Gy (10–11 Gy). The tumor volumes ranged from 3.7 to 23.9 cc (median 10.5 cc).

Results: The median radiological follow up was 2 years (1–5 years). All tumors were controlled and one tumor shrank. The median clinical follow-up was 5 years. The trigeminal pain improved or disappeared in 5 patients, and of these, 4 cases stopped their medication and one decreased it. The hemifacial spasm resolved in 2 patients who were able to stop their medication. Facial palsy developed in 1 patient and improved with conservative treatment. Transient diplopia was also reported in 2 cases.

Conclusion: Gamma knife radiosurgery provides good clinical control for cerebellopontine angle epidermoid tumors.

Key Words: Cerebellopontine, epidermoid, gamma knife, radiosurgery

Access this article online Website: www.surgicalneurologyint.com DOI: 10.4103/sni.sni_206_17 Quick Response Code:



This is an open access article distributed under the terms of the Creative Commons Attribution-NonCommercial-ShareAlike 3.0 License, which allows others to remix, tweak, and build upon the work non-commercially, as long as the author is credited and the new creations are licensed under the identical terms.

For reprints contact: reprints@medknow.com

How to cite this article: El-Shehaby AM, Reda WA, Abdel Karim KM, Emad Eldin RM, Nabeel AM. Gamma knife radiosurgery for cerebellopontine angle epidermoid tumors. Surg Neurol Int 2017;8:258.

http://surgicalneurologyint.com/Gamma-knife-radiosurgery-for-cerebellopontine-angle-epidermoid-tumors/

INTRODUCTION

Intracranial epidermoid tumors are commonly found in the cerebellopontine angle,[18,32,43] with 40% occurring in this location.^[22] They commonly present with hyperactive cranial nerve dysfunction, namely trigeminal neuralgia and hemifacial spasm.^[44] It is believed that irritant chemical agents contained in the epidermoid tumor might cause toxic effects on the nerve root with disintegration of the myelin sheaths.[23,40] Although surgery is the mainstay of treatment and potentially curative, there are portions of the tumor capsule that are densely adherent to critical neurovascular structures making its removal without resulting in morbidity a challenging task. The capsule of epidermoid tumors is composed of keratinizing stratified squamous epithelium, which is similar to the squamous epithelium found in craniopharyngiomas. Because radiosurgery has been successfully used in craniopharyngiomas, the same can be expected with epidermoid tumors. Inducing cell death in the tumor capsule would result in reduction of debris accumulation inside these tumors stopping growth.

Recently, radiosurgery has emerged as a treatment option for cerebellopontine epidermoid tumors. Very few have reported on the radiosurgical treatment of these tumors. The purpose of this study was to assess the safety and clinical outcome of the treatment of cerebellopontine epidermoid tumors with gamma knife radiosurgery.

PATIENTS AND METHODS

This is a retrospective study involving 12 patients harboring cerebellopontine angle epidermoid tumors that were treated between May 2008 and November 2013. A single session was conducted in 9 patients. Volume-staged radiosurgery was done in 3 patients due to

Table 1: Treatment parameters

large tumor size; it was a two-staged treatment in these 3 patients. The interval between the treatment stages was 3 months.

The Leksell stereotactic head frame was attached to the patient's head using local anesthesia (model G, Elekta AB). Imaging was based on contrast-enhanced T1-weighted sequences plus T2-weighted magnetic resonance (MR) sequences with 1.6-mm slice thickness high-resolution 1.5-T magnetic resonance using imaging (MRI) (Genesis Sigma, General Electric). Stereotactic images were imported into the GammaPlan workstation (Elekta AB). The treatment was carried out using the Gamma Knife Model C and Gamma Knife PERFEXION (Elekta Instruments, Inc.). The target volume was drawn in all the MRI slices. We selected a prescription dose of 11 Gy or less to keep the dose to the adjacent brainstem below the 12 Gy toxicity threshold.

The median prescription dose was 11 Gy (10–11 Gy). The tumor volumes ranged from 3.7 to 23.9 cc (median 10.5 cc). The median treated target volume (i.e., the target volume/treatment) was 7.6 cc, taking in consideration the target volumes in the staged treatment cases [Table 1]. The median radiological follow-up was 2 years (range 1–5 years). The median clinical follow-up was 5 years (range 1–7 years) performed via communications with the patients' treating physicians.

Imaging follow-up examinations using contrast-enhanced MRI were carried out at 6-monthly intervals for the first 2 years and then annually thereafter. Additional imaging was obtained when a patient developed new symptoms or experienced worsening of any preexisting symptoms.

Every patient's history and clinical examination findings were recorded and compared with those documented prior to treatment. Radiological follow-up was undertaken by performing contrast-enhanced MRI. In addition to imaging,

Patient no.	Treated target volume (cc)	Prescription dose (Gy)	Prescription isodose (%)	No. of shots	Collimator sizes (mm)	Conformity index	
1	23.9	10	50	20	8, 14	1.17	
2	6.8	11	50	14	8, 14	1.22	
3	22	11	50	15	14, 18	1.44	
4	9.7	11	50	13	8, 14	1.37	
5	7.1	11	50	12	8, 14	1.58	
6	9.7	11	50	14	14	1.6	
7	7, 8.5 [§]	11, 11	50, 50	11, 12	(14) - (14, 18)	1.32, 1.5	
8	11.3	11	50	11	18	1.56	
9	6.8	11	50	9	14	1.63	
10	7, 10.7§	11, 11	60, 50	11, 32	(14) - (4, 8, 16)	1.64, 1.28	
11	7.6, 5.7 [§]	11, 11	50	27, 20	(B, 4, 8) - (4, 8, 16)	1.27, 1.3	
12	3.7	11	50	26	4, 8, 16	1.4	

Patients no. I to 9 and 10 (first stage) were treated with Gamma Knife Model C. Patients no. 10 (second stage), I I and 12 were treated with Gamma Knife Perfexion. B Blocked collimator. [§]Volume-staged gamma knife treatment

Surgical Neurology International 2017, 8:258

an audiometry with speech discrimination score was performed at every follow-up to assess the hearing status due to the presence of the hearing apparatus (cochlear nerve and cochlea) in the tumor vicinity.

The trigeminal pain after gamma knife treatment at the last clinical follow-up was assessed and classified according to the Barrow Neurosurgical Institute (BNI) score.^[30] After gamma knife treatment the trigeminal pain with BNI scores I, II, and IIIa were considered as "controlled," IIIb was considered as "partially controlled," and IV and V were considered as "uncontrolled."

RESULTS

Patient demographics

The patients were 23-50 years (median 35 years) of age. There were 9 males and 3 females. Two patients underwent previous surgery. One had been operated twice and recurred for the third time (the first time after 2 years and the second after 3 years). The other had a residual tumor after surgery. The remaining 10 patients were diagnosed based on MRI radiological features. Hyperactive cranial nerve dysfunction (trigeminal neuralgia or hemifacial spasm) was present in 9 patients (9/12, 75%). This was in the form of trigeminal pain in 8 patients (8/12, 67%) and hemifacial spasm in 3 patients (3/12, 25%). Among these 9 patients, 2 had combined trigeminal pain and hemifacial spam (2/12, 17%) and 1 patient had hemifacial spasm only (1/12, 8%). All cases with trigeminal pain were receiving medication and still uncontrolled. One patient with hemifacial spasm was medically controlled before gamma knife and the other two were not [Table 2].

Table 2: Patient demographics

Treatment outcome [Table 3]

Hyperactive cranial nerve dysfunction improved or resolved in 5 out of 9 patients (56%). The trigeminal pain was controlled in 5 out of 8 (63%) patients, and of these, 4 cases stopped their medication and 1 decreased it. The hemifacial spasm resolved in 2 of 3 (67%) patients who were able to stop their medication. The two patients who had combined trigeminal pain and hemifacial spasm showed resolution of their symptoms and were able to stop all medication. The median time to pain improvement was 9 months (6–14 months).

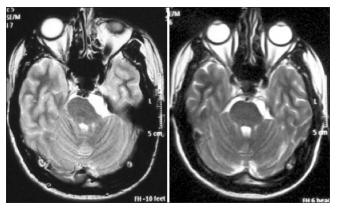

Figure 1:A 28-year-old male presented with left V2,V3 trigeminal neuralgia (BNI IV) for 2 years which had become unresponsive to medication. MRI T2-weighted image (left) showed he had a left cerebellopontine angle epidermoid 6.8 cc in volume. The tumor was treated with 11 Gy to the 50% isodose. At 6-month follow-up, the tumor shrank and the patient's trigeminal pain improved (BNI IIIa) and he was able to decrease his medication. One year later, however, his trigeminal pain had recurred (BNI IIIb). At 5 years, the tumor was still under control (right)

Patient no.	Sex Age Previous surgery (no. of Clinical presentation surgeries)		Clinical presentation	Medical control (TN/HFS)	Duration of TN/ HFS (months)	
1	М	38		Diminished hearing	NA	NA
2	Μ	28		Trigeminal pain	No	24
3	Μ	47	Tumor resection (2)-recurrence	Trigeminal pain Facial numbness Diminished hearing	No	36
4	Μ	23		Meningism Ataxia	NA	NA
5	F	27	Tumor resection (1)-residual	Trigeminal pain	No	36
6	F	27		Hemifacial spasm	Yes	4
7	Μ	29		Diplopia (Abducent nerve palsy)	NA	NA
8	Μ	46	Neurectomies for facial pain (6)	Trigeminal pain	No	96
9	Μ	39		Trigeminal pain Hemifacial spasm	No	12
10	F	28		Trigeminal pain Hemifacial spasm	No	3
11	Μ	33		Trigeminal pain	No	12
12	Μ	50		Trigeminal pain	No	8

TN: Trigeminal neuralgia, HFS: Hemifacial spasm, NA: Not applicable (no trigeminal pain before gamma knife treatment)

Table 3: Clinical and radiological treatment outcome

Patient no.	Clinical presentation	BNI score after gamma knife	Time to pain improvement (months)	-	Clinical follow-up duration (years)	Radiological outcome	Radiological follow-up duration (years)	Complications (Timing)
1	Diminished hearing (non-serviceable)	NA	NA	Non-serviceable (same)	1.3	Stable	1.3	
2	Trigeminal pain	IIIb	PC	Serviceable	7.3	Shrank	5.4	
3	Trigeminal pain Facial numbness Diminished hearing	IV	UC	Serviceable	6.7	Stable	1.3	
4	Meningism Ataxia	NA	NA	Serviceable	6.6	Stable	1.0	
5	Trigeminal pain	II (C)	6	Serviceable	6.4	Stable	1.1	
6	Hemifacial spasm	NA	NA		5.9	Stable	2.0	
7	Diplopia (Abducent nerve palsy)	NA	NA	Non-serviceable (worse)	5.2	Stable	1.3	Transient facial palsy (after 9 months)
8	Trigeminal pain	IV	UC	Serviceable	5.1	Stable	4.6	
9	Trigeminal pain Hemifacial spasm	I (C)	14	Serviceable	3.7	Stable	3.1	Transient diplopia (after 37 months)
10	Trigeminal pain Hemifacial spasm	I (C)	11	Serviceable	3.7	Stable	3.6	
11	Trigeminal pain	IIIa (C)	9	Serviceable	2.8	Stable	1.9	Transient diplopia (after 10 months)
12	Trigeminal pain	I (C)	8	Serviceable	1.5	Stable	1.5	

NA: Not applicable (no trigeminal pain before gamma knife treatment), C: Controlled trigeminal pain (BNI I, II, IIIa), PC: Partially controlled trigeminal pain (BNI IIIb), UC: Uncontrolled trigeminal pain (BNI IV and V)

Trigeminal pain was partially controlled in 1 patient and was uncontrolled in 2 patients. The duration of symptoms before treatment was 2–8 years. The first patient had initial pain improvement at 6 months which recurred at 1 year (BNI IIIb) [Figure 1]. The other 2 patients did not experience any improvement in their pain after treatment. One patient was initially a tumor recurrence after two previous operations at the time of gamma knife treatment. He underwent reoperation 4 years after gamma knife treatment because of unresolved trigeminal pain. His facial pain improved after surgery but he developed bothersome facial numbness. The other patient had undergone six neurectomies before treatment.

Hemifacial spasm was uncontrolled in 1 patient. He presented 4 months after onset of his symptoms. There was initial improvement of spasm at 6 months and was even able to stop his medication. The hemifacial spasm recurred at 18 months.

Ten patients had serviceable hearing before treatment. All 10 patients retained serviceable hearing after treatment. One patient who had nonserviceable hearing before treatment developed further worsening of his hearing and eventually became deaf at 2-year follow-up. This was a patient who had a large tumor that was treated by volume-staging. All tumors were radiologically controlled. One tumor shrank and the others remained stable.

Complications

One patient developed transient facial nerve palsy (House-Brackmann Grade 3) at 8 months after treatment. It improved with conservative treatment to Grade 2 approximately 6 months later. Transient diplopia developed in 2 patients 10 and 37 months after treatment.

DISCUSSION

Epidermoid tumors are typically benign lesions that commonly occur in cerebellopontine angle. They usually present with hyperactive cranial nerve dysfunction, mainly trigeminal neuralgia and hemifacial spasm. The incidence of trigeminal neuralgia in patients with cerebellopontine epidermoid tumors is reported to vary from 0 to 77%,^[6,7,12,14,18,21,25,33,35,39,42] whereas the incidence of hemifacial spasm ranges from 0 to 13%.^[5,18,22,23,36,43] A combination of ipsilateral trigeminal neuralgia and hemifacial spasm has also been reported.^[10,16,26] The incidences of trigeminal neuralgia and hemifacial spasm in the current study were within the reported ranges [8/12 (67%) and 1/12 (8%), respectively]. We also had 2 patients with combined trigeminal neuralgia and hemifacial spasm.

Surgery

Surgery remains the primary treatment option of cerebellopontine angle epidermoid tumors. The controversy has been whether to proceed with radical tumor resection or subtotal/near total resection. Radical resection should involve removal of the tumor capsule that has tumor cells, which desquamate giving rise to the cyst contents.^[37] Obviously, total removal is the ideal option as

Surgical Neurology International 2017, 8:258

it is thought to reduce recurrence but it may be associated with an increased incidence of morbidity. This is because there are portions of the tumor capsule that are adherent to the adjacent neurovascular structures making complete tumor removal extremely difficult without significant complications and morbidity.[3,8,12,20,35,36,43] Moreover, the capsule is often translucent and difficult to distinguish from the arachnoid of the posterior fossa.^[37] On the other hand, subtotal removal may yield better surgical outcome but is thought to be associated with higher rates of recurrence. Consequently, some authors have promoted radical tumor resection to prevent recurrence,^[3,43] whereas others have advocated a more conservative approach to minimize operative morbidity and mortality.[8,20,36,42,45] Other authors have doubted that the degree of tumor resection contributed to the risk of recurrence.^[2,37]

Previous studies have reported recurrence of epidermoid tumors to occur from 1 year to several years after surgery in up to 26% of the cases, even with complete tumor removal.^[3,4,11,18,37] Some authors have suggested reasons for early recurrence such as accelerated proliferation induced by spillage of cyst contents,^[31] carcinomatous transformation,^[1,9,13,19,24,28] or a large number of residual clonal cells.^[27] In the current series we had one case of tumor recurrence after surgery that had undergone surgery twice and both times there was no histopathological or radiological evidence of malignancy, yet recurrence was observed after 2 then 3 years. The fact that these tumors are actively growing and will progress over time if left untreated.

Gamma Knife results

Gamma knife radiosurgery for cerebellopontine angle epidermoid tumors has rarely been reported. Kida *et al.*^[17] reported on 7 cases and Vasquez *et al.*^[41] reported on 3 cases. To our knowledge, the current study is the largest case series to report on radiosurgery for cerebellopontine angle epidermoid tumors.

Previous gamma knife reports have indicated complete trigeminal pain or hemifacial spasm relief or improvement in all treated cases.^[17,41] Although the current study had a similar follow-up period as the other reports of 57 months, our results were inferior regarding clinical outcome. This may be explained by the lower prescription doses and larger tumor volumes given in the current series, as larger tumors are expected to cause more nerve compression as well as irritation to a greater length of cranial nerve; hence, the hyperactive nerve dysfunction in these cases would be more resistant to treatment. Furthermore, two cases that did not show any improvement were already resistant to treatment before gamma knife, with one case having had two previous surgeries and one case had undergone several neurectomies. Moreover, Vasquez et al., in two of their patients, gave an additional booster dose to the trigeminal nerve.^[41] The explanation for clinical improvement

was suggested to be because of nerve radiosurgical decompression.^[17] Another possible reason may be neuromodulatory effect of radiation on the nerve.^[29]

Radiological tumor control was reported in all cases in the current series as with other series in all cases.^[17,41] Kida *et al.* even reported tumor shrinkage in two cases.^[17] Similarly, we observed tumor shrinkage in one case, yet the majority of cases showed unchanged tumor size. It would make more sense for tumor size to remain unchanged after gamma knife treatment because the cyst content is non-living debris with keratin and cholesterol. The possible explanation for tumor shrinkage in these cases would be cyst leakage and minor content spillage.

Complications

Kida et al. reported 1 patient who developed permanent diplopia and another who had hearing loss after gamma knife treatment. In the current study, we had two cases of transient diplopia and one case of hearing loss. We reported one case of facial nerve palsy after treatment, which was not observed in any of the previous series. In this case, it was a transient occurrence and facial nerve function eventually improved. This was unusual because of the lower dose used compared to the other studies. There is the possibility that the patient had undergone volume-staged treatment so the facial nerve supposedly received radiation twice. Yet, no facial nerve dysfunction was observed in the other two volume-staged cases. In our opinion, it may be related to individual patient radiosensitivity, the length of facial nerve irradiated in the cerebellopontine angle, or the position of the hotspot inside the tumor.

Surgical series have reported the incidence of postoperative facial nerve palsy to be up to 20%,^[15,18,38] and the incidence of postoperative ocular nerve palsy to be up to 20% also.^[11,15,18,34,38] The incidence of transient facial nerve palsy (one case) and ocular nerve palsy (two cases) in the current study was 8 and 17%, respectively, which was not significantly different from surgery. Yet, surgery carries other risks not present with gamma knife treatment such as bulbar palsy, ataxia, motor weakness, cerebrospinal fluid leak, and meningitis [Table 4]. Moreover, hearing deterioration was reported to occur in up to 27% of surgical series yet only reported in one case in the current series.

Study limitations

The main limitation of this study is the relatively short radiological follow-up compared to similar studies. The short follow-up does not allow differentiation from natural history. However, we could clinically follow-up all the patients by phone for a relatively long-term period to establish clinical efficacy.

Although surgery remains the gold standard for the treatment of cerebellopontine angle epidermoid tumors, we suggest gamma knife may have a role in small

Ishio //: Kocont coroh	allanantina anali	a onidormoid	CIILUICO	corios in litoraturo
Table 4: Recent cereb	σποροπιτικό απαι	ο οριάσι πισιά	sururca	301103 III III010IUI0
			· · · · · · · · · · · · · · · · · · ·	

Surgical series	Total no. of	Total tumor	or recur val rence (%)	New	New postoperative cranial nerve deficit					Postoperative complications				Hyperact dysfunctio	Mean follow-	
	patients	removal (%)		III and IV (%)	V (%)	VI (%)	VII (%)	VIII (%)		Meni ngitis			%	TN impro vement (%)	HFS impro vement (%)	up (yrs)
Kobata, 2002 ^[18]	30	17 (57)	2 (7)	3 (10)	18 (60)	6 (20)	6 (20)	8 (27)	3 (10)	3	1	4	27	28/28 (100)	2/2 (100)	11.5
Schroeder, 2004 ^[38]	8	8 (100	0	0	1 (13)	1 (13)	1 (13)	1 (13)	0	0	0	0	0	NA	NA	3.8
Safavi- Abbasi, 2008 ^[34]	12	9 (75)	0	0	0	0	1 (8)	0	1 (8)	0	1	1	17	2/3 (67)	2/4 (50)	2
Schiefer, 2008 ^[37]	24	13 (54)	6 (25)	0	0	0	0	2 (8)	0	2	1	1	17	5/10 (50)	0	4.2
Gopala krishnan, 2014 ^[11]	50	11 (22)	13 (26)	0	0	0	2 (4)	0	2 (4)	1	2	1	8	10/13 (77)	3/4 (75)	9.4
Hasegawa, 2015 ^[15]	22	18 (82)	0	0	0	1 (5)	1 (5)	0	2 (9)	0	0	4	18	11/13 (85)	5/6 (83)	2

*Hydrocephalus, hemiparesis, ataxia, nystagmus, TN: Trigeminal Neuralgia, HFS: Hemifacial Spasm, NA: No available data

symptomatic tumors, residual tumors, or as an alternative when surgery cannot be performed.

CONCLUSION

Gamma knife radiosurgery provides long-term symptomatic relief for the hyperactive nerve dysfunction associated with these tumors. The minimal and acceptable complications make gamma knife radiosurgery a safe treatment option for cerebellopontine angle epidermoid tumors. Future prospective long-term studies should be conducted, preferably with controls, to further substantiate the efficacy.

Disclosure

The authors report no conflict of interest concerning the materials or methods used in this study or the findings specified in this paper.

Financial support and sponsorship Nil.

Conflicts of interest

All authors certify that they have no affiliations with or involvement in any organization or entity with any financial interest (such as honoraria; educational grants; participation in speakers' bureaus; membership, employment, consultancies, stock ownership, or other equity interest; and expert testimony or patent-licensing arrangements), or non-financial interest (such as personal or professional relationships, affiliations, knowledge or beliefs) in the subject matter or materials discussed in this manuscript.

Ethical approval

All procedures performed in studies involving human participants were in accordance with the ethical standards

of the institutional and/or national research committee and with the 1964 Helsinki declaration and its later amendments or comparable ethical standards.

Informed consent

Informed consent was obtained from all individual participants included in the study.

REFERENCES

- Abramson RC, Morawetz RB, Schlitt M. Multiple Complications from an Intracranial Epidermoid Cyst: Case Report and Literature Review. Neurosurgery 1989;24:574-8.
- Ahmed I, Auguste KI, Vachhrajani S, Dirks PB, Drake JM, Rutka JT. Neurosurgical Management of Intracranial Epidermoid Tumors in Children. Clinical Article. J Neurosurg Pediatr 2009;4:91-6.
- Altschuler EM, Jungreis CA, Sekhar LN, Jannetta PJ, Sheptak PE. Operative Treatment of Intracranial Epidermoid Cysts and Cholesterol Granulomas: Report of 21 Cases. Neurosurgery 1990;26:606-13; discussion 14.
- Alvord EC Jr. Growth Rates of Epidermoid Tumors. Ann Neurol 1977;2:367-70.
- Auger RG, Piepgras DG. Hemifacial Spasm Associated with Epidermoid Tumors of the Cerebellopontine Angle. Neurology 1989;39:577-80.
- Barker FG, 2nd, Jannetta PJ, Babu RP, Pomonis S, Bissonette DJ, Jho HD. Long-Term Outcome after Operation for Trigeminal Neuralgia in Patients with Posterior Fossa Tumors. J Neurosurg 1996;84:818-25.
- Berger MS, Wilson CB. Epidermoid Cysts of the Posterior Fossa. J Neurosurg 1985;62:214-9.
- deSouza CE, deSouza R, da Costa S, Sperling N, Yoon TH, Abdelhamid MM. Sharma RR, Goel A, Cerebellopontine Angle Epidermoid Cysts: A Report on 30 Cases. J Neurol Neurosurg Psychiatry 1989;52:986-90.
- Fox H, South EA. Squamous Cell Carcinoma Developing in an Intracranial Epidermoid Cyst (Cholesteatoma). J Neurol Neurosurg Psychiatry 1965;28:276-81.
- 10. Gardner WJ. Trigeminal Neuralgia. Clin Neurosurg 1968;15:1-56.
- Gopalakrishnan CV, Ansari KA, Nair S, Menon G. Long Term Outcome in Surgically Treated Posterior Fossa Epidermoids. Clin Neurol Neurosurg 2014;117:93-9.
- Guidetti B, Gagliardi FM. Epidermoid and Dermoid Cysts. Clinical Evaluation and Late Surgical Results. J Neurosurg 1977;47:12-8.

Surgical Neurology International 2017, 8:258

- Haig PV. Primary Epidermoids of the Skull Including a Case with Malignant Change. Am J Roentgenol Radium Ther Nucl Med 1956;76:1076-80.
- Hamel E, Frowein RA, Karimi-Nejad A. Intracranial Intradural Epidermoids and Dermoids. Surgical Results of 38 Cases. Neurosurg Rev 1980;3:215-9.
- Hasegawa M, Nouri M, Nagahisa S, Yoshida K, Adachi K, Inamasu J, et al. Cerebellopontine Angle Epidermoid Cysts: Clinical Presentations and Surgical Outcome. Neurosurg Rev 2016;39:259-66; discussion 66-7.
- Iwasaki K, Kondo A, Otsuka S, Hasegawa K, Ohbayashi T. Painful Tic Convulsif Caused by a Brain Tumor: Case Report and Review of the Literature. Neurosurgery 1992;30:916-9.
- Kida Y, Yoshimoto M, Hasegawa T, Fujitani S. [Radiosurgery of Epidermoid Tumors with Gamma Knife: Possiblility of Radiosurgical Nerve Decompression]. No Shinkei Geka 2006;34:375-81.
- Kobata H, Kondo A, Iwasaki K. Cerebellopontine Angle Epidermoids Presenting with Cranial Nerve Hyperactive Dysfunction: Pathogenesis and Long-Term Surgical Results in 30 Patients. Neurosurgery 2002;50:276-85; discussion 85-6.
- Lewis AJ, Cooper PW, Kassel EE, Schwartz ML. Squamous Cell Carcinoma Arising in a Suprasellar Epidermoid Cyst. Case Report. J Neurosurg 1983;59:538-41.
- Lunardi P, Missori P, Gagliardi FM, Fortuna A. Long-Term Results of the Surgical Treatment of Spinal Dermoid and Epidermoid Tumors. Neurosurgery 1989;25:860-4.
- Maccarty CS, Leavens ME, Love JG, Kernohan JW. Dermoid and Epidermoid Tumors in the Central Nervous System of Adults. Surg Gynecol Obstet 1959;108:191-8.
- Mohanty A, Venkatrama SK, Rao BR, Chandramouli BA, Jayakumar PN, Das BS. Experience with Cerebellopontine Angle Epidermoids. Neurosurgery 1997;40:24-9; discussion 29-30.
- Nagata S, Matsushima T, Fujii K, Fukui M, Kuromatsu C. Hemifacial Spasm Due to Tumor, Aneurysm, or Arteriovenous Malformation. Surg Neurol 1992;38:204-9.
- 24. Netsky MG. Epidermoid Tumors. Review of the Literature. Surg Neurol 1988;29:477-83.
- 25. Obrador S, Lopez-Zafra JJ. Clinical Features of the Epidermoids of the Basal Cisterns of the Brain. J Neurol Neurosurg Psychiatry 1969;32:450-4.
- Otsuka S, Nakatsu S, Matsumoto S, Sato S, Motozaki T, Ban S, et al. Epidermoid Tumor Presenting with Trigeminal Neuralgia and Ipsilateral Hemifacial Spasm: A Case Report. Nihon Geka Hokan 1989;58:245-9.
- Parikh S, Milosevic M, Wong CS, Laperriere N. Recurrent Intracranial Epidermoid Cyst Treated with Radiotherapy. J Neurooncol 1995;24:293-7.
- Pikis S, Margolin E. Malignant Transformation of a Residual Cerebellopontine Angle Epidermoid Cyst. J Clin Neurosci 2016 [Epub ahead of print].
- Regis J. Radiosurgery as Neuromodulation Therapy! Acta Neurochir Suppl 2013;116:121-6.

- Rogers CL, Shetter AG, Fiedler JA, Smith KA, Han PP, Speiser BL. Gamma Knife Radiosurgery for Trigeminal Neuralgia: The Initial Experience of the Barrow Neurological Institute. Int J Radiat Oncol Biol Phys 2000;47:1013-9.
- Rothberg S, Crounse RG, Lee JL. Glycine-C-14-Incorporation into the Proteins of Normal Stratum Corneum and the Abnormal Straum Corneum of Psoriasis. J Invest Dermatol 1961;37:497-505.
- Rubin G, Scienza R, Pasqualin A, Rosta L, Da Pian R. Craniocerebral Epidermoids and Dermoids. A Review of 44 Cases. Acta Neurochir (Wien) 1989;97:1-16.
- Sabin HI, Bordi LT, Symon L. Epidermoid Cysts and Cholesterol Granulomas Centered on the Posterior Fossa: Twenty Years of Diagnosis and Management. Neurosurgery 1987;21:798-805.
- Safavi-Abbasi S, Di Rocco F, Bambakidis N, Talley MC, Gharabaghi A, Luedemann W, et al. Has Management of Epidermoid Tumors of the Cerebellopontine Angle Improved? A Surgical Synopsis of the Past and Present. Skull Base 2008;18:85-98.
- Salazar J, Vaquero J, Saucedo G, Bravo G. Posterior Fossa Epidermoid Cysts. Acta Neurochir (Wien) 1987;85:34-9.
- Samii M, Tatagiba M, Piquer J, Carvalho GA. Surgical Treatment of Epidermoid Cysts of the Cerebellopontine Angle. J Neurosurg 1996;84:14-9.
- Schiefer TK, Link MJ. Epidermoids of the Cerebellopontine Angle: A 20-Year Experience. Surg Neurol 2008;70:584-90; discussion 90.
- Schroeder HW, Oertel J, Gaab MR. Endoscope-Assisted Microsurgical Resection of Epidermoid Tumors of the Cerebellopontine Angle. J Neurosurg 2004;101:227-32.
- Talacchi A, Sala F, Alessandrini F, Turazzi S, Bricolo A. Assessment and Surgical Management of Posterior Fossa Epidermoid Tumors: Report of 28 Cases. Neurosurgery 1998;42:242-51.
- Tartaro S, Stroffolini F, Lepore M. The Importance of Etiology for the Successful Treatment of Secondary Trigeminal Neuralgia. Reviews of Some Clinical Cases. J Med 1979;10:121-8.
- Vasquez JA, Fonnegra JR, Diez JC, Fonnegra A. Treatment of Epidermoid Tumors with Gamma Knife Radiosurgery: Case Series. Surg Neurol Int 2016;7:S116-20.
- Vinchon M, Pertuzon B, Lejeune JP, Assaker R, Pruvo JP, Christiaens JL. Intradural Epidermoid Cysts of the Cerebellopontine Angle: Diagnosis and Surgery. Neurosurgery 1995;36:52-6; discussion 56-7.
- Yamakawa K, Shitara N, Genka S, Manaka S, Takakura K. Clinical Course and Surgical Prognosis of 33 Cases of Intracranial Epidermoid Tumors. Neurosurgery 1989;24:568-73.
- Yasargil MG, Abernathey CD, Sarioglu AC. Microneurosurgical Treatment of Intracranial Dermoid and Epidermoid Tumors. Neurosurgery 1989;24:561-7.
- Yawn RJ, Patel NS, Driscoll CL, Link MJ, Haynes DS, Wanna GB, et al. Primary Epidermoid Tumors of the Cerebellopontine Angle: A Review of 47 Cases Otol Neurotol 2016;37:951-5.