DOI: 10.1002/ccr3.5926

CASE REPORT

Orbital inflammatory disease following mRNA SARS-CoV-2 vaccine

Solange Grunenwald¹ | Gabriel Lethellier² | Philippe Imbert^{1,3} | Céline Dekeister^{1,4} | Philippe Caron¹

¹Multidisciplinary Thyroid-Eye Outpatient Clinic, Department of Endocrinology and Metabolic Disease, Cardio-Vascular and Metabolic Unit, CHU Larrey (University Hospital Centre), Toulouse, France

²Department of Ophthalmology, CH intercommunal Castres-Mazamet, Castres, France

³Ophthalmologist, Centre de Consultations La Croix du Sud, Quint-Fonsegrives, France

⁴Department of Plastic and Maxillofacial Surgery, Hôpital Pierre-Paul Riquet, Toulouse, France

Correspondence

Philippe Caron, Service d'Endocrinologie, Maladies Métaboliques et Nutrition, Pôle Cardio-Vasculaire et Métabolique, Hôpital Larrey, CHU Toulouse, 24 chemin de Pouvourville, TSA 30030, 31059 Toulouse, France. Email: caron.p@chu-toulouse.fr

Funding information

This research did not receive any specific grant or support from any funding agency in the public, commercial, or not-for-profit sector

Abstract

A 65-year-old woman reported orbital symptoms two days after her first dose and presented exacerbation of signs after the second dose of BNT162b2 mRNA vaccine. The temporal relationship between the COVID-19 vaccination and orbital symptoms suggests a probable link between SARS-CoV-2 mRNA vaccine and this orbital inflammatory disease.

K E Y W O R D S

ASIA, COVID-19, orbital inflammatory disease, orbitopathy, SARS-CoV-2, side effects, vaccines

1 | INTRODUCTION

SARS-CoV-2 vaccination campaigns document a satisfactorily high protection profile against COVID-19 infection. SARS-CoV-2 vaccines do have adverse effects that are generally well tolerated. Immune-related reactions including induction or reactivation of autoimmune diseases have been reported such as Guillain–Barre syndrome, thrombocytopenic purpura, myocarditis, arthritis, systemic lupus erythematosus, rheumatoid arthritis, and autoimmune thyroid diseases (Graves' disease, Hashimoto's thyroiditis).^{1,2} To our knowledge, no case of active thyroid eye disease or orbital inflammatory disease has been reported to date following the SARS-CoV-2 vaccination.

This study presents the first description of an orbital inflammatory disease following mRNA SARS-CoV-2 vaccination.

2 | PATIENT

The patient is a 65-year-old Caucasian female and nonsmoker with a medical history of subtotal resection of the right lobe of the thyroid gland due to toxic adenoma in 2003, seropositive rheumatoid arthritis in 2014, and

This is an open access article under the terms of the Creative Commons Attribution-NonCommercial-NoDerivs License, which permits use and distribution in any medium, provided the original work is properly cited, the use is non-commercial and no modifications or adaptations are made. © 2022 The Authors. *Clinical Case Reports* published by John Wiley & Sons Ltd. WILEY^{_____}Clinical Case Reports _____

amnesic stroke in 2017. She was treated chronically with levothyroxine (50 micrograms/day).

Eye symptoms and clinical signs developed two days after the first dose of the BNT162b2 mRNA COVID-19 vaccine (Pfizer Laboratory). She complained of tearing, eye irritation, conjunctival redness, peri-orbital swelling with spontaneous hematoma of the lower right eyelid, visual changes with bilateral ocular proptosis and predominantly right exophthalmia. She reported a spontaneous improvement in ophthalmic signs and symptoms over the next two weeks, mainly regarding the left orbit. She received the second dose of BNT162b2 mRNA COVID-19 vaccine 6 weeks later and noted exacerbated right-sided exophthalmia.

An ophthalmic examination revealed inflammation of the four eyelids, bilateral conjunctival redness, chemosis, predominantly right proptosis and high intraocular pressure of 30 mmHg in the right eye and of 19 mmHg in the left eye. Topical treatment with brinzolamide and timolol eye drops was introduced with partial response before initiating latanoprost eye drops.

After 3 months, the patient attended a multidisciplinary thyroid-eye outpatient clinic. Conjunctival redness and erythema of eyelids were observed mainly in the right eye (Figure 1A). On physical examination, Hertel exophthalmometry values were 25 mm in the right eye and 19 mm in the left eye. Palpebral fissures of 12 and 11 mm were observed in the right and left eye, respectively, but no diplopia. The clinical activity score (CAS) was 4/7, thus confirming active inflammation in the right orbit.³ Visual acuity, ocular motility, and the standardized color vision test were all normal (Table 1).

A normal-sized left thyroid lobe was noted on cervical palpation with evidence of 3 hypoechoic nodules, each measuring less than one centimeter, on the ultrasound scan.

The blood biochemistry profile was unremarkable. The thyroid function test was normal (thyroid-stimulating hormone: TSH = 0.83 mU/L, normal range 0.4–3.65 mU/L) with chronic levothyroxine treatment (50 μ g/day). Anti-thyroid peroxidase, anti-thyroglobulin, and anti-TSH receptor antibodies were negative. Computed tomography (CT) scans and magnetic resonance imaging (MRI) confirmed asymmetric exophthalmia with diffuse infiltration

of the orbital fat and limited hypertrophy of the extraocular muscles in the right orbit (Figure 1B).

During the 4th month of follow-up, the woman reported loss of visual acuity in the right eye, subsequently confirmed by ophthalmic assessment (right eye 20/30 and left eye 20/20). Examination of the fundus and optical coherence tomography were normal, thereby ruling out optic neuropathy. Serum TSH levels decreased (0.18 mU/L), and the patient presented palpitations. Levothyroxine treatment was withdrawn, and then, thyroid function test proved normal (0.56 mU/L).

Intravenous pulse therapy was initiated (500 mg methylprednisolone every two days), and a mild, transient improvement in inflammatory clinical signs and symptoms in the right eye was documented. Intravenous infusions of 500 mg methylprednisolone were then administered every week for 4 weeks. A transient improvement in pain and eyelid edema was noted after each infusion, albeit with no reduction in proptosis (26 mm) and no change in the clinical activity score (4/7) during the ophthalmic assessment performed after the first 6 intravenous infusions (Table 1). The patient subsequently received intravenous infusions of 250 mg methylprednisolone once a week for 4 weeks until orbital bone-wall decompression of the right orbit was performed.

Pathological examination of the retro-orbital tissue revealed adipose tissue with mature adipocytes and fibrovascular cloisons accompanied by discrete inflammation with edema. Immunohistochemical study highlighted the presence of CD3(+)T lymphocyte infiltration.

The ophthalmic assessment performed one month after surgery revealed the following: Hertel value 23 mm, intraocular pressure 17 mmHg and CAS 2/7 for the right eye with normal visual acuity and no diplopia (Table 1).

3 | DISCUSSION

Graves' hyperthyroidism is an autoimmune disease caused by stimulant anti-TSH receptor antibodies with thyrotoxicosis typically accompanied by vascular goiter and occasional orbital and dermatological manifestations. Infectious agents are believed to be capable of triggering or exacerbating autoimmunity in genetically predisposed individuals, and the onset of autoimmune

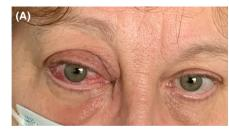

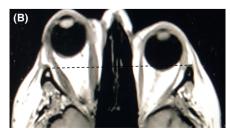

FIGURE 1 Picture (A) and IRM scan (B) of the female patient with an orbital inflammatory disease

WILEY

TABLE 1 Ophthalmic parameters after intravenous glucocorticoid infusions and right orbital decompression surgery		Hertel values (mm)		Palpebral fissure (mm)			
	Treatment	Right	Left	Right	Left	Diplopia	CAS ^a
	Baseline	25	19	12	11	-	4/7
	After 2 i.v. infusions	25	19	11	10	-	4/7
	After 6 i.v. infusions	26	20	11	11	-	4/7
	After orbital surgery	23	21	10	10	-	2/7

^aClinical activity score

diseases has been reported after SARS-CoV-2 infection. A few patients were diagnosed with Graves' hyperthyroidism following COVID-19 infection either without clinically overt and active Graves' orbitopathy⁴⁻⁶ or with mild, inactive Graves' orbitopathy.⁷ Therefore, post-COVID-19 reports of Graves' disease suggest that SARS-CoV-2 could play a role in triggering latent or new onset thyroid autoimmunity. On the contrary, the SARS-CoV-2 vaccination may also trigger autoimmune or inflammatory diseases in predisposed patients. Newly diagnosed or recurrent Graves' disease has been reported following SARS-CoV-2 vaccination.⁸⁻¹⁷ No data on autoimmune or inflammatory orbitopathy have been documented in most patients,^{8,9,14,15} an eyelid edema in one female patient¹⁶ and a moderate to severe ophthalmopathy at 10 weeks of medical treatment were recently reported.¹⁷ Most of the reported cases of Graves' hyperthyroidism developed after mRNA vaccines although they were also triggered by adenoviral vector vaccines.

Despite the presence of SARS-CoV-2 coronavirus in conjunctival specimens, ocular and ophthalmic manifestations of COVID-19 disease are relatively rare (<2%) and non-specific (dry eye, conjunctival hyperemia, eye redness, photophobia, conjunctivitis, episcleritis, keratitis, chemosis, eyelid dermatitis, optic neuropathy, cranial nerve palsies).^{18,19} However, the ocular and orbital adverse effects of SARS-CoV-2 vaccines notably include acute uveitis, multifocal choroiditis, central retinal or ophthalmic vein thrombosis, facial nerve or abducens nerve palsies, multiple evanescent white dot syndrome, Vogt-Koyanagi-Harada disease and graft rejections, thereby resembling the reported ocular manifestations of COVID-19 per se.20-22

The clear temporal relationship between the two doses of COVID-19 vaccination and the onset of ophthalmic and orbital symptoms in our female patient suggest that the SARS-CoV-2 mRNA vaccine is probably associated with this orbital side effect. The clinical evaluation was consistent with the diagnosis of thyroid eye orbitopathy or orbital inflammatory disease. Orbital inflammatory disease can manifest with inflammation of any orbital structure (retro-orbital fat, extraocular muscles). Both Graves'

orbitopathy and orbital inflammatory disease share the characteristics of proptosis, motility disturbances and often orbital pain. However, some features can be used to differentiate between Graves' orbitopathy and orbital inflammatory disease. The presence of upper eyelid retraction, detection of anti-thyroperoxidase, anti-thyroglobulin and anti-TSH receptor antibodies as well as enlargement of the bellies of extraocular muscles are considered pathognomonic of autoimmune thyroid eve disease.²³ The reported patient presented normal thyroid function test, absence of anti-thyroid antibodies with diffuse infiltration of orbital fat and limited hypertrophy of extraocular muscles on radiological assessment in favor of orbital inflammatory disease.

The mechanisms of ocular and orbital side effects occurring after mRNA SARS-CoV-2 vaccine injections are a matter of discussion. An aberrant immune response induced by molecular mimicry and bystander activation may well be implicated, especially in predisposed individuals. The genetic similarity between the spike glycoprotein of SARS-CoV-2 coronavirus and human orbital proteins may trigger autoimmune diseases together with an inflammatory reaction in genetically predisposed individuals with autoimmune diseases (rheumatoid arthritis, Hashimoto's thyroiditis) or specific HLA genotypes (mainly HLAB35). However, most vaccines contain adjuvants (lipid-nanoparticles in mRNA vaccines) known to increase the innate and adaptive immune response. They can also trigger a pathogenic immune response possibly leading to the formation of autoantibodies and/or inflammation, and potentially leading to autoimmune/ inflammatory diseases.²⁴ Autoimmune/inflammatory syndrome induced by adjuvants (ASIA) may be related to the post-vaccination immune response or to genetic predisposition. ASIA has been reported as early as 3-5 days post-vaccine, and most commonly following the first dose, as observed in our patient. ASIA has been associated with several endocrine diseases (type 1 diabetes mellitus, premature ovarian failure and adrenal insufficiency). Furthermore, subacute thyroiditis, that met the criteria for ASIA syndrome, was described following papillomavirus, influenza, hepatitis B, and, more recently, COVID-19

4 of 5

vaccination.²⁵⁻³¹ In the context of ASIA, most dysthyroid patients were tested negative for thyroid antibodies.

As for Graves' orbitopathy, glucocorticoids represent first-line therapy for orbital inflammatory disease due to their availability and efficacy in inducing a rapid response and disease remission.³² Prolonged use of highdose corticosteroids is, however, limited by numerous adverse reactions. Intravenous glucocorticoids are better tolerated than oral corticosteroids. Based on the experience in patients with Graves' orbitopathy,^{3,33} our patient received a cumulative dose of 4 g of methylprednisolone in weekly infusions. The clinical efficacy of glucocorticoid treatment generally manifests as rapid remission, although incomplete response and recurrence in patients with glucocorticoid-resistant forms of orbital inflammatory disease cannot be ruled out. There is no consensus regarding the treatment regimen for such patients, who either fail to respond, or who present relapses despite high doses and/or intravenous glucocorticoid therapy. Immunosuppressive or immunomodulatory therapy may be an option for selected patients, but orbital radiotherapy and decompressive surgery may prove to be alternative therapies for such patients.³⁴

To the best of our knowledge, this is the first report of orbital inflammatory disease in the context of autoimmune/inflammatory syndrome induced by adjuvants (ASIA) following mRNA SARS-CoV-2 vaccination. With booster vaccine doses, the rate of orbital side effects post-SARS-CoV-2 vaccines may increase. Nevertheless, the benefits of SARS-CoV-2 vaccination far out-weigh the potential risks of orbital inflammatory disease. Predisposed patients with existing or previous autoimmune diseases, such as rheumatoid arthritis or Hashimoto's thyroiditis, may require post-vaccine ophthalmic assessment and/or treatment. Finally, such orbital side effects following the COVID-19 vaccination should be monitored and reported in order to gain a better understanding of the underlying mechanisms of autoimmune/inflammatory diseases in the context of SARS-CoV-2 vaccination.

AUTHOR CONTRIBUTIONS

All authors have been involved in medical and surgical care of the patient. Material preparation, data collection, and analysis were performed by all authors. The first draft of the manuscript was written by Philippe Caron, and all authors commented on previous versions of the manuscript. All authors read and approved the final manuscript to be published, and agree to be accountable for all aspects of the study.

ACKNOWLEDGEMENTS None.

CONFLICT OF INTEREST

The authors declare that there is no conflict of interest that could be perceived as prejudicing the impartiality of the research reported.

CONSENT

Published with written consent of the patient.

DATA AVAILABILITY STATEMENT

All authors confirm that all data and materials reported in this manuscript support their published claims and comply with field standards. The data that support the findings of the study are available on request from the corresponding author.

ETHICAL APPROVAL

Informed and written consent was obtained from the patient, and the work conforms with the 1964 Declaration of Helsinki, Good Clinical practice Guideline.

ORCID

Philippe Caron D https://orcid.org/0000-0001-5391-7582

REFERENCES

- Polack FP, Thomas SJ, Kitchin N, et al. C4591001 clinical trial group. Safety and efficacy of the BNT162b2 mRNA Covid-19 vaccine. N Engl J Med. 2020;383(27):2603-2615. doi:10.1056/ NEJMoa2034577
- Voysey M, Clemens SAC, Madhi SA, et al. Oxford COVID Vaccine Trial Group (2021) Safety and efficacy of the ChAdOx1nCoV-19 vaccine (AZD1222) against SARS-CoV-2: an interim analysis of four randomised controlled trials in Brazil, South Africa, and the UK. *Lancet*. 2021;397:99-111. doi:10.1016/ S0140-6736(20)32661-1
- Bartalena L, Kahaly GJ, Baldeschi L, et al. The 2021 European Group on Graves' orbitopathy (EUGOGO) clinical practice guidelines for the medical management of Graves' orbitopathy. *Eur J Endocrinol.* 2021;185:G43-G67. doi:10.1530/ EJE-21-0479
- Mateu-Salat M, Urgell E, Chico A. SARS-COV-2 as a trigger for autoimmune disease: report of two cases of Graves' disease after COVID-19. *J Endocrinol Invest*. 2020;43:1527-1528. doi:10.1007/s40618-020-01366-7
- Jiménez-Blanco S, Pla-Peris B, Marazuela M. COVID-19: a cause of recurrent Graves' hyperthyroidism? J Endocrinol Invest. 2021;44:387-388. doi:10.1007/s40618-020-01440-0
- Harris A, Al MM. Graves' thyrotoxicosis following SARS-CoV-2 infection. AACE Clin Case Rep. 2021;7:14-16. doi:10.1016/j. aace.2020.12.005
- Lanzolla G, Marcocci C, Marinò M. Graves' disease and Graves' orbitopathy following COVID-19. J Endocrinol Invest. 2021;44:2011-2012. doi:10.1007/s40618-021-01576-7
- Vera-Lastra O, Ordinola Navarro A, Cruz Domiguez MP, Medina G, Sánchez Valadez TI, Jara LJ. Two cases of Graves' disease following SARS-CoV-2 vaccination: an autoimmune/ inflammatory syndrome induced by adjuvants. *Thyroid*. 2021;31:1436-1439. doi:10.1089/thy.2021.0142

Clinical Case Reports

- Zettinig G, Krebs M. Two further cases of Graves' disease following SARS-Cov-2 vaccination. *J Endocrinol Invest*. 2021;3:1-2. doi:10.1007/s40618-021-01650-0
- 10. Sriphrapradang C. Aggravation of hyperthyroidism after heterologous prime-boost immunization with inactivated and adenovirus-vectored SARS-CoV-2 vaccine in a patient with Graves' disease. *Endocrine*. 2021;74:226-227. doi:10.1007/s1202 0-021-02879-8
- Sriphrapradang C, Shantavasinkul PC. Graves' disease following SARS-CoV-2 vaccination. *Endocrine*. 2021;74:473-474. doi:10.1007/s12020-021-02902-y
- Pujol A, Gómez LA, Gallegos C, et al. Thyroid as a target of adjuvant autoimmunity/inflammatory syndrome due to mRNAbased SARS-CoV2 vaccination: from Graves' disease to silent thyroiditis. *J Endocrinol Invest.* 2021;1-8. doi:10.1007/s40618-021-01707-0
- Lee KA, Kim YJ, Jin HY. Thyrotoxicosis after COVID-19 vaccination: seven case reports and a literature review. *Endocrine*. 2021;74:470-472. doi:10.1007/s12020-021-02898-5
- Lui DTW, Lee KK, Lee CH, Lee ACH, Hung IFN, Tan KCB. Development of Graves' Disease After SARS-CoV-2 mRNA Vaccination: A Case Report and Literature Review. *Front Publ Health.* 2021;9:778964. doi:10.3389/fpubh.2021.778964
- Hamouche W, El Soufi Y, Alzaraq S, Okafor BV, Zhang F, Paras C. A case report of new onset graves' disease induced by SARS-CoV-2 infection or vaccine? *J Clin Transl Endocrinol Case Rep.* 2022;23:100104. doi:10.1016/j.jecr.2021.100104
- Pierman G, Delgrange E, Jonas C. Recurrence of Graves' disease (a Th1-type Cytokine Disease) following SARS-CoV-2 mRNA vaccine administration: a simple coincidence? *Eur J Case Rep Intern Med.* 2021;8:002807. doi:10.12890/2021_002807
- Goblirsch TJ, Paulson AE, Tashko G, Mekonnen AJ. Graves' disease following administration of second dose of SARS-CoV-2 vaccine. *BMJ Case Rep.* 2021;14:e246432. doi:10.1136/ bcr-2021-246432
- Eleiwa T, Abdelrahman SN, ElSheikh RH, Elhusseiny AM. Orbital inflammatory disease associated with COVID-19 infection. J AAPOS. 2021;25:232-234. doi:10.1016/j. jaapos.2021.04.002
- Zhong Y, Wang K, Zhu Y, et al. Ocular manifestations in COVID-19 patients: a systematic review and meta-analysis. *Travel Med Infect Dis.* 2021;44:102191. doi:10.1016/j. tmaid.2021.102191
- Ng XL, Betzler BK, Testi I, et al. Ocular adverse events after COVID-19 vaccination. Ocul Immunol Inflamm. 2021;29(6):1216-1224. doi:10.1080/09273948.2021.1976221
- Endo B, Bahamon S, Martínez-Pulgarín DF. Central retinal vein occlusion after mRNA SARS-CoV-2 vaccination: a case report. *Indian J Ophthalmol.* 2021;69:2865-2866. doi:10.4103/ijo. IJO_1477_21
- Eleiwa TK, Gaier ED, Haseeb A, ElSheikh RH, Sallam AB, Elhusseiny AM. Adverse ocular events following COVID-19 vaccination. *Inflamm Res.* 2021;70:1005-1009. doi:10.1007/ s00011-021-01506-6

- 23. Bijlsma WR, Kalmann R. Idiopathic orbital inflammation and Graves ophthalmopathy. *Arch Ophthalmol.* 2010;128:131-132. doi:10.1001/archophthalmol.2009.324
- Bragazzi NL, Hejly A, Watad A, Adawi M, Amital H, Shoenfeld Y. ASIA syndrome and endocrine autoimmune disorders. *Best Pract Res Clin Endocrinol Metab.* 2020;34:101412. doi:10.1016/j. beem.2020.101412
- 25. Ratnayake GM, Dworakowska D, Grossman AB. Can COVID-19 immunisation cause subacute thyroiditis? *Clin Endocrinol* (*Oxf*). 2021. doi:10.1111/cen.14555. Online ahead of print.
- İremli BG, Şendur SN, Ünlütürk U. Three cases of subacute thyroiditis following SARS-CoV-2 vaccine: postvaccination ASIA syndrome. *J Clin Endocrinol Metab.* 2021;106:2600-2605. doi:10.1210/clinem/dgab373
- Schimmel J, Alba EL, Chen A, Russell M, Srinath R. Letter to the editor: thyroiditis and thyrotoxicosis after the SARS-CoV-2 mRNA vaccine. *Thyroid*. 2021;31:1440. doi:10.1089/ thy.2021.0184
- Şahin Tekin M, Şaylısoy S, Yorulmaz G. Subacute thyroiditis following COVID-19 vaccination in a 67-year-old male patient: a case report. *Hum Vaccin Immunother*. 2021;17(11):4090-4092. doi:10.1080/21645515.2021.1947102
- 29. Bornemann C, Woyk K, Bouter C. Case report: two cases of subacute thyroiditis following SARS-CoV-2 vaccination. *Front Med* (*Lausanne*). 2021;8:737142. doi:10.3389/fmed.2021.737142
- Oyibo SO. Subacute thyroiditis after receiving the adenovirusvectored vaccine for coronavirus disease (COVID-19). *Cureus*. 2021;13:e16045. doi:10.7759/cureus.16045
- Sözen M, Topaloğlu Ö, Çetinarslan B, et al. COVID-19 mRNA vaccine may trigger subacute thyroiditis. *Hum Vaccin Immunother*. 2021;17(12):5120-5125. doi:10.1080/21645 515.2021.2013083
- 32. Mombaerts I, Bilyk JR, Rose GE, et al. Expert panel of the orbital society. consensus on diagnostic criteria of idiopathic orbital inflammation using a modified delphi approach. JAMA Ophthalmol. 2017;135(7):769-776. doi:10.1001/jamaophtha lmol.2017.1581
- Tramunt B, Imbert P, Grunenwald S, Boutault F, Caron P. Sightthreatening Graves' orbitopathy: Twenty years' experience of a multidisciplinary thyroid-eye outpatient clinic. *Clin Endocrinol* (*Oxf*). 2019;90:208-213. doi:10.1111/cen.13880
- Yeşiltaş YS, Gündüz AK. Idiopathic orbital inflammation: review of literature and new advances. *Middle East Afr J Ophthalmol.* 2018;25:71-80. doi:10.4103/meajo

How to cite this article: Grunenwald S, Lethellier G, Imbert P, Dekeister C, Caron P. Orbital inflammatory disease following mRNA SARS-CoV-2 vaccine. *Clin Case Rep.* 2022;10:e05926. doi:10.1002/ccr3.5926