



Review 'Teratoid' Hepatoblastoma: An Intriguing Variant of Mixed Epithelial-Mesenchymal Hepatoblastoma

Consolato M. Sergi ^{1,2,*}, Marta Rojas-Vasquez ³, Michelle Noga ⁴ and Bryan Dicken ⁵

- ¹ Anatomic Pathology Division, Children's Hospital of Eastern Ontario, Ottawa, ON K1H 8L1, Canada
- ² Department of Lab. Medicine and Pathology, Stollery Children's Hospital, University of Alberta, Edmonton, AB T6G 2B7, Canada
- ³ Department of Pediatric Hematology-Oncology, Stollery Children's Hospital, University of Alberta, Edmonton, AB T6G 2B7, Canada; marta.rojas-vasquez@albertahealthservices.ca
- ⁴ Department of Pediatric Radiology, Stollery Children's Hospital, University of Alberta, Edmonton, AB T6G 2B7, Canada; mnoga@ualberta.ca
- ⁵ Department of Surgery, Stollery Children's Hospital, University of Alberta, Edmonton, AB T6G 2B7, Canada; bdicken@ualberta.ca
- * Correspondence: csergi@cheo.on.ca or sergi@ualberta.ca; Tel.: +1-613-737-7600 (ext. 2427); Fax: +1-613-738-4837

Abstract: Liver neoplasms are quite rare in childhood. They often involve 6.7 cases per 10 million children aged 18 years or younger. Hepatoblastoma (HB) is the most frequent tumor, but this neoplasm's rarity points essentially to the difficulty of performing biologic studies and large-scale therapeutic trials. On the pathological ground, HB is separated into an entirely epithelial neoplasm or a mixed neoplasm with epithelial and mesenchymal components. This last category has been further subdivided into harboring teratoid features or not. The 'teratoid' HB includes a mixture of components with heterologous origin. The heterologous components include neuroectoderm, endoderm, or melanin-holding cells with or without mesenchymal components. The most important criterium for the teratoid component is neuroepithelium, melanin, and, more recently, a yolk-sac-like component and neuroendocrine components. The mesenchymal components include muscle, osteoid, and cartilage, which are most often observed mainly in 'teratoid' neoplasms. The teratoid component or mesenchymal components are diagnosed with biopsies. They appear more prominent after chemotherapy due to the response and shrinkage of epithelial elements and non- or low-responsive components of mixed HB. This review focuses on the clinical, radiological, and pathological findings of HB with teratoid features.

Keywords: liver; cancer; radiology; management

1. Introduction

The challenges of a pediatric oncologist facing a liver neoplasm are due to the extreme difficulty of performing biologic studies and large-scale curative trials, despite there being a nationwide consortium of biological researchers and multiple clinical investigators. Hepatoblastoma (HB) is the most customary liver neoplasm in patients aged 18 years or younger, with a rate of one per approximately 1–1.5 million children [1,2]. The most common components of this tumor are epithelial and mesenchymal (Figure 1). In Figure 1, it shows the most common classification of HB used in the United States, Canada, Europe, Asia, Australasia, and Africa.

The increased interest in HB arises from the numerous recent studies on experimental animals. These studies connected HB to pesticides and herbicides and the introduction of new therapeutic strategies for drug repurposing. The current and intense investigation of *1-tert-butoxypropan-2-ol* as a constituent of saleable cleaner formulations, *pyridine* as a flavoring agent, and β -myrcene as a fragrance and flavoring agent by the International



Citation: Sergi, C.M.; Rojas-Vasquez, M.; Noga, M.; Dicken, B. 'Teratoid' Hepatoblastoma: An Intriguing Variant of Mixed Epithelial-Mesenchymal Hepatoblastoma. *Children* **2022**, *9*, 565. https:// doi.org/10.3390/children9040565

Academic Editor: Anna Lewandowska

Received: 12 March 2022 Accepted: 11 April 2022 Published: 15 April 2022

Publisher's Note: MDPI stays neutral with regard to jurisdictional claims in published maps and institutional affiliations.



Copyright: © 2022 by the authors. Licensee MDPI, Basel, Switzerland. This article is an open access article distributed under the terms and conditions of the Creative Commons Attribution (CC BY) license (https:// creativecommons.org/licenses/by/ 4.0/). Association for Research on Cancer (IARC), an international agency of the World Health Organization (WHO), has drawn impressive and unprecedented attention of the scientific community for the increased incidence of HB in experimental animals exposed to these molecular compounds [3–6]. Since some of these agents are widely spread in our societies as vaping agents, it may be necessary to consider setting up appropriate epidemiological studies in the future. The concept of drug repurposing is linked to the feasibility of using a conventionally used drug for other cancers [7]. In the previous four decades, the application of genomics to enlighten drug advancement pipelines has triggered both enthusiasm and skepticism. Initially, early efforts have profitably discovered some innovative drug targets. Still, the whole clinical usefulness, in terms of efficiency and effectiveness of the developed drugs, has lingered relatively mediocre, and this evolution may have its roots, in our opinion, in the heterogeneous signaling and etio-pathogenesis of cancer.

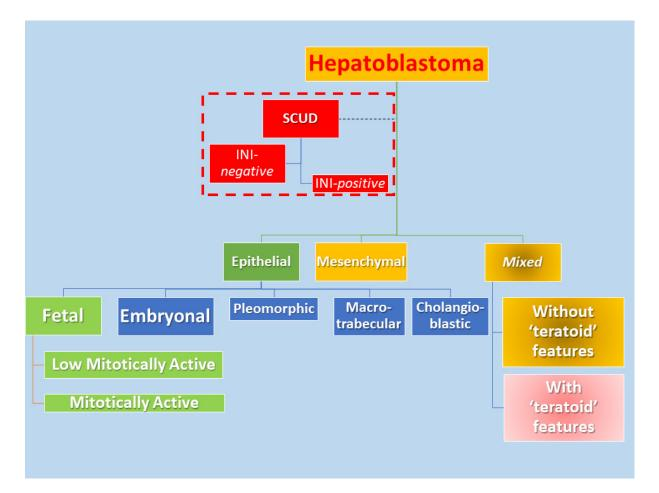

Figure 1. The schema depicts the most current classification of the subgroups of hepatoblastoma. The teratoid hepatoblastoma or hepatoblastoma with teratoid features is part of the mixed type (epithelial and mesenchymal components) of hepatoblastoma.

Nevertheless, most recent high-tech and analytical developments in genomics, proteomics, and metabolomics, have prompted the rapid identification and interpretation of several genetic variations underlying even a single affected individual's disease, thereby paving the road for precision medicine perspectives in the 21st century [8]. Genomic-wide association studies (GWAS) have paved the road to identifying new genetic determinants from a drug discovery standpoint. It supplied valuable expertise and knowledge about the genetic design of illness and the prospective indicators of inherent causative mechanisms. It stimulated the pledge of uncovering better candidate targets for rare and less rare diseases [9–11]. Stimulated, both by the experimental investigations and new platforms and venues in drug discovery and research, as well as reviewing and paneling for the Children's Oncology Group (COG) and the International Society of Pediatric Oncology (SIOP), we propose, here, a clinic-radiologic and pathological review of a very rare variant of HB, i.e., the 'teratoid' HB.

1.1. Roots of the 'Teratoid' Concept

The concept and, specifically, the term 'teratoid' hepatoblastoma or hepatoblastoma with 'teratoid' features was first advanced by Manivel et al. more than three decades ago [12], even if an analogous lesion had been previously described in 1965 [13]. The identification of deviating tissue, such as osteoid or even frank bone, is a well-recognized occurrence in the mesenchymal HB, and these divergencies in the differentiation are more often detected in the post-chemotherapy liver specimens (hepatectomy). The presence of a combination of heterologous elements, including endoderm, neuroectoderm, neural crest elements (e.g., ganglion cells and melanocytes), or melanin-containing cells, correctly characterizes the mixed epithelial designation and mesenchymal tumor as 'teratoid' HB [1,14,15]. Thus, the term 'teratoid' should be reserved for mixed HBs harboring tissues originating from all three germ layers. These elements include cartilage, muscle (skeletal), keratinizing multistratified squamous epithelium, intestinal epithelium, bronchial epithelium, and melanin pigment [16]. In four-fifths of mixed tumors, it has been detected that the mesenchymal component is represented by "fibrous" tissue of immature or primitive type, cartilage, and/or osteoid. At the same time, the remaining 20% are mixed HB with teratoid features that may include additional tissue phenotypes, such as intestinal-type glandular elements, melanin pigment, classic skeletal muscle, neural tissue, or melanin pigment, which can be enhanced using DOPA (3,4-dihydroxyphenylalanine) oxidase, ferrous iron, Fontana-Masson, and Fontana-Masson picrosirius methods. The most important criteria for the teratoid component remain the neuroepithelium, melanin, and, more recently, the yolk-sac-like component and neuroendocrine components. The mesenchymal components include muscle, osteoid, and cartilage, which are most often observed mainly in 'teratoid' neoplasms. The teratoid component or mesenchymal components are diagnosed with biopsies. They appear more prominent after chemotherapy due to the response and shrinkage of epithelial elements and non- or low-responsive components of mixed HB. The response to chemotherapy in these neoplasms of the liver is quite variable, with some tumors displaying complete resolution and some persistence post-therapy. It is important to emphasize that it is the epithelial component that determines the aggressiveness of the HB, with the teratoid component only rarely being demonstrated in metastases.

1.2. Clinical-Radiological Features

Primary malignant neoplasms of the liver are sporadic neoplasms, contributing to about 1% of all childhood malignancies. The most common types are HBs, hepatocellular carcinomas (HCCs), and sarcomas, of which some are most often seen before the age of three and some after this age. Some are associated with specific genetic variations, such as the fibrolamellar carcinoma—also called the fibrolamellar variant of HCC [17,18]. In 90% of HBs, this tumor occurs in the first and second infancy (first five years of life), and 5% of these neoplasms are congenital. There is a perceptible trend in the last three decades (1990's-2020) of increased incidence of HB in infants born prematurely or with a very low birth weight [19–21]. Our environmental considerations may need further studies in this direction. There are several genetic constellations and syndromes associated with HB, including familial adenomatous polyposis (FAP), Beckwith–Wiedemann syndrome (BWS), trisomy 13, 18, and 21, and partial trisomy 9p [19–27]. From the clinical standpoint, fourfifths of patients present with a single mass, while one-fifth present with multiple nodules. Although rare, the metastatic spreading ability of HB has been described in both humans and animals [28–32], and human spreading intumescences occur most frequently in the respiratory tract (lungs) and, rarely, in the brain, choroid, iris, and skin [33]. Radiologically, HB of mixed epithelial and mesenchymal types is usually an inhomogeneous mass detected

by magnetic resonance tomography (MRT) (Figure 2). Most often, the tumor presents with two main components, and the coronal view shows that the neoplasm may be located predominantly outside the liver. Equally, the transversal view repeatedly demonstrated that one part has a cystic appearance, whereas another appears more solid. It is advantageous to perform the T1 sequence carried out after a contrast application because it shows an inhomogeneous contrast enhancement with one section of the tumor enhancing more than other sections.

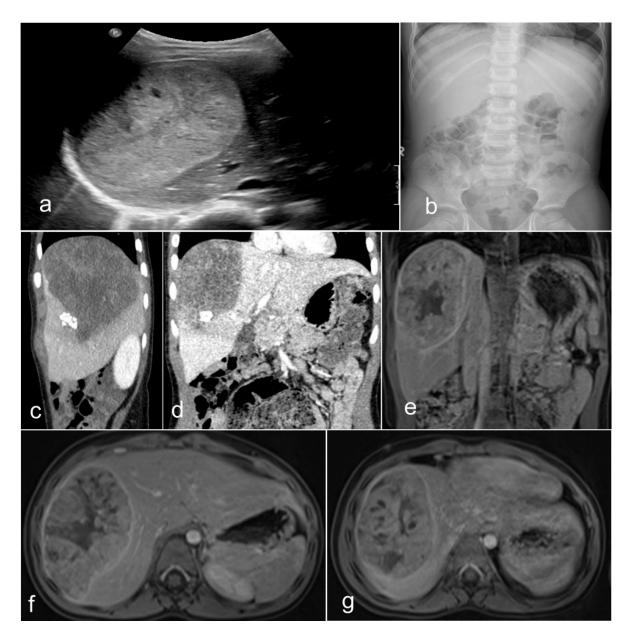

Figure 2. Imaging of a teratoid hepatoblastoma showing a heterogeneous mass encased in the liver (**a**), which is very close to the diaphragm (**b**). The magnetic resonance imaging (**c**–**g**) shows a large neoplasm in the right upper quadrant of the abdomen deriving from the right liver lobe. The neoplasm has two main portions and seems to contain different portions of tissue. The coronal view showed that the tumor is exophytic, protruding superiorly (T2 sequence). Remarkably, the transversal view typically reveals that the ventral tumor portion has a cystic nonenhancing appearance, whereas the dorsal part emerges more solid (T2 sequence). The T1 sequences—after contrast (post-gadolinium) application—(**e**–**g**) display an inhomogeneous contrast enhancement. The ventral portion of the hepatic neoplasm is intriguingly avidly enhancing, while the dorsal solid portion enhances less avidly.

1.3. Pathological Features

On the pathological ground, HB is separated into several histological phenotypes. They are based on patterns of differentiation. They include pure fetal epithelial, combined fetal and embryonal epithelial, macrotrabecular, mixed epithelial and mesenchymal, and mixed epithelial and mesenchymal with teratoid features [1]. The 'small cell undifferentiated' (SCUD) variant is no longer shown to be of significance regarding the prognosis of HB. Most of the pure SCUD neoplasms are malignant rhabdoid tumors. The resemblance of the tumor to the developing liver helps in identifying the fetal component, while more primitive areas suggest the diagnosis of an embryonal pattern. The identification of neural, or melanocytic cells, helps restrict the diagnosis of HB with teratoid features (Figures 3 and 4). The 'teratoid' HB includes a mixture of heterologous features, such as the endoderm, neuroectoderm, or even melanin-encompassing cells with or without mesenchymal components, such as fibroblastic stroma, muscle, cartilage, or osteoid. These elements are most often notably observed in neoplasms following chemotherapy. The 'teratoid' HB or HB with teratoid features is a rare histologic subtype of the mixed epithelial-mesenchymal category of HB, accounting for 4% to 10% of all HBs. The presence of divergent differentiation, including neural and melanocytic, in addition to cartilaginous, osseous, skeletal muscle, and neural elements, has suggested that this tumor might originate from stem cells. The teratoid HB is interesting because of the induction of stem cells in the histogenesis of this kind of pediatric liver neoplasm [34].

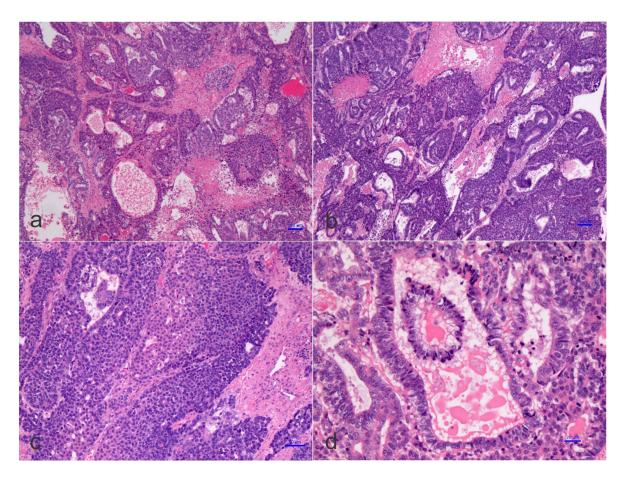

Figure 3. Histology of a mixed hepatoblastoma with teratoid features or teratoid hepatoblastoma showing fetal and embryonal portions and teratoid features with a yolk-sac-like pattern. Cords and solid portions are present and numerous mitoses are recognized with epithelial and mesenchymal components and yolk-sac-like elements (**d**), ((**a**–**d**) hematoxylin and eosin staining, X50 original magnification, scale bar, 100 microns).

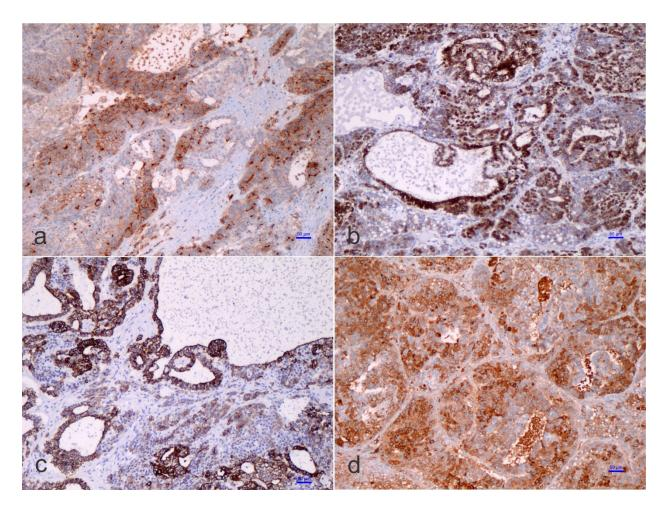

Figure 4. Immunohistochemistry of a teratoid hepatoblastoma. The microphotographs show positivity for polyclonal carcino-embryonic antigen (pCEA) ((**a**), Avidin-Biotin Complex anti-pCEA immunostaining, ×100 original magnification, scale bar, 50 microns), β -catenin ((**b**), Avidin-Biotin Complex anti- β -catenin immunostaining, ×100 original magnification, scale bar, 50 microns), (cyto-)keratin 19 (CK19) ((**c**), Avidin-Biotin Complex anti-K19 immunostaining, ×100 original magnification, scale bar, 50 microns), and α -fetoprotein (AFP) ((**d**), Avidin-Biotin Complex anti-AFP immunostaining, ×100 original magnification, scale bar, 50 microns).

Some HB may also harbor "cholangioblastic" features, which may entail uni- or bipotential neoplastic cells of the progenitor level, capable of shifting into either of two lines along with the progression of a certain tumor recalling the development of the ductal plate [35–40]. Cholangioblastic HB is a variant of epithelial HB and should not be considered part of the 'teratoid' concept. Increased recognition of the cholangioblastic component of an epithelial HB is crucial to address beyond using molecular studies and to anticipate our knowledge of the pathogenesis of HB.

The 'teratoid' elements might originate from either multipotent or, probably, lesscommitted cells (stem cells) [41], and chemotherapeutic approaches could provoke differentiation of the less differentiated cells, as often observed in nephroblastoma or Wilms' tumor [42]. Immunohistostaining inconsistencies may be observed in HB, and this aspect is triggered by fluctuating epithelial, mesenchymal, and teratoid cell populations, varying intracytoplasmic constituents, such as glycogen and lipid, or cellular "anaplasia" [14–16]. Substantially, α -fetoprotein (AFP) is traditionally the most consistent marker found in HBs, which should also be accompanied by the expression of glypican 3, a serum marker for HB [43,44]. The Ruck et al. "small epithelial cells" with a distinguishing phenotype between the hepatic and biliary cells, carried out by immunohistochemistry and electron microscopy, are probably crucial for understanding the evolution from ontogenesis to oncogenesis [45]. These cells, which are denominated 'oval cells', express cytokeratin 7 (CK-7), albumin, and oval cells 6 (OV-6). The concept of oval cells has traditionally been applied to mouse models of liver cell regeneration, but the equivalent of the oval cells in humans remains poorly understood, or even unknown. These cells are predominantly found in neo-proliferative processes with anaplastic features, declining in embryonal or fetal differentiated HB. The existence of OV-6 positive cells in HB would point toward the presence of "oval cell progenitors" as the main elements of the 'teratoid' HB, but these concepts are heavily debated among liver pathologists and fetal liver experts. In the adult liver, oval cells ("hepatic stem cells") with a "clonogenic" potential and a dual differentiation potential (either into hepatic or biliary cell lineages) may have been recognized since 1996 [46,47], although there is no uniformity of opinion on this. These stem cells are thought to be bone marrow-derived, though the putative liver stem cell is not yet identified with certainty. Clonogenicity refers to the ability of a determinate cell to progressively clone itself and ultimately grow into a complete colony of cloned cells. Oval cells show a distinctive co-expression of immunophenotypic stem cell markers (e.g., CD34, Thy1, and some others) concurrently with hepatic lineage cell markers (e.g., K-18 or CK-18, albumin, and others) [48,49]. The 'immature-looking cells,' suggested by Zimmermann [35], differ from the "true" small cell undifferentiated (SCUD)-HB cells. As indicated above, SCUD is no longer shown to be of significance regarding the prognosis of HB and most of the pure SCUD neoplasms are malignant rhabdoid tumors. These cells, with a potential toward several lines of differentiation, harbor reduced expression of hepatocyte antigen, stronger nuclear/cytoplasmic expression of β-catenin, and a decreased proliferation activity (Ki-67 labeling index) than the other cells of epithelial type. In his review, Zimmermann regarded these cells as one of the epithelial components and 'pacemaker cells' of the neoplasm [35]. Probably, the cells that Zimmermann was referring to correspond to the so-called blastemal cells in HB and are capable of bidirectional differentiation. The primitive glandular epithelial component is usually positive for periodic acid-Schiff (PAS) and mucicarmine, suggesting mucin production, and being positive for cytokeratin 19 (K19 or CK19)—an early bile duct lineage differentiation marker of the intermediate cytoskeleton, B-cell lymphoma 2 (BCL-2), which is a well-known anti-apoptotic protein—(cyto-)keratin 20 (K20 or CK20), and β -catenin, and focally positive for K7 (CK-7), but negative for glypican 3, deltalike protein, and claudin 1. Conversely, the embryonal and fetal components of the HB surrounding the primitive glandular epithelium are usually positive for β -catenin, glypican 3, delta-like protein, and claudin 1 but negative for K19 (CK19), BLC2, K20 (CK20), and K7 (CK7). Typically, both the embryonal components and the primitive glandular epithelium are negative for chromogranin A, neuroendocrine, and synaptophysin, as well as other neural markers. An important conundrum remains the vague differentiation of 'teratoid' HB from hepatic teratoma, at least for some authors. We consider teratomas rare neoplasms with a rate of 7 cases per million children per year with tissue originating from all three germ layers. In the liver, four well-characterized teratomas have been reported [50–53]. Moll's combined HB and teratoma case report should be considered a 'teratoid' HB [54]. The distinction of 'teratoid' HB from a teratoma needs the presence of an epithelial HB component to formulate that diagnosis.

1.4. Management

Although traditionally challenging, neoadjuvant chemotherapy for HB usually results in a substantial reduction in the tumor size. Archetypal adjustments include neoplastic cell necrosis, a fibro-histiocytic response, "peliosis"-like areas, cytoarchitectural delineation mimicking nonneoplastic hepatocytes and biliary segments, and HCC–like histologic changes [55]. It is important to emphasize that the teratoid HB responds poorly to chemotherapy. Thus, its recognition has prognostic implications. In Buccoliero's patient, the residual neoplasm was resected fifteen months later, and the surgical specimen contained teratoid features [56]. These teratoid areas have been first documented by Forouhar et al. in 1984 [57], but Kim has often reported in 2001 [34]. Currently, mixed HB remains difficult to prognosticate, despite some authors considering they harbor a relatively good prognosis with a 5-YSR of 70%. However, mixed HB's prognosis does not approach the 5-YSR of 90–100% with the pure fetal HB, which is low mitotically active. In most cases of mixed HB, the prognosis is determined by the epithelial components and, more often, an embryonal component or pleomorphic epithelial component. Mesenchymal components can be seen in metastatic tumors, but they are usually a small component and intermixed with the epithelial component. The current approach to hepatoblastoma is depicted in Figure 5 and relies essentially on a modified flow-chart of Hiyama [58].

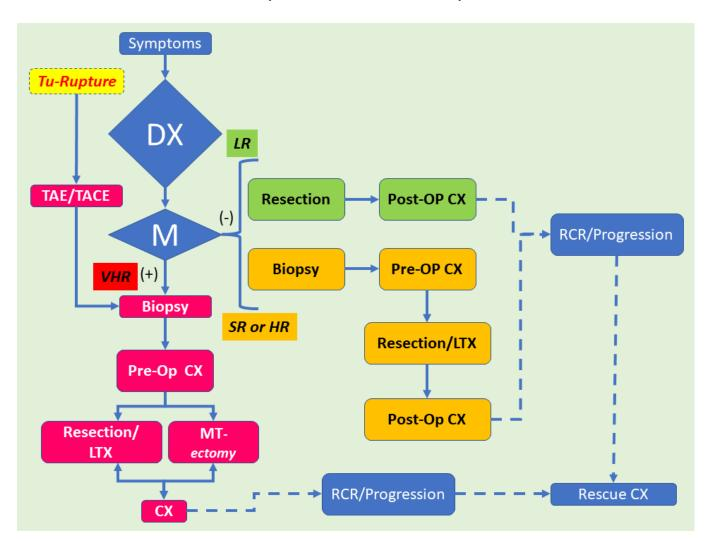

Figure 5. Diagnosis and therapeutic algorithm for hepatoblastoma. Hepatoblastoma is typically diagnosed by objective clinical signs, imaging data, and an increase in serum α -fetoprotein (AFP) levels. In some children affected with hepatoblastoma harboring a tumor, which is identified as ruptured, transarterial embolization (TAE) or transarterial chemoembolization (TACE) is performed to monitor the intraperitoneal hemorrhage. After the hemorrhage is under control, these children should be handled according to the very high-risk stratification flow. Amongst the children without distant tumor spreading [M(–)], low-risk (LR) children are approached with primary resection followed by chemotherapy in the postoperative period (Post-op CX). Standard-risk (SR) (also known as "intermediate-risk" (IR)) or high-risk (HR) children with HB receive chemotherapy in the preoperative period (Pre-op CX). Then, these patients undergo primary tumor resection by hepatectomy or liver transplantation (LTX). The very high-risk (VHR) patients affected by HB and distant tumor spreading (M(+))receive Pre-op CX. Then, a patient whose distant tumor spreading is reduced by CX goes through primary tumor resection by hepatectomy. Alternatively, these patients may undergo LTX,

followed by Post-op CX. However, a patient whose distant tumor spreading remains needs to go through "metastasectomy" or hepatectomy. LTX is typically generally for the patient devoid of distant metastasis. On the other side, LTX may be indicated when distant tumor spreading has obviously vanished. Finally, patients with recurrence (RCR) or neoplastic progression should undertake some kind of rescue chemotherapy, also known as salvage CX, which is a form of therapy given after a disease does not react to standard therapy.

Curative surgery is the primary therapy for all pediatric liver tumors, particularly in the lack of metastatic neoplastic disease. Systemic chemotherapy remains advantageous as metastases are diagnosed in about one-fifth of all pediatric patients. Most children suffer from neoplasm recurrence after surgery alone. Clinical data that are provided to the pathologist include: age, α -fetoprotein levels, underlying hepatic disorders, imaging investigational studies (with and without contrast), staging (PRETEXT), maternal and family histories, birth weight (e.g., prematurity, small for gestational age), inherent viral diseases, as well as developmental, genetic, and metabolic disorders. This information is crucial to address the diagnosis adequately. Primary resection of the neoplasm is proposed only for the PRETEXT I tumor. Still, a diagnostic biopsy is proposed for all patients with the intent to have a histological diagnosis classification and start biological and potentially translational studies of the COG and SIOP. The recognition of well-differentiated fetal HB is crucial to avoid redundant chemotherapy to deal with these patients. Fresh liver specimens should be sent to the surgical pathologist (liver pathologist, pediatric pathologist) whenever possible. It has been recommended that a fine-needle aspiration (FNA) should be avoided for diagnosis. It is done in this way because the material obtained by FNA is usually insufficient to be precisely evaluated differently from other neoplastic conditions in childhood [59]. The SIOPEL Group recommends presurgical chemotherapy followed by the tumoral excision [60,61]. The liver transplantation should be reserved either initially for the non-excisable tumor or after the relapse. Tumor response to chemotherapy relies, at least partially, on histopathology, specifically on the relationship between the extent of immature and mature tumor elements. Patients with an excellent response to chemotherapeutic drugs have a better survival value despite a more advanced PRETEXT stage than children with HB with a lower PRETEXT stage and poor response to chemotherapeutic drugs [62]. However, children with PRETEXT IV HB and no extrahepatic disease should probably receive a total hepatectomy and liver transplantation. Such an approach aims for a prognosis rate assessed to be 70-80% [63].

2. Conclusions and Future Directions

Liver neoplasms remain a rare tumor category in childhood, but the exact recognition has deep and noteworthy prognostic implications. The 'teratoid' HB remains a rare neoplasm, which requires further investigation, probably comparing similar studies in 'teratoid' Wilms' tumor and other pediatric neoplasms with 'teratoid' features. Recently, several investigations showed the efficacy of active blocking of the pathway of programmed death 1 (PD-1)/programmed death-ligand 1 (PD-L1) of immune checkpoint inhibitors in patients with various PD-L1-expressing cancers. In PD-L1 expressing neoplasms, anti-PD-1 antibodies can neutralize the inhibitory path that prevents effective antitumor T-cell responses. The result is to induce an antitumor effect. Still, most pediatric tumors have low expression of these proteins. In two HB only, intense PD-L1 staining was observed [64]. Thus, it should be studied from case to case. Finally, we emphasize that international collaborative studies are tremendously needed, and a central histopathological review should be mandatory. The "Pediatric Liver Unresectable Tumor Observatory" module was established as a joint register office supported by SIOPEL (Societe Internationale d'Oncology Pediatrique), IPTA (International Pediatric Transplant Association), COG (Children's Oncology Group), GPOG (German Pediatric Oncology Group), and other groups to help reply some of the compelling questions that can arise in the nearest future. (http://pluto.cineca.org/, accessed on 31 March 2022).

Author Contributions: C.M.S. wrote the first draft, reviewed the literature, and discussed the Children's Oncology Group (COG) and International Childhood Liver Tumors Strategy Group (SIOPEL) plans for hepatoblastoma. M.R.-V. reviewed the literature for the clinical presentation. M.N. reviewed the imaging data of patients presenting with hepatoblastoma, mainly the mixed epithelial and mesenchymal type. B.D. reviewed the surgical options of hepatoblastoma serving several COG panels for pediatric surgical options for oncological patients. All authors have read and agreed to the published version of the manuscript.

Funding: This research was funded by Women and Children's Health Research Institute, Grant 2096.

Institutional Review Board Statement: Not applicable.

Informed Consent Statement: Patient consent was waived due to the anonymity of the review.

Conflicts of Interest: The authors declare no conflict of interest.

Abbreviation

AFP	α-fetoprotein
BCL-2	B-cell lymphoma
CEA	Carcino-embryonic antigen
CK-7	(Cyto-)Keratin 7
CK-8	(Cyto-)Keratin 8
CK-18	(Cyto-)Keratin 18
CK-19	(Cyto-)Keratin 19
COG	Children's Oncology Group
FNA	Fine Needle Aspiration
GPOG	German Pediatric Oncology Group
GWAS	Genomic wide association studies
HB	Hepatoblastoma
IPTA	International Pediatric Transplant Association
OV-6	Oval cells-6
PD-1	Programmed death 1
PD-L1	Programmed death-ligand 1
PRETEXT	Pre-treatment extent of disease staging system
SCUD	Small cell undifferentiated
SIOP	International Society of Pediatric Oncology
SIOPEL	International Childhood Liver Tumors Strategy Group

References

- 1. Sharma, D.; Subbarao, G.; Saxena, R. Hepatoblastoma. Semin. Diagn. Pathol. 2017, 34, 192–200. [CrossRef] [PubMed]
- 2. Saeed, O.; Saxena, R. Primary mesenchymal liver tumors of childhood. Semin. Diagn. Pathol. 2017, 34, 201–207. [CrossRef]
- Kromhout, H.; Friesen, M.; Marques, M.M.; Sergi, C.M.; Abdallah, M.; Benke, G.; Cesta, M.; Germolec, D.; Houck, K.; Ichihara, G.; et al. Carcinogenicity of isobutyl nitrite, beta-picoline, and some acrylates. *Lancet Oncol.* 2018, 19, 1020–1022. [CrossRef]
- Guyton, K.Z.; Loomis, D.; Grosse, Y.; El Ghissassi, F.; Benbrahim-Tallaa, L.; Guha, N.; Scoccianti, C.; Mattock, H.; Straif, K.; International Agency for Research on Cancer Monograph Working Group. Carcinogenicity of tetrachlorvinphos, parathion, malathion, diazinon, and glyphosate. *Lancet Oncol.* 2015, *16*, 490–491. [CrossRef]
- Guyton, K.Z.; Loomis, D.; Grosse, Y.; El Ghissassi, F.; Bouvard, V.; Benbrahim-Tallaa, L.; Guha, N.; Mattock, H.; Straif, K.; International Agency for Research on Cancer Monograph Working Group. Carcinogenicity of pentachlorophenol and some related compounds. *Lancet Oncol.* 2016, 17, 1637–1638. [CrossRef]
- Grosse, Y.; Loomis, D.; Guyton, K.Z.; El Ghissassi, F.; Bouvard, V.; Benbrahim-Tallaa, L.; Mattock, H.; Straif, K.; International Agency for Research on Cancer Monograph Working Group. Some chemicals that cause tumours of the urinary tract in rodents. *Lancet Oncol.* 2017, 18, 1003–1004. [CrossRef]
- 7. Dugger, S.A.; Platt, A.; Goldstein, D.B. Drug development in the era of precision medicine. *Nat. Rev. Drug Discov.* **2018**, 17, 183–196. [CrossRef] [PubMed]
- 8. Ma, P.; Zemmel, R. Value of novelty? Nat. Rev. Drug Discov. 2002, 1, 571–572. [CrossRef]
- 9. Kingsmore, S.F.; Lindquist, I.E.; Mudge, J.; Gessler, D.D.; Beavis, W.D. Genome-wide association studies: Progress and potential for drug discovery and development. *Nat. Rev. Drug Discov.* **2008**, *7*, 221–230. [CrossRef]
- Lopes, M.C.; Zeggini, E.; Panoutsopoulou, K. Do genome-wide association scans have potential for translation? *Clin. Chem. Lab. Med.* 2011, 50, 255–260. [CrossRef]

- Visscher, P.M.; Brown, M.A.; McCarthy, M.I.; Yang, J. Five years of GWAS discovery. Am. J. Hum. Genet. 2012, 90, 7–24. [CrossRef] [PubMed]
- 12. Manivel, C.; Wick, M.R.; Abenoza, P.; Dehner, L.P. Teratoid hepatoblastoma. The nosologic dilemma of solid embryonic neoplasms of childhood. *Cancer* **1986**, *57*, 2168–2174. [CrossRef]
- 13. Misugi, K.; Reiner, C.B. A malignant true teratoma of liver in childhood. Arch. Pathol. 1965, 80, 409-412. [PubMed]
- 14. Czauderna, P.; Lopez-Terrada, D.; Hiyama, E.; Haberle, B.; Malogolowkin, M.H.; Meyers, R.L. Hepatoblastoma state of the art: Pathology, genetics, risk stratification, and chemotherapy. *Curr. Opin. Pediatr.* **2014**, *26*, 19–28. [CrossRef]
- 15. Lopez-Terrada, D.; Alaggio, R.; de Davila, M.T.; Czauderna, P.; Hiyama, E.; Katzenstein, H.; Leuschner, I.; Malogolowkin, M.; Meyers, R.; Ranganathan, S.; et al. Towards an international pediatric liver tumor consensus classification: Proceedings of the Los Angeles COG liver tumors symposium. *Mod. Pathol.* **2014**, *27*, 472–491. [CrossRef]
- 16. Russo, P. Liver including tumors, gallbladder, and biliary tree. In *Potter's Pathology of the Fetus, Infant and Child*, 2nd ed.; Gilbert-Barness, E., Ed.; Mosby-Elsevier: Philadelphia, PA, USA, 2007; pp. 1207–1280.
- Honeyman, J.N.; Simon, E.P.; Robine, N.; Chiaroni-Clarke, R.; Darcy, D.G.; Lim, I.I.; Gleason, C.E.; Murphy, J.M.; Rosenberg, B.R.; Teegan, L.; et al. Detection of a recurrent DNAJB1-PRKACA chimeric transcript in fibrolamellar hepatocellular carcinoma. *Science* 2014, 343, 1010–1014. [CrossRef]
- 18. Sergi, C.M. Hepatocellular Carcinoma, Fibrolamellar Variant: Diagnostic Pathologic Criteria and Molecular Pathology Update. A Primer. *Diagnostics* **2015**, *6*, 3. [CrossRef]
- 19. Shuman, C.; Beckwith, J.B.; Weksberg, R. Beckwith-Wiedemann Syndrome. In *GeneReviews((R))*; Adam, M.P., Ardinger, H.H., Pagon, R.A., Wallace, S.E., Bean, L.J.H., Stephens, K., Amemiya, A., Eds.; NCBI, University of Washington: Seattle, WA, USA, 1993.
- 20. Cohen, M.M., Jr. Beckwith-Wiedemann syndrome: Historical, clinicopathological, and etiopathogenetic perspectives. *Pediatr. Dev. Pathol.* **2005**, *8*, 287–304. [CrossRef]
- 21. Dasouki, M.; Barr, M., Jr. Trisomy 18 and hepatic neoplasia. Am. J. Med. Genet. 1987, 27, 203–205. [CrossRef]
- 22. Mamlok, V.; Nichols, M.; Lockhart, L.; Mamlok, R. Trisomy 18 and hepatoblastoma. *Am. J. Med. Genet.* **1989**, 33, 125–126. [CrossRef]
- 23. Maruyama, K.; Ikeda, H.; Koizumi, T. Hepatoblastoma associated with trisomy 18 syndrome: A case report and a review of the literature. *Pediatr. Int.* 2001, *43*, 302–305. [CrossRef] [PubMed]
- 24. Schnater, J.M.; Schouten-van Meeteren, A.Y.; Heins, Y.M.; Aronson, D.C. Hepatoblastoma in a patient with a partial trisomy 9p syndrome: A case report. *Cancer Genet. Cytogenet.* **2005**, *156*, 77–79. [CrossRef] [PubMed]
- Shah, R.; Tran, H.C.; Randolph, L.; Mascarenhas, L.; Venkatramani, R. Hepatoblastoma in a 15-month-old female with trisomy 13. *Am. J. Med. Genet. A* 2014, 164A, 472–475. [CrossRef] [PubMed]
- Nagata, T.; Mugishima, H.; Shichino, H.; Suzuki, T.; Chin, M.; Koshinaga, S.; Inoue, M.; Harada, K. Karyotypic analyses of hepatoblastoma. Report of two cases and review of the literature suggesting chromosomal loci responsible for the pathogenesis of this disease. *Cancer Genet. Cytogenet.* 1999, 114, 42–50. [CrossRef]
- Parada, L.A.; Limon, J.; Iliszko, M.; Czauderna, P.; Gisselsson, D.; Hoglund, M.; Kullendorff, C.M.; Wiebe, T.; Mertens, F.; Johansson, B. Cytogenetics of hepatoblastoma: Further characterization of 1q rearrangements by fluorescence in situ hybridization: An international collaborative study. *Med. Pediatr. Oncol.* 2000, 34, 165–170. [CrossRef]
- Begemann, M.; Trippett, T.M.; Lis, E.; Antunes, N.L. Brain metastases in hepatoblastoma. *Pediatr. Neurol.* 2004, 30, 295–297. [CrossRef]
- 29. Endo, E.G.; Walton, D.S.; Albert, D.M. Neonatal hepatoblastoma metastatic to the choroid and iris. *Arch. Ophthalmol.* **1996**, *114*, 757–761. [CrossRef]
- Matsunaga, T.; Sasaki, F.; Ohira, M.; Hashizume, K.; Hayashi, A.; Hayashi, Y.; Mugishima, H.; Ohnuma, N.; Japanese Study Group for Pediatric Liver, T. Analysis of treatment outcome for children with recurrent or metastatic hepatoblastoma. *Pediatr. Surg. Int.* 2003, 19, 142–146. [CrossRef]
- 31. Neu, S.M. Hepatoblastoma in an equine fetus. J. Vet. Diagn. Investig. 1993, 5, 634–637. [CrossRef]
- 32. Prater, P.E.; Patton, C.S.; Held, J.P. Pleural effusion resulting from malignant hepatoblastoma in a horse. *J. Am. Vet. Med. Assoc.* **1989**, 194, 383–385.
- 33. Loynachan, A.T.; Bolin, D.C.; Hong, C.B.; Poonacha, K.B. Three equine cases of mixed hepatoblastoma with teratoid features. *Vet. Pathol.* **2007**, *44*, 211–214. [CrossRef] [PubMed]
- Kim, L.; Park, Y.N.; Kim, S.E.; Noh, T.W.; Park, C. Teratoid hepatoblastoma: Multidirectional differentiation of stem cell of the liver. Yonsei Med. J. 2001, 42, 431–435. [CrossRef]
- 35. Zimmermann, A. The emerging family of hepatoblastoma tumours: From ontogenesis to oncogenesis. *Eur. J. Cancer* 2005, *41*, 1503–1514. [CrossRef] [PubMed]
- Zimmermann, A. Pediatric liver tumors and hepatic ontogenesis: Common and distinctive pathways. *Med. Pediatr. Oncol.* 2002, 39, 492–503. [CrossRef] [PubMed]
- 37. Zimmermann, A. Hepatoblastoma with cholangioblastic features ('cholangioblastic hepatoblastoma') and other liver tumors with bimodal differentiation in young patients. *Med. Pediatr. Oncol.* **2002**, *39*, 487–491. [CrossRef] [PubMed]
- Sergi, C.; Adam, S.; Kahl, P.; Otto, H.F. The remodeling of the primitive human biliary system. *Early Hum. Dev.* 2000, 58, 167–178. [CrossRef]

- 39. Sergi, C.; Kahl, P.; Otto, H.F. Contribution of apoptosis and apoptosis-related proteins to the malformation of the primitive intrahepatic biliary system in Meckel syndrome. *Am. J. Pathol.* **2000**, *156*, 1589–1598. [CrossRef]
- Sergi, C.; Adam, S.; Kahl, P.; Otto, H.F. Study of the malformation of ductal plate of the liver in Meckel syndrome and review of other syndromes presenting with this anomaly. *Pediatr. Dev. Pathol.* 2000, *3*, 568–583. [CrossRef] [PubMed]
- Fiegel, H.C.; Gluer, S.; Roth, B.; Rischewski, J.; von Schweinitz, D.; Ure, B.; Lambrecht, W.; Kluth, D. Stem-like cells in human hepatoblastoma. J. Histochem. Cytochem. 2004, 52, 1495–1501. [CrossRef]
- 42. Variend, S.; Spicer, R.D.; Mackinnon, A.E. Teratoid Wilms' tumor. Cancer 1984, 53, 1936–1942. [CrossRef]
- Zhou, S.; O'Gorman, M.R.; Yang, F.; Andresen, K.; Wang, L. Glypican 3 as a Serum Marker for Hepatoblastoma. Sci. Rep. 2017, 7, 45932. [CrossRef] [PubMed]
- 44. Xiong, X.L.; Qin, H.; Yan, S.Q.; Zhou, L.S.; Chen, P.; Zhao, D. Expression of glypican-3 is highly associated with pediatric hepatoblastoma: A systemic analysis. *Asian Pac. J. Cancer Prev.* **2015**, *16*, 1029–1031. [CrossRef] [PubMed]
- Ruck, P.; Xiao, J.C.; Pietsch, T.; Von Schweinitz, D.; Kaiserling, E. Hepatic stem-like cells in hepatoblastoma: Expression of cytokeratin 7, albumin and oval cell associated antigens detected by OV-1 and OV-6. *Histopathology* 1997, 31, 324–329. [CrossRef] [PubMed]
- Haque, S.; Haruna, Y.; Saito, K.; Nalesnik, M.A.; Atillasoy, E.; Thung, S.N.; Gerber, M.A. Identification of bipotential progenitor cells in human liver regeneration. *Lab. Investig.* 1996, 75, 699–705. [PubMed]
- Haruna, Y.; Saito, K.; Spaulding, S.; Nalesnik, M.A.; Gerber, M.A. Identification of bipotential progenitor cells in human liver development. *Hepatology* 1996, 23, 476–481. [CrossRef] [PubMed]
- 48. Thorgeirsson, S.S. Hepatic stem cells in liver regeneration. FASEB J. 1996, 10, 1249–1256. [CrossRef]
- Sadri, A.R.; Jeschke, M.G.; Amini-Nik, S. Advances in Liver Regeneration: Revisiting Hepatic Stem/Progenitor Cells and Their Origin. Stem Cells Int. 2016, 2016, 7920897. [CrossRef]
- 50. Nirmala, V.; Chopra, P.; Machado, N.O. An unusual adult hepatic teratoma. Histopathology 2003, 43, 306–308. [CrossRef]
- 51. Verma, M.; Agarwal, S.; Mohta, A. Primary mixed germ cell tumour of the liver–a case report. *Indian J. Pathol. Microbiol.* **2003**, *46*, 658–659.
- 52. Winter, T.C., 3rd; Freeny, P. Hepatic teratoma in an adult. Case report with a review of the literature. *J. Clin. Gastroenterol.* **1993**, 17, 308–310. [CrossRef]
- 53. Meyers, R.L. Tumors of the liver in children. Surg. Oncol. 2007, 16, 195–203. [CrossRef] [PubMed]
- Moll, A.; Krenauer, A.; Bierbach, U.; Till, H.; Hirsch, W.; Leuschner, I.; Schmitz, N.; Wittekind, C.; Aigner, T. Mixed hepatoblastoma and teratoma of the liver in a 3-year-old child: A unique combination and clinical challenge. *Diagn. Pathol.* 2009, 4, 37. [CrossRef] [PubMed]
- 55. Wang, L.L.; Filippi, R.Z.; Zurakowski, D.; Archibald, T.; Vargas, S.O.; Voss, S.D.; Shamberger, R.C.; Davies, K.; Kozakewich, H.; Perez-Atayde, A.R. Effects of neoadjuvant chemotherapy on hepatoblastoma: A morphologic and immunohistochemical study. *Am. J. Surg. Pathol.* **2010**, *34*, 287–299. [CrossRef] [PubMed]
- 56. Hereditary tyrosinemia. General discussion: Screening aspects. Can. Med. Assoc. J. 1967, 97, 1096–1098.
- 57. Forouhar, F.A.; Quinn, J.J.; Cooke, R.; Foster, J.H. The effect of chemotherapy on hepatoblastoma. *Arch. Pathol. Lab. Med.* **1984**, 108, 311–314.
- 58. Hiyama, E. Pediatric hepatoblastoma: Diagnosis and treatment. Transl. Pediatr. 2014, 3, 293–299. [CrossRef]
- 59. Sergi, C.; Dhiman, A.; Gray, J.A. Fine Needle Aspiration Cytology for Neck Masses in Childhood. An Illustrative Approach. *Diagnostics* **2018**, *8*, 28. [CrossRef]
- 60. Agarwala, S.; Gupta, A.; Bansal, D.; Vora, T.; Prasad, M.; Arora, B.; Kapoor, G.; Chinnaswamy, G.; Radhakrishnan, V.; Laskar, S.; et al. Management of Hepatoblastoma: ICMR Consensus Document. *Indian J. Pediatr.* 2017, *84*, 456–464. [CrossRef]
- 61. Aronson, D.C.; Czauderna, P.; Maibach, R.; Perilongo, G.; Morland, B. The treatment of hepatoblastoma: Its evolution and the current status as per the SIOPEL trials. *J. Indian Assoc. Pediatr. Surg.* **2014**, *19*, 201–207. [CrossRef]
- Pimpalwar, A.P.; Sharif, K.; Ramani, P.; Stevens, M.; Grundy, R.; Morland, B.; Lloyd, C.; Kelly, D.A.; Buckles, J.A.; de Ville De Goyet, J. Strategy for hepatoblastoma management: Transplant versus nontransplant surgery. *J. Pediatr. Surg.* 2002, 37, 240–245. [CrossRef]
- Ismail, H.; Broniszczak, D.; Kalicinski, P.; Dembowska-Baginska, B.; Perek, D.; Teisseyre, J.; Kluge, P.; Kosciesza, A.; Lembas, A.; Markiewicz, M. Changing treatment and outcome of children with hepatoblastoma: Analysis of a single center experience over the last 20 years. *J. Pediatr. Surg.* 2012, 47, 1331–1339. [CrossRef] [PubMed]
- Aoki, T.; Hino, M.; Koh, K.; Kyushiki, M.; Kishimoto, H.; Arakawa, Y.; Hanada, R.; Kawashima, H.; Kurihara, J.; Shimojo, N.; et al. Low Frequency of Programmed Death Ligand 1 Expression in Pediatric Cancers. *Pediatr. Blood Cancer* 2016, 63, 1461–1464. [CrossRef] [PubMed]