Early diagnosis of hereditary diffuse gastric cancer: (not only) an endoscopic challenge!

Authors

Institutions

Catarina Brandão¹, Mário Dinis-Ribeiro^{1,2}

Gastric cancer still represents a major cause of

death worldwide mostly due to late diagnosis [1].

Moreover, given an aging and increasing global

population, the number of cases is expected to in-

crease during the next decade even as incidence

For the intestinal subtype of gastric cancer ac-

cording to Lauren's classification, together with

Helicobacter pylori eradication and diet changes,

early endoscopic diagnosis is considered to be

the main cornerstone of overcoming the dismal

prognosis of patients who harbor gastric cancer

[3,4]. However, endoscopic diagnosis of diffuse

gastric cancer (DGC), even in advanced stages,

has always been considered a (our first!) chal-

lenge due to its scattered cell clusters and infiltra-

tive behavior with very often no or only minor lu-

One percent to 3% of all gastric cancers may be

declines [2].

minal changes.

¹ Instituto Português de Oncologia do Porto, Department of Gastroenterology, Porto, Portugal ² Department of Community Medicine, Information and Health Decision Sciences, Porto, Portugal

submitted 13. October 2016
accepted after revision
25. October 2016

Bibliography

DOI http://dx.doi.org/ 10.1055/s-0042-121003 Endoscopy International Open 2016; 04: E1311–E1312 © Georg Thieme Verlag KG Stuttgart • New York E-ISSN 2196-9736

Corresponding author Mário Dinis-Ribeiro

Instituto Português de Ocnologia – Gastrenterologia Rua Dr. Bernardino de Almedia Porto 4200-072 Portugal Phone: +35-1225504088 Fax: +35-1225504088 mario@med.up.pt

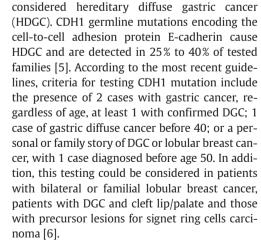

Management options for asymptomatic mutation carriers are (*our second!*) challenge. On one hand, prophylactic gastrectomy is recommended because of the significant risk of suffering of gastric cancer and, as discussed above, because neoplastic cells infiltrate the mucosa while preserving normal surface epithelium, making it easy to miss diffuse cancer on endoscopy [7]. On the other hand, a significant number of patients will never develop cancer and surgical options may lead to complications and significantly impact an individual's quality of life.

As an answer to these challenges, diverse attempts have been made to improve gastroscopy. These would serve endoscopic evaluation a) to screen all first-degree relatives of patients meeting criteria for CDH1 testing; and b) during annual endoscopic surveillance that may be proposed to patients who want to delay surgical treatment or have significant contraindications to surgery.

As for other organs (eg, Barrett's, ulcerative colitis), the lines of thoughts were: to inspect and clean the mucosa, to idenfity mucosal lesions and, even in the (most probable) absence of malignancy, to perform a (significant) number of biopsies (to overcome the multiple foci of neoplastic lesions) [8]. In 2010 the Cambridge protocol was published as a way to standardize procedures and improve cancer foci detection [9]. That protocol recommended that all endoscopically visible lesions be targeted and biopsies be taken of 6 random sample in each anatomical zones, including the antrum, transitional zone, body, fundus, and cardia (i.e., at least 30 biopsies). Nevertheless, Fujita H [10] reported an interesting study aimed at modeling bioptic diagnostic yield on the basis of the topographic distribution of cancer foci in a series of 10 gastrectomies in CDH1-mutation carriers. They concluded that on the basis of the number of sampled glands per biopsy in routine surveillance preoperative endoscopy, the theoretical number of biopsies necessary for a 90% rate of detection of (at least 1) neoplastic foci would be 1768 (ranging from 50 to 5832). Also, and contradicting the predilection for the distal stomach and the body-antral transitional zone noted by Charlton A et al. [11], Fujita H et al. suggested that the highest density of neoplastic foci was found in the anterior proximal fundus and cardia/proximal fundus.



In summary, our (third!) challenge is performing an adequate gastroscopy that includes at least 30 biopsies. As was the case with precancerous lesions in the intestine [12-14], methods of improving conventional endoscopy have been studied. Shaw D et al. performed 99 surveillance procedures in 33 patients using only targeted biopsies. Using white light endoscopy plus congo red-methylene blue chromoendoscopy if no lesions were found in white light endoscopy, 56 pale lesions (post dye application) were identified during 24 procedures (in 18 patients). Signet ring cell carcinoma (SRCC) was detected in 41% of these lesions and when a highly suspicious lesion was seen the targeted biopsy confirmed carcinoma in 91% of cases. Although this protocol may facilitate early detection of gastric cancer, its benefit may be limited to lesions greater than 4mm because pale lesions identified at chromoendoscopy appear to correspond to the larger foci of 4mm to 10mm [15]. Lim et al. studied 29 patients who fulfilled criteria for HDGC, but used high-resolution white light endoscopy with autofluorescence (AFI) and narrow band imaging (NBI), and both random and targeted biopsies were performed. Targeted biopsies identified 7 SRCC whereas in the 696 random biopsies, 22 SRCC foci (in line with Fujita data) were found. The additional use of targeted biopsies together with random biopsies identified a further 3 cases (19%). The authors concluded that high-quality white light endoscopic examination with random and targeted biopsies can identify early lesions and define surgical timing. However, only a limited utility was found for AFI and NBI and these findings together should be analyzed with caution because very few targeted biopsies correspond to SRCC [16].

In this issue of *Endoscopy International Open*, Huneburg et al. report on their attempt to improve endoscopic detection of HDGC by using high-resolution white light endoscopy and pan-gastric chromoendoscopy with indigo carmine combined with targeted and random biopsies in a case series of 7 patients with a proven CHH1 germline mutation scheduled for a presurgical (screening) procedure. Cambridge protocol was applied but only a single focus of SGCC was detected during random biopsies (i.e., 1 cancer for >250 biopsies performed, again in line with Fujita A). Also, most foci would be detected in corpus and proximal body, as stated in **Table 2** of the Huneburg et al. manuscript, which is not an easy position for any endoscopic procedure and again in line with histopathology studies by Fujita.

Taken together and with Huneberg's data, these reports suggest that: a) It will be extremely difficult to collect large series of patients (due to the rarity of this disease and also to the infrequent option of endoscopic surveillance); b) Standard high-quality gastroscopy should be performed and targeted biopsies performed whenever minute changes are seen, particularly in the proximal stomach; and c) Current virtual and standard chromoendoscopy do not provide additional information because they were developed/conceived to target other types of pathologic processes. Further research should focus on determining predictive features of endoscopic changes (e.g., preferred location, type, size, etc.) and potentially to test ways of performing targeted biopsies vs. random (to overcome the enormous number of biopsies), for instance with magnification methods incorporated in most endoscopes of the most recent generations or even confocal methods.

Competing interests: None

References

- 1 Parkin DM, Bray F, Ferlay J et al. Global cancer statistics, 2002. CA Cancer J Clin 2005; 55: 74–108
- 2 Herrero R, Parsonnet J, Greenberg ER. Prevention of gastric cancer. JAMA 2014; 312: 1197–1198
- 3 *De Angelis R, Sant M, Coleman MP* et al. Cancer survival in Europe 1999–2007 by country and age: results of EUROCARE-5 a population-based study. Lancet Oncol 2014; 15: 23–34
- 4 Dinis-Ribeiro M. Chromoendoscopy for early diagnosis of gastric cancer. Eur J Gastroenterol Hepatol 2006; 18: 831–838
- 5 *Guilford P, Hopkins J, Harraway J* et al. E-cadherin germiline mutations in familial gastric cancer. Nature 1998; 392: 402 405
- 6 *van der Post R, Vogellar I, Carneiro F.* Hereditary diffuse cancer: updated clinical guidelines with emphasis on germline CDH! Mutation carriers. J Med Gastro 2015; 52: 361–374
- 7 Norton JA, Ham CM, Van Dam J et al. CDH1 truncating mutations in the E-cadherin gene: an indication for total gastrectomy to treat hereditary diffuse gastric cancer. Ann Surg 2007; 245: 873–879
- 8 *Barber ME, Save V, Carneiro F* et al. Histopathological and molecular analysis of gastrectomy specimens from hereditary diffuse gastric cancer patients has implications for endoscopic surveillance of individuals at risk. J Pathol 2008; 216: 286–294
- 9 *Fitzgerald RC, Hardwick R, Huntsman D* et al. Hereditary diffuse gastric cancer: updated consensus guidelines for clinical management and directions for future research. J Med Genet 2010; 47: 436–444
- 10 Fujita H1, Lennerz JK, Chung DC et al. Endoscopic surveillance of patients with hereditary diffuse gastric cancer: biopsy recommendations after topographic distribution of cancer foci in a series of 10 CDH1mutated gastrectomies. Am J Surg Pathol 2012; 36: 1709–1717
- 11 Charlton A, Blair V, Shaw D et al. Hereditary diffuse gastric cancer: predominance of multiple foci of signet ring cell carcinoma in distal stomach and transitional zone. Gut 2004; 53: 814–820
- 12 Dinis-Ribeiro M, da Costa-Pereira A, Lopes C et al. Magnification chromoendoscopy for the diagnosis of gastric intestinal metaplasia and dysplasia. Gastrointest Endosc 2003; 57: 498–504
- 13 *Pimentel-Nunes P, Libânio D, Lage J* et al. A multicenter prospective study of the real-time use of narrow-band imaging in the diagnosis of premalignant gastric conditions and lesions. Endoscopy 2016; 48: 723–730
- 14 Lage J, Pimentel-Nunes P, Figueiredo PC et al. Light-NBI to identify highrisk phenotypes for gastric adenocarcinoma: do we still need biopsies? Scand J Gastroenterol 2016; 51: 501–506
- 15 Shaw D, Blair V, Framp A et al. Chromoendoscopy surveillance in hereditary diffuse gastric cancer: an alternative to prophylactic gastrectomy? Gut 2015; 54: 461–468
- 16 Lim YC, di Pietro M, O'Donovan M et al. Prospective cohort study assessing outcomes of patients from families fulfilling criteria for hereditary diffuse gastric cancer undergoing endoscopic surveillance. Gastrointest Endosc 2014; 80: 78–87
- 17 *Huneburg R, Marwitz T, van Heteren P* et al. Chromoendoscopy in combination with random biopsies does not improve detection of gastric cancer foci in CDH1 mutation positive patients. Endoscopy International Open 2016; 04: 1305 – 1310