JSES Open Access 3 (2019) 48-53



Contents lists available at ScienceDirect

# JSES Open Access

journal homepage: www.elsevier.com/locate/jses

# Incidence of clinically evident isolated axillary nerve injury in 869 primary anatomic and reverse total shoulder arthroplasties without routine identification of the axillary nerve



Christa L. Li<br/>Brizzi, BS, Jorge Rojas, MD, Jacob Joseph, BS, Alexander Bitzer, MD, Edward G. McFarland, MD  $^{\ast}$ 

Division of Shoulder Surgery, Department of Orthopaedic Surgery, The Johns Hopkins University, Baltimore, MD, USA

## ARTICLE INFO

Keywords: Axillary nerve lesion complications neurologic complications reverse total shoulder arthroplasty anatomic total shoulder arthroplasty primary shoulder arthroplasty

*Level of evidence:* Level IV, Case Series, Treatment Study **Background:** It has been suggested that, during primary shoulder arthroplasty, surgeons should identify the axillary nerve through direct visualization, palpation, or the "tug test" to prevent iatrogenic nerve injury. Our goal was to document the rate of isolated axillary nerve injury (IANI) in patients who had undergone primary anatomic total shoulder arthroplasty (TSA) or reverse total shoulder arthroplasty (RTSA) without routine identification of the axillary nerve.

**Methods:** Data on 869 cases of primary shoulder arthroplasty (338 TSAs and 531 RTSAs) performed by 1 surgeon between 2003 and 2017 were reviewed. Neither the tug test nor identification of the axillary nerve through palpation or visualization was used in any case. The primary outcome was new IANI documented within 3 months after arthroplasty. The frequency of IANI was summarized using point estimates and 95% confidence intervals (CIs).

**Results:** Six cases met the criteria for IANI. The overall incidence of IANI was 0.7% (95% CI, 0.3%-1.4%). The incidence of IANI was 0.3% (95% CI, 0%-1.6%) after TSA and 0.9% (95% CI, 0.3%-2.1%) after RTSA. All IANIs were cases of neurapraxia, and all patients had experienced complete neurologic recovery at last follow-up.

**Conclusion:** Complete, permanent IANI resulting from direct surgical trauma during primary shoulder arthroplasty can be avoided without using the tug test or routine identification of the nerve. A low incidence of partial temporary IANI can be expected, which may be related to indirect traction injuries. © 2019 The Author(s). Published by Elsevier Inc. on behalf of American Shoulder and Elbow Surgeons. This is an open access article under the CC BY-NC-ND license (http://creativecommons.org/licenses/by-

nc-nd/4.0/).

One of the major complications of shoulder arthroplasty is nerve injury. For anatomic total shoulder arthroplasty (TSA), the prevalence of nerve injury ranges from 1% to 4%.<sup>5,16</sup> The rate of nerve injury for primary reverse total shoulder arthroplasty (RTSA) ranges from 2% to 8%.<sup>3,7,16,28</sup> The most commonly reported pattern of nerve injury after primary TSA or RTSA is brachial plexopathy affecting 1 or more cords.<sup>5,16,20,26,27</sup> The second most common pattern of nerve injury is injury to individual peripheral nerves, of which the axillary nerve is the most frequently affected.<sup>2,16,19,20</sup> Axillary nerve injuries can be devastating if they are permanent because the deltoid muscle is the primary elevator of the arm.

E-mail address: emcfarl1@jhmi.edu (E.G. McFarland).

There are many potential causes of nerve injury after shoulder arthroplasty. The most common cause is stretching of the plexus during surgery by positioning of the arm.<sup>14,34</sup> Intraoperatively, excessive time with the operative arm in external rotation and extension, with either abduction or adduction, particularly during glenoid and humeral preparation, increases the risk of nerve injury.<sup>20,26,27</sup> A second possible cause is a stretch injury to the nerves caused by retractors used for visualization. A third mechanism is direct injury to the nerves caused by a retractor, saw, or scalpel. Other possible causes include peripheral nerve block, vascular injuries, and arm lengthening.<sup>17,18,20,27,35,38</sup>

To protect the axillary nerve from direct injury during primary shoulder arthroplasty, some authors have suggested that surgeons should routinely palpate the axillary nerve, expose the axillary nerve, or perform the "tug test" to isolate the axillary nerve.<sup>9,11,12</sup> The tug test was first described by Flatow and Bigliani,<sup>11</sup> who recommended that the surgeon direct the index finger posteriorly in the subdeltoid space, feeling for the circumflex branch of the axillary nerve while placing the other index finger medially into the

## https://doi.org/10.1016/j.jses.2018.12.002

This study was approved by the Johns Hopkins Medicine Institutional Review Board (IRB00133656).

<sup>\*</sup> Corresponding author: Edward G. McFarland, MD, Division of Shoulder and Elbow Surgery, Department of Orthopaedic Surgery, The Johns Hopkins University, 10753 Falls Rd, Pavilion II, Ste 215, Lutherville, MD 21093, USA.

<sup>2468-6026/© 2019</sup> The Author(s). Published by Elsevier Inc. on behalf of American Shoulder and Elbow Surgeons. This is an open access article under the CC BY-NC-ND license (http://creativecommons.org/licenses/by-nc-nd/4.0/).

subcoracoid space and over the axillary nerve. A gentle tug on the nerve with the subdeltoid index finger can be transmitted across the nerve and felt with the other index finger, allowing the surgeon to identify the nerve location and thereby protect it (Fig. 1). Although there is support for the use of the tug test, it has not been studied extensively or validated.<sup>12,30</sup> Moreover, the risk of direct injury to the axillary nerve when performing primary shoulder arthroplasty without routine identification of the nerve is undetermined. A previous study of patients undergoing open capsular shifts for shoulder instability reported that neither isolating the nerve nor performing the tug test was necessary to protect the nerve from direct injury during the procedure.<sup>24</sup>

The aim of this study was to document the rate and characteristics of clinically evident isolated axillary nerve injury (IANI) in patients who had undergone primary TSA or RTSA without axillary nerve identification through direct visualization, palpation of the nerve, or use of the tug test. We hypothesized that primary TSA and RTSA can be performed safely without isolating or palpating the axillary nerve or performing the tug test. The results of this study will help patients and surgeons understand the risks of clinically evident IANI after primary shoulder arthroplasty without routine identification of the axillary nerve.

## Materials and methods

## Patient selection

All patients aged 18 years or older who underwent elective shoulder arthroplasty at our institution performed by the senior author (E.G.M.) between January 1, 2003, and July 31, 2017, were identified using our shoulder arthroplasty database. We included patients who underwent primary shoulder arthroplasty (first elective TSA or RTSA). We excluded patients who underwent revision arthroplasty, which was defined as any procedure performed after failure of cup arthroplasty, hemiarthroplasty, TSA, or RTSA.

We identified 872 primary TSAs performed during the study period. Of these patients, 3 did not have at least 3 months of follow-up and were excluded, leaving 869 patients (99.7%) for analysis. Of these, 338 (39%) underwent primary TSA and 531 (61%) underwent primary RTSA. Our cohort consisted of 453 women and 416 men with a mean age ( $\pm$  standard deviation) of 67  $\pm$  11 years.

#### Surgical technique

All patients underwent general anesthesia with or without a single-injection interscalene block or interscalene catheter. Patients underwent RTSA or TSA by a deltopectoral approach in a semi-sitting beach-chair position. The Solar Total Shoulder System (Stryker, Mahwah, NJ, USA) was used for all TSAs. RTSAs were performed using the Encore Reverse Shoulder Prosthesis (DJO Surgical, Austin, TX, USA) or the Reunion RTSA system (Stryker). When the subscapularis tendon was present, the interval between it and the conjoint tendon was developed. A knee retractor was placed between the 2 muscles to protect the brachial plexus. The subscapularis tendon and capsule were then released as a single unit from the lesser tuberosity and from the junction of the humeral head and the proximal humeral shaft. A blunt Hohmann retractor was placed along the axillary pouch to protect the axillary nerve while the capsule was released medially.

The rotator cuff interval was released, and the arm was then extended, adducted, and externally rotated to allow the humeral head to dislocate (Fig. 2). This arm position has been associated with nerve alerts related to brachial plexus traction.<sup>26,27</sup> Although external rotation alone may be helpful during subscapularis and/or

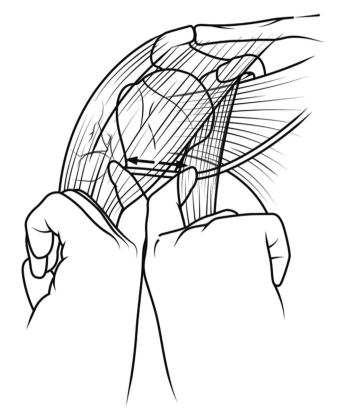

**Figure 1** Tug test ( $\rightarrow$ ). The index finger is directed posteriorly in the subdeltoid space while the other index finger is placed medially into the subcoracoid space and over the axillary nerve. A gentle tug on the nerve with the subdeltoid index finger can be transmitted across the nerve and felt with the other index finger, confirming that the nerve has been correctly identified. (Reproduced with permission from Chalmers PN, Van Thiel GS, Trenhaile SW. Surgical exposures of the shoulder. *J Am Acad Orthop Surg* 2016;24:250-8.)

capsule peel off to draw the lesser tuberosity away from the axillary nerve,<sup>29</sup> care was taken not to leave the arm in the extended, adducted, and externally rotated position for prolonged periods. Retractors were then placed circumferentially around the humeral head, with one placed inferiorly to protect the axillary nerve and one placed medially to protect the glenoid and brachial plexus. After the humeral head was removed, the glenoid was exposed. The labrum was resected circumferentially by releasing it from its capsular attachments. The capsule was released from the glenoid rim by use of electrocautery with care taken to stay directly on bone. We did not perform a 360° subscapularis release in any case.<sup>22,25</sup> The described exposure allowed direct access to the glenoid without palpating or exposing the axillary nerve or using the tug test. Video 1 shows performance of this technique.

## Study outcome

The primary outcome variable, IANI, was defined as the presence of an isolated new sensory or sensorimotor axillary nerve deficit documented in the medical record within 3 months of shoulder arthroplasty. The medical records of all included patients were reviewed in detail by 2 of the authors (C.L.L. and J.R.). Data on neurologic findings based on patient reports, physical examination findings, and electrodiagnostic studies were collected using a standard data collection form.

All physical examinations were performed by the senior author (E.G.M.) using the same examination protocol preoperatively and postoperatively. Preoperatively and postoperatively, the upper extremities were evaluated for sensation using light touch for the

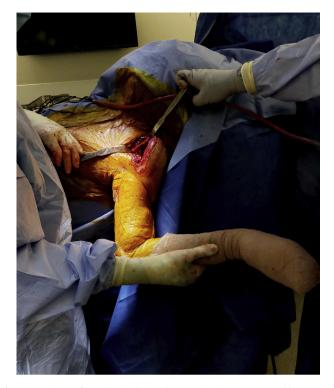

Figure 2 Position of arm during humeral preparation in extension, adduction, and external rotation.

axillary, ulnar, radial, and median nerves.<sup>32</sup> Sensation for all nerves was compared meticulously side to side, and any differences preoperatively or postoperatively were noted. Motor testing of the axillary nerve consisted of resisted abduction of the deltoid muscle at 90° of abduction preoperatively and postoperatively; this was compared with the contralateral side. All patients were evaluated each day while hospitalized and at 8 to 10 days, 6 weeks, and 12 weeks postoperatively. Indications for electromyography (EMG) included signs of brachial plexopathy or individual nerve injury with neurologic deficits that did not improve during the first 6 weeks after arthroplasty.

All cases of IANI were followed until complete resolution of neurologic symptoms or the date of the last documented follow-up. Documentation of neurologic status was recorded within defined periods (<3, 3-6, 7-12, or >12 months) to assess the timing of neurologic recovery. The extent of neurologic recovery was defined clinically as complete (ie, neurologic status returned to baseline), partial (ie, symptoms improved but residual deficit remained), or none (ie, deficit was unchanged from initial description), consistent with criteria used in prior studies.<sup>8,31</sup>

## Statistical analyses

The incidence of IANI was estimated for the whole cohort and for the TSA and RTSA subgroups using point estimates with their corresponding 95% confidence intervals (CIs). CIs were calculated using the Jeffreys interval method considering the low rate of events. A 2-tailed Z test was used to compare the incidence of IANI between primary TSA and RTSA. Continuous variables are reported as means and standard deviations, and categorical variables are reported as frequencies and percentages. P < .05was considered statistically significant. All analyses were performed using Stata software (version 14; StataCorp, College Station, TX, USA).

## Results

Six cases met our criteria for IANI, and all were neurapraxia lesions that resolved with no sequelae. Of the 6 IANIs, 5 occurred after RTSA and 1 occurred after TSA. The overall incidence of IANI for all patients was 0.7% (95% CI, 0.3%-1.4%). For TSA, the incidence of IANI was 0.3% (95% CI, 0%-1.6%). For RTSA, the incidence of IANI was 0.9% (95% CI, 0.3%-2.1%). Although RTSA was associated with a higher incidence of IANI than was TSA, this difference was not significant (P = .26).

The characteristics and clinical course of patients who experienced IANI are summarized in Table I. In the patient with an IANI after TSA, the deficit was both sensory and motor. Of the 5 patients with IANI after RTSA, 2 had both motor and sensory deficits whereas 3 had isolated sensory deficits. In the 3 patients with only sensory deficits, EMG was not performed and all deficits resolved within 6 months. In the 3 patients with sensory and motor changes (1 TSA and 2 RTSA patients), EMG confirmed partial IANI. All 3 patients experienced clinically complete recovery by 9 months. No patient had residual clinical sensory or motor changes at last follow-up.

## Discussion

In our patients, the incidence of IANI after primary TSA or RTSA was less than 1% and all isolated injuries were cases of neurapraxia that resolved completely. These findings suggest that to prevent iatrogenic direct complete injury to the axillary nerve during primary shoulder arthroplasty, routine identification of the nerve by performing palpation, visualization, or the tug test is unnecessary if precautions are taken to protect the nerve. Despite not palpating the axillary nerve, directly observing the axillary nerve, or performing the tug test on the axillary nerve, neurapraxia lesions were uncommon. This study supports the safety of not routinely identifying the axillary nerve during primary shoulder arthroplasty using the described surgical technique, but it does not show whether routine identification of the axillary nerve might reduce or prevent IANIs.

The incidence of IANI in our study (0.7%) is within the range of previously reported rates (0%-16%; Table II).<sup>1,6,15,16,18,20-22,26,37</sup> Our reported incidence of IANI after TSA of 0.3% is also comparable to previously reported rates of 0.72% to 1.8%.<sup>10,13,23,33</sup> Similarly, our reported incidence of IANI after primary RTSA of 0.9% is within the previously reported range of 0.42% to 16%.6,15,16,18,37 Although we found a higher incidence of IANI after RTSA (0.9%) than after TSA (0.3%), this difference was not significant. RTSA has been associated with a higher risk of nerve injury compared with TSA. Lädermann et al<sup>16</sup> compared the incidence of nerve injury in TSA vs. RTSA using postoperative EMG and nerve conduction studies (NCS) and found that RTSA was associated with a 10.9-fold greater risk of postoperative nerve injury than TSA. They reported 10 isolated nerve injuries, 6 of which were in the axillary nerve and all of which were in the RTSA group. They speculated that the greater risk of any neurologic injury during RTSA compared with TSA was attributable to excessive arm lengthening.

We defined nerve injury as a clinically evident sensory and/or motor deficit consistent with an axillary nerve injury. The use of clinical detection to define the incidence of nerve injury may lead to underdetection of subclinical axillary nerve injury, but the use of clinical detection alone has precedence in the literature.<sup>1,4,20,31,32</sup> Although electrodiagnostic studies can often detect subclinical nerve injury, this was not a prospective study to determine subclinical axillary nerve dysfunction. Our results are consistent with what one would expect when performing an examination for nerve injury alone without routine EMG-NCS, and this practice

Table I	
Characteristics and clinical course of axillary nerve injuries	

Case no.	Procedure	Sex	Age, yr	Diagnosis	Type of neurologic deficit	Time until neurologic deficit, wk	Subjective findings	Objective findings	EMG findings	Time until complete recovery, mo
1	TSA	F	57	Primary OA	Sensorimotor	12	Weakness, numbness	Weakness in elevation, drop-arm sign	Partial axillary neuropathy*	9
2	RTSA	М	63	OA with bone loss	Sensory	11	Dysesthesia, numbness	Decreased sensation	Not performed	6
3	RTSA	F	53	IMRCT with pseudoparalysis	Sensorimotor	2	Dysesthesia, numbness	Decreased sensation, weakness in elevation, drop-arm sign	Partial axillary neuropathy*	10
4	RTSA	М	85	CTA	Sensory	2	Numbness	Decreased sensation	Not performed	1
5	RTSA	F	70	RA	Sensorimotor	8	Weakness, numbness	Decreased sensation, weakness in elevation, drop-arm sign	Partial axillary neuropathy*	6
6	RTSA	Μ	59	CTA	Sensory	7	None	Decreased sensation	Not performed	1

*EMG*, electromyography; *TSA*, anatomic total shoulder arthroplasty; *F*, female; *OA*, osteoarthritis; *RTSA*, reverse total shoulder arthroplasty; *M*, male; *IMRCT*, irreparable massive rotator cuff tear; *CTA*, cuff tear arthropathy; *RA*, rheumatoid arthritis.

\* Abnormal spontaneous activity of the deltoid with fast-firing voluntary motor units of increased duration and amplitude.

represents the usual standard of care for detecting nerve injury after primary shoulder arthroplasty. Intraoperative neuromonitoring and postoperative electrodiagnostic studies have suggested that there are more subclinical injuries to the brachial plexus and individual nerves than commonly appreciated.<sup>1,21,26,27</sup> Nagda et al<sup>26</sup> documented episodes of nerve dysfunction in up to 57% of patients undergoing intraoperative neuromonitoring during shoulder hemiarthroplasty and TSA. Of these episodes, 16.7% involved the axillary nerve alone. In most cases, nerve dysfunction alerts occurred during humeral and glenoid preparation and returned to baseline after the arm was returned to a neutral position. These authors found that the most common arm position creating stress on the nerves was extension and external rotation with abduction or adduction. In a study of 36 patients undergoing TSA or RTSA with intraoperative neuromonitoring, Parisien et al<sup>2</sup> reported 203 nerve events in the 2 cohorts. Most nerve alerts in the brachial plexus occurred during humeral and glenoid preparation in both cohorts. The axillary nerve was the most frequently affected (27%) of all the peripheral nerves in both Aleem et al<sup>1</sup> used continuous intraoperative cohorts. neuromonitoring in 282 patients who underwent TSA, RTSA, or hemiarthroplasty to determine whether nerve alerts were associated with postoperative peripheral nerve injury. The greatest frequency of nerve alerts was noted for the axillary nerve, but no axillary nerve injuries were detected clinically after surgery. Two postoperative, clinically detectable peripheral nerve injuries occurred (0.7%), but both were radial nerve injuries. Lädermann et al<sup>16</sup> documented subclinical electromyographic changes involving mainly the axillary nerve in 47% of patients who underwent routine EMG-NCS after RTSA. However, all were partial injuries that resolved completely in less than 6 months.

Other factors have been suggested to contribute to the incidence of nerve injury after TSA or RTSA. In an anatomic study, Lädermann et al<sup>17</sup> suggested that the axillary nerve may also be at risk at the junction of the humeral head and humeral shaft in the posterior metaphyseal area. They recommended that care be taken when reaming the metaphysis to avoid posterior humeral cortical violation, particularly when having a low humeral cut and using a large reamer. It has been suggested that patients with decreased range of motion (<10° of passive external rotation with the arm at the side) or a history of open shoulder surgery<sup>26</sup> may be at increased risk of nerve injuries. Similarly, patients with pre-existing peripheral neuropathy or cervical radiculopathy may be at risk of increased neurologic symptoms postoperatively.<sup>16</sup> In our study, the small number of patients with IANI prohibited evaluation of these variables and their possible contributions to IANI.

To our knowledge, ours is the first study to report the incidence of clinically evident IANI after primary shoulder arthroplasty performed without routine identification of the axillary nerve. However, the study has limitations that should be considered when

Table II

Axillary nerve mononeuropathy	reported in the literature	after primary shoulder	arthroplasty

Author (year)	Procedure	No. of shoulders	No. of axillary nerve injuries (%)	Diagnostic basis	Type of neurologic deficit	Recovery (time until recovery, mo)
Torchia et al <sup>33</sup> (1997)	Primary TSA	113	1 (0.88)	NR	NR	NR (NR)
Edwards et al <sup>10</sup> (2002)	Primary HA and TSA	555	4 (0.72)	NR	NR	Complete in 2 patients (NR), none in 2 patients (NA)
Godenèche et al <sup>13</sup> (2002)	Primary TSA	268	2 (0.75)	Clinical	NR	None (NA)
Matsoukis et al <sup>23</sup> (2003)	Primary HA and TSA	55	1 (1.8)	NR	NR	Complete (NR)
Werner et al <sup>37</sup> (2005)	Primary RTSA	58	1 (1.7)	NR	NR	Complete (NR)
Boileau et al <sup>7</sup> (2006)	Primary RTSA	45	1 (2.2)	NR	NR	Partial (36)
Nagda et al <sup>26</sup> (2007)	Primary HA and TSA, revision TSA	30	3 (10)	EMG*	NR	NR (NR)
Lädermann et al <sup>18</sup> (2009)	Primary and revision RTSA	199	1 (0.50)	NR	NR	Complete (12)
Lädermann et al <sup>16</sup> (2011)	Primary TSA	23	0 (0)	NA	NA	NA
. ,	Primary RTSA	19	3 (16)	EMG <sup>†</sup>	Sensorimotor	Complete ( $\leq 6$ )
Walch et al <sup>36</sup> (2012)	Primary and revision RTSA	240	1 (0.42)	Clinical, EMG <sup>‡</sup>	Sensorimotor	Complete (5)

*TSA*, anatomic total shoulder arthroplasty; *NR*, not reported; *HA*, hemiarthroplasty; *NA*, not applicable; *RTSA*, reverse total shoulder arthroplasty; *EMG*, electromyography. \* All patients underwent intraoperative neurologic monitoring. Patients with intraoperative nerve alerts underwent diagnostic EMG at least 4 weeks postoperatively.

<sup>†</sup> All patients underwent EMG 3 weeks after surgery.

<sup>‡</sup> Patients did not undergo EMG routinely. EMG was performed after clinical diagnosis.

interpreting the results. First, the retrospective method of data collection introduces the possibility of missing transient yet clinically relevant events that may not have been reported by the patient or documented by the surgical team in the patient records. Second, without a control group in which the routine identification of the axillary nerve was performed, we cannot conclude that the presented technique is equivalent in, better at, or worse at preventing partial or complete IANI compared with routine performance of the tug test or palpation or visualization of the axial nerve. Third, our results are those of a high-volume, fellowship-trained shoulder and elbow surgeon who performs many primary and complex revision shoulder procedures.

The surgical technique described in this study may differ from the techniques used by other surgeons, who may resect the anterior capsule or release the subscapularis inferiorly to increase excursion of this muscle. Similarly, the presented surgical technique may differ from that required to expose the glenoid in patients with major scarring in the anterior-inferior glenoid. Consequently, our conclusions cannot be extrapolated to primary shoulder arthroplasty performed with a more extensive capsular release, such as that performed with the 360° subscapularis release,<sup>22,25</sup> or to patients undergoing revision arthroplasty.

Other factors may have influenced our results. Prosthetic designs changed during the study period, which may have affected the axillary nerve position or tension. The retractors we used around the shoulder may not be the same as those used by other surgeons. During humeral and glenoid preparation, the arm was purposely kept out of an abducted and externally rotated position as much as possible to minimize traction on the brachial plexus and the peripheral nerves. In our study, surgical exposure of the glenoid did not include a 360° release of the subscapularis tendon, so it is possible that in the cohort studied, the final range of motion postoperatively, especially external rotation, might be less than that in other studies in which a 360° release was performed.

#### Conclusion

Our results suggest that when performing primary TSA or RTSA, the tug test or palpation or visualization of the axillary nerve may not be necessary to prevent complete, permanent IANI resulting from direct surgical trauma if proper precautions are taken to protect the nerve. When IANIs do occur, they are typically cases of neurapraxia that resolve within a year. This study is limited to 1 surgical technique for exposing the glenohumeral joint and should not be extrapolated to other techniques.

#### Disclaimer

The authors, their immediate families, and any research foundations with which they are affiliated have not received any financial payments or other benefits from any commercial entity related to the subject of this article.

Funded in part by the Wayne H Lewis Endowed Professorship and the Bill and Donna Marriott Research Fund.

#### Supplementary data

Supplementary data to this article can be found online at https://doi.org/10.1016/j.jses.2018.12.002.

## References

1. Aleem AW, Wilent WB, Narzikul AC, Kuntz AF, Chang ES, Williams GR, et al. Incidence of peripheral nerve injury during shoulder arthroplasty when motor evoked potentials are monitored. J Clin Monit Comput 2018;32:897–906. https://doi.org/10.1007/s10877-017-0080-5.

- Apaydin N, Uz A, Bozkurt M, Elhan A. The anatomic relationships of the axillary nerve and surgical landmarks for its localization from the anterior aspect of the shoulder. Clin Anat 2007;20:273–7. https://doi.org/10.1002/ca.20361.
- Bacle G, Nové-Josserand L, Garaud P, Walch G. Long-term outcomes of reverse total shoulder arthroplasty: a follow-up of a previous study. J Bone Joint Surg Am 2017;99:454–61. https://doi.org/10.2106/jbjs.16.00223.
- Ball CM. Neurologic complications of shoulder joint replacement. J Shoulder Elbow Surg 2017;26:2125–32. https://doi.org/10.1016/j.jse.2017.04.016.
- Bohsali KI, Bois AJ, Wirth MA. Complications of shoulder arthroplasty. J Bone Joint Surg Am 2017;99:256–69. https://doi.org/10.2106/jbjs.16.00935.
- Boileau P, Watkinson DJ, Hatzidakis AM, Balg F. Grammont reverse prosthesis: design, rationale, and biomechanics. J Shoulder Elbow Surg 2005;14:147S–61S. https://doi.org/10.1016/j.jse.2004.10.006.
- Boileau P, Watkinson D, Hatzidakis AM, Hovorka I. Neer Award 2005: the Grammont reverse shoulder prosthesis: results in cuff tear arthritis, fracture sequelae, and revision arthroplasty. J Shoulder Elbow Surg 2006;15:527–40. https://doi.org/10.1016/j.jse.2006.01.003.
- Borgeat A, Ekatodramis G, Kalberer F, Benz C. Acute and nonacute complications associated with interscalene block and shoulder surgery: a prospective study. Anesthesiology 2001;95:875–80.
- Chalmers PN, Van Thiel GS, Trenhaile SW. Surgical exposures of the shoulder. J Am Acad Orthop Surg 2016;24:250–8. https://doi.org/10.5435/jaaos-d-14-00342.
- Edwards TB, Boulahia A, Kempf JF, Boileau P, Nemoz C, Walch G. The influence of rotator cuff disease on the results of shoulder arthroplasty for primary osteoarthritis: results of a multicenter study. J Bone Joint Surg Am 2002;84:2240–8.
- 11. Flatow EL, Bigliani LU. Tips of the trade. Locating and protecting the axillary nerve in shoulder surgery: the tug test. Orthop Rev 1992;21:503–5.
- 12. Gill TJ, Hawkins RJ, editors. Complications of shoulder surgery: treatment and prevention. Philadelphia, PA: Lippincott Williams & Wilkins; 2006.
- Godenèche A, Boileau P, Favard L, Le Huec JC, Lévigne C, Nové-Josserand L, et al. Prosthetic replacement in the treatment of osteoarthritis of the shoulder: early results of 268 cases. J Shoulder Elbow Surg 2002;11:11–8. https://doi.org/10. 1067/mse.2002.120140.
- Kam AW, Lam PH, Murrell GAC. Brachial plexus injuries during shoulder arthroplasty: what causes them and how to prevent them. Tech Shoulder Elbow Surg 2014;15:109–14. https://doi.org/10.1097/BTE.00000000000000030.
- Kohan EM, Chalmers PN, Salazar D, Keener JD, Yamaguchi K, Chamberlain AM. Dislocation following reverse total shoulder arthroplasty. J Shoulder Elbow Surg 2017;26:1238–45. https://doi.org/10.1016/j.jse.2016.12.073.
- Lädermann A, Lübbeke A, Melis B, Stern R, Christofilopoulos P, Bacle G, et al. Prevalence of neurologic lesions after total shoulder arthroplasty. J Bone Joint Surg Am 2011;93:1288–93. https://doi.org/10.2106/jbjs.j.00369.
- Lädermann A, Stimec BV, Denard PJ, Cunningham G, Collin P, Fasel JH. Injury to the axillary nerve after reverse shoulder arthroplasty: an anatomical study. Orthop Traumatol Surg Res 2014;100:105–8. https://doi.org/10.1016/j.otsr. 2013.09.006.
- Lädermann A, Williams MD, Melis B, Hoffmeyer P, Walch G. Objective evaluation of lengthening in reverse shoulder arthroplasty. J Shoulder Elbow Surg 2009;18:588–95. https://doi.org/10.1016/j.jse.2009.03.012.
- Lenoir H, Dagneaux L, Canovas F, Waitzenegger T, Pham TT, Chammas M. Nerve stress during reverse total shoulder arthroplasty: a cadaveric study. J Shoulder Elbow Surg 2017;26:323–30. https://doi.org/10.1016/j.jse.2016.07.020.
- Lynch NM, Cofield RH, Silbert PL, Hermann RC. Neurologic complications after total shoulder arthroplasty. J Shoulder Elbow Surg 1996;5:53–61.
- Malik AA, Aresti N, Plumb K, Cowan J, Higgs D, Lambert S, et al. Intraoperative nerve monitoring during total shoulder arthroplasty surgery. Shoulder Elbow 2014;6:90–4. https://doi.org/10.1177/1758573214526364.
- 22. Matsen FA III, Lippitt SB, Rockwood CA Jr, Wirth MA. Glenohumeral arthritis and its management. In: Rockwood CA Jr, Matsen FA III, Wirth MA, Lippitt SB, Fehringer EV, Sperling JW, editors. Rockwood and Matsen's the shoulder. Philadelphia, PA: Elsevier; 2017. p. 831–1042.
- Matsoukis J, Tabib W, Guiffault P, Mandelbaum A, Walch G, Nemoz C, et al. Shoulder arthroplasty in patients with a prior anterior shoulder dislocation. Results of a multicenter study. J Bone Joint Surg Am 2003;85-A:1417–24.
- McFarland EG, Caicedo JC, Kim TK, Banchasuek P. Prevention of axillary nerve injury in anterior shoulder reconstructions: use of a subscapularis muscle-splitting technique and a review of the literature. Am J Sports Med 2002;30:601-6. https://doi.org/10.1177/03635465020300042101.
- Mulieri PJ, Hussey MM, Frankle M. DJO surgical reverse shoulder prosthesis (RSP<sup>TM</sup>). In: Frankle M, Marberry S, Pupello D, editors. Reverse shoulder arthroplasty: biomechanics, clinical techniques, and current technologies. Cham, Switzerland: Springer; 2016. p. 343–56.
- Nagda SH, Rogers KJ, Sestokas AK, Getz CL, Ramsey ML, Glaser DL, et al. Neer Award 2005: peripheral nerve function during shoulder arthroplasty using intraoperative nerve monitoring. J Shoulder Elbow Surg 2007;16:S2–8. https://doi.org/10.1016/j.jse.2006.01.016.
- Parisien RL, Yi PH, Hou L, Li X, Jawa A. The risk of nerve injury during anatomical and reverse total shoulder arthroplasty: an intraoperative neuromonitoring study. J Shoulder Elbow Surg 2016;25:1122–7. https://doi. org/10.1016/j.jse.2016.02.016.
- Saltzman BM, Chalmers PN, Gupta AK, Romeo AA, Nicholson GP. Complication rates comparing primary with revision reverse total shoulder arthroplasty.

J Shoulder Elbow Surg 2014;23:1647–54. https://doi.org/10.1016/j.jse.2014.04. 015.

- Simone JP, Streubel PN, Sanchez-Sotelo J, Steinmann SP, Adams JE. Change in the distance from the axillary nerve to the glenohumeral joint with shoulder external rotation or abduction position. Hand (N Y) 2017;12:395–400. https:// doi.org/10.1177/1558944716668849.
- 30. Sperling JW, Cofield RH. Complications of shoulder arthroplasty. In: Iannotti JP, Williams GR, editors. Disorders of the shoulder: diagnosis and management: shoulder reconstruction. Baltimore, MD: Lippincott Williams & Wilkins; 2014. p. 451–70.
- Sviggum HP, Jacob AK, Mantilla CB, Schroeder DR, Sperling JW, Hebl JR. Perioperative nerve injury after total shoulder arthroplasty: assessment of risk after regional anesthesia. Reg Anesth Pain Med 2012;37:490–4. https://doi. org/10.1097/AAP.0b013e31825c258b.
- Tan EW, Ting BL, Jia X, Skolasky RL, McFarland EG. Diagnostic errors in orthopedic surgery: evaluation of resident documentation of neurovascular examinations for orthopedic trauma patients. Am J Med Qual 2013;28:60–8. https://doi.org/10.1177/1062860612447856.
- **33.** Torchia ME, Cofield RH, Settergren CR. Total shoulder arthroplasty with the Neer prosthesis: long-term results. J Shoulder Elbow Surg 1997;6:495–505.

- 34. Van Hoof T, Gomes GT, Audenaert E, Verstraete K, Kerckaert I, D'Herde K. 3D computerized model for measuring strain and displacement of the brachial plexus following placement of reverse shoulder prosthesis. Anat Rec (Hoboken) 2008;291:1173–85. https://doi.org/10.1002/ar.20735.
- Villacis D, Sivasundaram L, Pannell WC, Heckmann N, Omid R, Hatch GF III. Complication rate and implant survival for reverse shoulder arthroplasty versus total shoulder arthroplasty: results during the initial 2 years. J Shoulder Elbow Surg 2016;25:927–35. https://doi.org/10.1016/j.jse.2015.10.012.
- Walch G, Bacle G, Lädermann A, Nové-Josserand L, Smithers CJ. Do the indications, results, and complications of reverse shoulder arthroplasty change with surgeon's experience? J Shoulder Elbow Surg 2012;21:1470–7. https:// doi.org/10.1016/j.jse.2011.11.010.
- Werner CM, Steinmann PA, Gilbart M, Gerber C. Treatment of painful pseudoparesis due to irreparable rotator cuff dysfunction with the Delta III reverse-ball-and-socket total shoulder prosthesis. J Bone Joint Surg Am 2005;87:1476–86. https://doi.org/10.2106/jbjs.d.02342.
- Zumstein MA, Pinedo M, Old J, Boileau P. Problems, complications, reoperations, and revisions in reverse total shoulder arthroplasty: a systematic review. J Shoulder Elbow Surg 2011;20:146–57. https://doi.org/10.1016/j.jse. 2010.08.001.