Unilateral Axillary Pseudochromhidrosis-like Lesion Caused by Pediculosis Pubis

Tao Wang¹, Si Liang², Yue-Hua Liu¹, Christine Guo Lian³

¹Department of Dermatology, Peking Union Medical College Hospital, Peking Union Medical College and Chinese Academy of Medical Sciences, Beijing 100730. China

²Department of Dermatology, China-Japan Friendship Hospital, Beijing 100029, China

³Department of Pathology, Harvard Medical School, Brigham and Women's Hospital, Boston, Massachusetts 02115, USA

To the Editor: A 55-year-old homosexual man presented with complaints of right axillary redness for one week. He has been sexually active with a male partner during his travel to South China in hot weather about a month ago. Physical examination revealed redness in his right axillary area, which stained his white clothing [Figure 1a]. A lot of mobile Pthirus pubis insects were visible on his axillary hair in the affected area [Figure 1b and 1c]. Dermatoscopy confirmed the presence of P. pubis on his right axillary hair [Figure 1d]. The patient was found with no other sexually transmitted diseases except P. pubis with a detailed laboratory test and physical examination. Microbiological studies revealed no bacterial or fungal etiology. Cotton stained with axillary sweat was seen. No systemic illnesses, genital lesions, or pruritus outside the axilla area were observed. A diagnosis of *P. pubis*-related pseudochromhidrosis of the axillary hairs was made. No lice or nits were detected in the beard, armpits, mustache, or evelashes. No other sexually transmitted diseases were identified. The right axillary area was shaved and treated with 10% sulfur ointment once daily for 3 days. The patient was advised to wash all clothing and fomites with insecticide. The color vanished quickly. Two weeks later, the itching was resolved and the nits disappeared. No relapse or recurrence was observed over a 12-month follow-up.

P. pubis, also known as crab louse or pubic louse, is commonly transmitted sexually^[1] and may infest pubic hair and perianal areas, legs, forearms, chest, eyebrows, axillary hair and beard, and rarely involves the eyelashes (phthiriasis palpebrarum). Interestingly, the patient showed only unilateral axillary disease. It may be related to the side-sleeping posture or specific sex position. Dermatoscopy enabled identification of the louse.^[2] However, a detailed sexual history and lifestyle evaluation are critical. For the management of P. pubis, 0.5% malathion lotion and 5% permethrin cream were recommended based on the new European guidelines.^[3] Such patients often have concomitant sexually transmitted disease, warranting screening for HIV, syphilis, gonorrhea, chlamydial infection, herpes, warts, and trichomoniasis.^[1] Pseudochromhidrosis is characterized by altered skin pigmentation due to the presence of surface compounds, molecules, or chromogenic bacteria in the sweat.^[4] Pseudochromhidrosis occurs when eccrine sweat reacts

Access this article online	
Quick Response Code:	Website: www.cmj.org
	DOI: 10.4103/0366-6999.180525

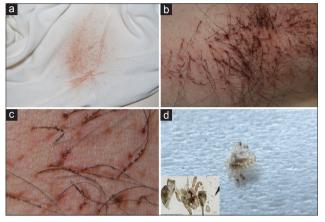

Figure 1: (a) Red color on the white underwear. (b) Red color and moving pediculosis pubis over the axillary. (c) A lot of moving pediculosis pubis and lice eggs on the axillary hairs in the red area. (d) Pediculosis pubis (with parasitic ovum) under the camera and dermatoscope (Hamamatsu, Japan, original magnification, $\times 10$).

with dyed clothing, paints, or chromogenic bacteria.^[5] *P. pubis* infections alter the skin color by deep dermal hemosiderin deposition from the bites and may stain the clothes with minute droplets of blood and crusts, prompting medical attention.

In conclusion, we report a case of *P. pubis*-induced unilateral axillary pseudochromhidrosis-like lesion. *P. pubis* is a rare clinical disease, usually infected through sexual intercourse. In the differential diagnosis, clinicians should be alert to the possibility of other sexually transmitted diseases.

Address for correspondence: Dr. Yue-Hua Liu, Department of Dermatology, Peking Union Medical College Hospital, Peking Union Medical College and Chinese Academy of Medical Sciences, Beijing 100730, China E-Mail: yuehualiu@263.net

This is an open access article distributed under the terms of the Creative Commons Attribution-NonCommercial-ShareAlike 3.0 License, which allows others to remix, tweak, and build upon the work non-commercially, as long as the author is credited and the new creations are licensed under the identical terms.

© 2016 Chinese Medical Journal | Produced by Wolters Kluwer - Medknow

Received: 14-12-2015 Edited by: Qiang Shi How to cite this article: Wang T, Liang S, Liu YH, Lian CG. Unilateral Axillary Pseudochromhidrosis-like Lesion Caused by Pediculosis Pubis. Chin Med J 2016;129:1133-4.

Financial support and sponsorship Nil.

Conflicts of interest

There are no conflicts of interest.

REFERENCES

- Ko CJ, Elston DM. Pediculosis. J Am Acad Dermatol 2004;50:1-12. doi: 10.1016/S0190-9622(03)02729-4.
- 2. Paštar Z, Lipozencic J. Significance of dermatoscopy in genital

dermatoses. Clin Dermatol 2014;32:315-8. doi: 10.1016/j. clindermatol.2013.08.016.

- Scott GR, Chosidow O; IUSTI/WHO. European guideline for the management of pediculosis pubis, 2010. Int J STD AIDS 2011;22:304-5. doi: 10.1258/ijsa.2011.011114.
- Xiao XM, Xu HX, Li CR, Wang BX. Unilateral chromhidrosis versus unilateral pseudochromhidrosis: An interesting phenomenon. Clin Exp Dermatol 2015;40:572-4. doi: 10.1111/ced.12555.
- 5. Hill S, Duffill M, Lamont D, Rademaker M, Yung A. Pseudochromhidrosis: Blue discolouration of the head and neck. Australas J Dermatol 2007;48:239-41. doi: 10.1111/j.1440-0960.20 07.00395.x.