ELSEVIER

Contents lists available at ScienceDirect

Trauma Case Reports

journal homepage: www.elsevier.com/locate/tcr



Case Report

Isolated open bronchus fracture after open die forging

Isabella B. Metelmann a,*, Annett Oltmans b, Sebastian Kraemer

a Department of Visceral, Transplant, Thoracic and Vascular Surgery, University Hospital of Leipzig, Liebigstrasse 20, 04103 Leipzig, Germany

ARTICLE INFO

Keywords: Bronchus rupture Blunt chest trauma Bronchoscopy Thoracic trauma Tracheobronchial injury

ABSTRACT

We present a case of an isolated open bronchus rupture following blunt thoracic trauma. Tracheobronchial injuries (TBI) following blunt chest trauma are a rare but possibly life-threatening condition. Though typically associated with additional injuries, high-energy blunt trauma led to perforating chest wound alone. A bronchial injury has not been seen neither in preoperative CT scan nor intraoperatively. This underlines the strong need for bronchoscopy in chest trauma as the only definitive diagnostic in bronchial lesions.

Case presentation

A 57-year-old male smith suffered a major chest trauma during open die forging of glowing steel. A 200-degree Celsius hot pliers lost its grip and was catapulted to his chest causing an about 4 cm long, left parasternal wound penetrating pleura. Patient suffered from severe pain and dyspnoea, but was awake and haemodynamically stable. Despite of small superficial lacerations on forehead and lower leg, no other injuries were found. CT scan showed displaced fracture of second rib with nondisplaced fracture of sternum. After trauma room assessment, patient was directly admitted to the operation theatre for video-assisted thoracoscopy. Apart from cardiac contusion with haemorrhagic pericardial effusion, hiliar vessels impressed skeletonized up until segmental bronchi, while not ruptured. A bronchial injury has not been seen neither in preoperative CT scan nor intraoperatively. Due to massive bronchial secretion, intraoperative bronchoscopy was necessary. After bronchial evacuation of large amounts of blood clots, a bronchial lesion between upper lobe and lingula got visible (Fig. 1). Via thoracotomy, rupture was treated with interrupted 4-0 monofilament absorbable suture and covered with pediculated pericardial patch. Underwater testing showed no air leakage. Patient recovered well from the operation and was discharged from hospital on tenth post-operative day.

Discussion

We present a case of an isolated open bronchus rupture following blunt thoracic trauma. Tracheobronchial injuries (TBI) following blunt chest trauma are a rare but possibly life-threatening condition [1]. While improved ambulant services reduced number of patients dying before reaching the hospital, most patients suffering from TBI die immediately [1–4]. Blunt trauma is typically associated with additional injuries for example of abdomen, head, vocal cords or spine [5]. This is due to typical mechanism of blunt chest trauma. One can differentiate between three usual ways of trauma: 1) "explosive rupture" by high intraluminal pressure during thoracic compression while glottis is closed; 2) deceleration trauma leading to shear stress on fixed points, e.g. carina; 3) tension on carinal tissue during extensive anterior-posterior thorax compression [6,7]. In our case, high-energy blunt trauma led to perforating wound

E-mail address: Isabella.metelmann@medizin.uni-leipzig.de (I.B. Metelmann).

https://doi.org/10.1016/j.tcr.2021.100460

^b Department of Pneumology, University Hospital of Leipzig, Liebigstrasse 20, 04103 Leipzig, Germany

Corresponding author.

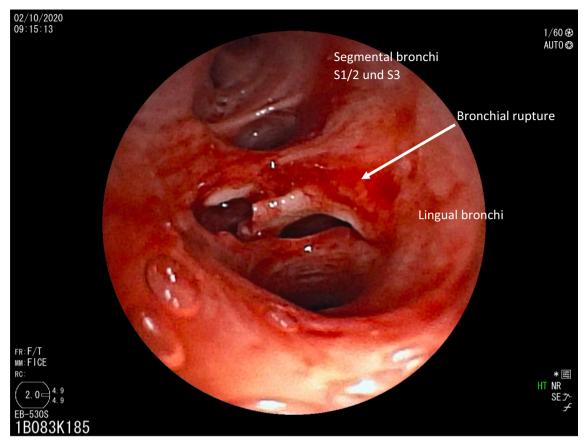

Fig. 1. Bronchial rupture between upper lobe and lingua.

with no other injuries. Even costal violation was small. Typically, TBI from penetrating traumas are located in the cervical site [5]. In blunt trauma, TBI is most often located within the first 2 cm of the right main bronchus [6]. Reasons for that may be the shorter right bronchus carrying the heavier right lung as well as higher exposure due to fewer surrounding tissue [6]. In our patient, subcarina between upper lobe and lingula may have been a predetermined breaking point from the accentuated collision directly on the left hemithorax.

Bronchoscopy remains the gold standard and only definitive diagnostic in bronchus lesions [5,8]. In our case, bronchus rupture was diagnosed via bronchoscopy alone. This underlines the strong need for bronchoscopy in chest trauma even if CT scan and thoracoscopic examination were unsuspicious.

Conclusion

Isolated TBI is an exceedingly rare trauma with the need for urgent interdisciplinary treatment. Bronchoscopy should be performed in all perforating chest trauma for safe evaluation of tracheobronchial tree.

Acknowledgments

We acknowledge support from Leipzig University for Open Access Publishing.

References

- [1] Lori M. van Roozendaal, Matthijs H. van Gool, Roy T.M. Sprooten, Bart A.E. Maesen, Martijn Poeze, Karel W.E. Hulsewé, et al., Surgical treatment of bronchial rupture in blunt chest trauma: a review of literature, Journal of Thoracic Disease 10 (9) (2018) 5576–5583, https://doi.org/10.21037/jtd.2018.08.22.
- [2] S. Bertelsen, P. Howitz, Injuries of the trachea and bronchi, Thorax 27 (2) (1972) 188-194, https://doi.org/10.1136/thx.27.2.188.
- [3] Marvin M. Kirsh, Mark B. Orringer, Douglas M. Behrendt, Herbert Sloan, Management of tracheobronchial disruption secondary to nonpenetrating trauma, Ann. Thorac. Surg. 22 (1) (1976) 93–101, https://doi.org/10.1016/S0003-4975(10)63961-6.
- [4] Seppo O. Taskinen, Jarmo A. Salo, Paavo E.A. Halttunen, Anssi R.A. Sovijärvi, Tracheobronchial rupture due to blunt chest trauma: a follow-up study, Ann. Thorac. Surg. 48 (6) (1989) 846–849, https://doi.org/10.1016/0003-4975(89)90683-8.
- [5] Tamer Altinok, Atilla Can, Management of tracheobronchial injuries, Eurasian J. Med. 46 (3) (2014) 209-215, https://doi.org/10.5152/eajm.2014.42.

- [6] Andy C. Kiser, Sean M. O'Brien, Frank C. Detterbeck, Blunt tracheobronchial injuries: treatment and outcomes, Ann. Thorac. Surg. 71 (6) (2001) 2059-2065, https://doi.org/10.1016/s0003-4975(00)02453-x.
- [7] Christos Prokakis, Efstratios N. Koletsis, Panagiotis Dedeilias, Fotini Fligou, Kriton Filos, Dimitrios Dougenis, Airway trauma: a review on epidemiology, mechanisms of injury, diagnosis and treatment, J. cardiothorac. Surg. 9 (2014) 117, https://doi.org/10.1186/1749-8090-9-117.
 [8] Panagiotis N. Symbas, Alexander G. Justicz, Richard R. Ricketts, Rupture of the airways from blunt trauma: treatment of complex injuries, Ann. Thorac. Surg. 54 (1) (1992) 177–183, https://doi.org/10.1016/0003-4975(92)91177-B.