α-Synucleinopathy associated with G51D SNCA mutation: a link between Parkinson's disease and multiple system atrophy?

Aoife P. Kiely · Yasmine T. Asi · Eleanna Kara · Patricia Limousin · Helen Ling · Patrick Lewis · Christos Proukakis · Niall Quinn · Andrew J. Lees · John Hardy · Tamas Revesz · Henry Houlden · Janice L. Holton

Received: 10 December 2012/Accepted: 1 February 2013/Published online: 12 February 2013 © The Author(s) 2013. This article is published with open access at Springerlink.com

Abstract We report a British family with young-onset Parkinson's disease (PD) and a G51D *SNCA* mutation that segregates with the disease. Family history was consistent with autosomal dominant inheritance as both the father and sister of the proband developed levodopa-responsive parkinsonism with onset in their late thirties. Clinical features show similarity to those seen in families with *SNCA* triplication and to cases of A53T *SNCA* mutation. Post-mortem brain examination of the proband revealed atrophy affecting frontal and temporal lobes in addition to the caudate,

H. Houlden, J. L. Holton are senior authors.

Electronic supplementary material The online version of this article (doi:10.1007/s00401-013-1096-7) contains supplementary material, which is available to authorized users.

A. P. Kiely (\boxtimes) · Y. T. Asi · H. Ling · A. J. Lees · J. Hardy · T. Revesz · J. L. Holton

Queen Square Brain Bank, UCL Institute of Neurology, London, UK

e-mail: a.kiely@ucl.ac.uk

J. L. Holton

e-mail: janice.holton@ucl.ac.uk

A. P. Kiely · Y. T. Asi · H. Ling · A. J. Lees · J. Hardy · T. Revesz · J. L. Holton
Department of Molecular Neuroscience. UCL Institute

Department of Molecular Neuroscience, UCL Institute of Neurology, Queen Square, London, UK

E. Kara · H. Ling · P. Lewis · A. J. Lees · J. Hardy · H. Houlden
Department of Molecular Neuroscience,

UCL Institute of Neurology, London, UK

E. Kara \cdot H. Ling \cdot P. Lewis \cdot A. J. Lees \cdot J. Hardy \cdot H. Houlden

Reta Lila Weston Institute of Neurological Studies, UCL Institute of Neurology, London, UK

putamen, globus pallidus and amygdala. There was severe loss of pigmentation in the substantia nigra and pallor of the locus coeruleus. Neuronal loss was most marked in frontal and temporal cortices, hippocampal CA2/3 subregions, substantia nigra, locus coeruleus and dorsal motor nucleus of the vagus. The cellular pathology included widespread and frequent neuronal α-synuclein immunoreactive inclusions of variable morphology and oligodendroglial inclusions similar to the glial cytoplasmic inclusions of multiple system atrophy (MSA). Both inclusion types were ubiquitin and p62 positive and were labelled with phosphorylation-dependent anti-α-synuclein antibodies In addition, TDP-43 immunoreactive inclusions were observed in limbic regions and in the striatum. Together the data show clinical and neuropathological similarities to both the A53T SNCA mutation and multiplication cases. The cellular neuropathological

P. Limousin

Unit of Functional Neurosurgery, UCL Institute of Neurology, London, UK

P. Limousin

Sobell Department of Motor Neuroscience and Movement Disorders, University College London, London, UK

P. Lewis

School of Pharmacy, University of Reading, Whiteknights, Reading, UK

C. Proukakis

Department of Clinical Neuroscience, UCL Institute of Neurology, London, UK

N. Ouinn

National Hospital for Neurology and Neurosurgery, Queen Square, London, $\ensuremath{\mathsf{U}} \ensuremath{\mathsf{K}}$



features of this case share some characteristics of both PD and MSA with additional unique striatal and neocortical pathology. Greater understanding of the disease mechanism underlying the G51D mutation could aid in understanding of α -synuclein biology and its impact on disease phenotype.

Keywords Parkinson's disease · Multiple system atrophy · α-Synuclein · SNCA

Abbreviations

1.0	
Αβ	Amyloid beta
ALS	Amyotrophic lateral
	sclerosis
CA	Cornu ammonis
CB	Coiled bodies
Cg	Cingulate gyrus
CN	Caudate nucleus
DF	Dentate fascia
DLB	Dementia with Lewy
	bodies
DMV	Dorsal motor nucleus of
	the vagus
FTLD	Frontotemporal lobar
	degeneration
GCI	Glial cytoplasmic
	inclusions
LB	Lewy bodies
LN	Lewy neurites
MSA	Multiple system atrophy
NAC	Non-amyloid-β-
	component
NCI	Neuronal cytoplasmic
	inclusions
NNI	Neuronal nuclear
	inclusions
PBs	Pale bodies
PNs	Pale neurites
PD	Parkinson's disease
Pt	Putamen
SLM	Stratum lacunosum-
	moleculare
SN	Substantia nigra
TAR-DNA-binding protein-43	TDP-43
WT	Wild type
	. J I

Introduction

The term α -synucleinopathy unites a group of neurodegenerative diseases which share the pathological hallmark of fibrillary inclusions in which α -synuclein protein is the major component. The three most common members of this group are Parkinson's disease (PD), dementia with Lewy bodies (DLB) and multiple system atrophy (MSA). PD and DLB have common neuropathological features including deposition of fibrillar α -synuclein in Lewy bodies (LB) and Lewy neurites (LN). In MSA, α -synuclein is aggregated in oligodendrocytes forming the hallmark lesion, the glial cytoplasmic inclusion (GCI), and also in neuronal cytoplasmic inclusions (NCIs), cell processes and to a lesser extent in neuronal and glial nuclei [1, 28].

Several missense mutations of the SNCA gene have been identified in families with autosomal dominant forms of PD. No SNCA mutation has been linked with MSA, however, polymorphisms of the gene have been associated with increased risk of the disease in Caucasian populations, although these results have not been replicated in all populations [2, 70, 71, 83]. The SNCA gene, which encodes the 140-amino acid protein α-synuclein, is located on chromosome 4q21-23. In Parkinson's disease, the first SNCA mutation to be described was A53T in a Greek-Italian family [62] and this was subsequently identified in families of Asian, Swedish and Polish origin [5, 12, 42, 49, 59, 61, 66, 77]. Two further missense mutations of SNCA were identified, A30P [43] and E46K [84] in German and Basque families, respectively. Very recently, we have reported the novel H50Q SNCA mutation [65]. Missense mutations in the N-terminal region of α-synuclein are reported to have a direct impact on α-synuclein conformation and function. The A53T and E46K mutant forms of α-synuclein exhibit faster fibrillisation kinetics than wild-type protein [12], while fibrillisation of the A30P mutant protein is slower and results in fewer complex fibrils in LBs [47]. Duplication and triplication of SNCA have been discovered in a small number of families and sporadic cases of levodopa-responsive PD and, where described, pathological features of PD, in addition to GCIs similar to those of MSA, are observed [10, 22, 27, 31, 32, 55, 56]. The number of SNCA locus replicates is known to influence disease progression, such that triplication causes earlier onset and a more rapid clinical course than SNCA duplication [31, 75].

Pathological inclusions of fibrillar α -synuclein have distinct morphologies and distribution depending on disease type. For example, in PD, the characteristic LBs and LNs occur in brainstem nuclei and usually exhibit a hierarchical spread to involve limbic and neocortical regions with disease progression [8], although not all cases conform to the proposed pattern of disease progression [36]. In MSA, GCIs are the most abundant form of fibrillar α -synuclein inclusion and together with neuronal cytoplasmic or nuclear inclusions are distributed widely in the striatonigral, olivopontocerebellar and other regions [1, 4, 33, 60].

We report a family with young-onset PD and a mutation in SNCA that segregates with the disease. We describe an α -synucleinopathy with both PD and MSA-like



neuropathological features together with involvement of the striatum and severe CA2/3 neuronal loss. The distribution of neuronal and oligodendroglial inclusions immunoreactive for α -synuclein, ubiquitin and p62 is described. The phosphorylation state of α -synuclein within inclusions and the relationship of α -synuclein to intracellular accumulation of tau and TDP-43 are also investigated. Together the evidence reveals neuropathological similarities to both the A53T *SNCA* mutation and multiplication cases with additional unique striatal and neocortical pathology [27, 48].

Materials and methods

Brain tissue

The brain was donated to the Queen Square Brain Bank for Neurological Disorders, UCL Institute of Neurology using ethically approved protocols and stored for research under a licence issued by the Human Tissue Authority (No. 12198). Following fixation in 10 % buffered formalin, the right half brain was sliced in the coronal plane, examined and blocks were selected for paraffin wax embedding and histology.

Paraffin-embedded sections (8 µm) were stained using haematoxylin and eosin (H&E), Luxol fast blue/cresyl violet and Gallyas silver impregnation. Immunohistochemistry was performed as previously described [58] using primary antibodies detailed in Online Resource 1. Double immunofluorescence was detected using isotype specific anti-rabbit IgG or anti-mouse IgG secondary antibodies conjugated with either Alexa 488 or 594 fluorescent dyes (1:400) (Life technologies, Paisley, UK) followed by quenching of autofluorescence with 0.1 % Sudan Black/70 % ethanol (Sigma-Aldrich, Dorset, UK) solution for 10 min and mounting with glass coverslips using VECTAshield mounting media with 4',6-diamidino-2-phenylindole (DAPI) nuclear stain (Vector laboratories, Peterborough, UK). Images were visualised using confocal fluorescence microscopy (Leica DM5500 B).

Genetics

Sanger sequencing was performed for exon 3 of *SNCA* on family members for whom a DNA sample was available (affected sibling and unaffected mother). Genomic DNA was amplified through polymerase chain reaction (PCR) with the Roche Fast start master mix kit (primer sequences available upon request). After purification, the PCR product was sequenced bi-directionally with the BigDye Terminator v3.1 Cycle Sequencing Kit (Applied biosystems). Purified sequencing reaction products were run on

ABI 3730xl DNA analyser, sequencing results were analysed on Sequencher version 4.1.4 and variants identified were named based on the GenBank reference sequence with accession numbers NM_001146055.1 and NP_001139527.1. Variants identified were verified through re-sequencing a duplicate genomic DNA sample. To exclude larger genomic rearrangements in the *SNCA* region, genomic DNA samples from both affected siblings were run on Illumina Human660W-Quad BeadChip arrays and the results were analysed on Illumina Genome studio V2010.2.

Sequence alignment

Amino acid sequence data for α -synuclein from *Homo sapiens*, *Pan troglodytes*, *Sus scrofa*, *Mus musculus*, *Bos taurus*, *Xenopus laevis* and *Gallus gallus*, along with amino acid sequence data for human β and γ synuclein, were downloaded from NCBI. Sequence alignment was carried out using the basic local alignment search tool (BLAST, http://blast.ncbi.nlm.nih.gov). Secondary structure data for α -synuclein are based upon data from Ulmer and coworkers [80].

Results

Case history

At age 19, this British man presented with stiffness and tremor in his left hand. Examination revealed a classical parkinsonian rest tremor of the left arm and leg with bradykinesia, cogwheel rigidity and reduced left arm swing on walking. Eye movements were normal. His symptoms gradually involved his right side and he had a parkinsonian gait. At age 25, levodopa therapy was started with a good initial response, but 7 months later, he developed levodopa-induced choreiform movements which continued to be troublesome for a decade. Since age 28, he had progressive cognitive impairment with a mini mental state examination (MMSE) score of 24/30 at age 30 and 19/30 at age 32, neuropsychometry showed visual and verbal memory impairments and he later developed visual hallucination. At age 33, he was incapacitated by severe dysarthria, severe akinetic rigidity, postural hypotension with syncope and postural instability. Examination revealed limb myoclonus, spasticity and bilateral extensor plantar response. He started to have seizures in the last 8 years of his life but these were controlled using sodium valproate. He died at age 49 with a disease duration of 29 years.

His father died of a similar illness with onset of motor symptoms at age 39 and later developed dementia and died



of sepsis at age 47. His sister developed parkinsonism at age 40 and has had a good persistent levodopa response. She is now 48 years old and has mild peak dose dyskinesia, occasional visual hallucination and has not noted any cognitive impairment. The case history of the proband was previously published in a series on young onset Parkinson's disease (case 2M) [67].

Genetics

In the affected family members, an α -synuclein G > A heterozygous mutation at base 152, codon 51 causing a glycine to aspartic acid amino acid change (Fig. 1a). This mutation segregated with the disease in the family (Fig. 1b) and was not seen in over 4,500 control individuals. Multiplication of the α -synuclein gene had been previously excluded by SNP array analysis. The mutated amino acid is highly conserved across species down to invertebrates and is predicted to be damaging using PolyPhen-2 and SIFT (Fig. 2).

Neuropathological findings

The brain weighed 1,036 g and showed frontal and anterior temporal lobe atrophy (Fig. 3a, b). The hippocampus, amygdala, caudate, putamen and globus pallidus were reduced in volume and showed greyish discolouration (Fig. 3a, b). The subthalamic nucleus was of normal size with mild brown discolouration (Fig. 3b). There was severe loss of pigmentation of the substantia nigra (Fig. 3c, arrow) and mild pallor of the locus coeruleus (Fig. 3d, arrow). The medulla and cerebellum were macroscopically unremarkable (Fig. 3e).

Histological findings

Histological findings are summarised in Table 1 and illustrated in Figs. 4 and 5. The neocortical regions showed marked superficial vacuolation with neuronal loss and gliosis in all regions except the occipital cortex. Cortical neuronal depletion was most severe in the anterior temporal, piriform and insular cortices. In the hippocampal formation, neuronal loss affected all regions except the dentate fascia (DF) and this was most striking and severe in the CA2 and CA3 subregions where there was almost complete neuronal loss with accompanying gliosis. Mild neuronal loss accompanied by severe and uniformly distributed gliosis was observed in the caudate and putamen (Fig. 4i, j). There were virtually no remaining pigmented neurons in the substantia nigra pars compacta (Fig. 4h), and there was severe loss of neurons in the locus coeruleus and the dorsal motor nucleus of the vagus (DMV). No classical intraneuronal LBs were seen in the substantia nigra, locus coeruleus or DMV in H&E stained sections, likely due to the very severe neuronal loss. Cerebellar Purkinje cells were moderately depleted while the dentate nucleus was well preserved. In the rostral cervical spinal cord, the anterior horn motor neurons were preserved. Weakly basophilic NCIs with varied morphology, including well-defined round or oval structures and perinuclear annular or crescent shapes, were widespread and were prominent in the hippocampus, neocortex and striatum (Fig. 4a-k). Balloon neurons, best identified by αB-crystallin immunohistochemistry, were present in the frontal and temporal cortices and were most numerous in the cingulate gyrus (Fig. 4g).

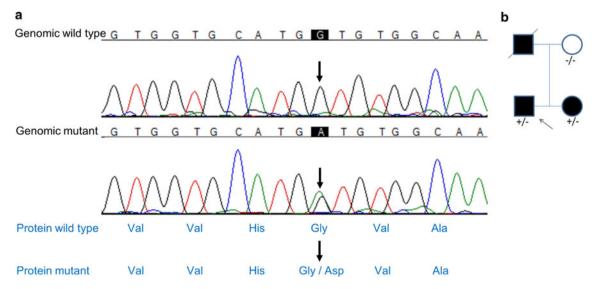

Fig. 1 *SNCA* mutation G51D. Chromatogram (*red* thymine, *blue* cytosine, *green* adenine and *black* guanine). Sanger sequencing of the SNCA gene identified a c.G152A mutation (*upper arrows*) in exon 3

of this gene as shown. This created a glycine to aspartic acid amino acid change (*lower arrows*)





Fig. 2 α-Synuclein protein structure and conservation as shown by amino acid sequence alignment. Amino acid sequence of human α-synuclein, showing regions of secondary structure (alpha helices highlighted in *green*). The G51 residue is indicated by an *arrow*, and sits in the middle of helix 2 (a). Sequence alignment of α-synuclein amino acid sequences from *Homo sapiens*, *Pan troglodytes*, *Sus scrofa*, *Mus musculus*, *Bos taurus*, *Xenopus laevis* and *Gallus gallus*.

Distribution and morphology of α -synuclein immunoreactive inclusions

Immunohistochemical staining for α-synuclein demonstrated widespread neuronal and glial inclusions (Table 1; Fig. 5). Amongst the areas most severely affected by neuronal α -synuclein pathology was the hippocampus (Fig. 5a-d), in which the DF and CA1 contained many inclusions. Inclusions were sparse in the CA2 and CA3 subregions reflecting the paucity of residual neurons in these areas. The caudate and putamen contained a remarkable load of neuronal α-synuclein-positive inclusions affecting all regions of each nucleus to a similar extent (Fig. 5e, f). In the neocortex, there was a distinct pattern in which the superficial and deep cortical laminae were most severely affected (Fig. 5g, h). NCIs had variable morphology; many were clearly defined globular inclusions resembling LBs (Fig. 5i), while others were annular or crescent shaped situated around the nucleus (Fig. 5j), less frequently they resembled neurofibrillary tangles (Fig. 5k). Small numbers of neurons showed a diffuse finely granular pattern of α-synuclein immunoreactivity (Fig. 51). In most areas,

The G51 residue highlighted in *yellow* and indicated by an *arrow* is conserved throughout these organisms (**b**). Sequence alignment of human α -, β - and γ -synuclein amino acid sequences, with the G51 residue is highlighted in *yellow* and indicated by an *arrow* (**c**). This residue is conserved in α - and β -synuclein, but is replaced by a serine residue in γ -synuclein

neuronal inclusions were accompanied by threads of varying width, up to $10 \mu m$, representing α -synuclein accumulation in cell processes. In cross section, these appeared as dots and round–oval structures. The argyrophilic nature of fibrillar α -synuclein inclusions was demonstrated using Gallyas silver impregnation (Fig. 5m–o).

Glial inclusions

A significant numbers of glial, α -synuclein-positive inclusions were observed, many of which resembled the GCIs of MSA (Fig. 6a–d) and thus are hereafter referred to as GCI-like, while others had appearances similar to coiled bodies (CBs) as previously described in PD [81]. The distribution of GCI-like pathology also resembled MSA as they were most frequent in the pontine base, cerebellar white matter and in the white matter underlying the motor cortex (Table 1). They were also immunoreactive for recognised GCI markers including α B-crystallin [63]. Double immunofluorescence of α -synuclein with the oligodendroglial marker olig-2 confirmed that GCI-like inclusions were in oligodendrocytes (Fig. 6a–d).



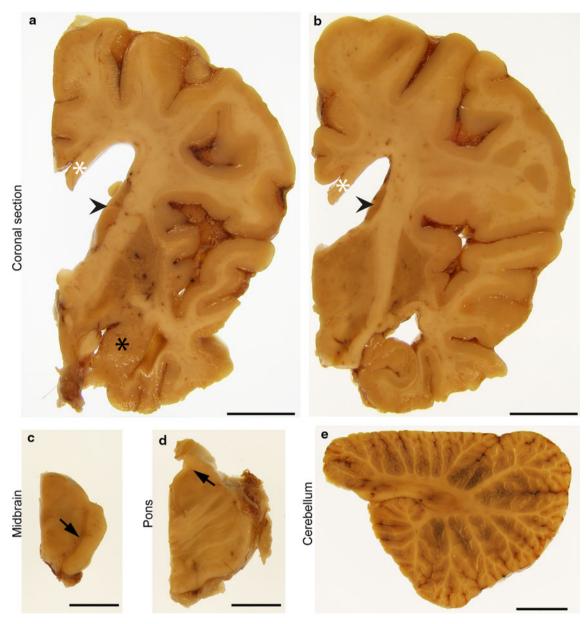

Fig. 3 Macroscopic features. Macroscopic images of formalin fixed right hemispheric brain slices (**a**, **b**), midbrain (**c**), pons (**d**) and cerebellum (**e**). There was severe atrophy of the temporal cortex with relative preservation of the superior temporal gyrus (**a**, **b**) and severe reduction in volume of white matter with thinning of the corpus callosum (**a**, **b** white asterisks). The caudate nucleus was reduced in volume (**a**, **b** arrow heads). There was reduction in size and grey

discolouration of both the putamen and the globus pallidus (**a**, **b**). The amygdala was small and darkly coloured (**a**, *black asterisk*). The hippocampus was moderately reduced in volume (**b**). The midbrain showed marked depigmentation of the substantia nigra (**c**, *arrow*). The pons was well preserved with severe pallor of the locus coeruleus (**d**, *arrow*). The cerebellum was macroscopically normal and the white matter was well preserved (**e**). *Scale bars* represent 15 mm

The relationship between microglia and astrocytes with α -synuclein pathology was also investigated. A subset of microglia, detected using the microglial marker iba-1, was observed in close proximity to, in some cases with processes encircling, α -synuclein inclusion containing neurons (Fig. 6e–g). A small number of microglia investigated in both the hippocampus and neocortex contained thread-like

 $\alpha\text{-synuclein}$ immunoreactivity (Fig. 6g inset, arrows). Marked reactive astrogliosis, detected by GFAP immunofluorescence, was observed, however, double immunofluorescence studies showed no $\alpha\text{-synuclein}$ immunoreactivity in astrocytic processes in any regions including the severely affected CA2, where there was a high density of $\alpha\text{-synuclein-positive}$ threads (Fig. 6h–j).



Table 1 Semi-quantitative assessment and regional distribution of neuronal loss and α -synuclein pathology

	Neuronal loss	Neuronal α-s	synuclein pat	hology		α-Synuclein	Oligodendroglial
		Annular or crescent	Globular	Diffuse	NFT-like	threads	α-synuclein inclusions
Cortex							
Frontal	+	++	+	+	_	++	+
Motor	+	++	+	+	_	+++	+
Temporal	+++	+++	+	+	_	+++	_
Parietal	+	+++	++	+	_	+++	_
Occipital	_	+	_	_	_	_	_
Cingulate	++	+++	++	+	_	+++	_
Insular	+++	+++	+	+	_	+++	_
Sub-cortical white matter							
Frontal	N/A	N/A	N/A	N/A	N/A	+	+
Motor	N/A	N/A	N/A	N/A	N/A	+	++
Temporal	N/A	N/A	N/A	N/A	N/A	+	+
Parietal	N/A	N/A	N/A	N/A	N/A	+	+
Occipital	N/A	N/A	N/A	N/A	N/A	+	_
Cingulate	N/A	N/A	N/A	N/A	N/A	+	+
Internal capsule	N/A	N/A	N/A	N/A	N/A	++	+
External capsule	N/A	N/A	N/A	N/A	N/A	++	+
Amygdala	+++	++	++	+	_	+++	+
Hippocampus							
DF	_	+++	+	+	_	++	_
CA4	++	++	+	+	+	+++	+
CA3	+++	+	+	_	_	++	_
CA2	+++	_	_	_	_	++	_
CA1	+	+++	+	+	+	+++	_
Subiculum	+	++	++	+	+	+++	_
Entorhinal cortex	++	+++	+	+	+	+++	_
Transentorhinal cortex	++	++	+	+	+	++	_
Caudate	+	+	+++	++	+	+++	_
Putamen	+	++	+++	++	+	+++	_
Globus pallidus	_	+	_	_	_	+	+
Thalamus	_	_	+	+	_	+	+
Subthalamic nucleus	_	_	_	+	_	++	_
Red nucleus	_	_	_	_	_	+	+
III nerve nucleus	_	+	+	+	_	+	_
Substantia nigra	+++	_	_	_	_	++	+
Locus coeruleus	+++	_	_	_	_	++	_
Pontine nuclei	_	_	_	+	_	+	+
Pontine base white matter	N/A	_	_	_	_	++	++
Dorsal motor nucleus of vagus	+++	_	_	_	_	++	_
Twelfth nerve nucleus	_	_	_	_	_	+	_
Inferior olive	+	_	_	++	_	+	_
Cerebellar hemisphere Purkinje cells	++	_	_	_	_	_	N/A
Cerebellar hemisphere white matter	N/A	N/A	N/A	N/A	N/A	++	++
Dentate nucleus	_	_	_	_	_	_	_
Cervical cord anterior horn	_	_	_	_	_	_	_
Cervical cord white matter	N/A	N/A	N/A	N/A	N/A	+	_

Oligodendroglial α -synuclein: cytoplasmic inclusions usually with similar morphology to GCIs of MSA, less frequently resembling coiled bodies N/A not applicable, NFT neurofibrillary tangle



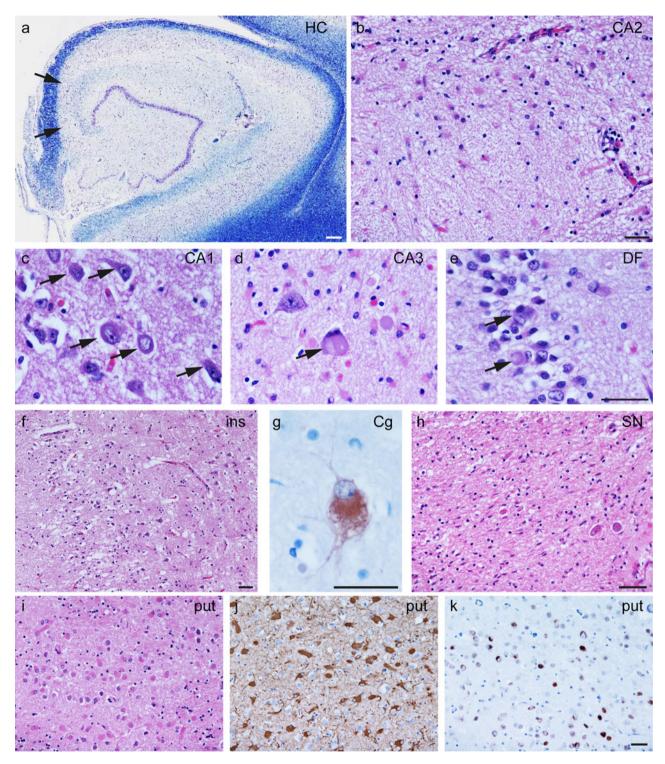

Fig. 4 Histological findings. Representative images from the hippocampus (\mathbf{a} – \mathbf{e}), insular cortex (ins, \mathbf{f}), cingulate gyrus (Cg, \mathbf{g}), substantia nigra (SN, \mathbf{h}) and putamen (put, \mathbf{i} – \mathbf{k}). In the hippocampus, there was severe neuronal loss in the CA2 and CA3 (\mathbf{a} , arrows). The CA2 showed few residual neurons (\mathbf{b}). Neuronal inclusions (arrows) with varying morphology are illustrated in the CA1 (\mathbf{c}), CA3 (\mathbf{d}) and the dentate fascia (DF, \mathbf{e}). Superficial laminae of the neocortex showed marked neuronal loss with microvacuolation illustrated in the insular cortex (ins, \mathbf{f}). Ballooned neurons were most frequent in the

cingulate gyrus (Cg, \mathbf{g}) . The substantia nigra (SN) shows severe loss of pigmented neurons accompanied by gliosis (\mathbf{h}) . Abundant eosinophilic reactive astrocytes are visualised in the putamen (put, \mathbf{i}) and confirmed by GFAP immunohistochemistry (\mathbf{j}) . TDP-43 immunoreactive inclusions were also detected in the putamen (\mathbf{k}) . Luxol fast blue (\mathbf{a}) , haematoxylin and eosin (H&E) $(\mathbf{b}-\mathbf{f}, \mathbf{h}, \mathbf{i})$, $\alpha \mathbf{B}$ -crystallin (\mathbf{g}) , GFAP (\mathbf{j}) TDP-43 (\mathbf{k}) . Scale bar 150 $\mu \mathbf{m}$ (\mathbf{a}) , scale bars in $(\mathbf{b}, \mathbf{e}-\mathbf{h})$, $(\mathbf{c}-\mathbf{e})$ are at the same magnification, as are $(\mathbf{i}-\mathbf{k})$



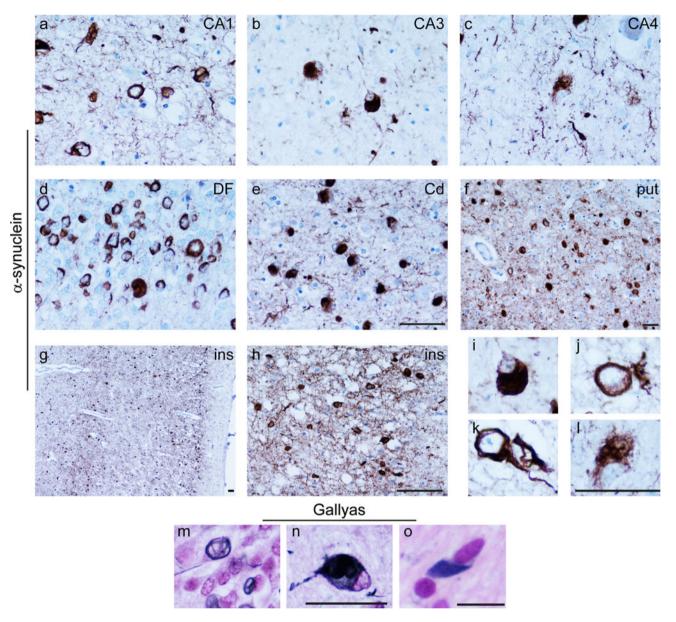

Fig. 5 Characterisation of neuronal and glial α -synuclein inclusions. Thread-like α -synuclein immunoreactivity was observed to be widespread, shown here within the hippocampal regions CA1, CA3 and CA4 (**a-c**), caudate nucleus (Cd, **e**), putamen (put, **f**) and insular cortex (ins, **g**, **h**). Neuronal cytoplasmic inclusions immunoreactive for α -synuclein had a number of different morphological appearances

Tau expression within neuronal inclusions and co-localisation with α -synuclein

Phosphorylated tau was identified using immunohistochemical staining for AT8, recognising Ser202 and Thr205 (Fig. 7a). This demonstrated granular pre-tangles, neurofibrillary tangles and neuropil threads in the hippocampal formation, most frequent in the CA1, CA4 and subiculum. They were also present in moderate numbers in the entorhinal and transentorhinal cortices and DF (shown in the DF, Online resource 2). There was no neocortical tau

globular (i), annular (j), neurofibrillary tangle-like (k) and diffuse (l). Gallyas silver impregnation demonstrated the presence of fibrillar protein in neuronal inclusions (*DF*, *m* and *CA4*, **n**) and also in GCI-like inclusions (pontine base, **o**). *Scale bars* in **e**–**h**, I represent 50 μm (**a**–**n**) (**a**–**e** are at the same magnification as are i–l, m and n). *Scale bar* in **o** represents 10 μm

pathology and only rare neuropil threads were found in the midbrain and pontine tegmenta. Overall the tau pathology conformed largely to Braak and Braak stage II Alzheimertype pathology, although involvement of the DF at this stage would not be expected [6]. Further support for Alzheimer-type tau deposition was provided using the AT100 antibody, recognising tau phosphorylated at Thr212 and Ser214 with paired helical filament conformation, which labelled a proportion of neurofibrillary tangles and by isoform specific antibodies, which showed a mixture of 3- and 4-repeat tau isoforms (Fig. 7b–d).



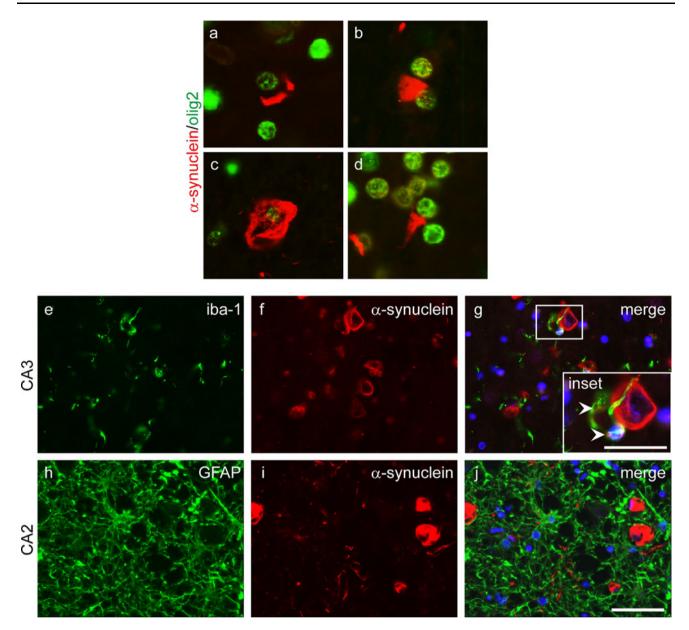

Fig. 6 Glial inclusions. Representative double immunofluorescence images probed with α-synuclein (red) and the oligodendroglial marker, olig2 (green). Composite merged images show α-synuclein immunoreactive inclusions in oligodendrocytes resembling GCIs in the white matter of the frontal cortex (\mathbf{a} , \mathbf{d}), the pons (\mathbf{b}) and the alveus of the hippocampus (\mathbf{c}). Close proximity is observed between a subset of activated microglia, as detected by iba-1 (green) and α-synuclein (red) inclusion containing neurons, this occasionally

involved encircling of α -synuclein-containing neurons by iba-1-positive processes (**e**-**g**). A small proportion of these microglia contained α -synuclein immunoreactivity (**g**, *inset arrowheads*). A high level of reactive astrogliosis was detected throughout all brain regions examined, without evidence of α -synuclein expression within astrocytes or their processes (**h**-**j**). DAPI nuclear stain (*blue*). *Scale bar* in **j** represents 50 µm (**a**-**j**). *Scale bar* in **g** *inset* represents 25 µm

Double immunofluorescence microscopy was used to investigate the relationship between α -synuclein and tau. This showed that, particularly in the CA1 and DF, α -synuclein and tau co-localised in a proportion of inclusions (Fig. 7e–l). In addition, AT8 immunoreactivity was detected on the dendritic processes of DF neurons in the stratum lacunosum-moleculare (SLM), which also expressed α -synuclein (Fig. 7m–p).

 α -Synuclein within inclusions is phosphorylated and inclusions are immunoreactive for ubiquitin and p62

 α -Synuclein in LBs is widely reported to be extensively phosphorylated [23, 82]. Double immunofluorescence staining for total α -synuclein and α -synuclein phospho-Ser129 (Fig. 8a–c) or phospho-Y125 (Fig. 8d–f) showed



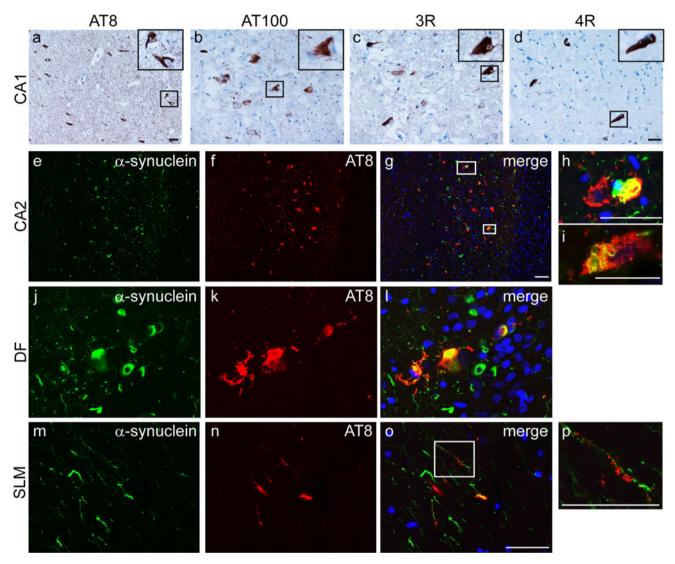

Fig. 7 Tau expression and co-localisation with α-synuclein. Representative images from CA1 probed using immunohistochemistry with phospho-tau antibodies: AT8 (**a**) and AT100 (**b**). Inclusions contained a mixture of 3-repeat (**c**) and 4-repeat (**d**) tau isoforms. Double immunofluorescence images of CA2 (**e–i**) and DF (**j–l**) probed for α-synuclein (*green*) and AT8 (*red*) show strong co-localisation in a

subset of neurons. AT8 immunoreactivity is detected on the dendritic processes of DF granule cells which express α -synuclein in the stratum lacunosum-moleculare (*SLM*, **m-p**). DAPI nuclear stain (blue). *Scale bars* represent 50 μ m (**b-d** are at the same magnification as are **e-g**, **j-o**)

almost complete overlap of immunoreactivity within inclusions, implying the near total phosphorylation of α -synuclein at both epitopes. Ubiquitin and p62 co-localised with the majority of neuronal α -synuclein-positive inclusions (Fig. 8g–l) and also GCI-like inclusions (Fig. 8m–o).

Additional pathological findings

TDP-43 immunohistochemistry identified moderate numbers of NCIs in the caudate and putamen (Fig. 4k), while these were sparse in the amygdala, DF, CA4, CA1,

Fig. 8 α-Synuclein is phosphorylated and inclusions contain ubiquitin and p62. Representative images of the CA2 region of the hippocampus probed by double immunofluorescence with total α-synuclein (red) and α-synuclein phospho-S129 (green) (\mathbf{a} - \mathbf{c}), or α-synuclein (green) and α-synuclein phospho-Y125 (red) (\mathbf{d} - \mathbf{f}) show near complete co-localisation indicating that α-synuclein is phosphorylated at both epitopes. The majority of α-synuclein immunoreactivity (green) within neuronal inclusions co-localised with ubiquitin (red), shown in CA1 neurons (\mathbf{g} - \mathbf{i}). Many α-synuclein-positive (green) neuronal inclusions also contained P62 (red) (\mathbf{j} - \mathbf{i}) and a similar pattern was observed in GCI-like inclusions illustrated in the white matter underlying the entorhinal cortex (EC, \mathbf{m} - \mathbf{o}). DAPI nuclear stain (blue). $Scale\ bars\ represent\ 50\ \mu m\ (<math>\mathbf{a}$ - \mathbf{l} are at the same magnification as are \mathbf{m} - \mathbf{o})



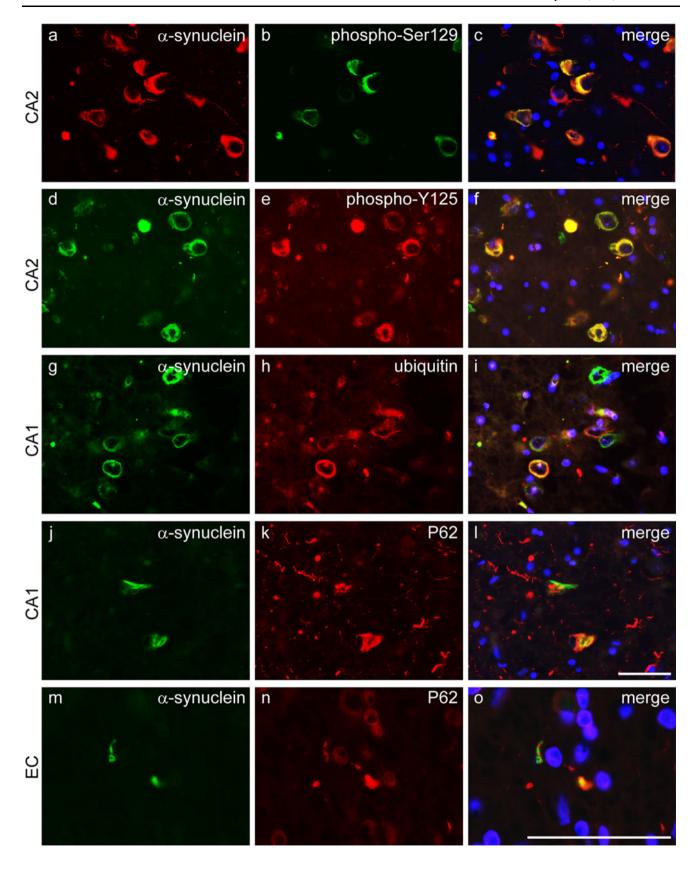



subiculum, entorhinal cortex and transentorhinal cortex. A single neuronal nuclear TDP-43 immunoreactive inclusion was noted in the entorhinal cortex. A β deposition was not detected.

Discussion

We provide detailed clinical, genetic and neuropathological characterisation of an α-synucleinopathy in a patient carrying a G51D α-synuclein mutation, clinically diagnosed with juvenile parkinsonism. Neuropathological analysis revealed a combination of the characteristic profile of SN and LC neuronal loss together with neuronal α-synuclein immunoreactive inclusions consistent with PD as well as severe hippocampal, cortical and striatal α-synuclein pathology. An additional feature was the presence of GCI-like oligodendroglial inclusions with a distribution similar to that found in MSA. This case shows some similarity to reports of A53T mutation and multiplication of SNCA (Table 2) and also to a Japanese kindred reported in an abstract as carrying a G51D SNCA mutation, but without detailed segregation data [50, 51]. However, features including dense accumulation of α-synucleinpositive inclusions in the striatum and very severe neocortical α-synuclein pathology affecting both superficial and deep cortical laminae distinguish this case from other reported cases with SNCA mutations.

In comparison with other reported mutations in the *SNCA* gene, the age of onset in this family, clinical features and progression are most similar to the *SNCA* triplication [16] and A53T mutations, which are typically associated with young-onset PD frequently associated with cognitive impairment and hallucinations. This is similar to the family where the proband presented early at 19 years while his father and sister presented at age 39 and 40 years, respectively.

In this family, an *SNCA* G > A heterozygous mutation at codon 51 causes a glycine to aspartic acid amino acid change (Fig. 1a), which segregates with the disease (Fig. 1b) and was not found in over 4,500 control individuals. The G51D mutation is located in the N-terminal domain of the protein, a region required for lipid affinity and membrane binding and may thus influence these functions (Fig. 2) [20, 37, 68]. As the A53T and E46K mutations result in faster fibrillisation of α -synuclein [13, 62], we postulate that the G51D mutation might have a similar effect.

The neuropathological findings included some features of both PD and MSA. In common with PD and MSA, there was severe neuronal loss in the SN. Neuronal α -synuclein pathology had a distribution compatible with PD in that brainstem, limbic and cortical regions were affected.

Unusual for PD, however, was the severe neuronal loss in the CA2/3 subregions of the hippocampus and the extensive accumulation of neuronal α-synuclein in the hippocampus, including the DF, and striatum [7, 8, 38, 52]. Involvement of the DF by neuronal α-synuclein inclusions has been described previously in the case of DLB with additional MSA-type pathology and in some cases of MSA [73, 74, 78]. The severe neuronal loss observed in CA2/3 of this case bears similarity to that described in association with A53T SNCA mutation [48, 77] and in cases of multiplication of SNCA, though this pattern of loss was suggested to be a unique feature of the latter [21] (Table 2). As frequently observed in PD and DLB, and also reported in conjunction with A53T SNCA mutation, α-synucleinpositive threads were frequent in CA2/3 [17, 18, 34, 35]. The severe neuronal loss we observed is likely to be associated with the susceptibility of these hippocampal subregions to α-synuclein accumulation.

Oligodendroglial pathology in the form of GCI-like inclusions in regions such as the posterior frontal white matter, pontine base and cerebellar white matter was also notable and prompts comparison with MSA. In common with GCIs in MSA, these inclusions were immunoreactive for αB -crystallin [63]. Oligodendroglial pathology with similar morphological appearances has been described in cases with SNCA multiplication or A53T mutation (Table 2) and, interestingly, was also reported in a sporadic DLB case [74]. Neuronal and glial α -synuclein pathology in the striatum is also a common feature of MSA and we noted very frequent striatal neuronal α-synuclein immunoreactive inclusions coupled with severe gliosis. However, in notable contrast to MSA, in which the putamen has a gradient of pathology most severely affecting the posterior and dorsal aspects of this nucleus with less severe involvement of the caudate, there was a uniform distribution of pathology in all regions of both nuclei in this case [1, 58]. This pattern of striatal pathology appears to be unique to our case as it has not been described in the context of other SNCA mutations (Table 2).

Hippocampal sclerosis with severe neuronal loss affecting CA1 and the subiculum is a feature of many neurodegenerative diseases and is often associated with TDP-43 immunoreactive inclusions in residual neurons in these regions and elsewhere [64]. TDP-43 pathology is reported to be frequent in DLB cases, but is considerably rarer in MSA and in PD [3, 24, 30, 53]. While we observed sparse TDP-43-positive inclusions in these areas, the overall pattern of neuronal loss, being most severe in CA2/3, did not resemble typical hippocampal sclerosis. Of particular note was the abundance of TDP-43 immunoreactive NCIs in the caudate and putamen, regions also vulnerable to TDP-43 pathology in FTLD-TDP [9]. We did not observe TDP-43-positive inclusions in neocortex or



Table 2 Neuropathology of α-synuclein mutation cases where α-synuclein immunohistochemistry data are available

1	;			,								
	Mutation	Number	Neuronal loss	SSC			α-Synuclein pathology	athology			Tau Braak	TDP-43
		or cases (n)	SN	гс	CA1	CA2/3	Pattern	Striatum	Neocortical distribution	Glial inclusions	and Braak stage	pathology
Golbe et al. [26] and Duda et al. [19]	A53T	2	Severe	Mild– moderate	Yes	No	PD-like	Moderate grains and threads	Deep laminae	Not described	I	Not described
Spira et al. [77]	A53T	2	Severe	Severe	No	Severe	PD-like	None	Deep laminae	None	0	Not described
Markopoulou et al. [48]	A53T	6	Severe	Mild	Severe $(n = 1)$) CA2 $(n = 1)$	PD-like	Grains and threads $(n = 1)$	Deep laminae	Small numbers GCIs	IV $(n = 1)$, I $(n = 1)$	Limbic and cortical $(n = 1, with CA1 neuronal loss)$
Seidel et al. [72]	A30P	-	Severe	Not described	Not described	Not described PD-like		LBs	Deep laminae	Small numbers CB and astrocytes of PD type	п	Not described
Zarranz et al. [84]	E46 K	1	Moderate- Mild severe	Mild	Not described	Not described	PD-like	None	Present, distribution not described	Not described	0	Not described
Obi et al. [57]	Duplication 1	1	Severe	Severe	None	Moderate	Features of PD and MSA	None	Present, distribution not described	Small numbers GCIs and CB	I	Not described
Ikeuchi et al. [32]	Duplication 1	1	Severe	Not described None	None	Severe	PD-like	Not described	Present, distribution not described	Few, type not specified	II	Not described
Gwinn-Hardy et al. [27]	Triplication 1	1	Severe	Severe	None	Severe	Features of PD and MSA	LBs and neurites	Predominantly deep laminae	Small numbers GCIs and CB	0	Not described
Farrer et al. [21]	Triplication	1	Severe	Severe	None	Severe	PD-like ^a	Not described	Present, distribution not described	Not described	Not described	Not described
This report	G51D	1	Severe	Severe	Mild	Severe	Features of PD and MSA	Frequent neuronal inclusions and threads	Superficial and deep laminae	GCIs and CB	п	Limbic
		,		1 1 1	;							

SN substantia nigra, LC locus coeruleus, N/A not available, PD Parkinson's disease, CB coiled bodies



 $^{^{\}rm a}$ Detailed description of $\alpha\text{-synuclein}$ pathology not provided

brainstem motor nuclei. A further neuropathological feature, which may be distinctive in the G51D α -synuclein mutation, is the distribution of neocortical α -synuclein pathology. In PD, MSA and other *SNCA* mutations, α -synuclein pathology is predominantly found in the deep cortical laminae (Table 2) [19, 26, 27, 48, 72, 77] compared with our observation of severe involvement of both the superficial and deep cortical layers.

We further investigated the nature of intracellular inclusions and Gallyas silver impregnation indicated the presence of fibrillar protein. Phosphorylation of α-synuclein at Ser129 is a feature of LB pathology and may promote oligomerisation, while phosphorylation at Y125 may increase protein fibrillisation of α -synuclein [11, 29, 54]. Using immunofluorescence, we showed phosphorylation of α-synuclein at both Y125 and Ser129. Although the majority of neuronal and glial inclusions were immunoreactive for p62 and ubiquitin, a proportion remained unstained and these possibly represented an early phase of inclusion formation [40, 41, 44]. A varying degree of tau pathology has been reported in cases of SNCA mutation or multiplication sometimes co-localising with α -synuclein in neuronal inclusions [19, 27, 32, 48, 57, 72, 84]. We report tau pathology in the hippocampal formation and entorhinal cortex corresponding to Braak and Braak stage II, but with additional involvement of the DF. Phosphorylated tau co-localised with a subpopulation of neuronal α-synuclein inclusions, particularly in the CA1 and DF. A relationship between tau and both the levels and aggregation state of α-synuclein, such that greater numbers of tau-positive inclusions may increase α-synuclein pathology, is well described [14, 15, 25, 46]. More recently, it has been shown that α-synuclein oligomers can seed tau aggregation in vitro and this may explain the occurrence of tau in a proportion of α -synuclein-containing inclusions [45].

The defining neuropathological hallmark of MSA is the presence of α-synuclein-containing GCIs coupled with neurodegeneration in the striatonigral and/or olivopontocerebellar regions [79]. The mechanism of GCI formation is currently unknown and mature oligodendrocytes are not thought to express α-synuclein under normal circumstances [76]. Evidence of GCI-like pathology in cases of SNCA multiplication [27, 57], A53T mutation [48] and in this case of G51D mutation, provide a strong link between these mutations and the pathological mechanisms of MSA. One of the earliest stages of MSA pathogenesis may involve the overexpression or aberrant localisation of α-synuclein in oligodendrocytes, where it becomes fibrillar [69] and forms GCIs [39]. Greater understanding of the effect of the G51D and A53T mutations and SNCA multiplication may shed further light on the pathological cascades, which result in GCI formation. The data presented indicate that G51D SNCA mutation results in a neuropathological profile, which shares some neuropathological features of both PD and MSA and, therefore understanding the consequences of this mutation, has the potential to provide greater insight into the role of α -synuclein mutation or dysfunction in the pathogenesis of PD and also MSA. Understanding the biology of this G51D *SNCA* mutation could help us to target pathways in PD, MSA and other synucleinopathies, which lead to neuronal and glial α -synuclein accumulation.

Acknowledgments JH, AL and TR are supported by Parkinson's UK, the Multiple System Atrophy Trust, Alzheimer's Research UK and the Progressive Supranuclear Palsy (Europe) Association. JH is supported by the Reta Lila Weston Institute for Neurological Studies. AK is supported by the Multiple System Atrophy Trust. YA is supported by the Government of Kuwait. HH is supported by the MRC, the DMRF and the Parkinson's disease foundation. The research was, in part, funded/supported by the National Institute for Health Research (NIHR) Biomedical Research Unit in Dementia based at University College London Hospitals (UCLH), University College London (UCL). The views expressed are those of the author(s) and not necessarily those of the NHS, the NIHR or the Department of Health. This work was supported in part by the Wellcome Trust/MRC Joint Call in Neurodegeneration award (WT089698) to the UK Parkinson's Disease Consortium (UKPDC) whose members are from the UCL Institute of Neurology, the University of Sheffield and the MRC Protein Phosphorylation Unit at the University of Dundee.

Open Access This article is distributed under the terms of the Creative Commons Attribution License which permits any use, distribution, and reproduction in any medium, provided the original author(s) and the source are credited.

References

- Ahmed Z, Asi YT, Sailer A et al (2012) The neuropathology, pathophysiology and genetics of multiple system atrophy. Neuropathol Appl Neurobiol 38:4–24
- Al-Chalabi A, Durr A, Wood NW et al (2009) Genetic variants of the alpha-synuclein gene SNCA are associated with multiple system atrophy. PLoS One 4:e7114
- Amador-Ortiz C, Lin W-L, Ahmed Z et al (2007) TDP-43 immunoreactivity in hippocampal sclerosis and Alzheimer's disease. Ann Neurol 61:435–445
- Armstrong RA, Cairns NJ, Lantos PL (2006) Multiple system atrophy (MSA): topographic distribution of the alpha-synucleinassociated pathological changes. Parkinsonism Relat Disord 12:356–362
- Athanassiadou A, Voutsinas G, L Psiouri et al (1999) Genetic analysis of families with Parkinson disease that carry the Ala53Thr mutation in the gene encoding alpha-synuclein. Am J Hum Genet 65:555–558
- Braak H, Braak E (1995) Staging of Alzheimer's disease-related neurofibrillary changes. Neurobiol Aging 16:271–278
- Braak H, Braak E (2000) Pathoanatomy of Parkinson's disease.
 J Neurol 247:II3–II10
- Braak H, Tredici KD, Rüb U, de Vos RAI, Jansen Steur ENH, Braak E (2003) Staging of brain pathology related to sporadic Parkinson's disease. Neurobiol Aging 24:197–211
- Brandmeir N, Geser F, Kwong L et al (2008) Severe subcortical TDP-43 pathology in sporadic frontotemporal lobar degeneration with motor neuron disease. Acta Neuropathol 115:123–131



- Chartier-Harlin M-C, Kachergus J, Roumier C et al (2004)
 α-Synuclein locus duplication as a cause of familial Parkinson's disease. Lancet 364:1167–1169
- Chen L, Periquet M, Wang X et al (2009) Tyrosine and serine phosphorylation of α-synuclein have opposing effects on neurotoxicity and soluble oligomer formation. J Clin Invest 119:3257–3265
- Choi J, Woo M, Ma H-I et al (2008) Analysis of PARK genes in a Korean cohort of early-onset Parkinson disease. Neurogenetics 9:263–269
- Choi W, Zibaee S, Jakes R et al (2004) Mutation E46K increases phospholipid binding and assembly into filaments of human α-synuclein. FEBS Lett 576:363–368
- Clinton LK, Blurton-Jones M, Myczek K, Trojanowski JQ, LaFerla FM (2010) Synergistic interactions between Aβ, tau, and α-synuclein: acceleration of neuropathology and cognitive decline. J Neurosci 30:7281–7289
- Compta Y, Parkkinen L, O'Sullivan SS et al (2011) Lewy- and Alzheimer-type pathologies in Parkinson's disease dementia: which is more important? Brain 134:1493–1505
- Devine MJ, Gwinn K, Singleton A, Hardy J (2011) Parkinson's disease and α-synuclein expression. Mov Disord 26:2160–2168
- Dickson D, Schmidt M, Lee V, Zhao M-L, Yen S, Trojanowski J (1994) Immunoreactivity profile of hippocampal CA2/3 neurites in diffuse Lewy body disease. Acta Neuropathol 87:269–276
- Dickson DW, Ruan D, Crystal H et al (1991) Hippocampal degeneration differentiates diffuse Lewy body disease (DLBD) from Alzheimer's disease: light and electron microscopic immunocytochemistry of CA2-3 neurites specific to DLBD. Neurology 41:1402–1409
- Duda J, Giasson B, Mabon M et al (2002) Concurrence of alphasynuclein and tau brain pathology in the Contursi kindred. Acta Neuropathol 104:7–11
- Eliezer D, Kutluay E, Bussell R Jr, Browne G (2001) Conformational properties of α-synuclein in its free and lipid-associated states. J Mol Biol 307:1061–1073
- Farrer M, Kachergus J, Forno L et al (2004) Comparison of kindreds with parkinsonism and α-synuclein genomic multiplications. Ann Neurol 55:174–179
- Fuchs J, Nilsson C, Kachergus J et al (2007) Phenotypic variation in a large Swedish pedigree due to SNCA duplication and triplication. Neurology 68:916–922
- Fujiwara H, Hasegawa M, Dohmae N et al (2002) alpha-Synuclein is phosphorylated in synucleinopathy lesions. Nat Cell Biol 4:160–164
- Geser F, Malunda JA, Hurtig HI et al (2011) TDP-43 pathology occurs infrequently in multiple system atrophy. Neuropathol Appl Neurobiol 37:358–365
- Giasson B, Lee V, Trojanowski J (2003) Interactions of amyloidogenic proteins. Neuromolecular Med 4:49–58
- Golbe LI, Di Iorio G, Bonavita V, Miller DC, Duvoisin RC (1990) A large kindred with autosomal dominant Parkinson's disease. Ann Neurol 27:276–282
- 27. Gwinn-Hardy K, Mehta ND, Farrer M et al (2000) Distinctive neuropathology revealed by alpha-synuclein antibodies in hereditary parkinsonism and dementia linked to chromosome 4p. Acta Neuropathol 99:663–672
- Halliday G, Holton J, Revesz T, Dickson D (2011) Neuropathology underlying clinical variability in patients with synucleinopathies. Acta Neuropathol 122:187–204
- Hejjaoui M, Butterfield S, Fauvet B et al (2012) Elucidating the role of C-terminal post-translational modifications using protein semisynthesis strategies: α-synuclein phosphorylation at tyrosine 125. J Am Chem Soc 134:5196–5210
- 30. Higashi S, Iseki E, Yamamoto R et al (2007) Concurrence of TDP-43, tau and α -synuclein pathology in brains of Alzheimer's disease and dementia with Lewy bodies. Brain Res 1184:284–294

- Ibáñez P, Bonnet AM, Débarges B et al (2004) Causal relation between α-synuclein locus duplication as a cause of familial Parkinson's disease. Lancet 364:1169–1171
- Ikeuchi T, Kakita A, Shiga A et al (2008) Patients homozygous and heterozygous for SNCA duplication in a family with parkinsonism and dementia. Arch Neurol 65:514–519
- 33. Inoue M, Yagishita S, Ryo M, Hasegawa K, Amano N, Matsushita M (1997) The distribution and dynamic density of oligodendroglial cytoplasmic inclusions (GCIs) in multiple system atrophy: a correlation between the density of GCIs and the degree of involvement of striatonigral and olivopontocerebellar systems. Acta Neuropathol 93:585–591
- 34. Irizarry MC, Growdon W, Gomez-Isla T et al (1998) Nigral and cortical Lewy bodies and dystrophic nigral neurites in Parkinson's disease and cortical Lewy body disease contain alphasynuclein immunoreactivity. J Neuropathol Exp Neurol 57:334–337
- Iseki E (2004) Dementia with Lewy bodies: reclassification of pathological subtypes and boundary with Parkinson's disease or Alzheimer's disease. Neuropathology 24:72–78
- Jellinger KA (2012) Neuropathology of sporadic Parkinson's disease: evaluation and changes of concepts. Mov Disord 27:8–30
- Jo E, McLaurin J, Yip CM, St. George-Hyslop P, Fraser PE (2000) α-Synuclein membrane interactions and lipid specificity. J Biol Chem 275:34328–34334
- Joelving FC, Billeskov R, Christensen JR, West M, Pakkenberg B (2006) Hippocampal neuron and glial cell numbers in Parkinson's disease—a stereological study. Hippocampus 16:826–833
- Kahle PJ, Neumann M, Ozmen L et al (2002) Hyperphosphorylation and insolubility of alpha-synuclein in transgenic mouse oligodendrocytes. EMBO Rep 3:583–588
- Kanazawa T, Adachi E, Orimo S, Nakamura A, Mizusawa H, Uchihara T (2012) Pale neurites, premature α-synuclein aggregates with centripetal extension from axon collaterals. Brain Pathol 22:67–78
- Kanazawa T, Uchihara T, Takahashi A, Nakamura A, Orimo S, Mizusawa H (2008) Three-layered structure shared between Lewy bodies and Lewy neurites—three-dimensional reconstruction of triple-labeled sections. Brain Pathol 18:415–422
- Ki CS, Stavrou EF, Davanos N et al (2007) The Ala53Thr mutation in the α-synuclein gene in a Korean family with Parkinson disease. Clin Genet 71:471–473
- Kruger R, Kuhn W, Muller T et al (1998) Ala30Pro mutation in the gene encoding [alpha]-synuclein in Parkinson's disease. Nat Genet 18:106–108
- Kuusisto E, Parkkinen L, Alafuzoff I (2003) Morphogenesis of Lewy bodies: dissimilar incorporation of alpha-synuclein, ubiquitin, and p62. J Neuropathol Exp Neurol 62:1241–1253
- Lasagna-Reeves CA, Castillo-Carranza DL, Guerrero-Muñoz MJ, Jackson GR, Kayed R (2010) Preparation and characterization of neurotoxic tau oligomers. Biochemistry (Mosc) 49:10039–10041
- 46. Lee VMY, Giasson BI, Trojanowski JQ (2004) More than just two peas in a pod: common amyloidogenic properties of tau and α-synuclein in neurodegenerative diseases. Trends Neurosci 27:129–134
- 47. Lemkau LR, Comellas G, Kloepper KD, Woods WS, George JM, Rienstra CM (2012) Mutant protein A30P α-synuclein adopts wild-type fibril structure, despite slower fibrillation kinetics. J Biol Chem 287:11526–11532
- 48. Markopoulou K, Dickson D, McComb R et al (2008) Clinical, neuropathological and genotypic variability in SNCA A53T familial Parkinson's disease. Acta Neuropathol 116:25–35
- Michell AW, Barker RA, Raha-Chowdhury R, Raha SK (2005) A case of late onset sporadic Parkinson's disease with an A53T mutation in α-synuclein. J Neurol Neurosurg Psychiatry 76:596–597



- Mizutani T, Inose T, Nakajima S et al (1997) Familial parkinsonism and dementia with ballooned neurons, argyrophilic neuronal inclusions, atypical neurofibrillary tangles, tau-negative astrocytic fibrillary tangles, and Lewy bodies. Acta Neuropathol 95:15–27
- 51. Mizutani T, Mitsui J, Ozawa T et al (2009) Familial parkinsonism and dementia with ballooned neurons, argyrophilic neuronal inclusions, atypical neurofibrillary tangles, tau-negative astrocytic fibrillary tangles, and Lewy bodies—further observations. In: Clinicopathological conference on dementia with Lewy bodies and Parkinson's disease dementia: symposium 5. News from neuropathology of DLB and PDD 08.03.2009–10.03.2009
- Mori F, Tanji K, Zhang H, Kakita A, Takahashi H, Wakabayashi K (2008) α-Synuclein pathology in the neostriatum in Parkinson's disease. Acta Neuropathol 115:453–459
- Nakashima-Yasuda H, Uryu K, Robinson J et al (2007) Co-morbidity of TDP-43 proteinopathy in Lewy body related diseases. Acta Neuropathol 114:221–229
- Negro A, Brunati AM, Donella-Deana A, Massimino ML, Pinna LA (2002) Multiple phosphorylation of α-synuclein by protein tyrosine kinase Syk prevents eosin-induced aggregation. FASEB J 16:210–212
- 55. Nishioka K, Hayashi S, Farrer MJ et al (2006) Clinical heterogeneity of α -synuclein gene duplication in Parkinson's disease. Ann Neurol 59:298–309
- Nuytemans K, Meeus B, Crosiers D et al (2009) Relative contribution of simple mutations vs. copy number variations in five Parkinson disease genes in the Belgian population. Hum Mutat 30:1054–1061
- Obi T, Nishioka K, Ross OA et al (2008) Clincopathologic study of a SNCA gene duplication patient with Parkinson disease and dementia. Neurology 70:238–241
- Ozawa T, Paviour D, Quinn NP et al (2004) The spectrum of pathological involvement of the striatonigral and olivopontocerebellar systems in multiple system atrophy: clinicopathological correlations. Brain 127:2657–2671
- Papadimitriou A, Veletza V, Hadjigeorgiou GM, Patrikiou A, Hirano M, Anastasopoulos I (1999) Mutated α-synuclein gene in two Greek kindreds with familial PD: incomplete penetrance? Neurology 52:651
- Papp MI, Kahn JE, Lantos PL (1989) Glial cytoplasmic inclusions in the CNS of patients with multiple system atrophy (striatonigral degeneration, olivopontocerebellar atrophy and Shy-Drager syndrome). J Neurol Sci 94:79–100
- Polymeropoulos M, Lavedan C, Leroy E et al (1997) Mutation in the alpha-synuclein gene identified in families with Parkinson's disease. Science 276:2045–2047
- 62. Polymeropoulos MH, Higgins JJ, Golbe LI et al (1996) Mapping of a gene for Parkinson's disease to chromosome 4q21-q23. Science 274:1197–1199
- Pountney DL, Treweek TM, Chataway T et al (2005) Alpha B-crystallin is a major component of glial cytoplasmic inclusions in multiple system atrophy. Neurotox Res 7:77–85
- 64. Probst A, Taylor K, Tolnay M (2007) Hippocampal sclerosis dementia: a reappraisal. Acta Neuropathol 114:335–345
- Proukakis C, Dudzik CG, Breier T et al (2012) A novel alphasynuclein missense mutation in Parkinson's disease. Neurology (in press)
- 66. Puschmann A, Ross OA, Vilariño-Güell C et al (2009) A Swedish family with de novo α-synuclein A53T mutation: evidence for

- early cortical dysfunction. Parkinsonism Relat Disord 15:627–632
- Quinn N, Critchley P, Marsden CD (1987) Young onset Parkinson's disease. Mov Disord 2:73–91
- Rhoades E, Ramlall TF, Webb WW, Eliezer D (2006) Quantification of α-synuclein binding to lipid vesicles using fluorescence correlation spectroscopy. Biophys J 90:4692–4700
- Riedel M, Goldbaum O, Richter-Landsberg C (2009) α-Synuclein promotes the recruitment of tau to protein inclusions in oligodendroglial cells: effects of oxidative and proteolytic stress. J Mol Neurosci 39:226–234
- Ross OA, Vilarino-Guell C, Wszolek ZK, Farrer MJ, Dickson DW (2010) Reply to: SNCA variants are associated with increased risk of multiple system atrophy. Ann Neurol 67:414–415
- Scholz SW, Houlden H, Schulte C et al (2009) SNCA variants are associated with increased risk for multiple system atrophy. Ann Neurol 65:610–614
- Seidel K, Schöls L, Nuber S et al (2010) First appraisal of brain pathology owing to A30P mutant alpha-synuclein. Ann Neurol 67:684–689
- Shibuya K, Nagatomo H, Iwabuchi K, Inoue M, Yagishita S, Itoh Y (2000) Asymmetrical temporal lobe atrophy with massive neuronal inclusions in multiple system atrophy. J Neurol Sci 179:50–58
- Sikorska B, Papierz W, Preusser M, Liberski PP, Budka H (2007) Synucleinopathy with features of both multiple system atrophy and dementia with Lewy bodies. Neuropathol Appl Neurobiol 33:126–129
- 75. Singleton AB, Farrer M, Johnson J et al (2003) α-Synuclein locus triplication causes Parkinson's disease. Science 302:841
- 76. Solano SM, Miller DW, Augood SJ, Young AB, Penney JB (2000) Expression of α-synuclein, parkin, and ubiquitin carboxy-terminal hydrolase L1 mRNA in human brain: genes associated with familial Parkinson's disease. Ann Neurol 47:201–210
- 77. Spira PJ, Sharpe DM, Halliday G, Cavanagh J, Nicholson GA (2001) Clinical and pathological features of a parkinsonian syndrome in a family with an Ala53Thr α -synuclein mutation. Ann Neurol 49:313–319
- Takeda A, Arai N, Komori T, Kato S, Oda M (1997) Neuronal inclusions in the dentate fascia in patients with multiple system atrophy. Neurosci Lett 227:157–160
- Trojanowski JQ, Revesz T (2007) Proposed neuropathological criteria for the post mortem diagnosis of multiple system atrophy. Neuropathol Appl Neurobiol 33:615–620
- Ulmer TS, Bax A, Cole NB, Nussbaum RL (2005) Structure and dynamics of micelle-bound human α-synuclein. J Biol Chem 280:9595–9603
- Wakabayashi K, Hayashi S, Yoshimoto M, Kudo H, Takahashi H (2000) NACP/α-synuclein-positive filamentous inclusions in astrocytes and oligodendrocytes of Parkinson's disease brains. Acta Neuropathol 99:14–20
- Waxman EA, Giasson BI (2008) Specificity and regulation of casein kinase-mediated phosphorylation of alpha-synuclein. J Neuropathol Exp Neurol 67:402–416
- Yun JY, Lee WW, Lee JY, Kim HJ, Park SS, Jeon BS (2010) SNCA variants and multiple system atrophy. Ann Neurol 67:554–555
- 84. Zarranz JJ, Alegre J, Gómez-Esteban JC et al (2004) The new mutation, E46K, of α-synuclein causes Parkinson and Lewy body dementia. Ann Neurol 55:164–173

