Brief Communication | Thoracic Imaging

https://doi.org/10.3348/kjr.2017.18.1.260 pISSN 1229-6929 · eISSN 2005-8330 Korean J Radiol 2017;18(1):260-267



Chest CT Features of Cystic Fibrosis in Korea: Comparison with Non-Cystic Fibrosis Diseases

So Yeon Yang, MD¹, Kyung Soo Lee, MD¹, Min Jae Cha, MD², Tae Jung Kim, MD¹, Tae Sung Kim, MD¹, Hyun Jung Yoon, MD³

¹Department of Radiology and Center for Imaging Science, Samsung Medical Center, Sungkyunkwan University School of Medicine, Seoul 06351, Korea; ²Department of Radiology, Chung-Ang University Hospital, Chung-Ang University College of Medicine, Seoul 06973, Korea; ³Department of Radiology, Hanyang University Hospital, Hanyang University College of Medicine, Seoul 04763, Korea

Objective: Cystic fibrosis (CF) is a rare congenital disease in Korea, and its clinical and imaging findings are unclear. The objective of our study was to describe the clinical and CT features of CF in Korea and compare its features with those of other diseases mimicking CF.

Materials and Methods: From November 1994 to December 2014, a presumptive diagnosis of CF was made in 23 patients based on clinical or radiological examination. After the exclusion of 10 patients without diagnostic confirmation, 13 patients were included in the study. A diagnosis of CF was made with the CF gene study. CT findings were evaluated for the presence and distribution of parenchymal abnormalities including bronchiectasis, tree-in-bud (TIB) pattern, mucus plugging, consolidation, and mosaic attenuation.

Results: Of the 13 patients, 7 (median age, 15 years) were confirmed as CF, 4 (median age, 19 years) had primary ciliary dyskinesia, 1 had bronchiectasis of unknown cause, and 1 had chronic asthma. CT of patients with CF showed bilateral bronchiectasis, TIB pattern, mosaic attenuation, and mucus plugging in all patients, with upper lung predominance (57%). In CT of the non-CF patients, bilateral bronchiectasis, TIB pattern, mosaic attenuation, and mucus plutern, mosaic attenuation, and mucus plugging were also predominant features, with lower lung predominance (50%).

Conclusion: Korean patients with CF showed bilateral bronchiectasis, cellular bronchiolitis, mucus plugging, and mosaic attenuation, which overlapped with those of non-CF patients. CF gene study is recommended for the definitive diagnosis of CF in patients with these clinical and imaging features.

Keywords: Cystic fibrosis; Computed tomography; Primary ciliary dyskinesia; Asthma; Korea

INTRODUCTION

Cystic fibrosis (CF) is a lethal disease induced by mutations in the CF transmembrane conductance regulator

Received March 24, 2016; accepted after revision August 18, 2016. **Corresponding author:** Kyung Soo Lee, MD, Department of Radiology, Samsung Medical Center, Sungkyunkwan University School of Medicine, 81 Irwon-ro, Gangnam-gu, Seoul 06351, Korea.

• Tel: (822) 3410-2511 • Fax: (822) 3410-2559

• E-mail: kyungs.lee@samsung.com

This is an Open Access article distributed under the terms of the Creative Commons Attribution Non-Commercial License (http://creativecommons.org/licenses/by-nc/3.0) which permits unrestricted non-commercial use, distribution, and reproduction in any medium, provided the original work is properly cited. (CFTR) gene. CF is one of the most frequently occurring autosomal recessive disorders in Caucasians, with an incidence of 33–50 in 100000 people (1). However, CF is quite rare in the Asian population. The incidence of CF is about 0.3 in 100000 in the Japanese population (2). CF is also rare in Korea, with 10 reported mostly in infants or children (3-10). Although CF has been diagnosed with the standardized sweat chloride analysis, it is now largely diagnosed with the CFTR gene test (1, 7, 8).

Initial radiographic findings of CF include air trapping and linear markings, and subsequent findings include nodular-cystic lesions representing bronchiectasis and mucus plugging (11). On CT, CF manifests as bronchiectasis,



cellular bronchiolitis, mucus plugging, and mosaic attenuation (12-14). Other diseases can resemble CF clinicoradiologically (15, 16) and because the disease is rare in Korea, it is difficult to diagnose CF in Korean patients. Therefore, the understanding of clinical and CT features of this rare disease help to stratify patients with clinicoradiologic features suggestive of CF in order to pursue definitive diagnosis with the gene study. The purpose of our study was to describe the clinical and CT features of CF in Korea and compare its features with those of other diseases mimicking CF.

MATERIALS AND METHODS

Our Institutional Review Board approved this retrospective study and waived requirement for patient informed consent.

Study Population

The electronic medical records including CT reports from November 1994 through December 2014 were reviewed

to identify patients who underwent a CFTR gene study or met MeSH criteria related to CF. The MeSH words included 'cystic fibrosis' or 'R/O cystic fibrosis'. Twentythree patients fulfilled these MeSH words, with clinical or radiologic suspicion of CF such as diffuse bronchiectasis especially in children, young adolescents and young adults, recurrent respiratory symptoms or recurrent pneumonia. Of these 23 patients, 10 were excluded because they did not undergo confirmative study with a CFTR gene study or electromicroscopic (EM) biopsy. Finally, 13 patients were included in the study population.

Of these 13 patients (M:F = 3:10; age range, 6–31 years; median age, 16), 10 underwent a CFTR gene study. Of these 10 patients, 7 had CF based on positive gene study. Of the 3 patients who had a negative gene study, 1 was diagnosed with primary ciliary dyskinesia (PCD) by EM biopsy, and 1 was diagnosed with asthma. One patient was not diagnosed with CF, PCD, or asthma, and a final diagnosis of bronchiectasis of unknown cause was made. Three patients without a CFTR gene study underwent EM biopsy and were confirmed to have PCD (Fig. 1).

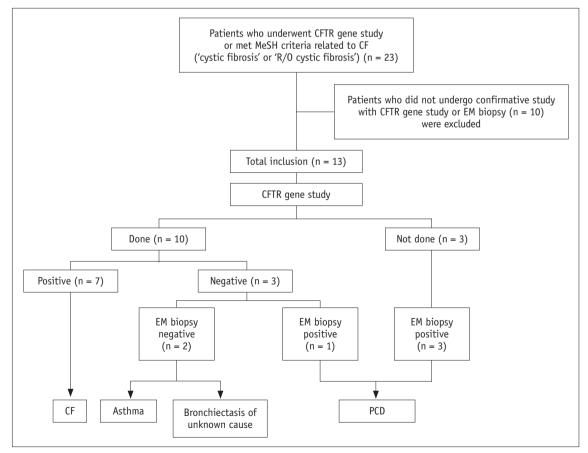

Fig. 1. Flowchart of study population. CF = cystic fibrosis, CFTR = cystic fibrosis transmembrane conductance regulator, EM = electromicroscopic, PCD = primary ciliary dyskinesia

		-	-			- - - T	
			Laterality	ality	Fun	Lung Zonal Predominance	ance
	Disease	CT Findings	Unilateral	Bilateral	Upper [†]	Lower [‡]	Diffuse Distribution [§]
		Bronchiectasis (n = 7 [100%])	(0) 0	7 (100)	4	2	1
		Tree-in-bud pattern $(n = 7 [100\%])$	(0) 0	7 (100)	4	2	4
		Mucus plugging $(n = 7 [100\%])$	1 (14)	6 (86)	3	2	2
CF (n = 7)		Mosaic attenuation $(n = 7 [100\%])$	1 (14)	6 (86)	4	1	2
		Consolidation $(n = 2 [29\%])$	1 (50)	1 (50)	0	2	0
		Pulmonary hypertension (n = 2 [29%])					
		Findings in upper abdomen* ($n = 2 [29\%]$)					
		Bronchiectasis $(n = 4 [100\%])$	(0) 0	4 (100)	2	2	0
		Tree-in-bud pattern $(n = 4 [100\%])$	(0) 0	4 (100)	2	2	0
		Mucus plugging $(n = 3 [75\%])$	(0) 0	3 (100)	1	2	0
	PCD (n = 4)	Mosaic attenuation $(n = 4 [100\%])$	(0) 0	4 (100)	2	2	0
		Consolidation $(n = 2 [50\%])$	2 (100)	0 (0)	0	2	0
		Pulmonary hypertension $(n = 0)$					
Non-CF director		Findings in upper abdomen $(n = 0)$					
(n = 6)		Bronchiectasis (n = 2 [100%])	(0) 0	2 (100)	0	1	1
	Bronchiochacie	Tree-in-bud pattern (n = 2 [100%])	(0) 0	2 (100)	0	1	1
	of unknown	Mucus plugging $(n = 1 [50\%])$	(0) 0	1 (100)	0	0	1
	cause (n = 1)	Mosaic attenuation (n = 1 [50%])	(0) 0	1 (100)	0	1	0
	and asthma $(n-1)$	Consolidation $(n = 1 [50\%])$	1 (100)	0 (0)	0	1	0
	(+)	Pulmonary hypertension $(n = 0)$					
		Findings in upper abdomen $(n = 0)$					
- - - - -						-	

Table 1. Patterns and Distribution of Chest CT Findings in CF Compared with Other Non-CF Diseases

Korean Journal of Radiology

KJR

*Findings include liver cirrhosis, acute pancreatitis, fatty replacement or calcifications of pancreas, pancreatic cyst or mass, and nephrolithiasis, [†]Lung above tracheal carina, [‡]Lung beneath tracheal carina, [§]No craniocaudal predilection. CF = cystic fibrosis, PCD = primary ciliary dyskinesia

Yang et al.



Currently, 12 CF case reports are published in Korea. Of these 12 CF cases, 5 cases were reported in our institution. Our 7 CF patients were composed of 5 previously reported CF cases and 2 newly reported CF cases.

Clinical Assessment

The medical records were reviewed by one of the authors for the following information: clinical symptoms; family history of respiratory disease; and the results of pulmonary function test (PFT).

CT Acquisition

CT examinations were performed using various multidetector scanners with 16, 40, 64, or 128 channels. Data were reformatted with various section thicknesses for transverse images: 1.25 mm (n = 2), 2.0 mm (n = 5), 2.5 mm (n = 5), and 3.75 mm (n = 1). Scans were obtained from the level of the lung apices to the kidneys. Contrast medium was not injected in any of the patients.

Image Evaluation

Two chest radiologists who were blinded to the final diagnoses retrospectively reviewed CT scans and reached conclusions on all findings in consensus. On CT, parenchymal abnormalities such as the presence of bronchiectasis, cellular bronchiolitis, mucus plugging, consolidation, and mosaic attenuation were assessed. Cellular bronchiolitis was determined based on the presence of centrilobular small nodules or branching centrilobular nodular structures within the secondary pulmonary lobules (17).

Zonal predominance was classified as upper (i.e., above the hilum), lower (i.e., below the hilum), or diffuse in the longitudinal planes. If the diameter of the pulmonary trunk was larger than that of the adjacent ascending aorta or > 29 mm, pulmonary hypertension was recorded. The presence of abnormalities in the upper abdomen were also evaluated and recorded.

Literature Review for CF in Korea

Clinical, laboratory, and gene mutation test results in Korean CF patients were summarized from all previously reported CF cases in Korea from the Korean Medical Citation Index.

RESULTS

Demographics and Clinical Characteristics of Patients with CF and Non-CF Diseases

Of a total of 13 patients with suspected CF, 7 (54%; M:F = 1:6, age range; 6–31 years; median age, 15) were confirmed with CF according to the CFTR gene study. Four (31%, M:F = 2:2, age range; 16–28 years; median age, 19) had PCD, a 19-year-old woman had bronchiectasis of unknown cause, and one 8-year-old girl had asthma. Clinical symptoms documented in the 13 patients were as follows: recurrent pneumonia (n = 10), cough (n = 6), sputum (n = 5), and sinusitis (n = 7).

All CF patients underwent PFT. In the CF cases, an obstructive pattern was seen in 3 patients, and a combined pattern was seen in 1 patient. The remaining 3 patients had normal pulmonary function. Only 3 non-CF patients underwent PFT, which showed an obstructive pattern, combined pattern, and normal pulmonary function.

None of the patients with PCD had situs inversus.

CT Findings

The patterns and distribution of the CT findings were summarized in Table 1. Bronchiectasis, TIB pattern, mucus plugging, and mosaic attenuation were found in all patients with CF. Bronchiectasis and TIB pattern showed a bilateral distribution (Fig. 2). In CF, bronchiectasis and TIB pattern were distributed mainly in the upper lung in 4 (57%) patients (Fig. 3), in the lower lung in 2 patients (29%), and without zonal predilection (diffuse distribution) in 1 patient

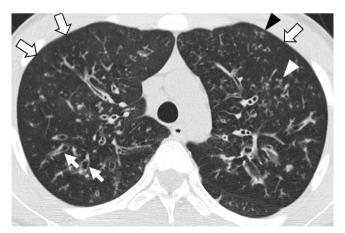

Fig. 2. Cystic fibrosis in 15-year-old male patient who underwent lung transplantation. Lung window image of thinsection (2.5-mm-section thickness) CT scan obtained at levels of aortic arch shows extensive areas of bronchiectasis (arrows) and cellular bronchiolitis (arrowheads) in both lungs. Also note patchy areas (open arrows) of mosaic attenuation.



(14%). In patients with non-CF diseases, bronchiectasis and TIB pattern were distributed with lower lung predominance in 3 patients (50%) (Fig. 4), upper lung predominance in

two (33%), and diffuse distribution in one (17%). An area of consolidation was found in 2 of 7 CF patients and in 3 of 6 patients with non-CF diseases, all showed lower lung

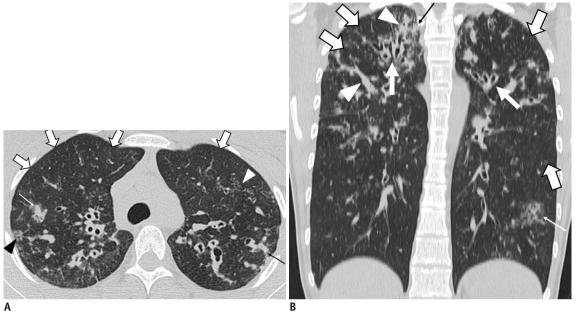

Fig. 3. 17-year-old female patient with cystic fibrosis and *Pseudomonas aeruginosa* infection.

A. Lung window image of thin-section (2.0-mm-section thickness) CT obtained at level of aortic arch shows extensive areas of bronchiectasis and cellular bronchiolitis (arrowheads) in both lungs. Also note wide areas (open arrows) of mosaic attenuation. Several areas of rectangular consolidation (thin arrows) suggest presence of concurrent bacterial pneumonia. **B.** Coronal reformatted (2.0-mm-section thickness) CT image demonstrates areas of bronchiectasis (arrows), mosaic attenuation (open arrows), and mucus plugging (arrowheads) predominantly involving bilateral upper lung zones. Also note areas of parenchymal opacity (thin arrows).

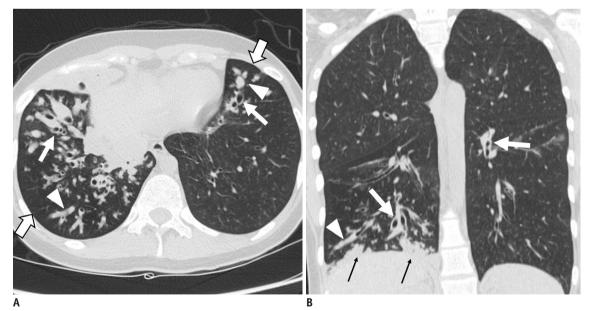

Fig. 4. 19-year-old female patient with primary ciliary dyskinesia syndrome and concurrent infection with *Mycobacterium* gordonae.

A. Lung window image of thin-section (2.5-mm-section thickness) CT obtained at level of lower esophagus shows extensive areas of bronchiectasis (arrows) and mucus plugging (arrowheads) in both lungs. Also note patchy areas (open arrows) of mosaic attenuation. **B.** Coronal reformatted (2.0-mm-section thickness) CT image demonstrates bronchiectasis (arrows) predominantly in lower lung zones. Also note mucus plugging (arrowhead) and parenchymal consolidation (thin arrows).

predominance.

Pulmonary hypertension was suspected in 2 of 7 CF patients and was confirmed by echocardiography. Abnormal upper abdomen findings were found in 2 of 7 CF patients, with one liver cirrhosis and the other fatty replacement of the pancreas. None of non-CF patients showed pulmonary hypertension or upper abdominal abnormalities on CT.

Clinical Follow-Up

On follow-up evaluation, 4 of 7 CF patients were still suffering from recurrent pneumonia. One patient received lung (double) transplantation and showed no evidence of fatal illness (Fig. 2). One patient died of the disease and fulminant pneumonia. One patient was lost to follow-up.

Literature Review for CF in Korea

In order to study the spectrum of CF in Korean patients, we reviewed the previously identified cases of CF at our institution (n = 5) (3, 8, 18) and in the literature (n = 7) (4-7, 9, 19), in addition to the cases analyzed in this study (n = 2). Clinical and radiologic features of these patients were summarized in Table 2.

Table 2. Summary of Cystic Fibrosis Cases Reported in Korea

DISCUSSION

Our study showed that CF in Korea manifested as bilateral bronchiectasis, cellular bronchiolitis, mucus plugging, and mosaic attenuation with upper lung predominance, which is consistent with the findings of a previous study (14). The CT and clinical features of CF in our study showed considerable overlap with those of non-CF diseases, especially PCD, with the exception of the zonal predominance.

The predominant CT finding in the early stage of CF is mosaic attenuation due to air trapping related to small airway disease. Other typical CT features include bronchiectasis mainly involving the upper lobes, TIB pattern, and consolidation secondary to mucus plugging (14). In our study, the CT findings of CF showed bronchiectasis, TIB pattern, and mucus plugging, which are consistent with those seen in a Western population. These CT findings also showed upper lung predominance (57%) but less commonly than those seen in a previous study (14).

Non-CF diseases such as PCD may show considerable overlap in both imaging and clinical features (15 leading to difficulty in differentiating CF from PCD based on radiological findings alone. The CT findings of PCD include

Case	Age at Dx	Sex	Genetic Analysis	Clinical History	Radiologic Findings
1 (9)*	4 mo	М	Not evaluated	Meconium ileus, chronic cough	Marked hyperlucency on radiograph
2 (3) [†]	14 yr	F	(+)	Chronic cough, poor growth	Bilateral bronchiectasis
3 (3)†	6 yr	F	(+)	RRI	Diffuse bronchiectasis in both lower lobes
4 (8) [†]	15 yr	М	(+)	RRI, chronic cough, sputum	Bilateral bronchiectasis and multiple centrilobular nodules
5 (6)	2 d	F	(+)	Meconium ileus	Not reported
6 (7)	4 mo	М	(+)	Meconium ileus, respiratory difficulty	Multifocal atesectases and peribronchial infiltraion
7 (19)	18 yr	F	(+)	Chronic cough, sinusitis, RRI	Not reported
8 (4)	9 mo	F	(+)	Pancreatic insufficiency, RRI	Segmental atelectasis and patchy infiltration
9 (5)	5 yr	F	(+)	RRI	Bilateral bronchiectasis, peribronchial wall thickening
10 (23)	9 yr	F	(+)	RRI	Bilateral bronchiectasis and tiny air-space nodules
11 (18) [†]	22 yr	F	(+)	RRI, chronic cough	Bilateral bronchiectasis and mucus plugging
12 (18) [†]	31 yr	F	(+)	Chronic cough, sputum, sinusitis, RRI	Bilateral bronchiectasis and mucus plugging
13 [‡]	13 yr	F	(+)	RRI	Diffuse bronchiectasis, TIB patterns and mosaic attenuation
14 [‡]	17 yr	F	(+)	RRI, sinusitis	Bilateral bronchiectasis and mucus plugging

*Number in parenstheses is reference number, [†]Cases seen at our institution, [‡]Not reported cases seen at our institution. Dx = diagnosis, RRI = recurrent respiratory tract infection, TIB = tree-in-bud



mucus plugging, bronchiectasis, TIB pattern, air trapping, and consolidation (20). In comparison with CF, the pulmonary lesions in PCD mainly affect the lower lungs (15, 20). In our study, the CT features of patients with CF and PCD showed substantial overlap, with bronchiectasis, TIB pattern, and air-trapping. The zonal predominance of the findings in CF and non-CF diseases showed no significant difference, inconsistent with the results in Western countries (14, 20). It is unclear whether this result was due to the small sample size or ethnic differences. Thus, zonal predominance may not be a useful predictor for differentiation between CF and non-CF diseases in Korea.

Most clinical manifestations of CF in our study also overlapped with those of PCD. The most common symptom in CF patients was recurrent pneumonia (86%), followed by cough (57%) and sinusitis (29%). Patients with PCD most commonly presented with sinusitis (100%), followed by recurrent respiratory tract infection (75%). Based on these trends, with a patient's only symptom of recurrent pneumonia, differentiating CF from PCD may be difficult. However, if a patient mainly presents with sinusitis, the suspicion for PCD is greater.

Cystic fibrosis occurs with equal frequency in men and women. The genetic mutation for CF occurs on chromosome 7 and is not impacted by sex. The severity of symptoms related to CF, however, does vary between men and women. Female sex has been associated with greater morbidity and mortality over the course of the disease (21). Our CF population showed a female predominance (F:M = 6:1). A previous study of CF patients aged from 7 to 19 years showed the relative risk of respiratory-related annual hospitalization of 1.38 (95% confidence interval 1.11–1.73) in females as compared to male (22). Female patients show more severe symptoms and a higher rate of hospitalization than male patients, which may be one reason for explaining the female predominance in our CF population. A literature review of CF cases in Korea also showed a female predominance (F:M = 11:3). The median age at diagnosis in our study was older than that reported in Western countries (15 years vs. 6 months) (6, 21). The older age of diagnosis in our study might be explained as follows. First, the suspicion for CF based on clinical findings might be lower because of the low incidence of CF in Korea. Second, there are substantial overlaps in the clinicoradiological features between CF and non-CF diseases. In addition, zonal predominance did not clearly differentiate between CF and non-CF diseases. Based on these considerations, CF

should be included in the differential diagnosis of diffuse bronchiectasis, especially in children and young adolescents and female sex with recurrent pneumonia. And thus the CF gene study is recommended for the prompt diagnosis of CF.

Our study had several limitations. First, this was a retrospective study from a single institution, which introduced the possibility of selection bias. In addition, even though we tried to include all cases of potential CF, a number of patients without a definitive diagnosis were excluded. Second, although our study included the largest number of Korean patients, the number of CF patients in this study is still small, as compared with studies from Western countries.

In conclusion, CT findings of CF in Korea showed bilateral bronchiectasis, cellular bronchiolitis, mucus plugging, and mosaic attenuation, which overlaps with those of non-CF patients. The CF gene study is recommended for a definitive diagnosis in patients with these clinicoradiologic features.

REFERENCES

- Scriver CR, Beaudet AL, Sly WS, Valle D. The metabolic and molecular bases of inherited disease, 8th ed. New York, NY: McGraw-Hill, 2001:5121-5188
- Yamashiro Y, Shimizu T, Oguchi S, Shioya T, Nagata S, Ohtsuka Y. The estimated incidence of cystic fibrosis in Japan. J Pediatr Gastroenterol Nutr 1997;24:544-547
- Ahn KM, Park HY, Lee JH, Lee MG, Kim JH, Kang IJ, et al. Cystic fibrosis in Korean children: a case report identified by a quantitative pilocarpine iontophoresis sweat test and genetic analysis. J Korean Med Sci 2005;20:153-157
- 4. Choe YJ, Ko JS, Seo JK, Han JJ, Shim JO, Koh YY, et al. Novel CFTR mutations in a Korean infant with cystic fibrosis and pancreatic insufficiency. J Korean Med Sci 2010;25:163-165
- Gee HY, Kim CK, Kim SW, Lee JH, Kim JH, Kim KH, et al. The L441P mutation of cystic fibrosis transmembrane conductance regulator and its molecular pathogenic mechanisms in a Korean patient with cystic fibrosis. *J Korean Med Sci* 2010;25:166-171
- Hwang IO, Lee ES. A case of cystic fibrosis presented with meconium ileus in a female neonate. *Korean J Pediatr* 2007;50:1252-1256
- Ko JM, Kim GH, Kim KM, Hong SJ, Yoo HW. Identification of a novel mutation of CFTR gene in a Korean patient with cystic fibrosis. J Korean Med Sci 2008;23:912-915
- Koh WJ, Ki CS, Kim JW, Kim JH, Lim SY. Report of a Korean patient with cystic fibrosis, carrying Q98R and Q220X mutations in the CFTR gene. J Korean Med Sci 2006;21:563-566
- Moon HR, Ko TS, Ko YY, Choi JH, Kim YC. Cystic fibrosis--a case presented with recurrent bronchiolitis in infancy in a Korean male infant. J Korean Med Sci 1988;3:157-162



- 10. Park SH, Lee Hj, Kim JH, Park CH. Cystic fibrosis: case report. *J Korean Radiol Soc* 2002;47:693-696
- 11. Pedrosa JF, da Cunha Ibiapina C, Alvim CG, Camargos PA, Martins FP, Guimarães EV, et al. Pulmonary radiographic findings in young children with cystic fibrosis. *Pediatr Radiol* 2015;45:153-157
- Ernst CW, Basten IA, Ilsen B, Buls N, Van Gompel G, De Wachter E, et al. Pulmonary disease in cystic fibrosis: assessment with chest CT at chest radiography dose levels. *Radiology* 2014;273:597-605
- Bhat V, Wahab AA, Garg KC, Janahi I, Singh R. HRCT in cystic fibrosis in patients with CFTR I1234V mutation: assessment of scoring systems with low dose technique using multidetector system and correlation with pulmonary function tests. *Indian J Radiol Imaging* 2015;25:44-51
- 14. Brody AS, Klein JS, Molina PL, Quan J, Bean JA, Wilmott RW. High-resolution computed tomography in young patients with cystic fibrosis: distribution of abnormalities and correlation with pulmonary function tests. *J Pediatr* 2004;145:32-38
- Flight WG, Jones AM. Cystic fibrosis, primary ciliary dyskinesia and non-cystic fibrosis bronchiectasis: update 2008-11. *Thorax* 2012;67:645-649
- 16. Miller WT Jr, Panosian JS. Causes and imaging patterns of

tree-in-bud opacities. Chest 2013;144:1883-1892

- Hansell DM, Bankier AA, MacMahon H, McLoud TC, Müller NL, Remy J. Fleischner Society: glossary of terms for thoracic imaging. *Radiology* 2008;246:697-722
- Jung H, Ki CS, Koh WJ, Ahn KM, Lee SI, Kim JH, et al. Heterogeneous spectrum of CFTR gene mutations in Korean patients with cystic fibrosis. *Korean J Lab Med* 2011;31:219-224
- Kim SJ, Lee M, Cha SI, Park HY, Ahn KM, Ki CS, et al. [Standardized sweat chloride analysis for the diagnosis of cystic fibrosis in Korea]. *Korean J Lab Med* 2008;28:274-281
- 20. Kennedy MP, Noone PG, Leigh MW, Zariwala MA, Minnix SL, Knowles MR, et al. High-resolution CT of patients with primary ciliary dyskinesia. *AJR Am J Roentgenol* 2007;188:1232-1238
- Rosenfeld M, Davis R, FitzSimmons S, Pepe M, Ramsey B. Gender gap in cystic fibrosis mortality. *Am J Epidemiol* 1997;145:794-803
- 22. Stephenson A, Hux J, Tullis E, Austin PC, Corey M, Ray J. Higher risk of hospitalization among females with cystic fibrosis. *J Cyst Fibros* 2011;10:93-99
- 23. Kim MJ, Kang JW, Lee JH, Kim KW, Sohn MH, Lee MG, et al. A case report of a classic cystic fibrosis pediatric patient in Korea carrying very rare CFTR gene mutations (D993Y and Q220X). *Pediatr Allergy Respir Dis* 2011;21:61-66