

# Successful management of aluminium phosphide poisoning using intravenous lipid emulsion: Report of two cases

# Udismita Baruah, Ameeta Sahni, Harish C. Sachdeva

Aluminum phosphide (ALP) is a cheap, easily available agricultural pesticide which causes lethal poisoning by liberation of phosphine and inhibition of cytochrome c oxidase thereby leading to cellular hypoxia. Although there is no known specific antidote, clinical trials are still going on. We present here two cases of ALP poisoning who were successfully managed by treatment with lipid emulsion and intravenous magnesium sulfate.

Keywords: Aluminum phosphide, lipid emulsions, magnesium sulfate



# Introduction

Aluminum phosphide (ALP) is a fumigant widely used in agricultural as well as in nonagricultural field.<sup>[1]</sup> In India, it is available in tablet form as celphos and quickphos or as pellets or granules.<sup>[2]</sup> It is commonly misused for suicidal purpose.<sup>[1]</sup> The tablets are green, brown, or gray with chemical composition of 56% ALP and 44% aluminum carbonate which is added to prevent self-ignition of phosphine (PH<sub>3</sub>) on contact with moisture or hydrochloric acid in stomach.<sup>[1]</sup> PH<sub>3</sub> inhibits mitochondrial cytochrome c oxidase thereby inhibiting cellular O<sub>2</sub> utilization, inducing cellular damage by lipid peroxidation, direct toxic effect on cardiac myocytes, and adrenal gland with circulatory collapse.<sup>[3-7]</sup>

# **Case Reports**

We present here two cases of suicidal ALP poisoning successfully treated in our institute.

#### From:

Department of Anaesthesia and Intensive Care, VMMC and Safdarjung Hospital, New Delhi, India

#### Correspondence:

Dr. Harish C. Sachdeva, Department of Anaesthesia and Intensive Care, VMMC and Safdarjung Hospital, New Delhi - 110 029, India. E-mail: sachdeva\_hc04@yahoo.com

## Case 1

A 40-year-old female presented to emergency department with alleged history of consumption of one tablet of celphos (3 g) in the morning. The time interval between consumption of poison and presentation to hospital was approximately 1 h. On arrival, the patient was conscious, irritable with pulse rate of 100/min, blood pressure (BP) of 80/60 mm Hg, respiratory rate of 30/min and temperature of 98°F [Table 1]. Per abdominal examination revealed tenderness. Arterial blood gas (ABG) findings on room air were PaO<sub>2</sub> 82.6, PaCO<sub>2</sub> 19.6, pH 7.326, HCO<sub>3</sub> 9.9 with base excess-4, and oxygen saturation of 97%. Intravenous (IV) access was secured and resuscitated with 1 L of Ringer's lactate. The patient was given gastric lavage and was shifted to Intensive Care Unit (ICU) for further management.

This is an open access article distributed under the terms of the Creative Commons Attribution-NonCommercial-ShareAlike 3.0 License, which allows others to remix, tweak, and build upon the work non-commercially, as long as the author is credited and the new creations are licensed under the identical terms.

For reprints contact: reprints@medknow.com

How to cite this article: Baruah U, Sahni A, Sachdeva HC. Successful management of aluminium phosphide poisoning using intravenous lipid emulsion: Report of two cases. Indian J Crit Care Med 2015;19:735-8.

Routine investigation revealed hemoglobin of 11 g/ dl, blood sugar of 96 mg/dl, total leukocyte count (TLC) of 10,000/mm<sup>3</sup>, platelet count of 1.09 L/mm<sup>3</sup>, blood urea of 20 mg/dl, serum creatinine of 0.6 mg/ dl, serum sodium of 138 milliequivalent/L, and serum potassium of 4.6 milliequivalent/L. Coagulation profile, liver function test (LFT), chest X-ray, and electrocardiogram (ECG) were within normal limits. The patient was started on intralipid emulsion 20% at 10 ml/h and gradually tapered with monitoring of serum triglyceride level. Time interval between ingestion of poison and starting of lipid emulsion was 12 h. She also received IV magnesium sulfate (MgSO<sub>4</sub>) 1 g over 20 min followed by 1 g/h for first 24 h and then 1 g every 6 h. Close monitoring of vitals and serum magnesium level [Graph 1] was performed.

She improved clinically on day 5 and intralipid and MgSO<sub>4</sub> were stopped. The patient did not require any

Table 1: Monitoring of vitals in patient 1									
Day	Morning			Evening					
	Heart rate	Blood pressure	Respiratory rate	Heart rate	Blood pressure	Respiratory rate			
Ι				103	98/70	28			
2	98	100/65	28	98	102/60	26			
3	90	109/67	26	88	110/66	23			
4	84	110/78	20	86	108/73	19			
5	85	1126/80	18	Patient was discharged					

Table 2: Monitoring of vitals in patient 2									
Day	Morning			Evening					
	Heart rate	Blood pressure	Respiratory rate	Heart rate	Blood pressure	Respiratory rate			
Ι				132	78/55	28			
2	118	80/60	28	108	99/60	22			
3	124	99/59	22	115	110/66	21			
4	116	101/63	20	117	103/70	18			
5	109	106/73	19	104	110/70	18			
6	92	100/72	16	88	106/74	18			

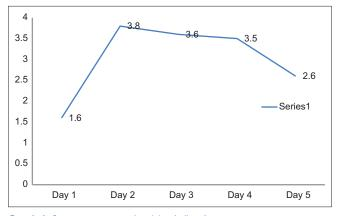



ionotropic and ventilatory support during ICU stay. She was discharged on 9<sup>th</sup> day in a stable condition.

### Case 2

A 30-year-old male presented to the emergency department with alleged history of consumption of one tablet of celphos in the morning. He was brought to the hospital within 1½ h of ingestion with complaint of nausea. His Glasgow coma scale was E3V4M5, heart rate was 132 beats/min, BP was 85/55 mm Hg [Table 2], peripheral pulse was feeble, skin was cold and clammy, respiratory rate was 34/min, and saturation was 93% on room air. Cardiovascular examination revealed tachycardia whereas central nervous system examination revealed mild dilated pupil reactive to light on both sides. IV access was secured and he was initially resuscitated with 1 L of IV Ringer's lactate. Gastric lavage was performed with normal saline and the patient was shifted to ICU on oxygen mask. ABG of the patient revealed severe metabolic acidosis (pH 7.081, PaCO<sub>2</sub> 14.2, PaO<sub>2</sub> 97.7, SaO<sub>2</sub> 95.6%, and HCO<sub>3</sub> 4.0) which was corrected. Other routine investigations were within normal limits (hemoglobin 13.8 g/dl, TLC 13,500/mm<sup>3</sup>, platelet 1.93 L/mm<sup>3</sup>, blood urea 27 mg/dl, serum creatinine 1.5 mg/dl, serum sodium 143 milliequivalent/L, and serum potassium 4.1 milliequivalent/L). LFT, ECG, and chest X-ray were within normal limits. During the course of ICU stay, the patient received intralipid emulsion 20% at 10 ml/h and later tapered with monitoring of serum triglyceride. Time interval between ingestion of poison and starting of lipid emulsion was 10 h. Infusion of MgSO<sub>4</sub> started at 1 g/h for the first 24 h then tapered to 1 g every 6 hourly. Serum magnesium [Graph 2] was closely monitored.

He also received ionotropes titrated according to BP and stopped on day 5 of ICU stay. The patient showed clinical improvement and was finally discharged on 10<sup>th</sup> day in a stable condition.

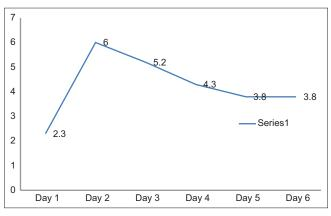

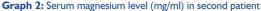

# Discussion

Aluminum phosphide poisoning may lead to multi-organ dysfunction. Presentation varies depending on variables such as doses, exposure route, and time interval between exposure and treatment initiation.<sup>[8]</sup> Diagnosis is based on history, garlic breath, and silver nitrate test on gastric aspirate.<sup>[9,10]</sup> It may lead to hypoglycemia, hyperglycemia, hypomagnesemia, or hypermagnesemia, although exact pathogenesis is unclear till date.<sup>[9-11]</sup>

Management is primarily supportive and involves initial evaluation, resuscitation along with strict monitoring of vitals and laboratory parameters. Previously published literature suggests potassium permanganate (KMnO<sub>4</sub>) for gastric lavage as it oxidizes PH3 to nontoxic phosphate.<sup>[12]</sup> However, Nasri Nasrabadi and Marashi described that PH<sub>3</sub> is a hard nucleophile and free radicals from resolution of KMnO<sub>4</sub> do not interact with each other.<sup>[13]</sup> Mirakbari described that KMnO<sub>4</sub> is an oxidizing agent and reduced to manganese dioxide and KOH by an exothermic reaction posing health hazard to patient as well as attending physician.<sup>[14]</sup> Bajwa *et al.* and Shadnia *et al.* in their studies proposed coconut oil for gastric lavage proposing that formation of protective layer around damaged gastric mucosa prevents PH<sub>3</sub> gas absorption. It also dilutes the gastric acid inhibiting the breakdown of phosphide.[15,16] We used intralipid emulsion in both cases based on "lipid sink" theory which relies on the fact that toxin with lipid soluble property can be sequestered within the lipid emulsion thereby reducing its effect site concentration and toxicity.<sup>[17]</sup> PH<sub>3</sub> is phosphorus trihydride and solubility of phosphorus can also effect PH<sub>a</sub>. Solubilities of phosphorus are as follows: In water: 1 part/300,000 parts water; in absolute alcohol: 1 g/400 mL; in absolute ether: 1 g/102 mL; in CHCl<sub>3</sub>: 1 g/40 mL; in benzene: 1 g/35 mL; and in CS<sub>2</sub>: 1 g/0.8 mL. One gram phosphorus dissolves in 80 ml olive oil, 60 ml oil of turpentine, and about 100 mL of almond oil.<sup>[18]</sup> Hence, we thought PH<sub>3</sub> might also have lipid soluble property and used IV lipid emulsion to counter its effects. Hypomagnesemia is known to cause arrhythmia in ALP poisoning, and rationale of using MgSO<sub>4</sub> is its membrane stabilizing and antiperoxidant effect.<sup>[19]</sup> Rationale behind use of soda bicarbonate for moderate to severe acidosis is based on many studies mentioning it as a prognostic indicator of aluminum phosphide poisoning.<sup>[20]</sup> Moreover, drug ionization in acidic environment may reduce lipophilicity preventing maximal potential sequestration to circulating lipid particle.<sup>[21]</sup> However, there is literature against the use of sodium bicarbonate to treat metabolic acidosis in ALP poisoning. Marashi and Nasri-Nasrabadi proposed use of hydroxyethyl starch in ALP poisoning with induced shock and arterial pH > 7 to resolve symptoms of shock and increase arterial pH without the use of sodium bicarbonate.<sup>[22]</sup> Furthermore, Cooper *et al.*<sup>[23]</sup> reported no beneficial hemodynamic effect of sodium bicarbonate in patients with severe lactic acidosis. Other treatment modalities described are intravenous methylene blue for methemoglobinemia, N-acetylcysteine, digoxin, hyperbaric oxygen, trimetazidine, and boric acid.<sup>[20,24]</sup>

# Conclusion

We propose the use of IV lipid emulsion for ALP poisoning. To the best of our knowledge, this is the first case report citing the use of IV lipid emulsion to treat ALP poisoning. Both of our cases had positive outcome with the use of IV lipid emulsion with an aim of dissolving the circulatory  $PH_3$  gas which has diffused through the gastric barrier. It has an extra edge over coconut oil as it targets absorbed poison which will be helpful for cases coming late for the treatment. However, large multi-centric trial will be needed to find out whether IV lipid emulsion can be used alone or in combination with coconut oil gastric lavage with other available modalities for successful management of ALP poisoning.

# Financial support and sponsorship Nil.

# **Conflicts of interest**

There are no conflicts of interest.

# References

- Moghadamnia AA. An update on toxicology of aluminum phosphide. Daru 2012;20:25.
- Behera C, Krishna K, Bhardwaj DN, Rautji R, Kumar A. A case of accidental fatal aluminum phosphide poisoning involving humans and dogs. J Forensic Sci 2015;60:818-21.
- Rigobello MP, Scutari G, Boscolo R, Bindoli A. Induction of mitochondrial permeability transition by auranofin, a gold (I)-phosphine derivative. Br J Pharmacol 2002;136:1162-8.
- Valmas N, Zuryn S, Ebert PR. Mitochondrial uncouplers act synergistically with the fumigant phosphine to disrupt mitochondrial membrane potential and cause cell death. Toxicology 2008;252:33-9.
- Wang W, Winther JR, Thorpe C. Erv2p: Characterization of the redox behavior of a yeast sulfhydryl oxidase. Biochemistry 2007;46:3246-54.
- Almasieh M, Lieven CJ, Levin LA, Di Polo A. A cell-permeable phosphine-borane complex delays retinal ganglion cell death after axonal injury through activation of the pro-survival extracellular signal-regulated kinases 1/2 pathway. J Neurochem 2011;118:1075-86.
- Proudfoot AT. Aluminium and zinc phosphide poisoning. Clin Toxicol (Phila) 2009;47:89-100.
- Glindemann D, Eismann F, Bergmann A, Kuschk P, Stottmeister U. Phosphine by bio-corrosion of phosphide-rich iron. Environ Sci Pollut Res Int 1998;5:71-4.
- Chugh SN, Ram S, Chugh K, Malhotra KC. Spot diagnosis of aluminium phosphide ingestion: An application of a simple test. J Assoc Physicians India 1989;37:219-20.

- Khosla SN, Nand N, Khosla P. Aluminium phosphide poisoning. J Trop Med Hyg 1988;91:196-8.
- Mehrpour O, Jafarzadeh M, Abdollahi M. A systematic review of aluminium phosphide poisoning. Arh Hig Rada Toksikol 2012;63:61-73.
- Gurjar M, Baronia AK, Azim A, Sharma K. Managing aluminum phosphide poisonings. J Emerg Trauma Shoek 2011;4:378-84.
- Nasri Nasrabadi Z, Marashi SM. Comments on "A systematic review of aluminium phosphide poisoning". Arh Hig Rada Toksikol 2012;63:551.
- Mirakbari SM. Hot charcoal vomitus in aluminum phosphide poisoning

   A case report of internal thermal reaction in aluminum phosphide poisoning and review of literature. Indian J Anaesth 2015;59:433-6.
- Bajwa SJ, Bajwa SK, Kaur J, Singh K, Panda A. Management of celphos poisoning with a novel intervention: A ray of hope in the darkest of clouds. Anesth Essays Res 2010;4:20-4.
- Shadnia S, Rahimi M, Pajoumand A, Rasouli MH, Abdollahi M. Successful treatment of acute aluminium phosphide poisoning: Possible benefit of coconut oil. Hum Exp Toxicol 2005;24:215-8.
- Cave G, Harvey M, Graudins A. Intravenous lipid emulsion as antidote: A summary of published human experience. Emerg Med Australas 2011;23:123-41.
- 18. O'Neil MJ, editor. The Merck Index An Encyclopedia of Chemicals,

Drugs, and Biologicals.  $13^{\rm th}$  ed. Whitehouse Station, NJ: Merck and Co., Inc.; 2001. p. 1317.

- Chugh SN, Kolley T, Kakkar R, Chugh K, Sharma A. A critical evaluation of anti-peroxidant effect of intravenous magnesium in acute aluminium phosphide poisoning. Magnes Res 1997;10:225-30.
- Agrawal VK, Bansal A, Singh RK, Kumawat BL, Mahajan P. Aluminum phosphide poisoning: Possible role of supportive measures in the absence of specific antidote. Indian J Crit Care Med 2015;19:109-12.
- Harvey M, Cave G. Case report: Successful lipid resuscitation in multi-drug overdose with predominant tricyclic antidepressant toxidrome. Int J Emerg Med 2012;5:8.
- Marashi SM, Nasri-Nasrabadi Z. Can sodium bicarbonate really help in treating metabolic acidosis caused by aluminium phosphide poisoning? Arh Hig Rada Toksikol 2015;66:83-4.
- Cooper DJ, Walley KR, Wiggs BR, Russell JA. Bicarbonate does not improve hemodynamics in critically ill patients who have lactic acidosis. A prospective, controlled clinical study. Ann Intern Med 1990;112:492-8.
- 24. Soltani M, Shetab-Boushehri SF, Mohammadi H, Shetab-Boushehri SV. Proposing boric acid as an antidote for aluminium phosphide poisoning by investigation of the chemical reaction between boric acid and phosphine. J Med Hypotheses Ideas 2013;7:21-4.