

## Multiple echogenic liver masses from multifocal nodular steatosis in a 55-year-old male with chronic hepatitis C

Christopher Ingraham, MD; Puneet Bhargava, MBBS, DNB; Jeffrey Otjen, MD; Jonathan R. Medverd, MD; and Sandeep Vaidya, MD

Hepatic steatosis is often seen in patients with hepatitis on screening ultrasound as generalized increased liver echogenicity. However, its nodular form can present as multiple echogenic masses, which can mimic hepatocellular carcinoma or metastasis by ultrasound and computed tomography. Small hepatocellular carcinomas are often hyperechoic and have a trend towards lower alpha-fetoprotein levels. Magnetic resonance imaging can accurately identify microscopic fat within the lesions and demonstrate lack of associated enhancing soft tissue. If this entity is not appropriately characterized using magnetic resonance imaging, it can lead to additional imaging workup and unnecessary biopsy.

### Case report

An otherwise asymptomatic 55-year-old man with chronic hepatitis C, status postantiviral treatment with a normal alpha-fetoprotein (AFP), presented for routine followup ultrasound (US) screening to exclude hepatocellular carcinoma (HCC). Previous screening US demonstrated a diffusely fatty liver but no focal liver lesions to suggest HCC. US tests performed at the time of presentation showed multiple small round homogeneous hyperechoic liver masses in both lobes without associated mass effect or posterior acoustic enhancement (Fig. 1). No internal vascularity appeared on Doppler evaluation. Subsequent magnetic resonance imaging (MRI) showed multiple small, irregular areas of signal loss on the opposed-phase compared

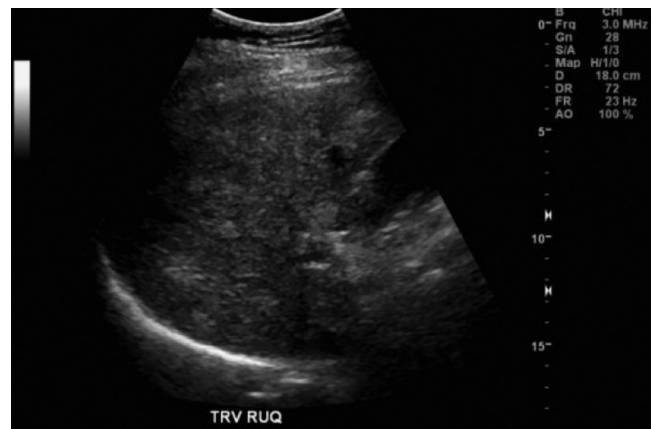

Figure 1. A 55-year-old man with chronic hepatitis C and multifocal nodular steatosis. US shows multiple focal hyperechoic hepatic masses.

to the in-phase sequence (Figs. 2A-D), consistent with multifocal areas of focal fat deposition. A fat-suppressed T2-weighted fast-spin-echo (FSE) image sequence showed homogeneous liver parenchyma without any focal lesions (Fig. 2E). Contrast-enhanced axial 3-D fat-suppressed fast-gradient-echo (GRE) images using gadobenate dimeglumine (MultiHance, Bracco) did not show arterial phase

**Citation:** Ingraham C, Bhargava P, Otjen J, Medverd JR, Vaidya S. Multiple echogenic liver masses from multifocal nodular steatosis in a 55-year-old male with chronic hepatitis C. *Radiology Case Reports*. [Online] 2010;5:399.

**Copyright:** © 2010 The Authors. This is an open-access article distributed under the terms of the Creative Commons Attribution-NonCommercial-NoDerivs 2.5 License, which permits reproduction and distribution, provided the original work is properly cited. Commercial use and derivative works are not permitted.

All the authors are at the University of Washington, Seattle WA, and Drs. Bhargava and Medverd are also associated with the VA Puget Sound Health Care System. Contact Dr. Bhargava at [bhargp@u.washington.edu](mailto:bhargp@u.washington.edu).

**Competing Interests:** The authors have declared that no competing interests exist.

**DOI:** 10.2484/rcr.v5i3.399

## Multiple echogenic liver masses from multifocal nodular steatosis in a male with chronic hepatitis C

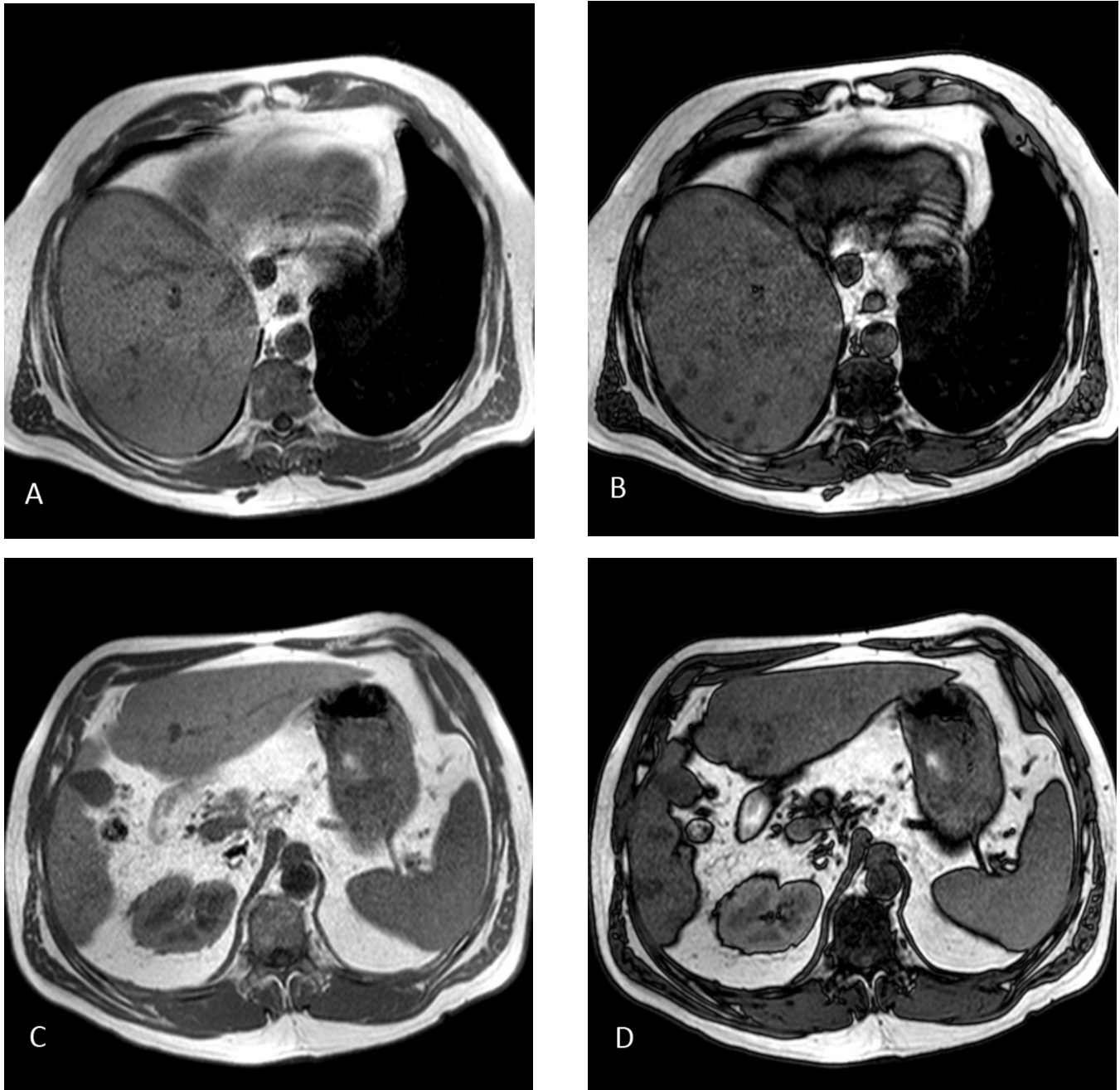

Figure 2, A-D. A 55-year-old man with chronic hepatitis C and multifocal nodular steatosis. Axial MRI images at two levels show multiple small, irregular areas of signal loss on the opposed-phase compared to the in-phase sequence, consistent with multifocal areas of focal fat deposition

enhancement or washout on the portal venous phase (Fig. 2F, G) to suggest HCC. Since accurate characterization was done using MRI, a biopsy was not performed. The patient is currently being followed up using MRI and has not developed a HCC.

### Discussion

Hepatic steatosis is a common finding with many different imaging characteristics. It is usually diffuse or geographic but can be focal and, rarely, multifocal (1). When multifocal, it can mimic metastasis or HCC as seen on US and computed tomography (CT), which are used as screening tools for at-risk populations. If hepatic steatosis is not recognized, unnecessary biopsy can result. Accurate diag-

## Multiple echogenic liver masses from multifocal nodular steatosis in a male with chronic hepatitis C



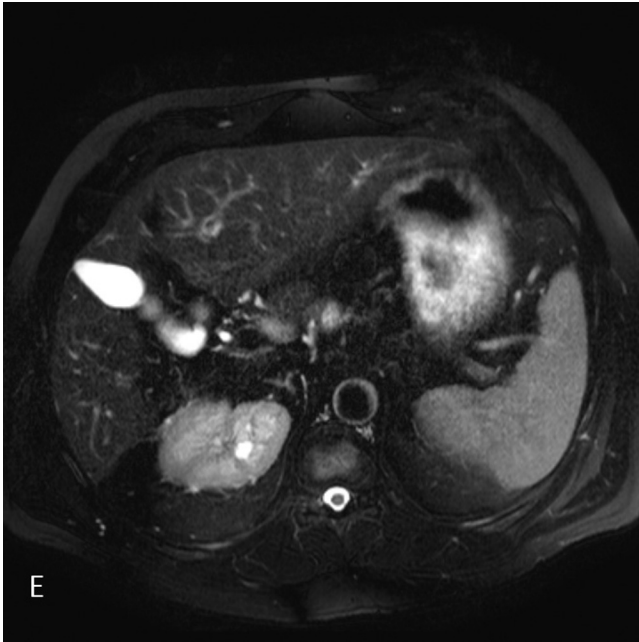

Figure 2E. A 55-year-old man with chronic hepatitis C and multifocal nodular steatosis. Fat-suppressed T2-weighted fast-spin-echo (FSE) sequence shows a homogeneous liver parenchyma without any focal lesions.

nosis depends on detection of microscopic fat within the lesions, coupled with a lack of associated enhancing soft tissue.

Fat seen on US is mostly hyperechoic, although in some areas it may be hypoechoic. Hyperechoic lesions seen on US can be classified based on presence or absence of a

peripheral hypoechoic halo. Although some lesions have a variable appearance, the two most common lesions that are hyperechoic without a halo are focal fat and hemangioma (2-4).

Focal fatty infiltration often occurs in characteristic locations such as in the gall bladder fossa, adjacent to the falciform ligament, and anterior to the portal vein bifurcation in segment 4 (4, 5). Margins of focal fat are geographic, and vessels are seen to course normally through the area of fatty infiltration without displacement or encasement. A typical cavernous hemangioma is uniformly echogenic with sharp margins, without a capsule, and with a hypoechoic halo. Posterior acoustic enhancement may be seen if these are larger than 3 cm in size, but larger lesions can have atypical appearances on US (6). On Doppler imaging, there is absent to minimal flow within, but these lesions are never hypervascular. Such an appearance is diagnostic and is seen in approximately 80% of hemangiomas. Both these lesions are benign, but when they are multifocal, further imaging is needed to exclude metastatic disease or multifocal HCC (especially if there is underlying malignancy, hepatitis, cirrhosis, or chronic liver disease). A hypoechoic halo around a liver lesion is suspicious for malignancy and was not present in our case (4).

Small HCCs have variable US echogenicity (4, 7, 8). These can be hypoechoic, hyperechoic, or isoechoic, or can have a nodule-in-nodule appearance, with the hypoechoic pattern being the most common. The hyperechoic pattern is more common in hepatitis C-related cirrhosis and in patients under 69 years, and it has a trend towards lower AFP levels (9).

On CT, fat is hypodense relative to the liver, with attenuation values ranging from -10 to -100. A hypodense appearance on CT makes differentiation from focal liver tumor or metastatic disease difficult when the lesions are

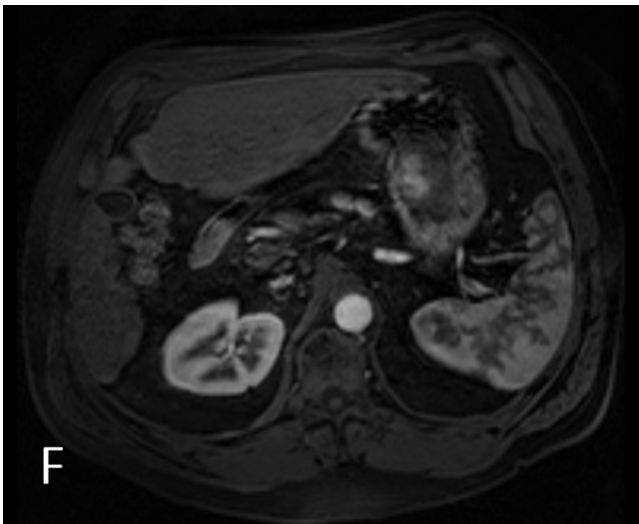

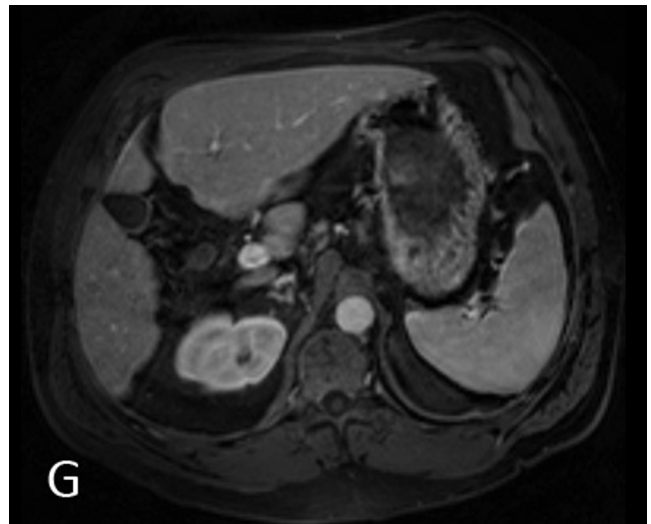

Figure 2F, G. A 55-year-old man with chronic hepatitis C and multifocal nodular steatosis. Contrast-enhanced axial 3-D fat-suppressed fast-gradient-echo images do not show areas of arterial enhancement or washout on the portal venous phase to suggest HCC.

## Multiple echogenic liver masses from multifocal nodular steatosis in a male with chronic hepatitis C

multifocal. A central core of normal-appearing hepatic tissue within focal areas of fatty replacement (reversal of the typical tumor necrosis pattern) suggests hepatic steatosis (10). However, the most specific imaging technique to demonstrate the presence of fat is MRI.

MRI using fat suppression and chemical shift imaging with opposed-phase sequences can detect even a small amount of fat within lesions. During the in-phase, lipid and water signals are additive, but in the opposed-phase, the signal consists of the water signal minus the lipid signal, allowing detection of small amounts of fat (11).

The differential for liver lesions with only intracellular fat, without associated soft tissue, is small and consists of benign lesions such as focal steatosis, multifocal nodular steatosis, and some adenomas. Focal nodular hyperplasia (FNH) may have areas of intracellular fat, but has associated soft tissue. Angiomyolipoma (AML) and adenoma can have both microscopic and macroscopic fat. HCCs have an associated soft-tissue component but can have both intracellular and macroscopic fat. In general, hepatic metastases (with the exception of liposarcomas) do not contain fat, though some cases have been reported. These are associated with a soft-tissue component (12).

Fat is demonstrated in 10% of hepatic adenomas on CT and in 36% to 77% on MRI (13-16). However, they can be heterogeneous from necrosis, old hemorrhage, or calcification and can demonstrate early arterial enhancement with a centripetal pattern due to subcapsular feeding vessels. Enhancement does not persist because of arteriovenous shunting. Lack of uptake in the delayed phase using hepatocyte-specific contrast agents (gadolinium benzyloxy-propionictetraacetate, Gd-BOPTA) distinguishes them from FNH (13).

HCC is the most common malignant primary liver tumor. Fatty change in HCCs is seen in up to 35% of small HCCs (12, 17). Smaller HCCs usually have diffuse fatty change, while larger HCCs have patchy fatty change (5). Hyperintensity on T1-weighted images may relate to intratumoral fat or hemorrhage, or to copper or zinc content of the surrounding liver parenchyma (18).

FNH is the second most common benign liver lesion after hemangioma; it is often incidental, and occurs in young asymptomatic women. On US, these are isoechoic and may show the characteristic "spoke-wheel" vascularity on color Doppler US (19). Fat within these lesions is rare, usually patchy, rarely peripheral, and may be associated with underlying fatty liver (20). On CT and MRI, FNH demonstrates intense homogeneous enhancement with rapid washout. A central scar bright on T2-weighted images with delayed enhancement is characteristic (12).

Hepatic involvement in Langerhans-cell histiocytosis is uncommon; it is seen in extensive disease and is associated with a high mortality rate. These lesions can look identical to multinodular hepatic steatosis but are characteristically located in the periportal regions with mass effect. This diagnosis should be considered if there are stigmata of the disease such as cutaneous, osseous, or pulmonary lesions with diabetes insipidus or pituitary insufficiency (12, 21).

Hepatic lipomas are rare, usually asymptomatic, with imaging characteristics typical of lipomas. Fat is present in only 50% of hepatic AMLs (22). Adrenal rest tumors are usually subcapsular, and they often contain macroscopic fat with briskly enhancing soft tissue. They can be difficult to distinguish from fat-containing HCCs (12).

In conclusion, we present the US and MRI findings for multifocal nodular steatosis and review the differential diagnosis of liver lesions containing microscopic fat. In high-risk patients, liver masses seen on screening raise the possibility of HCC. MRI has an advantage over other modalities because of its superior soft-tissue characterization. The use of various MRI sequences allows for a confident diagnosis of multifocal nodular steatosis. Awareness of imaging findings of this entity can avoid further workup and liver biopsy.

### References

1. Kemper J, Jung G, Poll LW, Jonkmanns C, Luthen R, Moedder U. CT and MRI findings in multifocal hepatic steatosis mimicking malignancy. *Abdom Imaging* 2002; 27(6):708–710. [PubMed]
2. Marsh JI, Gibney RG, Li DK. Hepatic hemangioma in the presence of fatty infiltration: an atypical sonographic appearance. *Gastrointest Radiol* 1989; 14(3):262-264. [PubMed]
3. Konno K, Ishida H, Sato M, Komatsuda T, Ishida J, Naganuma H, et al. Liver tumors in fatty liver: difficulty in ultrasonic interpretation. *Abdom Imaging* 2001; 26(5):487-491. [PubMed]
4. Li D, Hann LE. A practical approach to analyzing focal lesions in the liver. *Ultrasound Quarterly* 2005; 21(3):187-200. [PubMed]
5. Quinn SE, Gosinck BB. Characteristic sonographic signs of hepatic fatty infiltration. *AJR Am J Roentgenol* 1985; 145(4):753-755. [PubMed]
6. Taboury J, Porcel A, Tubiana JM, Monnier JP. Cavernous hemangiomas of the liver studied by ultrasound. Enhancement posterior to a hyperechoic mass as a sign of hypervascularity. *Radiology* 1983; 149(3):781-785. [PubMed]
7. Sheu JC, Chen DS, Sung JL, Chuang CN, Yang PM, Lin JT, et al. Hepatocellular carcinoma: US evolution in the early stage. *Radiology* 1985; 155(2): 463-467. [PubMed]
8. Choi BI, Takayasu K, Han MC. Small hepatocellular carcinomas and associated nodular lesions of the liver: pathology, pathogenesis, and imaging findings. *AJR Am J Roentgenol* 1993; 160(6):1177-1187. [PubMed]
9. Rapaccini GL, Pompili M, Caturelli E, Covino M, Lippi ME, Beccaria S, et al. Hepatocellular carcinoma <2 cm in diameter complicating cirrhosis: ultrasound and clinical features in 153 consecutive patients. *Liver Int.* 2004;24(2):124-130. [PubMed]
10. Flournoy JG, Potter JL, Sullivan BM, Gerza CB, Ramzy I. CT appearance of multifocal hepatic steatosis. *J Comput Assist Tomogr* 1984; 8(6):1192-1194. [PubMed]

## Multiple echogenic liver masses from multifocal nodular steatosis in a male with chronic hepatitis C

11. Delfaut EM, Beltran J, Johnson G, Rousseau J, Marchandise X, Cotten A. Fat suppression in MR imaging: techniques and pitfalls. *RadioGraphics* 1999; 19(2):373-382. [\[PubMed\]](#)
12. Prasad SR, Wang H, Rosas H, Menias CO, Narra VR, Middleton WD, et al. Fat-containing Lesions of the Liver: Radiologic-Pathologic Correlation. *RadioGraphics* 2005; 25(2):321-331. [\[PubMed\]](#)
13. Grazioli L, Federle MP, Brancatelli G, Ichikawa T, Olivetti L, Blachar A. Hepatic adenomas: Imaging and pathologic findings. *RadioGraphics* 2001; 21(4):877-894. [\[PubMed\]](#)
14. Paulson EK, McClellan JS, Washington K, Spritzer CE, Meyers WC, Baker ME. Hepatic adenoma: MR characteristics and correlation with pathologic findings. *AJR Am J Roentgenol* 1994; 163(1):113-116. [\[PubMed\]](#)
15. Arrive L, Flejou JF, Vilgrain V, Belghiti J, Najmark D, Zins M, et al. Hepatic adenoma: MR findings in 51 pathologically proved lesions. *Radiology* 1994; 193(2):507-512. [\[PubMed\]](#)
16. Chung KY, Mayo-Smith WW, Saini S, Rahmouni A, Golli M, Mathieu D. Hepatocellular adenoma: MR imaging features with pathologic correlation. *AJR Am J Roentgenol* 1995; 165(2):303-308. [\[PubMed\]](#)
17. Kutami R, Nakashima Y, Nakashima O, Shiota K, Kojiro M. Pathomorphologic study on the mechanism of fatty change in small hepatocellular carcinoma of humans. *J Hepatol* 2000; 33(2):282-289. [\[PubMed\]](#)
18. Ebara M, Fukuda H, Kojima Y, Morimoto N, Yoshikawa M, Sugiura N, et al. Small hepatocellular carcinoma: relationship of signal intensity to histopathologic findings and metal content of the tumor and surrounding hepatic parenchyma. *Radiology* 1999; 210(1):81-88. [\[PubMed\]](#)
19. Wang LY, Wang JH, Lin ZY, Yu ML, Lu SN, Chuang WL, et al. Hepatic focal nodular hyperplasia: finding on color Doppler ultrasound. *Abdom Imaging* 1997; 22(2):178-181. [\[PubMed\]](#)
20. Stanley G, Jeffrey RB Jr, Feliz B. CT findings and histopathology of intratumoral steatosis in focal nodular hyperplasia: case report and review of the literature. *J Comput Assist Tomogr* 2002; 26(5):815-817. [\[PubMed\]](#)
21. Radin DR. Langerhans cell histiocytosis of the liver: imaging findings. *AJR Am J Roentgenol* 1992; 159(1):63-64. [\[PubMed\]](#)
22. Tsui WM, Colombari R, Portmann BC, Bonetti F, Thung SN, Ferrell LD, et al. Hepatic angiomyolipoma: a clinicopathologic study of 30 cases and delineation of unusual morphologic variants. *Am J Surg Pathol* 1999; 23(1):34-38. [\[PubMed\]](#)