

Since January 2020 Elsevier has created a COVID-19 resource centre with free information in English and Mandarin on the novel coronavirus COVID-19. The COVID-19 resource centre is hosted on Elsevier Connect, the company's public news and information website.

Elsevier hereby grants permission to make all its COVID-19-related research that is available on the COVID-19 resource centre - including this research content - immediately available in PubMed Central and other publicly funded repositories, such as the WHO COVID database with rights for unrestricted research re-use and analyses in any form or by any means with acknowledgement of the original source. These permissions are granted for free by Elsevier for as long as the COVID-19 resource centre remains active.



Clinical Neurology and Neurosurgery 110 (2008) 928-938

Clinical Neurology and Neurosurgery

www.elsevier.com/locate/clineuro

Disseminated encephalomyelitis in children

Silvia N. Tenembaum*

Department of Neurology, National Paediatric Hospital "Dr. J. P. Garrahan", Buenos Aires, Argentina Received 17 September 2007; received in revised form 15 November 2007; accepted 19 December 2007

Abstract

The advent of MRI has contributed to increase the interest and awareness in childhood white matter disorders. A major priority is to distinguish transient and self-limited demyelinating syndromes like disseminated encephalomyelitis (DEM), from life-long diseases like multiple sclerosis (MS). However, the term DEM has been inconsistently applied across studies due to the lack of clear clinical and neuroimaging diagnostic criteria. The present review summarizes the available literature on DEM in children, outlines the main clinical and neuroimaging features at presentation, pathogenesis and outcome, and its differentiation from other conditions with acute impact in the CNS. The recently proposed clinical definitions for monophasic disseminated encephalomyelitis and its relapsing variants are discussed, and controversies surrounding the diagnosis of MS in children are addressed.

© 2008 Elsevier B.V. All rights reserved.

Keywords: Paediatrics; Acute encephalopathy; Disseminated encephalomyelitis; Multiphasic disseminated encephalomyelitis; Consensus definitions; Treatment; Outcome

1. Introduction

Disseminated encephalomyelitis (DEM) is an immunemediated inflammatory disorder of the central nervous system (CNS), characterized by a widespread demyelination that predominantly involves the white matter of the brain and spinal cord. The condition is usually preceded by a viral infection o vaccination, and the presenting features include an acute encephalopathy with multifocal neurological signs and deficits [1–4]. In the absence of specific biological markers the diagnosis of DEM is still based on the clinical and radiological features.

The lack of uniform definitions and clear clinical and neuroimaging diagnostic criteria has led that different conditions being classified as DEM. Although disseminated encephalomyelitis usually has a monophasic course (ADEM), recurrent (RDEM) and multiphasic forms (MDEM) have been reported, raising diagnostic difficulties in distinguishing these cases from multiple sclerosis (MS). The diagnostic differentiation between DEM and MS is important for prognostic reasons and treatment decision. The purpose of this review is to summarize literature data on the clinical and magnetic resonance imaging (MRI) features, pathogenesis and outcome of paediatric DEM. Particular attention on recurrent and multiphasic variants of DEM and its differences from MS are also provided.

2. Epidemiology

DEM is relatively frequent in children, probably due to the higher frequency of immunizations and primary exposure to antigens. The diagnosis of DEM is often made in the setting of a defined viral illness or vaccination. Although there appears to be no gender predominance in DEM [5,6], a male predominance has been described in two paediatric cohorts, with reported female:male ratios of 0.6 [7] and 0.8 [8] as opposed to a 2:1 female preponderance frequently described for MS. The mean age at DEM presentation reported in recently published paediatric cohorts ranges from 5 to 8 years [5,8–10].

A seasonal distribution in the winter and spring months has been reported in two studies [6,7]. A recent study conducted in San Diego County, USA estimated the mean incidence of DEM as 0.4/100,000/year among persons less than 20 years of age living in that region [6]. Five percent of these patients

^{*} Correspondence address: Billinghurst 850, 2nd "E", 1174, Buenos Aires, Argentina. Fax: +54 11 48320855.

E-mail addresses: silviatenembaum@hotmail.com, solier@ciudad.com.ar.

^{0303-8467/\$ –} see front matter 2008 Elsevier B.V. All rights reserved. doi:10.1016/j.clineuro.2007.12.018

had received a vaccination within 1 month prior to the DEM event, and 93% reported signs of infection in the preceding 21 days. In contrast with these findings, the number of reported paediatric DEM patients per year in a study conducted in Germany was very low, with only nine children with DEM per year and 44 new paediatric MS cases per year [11]. Despite the lack of clear worldwide studies on epidemiology and distribution of DEM, the reported geographical differences in incidence are important to be considered and could be influenced by environmental triggering factors [11].

The disorder may be classified as either post-vaccinal or post-infectious DEM; however, absence of clear precedent event has been reported in 26% of patients [8]. Rare cases have been described following organ transplantation [12-16]. Post-infectious forms of DEM typically begin within 2-21 days after an infectious event. Different viral agents, including influenza virus [17], enterovirus, measles [18,19], mumps [20], rubella [19], varicella-zoster, Epstein Barr virus [21], cytomegalovirus, herpes simplex virus [22,23], Hepatitis A virus [24], and coxsackie virus [25] have been associated with DEM [26,27]. Bacterial triggers include Mycoplasma pneumoniae [28], Borrelia burgdorferi [29], Leptospira, and beta-haemolytic Streptococcus [30,31]. The only epidemiologically and pathologically proven association between vaccination and DEM is with the Semple form of the antirabies vaccine [3,32-39]. Other immunizations that have been temporally related to DEM include Hepatitis B, pertussis, diphtheria, measles, mumps, rubella, pneumococcus, varicella, influenza, Japanese encephalitis, and polio [6,8,19,35–39]. Nevertheless, DEM associated with vaccines may be related to contamination with host animal myelin antigens from CNS culture tissue, as it was identified in certain viral strains of rabies (Semple) and Japanese B encephalitis vaccines [32,40]. The development of modern formulations based on recombinant proteins has dramatically lowered the incidence of vaccine-related DEM [41].

3. Clinical presentation

DEM is classically described as a monophasic disorder which typically begins within 2 days to 4 weeks after a clinically evident infection or vaccination. The typical symptoms and signs of DEM include a rapid onset encephalopathy associated with a combination of multifocal neurological deficits, leading to hospitalization within a week. A prodromal phase with fever, malaise, headache, nausea, and vomiting may be observed shortly before the development of meningeal signs and drowsiness. The clinical course is rapidly progressive and usually develops over hours to maximum deficits within days (mean, 4.5 days) [8].

The initial neurological features are heterogeneous and related to the distribution of demyelinating lesions within the CNS. The most prevalent neurological symptoms and signs described in recently reported paediatric series are unilateral or bilateral pyramidal signs (60–95%), acute hemiplegia (76%), ataxia (18–65%), cranial nerve involvement (22–45%), visual loss due to optic neuritis (7–23%), seizures (13–35%), spinal cord involvement (24%), impairment of speech [slow, slurred or aphasia] (5–21%), and hemiparesthesias (2–3%) in different combination, with the invariable involvement of mental status, ranging from lethargy to coma [5–10,42–45]. Seizures are mainly seen in children younger than 5 years of age. One study has documented prolonged focal motor seizures going on to status epilepticus in 70% of their younger patients [8].

A unique childhood DEM phenotype was recently reported in association with group A-beta haemolytic streptococcal infection. Ten children between the ages of 3–14 years developed a clinically typical DEM presentation but with a prominent dystonic extrapyramidal syndrome (70%) or behavioral disorder such as emotional lability or inappropriate speech (50%). The syndrome followed an acute pharyngitis but was distinct from rheumatic fever or Sydenham's chorea and was associated with elevated antibasal ganglia antibodies and abnormal basal ganglia imaging [31].

There is a wide variation in the severity of the illness. DEM can present as a subtle disease, with non-specific irritability, headache or somnolence lasting more than 1 day, or may show a rapid progression of symptoms and signs to coma and decerebrate rigidity [26]. Respiratory failure secondary to brainstem involvement or severe impaired consciousness occurs in 11-16% of cases [8,26]. Clinically relevant features of paediatric DEM are summarized in Table 1.

Table 1

Clinically relevant features of monophasic DEM (ADEM)

2	1
Age at onset	Childhood (median 5–8 years of age) ^a
Clinical presentation	Frequent preceding infection or vaccination Headache, fever Acute–subacute encephalopathy, in combination with multifocal deficits Pyramidal syndrome Cerebellar ataxia Brainstem involvement
Cerebrospinal fluid	Variable pleocytosis Oligoclonal banding 0–29% ^b
MRI features	Large, multifocal, poor marginated lesions Bilateral subcortical white matter Bilateral deep grey matter (thalamus, basal ganglia) Absence of previous demyelinating lesions
Clinical follow-up	Improvement; there may be residual deficits
MRI follow-up	Complete or partial resolution of lesions Absence of new clinically silent lesions

^a Median ages from [5,8–11].

^b Median frequencies of positive oligoclonal bands from [5,8,9,11].

4. Neuroimaging features

The diagnostic hallmark of DEM is the demonstration of inflammatory-demyelinating white matter lesions. MRI is the most sensitive paraclinical test to show these abnormalities, which are most frequently identified on T2-weighted and fluid-attenuated inversion recovery (FLAIR) sequences as patchy, heterogeneous and poorly marginated areas of increased signal intensity. Lesions are typically large, multiple, and asymmetric, involving the white matter of cerebral hemispheres, cerebellum, brainstem and spinal cord [26,46]. The deep gray matter of the thalami and basal ganglia are frequently involved in a typically symmetrical pattern [8,47]. The white matter lesions in children tend to involve the subcortical and central white matter; nevertheless involvement of the periventricular white matter has been described in 30-60% of cases [7,9,26]. Lesions confined to the corpus callosum are less common. However, large demyelinating lesions of the adjacent white matter may extend into the corpus callosum and cross into the contralateral hemisphere. In a study of 31 children diagnosed with DEM, 90% had lesions in the supratentorial white matter, 29% in the corpus callosum, and 61% had gray matter involvement [9].

Five patterns of cerebral involvement have been proposed to describe the MRI findings in DEM [8,48]: (a) DEM with small lesions (less than 5 mm); (b) DEM with large, confluent or tumefactive lesions, with frequent extensive perilesional edema and mass effect; (c) DEM with additional symmetric bithalamic involvement; (d) acute hemorrhagic encephalomyelitis (AHEM), when some evidence of haemorrhage can be identified into the large demyelinating lesions and (e) DEM with a pseudo-leukodystrophic pattern, with a diffuse, bilateral, symmetric and usually non-enhanced white matter involvement [49]. The MRI pattern does not appear to correlate with any particular outcome or disability, as observed in a large paediatric cohort [8] since most lesions tend to resolve on follow-up imaging studies [50]. However, this classification may be useful when considering the differential diagnosis of DEM (see Section 8).

Spinal cord involvement in DEM has been described in 11–28% [5,8–10,42]. The typical spinal cord lesion is large, swollen, showing variable enhancement and predominantly affects the thoracic region.

The reported frequency of gadolinium enhancing lesions on T1-weighted sequences is quite variable in DEM (8–100%), depending on the stage of inflammation [8,9,47,51–54]. The pattern of enhancement is also variable; complete or incomplete ring-shaped, nodular, gyral or spotty patterns have been described [54–56]. Meningeal enhancement of the brain or spinal cord is unusual.

Complete resolution of white matter abnormalities on sequential follow-up MRI scanning has been described in 37–75% of DEM patients, and partial resolution in 25–53% of patients [5,8,51,53,57]. The development of new, clinically silent lesions on serial MRI studies is not compatible

with the diagnosis of DEM, and is one of the most powerful predictors of future MS diagnosis.

5. Relapsing forms of DEM

A monophasic clinical course is usually described in and identified with ADEM. Nevertheless, cases of DEM showing recurrences had been known since 1932, when van Bogaert published a case classified as "ADEM with relapses" [58]. Several studies have described relapsing episodes in paediatric cohorts with DEM, occurring at different rates: 1/18 (5.5%) [7]; 1/14 (7%) [59]; 8/84 (10%) [8]; 4/31 (13%) [9]; 7/46 (15%) [10]; 24/132 (18%) [60]; 7/35 (20%) [5]; 9/42 (21%) [6]; 5/21 (24%) [61]. The inter-study variability of the relapsing rates may be influenced by the different clinical definitions and neuroimaging diagnostic criteria for DEM and relapses used in these studies. In addition, the mean follow-up reported in some of these series varied from 18 months [9] to 6.6 years [8].

A variety of terms has been used in the scientific literature to describe children who experience a subsequent event after an initial ADEM illness. Recurrent, relapsing, pseudo relapsing, bi- or multiphasic DEM have all been applied as to whether relapses required a monofocal or multifocal presentation, a specific interval from the first event (less than 4 to more than 8 weeks), same or different neurological deficits, and finally MRI lesions as either in the same or different brain regions [5,8,61–70], leading to remarkable confusion. However, the terms recurrent (RDEM) and multiphasic (MDEM) had already been well defined by Poser [71]. Recurrent DEM as an initial ADEM event followed by a new one, reproducing the original clinical syndrome, completely or in part [61,72,73]. Multiphasic DEM as an initial episode of ADEM followed by bouts of clinical syndromes different from the original one. The clinical concept of relapses of an acute condition like ADEM received support from reports of chronic relapsing experimental encephalomyelitis [46,74].

To date, there are no clear clinical or radiological parameters that predict which patients with DEM will relapse. One recent study [60] focused on the prognostic factors for relapse in children with DEM. An increased risk of relapse was associated with optic neuritis at first attack (hazard ratio, 5.23; 95% CI, 2-13.65), familial history of CNS inflammatory demyelination (7.79; 1.54–39.5), Barkhof MS criteria on first MRI study (2.52; 1.04-6.12) and with no neurological sequelae after first attack (3.79; 1.12-12.85). But although these relapsing cases might have a final diagnosis of MS, 15 of the 24 ADEM patients with a second event were polysymptomatic, and five of them had changes in mental state, suggesting that these five cases were more probably instances of multiphasic DEM. Additionally, several follow-up studies with a considerable time of follow-up reported only one relapse in most children with MDEM [6–10], distinguishing the demyelinating process as self-limited and not associated with a lifelong disorder.

The final outcome of children with definite MDEM has been described in detail in two paediatric cohorts with considerable follow-up. In one study, no impairment was observed in 86% of multiphasic patients [5]. Similarly, eight children with MDEM, who remained relapse-free after a follow-up of 3–16 years (mean 8.2 years), had a median DSS score of 1 (range 0–2.5) at last visit [8]. Serial brain-spinal MRI performed in these children revealed complete or almost complete resolution of demyelinating lesions, and absence of new clinically silent lesions (Fig. 1G and H). Interestingly, relapses in this paediatric subgroup of MDEM were more commonly spontaneous (87%), whereas the first demyelinating episode had been associated with a previous infection in 60% of children [8].

6. Proposed definitions

The International Paediatric MS Study Group has recently proposed operational definitions for acquired CNS demyelinating disorders of childhood, including the monophasic and relapsing forms of DEM [48,75]:

- (1) Acute disseminated encephalomyelitis (ADEM): A first clinical event with a polysymptomatic encephalopathy, of acute or subacute onset, showing focal or multifocal hyperintense lesions predominantly affecting the CNS white matter; no evidence of previous destructive white matter changes should be present and no history of a previous clinical episode with features of a demyelinating event. If a relapse takes place within 4 weeks of tapering steroid treatment or within the first 3 months from the initial event, this early relapse is considered temporally related to the same acute monophasic condition and would replace the terms "steroid dependent ADEM" or "pseudo relapsing ADEM".
- (2) *Recurrent disseminated encephalomyelitis (RDEM)*: New demyelinating event fulfilling diagnostic criteria for ADEM, occurring at least 3 months after the initial event and at least 4 weeks after completing steroid therapy, but showing the same clinical presentation and affecting the same areas on MRI as the initial episode.
- (3) Multiphasic disseminated encephalomyelitis (MDEM): Refers to one or more DEM relapses, including encephalopathy and multifocal deficits, but involving new areas of the CNS on MRI and neurologic exam (Fig. 1A–F). Relapses take place at least 3 months after initial DEM attack and at least 4 weeks after completing steroid therapy.

7. DEM and MS

It is acknowledged that a proportion of children with DEM may develop MS [5,6,42]. However, it remains unclear what

proportion of children who present an acute DEM event will be later diagnosed with MS, since numbers from published studies vary from 9.5 [6] to 29% [42]. And it is also unclear if DEM and MS are two distinct clinical disorders or part of a disease spectrum [76].

In the definition proposed by the International Pediatric MS Study Group [75], MS in children requires multiple episodes of CNS demyelination separated in time and space, as specified for adults [77,78] but including patients under 10 years of age. The MRI findings can be used to meet the dissemination in space requirement and to satisfy criteria for dissemination in time following the initial clinical event, if the McDonald MRI criteria are applied [78].

But it should be noted that in the special circumstance of a child whose initial clinical event was classified as DEM, a second demyelinating event not meeting DEM criteria is considered not enough for a definite diagnosis of MS and additional evidence of further dissemination in time is required, either on MRI with emergence of new lesions at least 3 months or a new clinical attack (Fig. 2). Although this statement remains controversial, it seems justifiable to avoid establishing prematurely the diagnosis of MS in children with DEM who relapse, and to extend the clinical and MRI follow-up instead of initiating early immunomodulatory treatment.

The KIDMUS study group examined children with a first demyelinating event, including CIS and DEM, and reported that overall, 57% developed MS as defined by two demyelinating events [42], and 29% of children with an initial DEM event developed MS. When the diagnosis of DEM was further redefined to include "change in mental status" as a diagnostic criterion, 18% of children were found to develop MS after a mean follow-up of 5.4 years [60]. A recent study examined the clinical presentation and disease course of paediatric MS with onset before the age of 10 years, and a polysymptomatic acute encephalopathy (ADEM-like phenotype) was the most frequent clinical presentation observed in 40% of children [79].

8. Differential diagnosis

The presence of an acute encephalopathy and disseminated demyelination of the CNS in a child represent a diagnostic challenge. Many inflammatory and noninflammatory disorders may have a similar clinical and radiological presentation and should be considered in the diagnostic evaluation. The most frequently considered disorders in the differential diagnosis of paediatric DEM are summarized in Table 2.

The exclusion of acute CNS infections should be the first and most important diagnostic clue to be considered by lumbar puncture and further microbiological laboratory tests. A gadolinium-enhanced MRI of the brain and spinal cord should be performed to define the regional distribution and MRI lesion appearance. Brain malignancies, Shilder's dis-

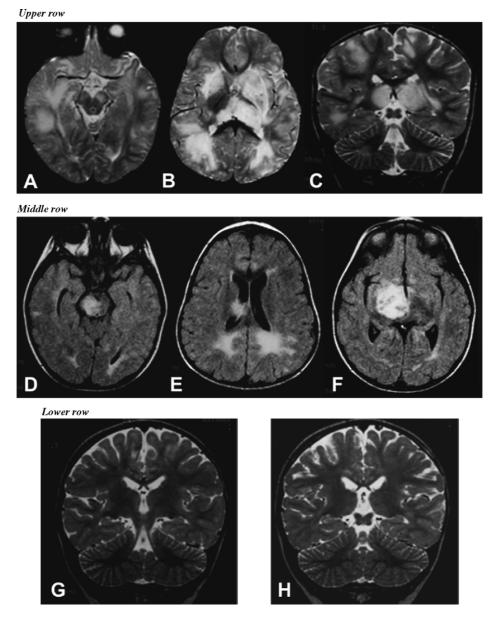

Fig. 1. Illustration of brain lesions in a child with multiphasic disseminated encephalomyelitis (MDEM). A 21-month-old boy became acutely ill with lowered consciousness, ophthalmoplegia and right-sided hemiparesis. The upper row shows axial (A and B) and coronal (C) T2-weighted brain images at presentation, demonstrating an irregular pattern of focal areas of high signal intensity in the mesencephalon (especially on the left), bilateral thalamic and insular regions, and in the periventricular and subcortical white matter. The patient showed gradual clinical improvement with methylprednisolone pulse-therapy, and fully recovered after 3 weeks. Three months after the initial event and 1 month after completing corticosteroid treatment, this boy developed a left-sided hemiparesis, VI and VII cranial nerve involvement and progressive drowsiness, shortly after an upper respiratory viral infection. The middle row shows axial FLAIR series demonstrating signal abnormalities in the mesencephalon (particularly on the right) (D), in the posterior periventricular white matter (E) and a large-tumefactive right lesion with mass effect over the III ventricle (F). This young boy received a second course of methylprednisolone pulse-therapy followed by full clinical recovery. The lower row shows coronal T2-weighted images obtained 1 year after the first event with complete resolution of prior lesions (G and H). This patient has experienced no further relapses during the 9-year follow-up.

ease, Marburg's variant of MS, and brain abscess should be considered when large focal tumour-like lesions are detected on MRI [80–84]. A lesion pattern with symmetric bithalamic involvement may be seen in children with acute necrotizing encephalopathy, deep cerebral venous thrombosis, hypernatremia and extrapontine myelinolysis, as well as in children with ADEM after Japanese B encephalitis vaccination [85–91]. Lesions in the basal ganglia may be consistent with organic aciduria, infantile bilateral striatal necrosis, *M. pneumoniae* infection, voltage-gated potassium channel antibody associated encephalitis and poststreptococcal ADEM with auto-reactive antibasal ganglia antibodies [31,92–94]. The presence of complete ring-enhanced lesions in the cerebral white matter is unusual in DEM, and brain abscess, tuberculomas, neurocysticercosis, toxoplasmosis and histoplasmosis should be excluded [54,95].

S.N. Tenembaum / Clinical Neurology and Neurosurgery 110 (2008) 928-938

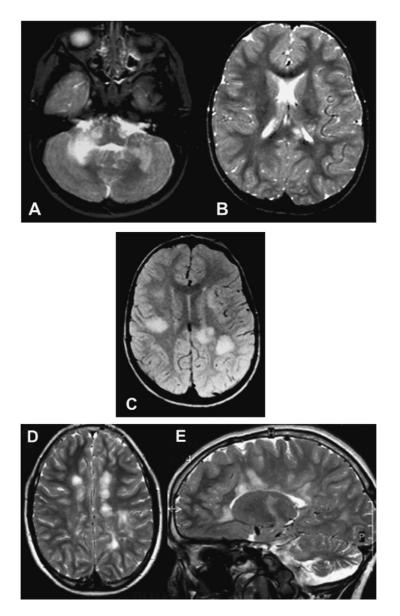

Fig. 2. MRI appearance of multiple sclerosis in a child with ADEM-like onset. A 2-year-old boy developed an acute event with ataxia, right hemiparesis and drowsiness; he was unable to walk in the following 3 days. Axial T2-weighted brain images at presentation (A and B) show bilateral involvement of cerebellar white matter, especially on the right side, with additional areas of high signal in the corpus callosum (splenium) and left internal capsule. The patient fully recovered after corticosteroid treatment. Five months later he had difficulties in swallowing with progressive ataxia. On examination he was alert, with cerebellar ataxia, left hemiparesis and bilateral pyramidal signs. Oligoclonal bands were positive in CSF. A new brain MRI showed bilateral ill-defined lesions in the periventricular and subcortical white matter (C). The boy received methylprednisolone pulse-therapy with good recovery. After a new clinical attack 3 months later the diagnosis of paediatric MS was made and treatment with IFN beta-1a was begun. The last two images (D and E) were obtained 6 years after the first event showing well-defined new lesions, perpendicular to the long axis of the corpus callosum, which positively correlate with the diagnosis of MS.

Recurrent episodes of CNS demyelination should raise the potential diagnosis of MS or systemic diseases with CNS involvement, such as systemic connective tissue diseases (systemic lupus erythematosus, neuro-Behçet disease, ANCA-associated vasculitis and antiphospholipid syndrome) [96]. The association of symptomatic or asymptomatic brain lesions and recurrent events of demyelination involving optic nerves and spinal cord has been described in children with neuromyelitis optica (NMO), as recently reported [97,98].

9. Treatment and prognosis

There is no standard therapy for DEM. Corticosteroid treatment is the most widely reported therapy for DEM, typically at high doses. Although there has been great variety in the specific formulations, routes of administration and dosing, most paediatric groups described a high-dose steroid regime using intravenous methylprednisolone (10–30 mg/(kg day) up to maximum dose of 1 g/day) or dexamethasone (1 mg/(kg day)) for 3–5 days [5,8,9,99–101]

Table 2

Diagnostic categories to consider and exclude in children with DEM
CNS infectious conditions
Viral, bacterial or parasitic meningoencephalitis
Subacute sclerosing panencephalitis
HIV-associated encephalopathy:
Subacute HIV encephalitis
Opportunistic CNS infections
Progressive multifocal leukoencephalopathy
CMV subacute encephalitis
CNS inflammatory-demyelinating disorders
Postinfectious demyelinating cerebellitis
Postinfectious demyelinating brainstem encephalitis
Neuromyelitis optica
Multiple sclerosis
Neurosarcoidosis
Behçet's disease
CNS vascular disorders

Prothrombotic conditions Antiphospholipid antibody syndrome Primary isolated CNS angiitis Systemic vasculitis with CNS involvement (systemic lupus erythematosus) Sickle cell anemia Susac syndrome CADASIL Deep sinovenous thrombosis Carotid dissection

Intracranial mass lesion Gliomatosis cerebri Primary CNS lymphoma Histiocytosis

Toxic, nutritional and metabolic disorders CO poisoning Vitamin B12 deficiency Folate deficiency Mercury poisoning Ibuprofen-induced aseptic meningitis Post-hypoxic-ischemic newborn leukoencephalopathy Central pontine and extrapontine myelinolisis Marchiafava-Bignami disease Radiation induced leukoencephalopathy Mitochondrial encephalopathy with lactic acidosis and stroke like episodes (MELAS) Organic acidurias Inherited leukodystrophies

Miscellaneous

Reversible posterior leukoencephalopathy Recurrent migraine headache Hashimoto's encephalopathy

followed by oral prednisone taper for 4–6 weeks. In many studies, full recovery following treatment with methylprednisolone pulse-therapy was reported in 50–90% of children [5,8–10,43].

The use of intravenous immunoglobulin (IVIG) has been reported in several case studies as well, either alone [102,103] or in combination with corticosteroids [100,104]. The usual total dose of IVIG is 1-2 g/kg, administered over 2-5 days [105–107]. Additionally, the use of plasma exchange in

ADEM has been reported in only a small number of severe cases, usually refractory to corticosteroid or IVIG treatment [43,108–113].

With the current use of high-dose corticosteroids, the longterm functional and cognitive prognosis of DEM in children is favorable. The most frequently reported residual problems are focal motor deficits, from mild clumsiness to severe hemiparesis, visual problems to blindness, symptomatic epilepsy, and behavioral and cognitive disturbances [8,114,115].

Even children thought to have full recovery demonstrated subtle neurocognitive deficits in attention, executive function and behavior when reevaluated more than 3 years after DEM [114], although these deficits were not as severe as those reported for paediatric patients with MS [116]. In one study, behavioral and cognitive problems were reported as more prominent in children younger than 5 years at DEM diagnosis [115].

10. Immunopathogenesis

ADEM is characterized histologically by perivenular infiltrates of T cells and macrophages, associated with "sleeves" of demyelination that surround venules [117,118]. A variety of pathological features have been recently described in biopsy and autopsy samples of children with DEM and AHEM. The autopsy of a 5-year-old boy with severe and fatal ADEM grossly described diffuse brain edema, uncal and tonsillar herniation [6], in addition to perivascular lymphocytic infiltrates, fibrin deposition within vascular lumens and adjacent demyelination. Viral inclusion bodies were not seen in HE sections. In contrast, the brain biopsy performed in a 10year-old girl with severe AHEM, demonstrated perivascular hemorrhagic necrosis with subacute inflammation consisting of macrophages, neurophils and lymphocytes in the subcortical white matter.

Although DEM is typically described as white matter demyelination with relative preservation of axons, axonal damage has been identified in the brain of some patients [119,120].

The precise pathogenesis of DEM is still unclear; however given its histological features, it has been likened to the animal model of experimental autoimmune encephalomyelitis (EAE) and Theiler murine encephalomyelitis. In EAE, animals are immunized with a combination of encephalitogenic myelin proteins or peptides, developing a monophasic syndrome of motor weakness and incontinence, associated with diffuse CNS inflammatory demyelination [121,122]. Viral or bacterial epitopes resembling myelin antigens have the capacity to activate myelin-reactive T cell clones through molecular mimicry [123], and can thereby elicit a CNS-specific autoimmune response. Thus, it has been suggested that preceding infections in DEM may elicit a cross-reactive anti-myelin reaction through a mechanism of molecular mimicry. Another animal model, putatively mimicking postinfectious DEM, is created by direct inoculation of genetically susceptible mice with Theiler murine encephalomyelitis virus (TMEV) (picornavirus), inducing widespread CNS inflammatory demyelination through an immune-mediated reaction primarily involving TMEVspecific CD4 and CD8 T cells [124-127]. The TMEV model highlights the phenomenon of epitope spreading secondary to a destructive CNS viral infection resulting in a secondary autoimmune response and chronic inflammation [128-130]. Although this model superficially bears some resemblance to DEM, the epitope spreading is more likely to be an important phenomenon in chronic inflammatory disorders such as MS. Alternatively, the molecular mimicry hypothesis suggests that structural similarities between the pathogen (viral/vaccine polypeptides) and the host (central or peripheral nerve myelin) are sufficient to induce T cell activation but not sufficient to induce tolerance.

Sequences in myelin basic protein (MBP) have been shown to resemble several viral sequences, and in some cases, cross-reactive T cell responses have been demonstrated. Examples of cross-reactive T cells with MBP antigens include HHV-6 [131], coronavirus [132], influenza virus hemagglutinin [133], and EBV [134]. Proteolipid protein (PLP) shares common sequences with Haemophilus influenza [135] and myelin oligodendrocyte glycoprotein (MOG) mimics Semliki Forest Virus (SFV) peptides [136].

Elevated titers of anti-myelin antibodies in sera from DEM patients have recently been demonstrated as compared to patients with MS or viral encephalitis [137]. A recently published study reported the presence of circulating conformation-dependent autoantibodies to MOG in a subset of children and adults with DEM, but only rarely in adult-onset MS cases [138]. New available data suggest that enhanced T and B cell-myelin responses play a role in the pathogenesis of postinfectious and postvaccinal DEM, including MOG as the prominent target autoantigen. Furthermore, the response of some DEM patients to plasmapheresis or intravenous immunoglobulins reinforces the pathogenic role of these autoantibodies.

11. Conclusions

Due to the lack of an identified biomarker, the diagnostic of DEM is still based on clinical and neuroimaging presenting features. Hence, to conduct appropriate prospective multicenter studies, the use of standardized definitions and a uniform classification system for disseminated and restricted forms of acquired demyelinating disorders in children is mandatory. Prospective studies are much needed in order to identify biologic mechanisms underlying these disorders as well as relevant prognostic indicators of relapse, which may contribute to an early distinction between DEM/MDEM and definite MS in children.

Conflict of interest

None.

References

- Rust RS. Multiple sclerosis, acute disseminated encephalomyelitis, and related conditions. Semin Pediatr Neurol 2000;7:66–90.
- [2] Dale RC. Acute disseminated encephalomyelitis. Semin Pediatr Infect Dis 2003;14:90–5.
- [3] Garg RK. Acute disseminated encephalomyelitis. Postgrad Med J 2003;79:11–7.
- [4] Jones CT. Childhood autoimmune neurologic diseases of the central nervous system. Neurol Clin 2003;21:745–64.
- [5] Dale RC, de Sousa C, Chong WK, Cox TC, Harding B, Neville BG. Acute disseminated encephalomyelitis, multiphasic disseminated encephalomyelitis and multiple sclerosis in children. Brain 2000;123:2407–22.
- [6] Leake JA, Albani S, Kao AS, Senac MO, Billman GF, Nespeca MP, et al. Acute Disseminated encephalomyelitis in childhood: epidemiologic, clinical and laboratory features. Pediatr Infect Dis J 2004;23:756–64.
- [7] Murthy KSN, Faden HS, Cohen ME, Bakshi R. Acute disseminated encephalomyelitis in children. Pediatrics 2002;110(2):21–8.
- [8] Tenembaum S, Chamoles N, Fejerman N. Acute disseminated encephalomyelitis: a long-term follow-up study of 84 pediatric patients. Neurology 2002;59:1224–31.
- [9] Hynson JL, Kornberg AJ, Coleman LT, Shield L, Harvey AS, Kean MJ. Clinical and neuroradiologic features of acute disseminated encephalomyelitis in children. Neurology 2001;56:1308–12.
- [10] Anlar B, Basaran C, Kose G, Guven A, Haspolat S, Yakut A, et al. Acute disseminated encephalomyelitis in children: outcome and prognosis. Neuropediatrics 2003;34:194–9.
- [11] Pohl D, Hennemuth I, von Kries R, Hanefeld F. Paediatric multiple sclerosis and acute disseminated encephalomyelitis in Germany: results of a nationwide survey. Eur J Pediatr 2007;166:405–12.
- [12] Horowitz MB, Comey C, Hirsch W, Marion D, Griffith B, Martinez J. Acute disseminated encephalomyelitis (ADEM) or ADEM-like inflammatory changes in a heart-lung transplant recipient: a case report. Neuroradiology 1995;37:434–7.
- [13] Re A, Giachetti R. Acute disseminated encephalomyelitis (ADEM) after autologous peripheral blood stem cell transplant for non-Hodgkin's lymphoma. Bone Marrow Transplant 1999;24:1351–4.
- [14] Iwanaga T, Ooboshi H, Imamura T, Mizumasa T, Ibayashi S, Hirakata H, et al. A case of acute disseminated encephalomyelitis after renal transplantation. Rinsho Shinkeigaku 2001;41:792–6.
- [15] Au WY, Lie AK, Cheung RT, Cheng PW, Ooi CG, et al. Acute disseminated encephalomyelitis after para-influenza infection post bone marrow transplantation. Leuk Lymphoma 2002;43:455–7.
- [16] Tomonari A, Tojo A, Adachi D, Iseki T, Ooi J, Shirafuji N, et al. Acute disseminated encephalomyelitis (ADEM) after allogeneic bone marrow transplantation for acute myeloid leukemia. Ann Hematol 2003;82:37–40.
- [17] Yoshikawa H, Yamazaki S, Watanabe T, Abe T. Study of influenzaassociated encephalitis/encephalopathy in children during the 1997 to 2001 influenza seasons. J Child Neurol 2001;16:885–90.
- [18] Johnson RT, Griffin DE, Hirsch RL, Wolinsky JS, Roedenbeck S, Lindo de Soriano I, et al. Measles encephalomyelitis—clinical and immunologic studies. N Engl J Med 1984;310:137–41.
- [19] Fenichel GM. Neurological complications of immunization. Ann Neurol 1982;12:119–28.
- [20] Sonmez FM, Odemis E, Ahmetoglu A, Ayvaz A. Brainstem encephalitis and acute disseminated encephalomyelitis following mumps. Pediatr Neurol 2004;30:132–4.

- [21] Fujimoto H, Asaoka K, Imaizumi T, Ayabe M, Shoji H, Kaji M. Epstein-Barr virus infections of the central nervous system. Intern Med 2003;42:33–40.
- [22] Koenig H, Rabinowitz SG, Day E, Miller V. Post-infectious encephalomyelitis after successful treatment of herpes simplex encephalitis with adenine arabinoside: ultrastructural observations. N Engl J Med 1979;300:1089–93.
- [23] De Tiège X, De Laet C, Mazoin N, Christophe C, Mewasingh LD, Wetzburger C, et al. Postinfectious immune-mediated encephalitis after pediatric herpes simplex encephalitis. Brain Dev 2005;27:304–7.
- [24] Tan H, Kilicaslan B, Onbas O, Buyukavci M. Acute disseminated encephalomyelitis following Hepatitis A virus infection. Pediatr Neurol 2004;30:207–9.
- [25] David P, Baleriaux D, Bank WO, Amrom D, De Temmerman D, Babusiaux C, et al. MRI of acute disseminated encephalomyelitis after Coxsackie B infection. J Neuroradiol 1993;20:258–65.
- [26] Wingerchuk DM. Postinfectious encephalomyelitis. Curr Neurol Neurosci Rep 2003;3:256–64.
- [27] Bennetto L, Scolding N. Inflammatory/post-infectious encephalomyelitis. J Neurol Neurosurg Psychiatry 2004;75(Suppl I):22–8.
- [28] Riedel K, Kempf VA, Bechtold A, Klimmer M. Acute disseminated encephalomyelitis (ADEM) due to *Mycoplasma pneumoniae* infection in an adolescent. Infection 2001;29:240–2.
- [29] van Assen S, Bosma F, Staals LM, Kullberg BJ, Melchers WJ, Lammens M, et al. Acute disseminated encephalomyelitis associated with *Borrelia burgdorferi*. J Neurol 2004;251:626–9.
- [30] Hahn JS, Sum JM, Bass D, Crowley RS, Horoupian DS. Acute disseminated encephalomyelitis-like syndrome following group A beta-hemolytic Streptococcal infection. J Child Neurol 1998;13:354–6.
- [31] Dale RC, Church AJ, Cardoso F, Goddard E, Cox TC, Chong WK, et al. Post streptococcal acute disseminated encephalomyelitis with basal ganglia involvement and auto-reactive antibasal ganglia antibodies. Ann Neurol 2001;50:588–95.
- [32] Hemachudha T, Griffin DE, Giffels JJ, Johnson RT, Moser AB, Phanuphak P. Myelin basic protein as an encephalitogen in encephalomyelitis and polyneuritis following rabies vaccination. N Engl J Med 1987;316:369–74.
- [33] Hemachudha T, Griffin DE, Johnson RT, Giffels JJ. Immunologic studies of patients with chronic encephalitis induced by post-exposure Semple rabies vaccine. Neurology 1988;38:42–4.
- [34] Murthy JM. Acute disseminated encephalomyelitis. Neurol India 2002;50:238–43.
- [35] Takahashi H, Pool V, Tsai TF, Chen RT. Adverse events after Japanese encephalitis vaccination: review of post-marketing surveillance data from Japan and the United States. The VAERS Working Group. Vaccine 2000;18:2963–9.
- [36] Tourbah A, Gout O, Liblau R, Lyon-Caen O, Bougniot C, Iba-Zizen MT, et al. Encephalitis after Hepatitis B vaccination: recurrent disseminated encephalitis or MS? Neurology 1999;53:396–401.
- [37] Karaali-Savrun F, Altintas A, Saip S, Siva A. Hepatitis B vaccine related-myelitis? Eur J Neurol 2001;8(6):711–5.
- [38] Sejvar JJ, Labutta RJ, Chapman LE, Grabenstein JD, Iskander J, Lane JM. Neurologic adverse events associated with smallpox vaccination in the United States, 2002–2004. JAMA 2005;294:2744–50.
- [39] Ozawa H, Noma S, Yoshida Y, Sekine H, Hashimoto T. Acute disseminated encephalomyelitis associated with poliomyelitis vaccine. Pediatr Neurol 2000;23:177–9.
- [40] Wingerchuk DM, Lucchinetti CF. Comparative immunopathogenesis of acute disseminated encephalomyelitis, neuromyelitis optica, and multiple sclerosis. Curr Opin Neurol 2007;20:343–50.
- [41] Menge T, Kieseier BC, Nessler S, Hemmer B, Hartung HP, Stüve O. Acute disseminated encephalomyelitis: an acute hit against the brain. Curr Opin Neurol 2007;20:247–54.
- [42] Mikaeloff Y, Suissa S, Vallée L, Lubetzki C, Ponsot G, Confavreux C, et al. First episode of acute CNS inflammatory demyelination in

childhood: prognostic factors for multiple sclerosis and disability. J Pediatr 2004;144(2):246–52.

- [43] Khurana DS, Melvin JJ, Kothare SV, Valencia I, Hardison HH, Yum S, et al. Acute disseminated encephalomyelitis in children: discordant neurologic and neuroimaging abnormalities and response to plasmapheresis. Pediatrics 2005;116:431–6.
- [44] Weng WC, Peng SS, Lee WT, Fan PC, Chien YH, Du JC, et al. Acute disseminated encephalomyelitis in children: one medical center experience. Acta Paediatr Taiwan 2006;47:67–71.
- [45] Singhi PD, Ray M, Singhi S, Khandelwal NK. Acute disseminated encephalomyelitis in North Indian children: clinical profile and follow-up. J Child Neurol 2006;21:851–7.
- [46] Brinar VV. Non-MS recurrent demyelinating diseases. Clin Neurol Neurosurg 2004;106:197–210.
- [47] Baum PA, Barkovich AJ, Koch TK, Berg BO. Deep grey matter involvement in children with acute disseminating encephalomyelitis. AJNR Am J Neuroradiol 1994;15:1275–83.
- [48] Tenembaum S, Chitnis T, Ness J, Hahn JS. For the International Pediatric MS Study Group. Acute disseminated encephalomyelitis. Neurology 2007;68(Suppl 2):S23–36.
- [49] Triulzi F. Neuroradiology of multiple sclerosis in children. Neurol Sci 2004;25:S340–3.
- [50] Kimura S, Unayama T, Mori T. The natural history of acute disseminated leukoencephalitis. A serial magnetic resonance imaging study. Neuropediatrics 1992;23:192–5.
- [51] Kesselring J, Miller DH, Robb SA, Kendall BE, Moseley IF, Kingsley D, et al. Acute disseminated encephalomyelitis and MRI findings and the distinction from multiple sclerosis. Brain 1990;113:291–302.
- [52] Singh S, Alexander M, Korah IP. Acute disseminated encephalomyelitis: MR imaging features. AJR Am J Roentgenol 1999;173: 1101–7.
- [53] Khong PL, Ho HK, Cheng PW, Wong VC, Goh W, Chan FL. Childhood acute disseminated encephalomyelitis: the role of brain and spinal cord MRI. Pediatr Radiol 2002;32:59–66.
- [54] Lim KE, Hsu YY, Hsu WC, Chan CY. Multiple complete ring-shaped enhanced MRI lesions in disseminated encephalomyelitis. Clin Imag 2003;27:281–4.
- [55] Caldemeyer KS, Smith RR, Harris TM, Edwards MK. MRI in acute disseminated encephalomyelitis. Neuroradiology 1994;36:216–20.
- [56] Van Meyden CH, de-Villers JFK, Middlecote BD, Terbalanche J. Gadolinium ring enhancement and mass effect in acute disseminating encephalomyelitis. Neuroradiology 1994;36:221–3.
- [57] Amit R, Shapira Y, Blank A, Aker M. Acute, severe, central and peripheral nervous system combined demyelination. Pediatr Neurol 1986;2:47–50.
- [58] Van Bogaert L, Borremans P, Couvreur J. Réflexions sur trois cas d'encéphalomyelite cérébelleuse. Presse Méd 1932;49:141–4.
- [59] Hung K-L, Liao H-T, Tsai M-L. The spectrum of postinfectious encephalomyelitis. Brain Dev 2001;23:42–5.
- [60] Mikaeloff Y, Caridade G, Husson B, Suissa S, Tardieu M. Acute disseminated encephalomyelitis cohort study: prognostic factors for relapse. Eur J Paediatr Neurol 2007;11:90–5.
- [61] Cohen O, Steiner-Birmanns B, Biran I, Abramsky O, Honigman S, Steiner I. Recurrence of acute disseminated encephalomyelitis at the previously affected brain site. Arch Neurol 2001;58:797–801.
- [62] Shoji H, Kusuhara T, Honda Y, Hino H, Kojima K, Abe T, et al. Relapsing acute disseminated encephalomyelitis associated with chronic Epstein-Barr virus infection: MRI findings. Neuroradiology 1992;34:340–2.
- [63] Khan S, Yaqub BA, Poser ChM, Al Deeb SM, Bohlega S. Multiphasic disseminated encephalomyelitis presenting as alternating hemiplegia. J Neurol Neurosurg Psychiatry 1995;58:467–70.
- [64] Tsai M-L, Hung K-L. Multiphasic disseminated encephalomyelitis mimicking multiple sclerosis. Brain Dev 1996;18:412–4.
- [65] Hahn JS, Siegler DJ, Enzmann D. Intravenous gammaglobulin therapy in recurrent acute disseminated encephalomyelitis. Neurology 1996;46:1173–4.

- [66] Apak RA, Anlar B, Saatci I. A case of relapsing acute disseminated encephalomyelitis with high dose corticosteroid treatment. Brain Dev 1999;21:279–82.
- [67] Revel-Vilk S, Hurvitz H, Klar A, Virozov Y, Korn-Lubetzki I. Recurrent acute disseminated encephalomyelitis associated with acute cytomegalovirus and Epstein-Barr virus infection. J Child Neurol 2000;15:421–4.
- [68] Härtel C, Schilling S, Gottschalk S, Sperner J. Multiphasic disseminated encephalomyelitis associated with streptococcal infection. Eur J Paed Neurol 2002;6:327–9.
- [69] Mariotti P, Batocchi AP, Colosimo C, Lo Monaco M, Caggiula M, Colitto F, et al. Multiphasic demyelinating disease involving central and peripheral nervous system in a child. Neurology 2003;60: 348–9.
- [70] Alper G, Schor NF. Toward the definition of acute disseminated encephalitis of childhood. Curr Opin Pediatr 2004;16:637–40.
- [71] Poser C. The epidemiology of multiple sclerosis: a general overview. Ann Neurol 1994;36(S2):S231–43.
- [72] Divekar D, Bhosale S, Divate P. Recurrent acute disseminated encephalomyelitis. Indian Pediatr 2007;44:138–40.
- [73] Ohtake T, Hirai S. Recurrence of acute disseminated encephalomyelitis after a 12-year symptom-free interval. Intern Med 2004;43:746–9.
- [74] Lassmann H, Wisniewksi H. Chronic relapsing experimental allergic encephalomyelitis. Arch Neurol 1979;36:490–7.
- [75] Krupp LB, Banwell B, Tenembaum S. For the International Paediatric MS Study Group. Consensus definitions proposed for pediatric multiple sclerosis and related disorders. Neurology 2007;68(Suppl 2):S7–12.
- [76] Dale RC, Branson JA. Acute disseminated encephalomyelitis or multiple sclerosis: can the initial presentation help in establishing a correct diagnosis? Arch Dis Child 2005;90:636–9.
- [77] Poser CM, Paty DW, Scheinberg L, McDonald WI, Davis FA, Ebers GC, et al. New diagnostic criteria for multiple sclerosis: guidelines for research protocols. Ann Neurol 1983;13:227–31.
- [78] McDonald WI, Compston A, Edan G, Goodkin D, Hartung HP, Lublin FD, et al. Recommended diagnostic criteria for multiple sclerosis: guidelines from the International Panel on the diagnosis of multiple sclerosis. Ann Neurol 2001;50:121–7.
- [79] Tenembaum SN, Segura MJ. Childhood multiple sclerosis: clinical presentation and disease course. J Neurol 2007;254(Suppl 3):39–40 [Abstract].
- [80] Poser CM, Goutières F, Carpentier MA, Aicardi J. Shilder's myelinoclastic diffuse sclerosis. Pediatrics 1986;77:107–12.
- [81] Kepes JJ. Large focal tumor-like demyelinating lesions of the brain: intermediate entity between MS and acute disseminated encephalomyelitis? A study of 31 patients. Ann Neurol 1993;33:18–27.
- [82] Yapici Z, Eraksoy M. Bilateral demyelinating tumefactive lesions in three children with hemiparesis. J Child Neurol 2002;17:655–60.
- [83] Poser C. Pseudo-tumoral multiple sclerosis. Clin Neurol Neurosurg 2005;107:535.
- [84] McAdam LC, Blaser SI, Banwell BL. Pediatric tumefactive demyelination: case series and review of the literature. Pediatr Neurol 2002;26:18–25.
- [85] Mizuguchi M, Abe J, Mikkaichi K, Noma S, Yoshida K, Yamanaka T, et al. Acute necrotizing encephalopathy of childhood: a new syndrome presenting with multifocal, symmetric brain lesions. J Neurol Neurosurg Psychiatry 1995;58:555–61.
- [86] Mizuguchi M. Acute necrotizing encephalopathy of childhood: a novel form of acute encephalopathy prevalent in Japan and Taiwan. Brain Dev 1997;19:81–92.
- [87] Suwa K, Yamagata T, Momoi MY, Kawakami A, Kikuchi Y, Miyao M, et al. Acute relapsing encephalopathy mimicking acute necrotizing encephalopathy in a 4-year-old boy. Brain Dev 1999;21:554–8.
- [88] Ruggieri M, Polizzi A, Pavone L, Musumeci S. Thalamic syndrome in children with measles infection and selective, reversible thalamic involvement. Pediatrics 1998;101:112–9.

- [89] Hartfield D, Loewy J, Yager J. Transient thalamic changes on MRI in a child with hypernatremia. Pediatr Neurol 1999;20:60–2.
- [90] Ohtaki E, Murakami Y, Komori H, Yamashita Y, Matsuishi T. Acute disseminated encephalomyelitis after Japanese B encephalitis vaccination. Pediatr Neurol 1992;8:137–9.
- [91] Cusmai R, Bertini E, Di Capua M, Ricci S, Vigevano F, Milani L, et al. Bilateral, reversible, selective thalamic involvement demonstrated by brain MR and acute severe neurological dysfunction with favorable outcome. Neuropediatrics 1994;25:44–7.
- [92] Goutières F, Aicardi J. Acute neurological dysfunction associated with destructive lesions of the basal ganglia in children. Ann Neurol 1982;12:328–32.
- [93] Green C, Riley D. Treatment of dystonia in striatal necrosis caused by *Mycoplasma pneumoniae*. Pediatr Neurol 2002;26:318–20.
- [94] Hiraga A, Kuwabara S, Hayakawa S, Ito S, Arimura K, Kanai K, et al. Voltage-gated potassium channel antibody-associated encephalitis with basal ganglia lesions. Neurology 2006;66:1780–1.
- [95] Klein CJ, Dinapoli RP, Temesgen Z, Meyer FB. Central nervous system histoplasmosis mimicking a brain tumor: difficulties in diagnosis and treatment. Mayo Clin Proc 1999;74:803–7.
- [96] Cikes N. Central nervous system involvement in systemic connective tissue diseases. Clin Neurol Neurosurg 2006;108:311–7.
- [97] Pittock SJ, Lennon VA, Krecke K, Lucchinetti CF, Weinshenker BG. Brain abnormalities in Neuromyelitis Optica. Arch Neurol 2006;63:390–6.
- [98] Banwell B, Tenembaum S, Lennon VA, Ursell E, Kennedy J, Bar-Or A, et al. Neuromyelitis Optica-IgG in childhood inflammatory demyelinating CNS disorders. Neurology; 2007; Dec 19: Epub.
- [99] Gupte G, Stonehouse M, Wassmer E, Coad NA, Whitehouse WP. Acute disseminated encephalomyelitis: a review of 18 cases in childhood. J Paediatr Child Health 2003;39:336–42.
- [100] Shahar E, Andraus J, Savitzki D, Pilar G, Zelnik N. Outcome of severe encephalomyelitis in children: effect of high-dose methylprednisolone and immunoglobulins. J Child Neurol 2002;17:810–4.
- [101] Kotlus BS, Slavin ML, Guthrie DS, Kodsi SR. Ophthalmologic manifestations in pediatric patients with acute disseminated encephalomyelitis. J AAPOS 2005;9:179–83.
- [102] Nishikawa M, Ichiyama T, Hayashi T, Ouchi K, Furukawa S. Intravenous immunoglobulin therapy in acute disseminated encephalomyelitis. Pediatr Neurol 1999;21:583–6.
- [103] Kleiman M, Brunquell P. Acute disseminated encephalomyelitis: response to intravenous immunoglobulin. J Child Neurol 1995;10:481–3.
- [104] Straussberg R, Schonfeld T, Weitz R, Karmazyn B, Harel L. Improvement of atypical acute disseminated encephalomyelitis with steroids and intravenous immunoglobulins. Pediatr Neurol 2001;24:139–43.
- [105] Sahlas DJ, Miller SP, Guerin M, Veilleux M, Francis G. Treatment of acute disseminated encephalomyelitis with intravenous immunoglobulin. Neurology 2000;54:1370–2.
- [106] Pradhan S, Gupta RP, Shashank S, Pandey N. Intravenous immunoglobulin therapy in acute disseminated encephalomyelitis. J Neurol Sci 1999;165:56–61.
- [107] Pittock SJ, Keir G, Alexander M, Brennan P, Hardiman O. Rapid clinical and CSF response to intravenous gamma globulin in acute disseminated encephalomyelitis. Eur J Neurol 2001;8:725.
- [108] Keegan M, Pineda AA, McClelland RL, Darby CH, Rodriguez M, Weinshenker BG. Plasma exchange for severe attacks of CNS demyelination: predictors of response. Neurology 2002;58:143–6.
- [109] Stricker RB, Miller RG, Kiprov DD. Role of plasmapheresis in acute disseminated (postinfectious) encephalomyelitis. J Clin Apheresis 1992;7:173–9.
- [110] Ramachandrannair R, Rafeequ M, Girija AS. Plasmapheresis in childhood acute disseminated encephalomyelitis. Indian Pediatr 2005;42:479–82.
- [111] Miyazawa R, Hikima A, Takano Y, Arakawa H, Tomomasa T, Morikawa A. Plasmapheresis in fulminant acute disseminated encephalomyelitis. Brain Dev 2001;23:424–6.

- [112] Balestri P, Grosso S, Acquaviva A, Bernini M. Plasmapheresis in a child affected by acute disseminated encephalomyelitis. Brain Dev 2000;22:123–6.
- [113] Newton R. Plasma exchange in acute post-infectious demyelination. Dev Med Child Neurol 1981;23:538–43.
- [114] Hahn CD, Miles BS, MacGregor DL, Blaser SI, Banwell BL, Hetherington CR. Neurocognitive outcome after acute disseminated encephalomyelitis. Pediatr Neurol 2003;29:117–23.
- [115] Jacobs RK, Anderson VA, Neale JL, Shield LK, Kornberg AJ. Neuropsychological outcome after acute disseminated encephalomyelitis: impact of age at illness onset. Pediatr Neurol 2004;31:191–7.
- [116] Banwell BL, Anderson PE. The cognitive burden of multiple sclerosis in children. Neurology 2005;64:891–4.
- [117] Hart MN, Earle KM. Haemorrhagic and perivenous encephalitis: a clinical-pathological review of 38 cases. J Neurol Neurosurg Psychiatry 1975;38:585–91.
- [118] Prineas J, McDonald WI, Franklin R. Demyelinating diseases. In: Graham D, Lantos P, editors. Greenfield's Neuropathology. 7th ed. London: Arnold; 2002. p. 471–550.
- [119] Ghosh N, DeLuca GC, Esiri MM. Evidence of axonal damage in human acute demyelinating diseases. J Neurol Sci 2004;222:29–34.
- [120] DeLuca GC, Ebers GC, Esiri MM. Axonal loss in multiple sclerosis: a pathological survey of the corticospinal and sensory tracts. Brain 2004;127:1009–18.
- [121] Kuchroo VK, Sobel RA, Yamamura T, Greenfield E, Dorf ME, Lees MB. Induction of experimental allergic encephalomyelitis by myelin proteolipid-protein-specific T cell clones and synthetic peptides. Pathobiology 1991;59:305–12.
- [122] Linington C, Engelhardt B, Kapocs G, Lassman H. Induction of persistently demyelinated lesions in the rat following the repeated adoptive transfer of encephalitogenic T cells and demyelinating antibody. J Neuroimmunol 1992;40:219–24.
- [123] Wucherpfennig KW, Strominger JL. Molecular mimicry in T cellmediated autoimmunity: viral peptides activate human T cell clones specific for myelin basic protein. Cell 1995;80:695–705.
- [124] Lipton HL. Theiler's virus infection in mice: an unusual biphasic disease process leading to demyelination. Infect Immun 1975;11:1147–55.
- [125] Clatch RJ, Lipton HL, Miller SD. Characterization of Theiler's murine encephalomyelitis virus (TMEV)-specific delayed-type hypersensitivity responses in TMEV-induced demyelinating disease: correlation with clinical signs. J Immunol 1986;136:920–7.
- [126] Miller SD, Mc Rae BL, Vanderlugt CL, Nikcevich KM, Pope JG, Pope L, et al. Evolution of the T-cell repertoire during the course

of experimental immune-mediated demyelinating diseases. Immunol Rev 1995;144:225-44.

- [127] Rodriguez M, Pavelko KD, Njenga MK, Logan WC, Wettstein PJ. The balance between persistent virus infection and immune cells determines demyelination. J Immunol 1996;157:5699–709.
- [128] Miller SD, Vanderlugt CL, Begolka WS, Pao W, Yauch RL, Neville KL, et al. Persistent infection with Theiler's virus leads to CNS autoimmunity via epitope spreading. Nat Med 1997;3:1133–6.
- [129] Katz-Levy Y, Neville KL, Girvin AM, Vanderlugt CL, Pope JG, Tan LJ, et al. Endogenous presentation of self myelin epitopes by CNS-resident APCs in Theiler's virus-infected mice. J Clin Invest 1999;104:599–610.
- [130] McMahon EJ, Bailey SL, Castenada CV, Waldner H, Miller SD. Epitope spreading initiates in the CNS in two mouse models of multiple sclerosis. Nat Med 2005;11:335–9.
- [131] Tejada-Simon MV, Zang YC, Hong J, Rivera VM, Zhang JZ. Crossreactivity with myelin basic protein and human herpesvirus-6 in multiple sclerosis. Ann Neurol 2003;53:189–97.
- [132] Talbot PJ, Paquette JS, Ciurli C, Antel JP, Ouellet F. Myelin basic protein and human coronavirus 229E cross-reactive T cells in multiple sclerosis. Ann Neurol 1996;39:233–40.
- [133] Markovic-Plese S, Hemmer B, Zhao Y, Simon R, Pinilla C, Martin R. High level of cross-reactivity in influenza virus hemagglutinin-specific CD4+ T-cell response: implications for the initiation of autoimmune response in multiple sclerosis. J Neuroimmunol 2005;169:31–8.
- [134] Lang HL, Jacobsen H, Ikemizu S, Andersson C, Harlos K, Madsen L, et al. A functional and structural basis for TCR cross-reactivity in multiple sclerosis. Nat Immunol 2002;3:940–3.
- [135] Olson JK, Croxford JL, Miller SD. Virus-induced autoimmunity: potential role of viruses in initiation, perpetuation, and progression of T-cell-mediated autoimmune disease. Viral Immunol 2001;14:227–50.
- [136] Mokhtarian F, Zhang Z, Shi Y, Gonzales E, Sobel RA. Molecular mimicry between a viral peptide and a myelin oligodendrocyte glycoprotein peptide induces autoimmune demyelinating disease in mice. J Neuroimmunol 1999;95:43–54.
- [137] O'Connor KC, Robinson WH, De-Jager PL, Fukaura H, Chitnis T, Wong SJ, et al. High-throughput analysis of autoantibodies recognizing myelin antigens in acute disseminated encephalomyelitis. Neurology 2005;64(Suppl 1):A417 [Abstract].
- [138] O'Connor K, McLaughlin KA, De Jager P, Chitnis T, Bettelli E, Xu C, et al. Self-antigen tetramers discriminate between myelin autoantibodies to native or denatured protein. Nat Med 2007;13:211–7.