## **Case Report**

http://dx.doi.org/10.3348/kjr.2013.14.1.91 pISSN 1229-6929 · eISSN 2005-8330 Korean J Radiol 2013;14(1):91-93



# Aberrant Ovarian Artery Arising from the Common Iliac Artery: Case Report

Won Kyung Kim, MD<sup>1</sup>, Seung Boo Yang, MD<sup>2</sup>, Dong Erk Goo, MD<sup>3</sup>, Yong Jae Kim, MD<sup>3</sup>, Yun-Woo Chang, MD<sup>3</sup>, Jae Myeong Lee, MD<sup>2</sup>

<sup>1</sup>Department of Radiology, Soonchunhyang University Bucheon Hospital, Soonchunhyang University College of Medicine, Bucheon 420-767, Korea; <sup>2</sup>Department of Radiology, Soonchunhyang University Gumi Hospital, Soonchunhyang University College of Medicine, Gumi 730-904, Korea; <sup>3</sup>Department of Radiology, Soonchunhyang University Seoul Hospital, Soonchunhyang University College of Medicine, Seoul 140-743, Korea

A 46-year-old Vietnamese woman received embolization therapy in order to control postpartum hemorrhage. Angiography revealed an aberrant ovarian artery arising from the right common iliac artery. Superselective catheterization and subsequent embolization of the aberrant ovarian artery and bilateral uterine arteries were performed. Precise knowledge of the anatomic variations of the ovarian artery is important for successful embolization.

**Index terms:** Aberrant ovarian artery; Angiography; Uterine artery angiography; Interventional procedure; Postpartum hemorrhage

### **INTRODUCTION**

Uterine artery embolization (UAE) is a safe and effective procedure for the control of postpartum hemorrhage (1). Detailed knowledge of uterine vascularization and ovarian artery supply to the uterus is necessary for the management of postpartum hemorrhage. The ovarian arteries usually arise from the anterior circumference of the abdominal aorta at the level of the renal arteries (2). Anatomic variations of the ovarian arteries are relatively common (2), and awareness regarding these variants is essential for

Received October 30, 2011; accepted after revision February 1, 2012.

Corresponding author: Seung Boo Yang, MD, Department of Radiology, Soonchunhyang University Gumi Hospital, Soonchunhyang University College of Medicine, 250 Gongdandong, Gumi 730-904, Korea.

- Tel: (8254) 468-9391 Fax: (8254) 464-9300
- E-mail: ysbysb@sch.ac.kr

This is an Open Access article distributed under the terms of the Creative Commons Attribution Non-Commercial License (http://creativecommons.org/licenses/by-nc/3.0) which permits unrestricted non-commercial use, distribution, and reproduction in any medium, provided the original work is properly cited.

successful UAE. Few studies have reported the abnormal origin or course of ovarian arteries (2, 3). Here, we present a very rare case of an aberrant ovarian artery arising from the common iliac artery.

#### CASE REPORT

A 46-year-old pregnant woman at 31 weeks gestation was referred to the gynecology department of our hospital for premature membrane rupture with uterine atony and placenta accreta. She had no significant past medical history, except a previous caesarean section. After an emergency caesarean section, the patient presented severe postpartum hemorrhage secondary to uterine atony and was referred to our department (interventional radiology).

Embolization was performed using the single femoral artery approach with insertion of a 5-Fr introducer sheath (Terumo, Tokyo, Japan). At the beginning of the procedure, flush aortography (Fig. 1A) with a 5-Fr pigtail catheter (Cook, Bloomington, IN) positioned at the level of the celiac trunk showed a single aberrant artery arising from the right common iliac artery. Selective angiography of



the aberrant artery using a 5-Fr Yashiro catheter (Terumo, Tokyo, Japan) revealed that it had a sinuous course and was tortuous (Fig. 1B). This artery showed the typical ovarian blush and abundant collateral perfusion to the markedly enlarged uterine fundus (Fig. 1C).

Both ovarian arteries could not be observed on pelvic aortography, and anastomosis with the uterine artery was not clearly defined. The diameter of the aberrant artery was larger than the diameters of both uterine arteries. Selective angiography of both the internal iliac arteries and both uterine arteries showed markedly increased uterus vascularity. The aberrant ovarian artery (Fig. 1D) and both uterine arteries (Fig. 1E, F) were embolized with 1 x 1 mm gelfoam pledgets (Johnson & Johnson, Skipton, UK) by using a 2.7-Fr microcatheter (Progreat®, Terumo,

Tokyo, Japan). Vaginal bleeding ceased after this successful embolization procedure.

Three days after embolization, the patient underwent a contrast-enhanced abdominal-pelvic computed tomography (CT) scan, and no associated unusual findings such as anomalies of the kidney or renal arteries were noted.

The patient's condition rapidly stabilized after the embolization procedure, and she was discharged in a good condition.

#### DISCUSSION

Anatomic variations in the origin of ovarian arteries are relatively common (2), and awareness regarding these variants is essential to ensure successful UAE. Few cases

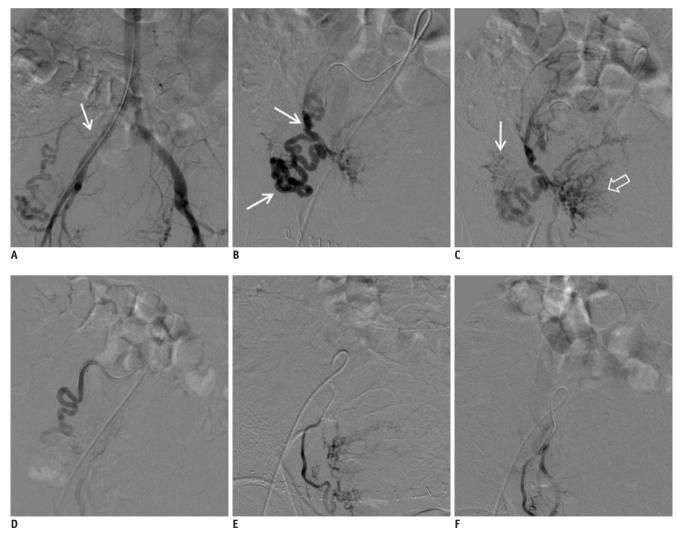

Fig. 1. Images of 46-year-old female patient with postpartum hemorrhage.

Flush aortography (A) showing aberrant ovarian artery arising from right common iliac artery (arrow). Selective angiography (B) showing that artery has sinuous course and is tortuous (arrows). This artery shows typical ovarian blush (arrow) and abundant collateral perfusion to markedly enlarged uterine fundus (open arrow) (C). Embolization of aberrant ovarian artery demonstrating occlusion of uterine branches of artery (D). Selective angiography of right uterine artery (E) and post-embolization state of this artery (F).



of an aberrant ovarian artery originating from the inferior mesenteric artery or renal artery have been reported (2, 3). In the present report, we described an aberrant artery originating from the common iliac artery.

We suggested that this aberrant artery was an ovarian artery because of its characteristic sinuous course and tortuous shape. This artery supplied the right adnexa and a large portion of the enlarged uterine fundus. Its diameter was larger than the diameters of both uterine arteries. We believe that the enlargement of the aberrant ovarian artery was a response to pregnancy.

One of the reasons underlying embolization failure is non-embolized aberrant branches continuing to perfuse the uterus (4-6). If vaginal bleeding persists after UAE, aberrant arteries or collateral blood supply must be checked for and these arteries should also be embolized.

In conclusion, we described a very rare case of an aberrant ovarian artery arising from the common iliac artery supplying a large portion of the uterus. Currently, ovarian artery embolization is frequently performed, ever since the advent of UAE for treating postpartum hemorrhage. Therefore, precise knowledge of the anatomic variations of the ovarian artery is important for embolization to be successful.

#### REFERENCES

- Gonsalves M, Belli A. The role of interventional radiology in obstetric hemorrhage. *Cardiovasc Intervent Radiol* 2010:33:887-895
- Smoger DL, Kancherla V, Shlansky-Goldberg RD. Uterine fundal blood supply from an aberrant left ovarian artery originating from the inferior mesenteric artery: implications for uterine artery embolization. J Vasc Interv Radiol 2010;21:941-944
- Bensalah J, Dumousset E, Niro J, Cassagnes L, Ravel A, Gallot D, et al. Aberrant ovarian and uterine feeding from the renal artery at the end of gestation: two cases. J Vasc Interv Radiol 2010;21:1911-1912
- Ambekar A, Vogelzang RL. Aberrant uterine artery as a cause of uterine artery embolization treatment failure. Int J Gynaecol Obstet 2001;74:59-60
- Horton AW, Patel U, Belli AM. An unusual arterial supply to the uterus. A case report and review of anatomy-implications for uterine artery embolization. Clin Radiol 2010;65:1038-1042
- Wi JY, Kim HC, Chung JW, Jun JK, Jae HJ, Park JH.
  Importance of angiographic visualization of round ligament
  arteries in women evaluated for intractable vaginal bleeding
  after uterine artery embolization. *J Vasc Interv Radiol* 2009;20:1031-1035