

## CASE REPORT

# *Mycobacterium iranicum* pulmonary disease in an elderly patient with extensive usual interstitial pneumonia: Case report

Salil Kalra | Israel Rubinstein 

Section of Pulmonary, Critical Care, and Sleep Medicine, Medical Service, Jesse Brown VA Medical Center and Division of Pulmonary, Critical Care, Sleep, and Allergy Medicine, Department of Medicine, University of Illinois College of Medicine at Chicago, Chicago, Illinois, USA

**Correspondence**

Israel Rubinstein, Division of Pulmonary, Critical care, Sleep and Allergy Medicine (M/C 719), Department of Medicine, University of Illinois at Chicago, 840 South Wood Street, Chicago, IL 60612, USA.  
Email: [irubinst@uic.edu](mailto:irubinst@uic.edu)

**Abstract**

We report the first case of *Mycobacterium iranicum* pulmonary disease in an elderly patient with extensive usual interstitial pneumonia and traction bronchiectasis. He was treated with oral doxycycline, ciprofloxacin, and sulfamethoxazole/trimethoprim daily for 9 months. This was associated with eradication of the microorganism in the sputum and steady weight gain.

**KEYWORDS**

bronchiectasis, drug susceptibility, macrolide resistance, nontuberculous mycobacteria, rapid grower, sputum culture

## 1 | INTRODUCTION

*Mycobacterium iranicum* is an emerging rapidly growing (less than 7 days), acid-fast, Gram-positive, non-motile, scotochromogenic nontuberculous mycobacterium species first isolated in Isfahan, Iran, from bronchoalveolar lavage fluid of a 60-year-old woman with chronic pulmonary disease.<sup>1</sup> It is an environmental bacterium that apparently evolved into a human pathogen as a result of horizontal gene transfer.<sup>1</sup>

However, only sporadic human infections at various sites, including lung, have been reported worldwide thus far.<sup>1-6</sup> This notion is important because clinical features and anti-infective treatment of *Mycobacterium iranicum* pulmonary disease have not been reported thus far.<sup>6</sup> Accordingly, we report the first case of *Mycobacterium iranicum* pulmonary disease in an elderly patient with extensive usual interstitial pneumonia (UIP) and traction

bronchiectasis. He responded favorably to combination oral therapy consisting of doxycycline, ciprofloxacin, and sulfamethoxazole/trimethoprim that was administered daily for 9 months.

## 2 | CASE HISTORY

A 79-year-old African American male resident of Chicago, Illinois, USA, with a 12-year history of extensive UIP and traction bronchiectasis visualized on computed tomography (CT) imaging of the chest (Figure 1) and treated with nintedanib 100mg twice daily was recently hospitalized for *Streptococcus pneumoniae* pneumonia. He reported no travel history or exposures to animals, insects, and water. The patient quit smoking cigarettes ~7years prior hospitalization. Pre-admission pulmonary function tests revealed forced vital capacity 2.49 L (80% predicted), forced

This is an open access article under the terms of the [Creative Commons Attribution-NonCommercial](https://creativecommons.org/licenses/by-nc/4.0/) License, which permits use, distribution and reproduction in any medium, provided the original work is properly cited and is not used for commercial purposes.

Published 2022. This article is a U.S. Government work and is in the public domain in the USA. *Clinical Case Reports* published by John Wiley & Sons Ltd.



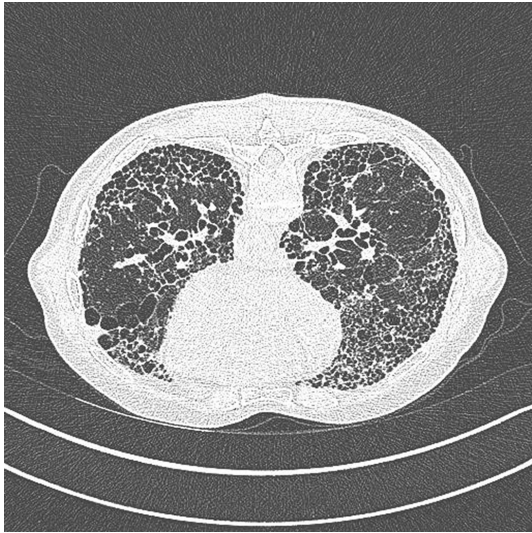

**FIGURE 1** Computed tomography imaging of the chest displaying extensive usual interstitial fibrosis and traction bronchiectasis.

expiratory volume in 1 s 2.22 L (95% predicted), total lung capacity 4.40 L (63% predicted), and single-breath diffusion capacity for carbon monoxide 5.27 ml/min/mmHg (22% predicted). In the hospital, he was treated with intravenous ceftriaxone and azithromycin and his clinical condition improved and he was discharged. Given persistent symptoms of gastroesophageal reflux during hospitalization, *Helicobacter pylori* gastritis was diagnosed, and treatment with oral clarithromycin, amoxicillin, and omeprazole for 14 days was initiated.

During follow-up clinic visit in June 2019, the patient reported persistent exertional dyspnea, productive cough, and appreciable weight loss from body mass index (BMI) of 22 to 13 kg/m<sup>2</sup>. Extensive diagnostic work-up, including CT of the chest and various blood chemistry and hematology tests, to determine possible cause(s) of his appreciable weight loss was unyielding except for two consecutive sputum cultures that grew *Mycobacterium iranicum*. The organism was identified using the MALDI Biotyper<sup>®</sup> system (Bruker Daltonics GmbH & Co. KG). A possible environmental source(s) of the infection was not identified. Using broth dilution antimicrobial susceptibility testing, the isolate was found to be sensitive to doxycycline, ciprofloxacin, moxifloxacin, cefoxitin, imipenem, linezolid, and amikacin with intermediate sensitivity to clarithromycin. Given the constellation of clinical, chest imaging, bacteriologic and susceptibility testing, and previous reports in the literature, the patient was treated with a combination of oral doxycycline, 100 mg twice daily, ciprofloxacin, 500 mg twice daily, and sulfamethoxazole/trimethoprim, 800/160 mg twice daily, for a planned duration of 6 months.<sup>1-3,6</sup> However, sputum cultures at that time still grew *Mycobacterium iranicum*. Accordingly,

combination anti-infective therapy was extended for three additional months and resulted in eradication of the microorganism in sputum cultures and treatment discontinuation. Eight months thereafter, steady weight gain from 13 to 19 kg/m<sup>2</sup> BMI was noted supporting the pathogenic role of *Mycobacterium iranicum*. Repeat sputum cultures showed no microorganism growth. No changes were noted on CT of the chest that time.

### 3 | DISCUSSION

In 2013, *Mycobacterium iranicum* was categorized as new species and human pathogen in previously healthy individuals and in immunocompromised patients.<sup>1,2</sup> However, in most cases with positive cultures of *Mycobacterium iranicum*, no anti-infective therapy was initiated because these cases were deemed clinically insignificant. Nonetheless, combination therapy with aminoglycosides, fluoroquinolones, and tetracyclines for three (standard treatment used in Iran for infections caused by rapidly growing mycobacteria) to 6 months has been used successfully in few reported cases of *Mycobacterium iranicum* infections.<sup>1-3,5,6</sup> However, optimal anti-infective drug combinations and doses, and treatment duration along with the extent of macrolide resistance have not been established thus far for *Mycobacterium iranicum* pulmonary disease.<sup>6</sup>

To the best of our knowledge, this is the first reported case of *Mycobacterium iranicum* pulmonary disease in a patient with extensive UIP and traction bronchiectasis. The patient was treated with oral doxycycline, ciprofloxacin, and sulfamethoxazole/trimethoprim daily for 9 months. This was associated with eradication of the microorganism in the sputum and a steady weight gain. Whether intermediate sensitivity of this isolate to clarithromycin was related, in part, to earlier azithromycin and clarithromycin-based treatment of pneumonia and *Helicobacter pylori*, respectively, is uncertain.

*Mycobacterium iranicum* was identified using the MALDI Biotyper<sup>®</sup> system. This widely used, efficient, and accurate matrix-assisted laser desorption/ionization-time of flight (MALDI-TOF) mass spectrometry technique has identified within minutes the microorganism in expectorated sputum samples obtained from of the patient. Further confirmation of *Mycobacterium iranicum* infection by sequencing the 16S rRNA gene and 65-kilodalton heat shock protein gene 65 was not performed.<sup>1,2</sup>

Our case along with those reported in the literature suggest that *Mycobacterium iranicum* could represent an emerging environmental health threat for patients with underlying chronic pulmonary diseases, such as UIP and traction bronchiectasis.<sup>1-6</sup> Accordingly, we suggest that pilot clinical trials should be conducted to devise treatment

recommendations for patients with *Mycobacterium iranicum* pulmonary disease, and to determine the spectrum of macrolide resistance of this microorganism. The latter could have important implications for clinical management and ultimate outcome of these patients.

### AUTHOR CONTRIBUTIONS

Salil Kalra conceived the case report, abstracted clinical data from the medical record, performed literature search, and wrote the manuscript. Israel Rubinstein conceived the case report, reviewed the clinical data, and reviewed the manuscript.

### ACKNOWLEDGMENTS

The views expressed in this article are those of the authors and do not necessarily reflect the position or policy of the Department of Veterans Affairs or the United States government. This material is the result of work supported with resources and the use of facilities at the Jesse Brown VA Medical Center, Chicago, Illinois, USA. No external funds were provided. 'Supported, in part by University of Illinois at Chicago Research Open Access Article (ROAAP) Fund'.

### CONFLICTS OF INTEREST

The authors declare no conflicts of interest.

### DATA AVAILABILITY STATEMENT

The data that support the findings of this study are available on request from the corresponding author. The data are not publicly available due to privacy or ethical restrictions.

### CONSENT

Written informed consent was obtained from the patient to publish this report in accordance with the journal's patient consent policy.

### ORCID

Israel Rubinstein  <https://orcid.org/0000-0002-3628-0601>

### REFERENCES

1. Shojaei H, Daley C, Gitti Z, et al. *Mycobacterium iranicum* sp. nov., a rapidly growing scotochromogenic species isolated from clinical specimens on three different continents. *Int J Syst Evol Microbiol.* 2013;63:1383-1389.
2. Balakrishnan N, Tortoli E, Engel SL, Breitschwerdt EB. Isolation of a novel strain of *Mycobacterium iranicum* from a woman in the United States. *J Clin Microbiol.* 2013;51:705-707.
3. Tan EM, Tande AJ, Osmon DR, Wilson JW. *Mycobacterium iranicum* septic arthritis and tenosynovitis. *J Clin Tuberc Other Mycobact Dis.* 2017;8:16-18.
4. Zhang Q, Shao DF, Wang MH, et al. Hemoptysis and high-density shadow of both lungs combined with elevated serum G-lipopolysaccharide misdiagnosed as bronchiectasis with gram-negative bacterium infection ultimately confirmed as *mycobacterium iranicum* infection by CT-guided percutaneous lung biopsy and next generation sequencing (NGS): a case report and literature review. *Clin Lab.* 2019;65. doi:10.7754/Clin.Lab.2019.190320
5. Inagaki K, Mizutani M, Nagahara Y, et al. Successful treatment of peritoneal dialysis-related peritonitis due to *Mycobacterium iranicum*. *Intern Med.* 2016;55:1929-1931.
6. Pennington KM, Vu A, Challener D, et al. Approach to the diagnosis and treatment of non-tuberculous mycobacterial disease. *J Clin Tuberc Other Mycobact Dis.* 2021;24:100244. doi:10.1016/j.jctube.2021.100244

**How to cite this article:** Kalra S, Rubinstein I. *Mycobacterium iranicum* pulmonary disease in an elderly patient with extensive usual interstitial pneumonia: Case report. *Clin Case Rep.* 2022;10:e06329. doi: [10.1002/ccr3.6329](https://doi.org/10.1002/ccr3.6329)