HOSTED BY

ELSEVIER

Contents lists available at ScienceDirect

International Journal of Veterinary Science and Medicine

journal homepage: www.elsevier.com/locate/ijvsm www.vet.cu.edu.eg



Full Length Article

Enhanced electroscalpel incisional wound healing potential of honey in Wistar rats



David O. Eyarefe a,*, David I. Kuforiji a, Theophilus A. Jarikre b, Benjamin O. Emikpe b

ARTICLE INFO

Article history: Received 14 August 2017 Revised 16 October 2017 Accepted 21 October 2017 Available online 13 November 2017

Keywords: Electrocautery Epithelialization Incisional methods Silver sulphadiazide Wound management Wound contraction

ABSTRACT

Electrosurgery reduces surgical bleeding, and delays wound healing. This study evaluates incisional wound healing potential of honey in wounds created with electroscalpel and cold scalpel. The study used twelve (12) adult male albino rats (130 \pm 20 g), randomly grouped into Electro-cautery (n = 6) and Cold scalpel (n = 6). Each rat had three full thickness (6 mm diameter) skin wounds (a, b and c) created on its dorsum with either Electroscalpel (ES) or Cold blade scalpel (CS), and treated topically with Silver sulphadiazine (SSD, wound a), untreated (control, wound b) and Bee honey (H, wound c). The wounds were evaluated for gross (exudation, edema, hyperemia, contraction), histologic (granulation, angiogenesis, fibroplasia, epithelialization) and immunologic healing indices using standard techniques. Data were analyzed with Chi-square, Two-way Analysis of Variance (ANOVA) and Duncan Multiple Range tests (DMRT) at α = 0.05. Wound hyperemia and edge edema were prominent in the ES group from day 4 to 6 (P = .000). Percentage wound contraction was higher in the CS than ES group from days 5 to 7 (P = .000). .006) and in the CS treated with honey than ES treated with honey from days 7 to 14 (P = .000). Granulation tissue reduced in ES group treated with SSD than in honey and control wounds. Fibroelastic tissue increased in SSD and honey treated wounds of ES group, and higher in honey treated wounds of CS group (P < .05). Fibroplasia was sustained in honey and SSD treated wounds than control. Honey can be applied to electroscalpel surgical wound to facilitate rapid healing during surgical management of tumours having vascular network.

© 2017 Faculty of Veterinary Medicine, Cairo University. Production and hosting by Elsevier B.V. This is an open access article under the CC BY-NC-ND license (http://creativecommons.org/licenses/by-nc-nd/4.0/).

1. Introduction

Surgery is an active skill and equipment based specialty that uses, incisions, excision, manipulation, or other invasive procedures, with the aid of local, regional, or general anaesthesia for patient management [1]. The Cold blade scalpel (CBS) is one of the most commonly used instruments for surgical incisions and excisions [2]. Its' use is however limited in tumor excision due to tumor tissues hyper-vascularity that make them prone to excessive bleeding and makes surgical hemostasis tedious, with concomitant obscurity of surgical field and risk of hypovolaemia [2]. This has made surgeons to prefer the use of electrosurgical devices, alongside with CBS. Conventional electrosurgery device is cutting instrument that uses continuous-waveform radiofrequency energy delivered by means of an electrode to "incise" tissue by thermal

Peer review under responsibility of Faculty of Veterinary Medicine, Cairo University.

E-mail address: od.eyarefe@uimail.edu.ng (D.O. Eyarefe).

ablation, which also produces simultaneous hemostasis [3–6]. Electrosurgical cutting tools date back to the 1920s, and are currently used globally [3,7,8]. Although electrosurgical tools hemostatic capabilities aid reduction of surgical bleeding, the device is associated with delayed wound healing due to heat associated tissue damage which results in prolonged debridement process [8–10]. Despite this apparent disadvantage, their use remains valuable, especially in poor resource settings, necessitating a search for wound healing agents, which could facilitate healing of electro-scalpel wounds.

A wound is a disruption of tissues' normal anatomic structure and functions with or without tissue loss [11]. Wound healing is a biologic process following injury geared at restoration of lost tissues and tissue integrity [12–14]. It is characterized by a dynamics of simultaneous, interwoven phases that involve a complex arrays of chemical mediators and the immune cells, that ultimately result in repair processes characterized by angiogenesis, fibroplasia and remodeling [11]. Wound healing is influenced by host factors [12], wound characteristics [15], and applied healing agents [13–17]. Wound healing effects of various substances including

^a Department of Veterinary Surgery and Radiology, University of Ibadan, Nigeria

^b Departmentt of Veterinary Pathology, University of Ibadan, Nigeria

^{*} Corresponding author.

potash-table salt [13], *Moringa oliefera* [14], aqueous pineapple juice [18], honey [14,15], to mention a few; have been investigated on animal model wounds created with cold scalpel. Honey, however, has been reported to have a potential healing effect on chemical burn wounds [17]. We hereby hypothesize that honey may positively influence rapid healing of electro-scalpel wound.

Honey is an ancient remedy for the treatment of wounds, particularly where conventional modern therapeutic agents have failed. Honey outstanding potentials in accelerating varying wound types have been described in both clinical and experimental studies [19–21]. Its healing properties and mechanism of action have also been elucidated in our previous studies [17,22]. Despite, however, the robust information on honey wound healing potentials; there is a dearth of information on honey application to enhance healing of electro-scalpel created wounds. This study therefore evaluated honey potentials in healing of electro-scalpel wounds of adult Wister albino rat.

2. Materials and methods

2.1. Ethical approval

Approval of the Institutional Animal Use and Care Committee was sought before commencement of the study and all applicable guidelines (international, national, and/or institutional) were followed.

2.2. Honey

Natural, unprocessed, un-boiled multi-flora honey obtained from a bee hive farm in Ibadan, Nigeria was studied.

2.3. Experimental animals and research design

Twelve (12) adult male albino rats weighing $130 \pm 20\,\mathrm{g}$ were used for the study. The rats were sourced from a local breeding unit, housed at the Experimental Animal Housing Unit of the Faculty of Veterinary Medicine, University of Ibadan, in well aerated cages and exposed to a 12 h light/dark cycle, $21 \pm 0.5\,^{\circ}\mathrm{C}$ temperature and 23-30% relative humidity. The rats were provided with rat diet and clean water *ad libitum*. The rats were randomized into two groups; Electroscalpel (ES) group, (n = 6) and Cold scalpel (CS) group, (n = 6).

2.4. Anesthesia and wound site preparation

Each rat was anaesthetized with an intramuscular injection of 5% Ketamine HCl (Rottex medica, Germany) (35.0 mg/kg) after injection of 2% Xylazine HCl (VMD, Belgium) (5.0 mg/kg) via the quadriceps group of muscles as earlier described [23]. Following anesthesia, the skin of dorsum (thoraco-lumber region) of each rat was prepared for aseptic surgery by shaving and sterilization with chlorhexidine and alcohol.

Each rat in the ES group had 3 full thickness incisional skin wounds (6 mm diameter) created on the dorsum (thoracolumber region) with an electroscalpel device (Surtron, Italy), set at 30 watts as previously described [24]. Also, each rat in the CS group, had 3 full thickness incisional skin wounds (6 mm diameter) created on the dorsum (thoraco-lumber region) with a size 15 scalpel blade fixed on a size 3 Bird Parker blade holder.

2.5. Treatment application

The three wounds on each rat were identified cranio-caudally as: Silver sulphadiazide (SSD) treatment, control (C) (untreated),

and honey (H) treatment. The treatment preparations were topically applied to the wounds once daily for 14 days.

2.6. Evaluation of gross wound healing indices

Wounds were daily evaluated for healing indices as previously described [21]. Wound edge edema and hyperemia were graded as severe, mild or absent. Granulation tissue was graded as high, low or absent. The wound size (mm) was determined with a digital venial caliper (Globetronics & Co. ltd, Germany), and the percentage wound contraction was calculated as:

Initial wound size – Specific day wound size × 100
Initial wound size

2.7. Evaluation of histologic wound healing indices

Following euthanasia with Ketamine HCl (70 mg/kg) and Xylazine HCl (15 mg/kg) at days 5, 7 and 14 after surgery as described previously [17]. Wound tissues consisting of the entire wound region excised in-depth with liberal margins of the surrounding skin including underlying connective tissues above the external fascia of the dorsal muscles, were obtained from the animals per group, at days 5, 7 and 14, and stored in (10%) formalin solution. The tissues were processed and stained with Haematoxylin and Eosin [25]. Granulation tissue, vascularization, fibro elastic tissue and epithelialization response were evaluated with a semi-quantitative four-point scale scoring system [26], by two histopathologists who worked independently.

Sections were equally stained with Giemsa for quantification of inflammatory cells and fibroblast responses during the healing episodes. Photomicrographs of lesions were taken appropriately from each slide with the aid of a computer enabled digital camera device (MU900, Amscope, England) attached to a microscope (CX21, Olympus, China). The cells were quantified on the open source Fiji software (Image J, Japan).

2.8. Data analysis

The data generated were presented in frequencies, percentages, 'Mean ± standard deviation' and analyzed with Chi square, two way analysis of variance (ANOVA) and Duncan Multiple Range Test (DMRT) at 5% confident limit.

3. Results

3.1. Wound exudation

Wounds of rats in the ES and CS groups were wet between days 1 and 4. The level of wound wetness was more in rats in the ES group (P = .029) from day 5 to 9 with the degree of wetness low in the honey treated wound (SSD > control > H), but less in rats in the CS group between day 2 and 4 with lower degree of wetness observed in honey treated wounds compared to Silver sulphadiazide and untreated wounds (SSD > control > H) (Table 1).

3.2. Wound edge edema

Wound edge edema was severe in all the ES and SC induced wounds from day 1 to 2. It was severe in the ES group between day 4 and 6 (P = .000) (honey < silver<control), but mild in the CS group from day 2 to 4 (P < .05).

Table 1Evaluation of wound exudation, edge edema and hyperemia in electro-scalpel and cold scalpel induced wounds in rats.

Day	Electroscalpel								Cold Scalpel									
	SILVER SULPHADIAZINE Control				1	Honey				SILVER SULPHADIAZINE			Control			Honey		
	WE	WEE	WH	WE	WEE	WH	WE	WEE	WH	WE	WEE	WH	WE	WEE	WH	WE	WEE	WH
1	0	6(100%)	6(100%)	0	6(100%)	6(100%)	0	6(100%)	6(100%)	6(100%)	6(100%)	6(100%)	6(100%)	6(100%)	6(100%)	6(100%)	6(100%)	6(100%)
2	0	6(100%)	6(100%)	0	6(100%)	6(100%)	0	6(100%)	6(100%)	3(50%)	5(83%)	5(66%)	4(66%)	4(66%)	6(100%)	3(50%)	4(66%)	6(100%)
3	0	5(83%)	6(100%)	0	5(83%)	6(100%)	0	2(33%)	6(100%)	3(50%)	3(50%)	5(83%)	4(66%)	3(50%)	5(83%)	3(50%)	3(50%)	4(66%)
4	0	3(50%	3(50%)	0	5(83%)	3(50%)	0	2(33%)	3(50%)	2(33%)	2(33%)	2(33%)	2(33%)	3(50%)	2(33%)	2(33%)	2(33%)	1(16%)
5	0	3(16%)	1(16%)	1(16%)	4(66%)	1(16%)	0	2(33%)	1(16%)	0	0	0	0	0	1(16%)	0	0	0
6	1(16)%	3(50%)	0	0	4(66%)	0	0	2(33%)	0	0	0	0	0	0	0	0	0	0
7	1(16)%	0	0	0	0	0	0	0	0	0	0	0	1(16%)	0	0	0	0	0
8	1(16)%	0	0	1(16%)	0	0	0	0	0	0	0	0	0	0	0	0	0	0
9	1(16)%	0	0	0	0	0	0	0	0	0	0	0	0	0	0	0	0	0
10>	0	0	0	0	0	0	0	0	0	0	0	0	0	0	0	0	0	0

WE - wound exudation; WEE - wound edge edema; WH - wound hyperemia.

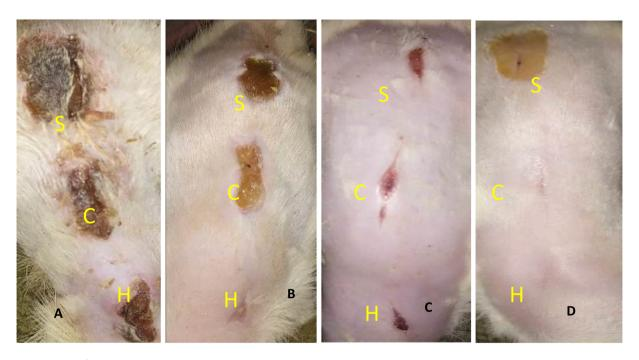

Fig. 1. Gross examination of wounds: A – wounds created with electroscalpel at day 5 showing exudation and thick granulation tissue. B – Wounds created with cold scalpel at days 5 showing healing progress and contraction of wound surface. C – Wounds created with electroscalpel at day 14 showing wound surface contraction. D – Wounds created with cold scalpel at days 14 showing complete contraction. (S = Silver sulphadiazine, C = control, H = honey).

3.3. Wound surface hyperemia

The wound surface was hyperemic in all the wounds on day 1 to 2, but severe on day 4 and 5 in the ES group with more redness observed in SSD treated wounds (SSD \geq honey \geq control). The hyperemia reduced from day 3 to 5 in the CS group (honey > SSD \geq control).

3.4. Wound contraction

Percentage wound contraction was gradual between ES and CS wounds from day 1 to 14 (Fig. 1A–D) but better improvement was observed in CS wounds (Fig. 1D). The Percentage wound contraction was increased in the CS than ES wounds at days 5 to 7 (P = .006) and days 7 to 14 (P = .000) (Table 2).

3.5. Granulation tissue

Wound granulation tissues on day 7 was high in the untreated wounds as compared to SSD and honey treatment in the ES rats (SSD < honey \geq control) (Fig. 2A–C). It was less in SSD (Fig. 3A)

and honey treated wounds than control (Fig. 3B and C) of the CS induced wounds (P < .05), thus indicating the remarkable progress of healing (Table 3).

3.6. Epithelialization

Honey treated wounds of ES and SC showed a significantly higher (P < .05) level of epithelialization on day 5, 7 (honey > SSD > control). All wounds showed complete epithelialization on day 14 (Fig. 4A–C).

3.7. Vascularization

Blood vessels regressed faster in the wounds treated with SSD and honey than control in the ES group with the level of vascularization significantly higher (P < .05) in control wounds on days 7 and 14. Blood vessels also regressed faster on days 5 and 7 in the wounds treated with honey than in control and SSD with the trend being honey < control < SSD. Blood vessels had regressed in all the wounds by day 14 (Fig. 5A–C).

Table 2Mean daily percentage wound contraction in electroscalpel and cold scalpel induced wounds in rats.

Day	Electro-scalpel			Cold Scalpel				
	SSD	Control	Honey	SSD	Control	Honey		
1.	6.75 ± 0.86 ^a	4.99 ± 2.64 ^a	7.26 ± 1.48 ^a	16.87 ± 7.39 ^a	7.60 ± 3.21 ^a	9.76 ± 3.95 ^a		
2.	10.21 ± 4.31 ^a	7.91 ± 2.24 ^a	9.01 ± 4.72^{a}	31.56 ± 4.51 ^b	19.82 ± 12.35 ^b	16.27 ± 4.69^{a}		
3.	11.26 ± 3.89 ^a	11.40 ± 6.10^{a}	11.32 ± 4.84 ^a	7.6 ± 12.788^{c}	27.87 ± 11.59 ^b	20.53 ± 5.80^{b}		
4.	16.12 ± 9.19^{a}	12.90 ± 3.62^{a}	13.49 ± 5.52 ^a	47.30 ± 16.05 ^d	32.74 ± 6.99^{b}	33.18 ± 6.17 ^b		
5.	21.82 ± 11.35 ^b	18.91 ± 10.53 ^a	19.31 ± 6.39 ^b	66.98 ± 3.32 ^d	47.44 ± 11.29 ^c	38.10 ± 3.98^{b}		
6.	24.60 ± 17.53 ^b	21.48 ± 16.45 ^b	21.55 ± 7.89 ^b	78.22 ± 14.58 ^d	51.57 ± 20.22 ^c	47.55 ± 11.09°		
7.	19.19 ± 8.46 ^b	16.58 ± 4.95^{a}	19.09 ± 1.14 ^b	88.81 ± 9.67 ^d	$60.69 \pm 23.90^{\circ}$	$47.55 \pm 11.09^{\circ}$		
8.	20.76 ± 7.31 ^b	19.28 ± 2.96 ^b	20.74 ± 4.02 ^b	97.22 ± 5.56 ^d	64.56 ± 18.52 ^c	$59.46 \pm 16.42^{\circ}$		
9.	24.10 ± 5.41 ^b	20.75 ± 5.84 ^b	22.31 ± 4.19 ^b	97.22 ± 5.56 ^d	68.31 ± 16.53 ^c	69.55 ± 17.73 ^c		
10.	25.67 ± 8.29 ^b	23.70 ± 4.72 ^b	26.28 ± 2.77 ^b	99.3 ± 8.30 ^d	$69.70 \pm 24.92^{\circ}$	$75.48 \pm 15.82^{\circ}$		
11.	26.79 ± 2.52 ^b	23.61 ± 1.96 ^b	31.77 ± 11.65 ^b	101 ± 12.0 ^d	80.43 ± 27.68 ^d	87.94 ± 17.06 ^d		
12.	33.48 ± 3.15 ^b	26.74 ± 6.39^{b}	39.71 ± 14.56 ^c	98 ± 12.0 ^d	80.00 ± 18.1 ^d	90 ± 14.14 ^d		
13.	40.02 ± 3.57^{c}	29.86 ± 10.80 ^b	39.71 ± 14.56 ^c	110 ± 7.70 ^d	83.34 ± 23.57 ^d	96.67 ± 4.72 ^d		
14.	43.75 ± 8.84 ^c	29.86 ± 10.80^{b}	44.71 ± 21.63°	100 ± 9.00^{d}	103 ± 12.00 ^d	100 ± 8.00^{d}		

Values with different superscript are significant across rows and columns at α = 0.05. SSS = Silver sulphadiazine.

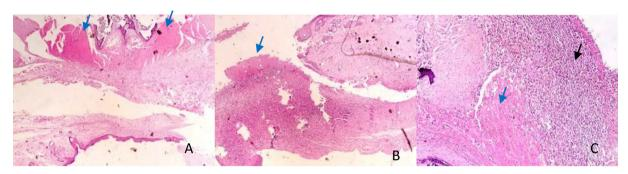

Fig. 2. Photomicrographs of electroscalpel wounds at day 7: A – (SSD) showing moderate granulation tissue (blue arrow). B – (Control) showing granulation tissue (blue arrow). C (Honey) showing presence of marked cellular infiltrates (black arrow) and granulation tissue (blue arrow). HE ×400.

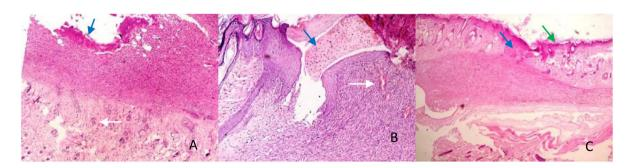

Fig. 3. Photomicrographs of coldscalpel wound at day 7: A – (SSD) showing severe granulation (blue arrow), and moderate angiogenesis (white arrow). B (Control) showing moderate granulation (blue arrow), and moderate angiogenesis (white arrow). C (Honey) showing epithelialization (green arrow), moderate granulation (blue arrow), mild angiogenesis (thin arrow) and moderate fibrosis. HE ×400.

3.8. Fibroelastic tissue

No fibroelastic tissue was seen in ES and CS induced wounds groups on day 5, but significantly higher P < .05) in wounds treated with SSD and honey in ES and CS groups on day 7 and 14 (honey > SSD > control).

3.9. Inflammatory cells and fibroblast response

Inflammatory cells were high in the Honey and SSD treated wounds as compared to the control of the ES group at day 5 (Table 3). Fibroplasia was more and sustained in the Honey and

SSD treated groups than in the control at days 7 and 14. Inflammatory cellular infiltrate (macrophages, neutrophils and lymphocytes) was markedly high in the Honey treated group as compared to the SSD and control of CS group on day 5.

4. Discussion

The result of this study shows honey efficacy in enhancing healing in electroscalpel induced wound of wister rats. Silver sulphadiazine was used as a positive control, for its burn wound healing effects in previous studies [27,28]. The wound healing indices

Table 3Wound histologic indices and inflammatory cell counts of electroscalpel and cold scalpel induced wounds in rats at day 5, 7 and 14.

Parameters	Electroscalpel			Cold scalpel				
	SSD	CONTROL	HONEY	SSD	CONTROL	HONEY		
Day 5								
Granulation tissue	3.00 ± 0.10^{a}	3.00 ± 0.20^{a}	3.00 ± 0.13^{a}	3.00 ± 0.20^{a}	3.00 ± 0.30^{a}	2.00 ± 0.10^{a}		
Vascularization	2.00 ± 0.06^{a}	2.00 ± 0.10^{a}	2.00 ± 0.11^{a}	2.00 ± 0.06^{a}	2.00 ± 0.10^{a}	1.00 ± 0.07^{a}		
Fibro-elastic tissue	0.00 ± 0.00^{a}	0.00 ± 0.00^{a}	0.00 ± 0.00^{a}	0.00 ± 0.00^{a}	0.00 ± 0.00^{a}	0.00 ± 0.00^{a}		
Epithelialization	0.00 ± 0.00^{a}	0.00 ± 0.00^{a}	1.00 ± 0.01^{a}	0.00 ± 0.00^{a}	0.00 ± 0.00^{a}	2.00 ± 0.10^{a}		
Macrophages	20 ± 8.49^{a}	43.0 ± 11.31 ^b	27.50 ± 2.12^{a}	7.5 ± 3.54^{a}	15.0 ± 21.21^{a}	29.5 ± 4.95 ^b		
Neutrophils	16.5 ± 0.71^{a}	28.5 ± 0.71 ^b	20.50 ± 3.54^{a}	2.5 ± 3.54^{a}	8.5 ± 12.02 ^a	19.0 ± 24.0^{a}		
Lymphocytes	15.0 ± 1.41^{a}	21.0 ± 16.97^{a}	32.00 ± 4.24^{b}	10.5 ± 2.12^{a}	20.0 ± 28.3^{a}	31.0 ± 7.1^{a}		
Mast cells	3.0 ± 4.24^{a}	0.0 ± 0.00^{b}	$6.00 \pm 5.66^{\circ}$	$10.5 \pm 6.4^{\circ}$	0.00 ± 0.00^{b}	0.0 ± 0.00^{b}		
Fibroblast	200 ± 28.5^{a}	78.0 ± 14.14^{b}	200 ± 15.80^{a}	10.0 ± 4.2^{c}	66.0 ± 77.8^{b}	200.0 ± 25.0		
Day 7								
Granulation tissue	1.00 ± 0.03^{a}	3.00 ± 0.30^{b}	3.00 ± 0.20^{b}	3.00 ± 0.10^{b}	2.00 ± 0.10^{a}	1.00 ± 0.04^{a}		
Vascularization	1.00 ± 0.10^{a}	2.00 ± 0.10^{a}	1.00 ± 0.10^{a}	2.00 ± 0.08^{a}	1.00 ± 0.03^{a}	1.00 ± 0.08^{a}		
Fibro-elastic tissue	2.00 ± 0.10^{a}	0.00 ± 0.00^{b}	0.00 ± 0.00^{b}	0.00 ± 0.00^{b}	0.00 ± 0.00^{b}	1.00 ± 0.03^{a}		
Epithelialization	1.00 ± 0.05^{a}	0.00 ± 0.00^{a}	3.00 ± 0.20^{b}	1.00 ± 0.06^{a}	2.00 ± 0.10^{b}	2.00 ± 0.20^{b}		
Macrophages	9.50 ± 4.94^{a}	18.0 ± 4.24^{b}	14.50 ± 14.85^{a}	27.5 ± 7.8 ^b	23.3 ± 9.89^{b}	16.5 ± 9.19 ^a		
Neutrophils	7.50 ± 7.77^{a}	7.0 ± 5.65^{a}	2.50 ± 3.53^{a}	11.5 ± 7.78 ^a	9.5 ± 3.54^{a}	6.5 ± 9.19^{a}		
Lymphocytes	20.0 ± 25.5^{a}	15.0 ± 2.82^{a}	11.00 ± 11.31^{a}	19.5 ± 0.71 ^a	21.0 ± 11.3^{a}	23.5 ± 23.3 ^b		
Mast cells	7.00 ± 4.24^{a}	0.0 ± 0.00^{b}	0.00 ± 0.00^{b}	0.00 ± 0.00^{b}	0.00 ± 0.00^{b}	0.00 ± 0.00^{b}		
Fibroblast	30.5 ± 20.5^{a}	37.0 ± 19.8^{a}	116.5 ± 118.1 ^b	146.5 ± 76^{b}	156.0 ± 0.0^{b}	62.2 ± 21.0^{b}		
Day 14								
Granulation tissue	0.00 ± 0.00^{a}	2.00 ± 0.20^{b}	1.00 ± 0.01^{a}	0.00 ± 0.00^{a}	0.00 ± 0.00^{a}	0.00 ± 0.00^{a}		
Vascularization	1.00 ± 0.10^{a}	2.00 ± 0.08^{b}	1.00 ± 0.10^{a}	0.00 ± 0.00^{a}	0.00 ± 0.00^{a}	0.00 ± 0.00^{a}		
Fibro-elastic tissue	2.00 ± 0.20^{a}	0.00 ± 0.00^{b}	2.00 ± 0.10^{a}	2.00 ± 0.10^{a}	2.00 ± 0.10^{a}	3.00 ± 0.20^{a}		
Epithelialization	2.00 ± 0.10^{a}	1.00 ± 0.05^{b}	3.00 ± 0.20^{a}	3.00 ± 0.10^{a}	3.00 ± 0.20^{a}	3.00 ± 0.10^{a}		
Macrophages	21.0 ± 18.4^{a}	18.0 ± 2.83^{a}	18.00 ± 2.83^{a}	36.5 ± 14.9 ^b	24.5 ± 4.95^{a}	13.0 ± 11.3 ^a		
Neutrophils	10.0 ± 14.1^{a}	27.0 ± 24.04^{b}	2.00 ± 2.83^{a}	8.0 ± 5.7^{a}	10.5 ± 2.12 ^a	3.5 ± 4.95^{a}		
Lymphocytes	29.0 ± 12.7^{a}	21.0 ± 1.31^{a}	37.50 ± 21.9^{b}	35.5 ± 6.4^{b}	26.0 ± 4.24^{a}	16.5 ± 2.1 ^a		
Mast cells	3.50 ± 5.0^{a}	0.0 ± 0.00^{a}	0.00 ± 0.00^{a}	5.5 ± 7.8^{a}	2.5 ± 3.54^{a}	0.5 ± 0.71^{a}		
Fibroblast	113.5 ± 60 ^a	114.5 ± 108.2^{a}	147.50 ± 74.3^{a}	200.0 ± 0.0^{b}	129.5 ± 99.7a	94. ± 11.3 ^a		

Values with different superscript are significant across rows at α = 0.05. SSS = Silver sulphadiazine

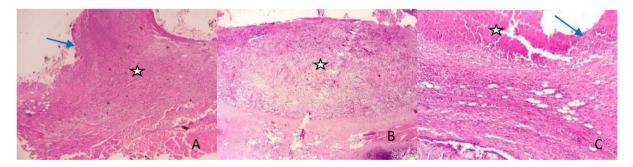

Fig. 4. Photomicrographs of electroscalpel wounds at day 14: A (SSD) showing granulation (asterick), moderate contraction and epithelialization (blue arrow). B (Control) showing abundant granulation tissue (asterick) with loose connective tissue and no contraction. C (Honey) showing wound contraction (white arrow), moderate granulation (asterick), angiogenesis and epithelialization (blue arrow). HE ×400.

adopted for this study are conventional assessment parameters in wound healing studies [22,26,29].

The rate of inflammatory cellular infiltrate (neutrophils, macrophages and lymphocytes) was markedly high in the honey and SSD treatments of the electroscalpel group, than control at day 5 (P < .05). Honey immunostimulatory potentials must have influenced the observed immune cellular infiltration to tissues for autolytic debridement and growth of cell for wound repairs [30]. This honey immune-stimulatory activity has been attributed to substances present in honey, such as: major royal jelly proteins-1, arabinogalactan and some phytochemicals [30,31]. The reduction in edema and surface exudation especially in honey treated group from day 3 was as a result of honey's physical and anti-inflammatory properties which reduces edema and the amount

of wound exudation by down-regulating the inflammatory process [30]. Wound edge edema and hyperemia are local signs of acute inflammation from day 0 to 3 of injury in clean wounds, and could be signs of wound infection and evidence of debridement challenges when these signs progress beyond day 3 of injury [22]. Honey also drives edema by mobilizing fluid from the surrounding tissue [32–34]. The reduction in edema and surface hyperemia seen in wounds treated with SSD is in line with the use of Silver sulphadiazine as a drug of choice in treating burn wounds due to its wide spectrum of bactericidal activity against both gram-positive and gram-negative organisms [28]. This observation coupled with the exudations observed between days 5 and 9 may provide a rationale for the prolonged wound surface hyperemia seen in the electroscalpel group beyond day 3. The marked

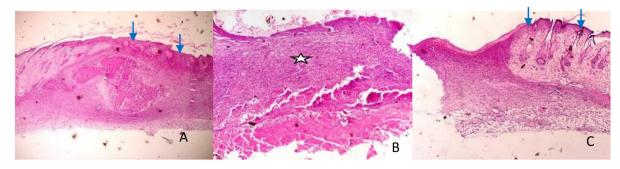

Fig. 5. Photomicrographs of coldscalpel wound at day 14: A (SSD) showing complete epithelialization (blue arrow) and wound contraction. B (Control) showing granulation tissues (asterick), and moderate angiogenesis. C (Honey) showing complete epithelialization (blue arrow) and loose connective tissue. HE ×400.

reduction in wound hyperemia observed in honey treated wounds was due to honey associated mechanisms in inflammation reduction by inhibition of nitric acid production by macrophages [35], inhibition of complement factors [20], decrease of thermal injury induced oxidative stress due to apalbumina-1 [36], an anti-inflammatory factor.

Wound contraction was faster in cold blade scalpel than in the electroscalpel group due to thermal injury, compromised tissue blood circulation, and decreased immune potentials of the thermal damaged tissues [37], resulting in prolongation of debridement and repair phases [38]. Wounds treated with honey, however, showed improved contraction and faster epithelialization in both the CBS and ES groups than Sulphadiazine and control. Honey's accelerated wound healing properties have been well reported and its effects linked with its antibacterial and immunostimulatory effects on fibroblasts, epithelial cells growth, and development of new capillaries in damaged tissues [28,39–42].

The observed faster blood vessel regression on days 7 and 14, in SSD and honey treated wounds compared with control shows honey's ability to facilitates wound healing process and conversion of fleshy and well vascular collagen type 11 granulation tissues to the less vascular collagen type 1 [24,43]. This reflected in the expanse of fibroelastic tissue observed in honey and SSD treated wounds on day 14 across the ES and CBS groups. Fibroblasts play an important role in producing the collagen necessary to restore the tensile strength of wounded skin [44]. Tumor vessels are more permeable than normal vessels; their immature nature means they are poorly invested with smooth muscle cells and may have a discontinuous endothelial cell lining with an abnormal basement membrane [45,46]. Increased vessel permeability may result in aberrant osmotic forces, accumulation of vascular contents and elevated interstitial fluid pressure leading to excessive bleeding.

5. Conclusions

Honey enhances the healing process in electroscalpel induced wound. This prospect can facilitate a rapid healing especially in surgical management of tumours with marked vascular network.

Funding statement

This research did not receive any specific grant from funding agencies in the public, commercial, or not-for-profit sectors.

Competing interests

All the authors declare that they have no conflict of interest.

References

- [1] Eyarefe OD, Dei D. Retrospective study of prevalence and pattern of surgical conditions presented at the Ashanti regional veterinary clinic, Kumasi, Ghana. Glob Vet 2014;13:408–13.
- [2] Loh SA, Carlson GA, Chang El, Huang E, Palanker D, Gurtner GC. Comparative healing of surgical incisions created by the PEAK plasmablade, conventional electrosurgery, and a scalpel. Plast Reconstr Surg 2009;124:1850–9.
- [3] Hainer BL. Fundamentals of electrosurgery. J Am Board Fam Pract 1991:4:419–26.
- [4] Barry L, Hainer MD, Richard B, Usatine MD. Electrosurgery for the Skin. Am Fam Physician 2002;66:1259–66.
- [5] Brown DB. Concepts, considerations, and concerns on the cutting edge of radiofrequency ablation. J Vasc Interv Radiol 2005;16:597–613.
- [6] Massarweh NN, Cosgriff N, Slakey DP. Electrosurgery: history, principles, and current and future uses. J Am Coll Surg 2006;202:520–30.
- [7] Pollinger HS, Mostafa G, Harold KL, Austin CE, Kercher KW, Matthews BD. Comparison of wound-healing characteristics with feedback circuit electrosurgical generators in a porcine model. Am Surg 2003;69:1054–60.
- [8] Vore SJ, Wooden WA, Bradfield JF, Aycock ED, Vore PL, Lalikos JF, et al. Comparative healing of surgical incisions created by a standard "bovie", the Utah Medical Epitome Electrode, and a Bard-Parker cold scalpel blade in a porcine model: a pilot study. Ann Plast Surg 2002;49:635–45.
- [9] Arashiro DS, Rapley JW, Cobb CM, Killoy WJ. Histologic evaluation of porcine skin incisions produced by CO₂ laser, electrosurgery, and scalpel. Int J Periodontics Restorative Dent 1996;16:479–91.
- [10] Hambley R, Hebda PA, Abell E, Cohen BA, Jegasothy BV. Wound healing of skin incisions produced by ultrasonically vibrating knife, scalpel, electrosurgery, and carbon dioxide laser. J Dermatol Surg Oncol 1988;14:1213–7.
- [11] Cooper RA, Molan PC, Krishnamoorthy L, Harding KG. Manuka honey used to heal a recalcitrant surgical wound. Euro J Clin Microbiol Infect Dis 2001;20 (10):758-9.
- [12] Fossum TW, Cheryl SH, Johnson AL, Schulz KS, Seim HB, Willard MD. Surgical infection and antibiotic selection. In: Fossum TW, editor. Textbook of small animal surgery. St Louis Missouri Elsevier Science, Morsby Inc.; 2007. p. 79–89.
- [13] Oguwike FN, Nwozor CM, Onwurah CN, Orjiewulu N, Olisah MC. Comparative study on wound healing using potash-table salt mixture and honey on albino rats. Afrimedic | 2013:4:29–32.
- [14] Eyarefe OD, Idowu A, Afolabi JM. Healing potentials of oral moringa oleifera leaves extract and tetracycline on methicillin resistant staphylococcus aureus infected wounds of wistar rats. Niger | Physiol Sci 2015;30:73–8.
- [15] Alizadeh AM, Sohanaki H, Khaniki M, Mohaghgheghi MA, Ghmami G, Mosavi M. The effect of *Teucrium Polium* honey on the wound healing and tensile strength in rat. Iran J Basic Med Sci 2011;14:499–505.
- [16] Nikpour M, Shirvani MA, Azadbakht M, Zanjani R, Mousavi E. The effect of honey gel on abdominal wound healing in cesarean section: a triple blind randomized clinical trial. Oman Med | 2014;29:255–9.
- [17] Eyarefe OD, Oguntoye CO. Honey, an unexplored topical wound dressing agent in Nigerian veterinary practice. Sok J Vet Sci 2016;14:8–17.
 [18] Eyarefe OD, Fabiyi BO. Wound healing potentials of aqeous pineapple extract –
- [18] Eyarefe OD, Fabiyi BO. Wound healing potentials of aqeous pineapple extract a preliminary study. Global J Pharm 2016;10:23–30.
- [19] Subrahmanyam M. A prospective randomised clinical and histological study of superficial burn wound healing with honey and silver sulfadiazine. Burns 1998;24:157–61.
- [20] Van den Berg AJ, Van den Worm E, Van Ufford HC, Halkes SB, Hoekstra MJ, Beukelman CJ. An in vitro examination of the antioxidant and anti-inflammatory properties of buckwheat honey. J Wound Care 2008;17:172–8.
- [21] Gupta SS, Singh O, Bhagel PS, Moses S, Shukla S, Mathur RK. Honey dressing versus silver sulfadiazene dressing for wound healing in burn patients: a retrospective study. J Cutan Aesthet Surg 2011;4:183–7.
- [22] Eyarefe OD, Ologunagba FM, Emikpe BO. Wound healing potentials of natural honey in diabetic and non diabetic wister rats. Afr J Biomed Res 2014;17:15–21.

- [23] Eyarefe OD, Amid SA. Small bowel wall response to enterotomy closure with polypropylene and polyglactin 910 using simple interrupted suture pattern in rats. Int | Anim Vet Adv 2010;2:72–5.
- [24] Cervantes-Sanchez CR, Cu-Zetina C, Serrano-Rico E, Rojero-Vallejo J, Lazoz-Ochoa M, Gutierrez-Vega R. Incisió n cuté nea: Bisturf vs electrocauterio. Estudio experimental en ratas. Revista Medica del 2002;65:1–14.
- [25] Winsor L. Tissue processing. In: Woods A, Ellis R, editors. Laboratory histopathology. New York: Churchill Livingstone; 1994. 4.2-1-39.
- [26] Akriti G, Pramod K. Assessment of the histological state of the healing wound. Plastic Aesth Res 2015;5:239–42.
- [27] Muangman P, Muangman S, Opasanon S, Keorochana K, Chutiasakul C. Benefit of hydrocolloid silver sulphadiazine in the outpatient management of partial thickness burns. J Med Assoc Thai 2009;92:1300–5.
- [28] Miller AC, Rashid RM, Falzon L, Elamin M, Zehtabchi S. Silver sulfadiazine for the treatment of partial-thickness burns and venous stasis ulcers. J Am Acad Dermatol 2012;66:159–65.
- [29] Rosique RG, Rosique MJ, Farina JA. Curbing inflammation in skin wound healing: a review. Int J Inflam 2015;25:73–8.
- [30] Molan P, Rhodes T. Honey: a biologic wound dressing. Wounds 2015;27:141–51.
- [31] Majtan J. Honey: an immunostimulator in wound healing. Wound Rep Regen 2012;22:187–92.
- [32] Tonks A, Cooper RA, Price AJ, Molan PC, Jones KP. Stimulation of TNF-alpha release in monocytes by honey. Cytokine 2001;14:240–2.
- [33] Molan PC. Re-introducing honey in the management of wounds and ulcers theory and practice. Ostomy Wound Manage 2002;48:28–40.
- [34] Tonks AJ, Cooper RA, Jones KP, Blair S, Parton J, Tonks A. Honey stimulates inflammatory cytokine production from monocytes. Cytokine 2003;21:242–7.
- [35] Kassim M, Achoui M, Mustafa MR, Mohd MA, Yusoff KM. Ellagic acid, phenolic acids and flavonoids in Malaysian honey extracts demonstrates in vitro antiinflammatory activity. Nutr Res 2010;30:650–9.

- [36] Ahmad A, Khan RA, Mesaik MA. Anti inflammatory effect of natural hon ey on bovine thrmobin-induced oxidative burst in phagocytes. Phytother Res 2009:23:801-8
- [37] Sinha UK, Gallagher L. Effects of steel scalpel, ultrasonic scalpel, CO₂ laser, and monopolar and bipolar electrosurgery on wound healing in guinea pig oral mucosa. Laryngoscope 2003;113:228–36.
- [38] Church D, Elsayed S, Reid O, Winston B, Lindsay R. Burn wound infections. Clin Microbiol Rev 2006;19:403–34.
- [39] Bang L, Buntting C, Molan P. The effect of dilution on the rate of hydrogen peroxide production in honey and its imlications for wound healing. J Altern Complement Med 2003;9:267–73.
- [40] Molan PC. A brief review of honey as a clinical dressing. Primary Intention 1998;6:148–58.
- [41] Molan PC. Potential of honey in the treatment of wounds and burns. Am J Clin Dermatol 2001;1:13–9.
- [42] George NM, Cutting KF. Antibacterial hony (Medihoney): Invitro activity against clinical isolates of MRSA, VRE and other multirestant gram-negative organisms including Pseudomonas aeruginosa. Wounds 2007;19:231–6.
- [43] Abuharfeil N, Al-Oran R, Abo-Shehada M. The effect of bee honey on proliferative activity of human B- and T-lymphocytes and the activity of phagocytes. Food Agri Immunol 1999;11:169-77.
- [44] Jorgensen PH, Andreassen TT. Influence of biosynthetic human growth hormone on biomechanical properties of rat skin incisional wounds. Acta Chir Scand 1988;154:623–6.
- [45] Gee MS, Procopio WN, Makonnen S, Feldman MD, Yeilding NM, Lee WMF. Tumor vessel development and maturation impose limits on the effectiveness of anti-vascular therapy. Am J Pathol 2003;162:183–93.
- [46] Siemann DW. The unique characteristics of tumor vasculature and preclinical evidence for its selective disruption by tumor-vascular disrupting agents. Cancer Treat Rev 2011;37:63–74.