

Review



A Systematic Review of Carotenoids in the Management of Diabetic Retinopathy

Drake W. Lem ^{1,†}, Dennis L. Gierhart ² and Pinakin Gunvant Davey ^{1,*,†}

- ¹ College of Optometry, Western University of Health Sciences, 309 E Second St, Pomona, CA 91766, USA; drake.lem@westernu.edu
- ² ZeaVision, LLC, Chesterfield, MO 63005, USA; dgierhart@zeavision.com
- * Correspondence: contact@pinakin-gunvant.com; Tel.: +1-909-469-8473
- + These authors contributed equally to this work.

Abstract: Diabetic retinopathy, which was primarily regarded as a microvascular disease, is the leading cause of irreversible blindness worldwide. With obesity at epidemic proportions, diabetesrelated ocular problems are exponentially increasing in the developed world. Oxidative stress due to hyperglycemic states and its associated inflammation is one of the pathological mechanisms which leads to depletion of endogenous antioxidants in retina in a diabetic patient. This contributes to a cascade of events that finally leads to retinal neurodegeneration and irreversible vision loss. The xanthophylls lutein and zeaxanthin are known to promote retinal health, improve visual function in retinal diseases such as age-related macular degeneration that has oxidative damage central in its etiopathogenesis. Thus, it can be hypothesized that dietary supplements with xanthophylls that are potent antioxidants may regenerate the compromised antioxidant capacity as a consequence of the diabetic state, therefore ultimately promoting retinal health and visual improvement. We performed a comprehensive literature review of the National Library of Medicine and Web of Science databases, resulting in 341 publications meeting search criteria, of which, 18 were found eligible for inclusion in this review. Lutein and zeaxanthin demonstrated significant protection against capillary cell degeneration and hyperglycemia-induced changes in retinal vasculature. Observational studies indicate that depletion of xanthophyll carotenoids in the macula may represent a novel feature of DR, specifically in patients with type 2 or poorly managed type 1 diabetes. Meanwhile, early interventional trials with dietary carotenoid supplementation show promise in improving their levels in serum and macular pigments concomitant with benefits in visual performance. These findings provide a strong molecular basis and a line of evidence that suggests carotenoid vitamin therapy may offer enhanced neuroprotective effects with therapeutic potential to function as an adjunct nutraceutical strategy for management of diabetic retinopathy.

Keywords: diabetic retinopathy; macular xanthophylls; carotenoids; macular pigment; macular pigment optical density; MPOD; lutein; zeaxanthin; *meso-zeaxanthin*; diabetes; diabetic retinopathy; retinal neurodegeneration; neuroprotection

1. Introduction

Although half a billion individuals are estimated to be living with this condition globally, diabetes remains severely underdiagnosed, with one in every two individuals living with the disease unaware [1–3]. It is further projected that the prevalence of diabetes is likely to increase to 700 million by the year 2045 [2–4]. The systemic disease of endocrine origin leads to progressive damage throughout the body with all end-organs suffering damage [5–10]. Chronic hyperglycemia causes irreversible damage to all parts of the eye. Both the anterior segment structures, cornea, conjunctiva, and lens as well as the posterior segment become damaged [6,11,12]. In the posterior segment, particularly the retina in an individual shows pathognomonic damage, leading to diabetic retinopathy (DR) [6,7,11,12].



Citation: Lem, D.W.; Gierhart, D.L.; Davey, P.G. A Systematic Review of Carotenoids in the Management of Diabetic Retinopathy. *Nutrients* **2021**, *13*, 2441. https://doi.org/10.3390/ nu13072441

Academic Editors: Paolo Magni, Andrea Baragetti and Andrea Poli

Received: 30 May 2021 Accepted: 12 July 2021 Published: 16 July 2021

Publisher's Note: MDPI stays neutral with regard to jurisdictional claims in published maps and institutional affiliations.



Copyright: © 2021 by the authors. Licensee MDPI, Basel, Switzerland. This article is an open access article distributed under the terms and conditions of the Creative Commons Attribution (CC BY) license (https:// creativecommons.org/licenses/by/ 4.0/). The prevalence of diabetes mellitus (DM) has reached epidemic proportions [4,12]. Increased life expectancy and the chronic nature of diabetes with no "true" cure has led to and will continue being a massive health care and socio-economic burden [2,3,5,13,14]. Consequently, it is expected that annual global expenditures will exceed USD 825 billion by the year 2030 [15].

The natural history of DR features retinal capillary degeneration and subsequent significant visual impairment [16], when poorly managed, causes vasoproliferative disease in retina and/or edema in the central macular region; these complications may arise consecutively or simultaneously [11,12]. Approximately one in three individuals with diabetes is affected by retinopathy [4–7]. The severity of DR is associated with both with the duration of diabetes and glycemic control [17,18]. An estimated 4.1 million individuals in the US are afflicted with DR, of which approximately 899,000 have vision-threatening retinopathy [1]. It is estimated globally that 146 million adults have DR with a projected increase to 191 million by 2030 [2,3,14]. The vision loss due to hyperglycemia-induced retinopathy is irreversible as the retinal tissue does not regenerate. However, the damage due to diabetes and DR is preventable, and thus allows for a potential of improvement in the quality of life, decrease in susceptibility to further complications, and reducing health care expenditures [4,7].

Hyperglycemia-induced damage to other parts of the body has been shown to correlate with the severity of DR, including peripheral neuropathy, nephropathy and cardiovascular complications [5–10]. It is well known that chronic hyperglycemic states promote oxidative damage particularly in highly susceptible regions with corresponding high metabolic demands. The extremely metabolically active retinal tissue is particularly susceptible to oxidative damage due to constant exposure to light [19,20]. Recent work strongly implicate that neurodegeneration in retina is proliferated by pro-oxidative and pro-inflammatory mechanisms prior to indications of clinical retinopathy [5,7,10,18,20–24]. Inherent defense mechanisms against oxidative damage in the retina involve constant neutralization of reactive oxygen species (ROS). Congruously, both endogenous and exogenous antioxidants are essential in maintaining cellular redox homeostasis [20,25,26]. Quite appropriately, it is postulated that the interdependence between prolonged hyperglycemia, oxidative stress, and changes in redox homeostasis is a key factor contributing to the pathogenesis of diabetic retinopathy [19,25].

More than 750 naturally occurring phytochemical carotenoids have been identified and characterized, of which, approximately 20 types are present in serum and tissue [27–30]. Among them, the only dietary carotenoids which accumulate in the human eye are lutein and zeaxanthin [27,30]. They belong to the xanthophyll class of carotenoids which contain oxygen in their polyene chain structure and are more lipophilic in comparison with the other subgroup of carotenoids known as carotenes, which do not contain oxygen and are purely hydrocarbons [27,31]. Three isomeric xanthophyll carotenoids—lutein, zeaxanthin, and *meso*-zeaxanthin (Figure 1)—are believed to possess significant antioxidant and antiinflammatory properties in the retina and have been shown to benefit in prevention of age-related macular degeneration (AMD) [25,27,32–35]. Oxidative insult contributing to retinal neurodegeneration is common to the pathogenesis of both DR and AMD. Hence, it is hypothesized that xanthophyll carotenoids may be clinically beneficial in management of DR.

To the best of our knowledge, the neuroprotective potential afforded by these xanthophylls in clinical management of DR has not been thoroughly reviewed. The primary objective of this systematic review focuses on summarizing the evidence from animal models, clinical observational studies, and randomized controlled trials that have reported on the putative relationship between DR and carotenoids lutein, zeaxanthin, and/or *meso*zeaxanthin. Thus, the goal of this systematic review is to determine the degree of clinical benefits of carotenoids as an adjunct therapy for the management of DR.

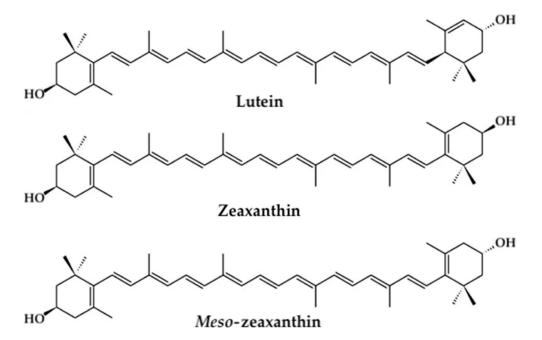

Figure 1. Chemical structures of isomeric xanthophyll carotenoids lutein, zeaxanthin, and *meso*-zeaxanthin.

Retinal Changes in Diabetics

Retinal changes in diabetes are graded by fundoscopic lesions as outlined by the International Clinical Disease Severity Scale [12,13,16,36–38]. Large-scale clinical trials established the severity classification system (Table 1) that is currently used: The Early Treatment Diabetic Retinopathy Study (ETDRS) and the Wisconsin Epidemiological Study of DR (WESDR) [16,37–39]. Non-proliferative diabetic retinopathy (NPDR) is seen as microvascular abnormalities limited to the retinal surface. Additionally, some other features visible are intraretinal hemorrhages ("dot and blot" shaped), microaneurysms, hard exudates, and intraretinal microvascular abnormalities (i.e., tortuous sinus shunt vessels) [37-39]. The degeneration of capillaries and apoptosis in the endothelium are an outcome of progressive oxidative damage in this stage that leads to capillary nonperfusion and vascular occlusion leading to retinal ischemia/hypoxia. This compromises oxygenation and further aggravates oxidative and pro-inflammatory processes in the extremely metabolically-active retina [17,18,36]. These events promote angiogenesis due to the release of vascular endothelial growth factor (VEGF) [17,18,36,40]. The manifestation of cotton wool spots represents hypoxic retina that leads to neurodegeneration [18]. Subsequent retinal neovascularization with aberrant angiogenesis marks disease progression to proliferative diabetic retinopathy (PDR). The new blood vessel formation is an ineffectual attempt to re-establish vascular perfusion and restore homeostasis. However, the response mechanism itself paradoxically further threatens function and viability of the retina ensuing leakage or hemorrhaging into the vitreous cavity, which can lead to retinal detachment and irreversible vision loss [12,13,16,36].

Structural and cellular changes to the retinal architecture enhance permeability, contributing to the break in the blood–retinal barrier that leads to diabetic macular edema (DME); the primary cause of significant vision loss in DR [17,36]. Signs of overt edema are seen during fundoscopic exam. However, subtle edema, evidenced by thickening of basement membrane and presence of exudates, is best visible using optical coherence tomography (OCT) [41,42]. It is extremely important to note, the onset of DME can occur at any stage of DR [5,36].

Disease Severity Scale	Clinical Features
No apparent retinopathy	No fundus abnormalities present
Mild NPDR	Microaneurysms only
Moderate NPDR	More than just MAs, but less than severe NPDR
Severe NPDR	Any of the following: (with no signs of PDR) extensive DBH in each of 4 quadrants (\geq 20/quadrants), venous beading in at least 2 quadrants, and/or IRMA in at least 1 quadrant
PDR	One or more of the following: neovascularization, tractional retinal detachment, or vitreous/preretinal hemorrhage

 Table 1. International Clinical Diabetic Retinopathy Disease Severity Scale [37].

Abbreviations: NPDR, non-proliferative diabetic retinopathy; MA, microaneurysms; PDR, proliferative diabetic retinopathy; DBH, dot blot hemorrhages; IRMA, intraretinal microvascular abnormalities.

2. Diabetic Retinopathy and Macular Pigment

2.1. Basics of Macular Pigment

The yellow spot that is visible during ophthalmoscopy is due to macular pigment, which contains three carotenoids—(1) lutein, (2) zeaxanthin, and (3) a stereo isomer of zeaxanthin called *meso*-zeaxanthin [43,44]—which are known as macular xanthophylls. They are uniquely concentrated in the fovea centralis. A recent study that used confocal resonance Raman microscopy showed that although both lutein and zeaxanthin are concentrated in the fovea, zeaxanthin mainly accumulates in the inner plexiform, outer plexiform and outer nuclear layers of the retina [43-47]. Lutein is more diffusely distributed throughout the macula and is present at lower concentrations in comparison to zeaxanthin at the fovea [47]. Humans have lost the ability to synthesize lutein and zeaxanthin in vivo and thus lutein and zeaxanthin can only be acquired through dietary intake [27]. Common food sources that can provide these xanthophylls are green leafy cruciferous vegetables and egg yolks [44,48–50]. Unless artificially supplemented, meso-zeaxanthin found in the retina is an outcome of biochemical conversion of lutein via RPE65 isomerase in the retinal pigment epithelium (RPE) [44,47,48,51–54]. The biological processes involving the uptake, metabolism, and transport of xanthophyll carotenoids to the retina have been explored in greater depth in these review articles [27,28,44,48,51,53–56]. Supplementation of macular xanthophylls improves their levels in the serum [44,48,52,57] and is well known to accumulate in the human retina [27,43,57–68].

Clinical measurement of the macular pigment optical density (MPOD) is as close as we can get to quantification of macular carotenoids. The level of MPOD is indeed a biomarker and is strongly associated with maintenance of retinal health and optimal visual function in both health and disease [44,46,50,59]. Prior reports have demonstrated that carotenoids afford enhanced protection in the retina, specifically in the central region, via two proposed mechanisms: (1) acting as a naturally occurring blue light filter or blocker, and (2) a potent antioxidant and anti-inflammatory substance in the retina [44,50,59,69–72]. The short-wavelength (blue) light triggers production of ROS due to photo-oxidation that leads to damage of the lipid bilayer in cell membranes, proteins, and DNA, in addition to mitochondrial dysfunction which leads to cellular necrosis [44,70–74]. Absorption of the blue light by macular pigment prevents formation of ROS and the consequent oxidative injury triggered by photo-oxidation [43,72,73]. These properties of carotenoids in macular pigment may in part explain how MPOD levels provide neuroprotective capabilities in the retina.

2.2. Measuring MPOD

There are several techniques available to effectively quantify MPOD in vivo [27,46,50,75–80]. The techniques can be broadly divided into two types: (1) subjective—that is, requiring patient response or participation and (2) objective—that is, requiring minimal to no participant involvement to collect measurements [46,50,75,77,81–84].

Heterochromatic flicker photometry (HFP) is the most widely used technique to measure MPOD [46,50,75,76,78,79]. The precise mechanism used to measure macular pigment levels by HFP devices may vary based on the manufacturer, which has been described in prior literature [27,45,46,50,69,77,78,85–87]. Briefly, current HFP devices adjust the intensity of the blue to green ratio in the target stimuli, which is perceived as a flicker. Steady light is observed when the blue component is fully absorbed by the macula, and only green is visible. This is the lowest point in the absorption curve that is measured and converted to MPOD density units [46,50,77,79,80,88,89].

Fundus reflectometry [61,83,90–93], fundus autofluorescence [81,82,94] and resonance Raman spectroscopy [47,95,96] are all non-invasive, objective imaging modalities that can measure MPOD [50,75]. Details regarding both subjective and objective techniques to measure MPOD can be found in these review articles [27,45,46,50,75,82,94,97,98].

3. Materials and Methods

This systematic review was conducted in accordance with the Preferred Reporting Items for Systematic Reviews and Meta-Analysis (PRISMA) reporting guidelines [99].

3.1. Literature Search and Selection Strategy

Two authors (PGD and DWL) performed a wide-ranging search of the scientific databases National Library of Medicine and Web of Science to identify all relevant publications reporting on the association between macular carotenoids and DR until 21 December 2020. Under the guidance of the university librarian, the two authors conducted the full search strategy and data collection together using the following keywords and the combination of their variants during the search query: carotenoids, lutein, zeaxanthin, meso-zeaxanthin, macular pigment, macular pigment optical density, MPOD, diabetes, diabetic eye disease, and diabetic retinopathy. The database selection strategy was limited to records pertaining to macular carotenoids (i.e., lutein and/or zeaxanthin and/or meso-zeaxanthin) and diabetic retinopathy only. Primary search results were identified for initial screening according to titles and abstracts available in English by PGD and DWL. Among the eligible records, full-text publications were retrieved and evaluated for study inclusion or exclusion criteria. To ensure all relevant studies were included in this review, we individually conducted backward and forward searches of the eligible publications by reviewing reference lists and cited references, respectively. All records retrieved in full text were individually screened and evaluated by two authors (PGD and DWL) for inclusion/exclusion and any discrepancies were resolved through discussion involving the third author (DLG). Selected publications were quantitative research articles evaluating the association between MPOD/carotenoids (including lutein and/or zeaxanthin and/or meso-zeaxanthin) and diabetic retinopathy. Additional records involving other forms of diabetes-associated ocular disease were not considered in this review (such as diabetic cataract, diabetic anterior segment or corneal changes associated with hyperglycemia). The full inclusion criteria for eligible publications from experimental and clinical studies are outlined below.

3.2. Study Selection

Experimental animal studies included in this review met the following criteria: (1) evaluating the effects of treatment with carotenoids (including lutein, L and/or zeaxanthin, Z) on outcomes of retinal neurodegeneration, such as markers of oxidative stress, cell viability and visual performance in murine models of DR; (2) carotenoid interventions include powder diet supplemented with L and/or Z only, nutraceutical diet containing L/Z, and powder diet supplemented with micronutrient formula containing L/Z; (3) presentation of DR pathology induced using standard induction methods (i.e., administration of the drug alloxan/streptozotocin, high-sugar diet, and surgical or chemically-induced damage) or genetic models (namely the *Lepr*^{db} model) in rodents only; and (4) experimental models of type 1 or type 2 diabetes in rodents were included. Inclusion criteria for this systematic review were: (1) observational studies evaluating the association among macular xanthophylls and DR; (2) prospective randomized clinical trials assessing the benefits of carotenoid vitamin therapy in diabetic patients; (3) interventions include dietary carotenoid supplementation (containing L and/or Z) or in a multivitamin formula containing micronutrients and antioxidants; (4) assessment of macular carotenoid levels reported by serum/plasma concentrations of L/Z, or by validated MPOD measurement techniques; (5) cohorts of diabetic patients (type 1 diabetes mellitus, T1DM; and/or type 2 diabetes mellitus, T2DM); and (6) study cohorts of both T1DM and T2DM with either no retinopathy present or mild/moderate NPDR.

Exclusion criteria were based on the following: (1) carotenoid treatment did not include either lutein and/or zeaxanthin in formulation/design; (2) carotenoid treatment included other types of carotenoids; (3) experimental diabetes pathology (as listed previously) were not standard methods of induction; (4) inclusion of adults with other forms of diabetes associated eye disease; and (5) publications were not available in English.

3.3. Data Extraction, Reliability and Risk of Bias Assessment

The PRISMA reporting guidelines were carefully followed as closely as possible, as discussed previously [99]. The risk of bias was assessed using standard metrics established to evaluate the intervention studies and randomized controlled trials. The SYRCLE's RoB tool which is an adaptation of Cochrane RoB tool was used to evaluate the risk of bias for the animal studies [100]. The Cochrane Collaboration's tool for assessing risk of bias for the randomized controlled trials [101].

4. Results

4.1. Search and Selection of Studies

In total, 397 studies were identified during the primary search from scientific databases (Figure 2). After removing duplicate records and including additional records retrieved from reference list searches, 281 studies remained for titles and abstract screening. Consequently, 103 records were excluded based on article type, with an additional 148 records excluded due to the aforementioned inclusion criteria for clinical and preclinical studies. Finally, 30 records were identified to be eligible for full-text assessment, of which, 18 studies were included in the final review: seven preclinical studies [102–108], nine observational clinical studies [19,25,109–115] and two interventional clinical trials [34,116].

4.2. Carotenoids in the Management of Diabetic Retinopathy—Animal Studies

Figure 3 provides a summary of the assessment of risk of bias using the SYRCLE's RoB tool [100]. The studies were unclear on performance bias blinding and outcome assessment blinding was not performed (see Figure 3). However, given that studies have utilized laboratory analysis and histology and not psychophysical response measured in animals or subjective interpretations we can overall safely conclude that the overall risk of bias in these studies were low.

There is an increasing amount of research and animal trials that substantiate the neuroprotective effects of carotenoids lutein and zeaxanthin in rodent models of DR using either chemical induction or genetic modes to engender diabetic state (Table 2) [102–108]. Pharmacological injection of alloxan or streptozotocin (STZ) are often used to recapitulate T1DM pathology in both mice and rats through death of pancreatic beta cells and subsequent insulin deficiency [102–106,117–120]. Genetic modes offer unique models to examine pathophysiological mechanisms of metabolic perturbations that may contribute to incident retinopathy; in particular, leptin receptor deficient (db/db) mice develop morbid obesity and hypoinsulinemia, making them a desirable model for replicating conditions found in T2DM [107,108,118–120]. Importantly, these murine models mimic the characteristic pathological changes induced by hyperglycemia, including oxidative stress driven by free radicals, chronic low-grade inflammation, morphological abnormalities from capillary cell death, and visual dysfunction. Results from these studies are congruous, indicating that

Identification Additional records identified Records identified through through references searches from database searching identified records (n = 329)(n = 12)Records after duplicates removed (n = 281)Screening Records screened Records excluded (n = 178)(n = 103)Records excluded, with reasons (*n* = 148): Full-text articles assessed Eligibility for eligibility Out of scope (n = 45), (n = 30)Intervention did not contain lutein/zeaxanthin (n = 21), Insufficient protocol (n = 11), Abstract only (n = 18), Studies included Ineligible subjects (n = 12), (n = 18)Review articles (n = 41)Included Preclinical studies Observational Randomized controlled included studies included trails included (n = 7)(n = 9)(n = 2)

lutein and zeaxanthin supplementation has significant potential to protect the retina from the onset of DR.

Figure 2. Flow diagram of literature search and selection criteria.

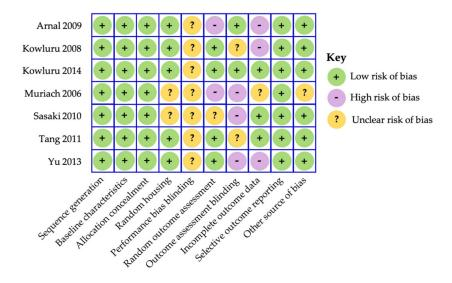

Figure 3. SYRCLE's risk of bias assessment for animal studies [100].

Author (Year)	DM Study Design	Duration	Treatment	Results
Arnal (2009) [102]	T1DM, via STZ-injection in Wistar rats	12 wks	L (0.5 mg/kg)	Significantly improved GSH and GPx activity
Kowluru (2008) [103]	T1DM, via STZ-injection in Lewis rats	2 months	$\begin{array}{c} \text{Z}~(8.4\pm1.6~\text{mg/d})\text{;}\\ \text{Z}~(44\pm8~\text{mg/d}) \end{array}$	Enhanced MnSOD and complex III expression
Kowluru (2014) [104]	T1DM, via STZ-injection in Wistar rats	11 months	L (1 mg/d) and Z (2 mg/d) *	Augmented retinal cell viability and survival
Muriach (2006) [105]	T1DM, via A-injection in Albino mice	2 wks	L (0.2 mg/kg)	Re-established levels of MDA, GSH and GPx
Sasaki (2010) [106]	T1DM, via STZ-injection in C57BL/6 mice	4 months	L (0.1% diet)	Protected visual function of inner retina
Tang (2011) [107]	T2DM, via genetic db/db mice (<i>Lepr</i> ^{db})	8 wks	L (0.05 mg/g fruits) and Z (1.76 mg/g fruits) [†]	Attenuated ER stress and ganglion cell loss
Yu (2013) [108]	T2DM, via genetic db/db mice (<i>Lepr</i> ^{db})	8 wks	L and Z (values not available) ⁺	Ameliorated hypoxia and mitochondrial stress

 Table 2. Animal studies of carotenoid treatment in diabetic retinopathy.

Abbreviations: DM, diabetes mellitus; T1DM, type 1 diabetes mellitus; T2DM, type 2 diabetes mellitus; L, lutein; Z, zeaxanthin; STZ, streptozotocin; A, alloxan; db/db, leptin receptor deficient (*Lepr*^{db}); GSH, glutathione; GPx, glutathione peroxidase; MnSOD, manganese superoxide dismutase; MDA, malondialdehyde; ER, endoplasmic reticulum * Multivitamin supplement formula; ⁺ Wolfberry nutraceutical.

The importance of macular carotenoid's antioxidant properties is evident by their enhanced capacity to ameliorate the extent of oxidative injury caused by hyperglycemia in diabetic retina. Supplementation with lutein and/or zeaxanthin was shown to protect against measures of oxidative and nitrosative stress, marked by significant reductions in malondialdehyde, 8-OHdG (oxidatively-modified DNA), and nitrotyrosine, respectively [102,103,105,117,121–123]. Additionally, one study found that micronutrients containing carotenoids prevented a significant rise in retinal ROS levels in T1DM rats following treatment with the EyePromise Diabetes and Visual Function Study (DVS) formula (ZeaVision LLC, Chesterfield, MO, USA) [104,124]. These findings suggest that the mechanism of protection against oxidative damage to the retina may involve improving mitochondrial dysfunction, the primary source of aberrant free radical production as a consequence of hyperglycemia [26,125–129]. In fact, lutein and zeaxanthin were shown to protect against mitochondrial stress induced by T1DM pathology, and improved retinal expression of mtDNA-encoded proteins involved in oxidative phosphorylation and mitochondrial biogenesis [26,102,103,108,117]. Thus, dietary treatment using lutein and zeaxanthin supplementation may prevent early lesions of retinopathy by alleviating pro-oxidant stressors and redox imbalance propagated by hyperglycemic state.

Dietary augmentation of the compromised endogenous antioxidant defenses has been considered the key modulator in the pathogenesis of DR. Multiple studies found that lutein and zeaxanthin recovered enzymatic activity and expression levels of glutathione, glutathione peroxidase and manganese superoxide dismutase [102,103,105,107,117]; indicating a reversal of hyperglycemic-induced impairment in free radical detoxification and clearance mechanisms [26,121,130,131]. Similarly, one animal model demonstrated that an AREDS-based micronutrient formulation improved total antioxidant capacity in the retina, as well as metabolic abnormalities associated with early stages of retinopathy progression [104]. By regenerating endogenous antioxidant capacity, dietary supplementation with lutein and zeaxanthin may serve to reduce the proliferation of consequent damage brought on by oxidative stress and inflammation in diabetic retina [104,121,130–136].

Macular carotenoids may further protect against retinal neurodegeneration by limiting activation of low-grade inflammatory pathways triggered by metabolic and oxidative insults concomitant with hyperglycemic conditions [17,18,21,22,132,133,137,138]. Consistent with this, carotenoid supplementation was shown to mitigate T1DM-induced increase in retinal pro-inflammatory mediators, such as nuclear transcriptional factor-B (NF-kB), interleukin-1 β and intercellular adhesion molecule-1 [103–105,137,139–145]. In addition, several studies found that carotenoids demonstrated significant potential to offset pathogenic factor associated with pivotal changes observed in early and advanced stages of retinopathy [17,21,22,104,108,117]; namely, increased cell permeability and neo-vascularization, respectively [133,135,136,142,146,147]. This neuroprotection following lutein and zeaxanthin administration was evidenced by attenuating the upregulation of pro-angiogenic factor VEGF in diabetic retina of mice and rats [104,108,117]. Preliminary reports suggest carotenoids may protect the local retinal tissue by reducing pro-inflammatory signaling, thereby limiting exacerbation of the inflammatory response to surrounding tissues [138,143,144,148].

The neuroprotective potential of lutein and zeaxanthin positively influencing the pathogenesis of DR was most substantial preventing changes in retinal morphology as a consequence of accelerated capillary cell loss induced by hyperglycemia; regarded as hallmark features of early-stage retinopathy [17,18,148–153]. Lutein and zeaxanthin improved cell viability and markedly enhanced cell survival of the retinal vasculature, which was marked by significant reduction in apoptotic nuclei and formation of degenerative (acellular) capillaries [102–104,106,154,155]. Similarly, carotenoid treatment completely reversed significant loss of ganglion cells caused by hyperglycemic state in murine model [102,106,107]. Studies found lutein and zeaxanthin effectively protected against DM-induced alterations in retinal histology, such as accelerated thinning of the ganglion cell layer (GCL), inner plexiform layer (IPL), inner nuclear layer (INL), outer nuclear layer (ONL), and the photoreceptor layer (inner and outer segment) [102,106,107]. It is important to note, improvement in the photoreceptor layer indicate that the extent of augmentation in cell survival following lutein and zeaxanthin supplementation can be seen maintaining both vascular and non-vascular cells throughout the retina.

Experimental studies strongly suggest that carotenoids may sufficiently protect against the cumulative effect of hyperglycemic-induced retinopathy, or rather progressive neurodegeneration in retinal function made evident by abnormal or delayed response on electroretinogram (ERG). Studies found that lutein and zeaxanthin preserved measures of inner retinal function at the post-receptor level, attenuating DM-induced reduction in oscillatory potentials and the amplitudes of both a- and b-waves on ERG [102,104–106,156–159]. Increased retinal expression of synaptophysin and brain-derived nuclear factor (BDNF) seem to corroborate these findings, wherein greater synaptic activity and cell survival in the inner retina were observed following supplementation with lutein and zeaxanthin [106,160–163]. Thus, preliminary findings offer substantial evidence demonstrating neuroprotective effects of macular carotenoids preventing vision loss in models of both type 1 and type 2 diabetic retina.

Although results from these animal models are promising, interpretation of the immediate translative potential for clinical application must be performed with prudence. Briefly, accumulation of carotenoids in the macula is unique to primate retinas, and therefore macular pigments cannot be fully studied using only rodent models of DR [27,164,165]. It is important to note the potential limitations depending on the method of DM-induction utilized in rodents; namely, pathophysiological differences in T1DM (via pharmacological injection with STZ/Alloxan) compared to T2DM (using genetic modes) [118]. For instance, while models of T1DM using STZ are more common since it results in the fastest rate of disease progression, evidence from these reports is not directly comparable between animal models of DR, and therefore each induction method contains its own set of advantages and limitations [118]. In light of this, when accounting for average body weight and daily food consumption in these rodent models, the concentrations of carotenoids and antioxidants used in some reports [104,117] are largely equivalent to the dosage of lutein and zeaxanthin used in clinical intervention trials [34,116,166]. Thus, findings from these preclinical studies are encouraging since the observed protective effects are not due primarily as a consequence of inflated carotenoid concentrations that are beyond clinical relevance for humans. Nonetheless, we can conclude there is a significant and growing body of evidence in agreement with the neuroprotective benefits of lutein and zeaxanthin in ameliorating the onset and progression of hyperglycemia-induced retinopathy.

4.3. Clinical Studies Using Carotenoids in the Management of Diabetic Retinopathy

Clinical studies implicate MPOD depletion, as well as low serum levels of lutein and zeaxanthin, may represent a novel clinical feature of DR; one that is likely contingent upon several metabolic perturbations associated with chronic hyperglycemia in type 1 and type 2 diabetes. Reports from observational studies are consistent in demonstrating carotenoid levels (measured both in serum and the macular pigment) are further reduced among diabetic patients with clinically evident retinopathy (Table 3) [19,25,34,109–116]. In fact, one study found that lower plasma concentrations of lutein and zeaxanthin were significantly associated with greater risk of incident maculopathy as well as disease progression in patients with T2DM [109]. Macular pigment data seem to mirror these findings, providing a strong line of evidence that MPOD levels are substantially lower in diabetic retina [34,110–115] and in particular, individuals with T2DM with retinopathy [19,25,112]. Several studies have also shown the severity of diabetic maculopathy was significantly associated with lower MPOD levels [110–113]. Moreover, preliminary findings are largely comparable and suggest that the relationship between compromised macular pigment and incident retinopathy may vary between diabetes types [19,25,112].

Table 3. A summary of the observational trials.

Author (Year)	Participants	DR Present	Results
Brazionis (2009) [109]	111 patients with T2DM, aged 44–77 years in USA	78 No DR, 33 DR	Lower risk of DR with greater serum levels of non-pro-vitamin A (including L/Z) carotenoids ($p = 0.039$)
Cennamo (2019) [110]	59 patients with T1DM, aged (38.2 \pm 13.4) years; 40 healthy controls, aged (31.6 \pm 7.4) years in Italy	59 DR	Significantly reduced MPOD ($p < 0.001$) measured by fundus reflectometry
Davies (2002) [111]	34 patients with DM (24 T2DM, 10 T1DM), aged (48.1 \pm 11.6) years; 34 healthy controls, aged (36.7 \pm 15.1) in United Kingdom	Not specified	Significant lower MPOD among patients with grade 2 maculopathy ($p = 0.016$)
Lima (2010) [112]	29 patients with T2DM, aged (60.7 \pm 10.7) years; 14 healthy controls, aged (56.2 \pm 11.7) years in USA	17 No DR, 12 NPDR	T2DM patients with or without retinopathy showed reduced MPOD ($p < 0.001$) measured by autofluorescence
Mares (2006) [113]	1698 women from CAREDS, aged 53–86 years (108 patients with diabetes) in USA	Not specified	MPOD measured by HFP ($p < 0.01$) significantly inversely related to diabetes and waist circumference
Scanlon (2015) [19]	102 patients with DM (34 T1DM, 68 T2DM), aged (53.2 \pm 12.2) years; 48 healthy controls, aged (52.5 \pm 16) years in Ireland	55 No DR, 47 NPDR	MPOD measured by cHFP significantly lower among T2DM ($p = 0.04$) compared to T1DM and controls
Scanlon (2019) [25]	188 patients with T2DM, aged (64.7 \pm 8.3) years; 2594 healthy controls, aged (61.4 \pm 7.6) years in Ireland	152 No DR, 10 NPDR	T2DM patients saw lower MPOD ($p = 0.047$) measured by cHFP compared to non-diabetic controls
She (2016) [114]	182 patients with DM, aged (62.5 \pm 7.2) years; 219 healthy controls, aged (63.6 \pm 7.4) years in China	134 No DR, 48 NPDR	MPOD level measured by HFP was significantly associated with central foveal thickness ($p = 0.001$)
Zagers (2005) [115]	14 patients with DM, aged (46 \pm 11) years; 14 healthy controls, aged (47 \pm 11) years in Netherlands	Not specified	Diabetic eyes showed significant reduction in fundus reflectance MPOD measurement ($p < 0.001$) compared to controls

Abbreviations: NPDR, non-proliferative diabetic retinopathy; DM, diabetes mellitus; T1DM, type 1 diabetes mellitus; T2DM, type 2 diabetes mellitus; L, lutein; Z, zeaxanthin; HFP, heterochromatic flicker photometry; cHFP, customized heterochromatic flicker photometry.

There is limited evidence of RCTs evaluating the benefits of carotenoids in management of diabetic retinopathy. We used the Cochrane Collaboration's tool for assessing risk of bias, which covers the following domains—selection bias, performance bias, detection bias, attrition bias, reporting bias, and other bias [101]. Figure 4 provides a summary of the risk assessed using the Cochrane Collaboration's tool.

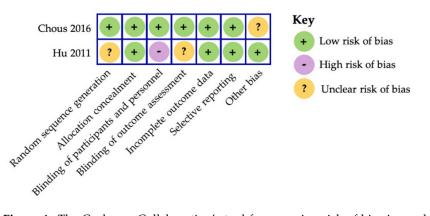

Figure 4. The Cochrane Collaboration's tool for assessing risk of bias in randomized controlled trials [101].

It is well known that both type 1 and type 2 diabetic patients with mild NPDR or no retinopathy exhibit a notable range of visual function impairment, even in the absence of clinically relevant lesions of neurodegeneration in the retina [167-173]. Following active oral supplementation containing lutein and/or zeaxanthin micronutrients, two interventional studies (Table 4) observed marked improvements in serum carotenoids and MPOD levels. Additionally, clinically meaningful improvements in visual performance were also observed in these short-term supplementation trials between three and six months, respectively [34,116]. Most notably, the randomized, placebo-controlled Diabetes Visual Function Supplement Study (DiVFuSS) demonstrated an average increase of 27% in MPOD levels (measured by HFP) after six months of active supplementation [34]. This study revealed that daily supplementation of 4 mg lutein and 8 mg zeaxanthin plus antioxidants offered significant improvement in contrast sensitivity, color discrimination error score and mean visual field sensitivity in diabetic patients presenting with or without mild-to-moderate NPDR [34]. Thus, these results suggest that carotenoid vitamin therapy formulation may offer protection against diabetes-induced retinal neurodegenerative pathology with concomitant effects on visual performance measures in both type 1 and type 2 diabetes. In fact, the enhanced neuroprotective capacity of a similar carotenoid formula has been shown in experimental model of DR using chemical induction to recapitulate pathology observed in T1DM, discussed previously [34,104,166]. The risk of bias was low for this trial as assessed by the Cochrane Collaboration's tool.

Table 4. Characteristics of the eligible randomized clinical trials.

Author (Year)	Participants	DM Subtype	Duration	Interventions	Results
Chous (2016) [34]	67 patients with no retinopathy or mild/moderate NPDR, aged (56.1 \pm 13.2) years in USA	27 T1DM, 40 T2DM	6 months	Daily: 4 mg L and 8 mg Z ($n = 39$, multivitamin oral supplementation) [†] ; placebo ($n = 28$)	Significant increase in MPOD ($p < 0.001$), contrast sensitivity ($p < 0.01$, for all) and color error score ($p < 0.001$)
Hu (2011) [116]	60 patients with NPDR, aged (59.5 \pm 14.5) years; 30 healthy controls aged (55 \pm 9.0) years in China	10 T1DM, 50 T2DM	3 months	Daily: 6 mg L and 0.5 mg Z ($n = 30$ NPDR); placebo oral supplementation ($n = 30$ NPDR, 30 controls)	Significant increase in serum L/Z ($p < 0.001$), visual acuity ($p < 0.001$) and contrast sensitivity ($p < 0.05$, for all)

Abbreviations: NPDR, non-proliferative diabetic retinopathy; T1DM, type 1 diabetes mellitus; T2DM, type 2 diabetes mellitus; L, lutein; Z, zeaxanthin; ⁺ EyePromise DVS multivitamin supplement.

Various reports seem to suggest these improvements in visual performance following increases in serum carotenoid levels and MPOD concentrations may be attributed, at least in part, to the enhanced functional capacity of the macular pigments to preferentially absorb short-wavelength blue light [27,174–183]. Greater MPOD levels may provide neuroprotective, pre-receptoral filtration against harmful blue light thereby attenuating the deleterious effects of chromatic aberration [27,178,180–183]. One school of thought argues that MPOD status may represent a sine qua non for improvements in visual function; namely, that significant benefit in visual performance will occur only after MPOD density has been maintained at greater concentrations for a period of time [62,178,184]. Alternatively, carotenoid vitamin therapy is also believed to augment total antioxidant capacity which may ameliorate intracellular redox homeostasis in the surrounding tissue including the photoreceptor cells of the neurosensory retina [26,127,185,186]. Further implications of greater carotenoid levels in the macula are also thought to improve metabolic efficiency of the visual cycle thereby promoting enhancement of the post-receptoral circuitry [187]. Indeed, the neuroprotective benefits in ganglion cells and photoreceptors observed in experimental models [102,106,107] are also implicated in humans marked by restoring clinical measures of both inner and outer retinal function, respectively [34,116,169,188]. By augmenting their levels in the diet through oral supplementation, the potent antioxidant and anti-inflammatory properties of xanthophyll carotenoids likely counteract the compounding insult from oxidative stress and chronic inflammation in the diabetic retina, as discussed previously [10,55,189–204]. However, future studies are required in order to elucidate the precise mechanisms responsible for the visual improvements in diabetic retina using carotenoid vitamin therapy.

In view of these findings, available reports among diabetic patients with and without non-proliferative retinopathy are encouraging in demonstrating the potential for carotenoid supplementation as an adjunct nutraceutical approach to offer enhanced protection against further hyperglycemia-induced injury to the retina. Figure 5 illustrates major causative mechanisms which have been postulated in diabetic retinopathy onset, of which, several interconnected processes are believed to represent key drivers among those with type 2 diabetes or poorly-managed type 1 diabetes [34,205]. One mechanism of action involves systemic, atherogenic metabolic imbalance which is believed to play a significant role in macular pigment depletion [49,189,190,192,195,202,205-208]. Prior to exerting their nutraceutical effects, lutein and zeaxanthin acquired from the diet must first be released and then absorbed from food matrices before being transported into circulation [56,206,209]. The bioavailability of these dietary xanthophylls in the blood has been shown to fluctuate greatly as a consequence of high-glycemic-index foods [205,206,210–213]. It is known that dietary behaviors such as those in the Western diet contribute significantly to the onset of metabolic syndrome and may also contribute to MPOD depletion in DR. Thus, metabolic perturbations typically present in patients with T2DM or poorly controlled T1DM, such as obesity, dyslipidemia, insulin deficiency and hyperglycemia are believed to substantially compromise the bioavailability and assimilation of dietary lutein and zeaxanthin to the retina [55,189–195,206]. The bioavailability of dietary carotenoids is also strongly influenced by age, gender, and racial/ethnic origin, in addition to these anthropometric measures [55,112,175,176,189,190,192-195,206].

While there are no established recommendations currently regarding daily intake levels of lutein and zeaxanthin consumption, oral supplementation with these carotenoids has a relatively high safety profile, with low risk for adverse effects and are appropriately considered by the US Food and Drug Administration to be Generally Regarded as Safe (GRAS) [214]. Large-scale epidemiological studies are needed to elucidate the putative role of dietary carotenoid intake and risk of DR along with disease progression among cohorts of both type 1 and type 2 diabetic patients. To this point, population data in healthy individuals on dietary intake levels of lutein and zeaxanthin is fairly limited and likely varies significantly among populations based on their dietary behaviors, as mentioned previously [28]. However, one may speculate that individuals whose diet

primarily consist of foods rich in refined carbohydrates and artificially sweetened beverages containing high-fructose corn syrup, such as those with T2DM or poorly controlled T1DM for instance, are likely to have significantly lower levels of daily carotenoid intake when compared to those following a Mediterranean-style diet [28,205,215–217]. This may be explained, at least in part, by the disparities in regular consumption of various functional food groups (i.e., fresh fruit, nuts, leafy vegetables, and unrefined cereals), of which, several possess relatively high concentrations of lutein and zeaxanthin content per serving (Table 5) [27,28,44,215,218,219]. Based on the available evidence, it remains unclear whether relying solely upon dietary consumption of these carotenoid-rich food is sufficient to achieve the neuroprotective benefits with greater MPOD levels observed in patients with type 1 and type 2 DM following the use of carotenoid vitamin therapy.

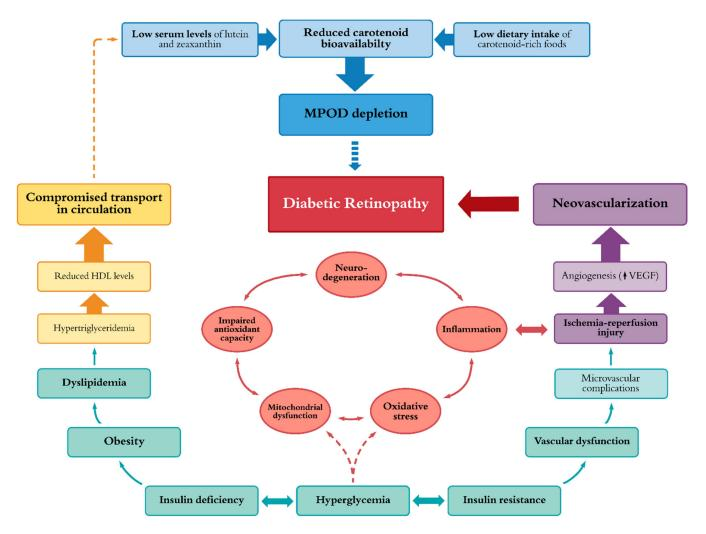

Figure 5. Schematic overview of proposed causative mechanisms and metabolic perturbations implicated in diabetic retinopathy. MPOD, macular pigment optical density; HDL, high-density lipoprotein; VEGF, vascular endothelial growth factor.

It is important to note that these clinically meaningful benefits in diabetic patients with or without DR were independent of any changes in hyperglycemic status or in relation to blood glucose control. Moreover, based on these results, there is a considerable body of preliminary evidence to substantiate the neuroprotective capacity of macular carotenoids to inhibit or reverse disease progression by ameliorating the metabolic correlates and comorbidities often seen in patients with type 2 or poorly controlled type 1 diabetes. Encouraging results from early interventional studies offer scientific justification for renewed clinical trials thereby corroborating the potential use of carotenoid vitamin therapy as an adjunctive

therapeutic approach in the management of diabetic retinopathy for patients with either type 1 or type 2 diabetes.

Foods	Serving Size	Lutein + Zeaxanthin Content (mg)
Spinach, frozen (cooked)	1 cup	29.8
Kale, frozen (cooked)	1 cup	25.6
Swiss chard (cooked)	1 cup	11.0
Collard greens, frozen (cooked)	1 cup	8.9
Summer squash (cooked)	1 cup	4.0
Peas, frozen (cooked)	1 cup	3.8
Brussel sprouts, frozen (cooked)	1 cup	2.4
Broccoli, frozen (cooked)	1 cup	2.0
Edamame, frozen	1 cup	1.6
Sweet yellow corn (boiled)	1 cup	1.5
Asparagus (boiled)	0.5 cup	0.7
Avocado, raw	1 medium-size	0.4
Egg yolk, raw	1 large	0.2

Table 5. Common dietary sources of xanthophylls lutein and zeaxanthin [218,219].

However, there are several limitations currently that must be addressed in future clinical studies should carotenoid supplementation be used for this purpose. First, there is a growing need for further studies to investigate the potential implications associated with long-term use of adjunctive carotenoid vitamin therapy in larger cohorts of individuals with T1DM and T2DM. Second, additional randomized placebo-controlled trials are needed to determine the optimal dosage of lutein and zeaxanthin necessary to achieve clinically meaningful benefits, in addition to whether all three xanthophyll carotenoids found in the retina should be included in formulation. A recent systematic review in healthy adult eyes, found that lutein and zeaxanthin intake of less than 5 mg per day (by oral supplement or food sources) was insufficient dosage to significantly raise MPOD levels during trials up to six months [220]. Additionally, there have been no clinical trials investigating the effects of oral supplementation with meso-zeaxanthin in diabetic patients with or without DR to date. Further investigations are required to better understand if the addition of meso-zeaxanthin in combination with lutein and zeaxanthin may offer greater benefit or ascertain whether formulations with the two dietary xanthophylls are sufficient to elicit protective effect in diabetic retina. One of the limitations of this systematic review is that the number of databases searched was limited to National Library of Medicine and Web of Science. Additionally, the articles evaluated were limited to those published in the English language.

Lastly, given the systemic etiopathogenesis of diabetes which can manifest in the eye as vascular endotheliopathy, future strategies may focus on ameliorating early microvasculature complications such as retinal vascular occlusion as a consequence of capillary nonperfusion. While experimental models have shown that lutein and zeaxanthin offer protection against retinal capillary degeneration triggered by ischemic-reperfusion injury, it is unclear whether these xanthophylls can prevent microvasculature alterations which ultimately lead to vascular dysregulation. However, oral supplementation with a similar xanthophyll carotenoid known as astaxanthin has been shown in healthy adults has shown to exert benefits on retinal hemodynamic measures including capillary blood flow and velocity of choroidal circulation [221–224]. Given that astaxanthins retinal uptake has not been clearly demonstrated, its similar neuroprotective properties comparable to those of lutein and zeaxanthin provide scientific rationale for including astaxanthin into carotenoid vitamin therapy formulations in future nutraceutical trials of diabetic retinopathy [221–224].

5. Conclusions

Substantial efforts are necessary in developing early prophylactic measures that offer synergistic protection against several pathogenic mechanisms contributing to retinal neurodegeneration and subsequently preventing irreversible vision loss. To this accord, there is robust preclinical evidence and at least early clinical trials supporting the potential use of carotenoid vitamin supplementation in diabetics with and without retinopathy. Chronic hyperglycemia significantly compromises the endogenous defense systems in a diabetic individual. The metabolic changes due to diabetes possibly lead to depletion of macular carotenoids lutein, zeaxanthin, and *meso*-zeaxanthin, in addition to other potent antioxidants that are pertinent for maintaining retinal health as seen in various observational studies. MPOD measurements may also have a role to play in screening high-risk individuals prior to overt changes in retina due to DR pathology. Further randomized placebo-controlled trials are needed to support and solidify its use more universally as a first line of defense in combination with routine systemic management of diabetes and in susceptible individuals that are at risk of diabetes or pre-diabetics.

Author Contributions: Conceptualization, D.W.L. and P.G.D.; methodology, D.W.L. and P.G.D.; data curation, D.W.L.; writing—original draft preparation, D.W.L. and P.G.D.; writing—review and editing, D.W.L., D.L.G. and P.G.D. All authors have read and agreed to the published version of the manuscript.

Funding: This research received no external funding.

Acknowledgments: The authors would like to thank the Assessment and Public Relations Librarian.

Conflicts of Interest: Drake W. Lem, none. Pinakin Davey is a consultant and has received research grants from ZeaVision and Guardion Health Sciences for his prior research not related to current manuscript. Dennis L. Gierhart is an Employee, Chief Scientific Officer for ZeaVision manufacturer of various nutritional supplements including the DVS.

References

- Centers for Disease Control and Prevention. National Diabetes Statistics Report 2020; Centers for Disease Control and Prevention, US Department of Health and Human Services: Atlanta, GA, USA, 2020; pp. 12–15.
- Saeedi, P.; Petersohn, I.; Salpea, P.; Malanda, B.; Karuranga, S.; Unwin, N.; Colagiuri, S.; Guariguata, L.; Motala, A.A.; Ogurtsova, K.; et al. Global and regional diabetes prevalence estimates for 2019 and projections for 2030 and 2045: Results from the International Diabetes Federation Diabetes Atlas, 9th edition. *Diabetes Res. Clin. Pract.* 2019, 157, 107843. [CrossRef]
- 3. Lin, X.; Xu, Y.; Pan, X.; Xu, J.; Ding, Y.; Sun, X.; Song, X.; Ren, Y.; Shan, P.F. Global, regional, and national burden and trend of diabetes in 195 countries and territories: An analysis from 1990 to 2025. *Sci. Rep.* **2020**, *10*, 14790. [CrossRef] [PubMed]
- 4. Wong, T.Y.; Sabanayagam, C. Strategies to Tackle the Global Burden of Diabetic Retinopathy: From Epidemiology to Artificial Intelligence. *Ophthalmologica* **2020**, *243*, 9–20. [CrossRef]
- 5. Lee, R.; Wong, T.Y.; Sabanayagam, C. Epidemiology of diabetic retinopathy, diabetic macular edema and related vision loss. *Eye Vis.* **2015**, *2*, 17. [CrossRef] [PubMed]
- 6. Pearce, I.; Simo, R.; Lovestam-Adrian, M.; Wong, D.T.; Evans, M. Association between diabetic eye disease and other complications of diabetes: Implications for care. A systematic review. *Diabetes Obes. Metab.* **2019**, *21*, 467–478. [CrossRef]
- Simo-Servat, O.; Hernandez, C.; Simo, R. Diabetic Retinopathy in the Context of Patients with Diabetes. *Ophthalmic Res.* 2019, 62, 211–217. [CrossRef] [PubMed]
- 8. He, F.; Xia, X.; Wu, X.F.; Yu, X.Q.; Huang, F.X. Diabetic retinopathy in predicting diabetic nephropathy in patients with type 2 diabetes and renal disease: A meta-analysis. *Diabetologia* **2013**, *56*, 457–466. [CrossRef] [PubMed]
- Kawasaki, R.; Tanaka, S.; Tanaka, S.; Abe, S.; Sone, H.; Yokote, K.; Ishibashi, S.; Katayama, S.; Ohashi, Y.; Akanuma, Y.; et al. Risk of cardiovascular diseases is increased even with mild diabetic retinopathy: The Japan Diabetes Complications Study. *Ophthalmology* 2013, 120, 574–582. [CrossRef]
- Tong, L.; Vernon, S.A.; Kiel, W.; Sung, V.; Orr, G.M. Association of macular involvement with proliferative retinopathy in Type 2 diabetes. *Diabet. Med.* 2001, 18, 388–394. [CrossRef]
- 11. Antonetti, D.A.; Klein, R.; Gardner, T.W. Diabetic retinopathy. N. Engl. J. Med. 2012, 366, 1227–1239. [CrossRef] [PubMed]
- 12. Cheloni, R.; Gandolfi, S.A.; Signorelli, C.; Odone, A. Global prevalence of diabetic retinopathy: Protocol for a systematic review and meta-analysis. *BMJ Open* **2019**, *9*, e022188. [CrossRef] [PubMed]
- 13. Solomon, S.D.; Chew, E.; Duh, E.J.; Sobrin, L.; Sun, J.K.; VanderBeek, B.L.; Wykoff, C.C.; Gardner, T.W. Diabetic Retinopathy: A Position Statement by the American Diabetes Association. *Diabetes Care* **2017**, *40*, 412–418. [CrossRef] [PubMed]

- 14. World Health Organization. World Report on Vision 2019. 2020. Available online: https://www.who.int/publications/i/item/world-report-on-vision (accessed on 15 December 2020).
- 15. International Diabetes Federation. IDF Diabetes Atlas 9th Edition 2019. Available online: https://www.diabetesatlas.org/en/(accessed on 12 December 2020).
- 16. Wu, L.; Fernandez-Loaiza, P.; Sauma, J.; Hernandez-Bogantes, E.; Masis, M. Classification of diabetic retinopathy and diabetic macular edema. *World J. Diabetes* 2013, *4*, 290–294. [CrossRef]
- 17. Cheung, N.; Mitchell, P.; Wong, T.Y. Diabetic retinopathy. Lancet 2010, 376, 124–136. [CrossRef]
- 18. Duh, E.J.; Sun, J.K.; Stitt, A.W. Diabetic retinopathy: Current understanding, mechanisms, and treatment strategies. *JCI Insight* **2017**, 2. [CrossRef]
- Scanlon, G.; Connell, P.; Ratzlaff, M.; Foerg, B.; McCartney, D.; Murphy, A.; O'Connor, K.; Loughman, J. Macular Pigment Optical Density Is Lower in Type 2 Diabetes, Compared with Type 1 Diabetes and Normal Controls. *Retina* 2015, 35, 1808–1816. [CrossRef] [PubMed]
- 20. Kowluru, R.A.; Chan, P.S. Oxidative stress and diabetic retinopathy. Exp. Diabetes Res. 2007, 2007, 43603. [CrossRef]
- 21. Simo, R.; Stitt, A.W.; Gardner, T.W. Neurodegeneration in diabetic retinopathy: Does it really matter? *Diabetologia* 2018, 61, 1902–1912. [CrossRef]
- 22. Simo, R.; Hernandez, C.; European Consortium for the Early Treatment of Diabetic Retinopathy. Neurodegeneration in the diabetic eye: New insights and therapeutic perspectives. *Trends Endocrinol. Metab.* **2014**, *25*, 23–33. [CrossRef]
- 23. Bek, T. Diameter Changes of Retinal Vessels in Diabetic Retinopathy. Curr. Diab. Rep. 2017, 17, 82. [CrossRef]
- 24. Gardner, T.W.; Davila, J.R. The neurovascular unit and the pathophysiologic basis of diabetic retinopathy. *Graefes Arch. Clin. Exp. Ophthalmol.* **2017**, 255, 1–6. [CrossRef]
- 25. Scanlon, G.; McCartney, D.; Butler, J.S.; Loskutova, E.; Loughman, J. Identification of Surrogate Biomarkers for the Prediction of Patients at Risk of Low Macular Pigment in Type 2 Diabetes. *Curr. Eye Res.* **2019**, *44*, 1369–1380. [CrossRef] [PubMed]
- 26. Georgieva, E.; Ivanova, D.; Zhelev, Z.; Bakalova, R.; Gulubova, M.; Aoki, I. Mitochondrial Dysfunction and Redox Imbalance as a Diagnostic Marker of "Free Radical Diseases". *Anticancer Res.* **2017**, *37*, 5373–5381. [CrossRef]
- Bernstein, P.S.; Li, B.; Vachali, P.P.; Gorusupudi, A.; Shyam, R.; Henriksen, B.S.; Nolan, J.M. Lutein, zeaxanthin, and mesozeaxanthin: The basic and clinical science underlying carotenoid-based nutritional interventions against ocular disease. *Prog. Retin. Eye Res.* 2016, *50*, 34–66. [CrossRef]
- 28. Eisenhauer, B.; Natoli, S.; Liew, G.; Flood, V.M. Lutein and Zeaxanthin-Food Sources, Bioavailability and Dietary Variety in Age-Related Macular Degeneration Protection. *Nutrients* 2017, *9*, 120. [CrossRef]
- 29. Maoka, T. Carotenoids as natural functional pigments. J. Nat. Med. 2020, 74, 1–16. [CrossRef]
- 30. Rao, A.V.; Rao, L.G. Carotenoids and human health. *Pharmacol. Res.* 2007, 55, 207–216. [CrossRef] [PubMed]
- 31. Arunkumar, R.; Gorusupudi, A.; Bernstein, P.S. The macular carotenoids: A biochemical overview. *Biochim. Biophys. Acta Mol. Cell Biol. Lipids* **2020**, *1865*, 158617. [CrossRef]
- Age-Related Eye Disease Study 2 Research Group. Lutein + zeaxanthin and omega-3 fatty acids for age-related macular degeneration: The Age-Related Eye Disease Study 2 (AREDS2) randomized clinical trial. JAMA 2013, 309, 2005–2015. [CrossRef]
- 33. SanGiovanni, J.P.; Chew, E.Y.; Clemons, T.E.; Ferris, F.L., 3rd; Gensler, G.; Lindblad, A.S.; Milton, R.C.; Seddon, J.M.; Sperduto, R.D. The relationship of dietary carotenoid and vitamin A, E, and C intake with age-related macular degeneration in a case-control study: AREDS Report No. 22. Arch. Ophthalmol. 2007, 125, 1225–1232. [CrossRef]
- Chous, A.P.; Richer, S.P.; Gerson, J.D.; Kowluru, R.A. The Diabetes Visual Function Supplement Study (DiVFuSS). Br. J. Ophthalmol. 2016, 100, 227–234. [CrossRef]
- 35. Davey, P.G.; Henderson, T.; Lem, D.W.; Weis, R.; Amonoo-Monney, S.; Evans, D.W. Visual Function and Macular Carotenoid Changes in Eyes with Retinal Drusen-An Open Label Randomized Controlled Trial to Compare a Micronized Lipid-Based Carotenoid Liquid Supplementation and AREDS-2 Formula. *Nutrients* **2020**, *12*, 3271. [CrossRef]
- Berco, E.; Rappoport, D.; Pollack, A.; Kleinmann, G.; Greenwald, Y. Management of Diabetic Retinopathy and Other Ocular Complications in Type 1 Diabetes. In *Major Topics in Type 1 Diabetes*; IntechOpen: London, UK, 2015.
- Wilkinson, C.P.; Ferris, F.L., 3rd; Klein, R.E.; Lee, P.P.; Agardh, C.D.; Davis, M.; Dills, D.; Kampik, A.; Pararajasegaram, R.; Verdaguer, J.T.; et al. Proposed international clinical diabetic retinopathy and diabetic macular edema disease severity scales. *Ophthalmology* 2003, 110, 1677–1682. [CrossRef]
- Yonekawa, Y.; Modi, Y.S.; Kim, L.A.; Skondra, D.; Kim, J.E.; Wykoff, C.C. American Society of Retina Specialists Clinical Practice Guidelines: Management of Nonproliferative and Proliferative Diabetic Retinopathy Without Diabetic Macular Edema. J. Vitr. Dis. 2020, 4, 125–135. [CrossRef]
- Early Treatment Diabetic Retinopathy Study Research Group. Grading diabetic retinopathy from stereoscopic color fundus photographs–an extension of the modified Airlie House classification. ETDRS report number 10. Early Treatment Diabetic Retinopathy Study Research Group. Ophthalmology 1991, 98, 786–806.
- Ishibazawa, A.; De Pretto, L.R.; Alibhai, A.Y.; Moult, E.M.; Arya, M.; Sorour, O.; Mehta, N.; Baumal, C.R.; Witkin, A.J.; Yoshida, A.; et al. Retinal Nonperfusion Relationship to Arteries or Veins Observed on Widefield Optical Coherence Tomography Angiography in Diabetic Retinopathy. *Investig. Ophthalmol. Vis. Sci.* 2019, 60, 4310–4318. [CrossRef]
- 41. Acon, D.; Wu, L. Multimodal Imaging in Diabetic Macular Edema. Asia Pac. J. Ophthalmol. 2018, 7, 22–27. [CrossRef]

- 42. You, Q.S.; Bartsch, D.U.; Espina, M.; Alam, M.; Camacho, N.; Mendoza, N.; Freeman, W.R. Reproducibility of Macular Pigment Optical Density Measurement by Two-Wavelength Autofluorescence in a Clinical Setting. *Retina* 2016, 36, 1381–1387. [CrossRef]
- Bernstein, P.S.; Delori, F.C.; Richer, S.; van Kuijk, F.J.; Wenzel, A.J. The value of measurement of macular carotenoid pigment optical densities and distributions in age-related macular degeneration and other retinal disorders. *Vis. Res.* 2010, *50*, 716–728. [CrossRef]
- 44. Gruszecki, W.I.; Sielewiesiuk, J. Orientation of xanthophylls in phosphatidylcholine multibilayers. *Biochim. Biophys. Acta* **1990**, 1023, 405–412. [CrossRef]
- de Kinkelder, R.; van der Veen, R.L.; Verbaak, F.D.; Faber, D.J.; van Leeuwen, T.G.; Berendschot, T.T. Macular pigment optical density measurements: Evaluation of a device using heterochromatic flicker photometry. *Eye* 2011, 25, 105–112. [CrossRef] [PubMed]
- 46. Leung, I.Y. Macular pigment: New clinical methods of detection and the role of carotenoids in age-related macular degeneration. *Optometry* **2008**, *79*, 266–272. [CrossRef] [PubMed]
- Li, B.; George, E.W.; Rognon, G.T.; Gorusupudi, A.; Ranganathan, A.; Chang, F.Y.; Shi, L.; Frederick, J.M.; Bernstein, P.S. Imaging lutein and zeaxanthin in the human retina with confocal resonance Raman microscopy. *Proc. Natl. Acad. Sci. USA* 2020, 117, 12352–12358. [CrossRef] [PubMed]
- 48. Bone, R.A.; Landrum, J.T.; Hime, G.W.; Cains, A.; Zamor, J. Stereochemistry of the human macular carotenoids. *Investig. Ophthalmol. Vis. Sci.* **1993**, *34*, 2033–2040.
- 49. Scripsema, N.K.; Hu, D.N.; Rosen, R.B. Lutein, Zeaxanthin, and meso-Zeaxanthin in the Clinical Management of Eye Disease. J. Ophthalmol. 2015, 2015, 865179. [CrossRef]
- 50. Howells, O.; Eperjesi, F.; Bartlett, H. Measuring macular pigment optical density in vivo: A review of techniques. *Graefes Arch. Clin. Exp. Ophthalmol.* **2011**, 249, 315–347. [CrossRef]
- 51. Shyam, R.; Gorusupudi, A.; Nelson, K.; Horvath, M.P.; Bernstein, P.S. RPE65 has an additional function as the lutein to meso-zeaxanthin isomerase in the vertebrate eye. *Proc. Natl. Acad. Sci. USA* **2017**, *114*, 10882–10887. [CrossRef]
- 52. Bone, R.A.; Landrum, J.T.; Mayne, S.T.; Gomez, C.M.; Tibor, S.E.; Twaroska, E.E. Macular pigment in donor eyes with and without AMD: A case-control study. *Investig. Ophthalmol. Vis. Sci.* **2001**, *42*, 235–240.
- Gorusupudi, A.; Shyam, R.; Li, B.; Vachali, P.; Subhani, Y.K.; Nelson, K.; Bernstein, P.S. Developmentally Regulated Production of meso-Zeaxanthin in Chicken Retinal Pigment Epithelium/Choroid and Retina. *Investig. Ophthalmol. Vis. Sci.* 2016, 57, 1853–1861. [CrossRef]
- 54. Khachik, F.; de Moura, F.F.; Zhao, D.Y.; Aebischer, C.P.; Bernstein, P.S. Transformations of selected carotenoids in plasma, liver, and ocular tissues of humans and in nonprimate animal models. *Investig. Ophthalmol. Vis. Sci.* 2002, 43, 3383–3392.
- 55. Connor, W.E.; Duell, P.B.; Kean, R.; Wang, Y. The prime role of HDL to transport lutein into the retina: Evidence from HDLdeficient WHAM chicks having a mutant ABCA1 transporter. *Investig. Ophthalmol. Vis. Sci.* 2007, 48, 4226–4231. [CrossRef] [PubMed]
- 56. Nagao, A. Absorption and metabolism of dietary carotenoids. *BioFactors* 2011, 37, 83–87. [CrossRef] [PubMed]
- 57. Bone, R.A.; Davey, P.G.; Roman, B.O.; Evans, D.W. Efficacy of Commercially Available Nutritional Supplements: Analysis of Serum Uptake, Macular Pigment Optical Density and Visual Functional Response. *Nutrients* 2020, 12, 1321. [CrossRef] [PubMed]
- 58. Landrum, J.T.; Bone, R.A.; Joa, H.; Kilburn, M.D.; Moore, L.L.; Sprague, K.E. A one year study of the macular pigment: The effect of 140 days of a lutein supplement. *Exp. Eye Res.* **1997**, *65*, 57–62. [CrossRef] [PubMed]
- 59. Bone, R.A.; Landrum, J.T.; Cao, Y.; Howard, A.N.; Alvarez-Calderon, F. Macular pigment response to a supplement containing meso-zeaxanthin, lutein and zeaxanthin. *Nutr. Metab.* 2007, *4*, 12. [CrossRef]
- Akuffo, K.O.; Beatty, S.; Stack, J.; Dennison, J.; O'Regan, S.; Meagher, K.A.; Peto, T.; Nolan, J. Central Retinal Enrichment Supplementation Trials (CREST): Design and methodology of the CREST randomized controlled trials. *Ophthalmic Epidemiol.* 2014, 21, 111–123. [CrossRef]
- 61. Berendschot, T.T.; Goldbohm, R.A.; Klopping, W.A.; van de Kraats, J.; van Norel, J.; van Norren, D. Influence of lutein supplementation on macular pigment, assessed with two objective techniques. *Investig. Ophthalmol. Vis. Sci.* 2000, 41, 3322–3326.
- 62. Huang, Y.M.; Dou, H.L.; Huang, F.F.; Xu, X.R.; Zou, Z.Y.; Lin, X.M. Effect of supplemental lutein and zeaxanthin on serum, macular pigmentation, and visual performance in patients with early age-related macular degeneration. *Biomed. Res. Int.* 2015, 2015, 564738. [CrossRef]
- 63. Khachik, F.; de Moura, F.F.; Chew, E.Y.; Douglass, L.W.; Ferris, F.L., 3rd; Kim, J.; Thompson, D.J. The effect of lutein and zeaxanthin supplementation on metabolites of these carotenoids in the serum of persons aged 60 or older. *Investig. Ophthalmol. Vis. Sci.* 2006, 47, 5234–5242. [CrossRef]
- 64. Koh, H.H.; Murray, I.J.; Nolan, D.; Carden, D.; Feather, J.; Beatty, S. Plasma and macular responses to lutein supplement in subjects with and without age-related maculopathy: A pilot study. *Exp. Eye Res.* **2004**, *79*, 21–27. [CrossRef]
- 65. Ma, L.; Yan, S.F.; Huang, Y.M.; Lu, X.R.; Qian, F.; Pang, H.L.; Xu, X.R.; Zou, Z.Y.; Dong, P.C.; Xiao, X.; et al. Effect of lutein and zeaxanthin on macular pigment and visual function in patients with early age-related macular degeneration. *Ophthalmology* **2012**, *119*, 2290–2297. [CrossRef]
- 66. Richer, S.; Devenport, J.; Lang, J.C. LAST II: Differential temporal responses of macular pigment optical density in patients with atrophic age-related macular degeneration to dietary supplementation with xanthophylls. *Optometry* **2007**, *78*, 213–219. [CrossRef]

- Trieschmann, M.; Beatty, S.; Nolan, J.M.; Hense, H.W.; Heimes, B.; Austermann, U.; Fobker, M.; Pauleikhoff, D. Changes in macular pigment optical density and serum concentrations of its constituent carotenoids following supplemental lutein and zeaxanthin: The LUNA study. *Exp. Eye Res.* 2007, 84, 718–728. [CrossRef] [PubMed]
- Weigert, G.; Kaya, S.; Pemp, B.; Sacu, S.; Lasta, M.; Werkmeister, R.M.; Dragostinoff, N.; Simader, C.; Garhofer, G.; Schmidt-Erfurth, U.; et al. Effects of lutein supplementation on macular pigment optical density and visual acuity in patients with age-related macular degeneration. *Investig. Ophthalmol. Vis. Sci.* 2011, *52*, 8174–8178. [CrossRef]
- 69. Howells, O.; Eperjesi, F.; Bartlett, H. Improving the repeatability of heterochromatic flicker photometry for measurement of macular pigment optical density. *Graefes Arch. Clin. Exp. Ophthalmol.* 2013, 251, 871–880. [CrossRef]
- 70. Krinsky, N.I.; Johnson, E.J. Carotenoid actions and their relation to health and disease. *Mol. Asp. Med.* 2005, 26, 459–516. [CrossRef] [PubMed]
- 71. Junghans, A.; Sies, H.; Stahl, W. Macular pigments lutein and zeaxanthin as blue light filters studied in liposomes. *Arch. Biochem. Biophys.* 2001, 391, 160–164. [CrossRef]
- 72. Kijlstra, A.; Tian, Y.; Kelly, E.R.; Berendschot, T.T. Lutein: More than just a filter for blue light. *Prog. Retin. Eye Res.* **2012**, *31*, 303–315. [CrossRef] [PubMed]
- 73. Landrum, J.T.; Bone, R.A. *Mechanistic Evidence for Eye Disease and Carotenoids*; Krinsky, N.I., Mayne, S.T., Sies, H., Eds.; CRC Press: New York, NY, USA, 2004.
- 74. Li, S.Y.; Fu, Z.J.; Lo, A.C. Hypoxia-induced oxidative stress in ischemic retinopathy. *Oxid. Med. Cell Longev.* **2012**, 2012, 426769. [CrossRef]
- 75. Suarez-Berumen, K.; Davey, P.G. Macular Pigments Optical Density: A Review of Techniques of Measurements and Factors Influencing their Levels. *JSM Ophthalmol.* **2014**, *3*, 4.
- 76. Bartlett, H.; Eperjesi, F. Apparent motion photometry: Evaluation and reliability of a novel method for the measurement of macular pigment. *Br. J. Ophthalmol.* **2011**, *95*, 662–665. [CrossRef] [PubMed]
- Bartlett, H.; Howells, O.; Eperjesi, F. The role of macular pigment assessment in clinical practice: A review. *Clin. Exp. Optom.* 2010, 93, 300–308. [CrossRef]
- 78. Davey, P.G.; Alvarez, S.D.; Lee, J.Y. Macular pigment optical density: Repeatability, intereye correlation, and effect of ocular dominance. *Clin. Ophthalmol.* **2016**, *10*, 1671–1678. [CrossRef] [PubMed]
- 79. Moreland, J.D. Macular pigment assessment by motion photometry. Arch. Biochem. Biophys. 2004, 430, 143–148. [CrossRef]
- 80. Lee, B.B.; Martin, P.R.; Valberg, A. The physiological basis of heterochromatic flicker photometry demonstrated in the ganglion cells of the macaque retina. *J. Physiol.* **1988**, *404*, 323–347. [CrossRef] [PubMed]
- 81. Delori, F.C. Autofluorescence method to measure macular pigment optical densities fluorometry and autofluorescence imaging. *Arch. Biochem. Biophys.* **2004**, 430, 156–162. [CrossRef]
- Delori, F.C.; Goger, D.G.; Hammond, B.R.; Snodderly, D.M.; Burns, S.A. Macular pigment density measured by autofluorescence spectrometry: Comparison with reflectometry and heterochromatic flicker photometry. *J. Opt. Soc. Am. A Opt. Image Sci. Vis.* 2001, *18*, 1212–1230. [CrossRef] [PubMed]
- 83. Berendschot, T.T.; van Norren, D. Objective determination of the macular pigment optical density using fundus reflectance spectroscopy. *Arch. Biochem. Biophys.* 2004, 430, 149–155. [CrossRef]
- 84. Bernstein, P.S.; Yoshida, M.D.; Katz, N.B.; McClane, R.W.; Gellermann, W. Raman detection of macular carotenoid pigments in intact human retina. *Investig. Ophthalmol. Vis. Sci.* **1998**, *39*, 2003–2011.
- 85. Bartlett, H.; Stainer, L.; Singh, S.; Eperjesi, F.; Howells, O. Clinical evaluation of the MPS 9000 Macular Pigment Screener. *Br. J. Ophthalmol.* **2010**, *94*, 753–756. [CrossRef]
- Loughman, J.; Scanlon, G.; Nolan, J.M.; O'Dwyer, V.; Beatty, S. An evaluation of a novel instrument for measuring macular pigment optical density: The MPS 9000. Acta Ophthalmol. 2012, 90, e90–e97. [CrossRef] [PubMed]
- van der Veen, R.L.; Berendschot, T.T.; Hendrikse, F.; Carden, D.; Makridaki, M.; Murray, I.J. A new desktop instrument for measuring macular pigment optical density based on a novel technique for setting flicker thresholds. *Ophthalmic Physiol. Opt.* 2009, 29, 127–137. [CrossRef] [PubMed]
- 88. Bone, R.A.; Mukherjee, A. Innovative Troxler-free Measurement of Macular Pigment and Lens Density with Correction of the Former for the Aging Lens. *J. Biomed. Opt.* **2013**, *18*, 9. [CrossRef]
- Obana, A.; Gohto, Y.; Moriyama, T.; Seto, T.; Sasano, H.; Okazaki, S. Reliability of a commercially available heterochromatic flicker photometer, the MPS2, for measuring the macular pigment optical density of a Japanese population. *Jpn. J. Ophthalmol.* 2018, 62, 473–480. [CrossRef]
- Davey, P.G.; Ngo, A.; Cross, J.; Gierhart, D.L. Macular Pigment Reflectometry: Development and evaluation of a novel clinical device for rapid objective assessment of the macular carotenoids. In *Ophthalmic Technologies Xxix*; Manns, F., Soderberg, P.G., Ho, A., Eds.; Spie-Int Soc Optical Engineering: Bellingham, DC, USA, 2019; Volume 10858.
- 91. Huang, H.; Guan, C.; Ng, D.S.; Liu, X.; Chen, H. Macular Pigment Optical Density Measured by a Single Wavelength Reflection Photometry with and without Mydriasis. *Curr. Eye Res.* **2019**, *44*, 324–328. [CrossRef]
- 92. Kilbride, P.E.; Alexander, K.R.; Fishman, M.; Fishman, G.A. Human macular pigment assessed by imaging fundus reflectometry. *Vis. Res.* **1989**, *29*, 663–674. [CrossRef]
- 93. Sanabria, J.C.; Bass, J.; Spors, F.; Gierhart, D.L.; Davey, P.G. Measurement of Carotenoids in Perifovea using the Macular Pigment Reflectometer. J. Vis. Exp. 2020, 9. [CrossRef]

- 94. Dennison, J.L.; Stack, J.; Beatty, S.; Nolan, J.M. Concordance of macular pigment measurements obtained using customized heterochromatic flicker photometry, dual-wavelength autofluorescence, and single-wavelength reflectance. *Exp. Eye Res.* 2013, *116*, 190–198. [CrossRef]
- 95. Bernstein, P.S.; Zhao, D.Y.; Sharifzadeh, M.; Ermakov, I.V.; Gellermann, W. Resonance Raman measurement of macular carotenoids in the living human eye. *Arch. Biochem. Biophys.* **2004**, *430*, 163–169. [CrossRef] [PubMed]
- 96. Gellermann, W.; Ermakov, I.V.; Ermakova, M.R.; McClane, R.W.; Zhao, D.Y.; Bernstein, P.S. In vivo resonant Raman measurement of macular carotenoid pigments in the young and the aging human retina. *J. Opt. Soc. Am. A Opt. Image Sci. Vis.* **2002**, *19*, 1172–1186. [CrossRef]
- 97. Lapierre-Landry, M.; Carroll, J.; Skala, M.C. Imaging retinal melanin: A review of current technologies. *J. Biol. Eng.* **2018**, *12*, 29. [CrossRef]
- Yung, M.; Klufas, M.A.; Sarraf, D. Clinical applications of fundus autofluorescence in retinal disease. *Int. J. Retin. Vitr.* 2016, 2, 12. [CrossRef] [PubMed]
- 99. Moher, D.; Liberati, A.; Tetzlaff, J.; Altman, D.G.; Group, P. Preferred reporting items for systematic reviews and meta-analyses: The PRISMA statement. *J. Clin. Epidemiol.* **2009**, *62*, 1006–1012. [CrossRef] [PubMed]
- 100. Hooijmans, C.R.; Rovers, M.M.; de Vries, R.B.; Leenaars, M.; Ritskes-Hoitinga, M.; Langendam, M.W. SYRCLE's risk of bias tool for animal studies. *BMC Med. Res. Methodol.* **2014**, *14*, 43. [CrossRef]
- 101. Higgins, J.P.; Altman, D.G.; Gotzsche, P.C.; Juni, P.; Moher, D.; Oxman, A.D.; Savovic, J.; Schulz, K.F.; Weeks, L.; Sterne, J.A.; et al. The Cochrane Collaboration's tool for assessing risk of bias in randomised trials. *BMJ* **2011**, *343*, d5928. [CrossRef] [PubMed]
- 102. Arnal, E.; Miranda, M.; Johnsen-Soriano, S.; Alvarez-Nolting, R.; Diaz-Llopis, M.; Araiz, J.; Cervera, E.; Bosch-Morell, F.; Romero, F.J. Beneficial effect of docosahexanoic acid and lutein on retinal structural, metabolic, and functional abnormalities in diabetic rats. *Curr. Eye Res.* 2009, 34, 928–938. [CrossRef]
- 103. Kowluru, R.A.; Menon, B.; Gierhart, D.L. Beneficial effect of zeaxanthin on retinal metabolic abnormalities in diabetic rats. *Investig. Ophthalmol. Vis. Sci.* 2008, 49, 1645–1651. [CrossRef]
- 104. Kowluru, R.A.; Zhong, Q.; Santos, J.M.; Thandampallayam, M.; Putt, D.; Gierhart, D.L. Beneficial effects of the nutritional supplements on the development of diabetic retinopathy. *Nutr. Metab.* **2014**, *11*, 8. [CrossRef]
- 105. Muriach, M.; Bosch-Morell, F.; Alexander, G.; Blomhoff, R.; Barcia, J.; Arnal, E.; Almansa, I.; Romero, F.J.; Miranda, M. Lutein effect on retina and hippocampus of diabetic mice. *Free Radic. Biol. Med.* **2006**, *41*, 979–984. [CrossRef]
- 106. Sasaki, M.; Ozawa, Y.; Kurihara, T.; Kubota, S.; Yuki, K.; Noda, K.; Kobayashi, S.; Ishida, S.; Tsubota, K. Neurodegenerative influence of oxidative stress in the retina of a murine model of diabetes. *Diabetologia* **2010**, *53*, 971–979. [CrossRef]
- 107. Tang, L.; Zhang, Y.; Jiang, Y.; Willard, L.; Ortiz, E.; Wark, L.; Medeiros, D.; Lin, D. Dietary wolfberry ameliorates retinal structure abnormalities in db/db mice at the early stage of diabetes. *Exp. Biol. Med.* **2011**, *236*, 1051–1063. [CrossRef]
- 108. Yu, H.; Wark, L.; Ji, H.; Willard, L.; Jaing, Y.; Han, J.; He, H.; Ortiz, E.; Zhang, Y.; Medeiros, D.M.; et al. Dietary wolfberry upregulates carotenoid metabolic genes and enhances mitochondrial biogenesis in the retina of db/db diabetic mice. *Mol. Nutr. Food Res.* **2013**, *57*, 1158–1169. [CrossRef]
- 109. Brazionis, L.; Rowley, K.; Itsiopoulos, C.; O'Dea, K. Plasma carotenoids and diabetic retinopathy. *Br. J. Nutr.* **2009**, *101*, 270–277. [CrossRef] [PubMed]
- Cennamo, G.; Lanni, V.; Abbate, R.; Velotti, N.; Fossataro, F.; Sparnelli, F.; Romano, M.R.; de Crecchio, G.; Cennamo, G. The Relationship between Macular Pigment and Vessel Density in Patients with Type 1 Diabetes Mellitus. *Ophthalmic Res.* 2019, 61, 19–25. [CrossRef]
- 111. Davies, N.P.; Morland, A.B. Color matching in diabetes: Optical density of the crystalline lens and macular pigments. *Investig. Ophthalmol. Vis. Sci.* **2002**, *43*, 281–289.
- 112. Lima, V.C.; Rosen, R.B.; Maia, M.; Prata, T.S.; Dorairaj, S.; Farah, M.E.; Sallum, J. Macular pigment optical density measured by dual-wavelength autofluorescence imaging in diabetic and nondiabetic patients: A comparative study. *Investig. Ophthalmol. Vis. Sci.* 2010, *51*, 5840–5845. [CrossRef]
- 113. Mares, J.A.; LaRowe, T.L.; Snodderly, D.M.; Moeller, S.M.; Gruber, M.J.; Klein, M.L.; Wooten, B.R.; Johnson, E.J.; Chappell, R.J.; Group, C.M.P.S.; et al. Predictors of optical density of lutein and zeaxanthin in retinas of older women in the Carotenoids in Age-Related Eye Disease Study, an ancillary study of the Women's Health Initiative. *Am. J. Clin. Nutr.* 2006, 84, 1107–1122. [CrossRef]
- 114. She, C.Y.; Gu, H.; Xu, J.; Yang, X.F.; Ren, X.T.; Liu, N.P. Association of macular pigment optical density with early stage of non-proliferative diabetic retinopathy in Chinese patients with type 2 diabetes mellitus. *Int. J. Ophthalmol.* 2016, *9*, 1433–1438. [CrossRef] [PubMed]
- 115. Zagers, N.P.; Pot, M.C.; van Norren, D. Spectral and directional reflectance of the fovea in diabetes mellitus: Photoreceptor integrity, macular pigment and lens. *Vis. Res.* 2005, *45*, 1745–1753. [CrossRef]
- Hu, B.J.; Hu, Y.N.; Lin, S.; Ma, W.J.; Li, X.R. Application of Lutein and Zeaxanthin in nonproliferative diabetic retinopathy. *Int. J. Ophthalmol.* 2011, 4, 303–306. [CrossRef] [PubMed]
- 117. Kowluru, R.A.; Kanwar, M.; Chan, P.S.; Zhang, J.P. Inhibition of retinopathy and retinal metabolic abnormalities in diabetic rats with AREDS-based micronutrients. *Arch. Ophthalmol.* 2008, *126*, 1266–1272. [CrossRef] [PubMed]
- Olivares, A.M.; Althoff, K.; Chen, G.F.; Wu, S.; Morrisson, M.A.; DeAngelis, M.M.; Haider, N. Animal Models of Diabetic Retinopathy. *Curr. Diab. Rep.* 2017, 17, 93. [CrossRef]

- 119. Rakieten, N.; Rakieten, M.L.; Nadkarni, M.R. Studies on the diabetogenic action of streptozotocin (NSC-37917). *Cancer Chemother. Rep.* **1963**, *29*, 91–98. [PubMed]
- 120. Robinson, R.; Barathi, V.A.; Chaurasia, S.S.; Wong, T.Y.; Kern, T.S. Update on animal models of diabetic retinopathy: From molecular approaches to mice and higher mammals. *Dis. Model. Mech.* **2012**, *5*, 444–456. [CrossRef] [PubMed]
- 121. Cobb, C.A.; Cole, M.P. Oxidative and nitrative stress in neurodegeneration. Neurobiol. Dis. 2015, 84, 4–21. [CrossRef]
- 122. Aslan, M.; Yucel, I.; Akar, Y.; Yucel, G.; Ciftcioglu, M.A.; Sanlioglu, S. Nitrotyrosine formation and apoptosis in rat models of ocular injury. *Free Radic. Res.* 2006, 40, 147–153. [CrossRef]
- 123. Toda, N.; Nakanishi-Toda, M. Nitric oxide: Ocular blood flow, glaucoma, and diabetic retinopathy. *Prog. Retin. Eye Res.* 2007, 26, 205–238. [CrossRef] [PubMed]
- 124. ZeaVision LLC. EyePromise DVS. Available online: http://www.eyepromise.com/doctors/products/eyepromise-dvs/?utm_ source=Website&utm_medium=Blog-Post&utm_campaign=Doctor-Blog&utm_content=Diabetes-Awareness-Series-3-Sept201 8 (accessed on 10 December 2020).
- 125. Kanwar, M.; Chan, P.S.; Kern, T.S.; Kowluru, R.A. Oxidative damage in the retinal mitochondria of diabetic mice: Possible protection by superoxide dismutase. *Investig. Ophthalmol. Vis. Sci.* 2007, *48*, 3805–3811. [CrossRef]
- 126. Kowluru, R.A.; Kowluru, A.; Mishra, M.; Kumar, B. Oxidative stress and epigenetic modifications in the pathogenesis of diabetic retinopathy. *Prog. Retin. Eye Res.* 2015, *48*, 40–61. [CrossRef]
- 127. Droge, W. Free radicals in the physiological control of cell function. Physiol. Rev. 2002, 82, 47–95. [CrossRef] [PubMed]
- 128. Halliwell, B. Biochemistry of oxidative stress. Biochem. Soc. Trans. 2007, 35, 1147–1150. [CrossRef]
- 129. Sena, L.A.; Chandel, N.S. Physiological roles of mitochondrial reactive oxygen species. Mol. Cell 2012, 48, 158–167. [CrossRef]
- Kowluru, R.; Kern, T.S.; Engerman, R.L. Abnormalities of retinal metabolism in diabetes or galactosemia. II. Comparison of gamma-glutamyl transpeptidase in retina and cerebral cortex, and effects of antioxidant therapy. *Curr. Eye Res.* 1994, 13, 891–896.
 [CrossRef] [PubMed]
- 131. Kowluru, R.A.; Kern, T.S.; Engerman, R.L. Abnormalities of retinal metabolism in diabetes or experimental galactosemia. IV. Antioxidant defense system. *Free Radic. Biol. Med.* **1997**, *22*, 587–592. [CrossRef]
- 132. Neelam, K.; Goenadi, C.J.; Lun, K.; Yip, C.C.; Au Eong, K.G. Putative protective role of lutein and zeaxanthin in diabetic retinopathy. *Br. J. Ophthalmol.* 2017, *101*, 551–558. [CrossRef] [PubMed]
- Izumi-Nagai, K.; Nagai, N.; Ohgami, K.; Satofuka, S.; Ozawa, Y.; Tsubota, K.; Umezawa, K.; Ohno, S.; Oike, Y.; Ishida, S. Macular pigment lutein is antiinflammatory in preventing choroidal neovascularization. *Arterioscler. Thromb. Vasc. Biol.* 2007, 27, 2555–2562. [CrossRef]
- 134. Sarıkaya, E.; Doğan, S. Glutathione Peroxidase in Health and Diseases. In *Glutathione System and Oxidative Stress in Health and Disease*; IntechOpen: London, UK, 2020.
- 135. Bian, Q.; Gao, S.; Zhou, J.; Qin, J.; Taylor, A.; Johnson, E.J.; Tang, G.; Sparrow, J.R.; Gierhart, D.; Shang, F. Lutein and zeaxanthin supplementation reduces photooxidative damage and modulates the expression of inflammation-related genes in retinal pigment epithelial cells. *Free Radic. Biol. Med.* 2012, *53*, 1298–1307. [CrossRef]
- 136. Li, S.Y.; Fung, F.K.; Fu, Z.J.; Wong, D.; Chan, H.H.; Lo, A.C. Anti-inflammatory effects of lutein in retinal ischemic/hypoxic injury: In vivo and in vitro studies. *Investig. Ophthalmol. Vis. Sci.* **2012**, *53*, 5976–5984. [CrossRef]
- 137. Tarr, J.M.; Kaul, K.; Chopra, M.; Kohner, E.M.; Chibber, R. Pathophysiology of diabetic retinopathy. *ISRN Ophthalmol.* 2013, 2013, 343560. [CrossRef] [PubMed]
- 138. Joussen, A.M.; Poulaki, V.; Le, M.L.; Koizumi, K.; Esser, C.; Janicki, H.; Schraermeyer, U.; Kociok, N.; Fauser, S.; Kirchhof, B.; et al. A central role for inflammation in the pathogenesis of diabetic retinopathy. *FASEB J.* **2004**, *18*, 1450–1452. [CrossRef]
- 139. Chan, P.S.; Kanwar, M.; Kowluru, R.A. Resistance of retinal inflammatory mediators to suppress after reinstitution of good glycemic control: Novel mechanism for metabolic memory. *J. Diabetes Complicat.* **2010**, *24*, 55–63. [CrossRef]
- Kowluru, R.A.; Odenbach, S. Role of interleukin-1beta in the development of retinopathy in rats: Effect of antioxidants. *Investig.* Ophthalmol. Vis. Sci. 2004, 45, 4161–4166. [CrossRef]
- 141. Kowluru, R.A.; Koppolu, P.; Chakrabarti, S.; Chen, S. Diabetes-induced activation of nuclear transcriptional factor in the retina, and its inhibition by antioxidants. *Free Radic. Res.* 2003, *37*, 1169–1180. [CrossRef]
- 142. Abcouwer, S.F. Angiogenic Factors and Cytokines in Diabetic Retinopathy. J. Clin. Cell Immunol. 2013, 7 (Suppl. 1). [CrossRef]
- Klein, B.E.; Knudtson, M.D.; Tsai, M.Y.; Klein, R. The relation of markers of inflammation and endothelial dysfunction to the prevalence and progression of diabetic retinopathy: Wisconsin epidemiologic study of diabetic retinopathy. *Arch. Ophthalmol.* 2009, 127, 1175–1182. [CrossRef] [PubMed]
- 144. Schroder, S.; Palinski, W.; Schmid-Schonbein, G.W. Activated monocytes and granulocytes, capillary nonperfusion, and neovascularization in diabetic retinopathy. *Am. J. Pathol.* **1991**, *139*, 81–100. [PubMed]
- 145. Kowluru, R.A.; Mohammad, G.; Santos, J.M.; Tewari, S.; Zhong, Q. Interleukin-1beta and mitochondria damage, and the development of diabetic retinopathy. *J. Ocul. Biol. Dis. Inform.* **2011**, *4*, 3–9. [CrossRef]
- 146. Feit-Leichman, R.A.; Kinouchi, R.; Takeda, M.; Fan, Z.; Mohr, S.; Kern, T.S.; Chen, D.F. Vascular damage in a mouse model of diabetic retinopathy: Relation to neuronal and glial changes. *Investig. Ophthalmol. Vis. Sci.* 2005, 46, 4281–4287. [CrossRef] [PubMed]
- 147. Kern, T.S. Interrelationships between the Retinal Neuroglia and Vasculature in Diabetes. *Diabetes Metab. J.* **2014**, *38*, 163–170. [CrossRef]

- 148. Aiello, L.P.; Wong, J.S. Role of vascular endothelial growth factor in diabetic vascular complications. *Kidney Int. Suppl.* 2000, 77, S113–S119. [CrossRef]
- 149. Kern, T.S.; Engerman, R.L. Pharmacological inhibition of diabetic retinopathy: Aminoguanidine and aspirin. *Diabetes* **2001**, *50*, 1636–1642. [CrossRef]
- Kern, T.S.; Tang, J.; Mizutani, M.; Kowluru, R.A.; Nagaraj, R.H.; Romeo, G.; Podesta, F.; Lorenzi, M. Response of capillary cell death to aminoguanidine predicts the development of retinopathy: Comparison of diabetes and galactosemia. *Investig. Ophthalmol. Vis. Sci.* 2000, 41, 3972–3978.
- 151. Mizutani, M.; Kern, T.S.; Lorenzi, M. Accelerated death of retinal microvascular cells in human and experimental diabetic retinopathy. *J. Clin. Investig.* **1996**, *97*, 2883–2890. [CrossRef]
- 152. Curtis, T.M.; Gardiner, T.A.; Stitt, A.W. Microvascular lesions of diabetic retinopathy: Clues towards understanding pathogenesis? *Eye* **2009**, 23, 1496–1508. [CrossRef]
- 153. Kohzaki, K.; Vingrys, A.J.; Bui, B.V. Early inner retinal dysfunction in streptozotocin-induced diabetic rats. *Investig. Ophthalmol. Vis. Sci.* **2008**, *49*, 3595–3604. [CrossRef]
- 154. Fung, F.K.; Law, B.Y.; Lo, A.C. Lutein Attenuates Both Apoptosis and Autophagy upon Cobalt (II) Chloride-Induced Hypoxia in Rat Muller Cells. *PLoS ONE* 2016, *11*, e0167828. [CrossRef] [PubMed]
- 155. Li, S.Y.; Fu, Z.J.; Ma, H.; Jang, W.C.; So, K.F.; Wong, D.; Lo, A.C. Effect of lutein on retinal neurons and oxidative stress in a model of acute retinal ischemia/reperfusion. *Investig. Ophthalmol. Vis. Sci.* **2009**, *50*, 836–843. [CrossRef]
- 156. Dong, C.J.; Agey, P.; Hare, W.A. Origins of the electroretinogram oscillatory potentials in the rabbit retina. *Vis. Neurosci.* **2004**, *21*, 533–543. [CrossRef]
- 157. Hancock, H.A.; Kraft, T.W. Oscillatory potential analysis and ERGs of normal and diabetic rats. *Investig. Ophthalmol. Vis. Sci.* **2004**, 45, 1002–1008. [CrossRef]
- 158. Kizawa, J.; Machida, S.; Kobayashi, T.; Gotoh, Y.; Kurosaka, D. Changes of oscillatory potentials and photopic negative response in patients with early diabetic retinopathy. *Jpn. J. Ophthalmol.* **2006**, *50*, 367–373. [CrossRef] [PubMed]
- Yonemura, D.; Tsuzuki, K.; Aoki, T. Clinical importance of the oscillatory potential in the human ERG. *Acta Ophthalmol. Suppl.* 1962, 40 (Suppl. 70), 115–123. [CrossRef]
- 160. Binder, D.K.; Scharfman, H.E. Brain-derived neurotrophic factor. Growth Factors 2004, 22, 123–131. [CrossRef]
- 161. Martin, P.M.; Roon, P.; Van Ells, T.K.; Ganapathy, V.; Smith, S.B. Death of retinal neurons in streptozotocin-induced diabetic mice. *Investig. Ophthalmol. Vis. Sci.* 2004, 45, 3330–3336. [CrossRef]
- 162. Kern, T.S.; Barber, A.J. Retinal ganglion cells in diabetes. J. Physiol. 2008, 586, 4401–4408. [CrossRef]
- 163. Seki, M.; Tanaka, T.; Nawa, H.; Usui, T.; Fukuchi, T.; Ikeda, K.; Abe, H.; Takei, N. Involvement of brain-derived neurotrophic factor in early retinal neuropathy of streptozotocin-induced diabetes in rats: Therapeutic potential of brain-derived neurotrophic factor for dopaminergic amacrine cells. *Diabetes* 2004, 53, 2412–2419. [CrossRef] [PubMed]
- 164. Xue, C.; Rosen, R.; Jordan, A.; Hu, D.N. Management of Ocular Diseases Using Lutein and Zeaxanthin: What Have We Learned from Experimental Animal Studies? *J. Ophthalmol.* **2015**, 2015, 523027. [CrossRef]
- 165. Li, B.; Vachali, P.P.; Gorusupudi, A.; Shen, Z.; Sharifzadeh, H.; Besch, B.M.; Nelson, K.; Horvath, M.M.; Frederick, J.M.; Baehr, W.; et al. Inactivity of human beta,beta-carotene-9',10'-dioxygenase (BCO2) underlies retinal accumulation of the human macular carotenoid pigment. *Proc. Natl. Acad. Sci. USA* 2014, 111, 10173–10178. [CrossRef] [PubMed]
- 166. Kowluru, R.A.; Zhong, Q. Beyond AREDS: Is there a place for antioxidant therapy in the prevention/treatment of eye disease? Investig. Ophthalmol. Vis. Sci. 2011, 52, 8665–8671. [CrossRef]
- Daley, M.L.; Watzke, R.C.; Riddle, M.C. Early loss of blue-sensitive color vision in patients with type I diabetes. *Diabetes Care* 1987, 10, 777–781. [CrossRef] [PubMed]
- Han, Y.; Adams, A.J.; Bearse, M.A., Jr.; Schneck, M.E. Multifocal electroretinogram and short-wavelength automated perimetry measures in diabetic eyes with little or no retinopathy. *Arch. Ophthalmol.* 2004, 122, 1809–1815. [CrossRef] [PubMed]
- 169. Jackson, G.R.; Barber, A.J. Visual dysfunction associated with diabetic retinopathy. Curr. Diab. Rep. 2010, 10, 380–384. [CrossRef]
- 170. Takahashi, H.; Chihara, E. Impact of diabetic retinopathy on quantitative retinal nerve fiber layer measurement and glaucoma screening. *Investig. Ophthalmol. Vis. Sci.* 2008, 49, 687–692. [CrossRef] [PubMed]
- 171. van Dijk, H.W.; Kok, P.H.; Garvin, M.; Sonka, M.; Devries, J.H.; Michels, R.P.; van Velthoven, M.E.; Schlingemann, R.O.; Verbraak, F.D.; Abramoff, M.D. Selective loss of inner retinal layer thickness in type 1 diabetic patients with minimal diabetic retinopathy. *Investig. Ophthalmol. Vis. Sci.* 2009, 50, 3404–3409. [CrossRef]
- 172. van Dijk, H.W.; Verbraak, F.D.; Kok, P.H.; Garvin, M.K.; Sonka, M.; Lee, K.; Devries, J.H.; Michels, R.P.; van Velthoven, M.E.; Schlingemann, R.O.; et al. Decreased retinal ganglion cell layer thickness in patients with type 1 diabetes. *Investig. Ophthalmol. Vis. Sci.* 2010, *51*, 3660–3665. [CrossRef] [PubMed]
- 173. Greenstein, V.C.; Hood, D.C.; Ritch, R.; Steinberger, D.; Carr, R.E. S (blue) cone pathway vulnerability in retinitis pigmentosa, diabetes and glaucoma. *Investig. Ophthalmol. Vis. Sci.* **1989**, *30*, 1732–1737.
- 174. Johnson, E.J.; Avendano, E.E.; Mohn, E.S.; Raman, G. The association between macular pigment optical density and visual function outcomes: A systematic review and meta-analysis. *Eye* **2020**, *35*, 1620–1628. [CrossRef]
- 175. Lem, D.W.; Gierhart, D.L.; Davey, P.G. Carotenoids in the Management of Glaucoma: A Systematic Review of the Evidence. *Nutrients* **2021**, *13*, 1949. [CrossRef] [PubMed]

- 176. Lem, D.W.; Gierhart, D.L.; Gunvant Davey, P. Management of Diabetic Eye Disease using Carotenoids and Nutrients. In *Antioxidants-Benefits, Sources, and Mechanisms of Action*; Waisundara, V.Y., Ed.; IntechOpen: London, UK, 2021.
- 177. Liu, R.; Wang, T.; Zhang, B.; Qin, L.; Wu, C.; Li, Q.; Ma, L. Lutein and zeaxanthin supplementation and association with visual function in age-related macular degeneration. *Investig. Ophthalmol. Vis. Sci.* **2014**, *56*, 252–258. [CrossRef]
- 178. Loughman, J.; Akkali, M.C.; Beatty, S.; Scanlon, G.; Davison, P.A.; O'Dwyer, V.; Cantwell, T.; Major, P.; Stack, J.; Nolan, J.M. The relationship between macular pigment and visual performance. *Vis. Res.* **2010**, *50*, 1249–1256. [CrossRef]
- 179. Loughman, J.; Nolan, J.M.; Beatty, S. Impact of dietary carotenoid deprivation on macular pigment and serum concentrations of lutein and zeaxanthin. *Br. J. Nutr.* 2012, *108*, 2102–2103. [CrossRef] [PubMed]
- Loughman, J.; Nolan, J.M.; Howard, A.N.; Connolly, E.; Meagher, K.; Beatty, S. The impact of macular pigment augmentation on visual performance using different carotenoid formulations. *Investig. Ophthalmol. Vis. Sci.* 2012, 53, 7871–7880. [CrossRef] [PubMed]
- Hammond, B.R., Jr.; Fletcher, L.M.; Elliott, J.G. Glare disability, photostress recovery, and chromatic contrast: Relation to macular pigment and serum lutein and zeaxanthin. *Investig. Ophthalmol. Vis. Sci.* 2013, 54, 476–481. [CrossRef] [PubMed]
- Hammond, B.R.; Fletcher, L.M.; Roos, F.; Wittwer, J.; Schalch, W. A double-blind, placebo-controlled study on the effects of lutein and zeaxanthin on photostress recovery, glare disability, and chromatic contrast. *Investig. Ophthalmol. Vis. Sci.* 2014, 55, 8583–8589.
 [CrossRef] [PubMed]
- Kleiner, R.C.; Enger, C.; Alexander, M.F.; Fine, S.L. Contrast sensitivity in age-related macular degeneration. *Arch. Ophthalmol.* 1988, 106, 55–57. [CrossRef]
- Nolan, J.M.; Loughman, J.; Akkali, M.C.; Stack, J.; Scanlon, G.; Davison, P.; Beatty, S. The impact of macular pigment augmentation on visual performance in normal subjects: COMPASS. *Vis. Res.* 2011, *51*, 459–469. [CrossRef] [PubMed]
- 185. Almasieh, M.; Wilson, A.M.; Morquette, B.; Cueva Vargas, J.L.; Di Polo, A. The molecular basis of retinal ganglion cell death in glaucoma. *Prog. Retin. Eye Res.* 2012, *31*, 152–181. [CrossRef]
- 186. Pinazo-Durán, M.D.; Zanón-Moreno, V.; Gallego-Pinazo, R.; García-Medina, J.J. Chapter 6-Oxidative stress and mitochondrial failure in the pathogenesis of glaucoma neurodegeneration. In *Progress in Brain Research*; Bagetta, G., Nucci, C., Eds.; Elsevier: Amsterdam, The Netherlands, 2015; Volume 220, pp. 127–153.
- 187. Stringham, J.M.; O'Brien, K.J.; Stringham, N.T. Contrast Sensitivity and Lateral Inhibition Are Enhanced With Macular Carotenoid Supplementation. *Investig. Ophthalmol. Vis. Sci.* 2017, *58*, 2291–2295. [CrossRef]
- 188. Jackson, G.R.; Scott, I.U.; Quillen, D.A.; Walter, L.E.; Gardner, T.W. Inner retinal visual dysfunction is a sensitive marker of non-proliferative diabetic retinopathy. *Br. J. Ophthalmol.* **2012**, *96*, 699–703. [CrossRef]
- Johnson, E.J.; Hammond, B.R.; Yeum, K.J.; Qin, J.; Wang, X.D.; Castaneda, C.; Snodderly, D.M.; Russell, R.M. Relation among serum and tissue concentrations of lutein and zeaxanthin and macular pigment density. *Am. J. Clin. Nutr.* 2000, 71, 1555–1562. [CrossRef] [PubMed]
- 190. Hammond, B.R., Jr.; Ciulla, T.A.; Snodderly, D.M. Macular pigment density is reduced in obese subjects. *Investig. Ophthalmol. Vis. Sci.* **2002**, *43*, 47–50.
- Thomson, L.R.; Toyoda, Y.; Langner, A.; Delori, F.C.; Garnett, K.M.; Craft, N.; Nichols, C.R.; Cheng, K.M.; Dorey, C.K. Elevated retinal zeaxanthin and prevention of light-induced photoreceptor cell death in quail. *Investig. Ophthalmol. Vis. Sci.* 2002, 43, 3538–3549. [CrossRef]
- 192. Nolan, J.; O'Donovan, O.; Kavanagh, H.; Stack, J.; Harrison, M.; Muldoon, A.; Mellerio, J.; Beatty, S. Macular pigment and percentage of body fat. *Investig. Ophthalmol. Vis. Sci.* 2004, 45, 3940–3950. [CrossRef]
- 193. Wang, W.; Connor, S.L.; Johnson, E.J.; Klein, M.L.; Hughes, S.; Connor, W.E. Effect of dietary lutein and zeaxanthin on plasma carotenoids and their transport in lipoproteins in age-related macular degeneration. Am. J. Clin. Nutr. 2007, 85, 762–769. [CrossRef]
- 194. Lim, C.; Kim, D.-w.; Sim, T.; Hoang, N.H.; Lee, J.W.; Lee, E.S.; Youn, Y.S.; Oh, K.T. Preparation and characterization of a lutein loading nanoemulsion system for ophthalmic eye drops. *J. Drug Deliv. Sci. Technol.* **2016**, *36*, 168–174. [CrossRef]
- 195. Broekmans, W.M.; Berendschot, T.T.; Klopping-Ketelaars, I.A.; de Vries, A.J.; Goldbohm, R.A.; Tijburg, L.B.; Kardinaal, A.F.; van Poppel, G. Macular pigment density in relation to serum and adipose tissue concentrations of lutein and serum concentrations of zeaxanthin. *Am. J. Clin. Nutr.* **2002**, *76*, 595–603. [CrossRef]
- 196. Loane, E.; Nolan, J.M.; Beatty, S. The respective relationships between lipoprotein profile, macular pigment optical density, and serum concentrations of lutein and zeaxanthin. *Investig. Ophthalmol. Vis. Sci.* **2010**, *51*, 5897–5905. [CrossRef]
- Goldberg, I.J. Clinical review 124: Diabetic dyslipidemia: Causes and consequences. J. Clin. Endocrinol. Metab. 2001, 86, 965–971. [CrossRef] [PubMed]
- 198. Al-Aubaidy, H.A.; Jelinek, H.F. Oxidative DNA damage and obesity in type 2 diabetes mellitus. *Eur. J. Endocrinol.* **2011**, 164, 899–904. [CrossRef]
- Castro, A.M.; Macedo-de la Concha, L.E.; Pantoja-Meléndez, C.A. Low-grade inflammation and its relation to obesity and chronic degenerative diseases. *Rev. Médica Hosp. Gen. México* 2017, 80, 101–105. [CrossRef]
- Fernandez-Sanchez, A.; Madrigal-Santillan, E.; Bautista, M.; Esquivel-Soto, J.; Morales-Gonzalez, A.; Esquivel-Chirino, C.; Durante-Montiel, I.; Sanchez-Rivera, G.; Valadez-Vega, C.; Morales-Gonzalez, J.A. Inflammation, oxidative stress, and obesity. *Int. J. Mol. Sci.* 2011, *12*, 3117–3132. [CrossRef] [PubMed]
- 201. Kwon, H.; Pessin, J.E. Adipokines mediate inflammation and insulin resistance. Front. Endocrinol. 2013, 4, 71. [CrossRef]

- Nieves, D.J.; Cnop, M.; Retzlaff, B.; Walden, C.E.; Brunzell, J.D.; Knopp, R.H.; Kahn, S.E. The atherogenic lipoprotein profile associated with obesity and insulin resistance is largely attributable to intra-abdominal fat. *Diabetes* 2003, 52, 172–179. [CrossRef]
- Savini, I.; Catani, M.V.; Evangelista, D.; Gasperi, V.; Avigliano, L. Obesity-associated oxidative stress: Strategies finalized to improve redox state. *Int. J. Mol. Sci.* 2013, 14, 10497–10538. [CrossRef] [PubMed]
- Tilg, H.; Moschen, A.R. Adipocytokines: Mediators linking adipose tissue, inflammation and immunity. *Nat. Rev. Immunol.* 2006, 6, 772–783. [CrossRef] [PubMed]
- Scanlon, G.; Loughman, J.; Farrell, D.; McCartney, D. A review of the putative causal mechanisms associated with lower macular pigment in diabetes mellitus. *Nutr. Res. Rev.* 2019, 32, 247–264. [CrossRef] [PubMed]
- 206. van Het Hof, K.H.; West, C.E.; Weststrate, J.A.; Hautvast, J.G. Dietary factors that affect the bioavailability of carotenoids. *J. Nutr.* **2000**, *130*, 503–506. [CrossRef]
- 207. Nolan, J.M.; Feeney, J.; Kenny, R.A.; Cronin, H.; O'Regan, C.; Savva, G.M.; Loughman, J.; Finucane, C.; Connolly, E.; Meagher, K.; et al. Education is positively associated with macular pigment: The Irish Longitudinal Study on Ageing (TILDA). *Investig. Ophthalmol. Vis. Sci.* 2012, 53, 7855–7861. [CrossRef]
- 208. Bovier, E.R.; Lewis, R.D.; Hammond, B.R., Jr. The relationship between lutein and zeaxanthin status and body fat. *Nutrients* 2013, *5*, 750–757. [CrossRef]
- 209. Bohn, T. Bioavailability of non-provitamin A carotenoids. Curr. Nutr. Food Sci. 2008, 240–258. [CrossRef]
- Bray, G.A.; Nielsen, S.J.; Popkin, B.M. Consumption of high-fructose corn syrup in beverages may play a role in the epidemic of obesity. Am. J. Clin. Nutr. 2004, 79, 537–543. [CrossRef]
- Gross, L.S.; Li, L.; Ford, E.S.; Liu, S. Increased consumption of refined carbohydrates and the epidemic of type 2 diabetes in the United States: An ecologic assessment. *Am. J. Clin. Nutr.* 2004, *79*, 774–779. [CrossRef]
- Ludwig, D.S.; Majzoub, J.A.; Al-Zahrani, A.; Dallal, G.E.; Blanco, I.; Roberts, S.B. High glycemic index foods, overeating, and obesity. *Pediatrics* 1999, 103, E26. [CrossRef] [PubMed]
- 213. Marshall, J.A.; Hamman, R.F.; Baxter, J. High-fat, low-carbohydrate diet and the etiology of non-insulin-dependent diabetes mellitus: The San Luis Valley Diabetes Study. *Am. J. Epidemiol.* **1991**, *134*, 590–603. [CrossRef]
- 214. Ranard, K.M.; Jeon, S.; Mohn, E.S.; Griffiths, J.C.; Johnson, E.J.; Erdman, J.W., Jr. Dietary guidance for lutein: Consideration for intake recommendations is scientifically supported. *Eur. J. Nutr.* **2017**, *56*, 37–42. [CrossRef]
- 215. Abdel-Aal, E.S.; Akhtar, H.; Zaheer, K.; Ali, R. Dietary sources of lutein and zeaxanthin carotenoids and their role in eye health. *Nutrients* **2013**, *5*, 1169–1185. [CrossRef] [PubMed]
- 216. Djuric, Z.; Ren, J.; Blythe, J.; VanLoon, G.; Sen, A. A Mediterranean dietary intervention in healthy American women changes plasma carotenoids and fatty acids in distinct clusters. *Nutr. Res.* **2009**, *29*, 156–163. [CrossRef]
- Marhuenda-Munoz, M.; Hurtado-Barroso, S.; Tresserra-Rimbau, A.; Lamuela-Raventos, R.M. A review of factors that affect carotenoid concentrations in human plasma: Differences between Mediterranean and Northern diets. *Eur. J. Clin. Nutr.* 2019, 72, 18–25. [CrossRef]
- 218. Stringham, J.M.; Johnson, E.J.; Hammond, B.R. Lutein across the Lifespan: From Childhood Cognitive Performance to the Aging Eye and Brain. *Curr. Dev. Nutr.* **2019**, *3*, nzz066. [CrossRef]
- US Department of Agriculture; Agricultural Research Service; Library, N.D. USDA National Nutrient Database for Standard Reference. Available online: https://www.ars.usda.gov/northeast-area/beltsville-md-bhnrc/beltsville-human-nutrition-research-center/methods-and-application-of-food-composition-laboratory (accessed on 10 April 2021).
- 220. Wilson, L.M.; Tharmarajah, S.; Jia, Y.; Semba, R.D.; Schaumberg, D.A.; Robinson, K.A. The Effect of Lutein/Zeaxanthin Intake on Human Macular Pigment Optical Density: A Systematic Review and Meta-Analysis. *Adv. Nutr.* **2021**. [CrossRef]
- 221. Donoso, A.; Gonzalez-Duran, J.; Munoz, A.A.; Gonzalez, P.A.; Agurto-Munoz, C. Therapeutic uses of natural astaxanthin: An evidence-based review focused on human clinical trials. *Pharmacol. Res.* **2021**, *166*, 105479. [CrossRef] [PubMed]
- 222. Fakhri, S.; Abbaszadeh, F.; Dargahi, L.; Jorjani, M. Astaxanthin: A mechanistic review on its biological activities and health benefits. *Pharmacol. Res.* 2018, 136, 1–20. [CrossRef]
- 223. Giannaccare, G.; Pellegrini, M.; Senni, C.; Bernabei, F.; Scorcia, V.; Cicero, A.F.G. Clinical Applications of Astaxanthin in the Treatment of Ocular Diseases: Emerging Insights. *Mar. Drugs* **2020**, *18*, 239. [CrossRef] [PubMed]
- 224. Saito, M.; Yoshida, K.; Saito, W.; Fujiya, A.; Ohgami, K.; Kitaichi, N.; Tsukahara, H.; Ishida, S.; Ohno, S. Astaxanthin increases choroidal blood flow velocity. *Graefes Arch. Clin. Exp. Ophthalmol.* **2012**, *250*, 239–245. [CrossRef]