



# **Case Report: Post-Partum Complications of** *NFk***B1 Deficiency Underscore a Need to Better Understand Primary Immunodeficiency Management During Pregnancy**

### OPEN ACCESS

#### Edited by:

Stephen Jolles, University Hospital of Wales, United Kingdom

#### Reviewed by:

Daniele Zama, Sant'Orsola-Malpighi Polyclinic, Italy Hilary J. Longhurst, Auckland District Health Board, New Zealand

#### \*Correspondence:

Nicholas L. Rider nlrider@bcm.edu

<sup>†</sup>Deceased

<sup>‡</sup>These authors share senior authorship

#### Specialty section:

This article was submitted to Pediatric Immunology, a section of the journal Frontiers in Pediatrics

Received: 31 December 2020 Accepted: 14 June 2021 Published: 07 July 2021

#### Citation:

Nguyen D-TI, Grimes A, Mahoney D, Faro S, Shearer WT, Miller AL and Rider NL (2021) Case Report: Post-Partum Complications of NFκB1 Deficiency Underscore a Need to Better Understand Primary Immunodeficiency Management During Pregnancy. Front. Pediatr. 9:648022. doi: 10.3389/fped.2021.648022 <sup>1</sup> Department of Pediatrics, Baylor College of Medicine, Houston, TX, United States, <sup>2</sup> Section of Hematology and Oncology, Baylor College of Medicine and Texas Children's Hospital, Houston, TX, United States, <sup>3</sup> Department of Obstetrics and Gynecology, Women's Hospital of Texas, Houston, TX, United States, <sup>4</sup> Section of Immunology, Allergy and Retrovirology, William T. Shearer Center for Human Immunobiology, Texas Children's Hospital, Baylor College of Medicine, Houston, TX, United States, <sup>5</sup> Department of Pediatrics, University of Texas Medical Branch, Galveston, TX, United States

Diem-Tran I. Nguyen<sup>1</sup>, Amanda Grimes<sup>2</sup>, Donald Mahoney<sup>2</sup>, Sebastian Faro<sup>3</sup>,

William T. Shearer<sup>4†</sup>, Aaron L. Miller<sup>5‡</sup> and Nicholas L. Rider<sup>4\*‡</sup>

Nuclear factor  $\kappa$ appa-B (NF $\kappa$ B) is a family of transcription factors involved in regulating inflammation and immunity. Mutations in the *NF\kappaB1* pathway are associated with primary immune defects and underlie the most common monogenic etiology of common variable immunodeficiency (CVID). However, little is known about how *NF\kappaB1* defects or primary immunodeficiency (PID) complicate pregnancy. We present a previously healthy 34-year-old patient who suffered from poor wound healing and sterile sepsis during the post-partum period of each of her three pregnancies. She was otherwise asymptomatic, but her daughter developed Evans Syndrome (ES) with hypogammaglobulinemia prompting expanded genetic testing which revealed a novel monoallelic variant in *NF\kappaB1*. This case highlights that pregnancy-related complications of PID can be difficult to recognize and may portend adverse patient outcomes. For these reasons, guidance regarding diagnosis and management of women of childbearing age with PID is warranted.

Keywords: NFkB1, inborn errors of immunity, primary immunodeficiencies, pregnancy, pregnancy complications

## INTRODUCTION

Nuclear factor  $\kappa$ -B (NF $\kappa$ B) is a family of transcription factors involved in the regulation of numerous cellular pathways that mediate inflammation (1) and immunity (2). The NF $\kappa$ B pathway plays an important role in both adaptive and innate immunity including hematopoiesis, lymphoid organogenesis, and cellular signaling in response to pathogen recognition (2). Derangement of the NF $\kappa$ B pathway has been associated with several immunodeficiences (3–9). Specifically, truncating, missense, and deletions within *NF\kappaB1* have been implicated as the most common monogenic etiology of common variable immunodeficiency (CVID), accounting for 4% (16/390) cases in a large European cohort (10). These mutations result in heterozygous loss-of-function variants

1

leading to  $NF\kappa B1$  haploinsufficiency. Among patients with  $NF\kappa B1$  haploinsufficiency there is a wide phenotypic spectrum with variable expressivity even within the same family unit (10). Clinical presentations may include recurrent infections, autoimmune disease, and malignancy; in particular, Evans Syndrome (ES) should trigger concern for NFkB1-related disease (11–13). Notably, the phenotypic features continue to evolve as a description of recurrent necrotizing cellulitis following a dental procedure has just been described within the spectrum of NFkB1 deficiency (14).

Despite tremendous advancements in understanding the biology and management of primary immunodeficiency (PID) relatively few reports focus on how PID manifests in or complicates pregnancy. In a study surveying 590 women with primary humoral immune deficiency, only 15% were diagnosed prior to their first pregnancy (15). This study suggests that the majority of women lack a diagnosis of PID prior to pregnancy and thereby may have hidden health risks unbeknownst to them and their healthcare providers. This could lead to suboptimal outcomes. For example, a Czech study found that patients with CVID were more likely to suffer from vaginal bleeding, preeclampsia, eclampsia, preterm labor, and were more likely to deliver low birth weight babies than the general population (16). Another study found that patients with CVID have increased risk of fetal loss (15). Additionally, pregnant patients with PID may warrant altered treatment regimens. In a study examining CVID, IgG replacement therapy was often increased during pregnancy to not only protect a mother but also her fetus with transplacental IgG (15).

Here, we report a patient with  $NF\kappa B1$  deficiency who suffered sepsis and impaired wound healing during each of her three pregnancies. Our patient's first daughter developed ES and was diagnosed with  $NF\kappa B1$  deficiency leading to the mother's diagnosis. To the best of our knowledge, there are no documented cases of  $NF\kappa B1$  deficiency presenting during pregnancy. This case of familial  $NF\kappa B1$  deficiency underscores risks associated with PID and adds to the literature regarding unique concerns related to pregnancy among PID patients.

## MATERIALS AND METHODS

# Patient Demographic and Clinical Information

We conducted a retrospective chart review of electronic medical records from outside facilities and Texas Children's Hospital in Houston. Our study was performed in accordance with a Baylor College of Medicine IRB-approved protocol (H-21453) and with the patient's consent.

#### Testing

Testing on the patient and her daughter included comprehensive lymphocyte phenotyping, proliferation studies, quantitative immunoglobulin measurement, and routine labs. Trio wholeexome sequencing (WES) was performed commercially by GeneDx, Inc. (Gaithersburg, MD) on the patient and patient's daughter.

## **Clinical and Molecular Findings**

The patient's high-level clinical course is shown in Figure 1. She is an otherwise healthy female, without significant prior infectious or inflammatory complications, who presented in her thirties with three post-partum episodes of sterile sepsis. She has not suffered infertility concerns or any pregnancy losses. Her first pregnancy resulted in spontaneous vaginal delivery but was complicated by fevers, rigors, and delirium, which seemed to improve with empiric IV antibiotics despite a nonrevealing infectious work-up. Her second pregnancy required emergent C-section for fetal distress due to nuchal cord and was complicated by culture-negative decompensated sepsis and acute renal failure which resolved fully. Furthermore, she had poor wound healing requiring surgical debridement and vacuumassisted closure. Her third pregnancy again required emergent C-section for pre-term premature rupture of membranes with subsequent sterile sepsis. Pelvic imaging suggested an abdominal wall abscess and exploratory laparotomy revealed necrosis of the uterus (Figure 2), requiring total hysterectomy. The patient has since fully recovered without subsequent medical concerns.

Our adult female patient was diagnosed with NFKB1 deficiency via expanded familial genetic testing (Trio WES) after molecular confirmation of her daughter's disease. Her extended family history was not suggestive of any parent or siblings with disease; however, her parents and siblings have thus far declined confirmatory testing. Further details about the patient's daughter and her initial clinical presentation prior to understanding the molecular cause was previously reported (17). The noted familial variant in our family is *NFkB1* (IVS2-2A>T; c.40-2A>T) which has not been previously reported, and was described as a variant of uncertain significance (VUS). The change is predicted to impair normal splicing of Exon 2. Given the daughter's presentation of ES and hypogammaglobulinemia in association with the NFkB1 variant without other notable findings on WES, plus appropriate familial segregation, we believe this variant has sufficient biological plausibility. Her unaffected father and siblings did not harbor the variant (Figure 3).

In addition to the dissimilar clinical features between mother and daughter in our family, laboratory findings were also notably different (**Table 1** and **Supplementary Table 1**, patient's daughter from diagnosis at 4 years through 9 years) in that hypogammaglobinemia and cytopenias were noted in the daughter; whereas, the mother's laboratory features were largely normal (**Table 1**) with the exception of subnormal pneumococcal titers to 14 serotypes (data not shown). The mother does not have a known history of cytopenias; whereas, her daughter presented with ES. For example, the daughter's blood count at 4 years of age was notable for leukopenia and thrombocytopenia. Additionally, the mother has never displayed immunoglobulin deficiency or signs of lung disease on CT; while, the daughter requires IgG replacement therapy for hypogammaglobulinemia.

# DISCUSSION

In this study, we present a patient with  $NF\kappa B1$  haploinsufficiency whose disease was unmasked by pregnancy, resulting in poor

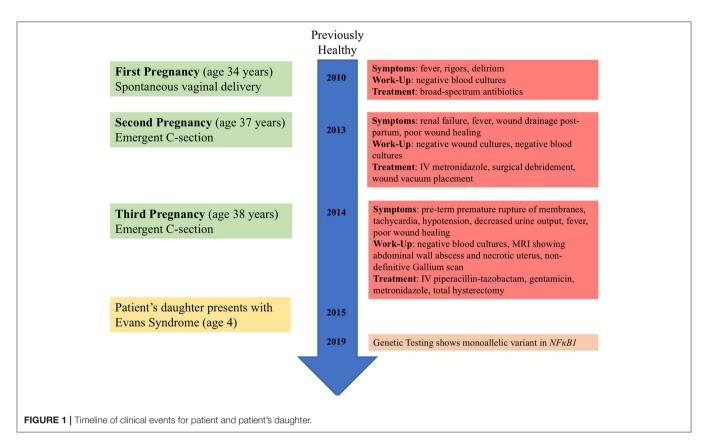

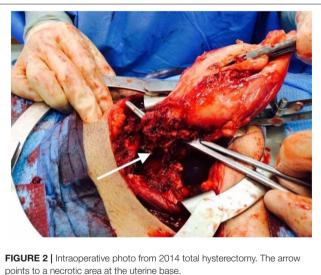

wound healing and sterile sepsis. Despite the severity of these complications, a clear immune defect was not discernable. However, the predicted pathologic variant with clear penetrance in the patient's child coupled with a well-described clinical heterogeneity of disease strongly argue in favor of *NFkB1*-related disease in our adult patient. This case highlights that complications of PID in pregnancy can be under-recognized and that unusual infectious or inflammatory complications should prompt consideration of PID within any clinical context. We

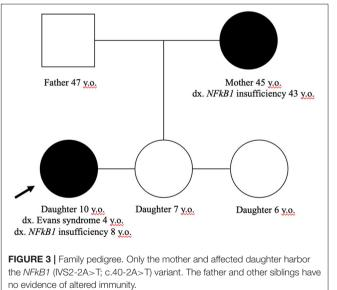

expect this description to enhance awareness about PID for healthcare providers in Obstetrics, Gynecology as well as any generalist or specialist who cares for women of child-bearing age. Furthermore, there remains little understanding of the relationship between pregnancy and immune homeostasis in patients with immunodeficiency.

While all forms of PID may impact pregnancy, NFkB1-related disease may have specific consequences. The NF $\kappa$ B pathway has

 TABLE 1 | Relevant immunologic findings for patient.

Laboratory parameter	Reference values	Patient (age 43 years)
WBC (×10^3/µl)	4.5–11	8.22
RBC (×10^6/µl)	4.2-5.4	5.08
Hgb (g/dl)	12–16	14.9
HCT (%)	36–46	42.9
Platelet (×10^3/µl)	150-450	195
ANC (×10^3/µl)	1.8–7.7	4.84
IgA (MG/DL)	66–295	52.7
IgG (MG/DL)	641-1,353	775
IgM (MG/DL)	40–80	72.4
Absolute lymph count (10^3/µl)	10^3/µl	2,706
CD3+T cell percent (%)	62–89	74.5
CD3+T cell number (10^3/µl)	551-2,500	2,017
CD3+CD4+percent (%)	32–70	39.8
CD3+CD4+number (10^3/µl)	246-1,811	1,077
CD3+CD8+percent (%)	7–35	28.3
CD3+CD8+number (10^3/µl)	65–850	766
CD19+B cell percent (%)	6–19	14.4
CD19+B cell number (10^3/µl)	38–487	390
CD3-CD56CD 16+percent (%)	2–23	10.8
CD3-CD56CD 16+number (10^3/µl)	45–406	292
Proliferation to mitogens and antigens	NA	Normal Relative to Control and Lab Standard

been reported to play different roles in pregnancy in the stages of implantation, maintenance, and labor (18). During implantation, NFκB is upregulated to expand the expression of inflammatory factors secreted by natural killer cells, decidual cells, and lymphocytes in the endometrium. These changes act to degrade the extracellular matrix and enable trophoblast invasion. The maintenance phase is characterized by the depletion of NFkB, which in turn results in reduced T-cell production of cytokines. This reduction in cytokines facilitates the immunosuppression required for maternal-fetal tolerance. In labor, increased NFkB influences the regulation of cytokines in the uterus, amniotic fluid, and placenta which result in inflammation, fetal membrane remodeling and cervical ripening, and uterine contraction. Our patient's monoallelic variant appears to have had the largest impact during the labor phase of her pregnancy. It is unclear if physiological processes of the other pregnancy stages are less affected by loss-of-function  $NF\kappa B1$  mutations or that specific mutations may dictate the timing and type of complications. In mouse models, inactivation of NFk B1 does not appear to impact fertility as knock-out mice were capable of reproducing normally (19, 20).

In addition,  $NF\kappa B1$  is implicated as a messenger of keratinocyte proliferation. One study examined the interplay between histone demethylase JMJD3 and NF $\kappa$ B in wound healing, and found impaired keratinocyte migration in NF $\kappa$ B-inactivated keratinocytes (21). This role of NF $\kappa$ B may explain why this patient presented with poor wound healing after multiple labor-intensive pregnancies, and had extended recovery time post-surgery with her Cesarean deliveries. Lastly, the recent

report of recurrent necrotizing cellulitis in a patient with *NFkB1* deficiency supports the notion that our patient and that patient reveal a previously under-reported feature of the phenotypic spectrum of this disease (14).

### CONCLUSIONS

Pregnancy-related complications of PID are underreported and underrecognized. Given the physiological demands of pregnancy, delivery and recovery, practitioners should maintain vigilance for inborn errors of immunity when women suffer unusual complications during this vulnerable time. Undiagnosed PID could portend adverse outcomes for women during pregnancy and delivery. Patients with known PID should receive coordinated care by an expert clinical immunologist and her obstetrician throughout gestation and following delivery. We believe this case of  $NF\kappa B1$  deficiency may offer insight into the presentation, complications and management of PID during pregnancy. Future considerations of guidance for women of childbearing age with PID are warranted in a systematic fashion.

## DATA AVAILABILITY STATEMENT

The original contributions presented in the study are included in the article/**Supplementary Material**, further inquiries can be directed to the corresponding author/s.

# ETHICS STATEMENT

The studies involving human participants were reviewed and approved by Baylor College of Medicine. Written informed consent to participate in this study was provided by the participants' legal guardian/next of kin. Written informed consent was obtained from the individual(s), and minor(s)' legal guardian/next of kin, for the publication of any potentially identifiable images or data included in this article.

# **AUTHOR CONTRIBUTIONS**

D-TN, AM, AG, DM, SF, and NR obtained and analyzed the clinical data. D-TN, AM, and NR wrote the manuscript. AM, AG, and DM aided with manuscript edits. SF contributed figures. WS provided initial care and evaluation of the family presented. All authors contributed to the article and approved the submitted version.

# ACKNOWLEDGMENTS

We would like to thank our patient and her daughter for allowing us to share our clinical findings with the medical community.

## SUPPLEMENTARY MATERIAL

The Supplementary Material for this article can be found online at: https://www.frontiersin.org/articles/10.3389/fped. 2021.648022/full#supplementary-material

# REFERENCES

- Liu T, Zhang L, Joo D, Sun S-C. NF-κB signaling in inflammation. Signal Transduct Target Ther. (2017) 2:17023. doi: 10.1038/sigtrans.2017.23
- Hayden MS, West AP, Ghosh S. NF-kappaB and the immune response. Oncogene. (2006) 25:6758–80. doi: 10.1038/sj.onc.1209943
- Zhang Q, Lenardo MJ, Baltimore D. 30 years of NF-κB: a blossoming of relevance to human pathobiology. *Cell.* (2017) 168:37–57. doi: 10.1016/j.cell.2016.12.012
- 4. Yoshioka T, Nishikomori R, Hara J, Okada K, Hashii Y, Okafuji I, et al. Autosomal dominant anhidrotic ectodermal dysplasia with immunodeficiency caused by a novel NFKBIA mutation, p.Ser36Tyr, presents with mild ectodermal dysplasia and non-infectious systemic inflammation. J Clin Immunol. (2013) 33:1165–74. doi: 10.1007/s10875-013-9924-z
- Mousallem T, Yang J, Urban TJ, Wang H, Adeli M, Parrott RE, et al. A nonsense mutation in IKBKB causes combined immunodeficiency. *Blood.* (2014) 124:2046–50. doi: 10.1182/blood-2014-04-571265
- Pannicke, U, Baumann B, Fuchs S, Henneke P, Rensing-Ehl A, Rizzi M, et al. Deficiency of innate and acquired immunity caused by an IKBKB mutation. *N Engl J Med.* (2013) 369:2504–14. doi: 10.1056/NEJMoa1309199
- Döffinger R, Smahi A, Bessia C, Geissmann F, Feinberg J, Durandy A, et al. X-linked anhidrotic ectodermal dysplasia with immunodeficiency is caused by impaired NF-kappaB signaling. *Nat Genet.* (2001) 27:277– 85. doi: 10.1038/85837
- Hoeger B, Serwas NK, Boztug K. Human NF-κB1 haploinsufficiency and epstein-barr virus-induced disease—molecular mechanisms and consequences. *Front Immunol.* (2018) 8:1978. doi: 10.3389/fimmu. 2017.01978
- Scott O, Roifman CM. NF-κB pathway and the Goldilocks principle: lessons from human disorders of immunity and inflammation. J Allergy Clin Immunol. (2019) 143:1688–701. doi: 10.1016/j.jaci.2019.03.016
- Tuijnenburg P, Allen HL, Burns SO, Greene D, Jansen MH, Staples E, et al. Loss-of-function nuclear factor κB subunit 1 (NFKB1) variants are the most common monogenic cause of common variable immunodeficiency in Europeans. J Allergy Clin Immunol. (2018) 142:1285–96. doi: 10.1016/j.jaci.2018.01.039
- Schröder C, Sogkas G, Fliegauf M, Dörk T, Liu D, Hanitsch LG, et al. Lateonset antibody deficiency due to monoallelic alterations in NFKB1. Front. Immunol. (2019) 10:2618. doi: 10.3389/fimmu.2019.02618
- Rivalta B, Zama D, Pancaldi G, Facchini E, Cantarini ME, Miniaci A, et al. Evans syndrome in childhood: long term follow-up and the evolution in primary immunodeficiency or rheumatological disease. *Front Pediatr.* (2019) 7:304. doi: 10.3389/fped.2019.00304

- Grimes AB, Kim TO, Kirk SE, Flanagan J, Lambert MP, Grace FR, et al. Refractory autoimmune cytopenias in pediatric Evans syndrome with underlying systemic immune dysregulation. *Eur J Haematol.* (2021) 106:783– 7. doi: 10.1111/ejh.13600
- Bergbreiter A, Jaeger T, Karle A, Bitzinger D, Ettl T, Spanier G, et al. Recurrent necrotizing cellulitis, multi-organ autoimmune disease and humoral immunodeficiency due to a novel NFKB1 frameshift mutation. *Eur J Med Genet.* (2021) 64:104144. doi: 10.1016/j.ejmg.2021.104144
- Gundlapalli AV, Scalchunes C, Boyle M, Hill HR. Fertility, pregnancies and outcomes reported by females with common variable immune deficiency and hypogammaglobulinemia: results from an internet-based survey. J Clin Immunol. (2015) 35:125–34. doi: 10.1007/s10875-014-0123-3
- Kralickova P, Kurecova B, Andrys C, Krcmova I, Jilek D, Vlkova M, et al. Pregnancy outcome in patients with common variable immunodeficiency. J Clin Immunol. (2015) 35:531–7. doi: 10.1007/s10875-015-0188-7
- Li E, Grimes AB, Rider NL, Mahoney DH, Fleisher TA, Shearer WT. Diagnostic dilemma: ALPS versus Evans syndrome. *Clin Immunol.* (2017) 183:247–8. doi: 10.1016/j.clim.2017.08.006
- Sakowicz A. The role of NFκB in the three stages of pregnancy implantation, maintenance, and labour: a review article. *BJOG.* (2018) 125:1379–87. doi: 10.1111/1471-0528.15172
- Fliegauf M, Bryant VL, Frede N, Slade C, Woon S-T, Lehnert K, et al. Haploinsufficiency of the NF-κB1 subunit p50 in common variable immunodeficiency. *Am J Hum Genet.* (2015) 97:389–403. doi: 10.1016/j.ajhg.2015.07.008
- Sha WC, Liou HC, Tuomanen EI, Baltimore D. Targeted disruption of the p50 subunit of NF-kappa B leads to multifocal defects in immune responses. *Cell.* (1995) 80:321–30. doi: 10.1016/0092-8674(95)90415-8
- 21. Na J, Lee K, Na W, Shin J-Y, Lee M-J, Yune TY, et al. Histone H3K27 Demethylase JMJD3 in cooperation with NF-kB regulates keratinocyte wound healing. *J Invest Dermatol.* (2016) 136:847–58. doi: 10.1016/j.jid.2015.11.029

**Conflict of Interest:** The authors declare that the research was conducted in the absence of any commercial or financial relationships that could be construed as a potential conflict of interest.

Copyright © 2021 Nguyen, Grimes, Mahoney, Faro, Shearer, Miller and Rider. This is an open-access article distributed under the terms of the Creative Commons Attribution License (CC BY). The use, distribution or reproduction in other forums is permitted, provided the original author(s) and the copyright owner(s) are credited and that the original publication in this journal is cited, in accordance with accepted academic practice. No use, distribution or reproduction is permitted which does not comply with these terms.