Contents lists available at ScienceDirect



IJC Heart & Vasculature

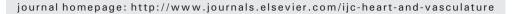

Coronary artery spasm: Current knowledge and residual uncertainties*

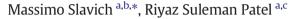

^a Dept. of Cardiology, The Heart Hospital, University College London NHS Trust, London, UK

^b Unità Terapia Intensiva Coronarica, IRCCS Ospedale San Raffale, Via Olgettina 58, Milan, Italy

^c Institute of Cardiovascular Sciences, University College London, London, UK

A R T I C L E I N F O

Article history: Received 9 November 2015 Accepted 10 January 2016 Available online 23 January 2016

Keywords: Coronary spasm Variant angina Printzmetal angina

ABSTRACT

Myocardial ischaemia results from a direct mismatch between oxygen supply and demand, commonly arising as a result of coronary atherosclerosis, microvascular dysfunction or acute thrombosis and luminal obstruction. However, transient ischaemia may also occur due to coronary spasm leading to acute and unexpected myocardial ischaemia without obvious visible coronary pathology. Aside from symptoms of chest pain, coronary spasm can cause infarction, LV impairment, promote life threatening arrhythmias and ultimately sudden cardiac death. While therapeutic options are available, controversies exist around diagnosis, pathology, management and prognosis. This review summarises some of the common questions in this area. In particular we explore and discuss the available evidence for the pharmacological treatment of coronary spasm, and strategies for identification and management of very high risk patients to try and reduce the incidence of sudden premature death.

© 2016 The Authors. Published by Elsevier Ireland Ltd. This is an open access article under the CC BY-NC-ND license (http://creativecommons.org/licenses/by-nc-nd/4.0/).

1. Introduction

Myocardial ischaemia results from a direct mismatch between oxygen supply and demand, commonly arising as a result of coronary atherosclerosis, microvascular dysfunction or acute thrombosis and luminal obstruction. However, transient ischaemia may also occur due to coronary spasm leading to acute and unexpected myocardial ischaemia without obvious visible coronary pathology. Aside from symptoms of chest pain, coronary spasm can cause infarction, LV impairment, promote life threatening arrhythmias and ultimately sudden cardiac death. While therapeutic options are available, controversies exist around diagnosis, pathology, management and prognosis. This review summarises some of the common questions in this area. In particular we explore and discuss the available evidence for the pharmacological treatment of coronary spasm, and strategies for identification and management of very high risk patients to try and reduce the incidence of sudden premature death.

2. Overview of coronary spasm

Coronary spasm, also known as variant or Printzmetal's angina, represents a syndrome characterised by sudden chest pain due to epicardial coronary artery spasm which usually leads to transient

 \star The authors take full responsibility for all aspects of the reliability and freedom from bias of the data presented and their discussed interpretation.

E-mail address: slavich.massimo@hsr.it (M. Slavich).

myocardial ischemia, with chest pain and ECG changes. It differs from traditional stable angina pectoris, symptomatically in that it is not directly related to effort and pathologically as it is not driven by atherosclerosis and lumen encroachment within the coronary vasculature (Table 1).

The actual prevalence of the condition in the general population remains largely unknown, primarily due to challenges in diagnosis. However, in contrast to traditional angina pectoris, it appears to be less frequent, afflicts younger patients and females more than males [1–5]. It is also widely recognised that individuals from Japan tend to have significantly greater coronary reactivity and tendency to spasm than those from other nations. This is borne out by a greater incidence and prevalence of the syndrome in this region, with a concurrently lower rate of coronary atherosclerotic disease compared with those in Europe [6–14]. Coronary spasm is also associated with smoking, cocaine, amphetamine, marijuana and alcohol consumption, which can often explain myocardial infarction in young patients with few traditional cardiovascular risk factors. Notably, chemotherapy and anti-migraine drugs may also induce coronary spasm and cautions are listed for these agents (Table 2) [15–21].

A key feature of coronary spasm is its temporally transient nature which often leads to difficulties in diagnosis. Intriguingly, spasm occurrences tend to follow a circadian pattern, being most frequent during the night or early morning [1–5]. This is an important feature of the history and often used in diagnostic criterion [13].

Anatomically, coronary spasm may be focal or diffuse within a vessel, may affect multiple vessels and may migrate from site to site. Mixed type spasm is defined as multi-vessel spasm in which at least one coronary artery has a focal spasm and the other a diffuse spasm.

2352-9067/© 2016 The Authors. Published by Elsevier Ireland Ltd. This is an open access article under the CC BY-NC-ND license (http://creativecommons.org/licenses/by-nc-nd/4.0/).



CrossMark

^{*} Corresponding author at: Unità Terapia Intensiva Coronarica, IRCCS Ospedale San Raffale, Via Olgettina 58, Milan, Italy.

Table 1 Common differences between coronary spasm and chronic stable angina.

	Coronary spasm	Chronic stable angina
Frequency	Less	More frequent
Age	Younger	Older
Sex	Female	Male
Ethnicity	Japanese	No specific prevalence
Risk factors	Smoking, drug addiction, alcohol, hyperventilation, beta blockers	Classic cardiovascular risk factor
Circadian pattern	Night-early morning	No
Exertion/rest	Exertion/rest	Exertion
ECG	ST segment elevation	ST segment depression

Takagi et al. reported the presence of multi-vessel spasm in 32% of their cohort, and of these the ones with mixed type spasm had the highest risk of Major Adverse Cardiovascular Events (MACE), including myocardial infarction [14]. Additionally, they reported that right coronary spasm was significantly associated with ventricular arrhythmias compared with other vessels [14]. Patients with diffuse spasm are generally less likely to respond to therapy and have a worse outcome, presumably because of advanced and extensive vasomotor dysfunction of the coronary circulation [14,22–23]. Although infarction sizes in the context of spasm are usually relatively small, due to early spontaneous reperfusion once spasm has subsided, the risk of fatal arrhythmias remains a feared complication.

3. Pathophysiology

The exact underlying pathology predisposing to spasm is not clearly understood, but a complex interplay of factors is postulated to be responsible for the highly heterogeneous clinical manifestations, natural history and response to therapy. Although a constellation of such precipitating factors have been proposed (genetic background, vagal and sympathetic activity alteration, magnesium deficiency, enhanced oxidative stress, inflammation), the most established and accepted mechanisms are endothelial dysfunction, nitric oxide (NO) release and enhanced vascular smooth muscle cell contractility which all determine vascular tone [15,22–30].

3.1. Atherosclerosis and spasm – are they mutually exclusive?

Coronary spasm often occurs in angiographically normal arteries but can also be found in those with mild and more severe atherosclerotic stenosis. With increasing availability of angiography and more patients undergoing testing, presence of concurrent atherosclerotic plaque is not uncommon, raising the question as to whether (1) spasm is the cause of chest pain, (2) plaque promotes spasm and (3) if patients with both fare worse?

Early studies on coronary spasm patients reported that the presence of co-existent severe coronary disease with coronary spasm was associated with an adverse prognosis [23,32–39]. However, long term followup data has also revealed that the presence of even non-significant stenosis impacts unfavourably on patient outcome [14]. Notably, the presence of subtle atherosclerotic infiltration

Table 2Recognized predisposing factors for coronary spasm.

- Emotional stress
- Exposure to cold
- Vasoconstrictor agents (e.g. beta blockers, anti-migraine drugs)
- Stimulant drugs (e.g. amphetamines and cocaine)
- Chemotherapy

at the site of spasm has been documented by intravascular ultrasound (IVUS) (Fig. 1), in coronary spasm patients with apparently normal coronary angiograms yet this was associated with a faster progression rate of atheroma [14,40–42]. This is in line with the idea that spasm is a widespread phenomenon of arterial remodelling. While plaque may itself induce spasm, this is difficult to prove, but what is known is that coronary spasm can itself induce the rupture of stable atherosclerotic plaque, with consequent coronary thrombosis and myocardial infarction. Moreover, in patients with chronic stable angina, myocardial ischaemia may also be related to distal coronary artery spasm [43]. Furthermore, the microvasculature may also demonstrate spasm, although this is more difficult to observe. For example, during myocardial infarction, there is widespread microvascular hyper-reactivity, not necessarily related to the infarct zone, and considered to be responsible in part for the no-reflow phenomenon. Therefore, if a patient suspected to have coronary spasm complaints of chest pain during a provocation test (acetylcholine or ergonovine administration) along with direct or indirect findings of myocardial ischaemia (ECG abnormalities, reduction of coronary blood flow rate, and myocardial lactate production), but angiography is negative for spasm, microvascular spasm should be suspected.

Thus coronary spasm may occur in the presence or absence of coronary atheroma or plaques and the two are not mutually exclusive. Where they do occur concurrently, the prognosis is clearly worse. It is likely that spasm and atherosclerosis share common aetiological processes (endothelial dysfunction, arterial remodelling), but may operate independently in causing myocardial ischaemia.

4. Diagnostic challenges

Coronary spasm may present in a variety of ways and are often subtle. It is for this reason that delays in diagnosis are common, with an estimated 3 months from presentation to diagnosis [29]. In some cases, the first (and only) manifestation may be with a sudden myocardial infarction or cardiac arrest. The spectrum of symptoms, ECG changes, and strong circadian pattern required for a diagnosis of coronary spasm have been described in detail previously [1–2,4–5,13]. Notably, despite the safety of provocation tests, these are still not commonly performed [14].

Patients with chest pain, ECG ST segment elevation and normal coronary arteries are usually considered to be affected by spasm if the clinical scenario is consistent with the characteristics of coronary spasm (Table 1) [13]. Myocardial infarction can develop if the spasm and ischaemia are sufficiently prolonged to induce myocyte death. Following an acute presentation as described, patients are usually discharged on a medication with anti-spasm properties, along with any other therapies for co-existent atherosclerosis or LV impairment, lifestyle modification advice and subsequent re-evaluation in clinic. If full control of symptoms has been achieved, no further investigations are pursued at this stage.

4.1. Diagnosis in specific clinical settings

- (1) Patients with ECG ST segment elevation and coronary stenosis. If concordance between clinical (ECG and echo) and angiographic findings is present for lesion localisation, stent implantation according to the type of lesion is performed. If there are no culprit lesions on angiography and the clinical presentation (including risk factors) is indicative, coronary spasm treatment is initiated and any observed, and presumed bystander, stenosis is reevaluated by stress testing.
- (2) Patients referred to the clinic for chest pain after a stress test.
- a. If positive, patients usually begin anti-ischaemic treatment or are considered for invasive coronary investigation and management. If spasm is present with atherosclerosis, despite the restored

[•] Alcohol (especially alcohol withdrawal)

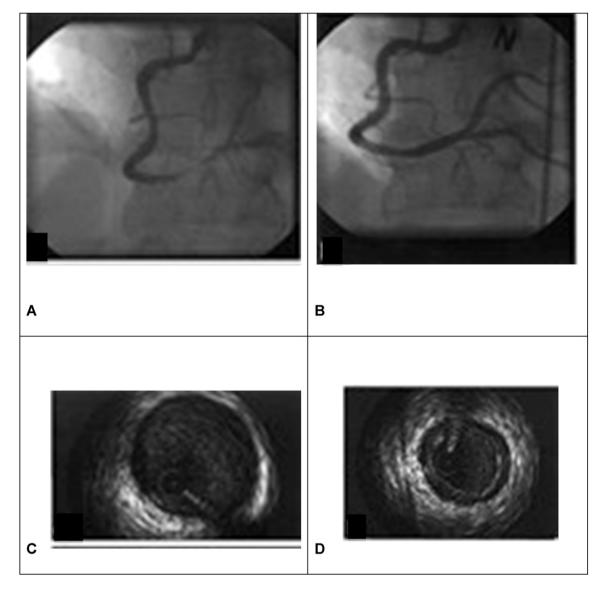

Fig. 1. Evidence at angiography (A-B) and intra-vascular ultrasound (C-D) evaluation of right coronary artery spasm.

patency of a diseased coronary artery after PCI, the patient may continue to complain of chest pain due to spams episodes.

- b. If negative, additional testing with invasive angiography or with Holter ECG monitoring can be performed. If symptoms and ischaemic ECG changes correlate the diagnosis is made. Unfortunately symptoms may not occur in a short time frame and longer recordings may be needed if the likelihood of spasm is high. If a patient reports symptoms during ECG monitoring but without ECG changes, and the clinical scenario still fits coronary spasm characteristics, microvascular spasm may be a possibility and empirical therapy started. They are usually re-evaluated in the clinic in order to verify the effects of therapy on symptoms control.
- (3) Patients with syncope or bradyarrhythmias.

These patients will often require monitoring with Holter monitoring to identify the cause of syncope, during which ECG changes consistent with ischaemia may indicate a diagnosis of coronary spasm. In this case, treatment may be initiated with revaluation thereafter.

(4) Patient surviving a cardiac arrest with no coronary artery disease. Once other causes of cardiac arrest have been excluded, secondary prevention ICD implantation is usually offered to patients in line with guidelines. If coronary spasm is a possibility, based on previous symptoms or other evidence, medical therapy to reduce spasm is also coronary spasm started.

Cardiac arrest in a patient with coronary artery disease is usually managed with standard revascularisation approaches. Coronary spasm therapy is not considered unless symptoms or signs previously or subsequently indicate that this is a possibility. According to international guidelines, an ICD is generally not implanted in this setting [31].

(5) Asymptomatic coronary spasm.

Occasionally, a diagnosis of spasm may be considered if ECG criteria are identified incidentally during Holter or prolonged ECG monitoring despite a lack of reported symptoms. It is worth noting that in such patients, depending on the site, duration and the severity of the spasm, the first symptomatic manifestation may be a life threatening event (myocardial infarction, cardiac arrest, syncope).

4.2. Invasive diagnosis or non-invasive diagnostic tests?

A diagnosis of coronary spasm is usually made once coronary spasm is suspected from history and investigations have been performed. These tests may be non-invasive or invasive or may not be needed at all. Indeed, as reported in Japanese Circulation Society Guidelines, coronary angiography can be avoided altogether if a patient meets all listed criteria for coronary spasm (Table 1) [13]. In usual clinical practice, with the exception of Japan, myocardial spasm provocation tests are not performed routinely because of the concern of adverse events during drug administration. This is despite studies reporting an acceptable safety profile of acetylcholine and ergonovine intracoronary administration, with provision of useful diagnostic and prognostic information [14]. Moreover, in a recent Korean study, the response to ergonovine stimulation was assessed. Patients with positive response had worse prognosis than patients with intermediate response [32].

5. Management

Pharmacological interventions (Table 3) have the potential to reduce or prevent spasm attacks, symptoms and life-treating arrhythmias. Aside from compliance with treatment, identification and avoidance of precipitants are an essential component of any management plan. In this regard it is essential to advise patients to quit smoking. Despite a wide consensus on the role of nitrates and calcium channel antagonist, in treating patients with coronary spasm, there remain uncertainties about how to best manage these patients, from which agent to use through to when to consider the use of ICD for primary prevention.

5.1. What is the best pharmacological treatment?

Calcium channel antagonists (both dihydropyridine and nondihydropyridine) and nitrates represent the mainstay of therapy because they reduce, prevent and resolve spasm attacks and thus angina and arrhythmias. These beneficial effects are mediated suppressing Ca²⁺ inflow into the vascular smooth muscle and through the nitrate metabolisation to NO, both resulting in relaxation of vascular smooth muscle and vasodilation. Prospective double-blind studies with calcium channel antagonists compared with nitrates have reported efficacy for both agents to a similar degree, in reducing spasm occurrence [44]. Some have argued for use of both agents concurrently [13,45–58]. Importantly, the drugs can be used safely, without adverse reactions, and the dosage should be increased up to the maximal tolerated dose. Monotherapy with either drug alone is based on patient choice and circumstance.

In some cases a combination of 2 calcium antagonists (dihydropyridine and non-dihydropyridine) may be required for more severe symptoms, although few data exist for this approach.

Non-selective β -blockers (like propranolol) convert the effects of sympathetic stimulation into a pure a-adrenergic vasoconstrictor response, thus they can exacerbate and prolong vasospasm in these patients [62]. However, since coronary spasm can occur in patients with stable angina as well, concomitant use of calcium channel antagonists and selective β -blockers can be considered in coronary spasm patients with significant coronary artery stenosis, preventing effort related pain, but it should be noted that this can exacerbate spasm recurrence.

Table 3

Current therapeutic approaches for patients with coronary spasm.

- Long-acting calcium antagonists (both dihydropyridine and non-dihydropyridine)
- Long-acting nitrates
- Nicorandil
- Magnesium
- Antioxidants (vitamins C and E)
- Fluvastatin
- a-blockage Selective thromboxane A2 synthetase inhibition
- Rho-kinase inhibitor fasudil
- Iloprost
- Selective serotonin receptor blockage

Notably, especially when symptoms are under control, medications should not be discontinued. As reported by Takagi et al., discontinuing or reducing medication is associated with symptom recurrence, higher incidence of lethal arrhythmic events and non-fatal myocardial infarction [59–61]. Drugs should preferably be taken nocturnally because of the reported circadian pattern and risk of events in the early morning.

5.2. The natural history of variant angina

Despite the therapeutic approaches advocated by clinical evidence and endorsed by guidelines, prevention of coronary spasm remains difficult.

In an old survey conducted on 286 patients, the rates of therapeutic success, defined as the resolution of angina attacks, were high (above 85%), and were dependent on the therapy itself [63]. However, the success of coronary spasm treatment should not be constrained to the reduction of symptoms alone but should also aim to prevent the underlying episodes of spasm. Symptoms and spasm may not always correlate and only approximately the 30% of ECG changes consistent with spasm are associated with symptoms, especially when they last for less than 5 min [64]. On the hand, in 35 patients' sample, impaired myocardial fatty acid metabolism was still present after one year of spasm therapy, thought to be related to ongoing persistent silent ischaemic events [65]. Thus, absence of symptoms is not a wholly reliable parameter with which to judge therapeutic efficacy. Persistence of coronary spasm despite optimal therapy exposes patients to potentially life-threatening events (arrhythmias and myocardial infarction) [66].

5.3. What other options exist?

Several studies have evaluated alternative therapies for coronary spasm including nicorandil, statins, aspirin, magnesium, Vitamins C and E, Iloprost, alpha receptor blockade, selective serotonin receptor inhibitors, and selective thromboxane A2 synthetase inhibition. Although considered effective in certain patients, in specific clinical settings, there is a lack of evidence and consensus on their use and further studies are needed to ascertain their effectiveness in daily clinical practice. All of these drugs can be considered if a patient is still symptomatic despite optimal therapy.

5.3.1. Nicorandil

Nicorandil opens ATP-sensitive potassium channels and has a nitrate like effect [67]. As such it would be expected to have beneficial effects on spasm, and indeed Kishida et al. has demonstrated its efficacy when compared with placebo in reducing symptoms and ECG changes in coronary spasm [68]. Lablanche et al., in a comparative study between nifedipine and nicorandil, reported similar efficacy and no significant differences between the two groups for prevention of coronary spasm [69].

5.3.2. Statins

Statins have also been tested in this context. Fluvostatin was evaluated in a randomised open-label trial of 64 patients with coronary spasm and was associated with a significant reduction in coronary reactivity to intracoronary injection of acetylcholine. This effect was postulated to be driven by the pleiotropic effect of statins, specifically due to improvement of endothelial dysfunction and a reduction of calcium sensitivity [70].

5.3.3. Aspirin

Small doses of aspirin have vasodilating properties and plateletinhibiting effects, mediated by blocking thromboxane A2, which has powerful vasoconstrictor properties; on the other hand large doses inhibit prostacyclin production aggravating coronary vasospasm and may worsen symptoms and spasm although this is not proven [73].

5.3.4. Magnesium

Long-term supplementation with magnesium had also been shown to prevent coronary spasm and it is particularly beneficial in coronary spasm recurrence during effort and after alcohol consumption [74–77].

Increased activity of the Rho-kinase system causes hypercontraction of vascular smooth muscle. Fasudil, a selective Rho-kinase inhibitor, has been demonstrated to attenuate coronary vasospasm and may have therapeutic potential [78].

5.3.5. Others

Angiotensin receptor blockers are known to abolish the development of nitrate tolerance [71]. Whether this therapy can reduce the frequency of the attacks with or without nitrate use requires further study. Since autonomic dysfunction is also implicated in the development of spasm, balanced therapy with alpha receptor agonists and antagonists could also be tried [72].

6. Refractory variant angina

When vasospastic attacks cannot be prevented, relieved or suppressed by a combination of at least two coronary vasodilators therapy (calcium channel antagonists and nitrates) the patient is considered to have refractory variant angina. According to a Japanese prevalence study, these patients represent 13% of the coronary spasm population and, since spasm attacks are not fully prevented, they should be considered at high risk for myocardial infarction, malignant arrhythmias, syncope, and sudden death [13]. Patients are usually smokers, normotensive and are younger than those with usual coronary spasm.

In refractory variant angina two classes of patients should be considered: the true non-responder, and those who are refractory secondary to poor compliance with therapy or life style advice (i.e. smoking cessation, alcohol consumption). True non-responders can be further split into those who are symptomatic and those who are asymptomatic.

In both groups efforts still need to be made to decide the most appropriate therapeutic approach and clinical management, and asymptomatic patients are even more difficult to monitor throughout the time and evaluate the therapy efficacy. Once standard management has been attempted other less commonly used drugs can also be tried, such as those listed earlier [66]. Failing these, other non-drug options include the following:

Brachytherapy: at the sites of spasm has been developed as an option for refractory coronary spasm, although it has to be weighed carefully because it exposes the patient to a significant risk of thrombosis in the site of radiation. Immediately after the procedure, a reflex vasoconstriction rise has been documented, which progressively reduces, until there is a complete loss of vasomotion and spasm. Some evidence suggests that it is beneficial, with a study of 18 patients experiencing fewer spasm attacks, who took Clopidogrel for one year followed by aspirin for life to prevent thrombosis [79–81].

Coronary stenting: In patients with refractory coronary spasm, coronary stenting can be considered as an additional treatment in carefully selected and clinically unstable patients. The long terms results are unpredictable, and further studies are still needed. It has been performed in patients without significant stenosis at the spasm site and in patients with concomitant atherosclerotic lesions as well. In the latter, stent implantation can improve angina of effort but spasm often occurs in different segments of the treated artery, probably due to the diffuse nature of the disease. For this reason, concomitant drug therapy should be maintained. Stent implantation is associated with risk of in-stent thrombosis and restenosis [82–84], although interestingly, despite their benefit compared with bare metal stents, drug-eluting stents adopted in coronary spasm, have a negative effect because they induce endothelial dysfunction,

which leads to a paradoxical coronary vasoconstriction of the adjacent vessel segments [85–86].

Surgery: Coronary artery bypass surgery for coronary spasm patients without obstructive coronary artery disease has been associated with high morbidity, mortality and recurrence of angina and is not an advocated treatment option. However, in rare cases with medically intractable or even life-threatening variant angina surgical intervention can be considered. Historical case reports of bypass grafting of the spasmodic artery associated with a plexectomy suggest that this may be efficacious for patients with focal spasm. Sympathetic denervation has also been justified by the adrenergic role in the development of the vasoconstriction [87–89].

7. Risk stratification and ICD therapy

Severe myocardial ischaemia caused by coronary spasm can lead to life threatening ventricular arrhythmias. In addition patients with coronary spasm have increased ventricular irritability and prolonged QT dispersion, compared with controls, particularly during symptom-free periods [90–92]. For these reasons, coronary spam patients are considered at high risk for malignant arrhythmias and ICD implantation has been advocated in this group.

Coronary spasm patients resuscitated from a cardiac arrest have a poorer prognosis, from further arrhythmias and death when compared with coronary spasm patients with other presentations [59]. In addition a recent study by Matsue et al. retrospectively evaluated records of patients with coronary spasm receiving a device for secondary prevention, and demonstrated a high ICD therapy rate for ventricular arrhythmias [93]. However, even in the absence of this data, current guidelines permit and recommend ICD implantation for anyone with failed sudden death and normal coronary arteries on angiography.

In contrast, ICD implantation for primary prevention of sudden cardiac death (SCD) remains an area of uncertainty. This is primarily so as risk stratification is poorly established or understood for coronary spasm, although several features have been proposed to identify those at greatest risk of sudden death:

Symptoms: Mesiel et al. demonstrated that coronary spasm patients manifesting a run of a dangerous arrhythmia, prior to their event, had persistence of symptoms despite medical treatment. They postulated that ongoing symptoms on medical therapy should be regarded as a marker of inadequate treatment, and thus such individuals should be considered for ICD [94]. Unfortunately symptoms such as chest pain are not reliable parameters to guide risk, especially as episodes may be short, require several minutes before manifesting and 70–80% of individuals are asymptomatic.

Risk behaviour: Several studies have demonstrated higher recurrences of symptoms and sudden death in patients with coronary spasm who smoke, use illicit substances and/or discontinued medications [13,34,37,59,61,92,94].

Provocation response: Patients with a positive provocation test (ergonovine, acetylcholine) seem to have a worse prognosis when compared with patients with an intermediate response [32]. Moreover, a provocation test identifying multi-vessel spasm is associated with more extensive myocardial ischaemia and has been associated with an adverse prognosis [14].

In summary, there are currently no accepted criteria for recommending an ICD for primary prevention of SCD in patients with coronary spasm. Those with multi-vessel ischaemia on provocation testing may derive benefit but this requires further trial evidence before it can be advocated in guidelines. Decisions are currently made on an individual patient basis, determined by local practice and consensus.

8. Conclusion

Coronary spasm should be considered as resulting from extensive vasomotor and endothelial dysfunction of the coronary circulation. It remains highly challenging to diagnose, but has important symptomatic and prognostic implications. While medications are available and mostly effective for symptom control, suppression of spasm remains a problem. Multiple alternative therapies have been proposed and tested, but currently there is little consensus on their use. The most important prognostic therapy, ICD implantation is expensive and better risk stratification tools are urgently needed to guide their use for primary prevention of SCD.

Funding

RSP is funded by the British Heart Foundation.

Conflict of interest

The authors report no relationships that could be construed as a conflict of interest.

References

- M. Prinzmetal, R. Kennamer, R. Merliss, et al., Angina pectoris. I. A variant form of angina pectoris; preliminary report, Am. J. Med. 27 (1959) 375.
- [2] L.D. Hillis, E. Braunwald, Coronary artery spasm, N. Engl. J. Med. 299 (1978) 695-702.
- [3] A. Maseri, J.F. Beltrame, H. Shimokawa, Role of coronary vasoconstriction in ischemic heart disease and search for novel therapeutic targets, Circ. J. 73 (2009) 394–403.
- [4] Y. Kusama, E. Kodani, Nakagomi, et al., Variant angina and coronary artery spasm: the clinical spectrum, pathophysiology, and management, J. Nippon Med. Sch. 78 (2011) 4–12.
- [5] H. Yasue, H. Nakagawa, T. Itoh, E. Harada, Y. Mizuno, Coronary artery spasm—clinical features, diagnosis, pathogenesis, and treatment, J. Cardiol. 51 (2008) 2–17.
- [6] K. Miwa, M. Fujita, S. Sasayama, Recent insights into the mechanisms, predisposing factors, and racial differences of coronary vasospasm, Heart Vessel. 20 (2005) 1–7 (Review).
- [7] C. Pristipino, J.F. Beltrame, M.L. Finocchiaro, et al., Major racial differences in coronary constrictor response between Japanese and Caucasians with recent myocardial infarction, Circulation 101 (2001) 1102–1108.
- [8] J.F. Beltrame, S. Sasayama, A. Maseri, Racial heterogeneity in coronary artery vasomotor reactivity: differences between Japanese and Caucasian patients, J. Am. Coll. Cardiol. 33 (1999) 1442–1452.
- [9] S. Sueda, H. Kohno, H. Fukuda, et al., Frequency of provoked coronary spasms in patients undergoing coronary arteriography using a spasm provocation test via intracoronary administration of ergonovine, Angiology 55 (2004) 403–411.
- [10] M.E. Bertrand, J.M. LaBlanche, P.Y. Tilmant, et al., Frequency of provoked coronary arterial spasm in 1089 consecutive patients undergoing coronary arteriography, Circulation 65 (1982) 1299–1306.
- [11] Survivors of out-of-hospital cardiac arrest with apparently normal heart: need for definition and standardized clinical Evaluation. Consensus statement of the Joint Steering Committees of the unexplained Cardiac Arrest Registry of Europe and of the Idiopathic Ventricular Fibrillation Registry of the United States, Circulation 95 (1997) 265–272.
- [12] G.L. de la Grandmaison, Is there progress in the autopsy diagnosis of sudden unexpected death in adults? Forensic Sci. Int. 156 (2006) 138–144.
- [13] JCS Joint Working Group, Guidelines for diagnosis and treatment of patients with vasospastic angina (coronary spastic angina) (JCS 2008): digest version, Circ. J. 74 (2010) 1745–1762.
- [14] Y. Takagi, S. Yasuda, J. Takahashi, Japanese Coronary Spasm Association, et al., Clinical implications of provocation tests for coronary artery spasm: safety, arrhythmic complications, and prognostic impact: Multicentre Registry Study of the Japanese Coronary Spasm Association, Eur. Heart J. 34 (2013) 258–267.
- [15] G.A. Lanza, G. Careri, F. Crea, Mechanisms of coronary artery spasm, Circulation 124 (2011) 1774–1782.
- [16] A.A. Menyar, Drug-induced myocardial infarction secondary to coronary artery spasm in teenagers and young adults, J. Postgrad. Med. 52 (2006) 51–56.
- [17] S. Wasson, V.K. Jayam, Coronary vasospasm and myocardial infarction induced by oral sumatriptan, Clin. Neuropharmacol. 27 (2004) 198–200.
- [18] J.D. Morrow, B. Frai, A.W. Longmire, et al., Increase in circulating products of lipid peroxidation (F2-isoprostanes) in smokers as a cause of oxidative damage, N. Engl. J. Med. 332 (1995) 1198–1203.
- [19] D. Fernandez, J.E. Rosenthal, L.S. Cohen, G. Hammond, S. Wolfson, Alcohol-induced Prinzmetal variant angina, Am. J. Cardiol. 32 (1973) 238–239 (El).
- [20] J.D. Bathina, S.W. Yusuf, 5-Fluorouracil-induced coronary vasospasm, J. Cardiovasc. Med. 11 (2010) 281–284.

- [21] A. Sestito, G.A. Sgueglia, C. Pozzo, et al., Coronary artery spasm induced by capecitabine, J. Cardiovasc. Med. 7 (2006) 136–138.
- [22] J.C. Kaski, D. Tousoulis, S. Gavrielides, et al., Comparison of epicardial coronary artery tone and reactivity in Prinzmetal's variant angina and chronic stable angina pectoris, J. Am. Coll. Cardiol. 17 (1991) 1058–1062.
- [23] H. Yasue, A. Takizawa, M. Nagao, et al., Long-term prognosis for patients with variant angina and influential factors, Circulation 78 (1988) 1–9.
- [24] H. Suzuki, S. Kawai, T. Aizawa, et al., Histological evaluation of coronary plaque in patients with variant angina: relationship between vasospasm and neointimal hyperplasia in primary coronary lesions, J. Am. Coll. Cardiol. 33 (1999) 198–205.
- [25] J.C. Kaski, D. Tousoulis, E. McFadden, F. Crea, W.I. Pereira, A. Maseri, Variant angina pectoris. Role of coronary spasm in the development of fixed coronary obstructions, Circulation 85 (2) (1992) 619–626.
- [26] F. Crea, S. Chierchia, J.C. Kaski, et al., Provocation of CAS by dopamine in patients with active variant angina pectoris, Circulation 74 (1986) 262–269.
- [27] E.P. McFadden, J.G. Clarke, G.J. Davies, J.C. Kaski, A.W. Haider, A. Maseri, Effect of intracoronary serotonin on coronary vessels in patients with stable angina and patients with variant angina, N. Engl. J. Med. 324 (1991) 648–654.
- [28] J.C. Kaski, A. Maseri, M. Vejar, F. Crea, D. Hackett, Spontaneous coronary artery spasm in variant angina results from a local hyperreactivity to a generalized constrictor stimulus, J. Am. Coll. Cardiol. 14 (1989) 1456.
- [29] I.D. Cox, J.C. Kaski, J.R. Clague, Endothelial dysfunction in the absence of coronary atheroma causing Prinzmetal's angina, Heart 77 (6) (Jun 1997) 584.
- [30] J.C. Kaski, F. Crea, D. Meran, et al., Local coronary supersensitivity to diverse vasoconstrictive stimuli in patients with variant angina, Circulation 74 (6) (Dec 1986) 1255–1265.
- [31] A.E. Epstein, J.P. Di Marco, K.A. Ellenbogen, et al., ACC/AHA/HRS 2008 guidelines for device-based therapy of cardiac rhythm abnormalities: a report of the American College of Cardiology/American Heart Association Task Force on Practice Guidelines (Writing Committee to revise the ACC/AHA/NASPE 2002 Guideline Update for Implantation of Cardiac Pacemakers and Antiarrhythmia Devices), J. Am. Coll. Cardiol. 51 (2008) e1–62.
- [32] D.I. Shin, S.H. Baek, S.H. Her, et al., The 24-month prognosis of patients with positive or intermediate results in the intracoronary ergonovine provocation test, JACC Cardiovasc. Interv. 8 (7) (Jun 2015) 914–923.
- [33] A. Walling, D.D. Waters, D.D. Miller, D. Roy, G.B. Pelletier, P. Théroux, Long-term prognosis of patients with variant angina, Circulation 76 (1987) 990–997.
- [34] M. Nakamura, A. Takeshita, Y. Nose, Clinical characteristics associated with myocardial infarction, arrhythmias, and sudden death in patients with vasospastic angina, Circulation 75 (1987) 1110–1116.
- [35] M. Bory, F. Pierron, D. Panagides, J.L. Bonnet, S. Yvorra, L. Desfossez, Coronary artery spasm in patients with normal or near normal coronary arteries. Long-term followup of 277 patients, Eur. Heart J. 17 (1996) 1015–1021.
- [36] J.M. Scholl, P. Veau, A. Benacerraf, J. Brau, G. Hennetier, F. Achard, Long-term prognosis of medically treated patients with vasospastic angina and no fixed significant coronary atherosclerosis, Am. Heart J. 115 (1988) 559–564.
- [37] G.A. Lanza, A. Sestito, G.A. Sgueglia, et al., Current clinical features, diagnostic assessment and prognostic determinants of patients with variant angina, Int. J. Cardiol. 118 (2007) 41–47.
- [38] T. Koizumi, M. Yokoyama, S. Namikawa, et al., Location of focal vasospasm provoked by ergonovine maleate within coronary arteries in patients with vasospastic angina pectoris, Am. J. Cardiol. 97 (2006) 1322–1325.
- [39] F.A. Heupler Jr., Syndrome of symptomatic coronary arterial spasm with nearly normal coronary arteriograms, Am. J. Cardiol. 45 (1980) 873–881.
- [40] M. Yamagishi, K. Miyatake, J. Tamai, S. Nakatani, J. Koyama, S.E. Nissen, Intravascular ultrasound detection of atherosclerosis at the site of focal vasospasm in angiographically normal or minimally narrowed coronary segments, J. Am. Coll. Cardiol. 23 (1994) 352–357.
- [41] J.F. Beltrame, F. Crea, J.C. Kaski, H. Ogawa, P. Ong, U. Sechtem, H. Shimokawa, C.N. Bairey Merz, Coronary Vasomotion Disorders International Study Group (COVADIS). International standardization of diagnostic criteria for vasospastic angina, Eur. Heart J. (2015) (Aug 4).
- [42] S. Sueda, H. Kohno, H. Fukuda, et al., Limitations of medical therapy in patients with pure coronary spastic angina, Chest 123 (2003) 380–386.
- [43] G. Pupita, A. Maseri, J.C. Kaski, et al., Myocardial ischemia caused by distal coronary-artery constriction in stable angina pectoris, N. Engl. J. Med. 323 (1990) 514–520.
- [44] M.J. Hung, W.J. Cherng, C.W. Cheng, N.I. Yang, Effect of antispastic agents (calcium antagonists and/or isosorbide dinitrate) on high-sensitivity C-reactive protein in patients with coronary vasospastic angina pectoris and no hemodynamically significant coronary artery disease, Am. J. Cardiol. 95 (2005) 84–87.
- [45] G.A. Beller, Calcium antagonists in the treatment of Prinzmetal's angina and unstable angina pectoris, Circulation 80 (1989) IV78-IV87 Review.
- [46] K. Watanabe, T. Izumi, Y. Miyakita, et al., Efficacy of amlodipine besilate therapy for variant angina: evaluation by 24-hour Holter monitoring, Cardiovasc. Drugs Ther. 7 (1993) 923–928.
- [47] D. Ardissino, S. Savonitto, A. Mussini, et al., Felodipine (once daily) versus nifedipine (four times daily) for Prinzmetal's angina pectoris, Am. J. Cardiol. 68 (1991) 1587–1592.
- [48] M.D. Winniford, G. Gabliani, S.M. Johnson, D.R. Mauritson, K.L. Fulton, L.D. Hillis, Concomitant calcium antagonist plus isosorbide dinitrate therapy for markedly active variant angina, Am. Heart J. 108 (1984) 1269–1273.
- [49] SJ. Rosenthal, I.H. Lamb, J.S. Schroeder, R. Ginsburg, Long-term efficacy of diltiazem for control of symptoms of coronary artery spasm, Circ. Res. 52 (1983) 1153–1157.
- [50] M.D. Winniford, S.M. Johnson, D.R. Mauritson, et al., Verapamil therapy for Prinzmetal's variant angina: comparison with placebo and nifedipine, Am. J. Cardiol. 50 (1982) 913–918.

- [51] S.J. Rosenthal, R. Ginsburg, I.H. Lamb, D.S. Baim, J.S. Schroeder, Efficacy of diltiazem for control of symptoms of coronary arterial spasm, Am. J. Cardiol. 46 (1980) 1027–1032.
- [52] C.R. Conti, J.A. Hill, R.L. Feldman, J.B. Conti, C.J. Pepine, Isosorbide dinitrate and nifedipine in variant angina pectoris, Am. Heart J. 110 (1985) 251–256 Review.
- [53] V. Paolillo, S. Marra, G. Aquaro, Sodium nitroprusside in the treatment of Prinzmetal's variant angina, Chest 77 (1980) 807–810.
- [54] M. Lombardi, M.A. Morales, C. Michelassi, E. Moscarelli, A. Distante, A. L'Abbate, Efficacy of isosorbide-5-mononitrate versus nifedipine in preventing spontaneous and ergonovine-induced myocardial ischaemia. A double-blind, placebo-controlled study, Eur. Heart J. 14 (1993) 845–851.
- [55] A. Hoshio, K. Shirota, Y. Sawada, et al., Development of nitrate tolerance and usefulness of pulse therapy in a patient with vasospastic angina, Eur. Heart J. 13 (6) (Jun 1992) 853–855.
- [56] M. Aschermann, J. Bultas, D. Karetová, F. Kölbel, M. Kozáková, D. Simper, Randomized double-blind comparison of isosorbide dinitrate and nifedipine in variant angina pectoris, Am. J. Cardiol. 65 (1990) 46J–49J.
- [57] F. Stazi, C. Meloni, C. Ballarotto, An uncommon case of variant angina, G. Ital. Cardiol. 29 (10) (1999) 1208–1211.
- [58] R. Ginsburg, I.H. Lamb, J.S. Schroeder, M. Hu, D.C. Harrison, Randomized doubleblind comparison of nifedipine and isosorbide dinitrate therapy in variant angina pectoris due to coronary artery spasm, Am. Heart J. 103 (1982) 44–49.
- [59] Y. Takagi, S. Yasuda, R. Tsunoda, Japanese Coronary Spasm Association, et al., Clinical characteristics and long-term prognosis of vasospastic angina patients who survived out-of-hospital cardiac arrest: multicenter registry study of the Japanese Coronary Spasm Association, Circ. Arrhythm. Electrophysiol. 4 (2011) 295–302.
- [60] R.J. Myerburg, K.M. Kessler, S.M. Mallon, et al., Life-threatening ventricular arrhythmias in patients with silent myocardial ischemia due to coronary-artery spasm, N. Engl. J. Med. 326 (1992) 1451–1455.
- [61] J. Lette, R.M. Gagnon, J.G. Lemire, M. Morissette, Rebound of vasospastic angina after cessation of long-term treatment with nifedipine, Can. Med. Assoc. J. 130 (1984) 1169–1171.
- [62] R.M. Robertson, A.J. Wood, W.K. Vaughn, D. Robertson, Exacerbation of vasotonic angina pectoris by propranolol, Circulation 65 (1982) 281–285.
- [63] E. Kimura, H. Kishida, Treatment of variant angina with drugs: a survey of 11 cardiology institutes in Japan, Circulation 63 (1981) 844–848.
- [64] H. Yasue, K. Kugiyama, Coronary spasm: clinical features and pathogenesis, Intern. Med. 36 (1997) 760–765.
- [65] S. Sueda, A. Oshita, Y. Izoe, et al., A long-acting calcium antagonist over one year did not improve BMIPP myocardial scintigraphic imagings in patients with pure coronary spastic angina, Ann. Nucl. Med. 21 (2007) 85–92.
- [66] C. Kurata, A. Shimane, Intractable vasospastic angina, Heart 78 (1997) 93-94.
- [67] J.C. Kaski, Management of vasospastic angina-role of nicorandil, Cardiovasc. Drugs Ther. 9 (1995) 221-227.
- [68] H. Kishida, S. Murao, Effect of a new coronary vasodilator, nicorandil, on variant angina pectoris, Clin. Pharmacol. Ther. 42 (1987) 166–174.
- [69] J.M. Lablanche, C. Bauters, F. Leroy, M.E. Bertrand, Prevention of coronary spasm by nicorandil: comparison with nifedipine, J. Cardiovasc. Pharmacol. 20 (1992) S82–S85.
- [70] H. Yasue, Y. Mizuno, E. Harada, et al., Effects of a 3-hydroxy-3-methylglutaryl coenzyme A reductase inhibitor, fluvastatin, on coronary spasm after withdrawal of calcium-channel blockers, J. Am. Coll. Cardiol. 51 (2008) 1742–1748.
- [71] T. Münzel, A. Daiber, A. Mülsch, Explaining the phenomenon of nitrate tolerance, Circ. Res. 97 (7) (Sep 30 2005) 618–628.
- [72] S. Chierchia, The role of alpha-adrenergic receptors in the pathogenesis of coronary spasm, Clin. Cardiol. 6 (10) (Oct 1983) 496–500.
- [73] K. Miwa, H. Kambara, C. Kawai, Effect of aspirin in large doses on attacks of variant angina, Am. Heart J. 105 (1983) 351–355.

- [74] H. Teragawa, M. Kato, T. Yamagata, H. Matsuura, G. Kajiyama, The preventive effect of magnesium on coronary spasm in patients with vasospastic angina, Chest 118 (2000) 1690–1695.
- [75] P.D. Turlapaty, B.M. Altura, Magnesium deficiency produces spasms of coronary arteries: relationship to etiology of sudden death ischemic heart disease, Science 208 (1980) 198–200.
- [76] K. Miwa, A. Igawa, Y. Miyagi, M. Fujita, Importance of magnesium deficiency in alcohol-induced variant angina, Am. J. Cardiol. 73 (1994) 813–816.
- [77] K. Kugiyama, H. Yasue, K. Okumura, et al., Suppression of exercise-induced angina by magnesium sulfate in patients with variant angina, J. Am. Coll. Cardiol. 12 (1988) 1177–1183.
- [78] A. Masumoto, M. Mohri, H. Shimokawa, L. Urakami, M. Usui, A. Takeshita, Suppression of coronary artery spasm by the Rho-kinase inhibitor fasudil in patients with vasospastic angina, Circulation 105 (13) (Apr 2 2002) 1545–1547.
- [79] P. Erne, P. Jamshidi, P. Juelke, H.P. Hafner, P. Thum, T. Resink, Brachytherapy: potential therapy for refractory coronary spasm, J. Am. Coll. Cardiol. 44 (2004) 1415–1419.
- [80] C. Basso, G. Thiene, S. Durrelman, P. Erne, Late coronary thrombosis following brachytherapy for vasospastic angina, Cardiovasc. Pathol. 17 (2008) 244–245.
- [81] T. Chatterjee, P.D. Juelke, P. Thum, P. Erne, Successful brachytherapy of coronary vasospasm, Heart 89 (2003) e25.
- [82] Y. Tanabe, E. Itoh, K. Suzuki, M. Ito, Y. Hosaka, I. Nakagawa, M. Kumakura, Limited role of coronary angioplasty and stenting in coronary spastic angina with organic stenosis, J. Am. Coll. Cardiol. 39 (2002) 1120–1126.
- [83] S. Gupta, F. Schiele, A. Vuillemenot, F. Appfel, J.P. Bassand, Coronary stent for variant angina: atypical presentation, Catheter. Cardiovasc. Diagn. 45 (1998) 439–441.
- [84] V. Martí, C. Ligero, J. García, P. Kastanis, J. Guindo, J.M. Domínguez de Rozas, Stent implantation in variant angina refractory to medical treatment, Clin. Cardiol. 29 (2006) 530–533.
- [85] M. Abe, A. Yoshida, Y. Otsuka, Intractable Prinzmetal's angina three months after implantation of sirolimus-eluting stent, J. Invasive Cardiol. 20 (2008) E306–E309.
- [86] M. Togni, S. Windecker, R. Cocchia, et al., Sirolimus-eluting stents associated with paradoxic coronary vasoconstriction, J. Am. Coll. Cardiol. 46 (2005) 231–236.
- [87] T. Ono, T. Ohashi, T. Asakura, T. Shin, Internal mammary revascularization in patients with variant angina and normal coronary arteries, Interact. Cardiovasc. Thorac. Surg. 4 (2005) 426–428.
- [88] C. DiPaolo, N.Z. Kerin, M. Rubenfire, F. Levine, Surgical treatment of medically refractory variant angina pectoris: segmental coronary resection with aortocoronary bypass and plexectomy, Am. J. Cardiol. 56 (1985) 792–793.
- [89] R.C. Sen, E. Hitter, R. Ranquin, V. Cauwelaert, S. Lieber, F. Van den Branden, Surgical coronary angioplasty for left main vasospasm, Am. Heart J. 129 (1995) 399–400.
- [90] M. Suzuki, M. Nishizaki, M. Arita, Increased QT dispersion in patients with vasospastic angina, Circulation 98 (1998) 435–440.
- [91] M. Nishizaki, M. Arita, H. Sakurada, et al., Induction of polymorphic ventricular tachycardia by programmed ventricular stimulation in vasospastic angina pectoris, Am. J. Cardiol. 77 (1996) 355–360.
- [92] Y. Matsue, M. Suzuki, M. Nishizaki, R. Hojo, Y. Hashimoto, H. Sakurada, Clinical implications of an implantable cardioverter-defibrillator in patients with vasospastic angina and lethal ventricular arrhythmia, J. Am. Coll. Cardiol. 60 (2012) 908–913.
- [93] S.R. Meisel, A. Mazur, I. Chetboun, et al., Usefulness of implantable cardioverterdefibrillators in refractory variant angina pectoris complicated by ventricular fibrillation in patients with angiographically normal coronary arteries, Am. J. Cardiol. 89 (2002) 1114–1116.
- [94] K. Miwa, M. Fujita, Y. Miyagi, Beneficial effects of smoking cessation on the shortterm prognosis for variant angina-validation of the smoking status by urinary cotinine measurements, Int. J. Cardiol. 44 (1994) 151–156.