RESEARCH

Open Access

Surgical revision for pancreatojejunostomy stricture: a case series of 14 patients



Feng Guo¹, Shimeng Huang¹, Tewodross Getu Wolde¹, Zipeng Lu¹, Jianmin Chen¹, Junli Wu¹, Wentao Gao¹, Kuirong Jiang¹, Yi Miao² and Jishu Wei^{1*}

Abstract

Background: Pancreatojejunostomy stricture (PJS) is a rare long-term complication of pancreaticojejunal anastomosis. This study aimed to investigate the role of surgery in the management of pancreatojejunostomy strictures.

Methods: The database of the Pancreas Center of Nanjing Medical University was retrospectively screened for patients who underwent a surgical revision for PJS between June 2012 and August 2019, and their clinical characteristics and management modalities were reviewed.

Results: Fourteen consecutive cases were retrieved, the median age at index operation was 41.1 years (19–71). The average time between the two operations was 70.6 months (8–270 months). Index procedures included pancreaticoduodenectomy (PD) (7/14, 50%), pylorus-preserving PD (4/14, 28.6%), Berger procedure (2/14, 14.3%), and middle pancreatectomy (1/14, 7.1%). The diameter of the main pancreatic duct was < 4 mm in all 14 cases, and nine underwent pancreaticojejunostomy (PJ) stenting during the index operation. The most frequent complaints were abdominal pain (6/14, 42.9%), recurrent acute pancreatitis (6/14, 42.9%), pancreatic fistula (1/14, 7.1%), and abdominal distention (1/14, 7.1%). The diagnosis of PJ stricture was confirmed by computed tomography or magnetic resonance imaging in all cases. All patients had a main duct diameter > 5 mm before surgical revision. All patients underwent wedge excision with interrupted one-layer suturing with absorbable sutures and without stent placement. In this series, only one patient required reoperation. Upon follow-up, 11 of 12 patients had complete resolution of the PJ stricture.

Conclusion: PJS is a long-term complication of pancreatojejunostomy. Surgical revision of the anastomosis is a safe and effective treatment modality.

Keywords: Pancreatojejunostomy stricture case series, Long-term complications, Pancreatomy, Surgical revision

Introduction

In the last 20 years, pancreatojejunostomy stricture (PJS) has been underreported and not as well studied as pancreatic fistula, hemorrhage, delayed gastric emptying, or even bile leakage. PJS is a rare and long-term complication of pancreatic surgery. Owing to its rarity, most of

*Correspondence: weijishu@njmu.edu.cn

the available literature is limited to case-reports [1-3]. Recently, surgical techniques and the understanding of pancreatic diseases have tremendously improved. As a result, long-term survival after surgery has progressively improved, and PJS is now more frequently reported [4-6].

While the etiology of PJS remains unknown and uninvestigated, the reported incidence of PJS varies drastically between centers, ranging from 1.4–11.4% to 20–60% [3, 7, 8] and even up to 100% at autopsy [9]. Further studies are needed to validate the true incidence of



© The Author(s) 2022. **Open Access** This article is licensed under a Creative Commons Attribution 4.0 International License, which permits use, sharing, adaptation, distribution and reproduction in any medium or format, as long as you give appropriate credit to the original author(s) and the source, provide a link to the Creative Commons licence, and indicate if changes were made. The images or other third party material in this article are included in the article's Creative Commons licence, unless indicated otherwise in a credit line to the material. If material is not included in the article's Creative Commons licence and your intended use is not permitted by statutory regulation or exceeds the permitted use, you will need to obtain permission directly from the copyright holder. To view a copy of this licence, visit http://creativecommons.org/licenses/by/4.0/. The Creative Commons Public Domain Dedication waiver (http:// creativecommons.org/publicdomain/zero/1.0/) applies to the data made available in this article, unless otherwise stated in a credit line to the data.

¹ The Pancreas Center of Nanjing Medical University, The First Affiliated Hospital of Nanjing Medical University, Nanjing, China Full list of author information is available at the end of the article

PJS and establish internationally recognized diagnostic criteria for PJS. Abdominal pain or distention, recurrent acute pancreatitis, and signs of pancreatic endocrine or exocrine insufficiency constitute the major complaints of PJS [5, 10, 11]. Various treatment modalities have been reported for the management of symptomatic PJS, including endoscopic balloon dilatation, robotic surgical revision, percutaneous puncture dilatation, and laser dissection of stricture tissue [2, 12–14]. Here, we analyzed the perioperative, postoperative, and follow-up data from a cohort of patients with PJS managed by open surgical revision at a high-volume pancreatic center.

Materials and methods

Patients database

A prospectively maintained pancreatectomy database at the authors' institution was reviewed and retrospectively analyzed to identify all eligible patients between June 2012 and August 2019. This study was approved by the Institutional Review Board of the First Affiliated Hospital of Nanjing Medical University. Preoperative imaging workup included computed tomography (CT), magnetic resonance imaging (MRI), and/or endoscopic ultrasonography. The following criteria were used to select patients: (1) previous pancreatectomy with pancreaticojejunostomy; (2) clinical symptoms with remnant main duct narrowing at the anastomosis site accompanied by upstream dilation as confirmed by imaging; and (3) recurring abdominal pain, recurrent acute pancreatitis, and unhealed pancreatic fistula. The exclusion criteria were as follows: (1) local recurrence of cancer at the anastomotic site; (2) intraductal papillary mucinous neoplasm (IPMN) recurrence with remnant pancreatic duct dilation; and (3) incomplete medical records or follow-up data.

Patients' records were reviewed to obtain demographic features, clinical characteristics, imaging results, intraoperative and postoperative data, and pathological findings. Postoperative morbidity, including postoperative pancreatic fistula (POPF), delayed gastric emptying (DGE), and hemorrhage, was assessed according to the International Study Group of Pancreatic Surgery (ISGPS). Postoperative mortality was defined as death before hospital discharge or within 30 days of the operation. Readmission was defined as another admission within 30 days of hospital discharge. This case series has been reported in line with the Process Guideline [15].

Surgical procedure

Surgical revision was warranted in all cases with a dilated residual pancreatic duct along with pancreaticojejunostomy stenosis confirmed by imaging, in which conservative measures failed to alleviate symptoms of epigastric pain or distention and recurrent pancreatitis. In addition, a long-term non-healing pancreatic fistula likely caused by PJ stenosis was another indication for surgery. After a median abdominal incision, the original PJ anastomosis was dissected, while the area, including the superior mesenteric vein/portal vein confluence (SMV/PV) behind the PJ anastomosis, was left untouched. Electrocautery was used to cut the PJ anastomosis from the anterior to the posterior wall. It is worth noting that the posterior wall of the pancreaticojejunostomy should not be dissected because the portal vein often lies behind it (Fig. 1a). Afterward, wedge resection was performed to cut out the stricture tissue and expose the dilated remnant main pancreatic duct (MPD). A 2.0 cm opening was created on the anterior wall of the remnant MPD depending on the direction of the main duct, and a corresponding incision was made on the anterior wall of the jejunal limb (Fig. 1b). The newly made PJ section was sutured in an interrupted fashion using absorbable sutures between the pancreatic parenchyma and the full thickness of the jejunal wall (Fig. 1c).

Finally, a closed suction drain was placed on the anterior wall of the new PJ.

Postoperative complications

The postoperative assessment included the occurrence of pancreatic fistulae (PF), abdominal infection, hemorrhage, DGE, pancreatitis, wound infections, and mortality. PF was defined and graded according to the updated ISGPS definition (2016) [16]. Abdominal infection was confirmed when the abdominal drainage fluid cultures were positive.

Follow-up

Follow-up was carried out by reviewing hospital and office medical records and direct telephone contact biannually by full-time follow-up staff.

Statistical analysis

Continuous data were expressed as mean \pm SD or median (range) and categorical data were presented as number (percent %). All statistical analyses were performed using Stata/SE 10.0 for Windows.

Results

Patient and preoperative characteristics

Fourteen patients were enrolled in this study. Patients' demographic data and index operation data are shown in Table 1.

Whipple, Beger, and central pancreatectomy accounted for 78.6% (11/14), 14.3% (2/14), and 7.1% (1/14), respectively. All cases in this study received an end-to-side PJ, and all had an MPD diameter of less than 4 mm. The

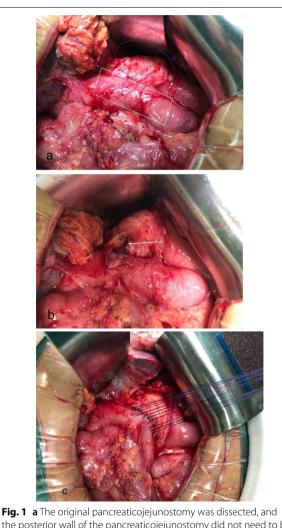

Fig. 1 a The original pancreaticojejunostomy was dissected, and the posterior wall of the pancreaticojejunostomy did not need to be dissected completely (the blue oval area is the remnant pancreas, the white quadrilateral area is the jejunal input loop). **b** A wedge resection was made to cut out the stricture tissue and expose the dilated remnant main pancreatic duct, then the anterior wall of the main pancreatic duct was cut about 2.0 cm along the longitudinal direction (white arrow). **c** Interrupted suturing with absorbable stitch between the pancreatic parenchyma and the full thickness of the jejunal wall

two-layer duct-to-mucosa technique was used in nine patients, while three patients had a one-layer PJ anastomosis. The method of anastomosis was not accurately recorded in two patients. At the time of the index operation, non-absorbable plastic pancreatic duct internal stents were placed in nine of the 14 cases. Even so, none of the stents could be found during the revision surgery. Histopathological analysis of tumor specimens from the index operation indicated benign (11/14, 78.6%), lowgrade malignant (2/14, 14.3%), and malignant tumors (1/14, 7.1%). Detailed information is shown in Table 1. The average time from presentation of the earliest clinical symptoms to surgical revision was 54.4 months. The average time between the two operations was 70.6 months (8–270 months). The most frequent complaints were abdominal pain (6/14, 42.9%), recurrent acute pancreatitis (6/14, 42.9%), pancreatic fistula (1/14, 7.1%), and abdominal distention (1/14, 7.1%). Almost all patients underwent CT (13/14, 92.6%) or MRI (8/14, 57.1%) at least once (Fig. 2). Six patients underwent endoscopic retrograde cholangiopancreatography (ERCP), and three patients required reintervention. A PJ stent had to be placed more than twice in two cases, and one case had an unsuccessful stent placement.

Operative procedures and outcomes

The mean diameter of the MPD assessed by preoperative imaging was 5.1 ± 3.0 mm. One case of tumor recurrence was found at the PJ site, with no evidence of IPMN in the residual pancreas. Detailed intraoperative and postoperative data related to PJ revision are shown in Table 2.

In nearly all cases, histopathological reports of the resected stricture tissue indicated chronic inflammation. In addition, traumatic neuroma and local recurrence of neuroendocrine tumors were also detected (Table 1).

Follow-up data

Follow-up data were finalized and updated in January 2020, with complete information acquired in 12 of the 14 cases. The average follow-up time was 59.1 months, with a median of 43.0 months. In these 12 cases, five patients had complete ceasing of recurrent acute pancreatitis; six of the seven patients with abdominal pain were symptom-free, while one patient only had partial resolution of pain.

Discussion

PJS is a rare long-term complication of pancreaticojejunostomy and is seldom observed or reported. The first case of PJS was published in 1966, two decades after the first Whipple operation was performed [17]. Thus far, sufficiently large reports on PJS are lacking. Until 2017, only 18 studies qualified for meta-analysis, with the largest one consisting of only 27 patients [3]. Unlike choledochojejunostomy, for which diagnosis and management are relatively well established, PJS has not benefited from the same widespread attention. Owing to the fact that this complication is barely recognized by surgeons and due to the relatively short survival period of pancreatic cancer patients after surgery, late complications, such as complete or partial PJS, remain vastly overlooked and have a limited time to surface.

The exact etiology of PJS remains uncertain, with contradictory hypotheses reported in the literature [18–20].

Patient No.	Age	yex		MQ	Steatorrhea	Index surgical approach	Anastomotic method of index operation	Stent	Pathology results of index operation	Pathology results of
-	38	Σ	4.43	z	z	MP	End-to-side, two-layer	z	SCN	Chronic inflammation
2	64	Σ	4.58	z	Z	Beger	End-to-side, two-layer	≻	MCN	Chronic inflammation
3	38	Σ	4.47	z	Z	PD	End-to-side, two-layer	z	MCN	Chronic inflammation
4	74	ш	8.44	≻	Z	PD	End-to-side, two-layer	z	Duodenal papilla a denocarcinoma	Chronic inflammation
5	50	X	6.16	z	Z	PD	End-to-side, two-layer	≻	Pancreatic neuroendocrine tumour	Neuroendocrine tumor
9	34	ш	4.94	z	Z	DPPD	End-to-side, one-layer	≻	NOD	Chronic inflammation
7	48	Σ	6.28	z	Z	PD	End-to-side, two-layer	≻	Duodenal neuroendocrine tumor	Chronic inflammation
8	58	Σ	4.47	z	Z	PD	End-to-side, two-layer	z	IPMN with focal canceration	Traumatic neurofibroma
6	37	ш	5.09	z	Z	PD	End-to-side, two-layer	≻	Duodenal GIST	Chronic inflammation
10	71	Σ	4.98	z	Z	PD	End-to-side, unknown	≻	Chronic pancreatitis	Chronic inflammation
11	40	Σ	5.47	z	Z	Beger	End-to-side, two-layer	z	Chronic pancreatitis	Chronic inflammation
12	56	Σ	4.79	z	Z	рррD	End-to-side, unknown	≻	Adenoma of duodenal papilla with HGIEN	Chronic inflammation
13	23	ш	4.83	z	~	рррD	End-to-side, one-layer	≻	SPT	Chronic inflammation
14	33	ш	4.12	z	~	DPPD	End-to-side, one-layer	≻	SPT	Chronic inflammation

it demographics index operation data and pathology results of	
dex operatior	
Patient demographics index	
Table 1	

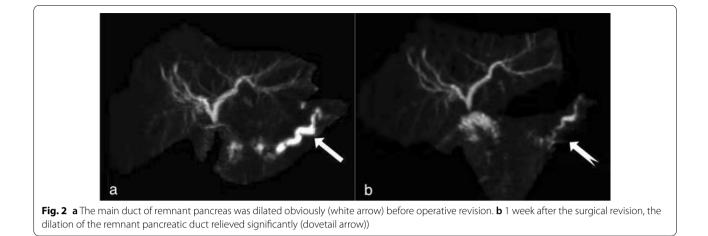

 Table 2
 Details of the revision surgery

	Mean \pm SD
Diameter of the main pancreatic duct (mm)	5.1±3.0
Operating time (min)	132±69
Blood loss (mL)	114±49
Mortality	0/0%
Major complications	2/14.3%
Pancreatic fistula (grade B)	1/7.1%
Intra-abdominal hemorrhage	1/7.1%
Reoperation	1/7.1%
Postoperative hospital length of stay (days)	15±9
Hospitalization costs	¥58,432±24,437 (\$8253±3451)

Possible etiological factors, such as pancreatic stump texture, ischemia, or anastomotic suturing technique, have yet to be assessed. In the majority of reports, PJS was predominant in patients with low-grade malignancy or benign tumors. Thus, the main duct was not dilated during index operation [4, 21, 22]. One possible explanation is that patients with low-grade malignancies or benign diseases have long postoperative survival.

Currently, there is no consensus or guideline for the diagnosis and treatment of PJS. Diagnosis is mainly based on the clinical manifestations and imaging findings described in series [10, 23, 24]. The main clinical manifestations of PJS include abdominal pain, distention, and recurrent pancreatitis, which is consistent with the results of this study [25, 26]. Unfortunately, important diagnostic criteria, such as accurate measurement of MPD dilation and assessment of exocrine function of the pancreas, were not taken into consideration in various published reports. Several management modalities have been described for the treatment of PJS, including percutaneous puncture-guided CT, endoscopy, surgery, and laser dissection [2, 4, 12, 27]. Nevertheless, there is no broad consensus regarding the therapeutic strategies for PJS. Notably, several important issues still exist and need to be addressed. For example, questions concerning the benefit of early intervention in managing asymptomatic PJS with or without exocrine insufficiency. Moreover, no clear indications exist for pharmacological treatment, endoscopic intervention, or surgical revision of PJS. With the advancement of pancreatic surgical techniques, improvement of neoadjuvant chemotherapy, and targeted therapy, an increasing number of benign or lowgrade malignant tumors are detected earlier and operated on with longer survival periods after surgery. Therefore, it must be assumed that the occurrence of PJS will only increase in the foreseeable future. An international consensus for the diagnosis and management of PJS should be established in the near future.

Despite limited published data, endoscopy and surgery constitute the two major treatment modalities for PJS. Due to reconstruction of the digestive tract after pancreatic surgery, the afferent limb measures between 30 and 50 cm, which renders insertion of a conventional endoscope into the PJ tremendously difficult. The success rate of endoscopic management of PJS varies dramatically among reports. The success of e-ERP has been reported to be as low as 8%, even when performed by experienced endoscopists [28] Nonetheless, Kikuyama et al. achieved a 100% success rate [20]. In the majority of reports, the failure rate of ERCP treatment for PJS fluctuates between 75 and 80% [3, 20, 29] Double balloon endoscopy (DBE) has been shown to facilitate and improve the success rate of ERCP after pancreaticoduodenectomy. Unfortunately, the failure rate of endoscopic treatment of PJS remains high owing to several factors. Some common reasons for failure

include difficulty in reaching the PJ loop, inability to identify the PJ, and failed cannulation of the MPD due to severe stenosis [30–32]. In recent reports, the rendezvous technique has had a high success rate for stenting the stricture of PJ [20]. Presumably, this technique should be superior to traditional ERCP and DBE techniques. Furthermore, the complication rate, procedure cost, and long-term results of endoscopic procedures need to be compared to surgery in this setting [4].

Compared with endoscopic treatment, surgical revision is safe and effective. In the PJS, the main duct is dilated, and the parenchyma is hardened by long-term duct obstruction. Evidently, these two factors decrease the technical difficulty, making surgical intervention simple and safe. Likewise, in many reports, surgical redo-PJ appears to be safe and feasible by professional pancreatic surgeons. Reported intraoperative blood loss was less than 200 mL, and none of the patients suffered from POPF after surgery [5, 11] In line with previous reports, the operation time, blood loss, and postoperative complications in our study confirmed that redo-PJ is a relatively straightforward and safe procedure when performed by professional pancreatic surgeons [4, 13, 22, 27]. More importantly, surgical revision has a better long-term outcome when compared to endoscopic treatment. In a report by Stephania et al., both patients who underwent redo-PJ were asymptomatic for more than 4 years after surgery [25]. Similarly, Cioffi et al. reported that 78% of patients who underwent PJ revision surgery experienced a complete resolution of symptoms during a median follow-up of 30 months [4]. Another study described excellent pain relief in 5/6 patients and average pain relief in one patient during a median follow-up of 36 months (16–84 months) [11]. Likewise, in our study, 92% (11/12) of patients had complete remission of clinical symptoms at a median follow-up time of 43 months. Unlike surgical revision, the available literature on endoscopic treatment is mostly limited to case reports with a shorter follow-up time (6-8 months) [23, 24, 33]. Compared to surgery, lower pain relief was reported at the 24-month follow-up, with relief in only 2/3 of patients [19].

The current study is among the few reports that focus on the surgical management of PJS. However, it has some notable drawbacks owing to the retrospective nature of the study, with inherent limitations in its design. First, the analysis of a surgical revision group without comparison to an endoscopic treatment group as a control cohort makes the evidence less significant. Moreover, all cases were from a specialized tertiary pancreatic center, limiting its applicability in the general surgery department.

In conclusion, endoscopic treatment may have a future role for patients with symptomatic PJS, and the existing evidence favors surgical revision and promotes surgical revision in centers of expertise in pancreatic surgery as the recommended management for PJS at present.

Acknowledgements

None.

Author contributions

All the authors have approved the submitted version (and any substantially modified version that involves the author's contribution to the study) AND have agreed both to be personally accountable for their contributions and to ensure that questions related to the accuracy or integrity of any part of the work, even ones in which the author was not personally involved, are appropriately investigated, resolved, and the resolution documented in the literature. FG, SH, TGW have made substantial contributions to the conception, interpretation and acquisition of the work. ZL, JC, JW (Junli Wu), WG have made substantial contributions to the conception and interpretation and substantial contributions to the conception/interpretation and substantial contributions to the conception, design of the work; drafted the work and substantively revised it. All authors read and approved the final manuscript.

Funding

This work was supported by grants from the National Nature Science Foundation of China (No. 81972323) and the Nature Science Foundation of Jiangsu Province China (BK20161590).

Availability of data and materials

All data generated or analysed during this study are included in this published article.

Declarations

Ethics approval and consent to participate

This study was approved by the Institutional Review Board and the Ethics committee of the First Affiliated Hospital of Nanjing Medical University. The need to obtain the informed consent was waived by the ethics committee and Institutional Review Board of the First Affiliated Hospital of Nanjing Medical University. This study is in compliance with the declaration of Helsinki. This study is a true retrospective study, therefore it was not registered on any international online clinical trial registry database. The need to obtain the informed consent was waived by the ethics committee and Institutional Review Board of the First Affiliated Hospital of Nanjing Medical University.

Consent for publication

Not applicable (data collected is purely anonymous and no personal or information that can identify the patient in any way has been included).

Competing interests

The authors declare that they have no competing interests.

Author details

¹The Pancreas Center of Nanjing Medical University, The First Affiliated Hospital of Nanjing Medical University, Nanjing, China. ²BenQ Medical Center, The Pancreas Center of Nanjing Medical University, The First Affiliated Hospital of Nanjing Medical University, Nanjing, China.

Received: 22 August 2021 Accepted: 12 August 2022 Published online: 19 August 2022

References

- Harada N, Kouzu T, Arima M, Asano T, Kikuchi T, Isono K. Endoscopic ultrasound-guided pancreatography: a case report. Endoscopy. 1995;27:612–5.
- Yang SK, Yoon CJ. Percutaneous pancreatic stent placement for postoperative pancreaticojejunostomy stenosis: a case report. Korean J Radiol. 2016;17:797–800.

- Zarzavadjian Le Bian A, Cesaretti M, Tabchouri N, Wind P, Fuks D. Late pancreatic anastomosis stricture following pancreaticoduodenectomy: a systematic review. J Gastrointest Surg. 2018;22:2021–8.
- Cioffi JL, McDuffie LA, Roch AM, Zyromski NJ, Ceppa EP, Schmidt CM, et al. Pancreaticojejunostomy stricture after pancreatoduodenectomy: outcomes after operative revision. J Gastrointest Surg. 2016;20:293–9.
- Ghazanfar MA, Soonawalla Z, Silva MA, Reddy S. Management of pancreaticojejunal strictures after pancreaticoduodenectomy: clinical experience and review of literature. ANZ J Surg. 2018;88:626–9.
- Reid-Lombardo KM, Ramos-De la Medina A, Thomsen K, Harmsen WS, Farnell MB. Long-term anastomotic complications after pancreaticoduodenectomy for benign diseases. J Gastrointest Surg. 2007;11:1704–11.
- Pessaux P, Aube C, Lebigot J, Tuech JJ, Regenet N, Kapel N, et al. Permeability and functionality of pancreaticogastrostomy after pancreaticoduodenectomy with dynamic magnetic resonance pancreatography after secretin stimulation. J Am Coll Surg. 2002;194:454–62.
- Sho M, Nakajima Y, Kanehiro H, Hisanaga M, Nishio K, Nagao M, et al. A new evaluation of pancreatic function after pancreatoduodenectomy using secretin magnetic resonance cholangiopancreatography. Am J Surg. 1998;176:279–82.
- Sledzianowski JF, Muscari F, Suc B, Fourtanier G. Recurrent pancreatitis after pancreaticoduodenectomy: reoperation for stenosis of the pancreaticojejunostomy. Ann Chir. 2004;129:37–40.
- Vanbrugghe C, Campanile M, Caamaño A, Pol B. Management of delayed stenosis of pancreatico-enteric anastomosis following pancreatoduodenectomy. J Visc Surg. 2019;156:30–6.
- Wagle P, Yadav KS, Sali PA, Garg R, Varty P. Is revision surgery justified for symptomatic pancreatico-enteric anastomotic stenosis in long-term survivors following pancreaticoduodenectomy for malignancy? J Gastrointest Surg. 2017;21:339–43.
- 12. Han S, Shah RJ. Laser dissection for recalcitrant pancreaticojejunostomy anastomotic stricture. VideoGIE. 2019;4(9):428–30.
- Kuroki T, Tajima Y, Tsutsumi R, Adachi T, Kitasato A, Hamasaki K, et al. Surgical management for stenosis of the pancreaticojejunostomy. Int Surg. 2008;93:155–7.
- Gupta K, Kinney TP, Freeman ML. Endoscopic retrograde cholangiopancreatography in patients with Whipple pancreaticoduodenectomy: finally some evidence. Rev Gastroenterol Disord. 2007;7(3):176–8.
- Agha RA, Sohrabi C, Mathew G, Franchi T, Kerwan A, O'Neill N. The PROCESS 2020 Guideline: Updating Consensus Preferred Reporting Of CasESeries in Surgery (PROCESS) Guidelines. Int J Surg. 2020;84:231–5.
- Bassi C, Marchegiani G, Dervenis C, Sarr M, Abu Hilal M, Adham M, et al. The 2016 update of the International Study Group (ISGPS) definition and grading of postoperative pancreatic fistula: 11 Years After. Surgery. 2017;161:584–91.
- Guillemin G, Vachon A, Dubois J, Braillon G, Cuilleret J, Spay G. Late stenosis of the pancreatico-jejunal anastomosis after duodenopancreatectomy. Apropos of 2 cases. Lyon Chir. 1966;62:423–9.
- Barkay O, Sherman S, McHenry L, Yoo BM, Fogel EL, Watkins JL, et al. Therapeutic EUS-assisted endoscopic retrograde pancreatography after failed pancreatic duct cannulation at ERCP. Gastrointest Endosc. 2010;71:1166–73.
- Ryou M, Mullady DK, Dimaio CJ, Swanson RS, Carr-Locke DL, Thompson CC, et al. Pancreatic antegrade needle-knife (PANK) for treatment of symptomatic pancreatic duct obstruction in Whipple patients (with video). Gastrointest Endosc. 2010;72:1081–8.
- Kikuyama M, Itoi T, Ota Y, Matsumura K, Tsuchiya T, Itokawa F, et al. Therapeutic endoscopy for stenotic pancreatodigestive tract anastomosis after pancreatoduodenectomy (with videos). Gastrointest Endosc. 2011;73:376–82.
- Morgan KA, Fontenot BB, Harvey NR, Adams DB. Revision of anastomotic stenosis after pancreatic head resection for chronic pancreatitis: is it futile? HPB (Oxford). 2010;12:211–6.
- Demirjian AN, Kent TS, Callery MP, Vollmer CM. The inconsistent nature of symptomatic pancreatico-jejunostomy anastomotic strictures. HPB (Oxford). 2010;12:482–7.
- Chen YI, Levy MJ, Moreels TG, Hajijeva G, Will U, Artifon EL, et al. An international multicenter study comparing EUS-guided pancreatic duct drainage with enteroscopy-assisted endoscopic retrograde pancreatography after Whipple surgery. Gastrointest Endosc. 2017;85:170–7.

- Itoi T, Sofuni A, Tsuchiya T, Ishii K, Ikeuchi N, Tanaka R, et al. Initial evaluation of a new plastic pancreatic duct stent for endoscopic ultrasonography-guided placement. Endoscopy. 2015;47:462–5.
- Mucci-Hennekinne S, Brachet D, Clouston H, Pessaux P, Hamy A, Arnaud JP. Management of a stenotic pancreatico-digestive tract anastomosis following pancreatoduodenectomy. J Hepatobiliary Pancreat Surg. 2007;14:514–7.
- Amano H, Takada T, Ammori BJ, Yasuda H, Yoshida M, Uchida T, et al. Pancreatic duct patency after pancreaticogastrostomy: long-term follow-up study. Hepatogastroenterology. 1998;45:2382–7.
- Machado MAC, Makdissi FF, Machado MCC, Ardengh JC. Robotic redo pancreaticojejunostomy for stenosis following pancreaticoduodenectomy: an alternative technique. Arq Gastroenterol. 2020;57:221–2.
- Chahal P, Baron TH, Topazian MD, Petersen BT, Levy MJ, Gostout CJ. Endoscopic retrograde cholangiopancreatography in post-Whipple patients. Endoscopy. 2006;38:1241–5.
- Kinney TP, Li R, Gupta K, Mallery S, Hunter D, Jensen E, et al. Therapeutic pancreatic endoscopy after Whipple resection requires rendezvous access. Endoscopy. 2009;41:898–901.
- Shah RJ, Smolkin M, Yen R, Ross A, Kozarek RA, Howell DA, et al. A multicenter, U.S. experience of single-balloon, double-balloon, and rotational overtube-assisted enteroscopy ERCP in patients with surgically altered pancreaticobiliary anatomy (with video). Gastrointest Endosc. 2013;77:593–600.
- Itokawa F, Itoi T, Ishii K, Sofuni A, Moriyasu F. Single- and double-balloon enteroscopy-assisted endoscopic retrograde cholangiopancreatography in patients with Roux-en-Y plus hepaticojejunostomy anastomosis and Whipple resection. Dig Endosc. 2014;26(Suppl 2):136–43.
- 32. Katanuma A, Yane K, Osanai M, Maguchi H. Endoscopic retrograde cholangiopancreatography in patients with surgically altered anatomy using balloon-assisted enteroscope. Clin J Gastroenterol. 2014;7:283–9.
- Nabeshima T, Kanno A, Masamune A, Hayashi H, Hongo S, Yoshida N, et al. Successful endoscopic treatment of severe pancreaticojejunostomy strictures by puncturing the anastomotic site with an EUS-guided guidewire. Intern Med. 2018;57:357–62.

Publisher's Note

Springer Nature remains neutral with regard to jurisdictional claims in published maps and institutional affiliations.

Ready to submit your research? Choose BMC and benefit from:

- fast, convenient online submission
- thorough peer review by experienced researchers in your field
- rapid publication on acceptance
- support for research data, including large and complex data types
- gold Open Access which fosters wider collaboration and increased citations
- maximum visibility for your research: over 100M website views per year

At BMC, research is always in progress.

Learn more biomedcentral.com/submissions

