

## Case Report

# Chronic Eosinophilic Leukemia Presenting as Cardiac Failure

Nii Boi-Doku Pepra-Ameyaw  <sup>1</sup>, William Kwasi Ghunney  <sup>2</sup>, Eugene Baafi Ampofo  <sup>3</sup>,  
and Edeghonghon Olayemi  <sup>4</sup>

<sup>1</sup>Department of Haematology, Korle Bu Teaching Hospital, Accra, Ghana

<sup>2</sup>Ghana Institute of Clinical Genetics, Korle Bu, Accra, Ghana

<sup>3</sup>National Cardiothoracic Centre, Korle Bu Teaching Hospital, Accra, Ghana

<sup>4</sup>Department of Haematology, University of Ghana Medical School, Accra, Ghana

Correspondence should be addressed to Edeghonghon Olayemi; [eolayemi@ug.edu.gh](mailto:eolayemi@ug.edu.gh)

Received 7 September 2022; Revised 13 November 2022; Accepted 2 December 2022; Published 16 December 2022

Academic Editor: Pier Paolo Piccaluga

Copyright © 2022 Nii Boi-Doku Pepra-Ameyaw et al. This is an open access article distributed under the Creative Commons Attribution License, which permits unrestricted use, distribution, and reproduction in any medium, provided the original work is properly cited.

Chronic eosinophilic leukemia (CEL) is a rare chronic myeloproliferative disorder characterized by sustained eosinophilia. Although the incidence of CEL is uncertain, it can be clinically devastating as it has a propensity to affect several important organ systems. This is of particular significance in Sub-Saharan Africa where helminthic infections are a more prevalent cause of eosinophilia. To the best of our knowledge, we present the first reported case of CEL complicated by cardiac disease in a Ghanaian. He presented with a history of orthopnoea and dyspnoea on exertion, and examination revealed a pansystolic murmur over the mitral region and moderate splenomegaly. Good symptomatic control was achieved using hydroxyurea after which haematologic and cytogenetic remission was achieved after 12 weeks on a tyrosine kinase inhibitor. Physicians working in low resource environments should exclude clonality in patients presenting with eosinophilia and end-organ damage.

## 1. Introduction

Chronic eosinophilic leukemia (CEL) is a rare chronic myeloproliferative disorder characterized by an absolute eosinophil count greater than  $1.5 \times 10^9$  cells/L persisting for more than 6 months and the presence of myeloid cells that exhibit a clonal cytogenetic aberration [1]. It shares a clinicopathological overlap with idiopathic hypereosinophilic syndrome in which tissue damage is present without an associated identifiable cytogenetic aberration or blasts greater than 5% but less than 20% in the bone marrow [2]. In the United States, the age-adjusted incidence of hypereosinophilic syndrome is estimated to be approximately 0.036 per 100,000 person-years [3]. Eosinophilia with recurrent genetic abnormalities make up an even smaller subset of these cases.

The Revised 2016 World Health Organization Classification of Eosinophilic Disorders recognizes myeloid/lymphoid neoplasms with eosinophilia and rearrangement of PDGFRA, PDGFRB, or FGFR1, or with PCM-JAK2 as

a distinct clinical entity [1]. The incidence of *FIP1L1-PDGFR*A in patients with idiopathic hypereosinophilia is approximately 10% [4]; this is of significant clinical consequence as this group of patients is uniquely sensitive to tyrosine kinase inhibitor therapy and is capable of achieving complete molecular remission [5]. *CHIC2* deletion is a surrogate for the *FIP1L1-PDGFR*A fusion.

## 2. Case Presentation

A 37-year-old man with no known history of hypertension, atherosclerosis, or heart disease presented with a year-long history of progressively worsening dyspnoea on exertion associated with orthopnoea and bipedal oedema. He had no known history of allergic disease or exposure to toxins. At presentation, his blood pressure was 90/67 mmHg. Further examination revealed a chronically ill looking adult male with raised jugular venous pressure and pitting bipedal oedema up to the level of the distal third of his tibia, a grossly enlarged spleen approximately 10 cm below the left costal

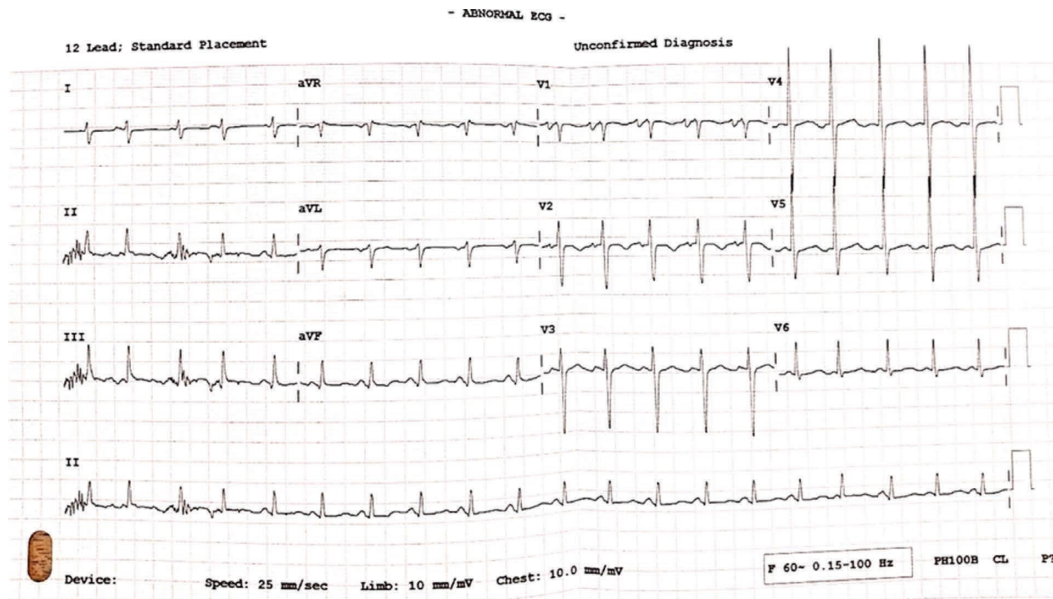

FIGURE 1: ECG at presentation showing sinus tachycardia and a right axis deviation. P wave duration of 120 ms with deep terminal portion > 1 mm (left atrial component) in V1 indicative of a dilated left atrium. The dilated left atrium is a result of an increased volume load from the severe mitral regurgitation.

margin, and ascites and bilateral inguinal lymphadenopathy. Auscultation revealed a pansystolic murmur over the mitral region.

Chest radiography displayed a cardiomegaly with cephalization of vessels. Sinus tachycardia and a right axis deviation were seen on the electrocardiogram (figure 1). An echocardiogram further revealed a thickened mitral valve with severe mitral regurgitation, mild tricuspid regurgitation, mild left atrial dilatation, mild pulmonary hypertension, and a pericardial effusion. Measured left ventricular ejection fraction was 63% (Figure 2). About 18 months prior, he had noticed insidious migratory pain that involved the shoulder, elbow, wrist, knee, and ankle joints, and this pain was severe enough to interfere with his activities of daily living with poor response to nonsteroidal anti-inflammatory drugs (NSAIDs).

A full blood count (FBC) showed a haemoglobin (Hb) concentration of 11.2 g/dl, total white blood cell (WBC) count of  $153 \times 10^9$  cells/L (neutrophil count of  $112 \times 10^9$  cells/L; eosinophil count of  $30 \times 10^9$  cells/L), and a platelet count of  $104 \times 10^9$  cells/L (Table 1). A leucoerythroblastic picture with a complete spectrum of myeloid cells was seen on the peripheral film. Bone marrow aspirate revealed a hypercellular marrow with increased granulocytes, 50% of which were comprised of eosinophils at different stages of development. No blasts were noted (Figure 3). RT-PCR for *BCR-ABL* transcripts was negative. FISH analysis was positive for deletion of *CHIC2* in 67% of interphase cells analysed (Figure 3). A diagnosis of chronic eosinophilic leukemia complicated by cardiac failure secondary to valvular heart disease was therefore made.

Before his arrival at our facility, he had received a course of ivermectin that proved ineffective. We initiated treatment with 1 g hydroxyurea twice daily to which the patient showed

good haematologic response. After receipt of his FISH analysis, hydroxyurea was replaced with 400 mg daily of imatinib. Repeat FISH analysis 3 months after starting imatinib showed no evidence of *CHIC2* deletion in 100% of the interphase cells analysed (Figure 3). He has not required blood product transfusion since starting treatment and experienced no adverse drug effects of imatinib that required interruption or adjustment of therapeutic dosage. His cardiac failure is being managed with digoxin, diuretics (furosemide and spironolactone), and bisoprolol. Our patient has been unable to undergo a mitral valve replacement due to lack of funds. However, with the above mentioned treatment regimen, he has returned to his normal daily activities and is able to undertake tasks with no functional limitations.

### 3. Discussion

Hypereosinophilia may be reactive, clonal, or idiopathic. Helminthic infection is a well-recognized cause of reactive eosinophilia especially in developing countries. It is worthwhile to note that nonmyeloid malignancies such as T-cell lymphomas and Hodgkin disease can cause nonclonal eosinophilopoiesis due to the production of cytokines such as interleukin-5 which stimulate eosinophil precursor cell proliferation [6]. After exclusion of a reactive cause, investigation for a clonal cause should begin (Table 2).

A peripheral blood film and bone marrow aspirate examination may indicate well-defined WHO myeloid neoplasms such as chronic myeloid leukemia, acute myeloid leukemia, or systemic mastocytosis that may present with eosinophilia. These conditions usually have characteristic genetic markers such as the Philadelphia chromosome [7] or *KIT* gene mutations [8] that must be further investigated.

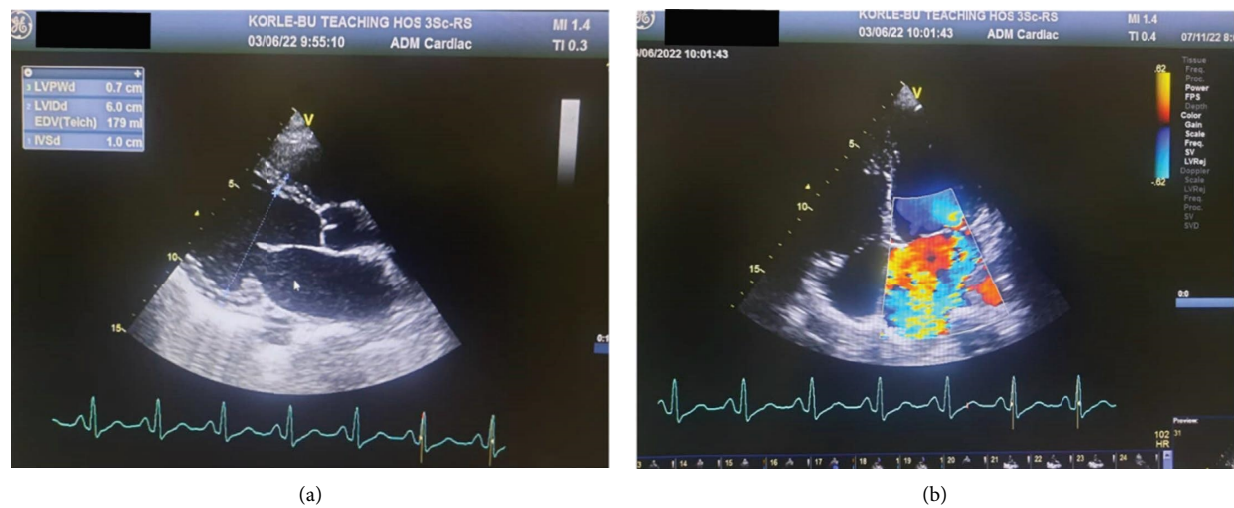

FIGURE 2: Echocardiogram 5 weeks post imatinib: (a) 2D parasternal long axis view showing dilated left ventricle, left atrium and thickened mitral valve leaflets. (b) 2D apical 4-chamber view showing severe mitral regurgitation on colour doppler.

TABLE 1: Series of full blood count results showing response to therapy.

|                                         | FBC at presentation | FBC after 2 weeks on hydroxyurea | FBC after 1 week on imatinib | FBC after 1 month on imatinib | Reference range |
|-----------------------------------------|---------------------|----------------------------------|------------------------------|-------------------------------|-----------------|
| Hb concentration (g/dL)                 | 11.2                | 7.9                              | 10.3                         | 10.2                          | 11.0–18.0       |
| WBC count (x 10 <sup>9</sup> /L)        | 153.17              | 7.05                             | 5.84                         | 6.80                          | 2.5–8.5         |
| Eosinophil count (x 10 <sup>9</sup> /L) | 30.87               | 2.56                             | 0.53                         | 0.17                          | 0.04–0.4        |
| Neutrophil count (x 10 <sup>9</sup> /L) | 112.43              | 2.43                             | 1.82                         | 3.13                          | 2.0–7.0         |
| Lymphocyte count (x 10 <sup>9</sup> /L) | 4.60                | 1.66                             | 3.15                         | 3.00                          | 1.0–3.0         |
| Basophil count (x 10 <sup>9</sup> /L)   | 0.84                | 0.09                             | 0.04                         | 0.03                          | 0.02–0.2        |
| Monocyte count (x 10 <sup>9</sup> /L)   | 4.29                | 0.31                             | 0.30                         | 0.47                          | 0.2–1.0         |
| Platelet count (x 10 <sup>9</sup> /L)   | 104                 | 149                              | 271                          | 359                           | 150–450         |

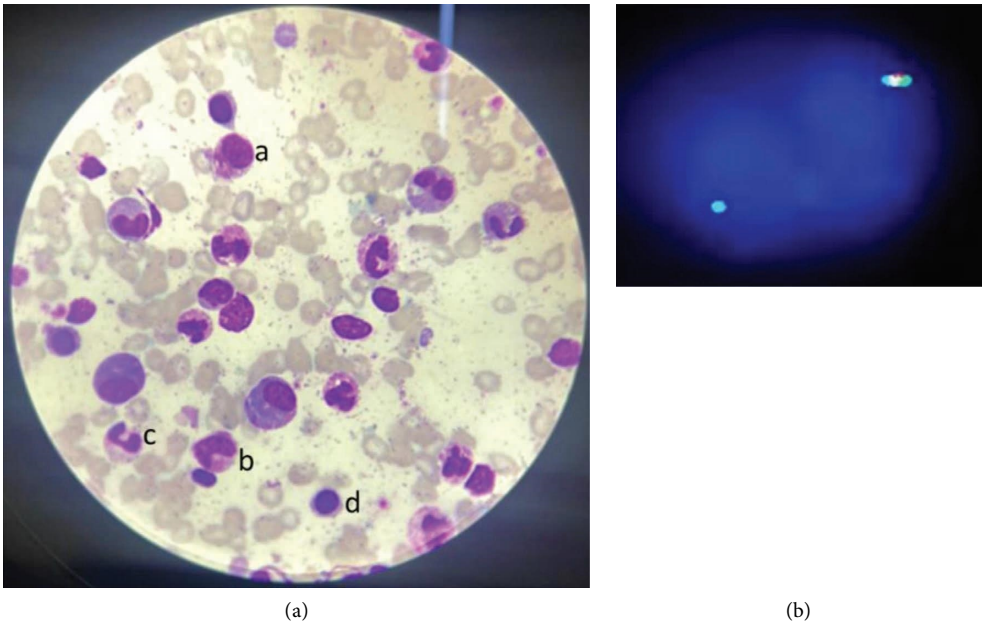

FIGURE 3: Continued.

FIGURE 3: Bone marrow aspirate morphology and FISH result: (a) Bone marrow aspirate showing (i) eosinophilic myelocyte (ii) eosinophilic metamyelocyte (iii) eosinophilic band (iv) normoblast (b) FISH signal pattern at diagnosis indicative of deletion of CHIC2 gene. FISH signal patterns in nuclei having interstitial deletions of the orange probe target (CHIC2) should be observed as one tri-colour fusion and one green/aqua fusion. (c) FISH signal pattern 3 months post imatinib showing no evidence of CHIC2 deletion.

TABLE 2: Differential diagnoses of hypereosinophilia.

|            |                                               |
|------------|-----------------------------------------------|
| Reactive   | Helminthiasis                                 |
|            | T-cell lymphoma                               |
|            | Lymphocyte-variant hypereosinophilic syndrome |
|            | Hodgkin disease                               |
| Clonal     | Chronic eosinophilic leukemia                 |
|            | Chronic myeloid leukemia                      |
|            | Acute myeloid leukemia                        |
|            | Systemic mastocytosis                         |
| Idiopathic | Idiopathic hypereosinophilic syndrome         |
|            | Idiopathic hypereosinophilia                  |

The Revised 2016 World Health Organization Classification of Eosinophilic Disorders recognizes myeloid/lymphoid neoplasms with eosinophilia and rearrangement of *PDGFRA*, *PDGFRB*, or *FGFR1*, or with *PCM-JAK2* as a distinct clinical entity. Chronic eosinophilic leukemia, not otherwise specified, and idiopathic hypereosinophilic syndrome are diagnoses of exclusion which require the elimination of a known reactive process, genetically defined myeloid malignancy, or a lymphocyte-variant hypereosinophilia (the clonal T-cell population produce a cytokine driven reactive eosinophilia) [9]. Chronic eosinophilic leukemia, not otherwise specified, and idiopathic hypereosinophilic syndrome are similar in that both conditions are associated with persistent hypereosinophilia (absolute eosinophil count  $>1.5 \times 10^9$  cells/L) with evidence of tissue damage. The exact underlying mechanisms of injury have not been well elucidated. It is postulated to be related to direct eosinophil infiltration, fibrosis, or thrombosis ultimately affecting a diverse array of organs including the cranial nerves, oesophagus, lungs, kidneys, skin, and heart [10]. As seen in our patient, there have been infrequent reports of polyarthrititis occurring with eosinophilia but without evidence of systemic involvement that is characteristically unresponsive to NSAIDs but ameliorated by corticosteroids [11, 12]. The distinction is made in favour of chronic eosinophilic leukemia, not otherwise specified, when a clonal cytogenetic or molecular genetic abnormality is established, or blast count is  $\geq 2\%$  in the peripheral blood or  $>5\%$  in the bone marrow [2]. In the absence of tissue

damage, the term idiopathic hypereosinophilia is preferred.

The *FIP1L1-PDGFR* fusion gene, a constitutively activated tyrosine kinase, arises as a result of a deletion on chromosome 4q12 [13]. The *CHIC2* gene is located in this region. As such, the *FIP1L1-PDGFR* fusion gene is often referred to as “CHIC2 deletion” [14]. This is usually detected with FISH but can also be detected by RT-PCR. A significant majority of the patients with this fusion gene are sensitive to tyrosine kinase inhibitors [5] and primary or secondary resistance to imatinib is rare [15]. Discontinuation of therapy may, however, lead to relapse [16].

4. Conclusion

In conclusion, physicians should be on high alert when eosinophilia occurs with end-organ damage. The laboratory evaluation for such patients, after elimination of reactive causes, should include screening for the *FIP1L1-PDGFR* fusion gene, and if found, treatment must be commenced with imatinib. In the absence of a tyrosine kinase inhibitor, hydroxyurea is a viable alternative.

Data Availability

Deidentified data supporting this case report are available to researchers who meet the criteria for access to confidential data from the corresponding author upon reasonable request.

## Consent

The patient gave signed informed consent for the publication of this case report.

## Conflicts of Interest

The authors declare no conflicts of interest regarding the publication of this article.

## Acknowledgments

The authors wish to acknowledge the nurses of the haematology department, KBTH.

## References

- [1] D. A. Arber, A. Orazi, R. Hasserjian et al., "The 2016 revision to the World Health Organization classification of myeloid neoplasms and acute leukemia," *Blood*, vol. 127, no. 20, pp. 2391–2405, 2016.
- [2] W. Shomali and J. Gotlib, "World Health Organization-defined eosinophilic disorders: 2022 update on diagnosis, risk stratification, and management," *American Journal of Hematology*, vol. 97, no. 1, pp. 129–148, 2022.
- [3] M. M. Crane, C. M. Chang, M. G. Kobayashi, and P. F. Weller, "Incidence of myeloproliferative hypereosinophilic syndrome in the United States and an estimate of all hypereosinophilic syndrome incidence," *The Journal of Allergy and Clinical Immunology*, vol. 126, no. 1, pp. 179–181, 2010.
- [4] A. Pardanani, S. R. Brockman, S. F. Paternoster et al., "FIP1L1-PDGFR $\alpha$  fusion: prevalence and clinicopathologic correlates in 89 consecutive patients with moderate to severe eosinophilia," *Blood*, vol. 104, no. 10, pp. 3038–3045, 2004.
- [5] J. V. Jovanovic, J. Score, K. Waghorn et al., "Low-dose imatinib mesylate leads to rapid induction of major molecular responses and achievement of complete molecular remission in FIP1L1-PDGFR $\alpha$ -positive chronic eosinophilic leukemia," *Blood*, vol. 109, no. 11, pp. 4635–4640, 2007.
- [6] P. Valent, A. D. Klion, H. P. Horny et al., "Contemporary consensus proposal on criteria and classification of eosinophilic disorders and related syndromes," *The Journal of Allergy and Clinical Immunology*, vol. 130, no. 3, pp. 607–612.e9, 2012.
- [7] R. Kurzrock, H. M. Kantarjian, B. J. Druker, and M. Talpaz, "Philadelphia chromosome-positive leukemias: from basic mechanisms to molecular therapeutics," *Annals of Internal Medicine*, vol. 138, no. 10, pp. 819–830, 2003.
- [8] I. Maric, J. Robyn, D. D. Metcalfe et al., "KIT D816V-associated systemic mastocytosis with eosinophilia and FIP1L1/PDGFR $\alpha$ -associated chronic eosinophilic leukemia are distinct entities," *The Journal of Allergy and Clinical Immunology*, vol. 120, no. 3, pp. 680–687, 2007.
- [9] E. Cogan, L. Schandené, A. Crusiaux, P. Cochaux, T. Velu, and M. Goldman, "Brief report: clonal proliferation of type 2 helper T cells in a man with the hypereosinophilic syndrome," *New England Journal of Medicine*, vol. 330, no. 8, pp. 535–538, 1994.
- [10] P. Akuthota and P. F. Weller, "Spectrum of eosinophilic end-organ manifestations," *Immunology and Allergy Clinics of North America*, vol. 35, no. 3, pp. 403–411, 2015.
- [11] C. H. Tay, "Eosinophilic arthritis," *Rheumatology*, vol. 38, no. 12, pp. 1188–1194, 1999.
- [12] H. Yamabe, F. Kudo, and M. Shimada, "Eosinophilic arthritis—a case report," *Clinical Case Reports*, vol. 9, no. 3, pp. 1220–1222, 2021.
- [13] J. Cools, D. J. DeAngelo, J. Gotlib et al., "A tyrosine kinase created by fusion of the PDGFRA and FIP1L1 genes as a therapeutic target of imatinib in idiopathic hypereosinophilic syndrome," *New England Journal of Medicine*, vol. 348, no. 13, pp. 1201–1214, 2003.
- [14] A. Pardanani, R. P. Ketterling, S. R. Brockman et al., "CHIC2 deletion, a surrogate for FIP1L1-PDGFR $\alpha$  fusion, occurs in systemic mastocytosis associated with eosinophilia and predicts response to imatinib mesylate therapy," *Blood*, vol. 102, no. 9, pp. 3093–3096, 2003.
- [15] S. Q. Qu, T. J. Qin, Z. F. Xu et al., "Long-term outcomes of imatinib in patients with FIP1L1/PDGFR $\alpha$  associated chronic eosinophilic leukemia: experience of a single center in China," *Oncotarget*, vol. 7, no. 22, pp. 33229–33236, 2016.
- [16] M. Baccarani, D. Cilloni, M. Rondoni et al., "The efficacy of imatinib mesylate in patients with FIP1L1-PDGFR-positive hypereosinophilic syndrome. Results of a multicenter prospective study," *Haematologica*, vol. 92, no. 9, pp. 1173–1179, 2007.