

Free floating pigmented vitreous cyst

A 32-years-old female was referred for a mass in her left eye detected on routine examination. The ocular examination was normal with unaided visual acuity of 20/20 in her left eye. There were no signs of ocular trauma/inflammation. A single, pigmented, free-floating cyst was noted in the anterior vitreous [Fig. 1a and c] that showed speckled bright areas on infrared reflectance imaging [Fig. 1b]. In view of no symptoms, the patient was advised conservative management. These cysts have been reported rarely. These may represent choristoma of the hyaloid vascular system or may originate from ciliary epithelium. Acquired cysts can be found in association with retinoschisis, retinitis pigmentosa, trauma, coloboma, retinal reattachment surgeries and intraocular inflammation.^[1,2] Though usually asymptomatic, vitreous cysts can disturb visual function when cyst floats into the visual axis. A period of observation should be recommended before invasive intervention in the form of laser cystotomy or vitrectomy.^[3]

Declaration of patient consent

The authors certify that they have obtained all appropriate patient consent forms. In the form the patient(s) has/have given his/her/their consent for his/her/their images and other clinical information to be reported in the journal. The patients understand that their names and initials will not be published and due efforts will be made to conceal their identity, but anonymity cannot be guaranteed.

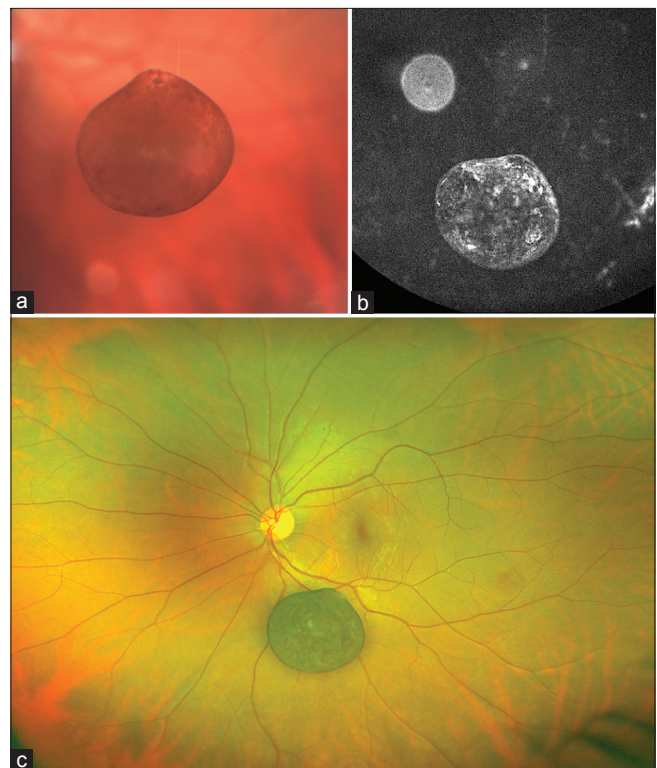

Figure 1: Fundus colour photograph (a) and ultra-widefield pseudocolour photograph (c) of the left eye of a 32-year-old female showing pigmented vitreous cyst. Infrared imaging shows multiple areas of hyperreflectance over the surface of cyst (b)

Financial support and sponsorship

Nil.

Conflicts of interest

There are no conflicts of interest.

*Vinod Kumar, Shreyans Jain,
Amber Amar Bhayana, B Shilky Singh*

Dr. Rajendra Prasad Centre for Ophthalmic Sciences, All India
Institute of Medical Sciences, New Delhi, India

Correspondence to: Dr. Shreyans Jain,

Dr. Rajendra Prasad Centre for Ophthalmic Sciences, All India
Institute of Medical Sciences, New Delhi, India.
E-mail: shreyansjainmam@yahoo.com

References

1. Cruciani F, Santino G, Salandri AG. Monolateral idiopathic cyst of the vitreous. *Acta Ophthalmol Scand* 1999;77:601-3.
2. Tuncer S, Bayramoglu S. Pigmented free-floating vitreous cyst in a patient with high myopia and uveal coloboma simulating choroidal

melanoma. *Ophthalmic Surg Lasers Imaging* 2011;42:e49-52.

3. Nork TM, Millecchia LL. Treatment and histopathology of a congenital vitreous cyst. *Ophthalmology* 1998;105:825-30.

This is an open access journal, and articles are distributed under the terms of the Creative Commons Attribution-NonCommercial-ShareAlike 4.0 License, which allows others to remix, tweak, and build upon the work non-commercially, as long as appropriate credit is given and the new creations are licensed under the identical terms.

Access this article online

Access this article online	
Quick Response Code:	Website: www.ijo.in
	DOI: 10.4103/ijo.IJO_855_18

Cite this article as: Kumar V, Jain S, Bhayana AA, Singh BS. Free floating pigmented vitreous cyst. *Indian J Ophthalmol* 2019;67:140-1.