

CalliSpheres drug-eluting beads transarterialchemoembolization in the treatment of liver metastases from breast cancer

Initial experience in 14 patients

Xu Chang, MD^{a,b}, Peng Sun, MD^{a,b}, Jianxin Zhang, MD^{a,b}, Lin Zhang, MD^{a,b}, Huiyong Wu, MD^{a,b}, Yinfa Xie, BS^{a,b}, Jibing Liu, MD^{a,b,*}

Abstract

Breast cancer patients with liver metastases are associated with high mortality. However, no standardized treatment approach is available for these patients who have undergone chemotherapy and hormonal therapy. We aimed to assess the clinical outcomes of patients with breast cancer liver metastases (BCLM) who underwent drug-eluting beads used for transarterial-chemoembolization (DEB-TACE).

We retrospectively enrolled 14 patients with 39 lesions who underwent DEB-TACE for liver metastases following mastectomy for primary breast cancer. The incidence of complications, overall survival (OS), and local tumor progression-free survival (PFS) were assessed.

A total of 14 patients with 39 liver metastases were treated with DEB-TACE from July 2017 to July 2020. The objective response rates (ORR) and disease control rates (DCR) were 71.4% and 92.8% at the 3-month period and 50% and 71.4% at the 6-month period, respectively. During the follow-up period the local tumor PFS was 8.0 months. The median OS was 20.0 months (range, 8–40 months) and the 1-, 2-year OS rates were 84.4% and 47.4%, respectively. No severe complications caused by this technique were detected.

DEB-TACE for BCLM was characterized as a low trauma technique, with a limited number of complications. The results indicated that this method was safe and effective for patients with BCLM and could be widely adopted as a palliative treatment in clinical practice.

Abbreviations: BCLM = breast cancer liver metastases, DEB-TACE = drug-eluting beads used for transarterialchemoembolization, OS = overall survival.

Keywords: drug-eluting beads used for transarterial-chemoembolization, liver metastases, metastatic breast cancer, overall survival

Editor: Maya Saranathan.

This work was partly supported by Shandong Province Natural Science ZR2020QH177.

The authors have no conflicts of interest to disclose

Availability of data and materials: The datasets used and/or analysed during the current study are available from the corresponding author on reasonable request. The datasets generated during and/or analyzed during the current study are

available from the corresponding author on reasonable request.

^a Department of Interventional Therapy II, Shandong Cancer Hospital and Institute, Jinan, China, ^b Shandong First Medical University and Shandong Academy of Medical Sciences, Jinan, China.

* Correspondence: Jibing Liu, Department of Interventional Therapy II, Shandong Cancer Hospital and Institute, Jinan, China, Shandong First Medical University and Shandong Academy of Medical Sciences, Jinan, China (e-mail: 13021710539@163.com).

Copyright © 2021 the Author(s). Published by Wolters Kluwer Health, Inc. This is an open access article distributed under the terms of the Creative Commons Attribution-Non Commercial License 4.0 (CCBY-NC), where it is permissible to download, share, remix, transform, and buildup the work provided it is properly cited. The work cannot be used commercially without permission from the journal.

How to cite this article: Chang X, Sun P, Zhang J, Zhang L, Wu H, Xie Y, Liu J. CalliSpheres drug-eluting beads transarterial-chemoembolization in the treatment of liver metastases from breast cancer: Initial experience in 14 patients. Medicine 2021;100:52(e28407).

Received: 15 June 2021 / Received in final form: 9 November 2021 / Accepted: 6 December 2021

http://dx.doi.org/10.1097/MD.00000000028407

1. Introduction

Breast cancer is the most common malignant tumor that threatens women health worldwide. In 2017, approximately 252,710 women were identified as newly diagnosed breast cancer cases in the United States.^[1] Despite the rapid development of medical imaging technology, the early diagnostic rate of breast cancer has greatly increased, whereas approximately 2.4% to 6% of patients still have organ metastases at the time of the first diagnosis.^[2–4] The common metastatic organs are the bone, lung, liver, and brain. Conventionally, patients with bone metastases may exhibit a better prognosis. The presence of breast cancer liver metastases (BCLM) renders a poor prognosis. This is also caused due to the limited availability of appropriate detection methods and the insensitivity of different types of clinical therapies. Unfortunately, approximately half of breast cancer patients will eventually develop liver metastases and will exhibit a median untreated survival time period as low as 4 months.^[5]

In contrast to liver metastases from colorectal cancer, despite being confined to the liver, BCLM are still considered as a systemic disease because of differences in the metastatic routes, biological characteristics. Hence, the mainstay treatments of BCLM are chemotherapy, hormonal therapy, and supportive care. In contrast to the widely accepted local treatment strategy for liver metastasis from colorectal cancer, local treatments for BCLM are rarely performed, and the results vary. In recent years, interventional oncology techniques have gained more attention for the treatment of patients with primary and secondary hepatic malignancies. Although the treatment option for BCLM is palliative, different local treatment modalities such as transarterial-chemoembolization (TACE), radiofrequency ablation (RFA),^[6,7] microwave ablation (WMA),^[8,9] cryoablation (CA),^[10] and laser-induced thermotherapy (LITT)^[11] have been applied together with systemic chemotherapeutic agents in order to improve outcomes and also achieved promising results.

The drug-eluting bead transarterial-chemoembolization (DEB-TACE) is a novel drug delivery system, which uses microspheres as embolic agents loaded on chemotherapy drugs. This method has been applied into clinical practice and offers higher intratumoral concentration and lower systemic drug concentrations compared with those noted during conventional TACE (c-TACE). However, the majority of the studies have focused on the evaluation of the efficacy and safety of DEB-TACE applied in patients with primary liver cancer. Few studies have examined DEB-TACE for BCLM to date and the effect of DEB-TACE for BCLM has not been confirmedly established.

Therefore, the present study aimed to retrospectively evaluate the efficacy and safety of CalliSpheres drug-eluting beads used for transarterial-chemoembolization in the treatment of BCLM.

2. Materials and methods

2.1. Patients

A total of 14 patients with BCLM who underwent DEB-TACE at the Shandong Cancer Hospital and Institute from July 2017 to July 2020 were enrolled in the present study. The following inclusion criteria were applied: biopsy-proven liver metastatic lesions from breast cancer, failure of established chemotherapies and/or hormone therapy regimen, or cessation of therapy due to toxic side effects; liver function status at Child-Pugh class A or B; Eastern Cooperative Oncology Group (ECOG) score no >2; the absence of infection; the result of laboratory examinations should meet the following criteria: platelet count $>50 \times 10^{9}$ /L, hemoglobin >8.0g/dL, prolongation of the prothrombin time <6 seconds, albumin >2.8 g/dL, bilirubin <51 µmol/L, alanine and aspartate aminotransferase <3 times of the upper limit of the normal range, serum creatinine <1.5 times of the upper limit of the normal range; stable extrahepatic metastases (skeletal metastases, lymph node, or pulmonary metastasis), and expected survival time higher than 6 months.

In addition, patients with liver or renal failure, contraindications for the arterial procedure, presence of serious acute or chronic illness, ascites, liver abscess, and those with allergy to the chemoembolization reagents were excluded from this study.

The present study was conducted according to the basic principles of the Declaration of Helsinki and approved by the Ethical Committee of the Shandong Cancer Hospital and Institute. Written informed consents were collected from all patients.

2.2. Procedures

2.2.1. The process of loading chemotherapy agents. Callispheres (Jiangsu Hengrui Medicine Co. Ltd., Jiangsu, China) beads (100–300 μ m or 300–500 μ m) were applied as the carrier to load epirubicin or gemcitabine. Epirubicin's loading dose ranged from 60 to 80 mg, whereas the dose of gemcitabine was 400 mg. The loading process was as follows: chemoembolization reagents were dissolved at a concentration of 20 mg/mL; 1 vial of

CalliSpheres beads was stirred and the supernatant was extracted. Subsequently, the beads and the chemoembolization solution were mixed by a tee joint; the mixed solution was shaken and allowed to stand for 30 minutes at room temperature. Subsequently, the non-ionic contrast agent was added and the mixed solution was allowed to stand for an additional 5 minutes for further application.

2.2.2. The process of DEB-TACE. Following local disinfection and anesthesia, percutaneous right femoral artery puncture intubation was performed with a modified Seldinger technique and the right femoral artery was punctured. Subsequently, a 5F-RH (Terumo, Japan) catheter was introduced through a 5-F vascular sheath and placed into the common hepatic artery under Digital subtraction angiography guidance to detect the tumor supplying vessels. If the tumor feeding artery was definite, a 2.7-F Progreat microcatheter (Terumo, Japan) was advanced superselectively into the vessel to perform the embolization. However, if no definite tumor-feeding artery was present, highly selective administration involved embolization of branches leading from the hepatic arteries. The lesion or its feeding branches were preferably selected. The embolization was terminated until the stasis of the contrast agent flow was evident; after approximately 5 minutes, another angiography was performed and the embolization was repeated if the blushed tumor was still evident (Fig. 1).

2.3. Treatment assessment and follow-up

Individualized computed tomography (CT) or magnetic resonance imaging (MRI) was performed within 1 week prior to initial DEB-TACE in order to evaluate the baseline tumor imaging. Each patient underwent a contrast-enhanced CT scan 1 month following DEB-TACE in order to assess the local tumor response according to the modified Response Evaluation Criteria in Solid Tumors (mRECIST). The objective response (OR) was defined as complete remission (CR) plus partial remission (PR) and the disease control (DC) was defined as CR, PR plus stable disease (SD). The progression of disease (PD) was defined as local recurrence and the presence of new lesions, as well as a combination of both (overall recurrence). The OS was gauged from the date of the initial DEB-TACE until death or the last follow-up visit. The local tumor PFS was calculated as the time between the initial DEB-TACE and the appearance of new lesions in the liver or any increase in the size of the treated lesions (Fig. 2).

2.4. Safety

Liver function indices including albumin (ALB), total protein (TP), total bilirubin (TBIL), total bile acid (TBA), alanine aminotransferase (ALT), aspartate aminotransferase (AST), and alkaline phosphatase (ALP) were recorded prior to, at the 1-week post-DEB-TACE period and at the 1–3 month post-DEB-TACE treatment period in order to evaluate the influence of DEB-TACE on liver function. In addition, adverse events (AEs) including pain, fever, and nausea/vomiting were recorded during DEB-TACE operation and after 1 month of the DEB-TACE operation.

2.5. Statistical analysis

Statistical analyses were performed using the SPSS 22.0 software (IBM, IL, USA). The local control (LC), overall survival (OS), and local tumor progression-free survival (PFS) rates were calculated using Kaplan–Meier analyses.

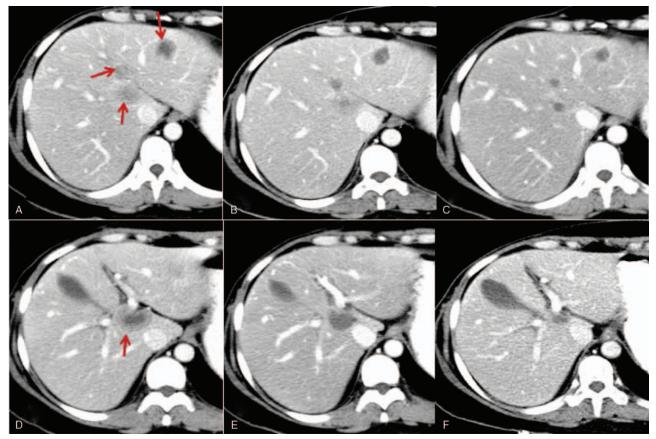

Figure 1. Image of a 49-year-old woman with BCLM who showed a partial response after DEB-TACE treatment. A, D: Portal phase image of contrast-enhanced CT showed low-attenuated lesions (red arrow): B, E: At 3-months follow-up CT, the metastasis lesions decreased: C, F: At 6-months follow-up CT, the liver metastases decreased significantly. BCLM = breast cancer liver metastases, CT = computed tomography, DEB-TACE = drug-eluting beads used for transarterial-chemoembolization.

3. Results

3.1. Clinical characteristics

The characteristics of the 14 patients are listed in Table 1. A total of 14 patients with 39 liver metastatic lesions were treated with DEB-TACE. All patients were women with a median age of 47 years (range, 36–61 years). The median liver metastasis size was 3.25 (2.4–5.8) cm. A total of 4 patients exhibited 1 metastatic tumor, whereas 1 exhibited 2 tumors, 3 had 3 tumors, and the remaining patient had 4 tumors. A total of 3 exhibited only liver metastasis, while 11 patients presented with >1 metastatic lesion (9, 4, and 2 had bone, lung, and brain metastases, respectively). Liver metastases were observed and were associated with a median of 34.5 months (range, 10–168 months) after the initial diagnosis.

In all patients, the primary breast tumor histological evaluation was adenocarcinoma, which was divided into invasive ductal carcinoma in 12 (86%) patients and invasive lobular carcinoma in 2 patients (14%). All patients were treated with mastectomy and 10 patients (71%) received postoperative radiotherapy (RT). At diagnosis, 4 patients (28%) were treated with neoadjuvant systemic therapy prior to surgery, while 12 patients (86%) received postoperative systemic chemotherapy. A total of 11 patients (79%) out of the entire cohort were ER positive (+), 8 patients (57%) were PR positive (+), and 3 patients (21%) were cerb-B2 positive (+). A total of 2 patients (14%) had triple negative (–) diseases.

3.2. Treatment prior to DEB-TACE

A total of 13 patients (93%) received chemotherapy during the interval between diagnosis of liver metastases and DEB-TACE. A total of 3 out of 13 patients were treated with the first line of chemotherapy, whereas 7 patients were treated with the second line and 3 patients received the third line of chemotherapy protocols. A total of 13 patients received systemic treatment prior to liver DEB-TACE and the regimens included anthracyclines, taxanes, capecitabine, and gemcitabine. A total of 3 patients with cerb-B2 (+) disease received trastuzumab and 1 patient was treated with combination therapy including trastuzumab and pyrotinib.^[12] A total of 11 patients who presented with positive hormone receptor status (+) received hormonal therapy. In addition, with regard to the local therapy, 2 patients performed cTACE, 1 patient received RFA and SBRT, and 1 patient accepted surgery prior to the DEB-TACE.

3.3. Post DEB-TACE treatment

A total of 7 patients from those who received post-DEB-TACE systemic treatment were treated with hormonal therapy. Among

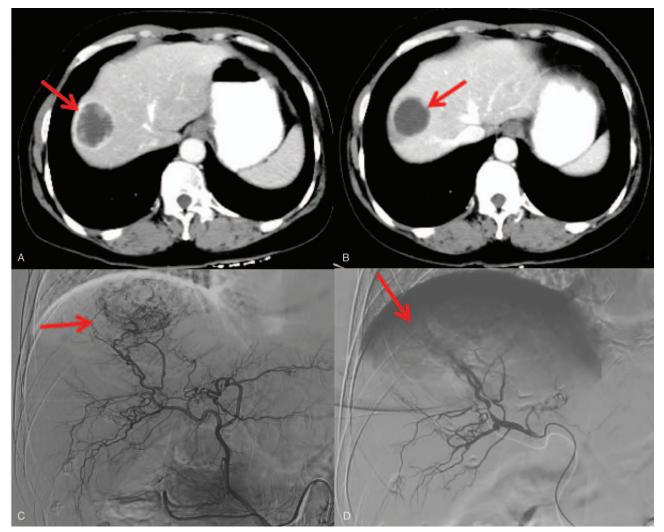

Figure 2. Hepatic arteriography and post DEB-TACE treatment in a 47-year-old complete responder patient. A. Portal phase image of contrast-enhanced CT showed a low-attenuated lesion (arrow). B. At 3-months follow-up CT, the lesion decreased without contrast enhancement. C. Angiography during the DEB-TACE procedure revealed a comparatively hypervascular lesion. D. Shows the final hepatic angiogram. No remaining tumor blush is visible. CT = computed tomography, DEB-TACE=drug-eluting beads used for transarterial-chemoembolization.

these 7 patients, 1 patient was treated with aromatase inhibitors following completion of systemic chemotherapy, 1 patient was combined with palbociclib and pyrotinib, and the remaining 5 patients received aromatase inhibitor treatment only. In addition, 2 patients were treated withpalbociclib only. One patient who had a BRAC mutation received olaparib, whereas 1 patient was treated with herceptin combined with gemcitabine and 1 patient received anlotinib, which is a novel receptor tyrosine kinase inhibitor. A total of 2 patients received no treatment (the details are shown in Table 1).

3.4. Procedure

The chemoembolization technical success rate was 100%. A total of 30 procedures were performed. A total of 4 patients underwent 1 procedure and 5 patients underwent 2 procedures. The remaining patients underwent 3 or 4 procedures. A dose of 60 mg of epirubicin was administered during 20 procedures and a dose of 80 mg was administered in 3 procedures. In addition, a dose of 400 mg gemcitabine was applied in 7 procedures. Among the

DEB-TACE procedures, 100 to $300\,\mu\text{m}$ was used in 26 procedures and the remaining used 300 to $500\,\mu\text{m}$.

3.5. Survival and treatment response of patients

The local tumor response rates are summarized in Table 2. CR, PR, and SD in DEB-TACE were achieved in 5, 5, and 3 patients at the 3-month period and in 3, 4, and 3 patients at the 6-month period, respectively, which resulted in OR and DC rates of 71.4% and 92.8% at 3 months and 50% and 71.4% at 6 months, respectively (Table 2). During the follow-up period, 5 (35.7%) patients did not survive and 9 (64.3%) remained alive till the end of the study. The local tumor PFS was 8.0 months (Fig. 3). The median OS was 20.0 months (range, 8–40 months) in all patients treated with DEB-TACE (Fig. 4), whereas the 1-, 2-year OS rates were 84.4% and 47.4%, respectively.

3.6. Recurrence

During the follow-up, 11 patients presented with a tumor progression in the DEB-TACE lesions or new lesions in the liver

Table 1

Treatment outcome of individual patients.

Case	Age	Pathology	Tumor stage	The intervals of liver metastases	No. of metastases	Maximum diameteroflesion, cm	Other metastases	s	Previous systemic therapy	Previous local therapy in liver	Adjuvant treatment	0S	Alive
1.	50	Infiltrating lobular carcinoma	pT2N3M0	14 months	4	2.4	Bone, brain, lung	C,	ET	None	None	15 months	Yes
2	42	Infiltrating ductal carcinoma	pT1aN1M0	12 months	3	2.8	Bone, lung	C,	ET	None	C, ET	24 months	Yes
3	49	Infiltrating ductal carcinoma	pT2N1M0	40 months	4	4.4	Bone	C,	ET	None	ET, Palbociclib, Pyrotinib	12 months	Yes
4	49	Infiltrating ductal carcinoma	pT2N3M0	38 months	4	2.4	Lung	C,	ET, H	CTACE	H, C	17 months	Yes
5	43	Infiltrating ductal carcinoma	pT2N1M0	148 months	3	5.8	Bone, brain, lung, ovary	C,	ET	CTACE	Anlotinib	20 months	No
6	61	Infiltrating ductal carcinoma	pT1N1M0	72 months	2	4.5	Bone	C,	ET	None	ET	12 months	Yes
7	53	Infiltrating lobular carcinoma	pT3N2M0	12 months	4	3.7	Bone	,	ET, H, Pyrotinib, Lapatinib	surgery	Palbociclib	15 months	No
8	60	Infiltrating ductal carcinoma	pT2N1M0	46 months	1	4.4	Pleura	C,	et, h	None	ET	35 months	Yes
9	56	Infiltrating ductal carcinoma	pT1N1M0	168 months	1	3.5	None	C,	ET	RFA+SBRT	ET	40 months	Yes
10	36	Infiltrating ductal carcinoma	pT3N3M0	12 months	4	3.0	Bone		ET, Palbociclib	none	Palbociclib	12 months	No
11	56	Infiltrating ductal carcinoma	pT2N3M0	10 months	1	4.8	None	C,	ET	None	None	10 months	Yes
12	42	Infiltrating ductal carcinoma	pT2N2M0	46 months	3	3.7	Bone		H, ET, Everolimus	None	ET	14 months	No
13	39	Infiltrating ductal carcinoma	pT3N1M0	31 months	4	4.2	Bone		ET, Palbociclib	None	Olaparib	8 months	No
14	47	Infiltrating ductal carcinoma	pT1N0M0	21 months	1	3.9	None		ET	None	ET	8 months	Yes

CTx = chemotherapy, ET = endocrine hormonal therapy, H = Herceptin, cTACE = conventional transcatheter arterial chemoembolization, RFA = radio frequency ablation, SBRT = stereotactic body radiotherapy.

or other organs. When these 11 patients were diagnosed with disease progression, 4 patients showed intra- and extrahepatic recurrences and 7 showed only intrahepatic recurrences. Among the 7 patients with intrahepatic recurrences only, 5 showed recurrence only in the remnant liver without recurrences at the lesions treated by DEB-TACE. The single-intrahepatic-recurrence patients mainly underwent another cycle DEB-TACE or SBRT and ablation. The patients with multiple and extrahepatic recurrences underwent chemotherapy, hormonal therapy, supportive treatment. The details of recurrences are present in Table 3.

3.7. Safety profiles of DEB-TACE treatment

With regard to the safety profiles, the most common complication was the post-embolization syndrome. A total of 12 (85.7%), 6

Table 2						
Local tumor response at 3 and 6 months after DEB-TACE. 3 months 6 months						
CR	5 (35.7%)	3 (21.4%)				
PR	5 (35.7%)	4 (28.6%)				
SD	3 (21.4%)	3 (21.4%)				
PD	1 (7.2%)	4 (28.6%)				

CR = complete remission, DEB-TACE = drug-eluting beads used for transarterial-chemoembolization, PD = progression of disease, PR = partial remission, SD = stable disease.

(42.9%), 8 (57.1%), and 4 (28.6%) cases presented with pain, vomiting, fever, and nausea respectively. Serum transaminase levels were elevated in 6 patients. Bone marrow toxicity was detected in 4 patients. They all recovered spontaneously or as a result of timely symptomatic supportive treatment within a week. No other severe complications caused by this technique were detected.

4. Discussion

In contrast to colorectal cancer liver metastases, BCLMs are still considered a systemic disease due to differences in the metastatic routes and distinct biological characteristics. Therefore, systemic therapy such as chemotherapy, hormonal therapy is the mainstay and standard treatment of metastatic breast cancer instead of local therapy.

Although chemotherapy prolongs the survival and delays the progression of patients with BCLM, the survival rates are still quite poor with median survival ranging from 3 to 25 months following systemic treatments.^[13] Due to the poor prognosis associated with current treatments, local therapy to oligometa-static lesion has gathered increasing interest by reducing the tumor burden and improving survival rates. Currently, several approaches including surgical resection, RFA, CA, TACE, MWA, or SBRT have been applied in a selected group of patients and the results vary. These outcomes are summarized in Table 4. Theoretically, surgery is an optional choice in BCLM,

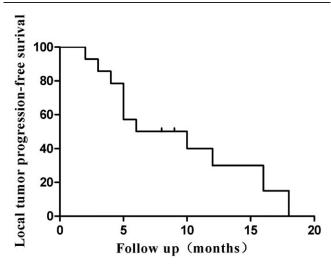

Figure 3. Local tumor progression-free survival curve of DEB-TACE for metastatic hepatic tumors from breast cancer. DEB-TACE=drug-eluting beads used for transarterial-chemoembolization.

but its efficacy remains controversial due to relatively high morbidity or mortality derived from their innate invasiveness and consequently is performed only for a selective cohort of patients. Weinrich et al^[20] reported that in 29 BCLM patients, the 1-year survival rate of resected patients (n=21) was 86%, whereas that of non-resected patients (n=8) was 37.5% following liver resection. The significant prognostic factors were R0 resection, low T- and N-stages as well as a low-grade histopathology of the primary tumor, lower number of liver metastases, and a longer

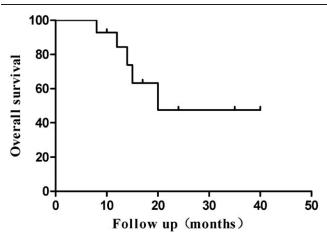

Figure 4. Overall survival curve of DEB-TACE for metastatic hepatic tumors from breast cancer. DEB-TACE=drug-eluting beads used for transarterial-chemoembolization.

time interval between primary surgery and the occurrence of liver metastasis. In the Lubrano et $al^{[21]}$ study, 16 patients were investigated who underwent partial liver resection for BCLM. Their 1-, 3-, and 5-year OS rates were 94%, 61%, and 33%, respectively. The median survival rate was 42 months. Percutaneous ablations, such as, RFA, MWA, and CA are now considered a good alternative treatment for those high-risk surgical patients and have shown promising results. The literature demonstrated that the BCLM patients who carried out RFA exhibited favorable outcomes, whereas the local control rates were over 90% and the median survival was 10.9 to 60

Table 3		
Treatment	in 11 recurred patients.	

	Treatment after recurrence						
Recurrence pattern	CTx	ET	Α	SBRT	DEB-TACE	noTx	Total
Intrahepatic recurrences in DEB-TACE lesions	0	0	0	1	1	0	2
Intrahepatic recurrences in the remnant liver							5
Single	0	0	1	0	1	0	2
Multiple	0	0	0	0	2	1	3
Intra- and extrahepatic recurrences	1	1	0	0	0	2	4

A=ablation, CTx=chemotherapy, DEB-TACE=drug-eluting bead transarterial-chemoembolization, ET=endocrine hormonal therapy, SBRT=stereotactic body radiotherapy, Tx=treatment.

Table 4

Reported series of patients treated with local treatment for breast cancer l	liver metastases.
--	-------------------

Reference	No. of patients/lesions	Local treatment LM	Mean tumor diameter cm (range)	Local control	PFS (month)	OS (month)	
Cianni et al, ^[14]	52/	RE	NA	90%	NA	11.5	
Carrafiello et al,[15]	13/21	RFA	3.5 (0-70)	66.7%	NA	10.9	
Meloni et al, ^[6]	52/87	RFA	2.5(0.7-5.0)	97%	NA	29.9	
Jakobs et al, ^[7]	43/111	RFA	2.0 (0.5-8.5)	NA	10.5	58.6	
lannitti et al, ^[16]	87/224	WMA	3.6 (0.5–9)	97.3%	NA	47% alive at 19 months	
Lin et al, ^[17]	23/	TACE	NA	83%	8.0	17.0	
Eichler et al, ^[18]	41/	TACE	NA	46.3%	3.3	10.2	
Onal et al, ^[19]	22/29	SBRT	2.2 (1.4-6.0)	1 year 100%	1 year 38%	1 year 85%	
				2 year 88%	2 year 8%	2 year 57%	
Weinrich et al ^[20]	29/56	S	NA	NA	NA	1 year 86%	
Lubrano et al ^[21]	16/22	S	3.5 (1.0–10)	NA	NA	42	
Zhang et al ^[10]	17/39	CA	4.0 (2.5–7.5)	3 month 84%	NA	1 year 70.6%	

CA = cryoablation, RE=99/radioembolisation, RFA = radiofrequency ablation, S = surgery, SBRT = stereotactic body radiotherapy, TACE = transcatheter arterial chemoembolization, WMA = microwave ablation.

months. The local tumor progression occurred in a percentage of 13.5% to 58% of treated lesions and the 5-year survival rates ranged from 27% to 30%.^[6,15,22,23] WMA indicated a better effectiveness of the method compared with the RFA (100% vs 85-97% coverage of metastatic lesions), a mean survival time of 32 months, and a local progression rate of 9.6%.^[8,9,16] Unfortunately, whether RFA or WMA intrahepatic- progression at new sites remain common and long term effect is needed to be proven. In addition, reports of CA and SBRT that have examined the treatment efficacy of BCLM are limited. Onal et al^[19] reported the effectiveness and safety of SBRT for the treatment of BCLM. The 1- and 2-year OS rates were 85% and 57%, and the 1- and 2-year PFS rates were 38% and 8%, respectively. In the study by Zhang et al,^[10] the CA procedure was used and the 1year survival from the time of cryoablation was 70.6%, which led to a significant improvement of the quality of life.

Conventional TACE (c-TACE) offers an alternative noninvasive, and approach for BCLM. The median OS of BCLM who received c-TACE ranged from 10.2 to 21.8 months, whereas the median PFS ranged from 3.0 to 7.9 months, while the tumor response rates ranged from 7% to 13%.^[18,24–26] The DEB-TACE is currently considered an optimal treatment for PHC patients.^[27,28] Currently, it is also widely performed in the treatment of secondary liver malignancies patients. The Response rate (CR+PR) ranges from 10% to 78%. However, the majority of the data regarding the use of DEB-TACE for treating liver metastases are drawn from reports on patients with colorectal cancer,^[29-32] whereas the data regarding DEB-TACE applied in BCLM are limited. Lin et al^[17] published a study with Doxorubicin-Loaded 70-1501m microspheres for liver dominant metastatic breast cancer in 23 patients. They reported a median PFS of 8 months and a median OS of 17 months. The disease control rate and response rate at the 3-month period were 83% and 26% respectively. In the present study, 14 patients who underwent DEB-TACE indicated a median OS of 20 months (range 8-40 months). The local tumor PFS was 8.0 and the 1-, 2-year OS rates were 84.4% and 47.4% respectively. The response rates at the 3- and 6month periods were 71.4% and 50.0%, respectively. We almost shared the same experience with the study reported by Lin et al, although a better response rate was reported (71.4% vs 26%). In the latter study, in order to avoid missing metastases and unmasking the metastases that were not detected in CT, the authors used a lobar method of chemoembolization administration. However, in the present study, highly selective administration was demanded as far as possible and this may have caused a more complete embolization and reduced liver damage. In addition, different systemic treatments were applied in 86% (12/14) patients. Therefore, micrometastases in the liver can also be controlled despite the selection process. These reasons may be attributed to the relative high response rate.

The most common complication experienced by almost all patients undergoing this type of treatment is the post-embolization syndrome with pain in the right upper quadrant, nausea, vomiting fever, and elevation of liver enzymes. They all recovered spontaneously or as a result of timely symptomatic supportive treatment and no procedure-related death occurred within 3 months. These results may be attributed to the deliberate selection of qualified patients as well as the highly selective administration in the procedure.

To sum up, in the present study we demonstrated the effectiveness and safety of DEB-TACE in the treatment of BCLM patients. The objective response rates and disease control rates

were 71.4% and 92.8% at the 3-month period and 50% and 71.4% at the 6-month period, respectively. A satisfied local control rate was observed in BCLM after DEB-TACE. In addition, 81.8% (9/11) of patients had disease progression in other organs or in the remnant liver other than the DEB-TACE treated lesions, thus effective systemic treatment is required to improve treatment outcomes. In our study, 76.9% (10/13) of patients were treated with second or third line chemotherapy prior to DEB-TACE, which may respond poor to any local therapies. So we considered earlier DEB-TACE may result in a better prognosis and further research are necessary to support our thoughts. Moreover, DEB-TACE of liver metastases was well tolerated, and no fatal complications were detected in our study. Currently, TACE has become a regular treatment modality for many malignancies in our institution. More than 4000 TACE procedures were performed every year in our institution and provided the surgeon sufficiently skilled to perform the procedure, fatal side-effects related to the technique are extremely rare. Thus, DEB-TACE seems to be an effective and safe treatment option for BCLM patients.

The present study contains certain limitations. Initially, it contained a retrospective study design, a relatively small cohort, and a short follow-up time. In addition, the majority of the patients of the study had received multiple local or systemic therapies prior to DEB-TACE, which may have led to a relative poor OS and PFS. Also, as different chemotherapeutic drugs were used among the studies (including epirubicin or gemcitabine), it may have a certain impact on the results. Lastly, the systemic treatment varied prior to and following DEB-TACE, which may have potentially influenced the treatment outcomes.

5. Conclusions

DEB-TACE for BCLM is characterized as a low trauma technique, with few complications. The results suggested that it is safe and effective for patients with BCLM. Furthermore, as DEB-TACE gradually develops into a mature technique, this approach could be widely applied as a valid alternative treatment option for patients who are not suitable for surgical resection or develop resistance for systemic therapy. The authors' initial experience of DEB-TACE seems promising and could be further used and explored for its utility in the systemic treatment of metastasis in further trials using a prospective, controlled design.

Author contributions

Conceptualization: Xu Chang, Jibing Liu, Yinfa Xie.

- Data curation: Xu Chang, Peng Sun, Jianxin Zhang, Lin Zhang, Huiyong Wu.
- Formal analysis: Xu Chang, Peng Sun, Jianxin Zhang, Lin Zhang, Huiyong Wu, Jibing Liu, Yinfa Xie.
- Investigation: Xu Chang, Peng Sun.
- Project administration: Jibing Liu, Yinfa Xie.
- Writing original draft: Xu Chang.
- Writing review & editing: Peng Sun, Jianxin Zhang, Lin Zhang, Huiyong Wu, Jibing Liu, Yinfa Xie.

References

- Siegel RL, Miller KD, Jemal A. Cancer Statistics, 2017. CA Cancer J Clin 2017;67:7–30.
- [2] Li J, Zhang BN, Fan JH, et al. A nation-wide multicenter 10-year (1999-2008) retrospective clinical epidemiological study of female breast cancer in China. BMC Cancer 2011;11:364. doi: 10.1186/1471-2407-11-364.

- [3] Jung KW, Won YJ, Kong HJ, Oh CM, Shin A, Lee JS. Survival of korean adult cancer patients by stage at diagnosis, 2006-2010: national cancer registry study. Cancer Res Treat 2013;45:162–71.
- [4] Chutia N, Malakar S, Abdel-Rafee G, et al. Practice of Breast Self-Examination and Knowledge of Breast and Cervical Cancer Screening: A bi-national Survey in Africa. 2020;https://www.researchgate.net/publica tion/347197786.
- [5] Wyld L, Gutteridge E, Pinder SE, et al. Prognostic factors for patients with hepatic metastases from breast cancer. Br J Cancer 2003;89:284–90.
- [6] Meloni MF, Andreano A, Laeseke PF, Livraghi T, Sironi S, Lee FTJr. Breast cancer liver metastases: US-guided percutaneous radiofrequency ablation– intermediate and long-term survival rates. Radiology 2009;253:861–9.
- [7] Jakobs TF, Hoffmann RT, Schrader A, et al. CT-guided radiofrequency ablation in patients with hepatic metastases from breast cancer. Cardiovasc Intervent Radiol 2009;32:38–46.
- [8] Lorentzen T, Skjoldbye BO, Nolsoe CP. Microwave ablation of liver metastases guided by contrast-enhanced ultrasound: experience with 125 metastases in 39 patients. Ultraschall Med 2011;32:492–6.
- [9] Abe H, Kurumi Y, Naka S, et al. Open-configuration MR-guided microwave thermocoagulation therapy for metastatic liver tumors from breast cancer. Breast Cancer 2005;12:26–31.
- [10] Zhang W, Yu H, Guo Z, et al. Percutaneous cryoablation of liver metastases from breast cancer: initial experience in 17 patients. Clin Radiol 2014;69:231–8.
- [11] Mack MG, Straub R, Eichler K, Sollner O, Lehnert T, Vogl TJ. Breast cancer metastases in liver: laser-induced interstitial thermotherapy–local tumor control rate and survival data. Radiology 2004;233:400–9.
- [12] Blair HA. Pyrotinib: first global approval. Drugs 2018;78:1751-5.
- [13] Pivot X, Asmar L, Hortobagyi GN, Theriault R, Pastorini F, Buzdar A. A retrospective study of first indicators of breast cancer recurrence. Oncology 2000;58:185–90.
- [14] Cianni R, Pelle G, Notarianni E, et al. Radioembolisation with (90)Ylabelled resin microspheres in the treatment of liver metastasis from breast cancer. Eur Radiol 2013;23:182–9.
- [15] Carrafiello G, Fontana F, Cotta E, et al. Ultrasound-guided thermal radiofrequency ablation (RFA) as an adjunct to systemic chemotherapy for breast cancer liver metastases. Radiol Med 2011;116:1059–66.
- [16] Iannitti DA, Martin RC, Simon CJ, et al. Hepatic tumor ablation with clustered microwave antennae: the US Phase II trial. HPB 2007;9:120-4.
- [17] Lin YT, Medioni J, Amouyal G, Dean C, Sapoval M, Pellerin O. Doxorubicin-loaded 70-150 mum microspheres for liver-dominant metastatic breast cancer: results and outcomes of a pilot study. Cardiovasc Intervent Radiol 2017;40:81–9.
- [18] Eichler K, Jakobi S, Gruber-Rouh T, Hammerstingl R, Vogl TJ, Zangos S. Transarterial chemoembolisation (TACE) with gemcitabine: phase II study in patients with liver metastases of breast cancer. Eur J Radiol 2013;82:e816–22.

- [19] Onal C, Guler OC, Yildirim BA. Treatment outcomes of breast cancer liver metastasis treated with stereotactic body radiotherapy. Breast 2018;42:150–6.
- [20] Weinrich M, Weiss C, Schuld J, Rau BM. Liver resections of isolated liver metastasis in breast cancer: results and possible prognostic factors. HPB Surg 2014;2014:893829. doi: 10.1155/2014/893829.
- [21] Lubrano J, Roman H, Tarrab S, Resch B, Marpeau L, Scotte M. Liver resection for breast cancer metastasis: does it improve survival? Surg Today 2008;38:293–9.
- [22] Gunabushanam G, Sharma S, Thulkar S, et al. Radiofrequency ablation of liver metastases from breast cancer: results in 14 patients. J Vasc Interv Radiol 2007;18(1 pt 1):67–72.
- [23] Sofocleous CT, Nascimento RG, Gonen M, et al. Radiofrequency ablation in the management of liver metastases from breast cancer. AJR Am J Roentgenol 2007;189:883–9.
- [24] Giroux MF, Baum RA, Soulen MC. Chemoembolization of liver metastasis from breast carcinoma. J Vasc Interv Radiol 2004;15:289–91.
- [25] Vogl TJ, Naguib NN, Nour-Eldin NE, Eichler K, Zangos S, Gruber-Rouh T. Transarterial chemoembolization (TACE) with mitomycin C and gemcitabine for liver metastases in breast cancer. Eur Radiol 2010;20:173–80.
- [26] Wang M, Zhang J, Ji S, et al. Transarterial chemoembolisation for breast cancer with liver metastasis: a systematic review. Breast 2017;36:25–30.
- [27] Zhou GH, Han J, Sun JH, et al. Efficacy and safety profile of drug-eluting beads transarterial chemoembolization by CalliSpheres(R) beads in Chinese hepatocellular carcinoma patients. BMC cancer 2018;18:644. doi: 10.1186/s12885-018-4566-4.
- [28] Wu B, Zhou J, Ling G, Zhu D, Long Q. CalliSpheres drug-eluting beads versus lipiodol transarterial chemoembolization in the treatment of hepatocellular carcinoma: a short-term efficacy and safety study. World J Surg Oncol 2018;16:69. doi: 10.1186/s12957-018-1368-8.
- [29] Ranieri G, Niccoli Asabella A, Altini C, et al. A pilot study employing hepatic intra-arterial irinotecan injection of drug-eluting beads as salvage therapy in liver metastatic colorectal cancer patients without extrahepatic involvement: the first southern Italy experience. OncoTargets Ther 2016;9:7527–35.
- [30] Iezzi R, Marsico VA, Guerra A, et al. Trans-arterial chemoembolization with irinotecan-loaded drug-eluting beads (DEBIRI) and capecitabine in refractory liver prevalent colorectal metastases: a phase II single-center study. Cardiovasc Intervent Radiol 2015;38:1523–31.
- [31] Levy J, Zuckerman J, Garfinkle R, et al. Intra-arterial therapies for unresectable and chemorefractory colorectal cancer liver metastases: a systematic review and meta-analysis. HPB 2018;20:905–15.
- [32] Bhutiani N, Akinwande O, Martin RC2nd. Efficacy and toxicity of hepatic intra-arterial drug-eluting (Irinotecan) bead (DEBIRI) therapy in irinotecan-refractory unresectable colorectal liver metastases. World J Surg 2016;40:1178–90.