## Intraoperative optical coherence tomography-guided assessment of hydro-dissection procedure during cataract surgery

## Saumya Yadav, Ritika Mukhija, Amar Pujari, Radhika Tandon

**Key words:** Hydro-dissection, microscope-integrated intraoperative OCT, phacoemulsification

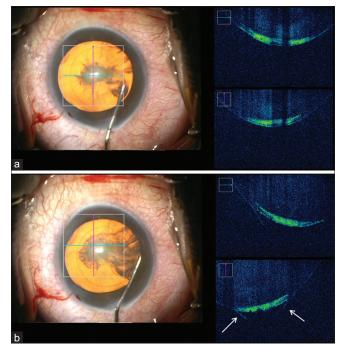

**Figure 1:** (a) Microscope-integrated intraoperative optical coherence tomography (MIOCT) focused on the posterior cortical-capsular interface. (b) Shows the initial stage of separation along with the posterior capsule and the cortical matter evident by posterior conical bulging of the posterior capsule (arrows)

Video Available on: www.ijo.in	
Access this article online	
Quick Response Code:	Website:
	www.ijo.in
	<b>DOI:</b> 10.4103/ijo.IJO_2255_19

Department of Ophthalmology, Dr. Rajendra Prasad Centre for Ophthalmic Sciences, AIIMS, New Delhi, India

Correspondence to: Dr. Saumya Yadav, Dr. Rajendra Prasad Centre for Ophthalmic Sciences, AIIMS, New Delhi - 110 029, India. E-mail: dr.sy17@gmail.com

Received: 10-Dec-2019 Accepted: 25-Feb-2020 Revision: 06-Feb-2020 Published: 24-Jul-2020 Patients posted for phacoemulsification underwent initial steps of wound construction and a continuous curvilinear capsulorhexis in a routine manner. Following this, microscope-integrated intraoperative optical coherence tomography (MIOCT) was focused along with the posterior cortical-capsular interface [Fig. 1a] and the surgeon performed a smooth hydro-dissection using a 27-gauge cannula mounted on a 2-cc syringe filled with balanced salt solution (BSS). The injected BSS jet traveled just underneath the anterior capsule and along with adjacent cortical matter till the equator. The dissection jet force then took a posterior course to reach the posterior pole of the cataractous lens. During this first phase, the separation between the cortex and capsule was minimal and quick, which was evident on MIOCT as initial shallow posterior bowing of the posterior capsule. In the second phase, fluid accumulated swiftly at the most dependent portion, that is, posterior pole [Fig. 1b], to cause a sudden expansile separation between the posterior-most cortical layer and posterior capsule. In the third phase, separation progressed in a centrifugal manner completing hydro-dissection [Fig. 2a] and a forward bulge of the lens was also evident clinically. However, even

**Figure 2:** (a) Demonstrates centrifugal spread of the hydro-dissection wave (arrows). (b) Following a complete hydro-dissection, the near-total separation is evident by a complete posterior displacement of the capsule and anterior displacement of the cortical matter with few tentacular adhesions (arrows) between the two

This is an open access journal, and articles are distributed under the terms of the Creative Commons Attribution-NonCommercial-ShareAlike 4.0 License, which allows others to remix, tweak, and build upon the work non-commercially, as long as appropriate credit is given and the new creations are licensed under the identical terms.

For reprints contact: WKHLRPMedknow\_reprints@wolterskluwer.com

Cite this article as: Yadav S, Mukhija R, Pujari A, Tandon R. Intraoperative optical coherence tomography-guided assessment of hydro-dissection procedure during cataract surgery. Indian J Ophthalmol 2020;68:1647-8.

after completion of the fluid wave, the separation between the posterior capsule and the posterior cortex was not entirely thoroughgoing. Few tentacular extensions of residual cortical matter persisted between the capsule and lens [Fig. 2b].

## Discussion

We observed hydro-dissection in 10 cases during routine cataract surgeries and found a more or less similar pattern of expansile separation at the interface [Video 1]. In some cases, the dissection was less evident due to varying levels of nuclear sclerosis and posterior cortical opacity. This MIOCT-based observation elucidates our understanding of the orientation of dissection forces *in vivo* for the first time and provides practical evidence of thrusting hydro-dissection forces maximally

impacting posterior capsular apex followed by a centrifugal spread. This understanding acknowledges the existing practice of avoiding hydro procedure during cataract surgeries<sup>[1]</sup> with inherent/suspicious posterior capsular dearth.

Financial support and sponsorship Nil.

**Conflicts of interest** 

There are no conflicts of interest.

## Reference

 Osher RH, Yu BC, Koch DD. Posterior polar cataracts: A predisposition to intraoperative posterior capsular rupture. J Cataract Refract Surg 1990;16:157-62.