



Review

Lipotransfer Strategies and Techniques to Achieve Successful Breast Reconstruction in the Radiated Breast

Kristina Crawford 100 and Matthew Endara 2,*

- Resident Physician, Vanderbilt University Medical Center, Nashville, TN 37232, USA; kristinaMcrawford@gmail.com
- Plastic Surgeon, Maury Regional Medical Group, Columbia, TN 38401, USA
- * Correspondence: matt.endara@gmail.com

Received: 27 August 2020; Accepted: 22 September 2020; Published: 1 October 2020



Abstract: Radiation therapy is frequently a critical component of breast cancer care but carries with it side effects that are particularly damaging to reconstructive efforts. Autologous lipotransfer has the ability to improve radiated skin throughout the body due to the pluripotent stem cells and multiple growth factors transferred therein. The oncologic safety of lipotransfer to the breasts is demonstrated in the literature and is frequently considered an adjunctive procedure for improving the aesthetic outcomes of breast reconstruction. Using lipotransfer as an integral rather than adjunctive step in the reconstructive process for breast cancer patients requiring radiation results in improved complication rates equivalent to those of nonradiated breasts, expanding options in these otherwise complicated cases. Herein, we provide a detailed review of the cellular toxicity conferred by radiotherapy and describe at length our approach to autologous lipotransfer in radiated breasts.

Keywords: lipotransfer; fat grafting; breast reconstruction; tissue expansion; radiotherapy; expander-to-implant; radiated breast

1. Introduction

Reconstruction of the breasts following the surgical management of cancer is associated with improved quality of life, feelings of well-being, and psychosocial development [1,2]. The objective of the reconstructive surgeon should be to offer options that facilitate these goals while minimizing potential complications. Between 2004 and 2015, 2.4 million women were diagnosed with breast cancer [3]. Partial mastectomy was the most frequent surgical treatment and implant reconstruction was the most common reconstructive choice [3]. Acellular dermal matrix (ADM) is utilized in approximately 50% of breast reconstructions [4].

Radiation in the patient's oncologic care is a well-known and well-studied risk factor for increased complications and reconstructive failure [5,6]. Since the appropriate management of cancer frequently requires radiation treatment (RT) to improve survival and recurrence rates, it is incumbent on the reconstructive surgeon to identify and implement strategies to compensate for this therapy. The traditional "gold standard" treatment for this has been the transfer of well-vascularized tissue in the form of a pedicled or free flap to reconstruct the resultant volume loss in the radiated breast. Though effective, these procedures may not always be available or the patient's preferred option. Lack of access to properly trained reconstructive microsurgeons, inexperienced hospitals, and a paucity of donor sites impact patients' ability to undergo these procedures. Patients may also wish to avoid procedures with potential donor site complications, increased operative time, requisite inpatient admission, or the longer postoperative recovery times that can be associated with these more complex surgeries.

Medicina **2020**, 56, 516 2 of 11

Autologous lipotransfer is a relatively simple procedure that is being increasingly recognized as a strategy in the radiated patient, with mounting evidence to support its use [7–15]. Though the ideal application of this technique remains debated in the literature, it is clearly becoming a critical and not simply adjunctive part of the reconstructive process in irradiated patients.

2. Use of Radiation in the Breast Cancer Patient

The use of RT in breast cancer patients irrefutably improves the survival and recurrence rates in lumpectomy and properly selected mastectomy patients [16–19]. Breast conserving therapy (BCT) as a treatment modality uses RT as a necessary step. As such, the vast majority of these patients are subject to RT as part of their treatment. The indications for use in mastectomy patients are expanding as well, with some centers offering it to as much as 70% of patients [19]. Indeed, a meta-analysis by the Early Breast Cancer Trialists Collaborative Group (EBCTCG) found improved rates for the 10-year recurrence and 20-year mortality in doing so [17]. The number of patients who require reconstruction and have been or will be exposed to RT is, therefore, increasing.

Irradiated tissues are associated with increased rates of surgical complication throughout the body [20,21]. This is especially true with radiated breast reconstruction, as evidenced by the higher rates of infection, capsular contracture, implant exposure, and overall reconstructive failure [22–38]. Though still the most common form of reconstruction being performed today, staged expander-to-implant-based reconstruction is especially sensitive to the unintended side effects of radiation. Interestingly, the timing of post-mastectomy radiotherapy may have a bearing on the complication rates [30,38]. Given the higher complication rate incurred by radiotherapy, some surgeons refuse to even offer an implant-based procedure to women who require radiation. Patients desiring procedures to correct asymmetries, ptosis, or macromastia following BCT can be at increased risk of complications such as delayed healing, prolonged edema, and breast loss necessitating flap reconstruction. Despite complications, these procedures are believed to be safe but with careful patient selection. One study found a pooled complication rate of 50% with mastopexy or a reduction in patients who had undergone BCT with RT [37]. Ultimately, an understanding of the harmful effect that radiation introduces to the surrounding tissues is paramount to success when designing treatment strategies for reconstruction in these patients.

The mechanisms by which RT is so effective at shrinking tumor size and local recurrence are the same ones that cause collateral side effects to local tissues. Radiation-induced tissue damage and the ensuing cellular and molecular response have been well-described in the literature [39–44]. The process occurs in three general phases: acute, latent, and late. The acute phase is thought to last from 0 to 6 months after exposure to radiation. This phase is characterized by damage to highly replicative cell lines through the initiation of cytokine cascades, the creation of reactive oxygen species, and the release of free radicals within the exposed cells. This property of RT is useful for causing apoptosis in cancer cells but is equally harmful to other proliferative cell lines such as basal keratinocytes and hair follicle stem cells. Damage to these regenerative cell lines results in the impairment of self-renewing abilities within the skin. Fibroblasts, endothelial cells, and epidermal cells within the radiation field are also affected, resulting in the release of a variety of molecular signals. This leads to the activation of the coagulation cascade, as well as increased inflammation, tissue remodeling, and epithelial regeneration. Finally, blood vessels, especially smaller arterioles and capillaries, are affected during this phase. These vessels demonstrate increased permeability and thus tissue edema, as well as the formation of fibrin plugs, with the resultant creation of local areas of ischemia.

The tissues proceed from the acute phase to a short latent period that is, as of yet, undefined but is believed to begin approximately 6 months after treatment [45,46]. The late-phase reactions occur next and can progress up to and beyond 20 years after initial exposure. The continued release of cytokines and growth factors results in prolonged fibroblast proliferation and progressive extracellular matrix deposition. Tissues become fibrotic, with a decrease in vascular density. These factors lead to sites inhospitable to surgical interventions, as they are stiff and have inadequate perfusion for healing. As such, these patients are frequently considered poor candidates for additional reconstructive procedures.

Medicina **2020**, 56, 516 3 of 11

Several studies have identified expander-to-implant surgeries as being particularly susceptible to these negative effects [23,25]. Patients desiring some form of breast reshaping after breast conservation therapy are equally approached with caution.

Strategies that take into account these harmful effects of radiation have been met with some success [47–52]. This includes delaying the expander-to-implant exchange procedure for 6 months to allow for the completion of the acute phase; using a counter incision in the IMF, thereby avoiding the more heavily radiated mastectomy incision line; and the use of autologous lipotransfer to physiologically reverse the harmful effects.

3. Autologous Lipotransfer to Regenerate Radiated Tissues

Though used for over 100 years to increase tissue bulk for cosmetic effect throughout the body, autologous lipotransfer is now seen as a particularly useful technique for treating radiodermatitis [53]. The reason it is so effective in this regard appears to be due to the multipotent adipose-derived stem cells, the adipose-derived regenerative cells transferred, and miscellaneous components of the stromal vascular fraction of the graft. It has been observed that adipose-derived stem cells (ASC) have the ability to regenerate new adipose tissue, ductal epithelium, and even nipple structures [54]. The mechanism by which adipose stem cells are capable of reversing the harmful effects of radiation is an area of active research [55]. It does appear that within radiated tissue the ASC is important, as it is capable of thriving and even proliferating in that ischemic environment [54]. Suspected mechanisms by which ASCs to promote the reversal of radiodermatitis are their ability to differentiate into lost cell types and to release paracrine signals with proangiogenic and anti-fibrotic effects.

Another factor that may contribute to the proangiogenic effect seen with lipotransfer into irradiated tissues is the inclusion of additional vessel-forming elements [56]. These include endothelial cells, pericytes, smooth muscle cells, and their progenitors capable of forming vascular cells and blood vessels. Experimental models transferring human fat to irradiated murine tissue has supported these findings. Indeed, the grafted tissue was found to have a decreased dermal thickness, reduction in collagen content, increase in vascular density, and overall improved fat graft retention.

Clinically, the beneficial effect of fat grafting in radiated patients has been demonstrated in several studies [8–10]. This technique for ameliorating the radiodermatitis of the breast is changing the way that reconstructive surgeons are approaching breast cancer patients. Initial concern over the potential for cancer activation limited the use of autologous lipotransfer in the breast. Multiple clinical studies, meta-analysis, and systematic reviews have failed to provide evidence to support this concern. Consequently, lipofilling had been used with increasing popularity in breast reconstruction, but typically as an adjunctive step to improve the final cosmetic result [57]. While oily cyst formation is a notable complication in a minority of patients, lipotransfer to the breast is generally regarded as a safe and well-tolerated procedure [58,59]. Moreover, the increased recognition of the positive effects on radiation tissue has resulted in the development of treatment protocols that incorporate it as an integral part of reconstructing these radiated patients.

4. Use of Autologous Lipotransfer in the Reconstruction of the Radiated Breast

Initial experience with lipotransfer in the radiated breast focused on using it to revive and prime post mastectomy skin flaps either after the completion of reconstruction or prior to attempting it [8,13–15]. These strategies were important for demonstrating efficacy in improving complication and failure rates but were limited in the cosmetic results they were able to obtain, delaying the overall time course.

Building on this, Ribuffo et al. presented 32 patients who underwent modified radical mastectomy followed by RT [7]. The patients were reconstructed in an immediate fashion at the time of mastectomy with the placement of tissue expanders in a submuscular plane. Half of the patients underwent between 1 and 2 separate autologous lipotransfer procedures as early as 6 weeks after the completion of radiotherapy before expander to implant exchange. They reported a 0% complication rate in their

Medicina 2020, 56, 516 4 of 11

treatment arm and a 43% rate in the control group. Introducing lipotransfer as a separate but necessary part of their protocol was unique, and it became a formal part of their protocol for success.

Work by Serra-Renom et al. confirmed the utility of lipotransfer in 65 of their mastectomized irradiated patients by incorporating serial fat grafting into their protocol [9]. These patients underwent multiple fat grafting procedures, including before and at the time of expander to implant exchange. They found excellent clinical results with their technique. This study was limited, as the patients were not demonstrating significant acute effects of radiation in the form of radiodermatitis, and thus the severity of damage to the tissues was in question.

Our 3-stage lipo-approach to mastectomized irradiated patients is modeled on these previous studies and additional best available evidence for mitigating radiotoxicity (see Scheme 1). The hallmarks of our algorithm include the use of an ADM, maintenance of the expander in a fully inflated position during radiation, the delay of the expander-to-implant procedure for at least 6 months after radiotherapy completion, the use of a counter-incision at the inframammary fold (IMF) in cases of skin-sparing mastectomy (SSM), and the performance of a separate surgery whereby autologous fat is transferred to the radiated breast prior to the final exchange. Our algorithm is illustrated in Scheme 1. Comparing radiated breasts to our general non-radiated population as well as within for patients who had a bilateral mastectomy, whereby one breast was radiated and one was non-radiated, revealed equivalent complication rates (p = 0.387 and p = 1 respectively). Table 1 outlines our patient demographics. The clinical outcomes are detailed in Tables 2 and 3.

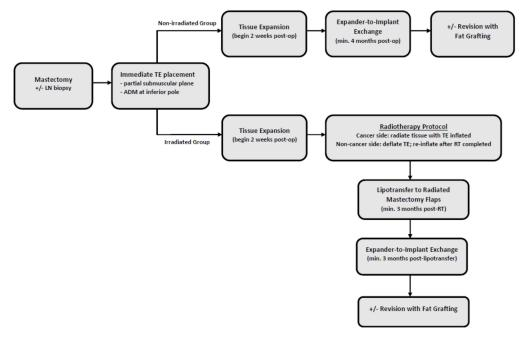

Scheme 1. Treatment algorithm. LN = lymph node; TE = Tissue Expander; ADM = acellular dermal matrix; RT = radiation treatment.

Medicina 2020, 56, 516 5 of 11

	Total No. of Patients $(n = 131)$	Non-Irradiated (n = 113; 86.26%)	Irradiated ¹ (n = 18; 13.74%)	<i>p</i> -Value ²
Categorical Variables		N (%)		
SSM	114 (87.02)	98 (86.73)	16 (88.89)	1
NSM	17 (12.98)	15 (13.27)	2 (11.11)	1
Smoking	21 (16.03)	17 (15.04)	4 (22.22)	0.489
Continuous Variables	Mean (SD)			<i>p</i> -Value ³
Age		48.85 (10.35)	52.22 (9.51)	0.182
BMI		27.18 (7.27)	27.84 (6.47)	0.696

Table 1. Patient demographics and risk factors.

 $^{^1}$ External beam radiation; doses ranged from 4600 cGy to 5040 cGy. 2 Categorical p-values were derived using Fisher's exact test; 3 continuous p-values were derived using un-paired t-tests. SSM = Skin Sparing Mastectomy; NSM = Nipple Sparing Mastectomy; BMI = Body Mass Index.

	Total No. of Patients $(n = 131)$	Non-Irradiated (n = 113; 86.26%)	Irradiated (n = 18; 13.74%)	<i>p</i> -Value ¹		
Categorical Variables		N (%)				
Complications (any)	13 (9.92)	10 (8.84)	3 (16.67)	0.387		
Infection	2 (1.53)	2 (1.77)	0 (0)	1		
Dehiscence	5 (3.82)	3 (2.65)	2 (11.11)	0.139		
Reoperation	11 (8.39)	8 (7.08)	3 (16.67)	0.177		
Implant Failure	4 (3.05)	3 (2.65)	1 (5.56)	0.451		
Cansular Contracture	4 (3.05)	3 (2 65)	1 (5 56)	0.451		

Table 2. Patient outcomes.

¹ Categorical *p*-values were derived using Fisher's exact test.

	Total No. of Patients $(n = 30)$	Non-Irradiated $(n = 15; 50\%)$	Irradiated $(n = 15; 50\%)$	<i>p</i> -Value ²	
Categorical Variables	N (%)				
Complications (any)	5 (16.67)	2 (13.33)	3 (20)	1	
Infection	0 (0)	0 (0)	0 (0)	-	
Dehiscence	3 (10)	1 (6.67)	2 (13.33)	-	
Reoperation	5 (16.67)	2 (13.33)	3 (20)	-	
Implant Failure	1 (3.33)	0 (0)	1 (6.67)	-	
Capsular Contracture	2 (6.67)	1 (6.67)	1 (6.67)	-	

Table 3. Patient outcomes of internal controls ¹.

A subset of patients who have undergone breast conservation therapy with lumpectomy followed by radiation desire either mastopexy or reduction to improve their postoperative appearance as well as improve the symmetry between their treated and untreated breast. The current recommendations are to limit offering these surgeries to carefully selected patients as long after radiation as possible. The use of fat grafting to "prime" the skin envelope as a separate procedure prior to attempting a reduction or a lift is an alternative strategy that has been successfully utilized in our practice (nonpublished) with reproducible and reliable results.

4.1. Three-Step Approach in the Mastectomy Patient Requiring Post Mastectomy Radiation

In radiation-naïve patients undergoing a mastectomy, the preoperative consultation includes a discussion of the three-stage approach to implant-based reconstruction, as well as the use of autologous flaps, should radiation be in question or required. Inherent in this approach is the use of flaps as a salvage procedure should implant failure arise. Patients who have already undergone radiation, such

 $^{^{1}}$ Internal controls were patients who had one radiated and one non-radiated breast. 2 Categorical p-values were derived using Fisher's exact test.

Medicina **2020**, 56, 516 6 of 11

as previous breast conservation therapy patients now suffering a recurrence, are not candidates for this approach, and some form of autologous flap transfer is recommended.

Regardless of whether a patient would prefer flap or implant-based reconstruction, we prefer to proceed in a delayed immediate fashion. The placement of a tissue expander at the time of the mastectomy is therefore essential in this technique, precluding direct to implant or immediate flap reconstruction. Though evidence for the use of this technique applies to partial submuscular expander placement, it is currently being used for prepectoral reconstructions as well [60]. Cuomo et al. report better aesthetic results with prepectoral reconstruction [61]. In either case, the use of an acellular dermal matrix is considered an important part of the expander placement. The placement of this matrix creates a plane for ease of lipotransfer that is thought to be radioprotective.

The patient undergoes serial expansions starting two weeks after the index procedure. The breast to be radiated is expanded to the patient preference or the expander limit. On this side, we kept the tissue expander (TE) inflated during RT, as there is growing evidence that expander deflation leads to expander loss; skin dimpling; and the distortion of the inferior edge, leading to skin trauma upon re-inflation. [62,63]. An emerging study has also suggested decreased toxicity to the chest wall and underlying structures with the maintenance of TE inflation during RT [64]. In those who have undergone bilateral mastectomy, the non-radiated side is deflated prior to radiation, as this more effectively keeps this tissue out of the radiation field. The patient is monitored through their RT with a clinic visit at the halfway mark and following the completion of treatment. One week after the completion of radiation, the non-radiated breast is then easily re-inflated.

The patient is then subject to a 3-month waiting period prior to their next procedure: autologous lipotransfer to the radiated breast. At this point, the patient is taken back to the operating room for whole-breast fat grafting. This procedure is performed by utilizing a superwet technique for liposuction into a revolve fat transfer harvest system. Prior to the injection of the fat, pre-tunneling is performed within the subcutaneous space. The correct space is identified under direct visualization through a 1 cm incision within the mastectomy scar. The avoidance of using sharp tipped instruments is important during this step to avoid rupturing the expander. Scar tissue bands that may block the ability to uniformly inject the fat are severed using a riveted fat harvest cannula with a saw-type motion. The expander is then deflated by 60–100 mL to make room for the transfer of the fat. It is important to avoid over deflation, as the fat still requires a flat plane to be placed in a string of pearls fashion.

The fat is then processed with three washes of warm lactated ringers. It is transferred from the revolve to a 60 mL syringe, then into 3 mL syringes for transfer. The majority of the fat is injected through the incision. If additional access sites are needed to optimize the angle of delivery, they can be made with a 16-gauge needle while tenting the skin from the inside with a fat-grafting cannula to protect the device. Constant motion of the syringe while injecting the fat is critical to avoid the clumping of the fat graft and subsequent poor take. Enough fat is injected to fill the space by injecting at least as much as the fluid removed, but not to the point of skin discoloration or the creation of an overly taut skin envelope.

Following the completion of this step, the patient is monitored closely with weekly follow-up visits for the 3 weeks after surgery. If additional expansion is desired, this can be attempted at 1-month post fat grating. The patient is subject to another 3-month waiting period before their final surgery. This is timed to optimize the chances that the lipoaspirate will positively affect the acute phase of radiation injury while performing the surgery during the latent phase.

The patient is taken back to the operating room once more for the removal of the expander and the placement of the final implant. In cases of skin-sparing mastectomy, a counter-incision is utilized within the inframammary fold. Patients who have undergone a nipple-sparing mastectomy using an IMF incision are accessed by extending the incision laterally. Any requisite capsular modifications are able to be performed at this time to not only enhance the final shape of the reconstructed breast but also address any contraction that had occurred as a result of radiation. The implant is introduced

Medicina **2020**, 56, 516 7 of 11

using a touch-free technique. Closure is performed in layers using a buried, monofilament dissolvable suture. Please see patient Figures 1–3.

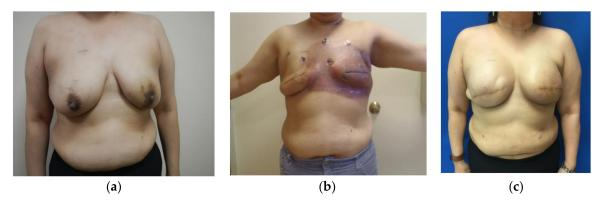

Figure 1. (a) Prior to bilateral mastectomy and 6 weeks after attempted lumpectomy with positive margins; (b) 10 weeks status-post bilateral mastectomy with immediate TE placement and halfway through radiotherapy regimen, with severe radiodermatitis; (c) 22 months following expander-to-implant exchange.

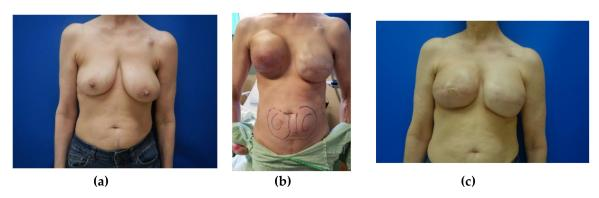

Figure 2. (a) Newly diagnosed right breast cancer prior to bilateral mastectomy; (b) five months after bilateral mastectomy with immediate TE placement and three months after radiotherapy completion, photo taken on the day of lipotransfer surgery with markings for fat harvest from abdomen; (c) seven months following lipotransfer to right breast and four months post expander-to-implant exchange.

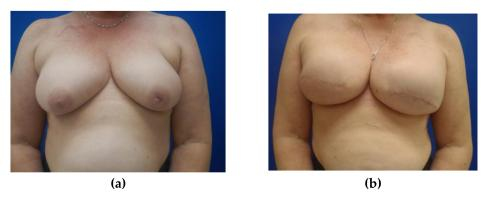

Figure 3. (a) Newly diagnosed left breast cancer prior to bilateral mastectomy; (b) six months after the completion of expander-to-implant reconstruction, near normal skin coloration and character noted. Patient previously underwent radiation of the left breast, followed three months later by lipotransfer to irradiated side, and expander-to-implant exchange performed after three additional months.

Medicina **2020**, 56, 516 8 of 11

4.2. Two-Stage Approach to BCT Patients Desiring Oncoplastic Mastopexy or Reduction After Completion of RT

Eligible patients typically present with severe asymmetry following the completion of their breast conservation therapy combined with ptosis and/or macromastia. These patients are counseled on the risks of operating in a previously radiated surgical field and the benefit of priming the tissues with autologous lipotransfer before doing so. A two-step approach is offered, with the first procedure consisting of a lift/reduction of the nonradiated breast and fat grafting to the radiated breast. The mastopexy/reduction of the radiated side is performed at least 3 months later.

The fat-grafting technique is similar as for mastectomy patients, with the preferred plane of injection remaining in the subcutaneous space. Care is taken not to inject directly into the breast tissue for multiple reasons. The subcutaneous plane is the target of transfer, as we are trying to reverse the negative radiation effects on those regenerative cell lines that, if damaged, will lead to increased risk in the final breast shaping procedure. Injection into the breast tissue would not accomplish this goal and, though not proven by data, would be more concerning from an oncologic perspective. Multiple patients have been operated on in this manner by the primary author, with the largest complication being persistent asymmetry that was still improved from before surgery. The technique has allowed for a reduction in the selectivity for offering breast reshaping in previously radiated fields, as has been recommended by previous authors.

5. Conclusions

The recognition of the regenerative properties of lipoaspirate in radiated fields is leading to the simplification of breast reconstruction in this otherwise complicated patient population. The optimal strategy for this requires knowledge of the harmful effects of radiation, their time course, and the biomolecular pathways by which lipoaspirate reverses them. Though not yet fully understood, it is clear that applying autologous lipotransfer can significantly improve breast reconstruction outcomes in irradiated patients. The ease of these fat-grafting procedures along with their use and application throughout the body makes them very well-known to most plastic surgeons and may be leading to a paradigm shift in approaching the radiated breast. This has the potential to improve options and access to reconstruction for this ever-growing patient group.

Author Contributions: Conceptualization, methodology, and writing, M.E. Writing, edits, tables, K.C. All authors have read and agreed to the published version of the manuscript.

Funding: This research received no external funding.

Conflicts of Interest: The authors declare no conflict of interest. No authors have any relevant financial disclosures related to the research performed and presented. None of the authors have a financial interest in any of the products, devices, or drugs mentioned in this manuscript. No additional sources of funding were used or received to support the work presented in this article.

References

- 1. Fanakidou, I.; Zyga, S.; Alikari, V.; Tsironi, M.; Stathoulis, J.; Theofilou, P. Mental health, loneliness, and illness perception outcomes in quality of life among young breast cancer patients after mastectomy: The role of breast reconstruction. *Qual. Life Res.* **2018**, *27*, 539–543. [CrossRef] [PubMed]
- 2. Sisco, M.; Johnson, D.B.; Wang, C.; Rasinski, K.; Rundell, V.L.; Yao, K.A. The quality-of-life benefits of breast reconstruction do not diminish with age. *J. Surg. Oncol.* **2015**, *111*, 663–668. [CrossRef] [PubMed]
- 3. Sisti, A.; Huayllani, M.T.; Boczar, D.; Restrepo, D.J.; Spaulding, A.C.; Emmanuel, G.; Bagaria, S.P.; McLaughlin, S.; Parker, A.S.; Forte, A.J. Breast cancer in women: A descriptive analysis of the national cancer database. *Acta Biomed.* **2020**, *91*, 332–341. [CrossRef] [PubMed]
- 4. Cuomo, R. Submuscular and pre-pectoral ADM assisted immediate breast reconstruction: A literature review. *Medicina* **2020**, *56*, 256. [CrossRef] [PubMed]
- 5. Mericli, A.F.; Sharabi, S.E. Breast implants and radiation. Semin. Plast. Surg. 2019, 33, 240–246. [CrossRef]

Medicina **2020**, 56, 516 9 of 11

6. See, M.S.F.; Farhadi, J. Radiation therapy and immediate breast reconstruction: Novel approaches and evidence base for radiation effects on the reconstructed breast. *Clin. Plast. Surg.* **2018**, *45*, 13–24. [CrossRef]

- 7. Ribuffo, D.; Atzeni, M.; Guerra, M.; Bucher, S.; Politi, C.; Deidda, M.; Atzori, F.; Dessì, M.; Madeddu, C.; Lay, G. Treatment of irradiated expanders: Protective lipofilling allows immediate prosthetic breast reconstruction in the setting of postoperative radiotherapy. *Aesthet. Plast. Surg.* **2013**, *37*, 1146–1152. [CrossRef]
- 8. Rigotti, G.; Marchi, A.; Galiè, M.; Baroni, G.; Benati, D.; Krampera, M.; Pasini, A.; Sbarbati, A. Clinical treatment of radiotherapy tissue damage by lipoaspirate transplant: A healing process mediated by adipose-derived adult stem cells. *Plast. Reconstr. Surg.* **2007**, *119*, 1409–1422. [CrossRef]
- 9. Serra-Renom, J.M.; Muñoz-Olmo, J.L.; Serra-Mestre, J.M. Fat grafting in postmastectomy breast reconstruction with expanders and prostheses in patients who have received radiotherapy: Formation of new subcutaneous tissue. *Plast. Reconstr. Surg.* **2010**, *125*, 12–18. [CrossRef]
- 10. Jackson, I.T.; Simman, R.; Tholen, R.; di Nick, V.D. A successful long-term method of fat grafting: Recontouring of a large subcutaneous postradiation thigh defect with autologous fat transplantation. *Aesthet. Plast. Surg.* **2001**, 25, 165–169. [CrossRef]
- 11. Kim, S.S.; Kawamoto, H.K.; Kohan, E.; Bradley, J.P. Reconstruction of the irradiated orbit with autogenous fat grafting for improved ocular implant. *Plast. Reconstr. Surg.* **2010**, *126*, 213–220. [CrossRef] [PubMed]
- 12. Phulpin, B.; Gangloff, P.; Tran, N.; Bravetti, P.; Merlin, J.L.; Dolivet, G. Rehabilitation of irradiated head and neck tissues by autologous fat transplantation. *Plast. Reconstr. Surg.* **2009**, *123*, 1187–1197. [CrossRef] [PubMed]
- 13. Missana, M.C.; Laurent, I.; Barreau, L.; Balleyguier, C. Autologous fat transfer in reconstructive breast surgery: Indications, technique and results. *Eur. J. Surg. Oncol.* **2007**, *33*, 685–690. [CrossRef] [PubMed]
- 14. Panettiere, P.; Marchetti, L.; Accorsi, D. The serial free fat transfer in irradiated prosthetic breast reconstructions. *Aesthet. Plast. Surg.* **2009**, *33*, 695–700. [CrossRef]
- 15. Salgarello, M.; Visconti, G.; Barone-Adesi, L. Fat grafting and breast reconstruction with implant: Another option for irradiated breast cancer patients. *Plast. Reconstr. Surg.* **2012**, *129*, 317–329. [CrossRef]
- 16. Clarke, M.; Collins, R.; Darby, S.; Davies, C.; Elphinstone, P.; Evans, V.M.; Godwin, J.; Gray, R.; Hicks, C.; James, S.; et al. Effects of radiotherapy and of differences in the extent of surgery for early breast cancer on local recurrence and 15-year survival: An overview of the randomised trials. *Lancet* **2005**, *366*, 2087–2106.
- 17. McGale, P.; Taylor, C.; Correa, C.; Cutter, D.; Duane, F.; Ewertz, M.; Gray, R.; Mannu, G.; Peto, R.; Whelan, T.; et al. Effect of radiotherapy after mastectomy and axillary surgery on 10-year recurrence and 20-year breast cancer mortality: Meta-analysis of individual patient data for 8135 women in 22 randomised trials. *Lancet* **2014**, *383*, 2127–2135.
- 18. American Cancer Society. *Breast Cancer Facts & Figures* 2017–2018; American Cancer Society: Atlanta, GA, USA, 2018.
- 19. Delaney, G.; Barton, M.; Jacob, S. Estimation of an optimal radiotherapy utilization rate for breast carcinoma: A review of the evidence. *Cancer* **2003**, *98*, 1977–1986. [CrossRef]
- 20. Robinson, D.W. The hazards of surgery in irradiated tissue. AMA Arch. Surg. 1955, 71, 410-418. [CrossRef]
- 21. Robinson, D.W. Surgical problems in the excision and repair of radiated tissue. *Plast. Reconstr. Surg.* **1975**, 55, 41–49. [CrossRef]
- 22. Rudolph, R. Complications of surgery for radiotherapy skin damage. *Plast. Reconstr. Surg.* **1982**, *70*, 179–185. [CrossRef] [PubMed]
- 23. Cordeiro, P.G.; Pusic, A.L.; Disa, J.J.; McCormick, B.; van Zee, K. Irradiation after immediate tissue expander/implant breast reconstruction: Outcomes, complications, aesthetic results, and satisfaction among 156 patients. *Plast. Reconstr. Surg.* **2004**, *113*, 877–881. [CrossRef] [PubMed]
- 24. Jhaveri, J.D.; Rush, S.C.; Kostroff, K.; DeRisi, D.; Farber, L.A.; Maurer, V.E.; Bosworth, J.L. Clinical outcomes of postmastectomy radiation therapy after immediate breast reconstruction. *Int. J. Radiat. Oncol. Biol. Phys.* **2008**, 72, 859–865. [CrossRef]
- 25. Tallet, A.V.; Salem, N.; Moutardier, V.; Ananian, P.; Braud, A.-C.; Zalta, R.; Cowen, D.; Houvenaeghel, G. Radiotherapy and immediate two-stage breast reconstruction with a tissue expander and implant: Complications and esthetic results. *Int. J. Radiat. Oncol. Biol. Phys.* **2003**, *57*, 136–142. [CrossRef]
- 26. Krueger, E.A.; Wilkins, E.G.; Strawderman, M.; Cederna, P.; Goldfarb, S.; A Vicini, F.; Pierce, L.J. Complications and patient satisfaction following expander/implant breast reconstruction with and without radiotherapy. *Int. J. Radiat. Oncol. Biol. Phys.* **2001**, *49*, 713–721. [CrossRef]

Medicina **2020**, 56, 516

27. Kronowitz, S.J.; Hunt, K.K.; Kuerer, H.M.; Babiera, G.; McNeese, M.D.; Buchholz, T.A.; Strom, E.A.; Robb, G.L. Delayed-immediate breast reconstruction. *Plast. Reconstr. Surg.* **2004**, *113*, 1617–1628. [CrossRef] [PubMed]

- 28. Spear, S.L.; Majidian, A. Immediate breast reconstruction in two stages using textured, integrated-valve tissue expanders and breast implants: A retrospective review of 171 consecutive breast reconstructions from 1989 to 1996. *Plast. Reconstr. Surg.* **1998**, *101*, 53–63. [CrossRef] [PubMed]
- 29. Alderman, A.K.; Wilkins, E.G.; Kim, H.M.; Lowery, J.C. Complications in postmastectomy breast reconstruction: Two-year results of the Michigan Breast Reconstruction Outcome Study. *Plast. Reconstr. Surg.* **2002**, *109*, 2265–2274. [CrossRef]
- 30. Ricci, J.A.; Epstein, S.; Momoh, A.O.; Lin, S.J.; Singhal, D.; Lee, B.T. A meta-analysis of implant-based breast reconstruction and timing of adjuvant radiation therapy. *J. Surg. Res.* **2017**, *218*, 108–116. [CrossRef]
- 31. Ascherman, J.A.; Hanasono, M.M.; Newman, M.I.; Hughes, D.B. Implant reconstruction in breast cancer patients treated with radiation therapy. *Plast. Reconstr. Surg.* **2006**, *117*, 359–365. [CrossRef]
- 32. Anker, C.J.; Hymas, R.V.; Ahluwalia, R.; Kokeny, K.E.; Avizonis, V.; Boucher, K.M.; Neumayer, L.A.; Agarwal, J.P. The effect of radiation on complication rates and patient satisfaction in breast reconstruction using temporary tissue expanders and permanent implants. *Breast J.* 2015, 21, 233–240. [CrossRef] [PubMed]
- 33. Sullivan, S.R.; Fletcher, D.R.; Isom, C.D.; Isik, F.F. True incidence of all complications following immediate and delayed breast reconstruction. *Plast. Reconstr. Surg.* **2008**, 122, 19–28. [CrossRef] [PubMed]
- 34. Poppe, M.M.; Agarwal, J.P. Breast reconstruction with postmastectomy radiation: Choices and tradeoffs. *J. Clin. Oncol.* **2017**, *35*, 2467–2470. [CrossRef] [PubMed]
- 35. Jagsi, R.; Momoh, A.O.; Qi, J.; Hamill, J.B.; Billig, J.; Kim, H.M.; Pusic, A.L.; Wilkins, E.G. Impact of radiotherapy on complications and patient-reported outcomes after breast reconstruction. *J. Natl. Cancer. Inst.* **2018**, *110*, 157–165. [CrossRef]
- 36. Barnea, Y.; Bracha, G.; Arad, E.; Gur, E.; Inbal, A. Breast reduction and mastopexy for repair of asymmetry after breast conservation therapy: Lessons learned. *Aesthet. Plast. Surg.* **2019**, *43*, 600–607. [CrossRef]
- 37. Spear, S.L.; Rao, S.S.; Patel, K.M.; Nahabedian, M.Y. Reduction mammaplasty and mastopexy in previously irradiated breasts. *Aesthet. Surg. J.* **2014**, *34*, 74–78. [CrossRef]
- 38. Oliver, J.D.; Boczar, D.; Huayllani, M.T.; Restrepo, D.J.; Sisti, A.; Manrique, O.J.; Broer, P.N.; McLaughlin, S.; Rinker, B.D.; Forte, A.J. Postmastectomy radiation therapy (PMRT) before and after 2-stage expander-implant breast reconstruction: A systematic review. *Medicina* 2019, 55, 226. [CrossRef]
- 39. Hymes, S.R.; Strom, E.A.; Fife, C. Radiation dermatitis: Clinical presentation, pathophysiology, and treatment 2006. *J. Am. Acad. Dermatol.* **2006**, *54*, 28–46. [CrossRef]
- 40. Hauer-Jensen, M.; Fink, L.M.; Wang, J. Radiation injury and the protein C pathway. *Crit. Care Med.* **2004**, 32, S325–S330. [CrossRef]
- 41. López, E.; Guerrero, R.; Núñez, M.I.; Del Moral, R.; Villalobos, M.; Martínez-Galán, J.; Valenzuela, M.T.; Muñoz-Gámez, J.A.; Oliver, F.J.; Martín-Oliva, D.; et al. Early and late skin reactions to radiotherapy for breast cancer and their correlation with radiation-induced DNA damage in lymphocytes. *Breast Cancer Res.* 2005, 7, R690. [CrossRef]
- 42. Yarnold, J.; Brotons, M.C.V. Pathogenetic mechanisms in radiation fibrosis. *Radiother. Oncol.* **2010**, 97, 149–161. [CrossRef] [PubMed]
- 43. Martin, M.; Lefaix, J.L.; Delanian, S. TGF-β1 and radiation fibrosis: A master switch and a specific therapeutic target? *Int. J. Radiat. Oncol. Biol. Phys.* **2000**, 47, 277–290. [CrossRef]
- 44. Wei, J.; Wang, B.; Wang, H.; Meng, L.; Zhao, Q.; Li, X.; Xin, Y.; Jiang, X. Radiation-induced normal tissue damage: Oxidative stress and epigenetic mechanisms. *Oxid. Med. Cell. Longev.* **2019**, 2019. [CrossRef] [PubMed]
- 45. Bentzen, S.M.; Thames, H.D.; Overgaard, M. Latent-time estimation for late cutaneous and subcutaneous radiation reactions in a single-follow-up clinical study. *Radiother. Oncol.* **1989**, *15*, 267–274. [CrossRef]
- 46. Arcangeli, G.; Friedman, M.; Paoluzi, R. A quantitative study of late radiation effect on normal skin and subcutaneous tissues in human beings. *Br. J. Radiol.* **1974**, *47*, 44–50. [CrossRef]
- 47. Nahabedian, M.Y. Minimizing incisional dehiscence following 2-stage prosthetic breast reconstruction in the setting of radiation therapy. *Gland Surg.* **2013**, *2*, 133.

Medicina **2020**, 56, 516

48. Fowble, B.; Park, C.; Wang, F.; Peled, A.; Alvarado, M.; Ewing, C.; Esserman, L.; Foster, R.; Sbitany, H.; Hanlon, A. Rates of reconstruction failure in patients undergoing immediate reconstruction with tissue expanders and/or implants and postmastectomy radiation therapy. *Int. J. Radiat. Oncol. Biol. Phys.* **2015**, 92, 634–641. [CrossRef]

- 49. Kronowitz, S.J. State of the art and science in postmastectomy breast reconstruction. *Plast. Reconstr. Surg.* **2015**, *135*, 755e–771e. [CrossRef]
- 50. Percec, I.; Bucky, L.P. Successful prosthetic breast reconstruction after radiation therapy. *Ann. Plast. Surg.* **2008**, *60*, 527–531. [CrossRef]
- 51. Kronowitz, S.J.; Robb, G.L. Radiation therapy and breast reconstruction: A critical review of the literature. *Plast. Reconstr. Surg.* **2009**, *124*, 395–408. [CrossRef]
- 52. Kronowitz, S.J. Current status of implant-based breast reconstruction in patients receiving postmastectomy radiation therapy. *Plast. Reconstr. Surg.* **2012**, *130*, 513e–523e. [CrossRef] [PubMed]
- 53. Borrelli, M.R.; Patel, R.A.; Sokol, J.; Nguyen, D.; Momeni, A.; Longaker, M.T.; Wan, D.C. Fat chance: The rejuvenation of irradiated skin. *Plast. Reconstr. Surg. Glob. Open* **2019**, 7, e2092. [CrossRef] [PubMed]
- 54. Conci, C.; Bennati, L.; Bregoli, C.; Buccino, F.; Danielli, F.; Gallan, M.; Gjini, E.; Raimondi, M.T. Tissue engineering and regenerative medicine strategies for the female breast. *J. Tissue Eng. Regen. Med.* **2020**, *14*, 369–387. [CrossRef] [PubMed]
- 55. Kumar, R.; Griffin, M.; Adigbli, G.; Kalavrezos, N.; Butler, P.E. Lipotransfer for radiation-induced skin fibrosis. *Br. J. Surg.* **2016**, *103*, 950–961. [CrossRef]
- 56. Hong, K.Y.; Yim, S.; Kim, H.J.; Jin, U.S.; Lim, S.; Eo, S.R.; Chang, H.; Minn, K.W. The fate of the adipose-derived stromal cells during angiogenesis and adipogenesis after cell-assisted lipotransfer. *Plast. Reconstr. Surg.* **2018**, 141, 365–375. [CrossRef]
- 57. Zheng, D.-N.; Li, Q.; Lei, H.; Zheng, S.-W.; Xie, Y.-Z.; Xu, Q.-H.; Yun, X.; Pu, L.L. Autologous fat grafting to the breast for cosmetic enhancement: Experience in 66 patients with long-term follow up. *J. Plast. Reconstr. Aesthet. Surg.* **2008**, *61*, 792–798. [CrossRef]
- 58. Tassinari, J.; Sisti, A.; Zerini, I.; Idone, F.; Nisi, G. Oil cysts after breast augmentation with autologous fat grafting. *Plast. Reconstr. Surg.* **2016**, *137*, 244e–245e. [CrossRef]
- 59. Kontoes, P.; Gounnaris, G. Complications of fat transfer for breast augmentation. *Aesthet. Plast. Surg.* **2017**, 41, 1078–1082. [CrossRef]
- 60. Sbitany, H.; Piper, M.; Lentz, R. Prepectoral breast reconstruction: A safe alternative to submuscular prosthetic reconstruction following nipple-sparing mastectomy. *Plast. Reconstr. Surg.* **2017**, *140*, 432–443. [CrossRef]
- 61. Cuomo, R.; Giardino, F.R.; Neri, A.; Nisi, G.; Brandi, C.; Zerini, I.; Jingjian, H.; Grimaldi, L. Optimization of prepectoral breast reconstruction. *Breast Care* **2020**. [CrossRef]
- 62. Woo, K.J.; Paik, J.M.; Bang, S.I.; Mun, G.H.; Pyon, J.K. The impact of expander inflation/deflation status during adjuvant radiotherapy on the complications of immediate two-stage breast reconstruction. *Aesthet. Plast. Surg.* **2017**, *41*, 551–559. [CrossRef] [PubMed]
- 63. Ozden, B.C.; Guven, E.; Aslay, I.; Kemikler, G.; Olgac, V.; Soluk-Tekkesin, M.; Serarslan, B.; Ulug, B.T.; Bilgin-Karabulut, A.; Arinci, A.; et al. Does partial expander deflation exacerbate the adverse effects of radiotherapy in two-stage breast reconstruction? *World J. Surg. Oncol.* **2012**, *10*, 44. [CrossRef] [PubMed]
- 64. Amro, H.; Aydogan, B.; Perevalova, E.; Stepaniak, C.; Golden, D.; McCabe, B.; Endara, M.; McCall, A. Optimal tissue expander inflation volume for post-mastectomy radiotherapy. In Proceedings of the American Association of Physicists in Medicine Annual Meeting, Denver, CO, USA, 30 July–3 August 2017.



© 2020 by the authors. Licensee MDPI, Basel, Switzerland. This article is an open access article distributed under the terms and conditions of the Creative Commons Attribution (CC BY) license (http://creativecommons.org/licenses/by/4.0/).