Modified Weil Osteotomy for the Treatment of Freiberg's Disease

Jiyoun Kim, MD, Woo Jin Choi, MD*, Yoo Jung Park, MD*, Jin Woo Lee, MD*

Department of Orthopaedic Surgery, Busan Veterans Hospital, Busan, *Department of Orthopaedic Surgery, Yonsei University College of Medicine, Seoul, Korea

Background: Numerous metatarsal osteotomies have been developed for the treatment of Freiberg's disease. The purpose of this study was to evaluate the clinical outcomes of modified Weil osteotomy in the treatment of Freiberg's disease.

Methods: From November 2001 to July 2008, nineteen patients (twenty feet), treated surgically for Freiberg's disease, were included in this study. The average age of the patients was 33.6 years (range, 17 to 62 years), the mean follow-up period was 71.6 months (range, 41 to 121 months). Clinical outcomes were evaluated according to visual analogue scale (VAS), American Orthopaedic Foot and Ankle Society (AOFAS) lesser metatarsophalangeal-interphalangeal scale, the patients' subjective satisfaction and range of motion (ROM) of metatarsophalangeal (MTP) joint. In the radiologic evaluation, initial metatarsal shortening by Freiberg's disease compared to opposite site, metatarsal shortening after modified Weil osteotomy compared with preoperative radiography and term for radiologic union were observed.

Results: VAS showed improvement from 6.2 ± 1.4 to 1.4 ± 1.5 at last follow-up (p < 0.0001). Points of AOFAS score increased from 63.3 ± 14.9 to 80.4 ± 5.6 (p < 0.0001). ROM of MTP joints also improved from 31.3 ± 10.1 to 48.3 ± 13.0 degrees at last follow-up (p < 0.0001). According to Smillie's classification system, there was no significant improvement of VAS, AOFAS score and ROM between early stages (stage I, II, and III) and late stages (stage IV and V). Out of twenty cases, nineteen (95%) were satisfied, reporting excellent or good results.

Conclusions: Modified Weil osteotomy is believed to be a useful method for the treatment of Freiberg's disease, not only in the early stages but also in the late stages. It relieves pain and improves function via shortening of metatarsals and restoration of MTP joint congruency.

Keywords: Freiberg's disease, Modified Weil osteotomy, Dorsal closing wedge osteotomy

Freiberg's infraction is an osteochondrosis of the heads of the metatarsal bones, mostly of the second or third metatarsal. Since it was initially described by Freiberg¹⁾ in 1914, various classifications and methods of management of Freiberg's disease have been developed.

Classifications are usually based on vascular influence and radiographs. Smillie²⁾ classified the natural his-

Received June 3, 2012; Accepted July 30, 2012 Correspondence to: Jin Woo Lee, MD Department of Orthopaedic Surgery, Yonsei University College of Medicine, 50 Yonsei-ro, Seodaemun-gu, Seoul 120-752, Korea Tel: +82-2-2228-2190, Fax: +82-2-363-1139 E-mail: Ijwos@yuhs.ac tory of the metatarsal head in Freiberg's disease into five stages according to macroscopic appearance. Freiberg's disease can be managed by nonoperative^{3,4)} or operative treatment. Surgical treatments for the disease include core decompression,⁵⁾ debridement,⁶⁾ perichondral grafting,^{2,7)} metatarsal osteotomies,⁸⁻¹⁴⁾ and arthroplasty.^{15,16)} Among these surgical techniques, dorsiflexion osteotomy is advocated for early stages of the disease.¹⁷⁾

Weil osteotomy is a surgical treatment for metatarsalgia, a reliable procedure with good results.¹⁸⁾ The aim of the osteotomy is to relieve excessive pressure under the metatarsal head which can be achieved by shortening or elevating the metatarsal head. For treatment of Freiberg's disease, we performed a modification of the Weil osteoto-

Copyright © 2012 by The Korean Orthopaedic Association

This is an Open Access article distributed under the terms of the Creative Commons Attribution Non-Commercial License (http://creativecommons.org/licenses/by-nc/3.0) which permits unrestricted non-commercial use, distribution, and reproduction in any medium, provided the original work is properly cited.

Clinics in Orthopedic Surgery • pISSN 2005-291X eISSN 2005-4408

301

my, an intra-articular dorsal closing wedge osteotomy. The modified Weil osteotomy is composed of two components: shortening metatarsal osteotomy to offload the metatarsal head and dorsal closing wedge osteotomy of metatarsal bone to restore metatarsophalangeal (MTP) joint congruency.

The osteotomy was secured with a single screw to achieve reduced soft tissue irritation and relatively rigid fixation. These characteristics of the screw yield results similar to the study above in regards to range of motion (ROM) of the MTP joint.

The purpose of this study was to evaluate the clinical outcomes of modified Weil osteotomy fixed with a single screw in treatment of Freiberg's disease.

METHODS

Patients

Between November 2001 and July 2008, nineteen patients (twenty feet) underwent modified Weil osteotomy for Freiberg's disease. We included patients who complained of persistent pain in spite of more than 6 months of conservative treatment at any stage according to Smillie's classification system. Diagnosis was based upon clinical history, physical examination, and plain radiographs for all patients. The main complaints were pain upon walking or sports activities. This study was approved by the Institutional Review Board at our institute. Informed consent was waived because of the retrospective nature of the study.

Operative Technique

Under spinal anesthesia, patients were placed in the supine position. A pneumatic tourniquet was applied to the ipsilateral thigh and inflated to a pressure of 320 mmHg.

Via the dorsal longitudinal approach, the extensor digitorum longus tendon of the affected toe was retracted laterally, exposing the MTP joint. In the beginning, the joint was debrided and a synovectomy was carried out before osteotomy. If a loose body, peripheral osteophyte, periarticular spur or synovitis were observed, they were removed or a synovectomy was performed.

Afterwards, modified Weil osteotomy was done via the distal metaphysis. In the dorsal aspect, most of the damaged area of the metatarsal head and neck area was removed in the bone wedge. Healthy plantar cartilage was rotated to the center of the joint for forming a new articular surface. Finally, the osteotomy was stabilized using a single screw (Spin Screw; Integra LifeScience Co., Plainsboro, NJ, USA) with a low profile head and non threaded lag to the dorsal aspect of metatarsal neck (Fig. 1). Postoperatively, patients were allowed to bear weight as tolerated on their heel in an open, hard-soled surgical shoe. Upon radiographic evidence of healing at the osteotomy site, transfer of weight to the forefoot in a regular shoe was permitted, usually 4 weeks later. The patients underwent periodic clinical and radiographic follow-up at 4 weeks, 3, 6, 12 months, and then annually.

Clinical and Radiologic Assessment

All clinical records and radiographs were reviewed retrospectively. Relief of pain was evaluated using visual analogue scale (VAS)¹⁹⁾ rating from 0 to 10. The patients were examined using a standardized questionnaire based on the American Orthopaedic Foot and Ankle Society (AOFAS) lesser metatarsophalangeal-interphalangeal scale.²⁰⁾ This score includes clinical variables such as pain, restriction of footwear, painful callus, functional restriction of the MTP joint, ROM of MTP joint and alignment of the toes. In all cases, passive mobility of MTP joint was measured by an independent examiner. With the patient seated, the examiner stabilized the metatarsal with one hand while grasping proximal phalanx with the other hand. The examiner

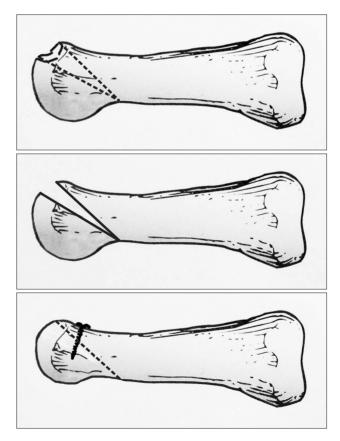

Fig. 1. Surgical technique of modified Weil osteotomy in metatarsal.

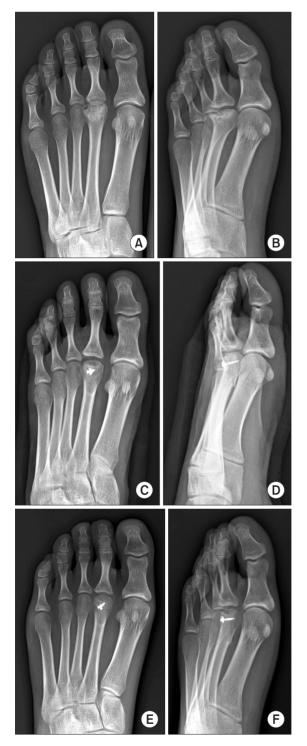

Fig. 2. A 22-year-old woman with Freiberg's disease (case 16) that was classified as Smillie stage II. (A, B) Preoperative radiography shows that central portion begins to sink into the head, altering the contour of the articular surface. (C, D) Through dorsal closing wedge osteotomy with a screw fixation, the metatarsal was shortened and the plantar part of the metatarsal head was rotated. (E, F) Four weeks later after operation, the bridging trabeculae across the osteotomy site emerged which is considered as radiographic union.

moved the toe cephalad and caudally in range of maximal area to assess dorsiflexion and plantarflexion. The patients' subjective satisfaction was also evaluated after surgery at last follow-up. Patients were asked to rate their result as excellent, good, fair or dissatisfied.²¹⁾

Although the Smillie's classification system is based upon inspection of the metatarsal head, several features may be interpreted from plain radiographs.^{2,17)} We reviewed preoperative weight-bearing radiographs and intraoperative finding to classify the stage of Freiberg's disease according to the Smillie's classification system (Fig. 2).

We divided the patients again into early stage and late stage based on Smillie's classification system.^{11,12,17,22)} The early stage included Smillie stage I to III and the late stage included the rest, stage IV and V. In this study, dorsal closing wedge osteotomy was performed in both early and late stage of Freiberg's disease.

In preoperative radiograph, the initial metatarsal length was measured. In postoperative radiograph, metatarsal shortening due to surgery was analyzed by the modification of Jones et al.²³⁾ In periodic radiographic follow-up, if bridging trabeculae across the osteotomy site emerged, it was considered as radiographic union.

Other complications were also reviewed preoperatively and postoperatively such as callus, floating toe, stiff toe, transfer metatarsalgia, fixation failure, fracture of metatarsal, subluxation of the MTP joint, soft tissue irritation, nerve injury and nonunion or delayed union.

All continuous data were expressed in terms of the mean and standard deviation. Wilcoxon signed-rank test and Mann-Whitney *U*-test were performed to test the hypotheses regarding effectiveness of the procedure. Null hypotheses of no difference were rejected if *p*-values were less than 0.05. Statistical analysis was performed using SPSS ver. 18.0.0 (SPSS Inc., Chicago, IL, USA).

RESULTS

All of the lesions involved were in the second metatarsal bone. The average age of the patients was 33.6 years (range, 17 to 62 years), and the mean follow-up period was 72.6 months (range, 41 to 121 months) (Table 1).

The AOFAS score increased significantly after surgery from 63.3 \pm 14.9 to 80.4 \pm 5.6 (p < 0.0001). VAS and ROM of the MTP joint improved significantly after surgery. VAS improved from 6.2 \pm 1.4 to 1.4 \pm 1.5 at last follow-up (p < 0.0001), and ROM of the MTP joint increased from 31.3 \pm 10.1 to 48.3 \pm 13.0 degrees at last follow-up (p< 0.0001). All patients were satisfied, reporting excellent or good results except one patient who had joint stiffness.

302

The patient had ROM limitation of 2nd MTP joint preoperatively and complained about no improvement of ROM after surgery, not being satisfied with the surgery.

On plain radiographs, joint space widening and degeneration of the MTP joint were found. Four cases were classified as Smillie stage I, eleven cases as stage II, one case as stage III, two cases as stage IV, and two cases as stage V. There was no significant difference in variables such as improvement of VAS, AOFAS score and ROM of MTP joint after modified Weil osteotomy comparing early stages with late stages (Fig. 3).

Initially, 14 cases had a shorter metatarsal compared to opposite side and the average of initial metatarsal shortening was 1.0 ± 1.0 mm (range, 0 to 3.3 mm). Postoperatively, the mean metatarsal shortening due to operation was 3.4 ± 1.7 mm (range, 0.9 to 5.8 mm) without including initial shortening. Radiographic union was achieved at 8.2 \pm 2.5 weeks (range, 4 to 12 weeks) after the osteotomy.

Postoperative complications included callus on the plantar area of the third metatarsal head in three cases (15%), floating toe in one case (5%) and stiff toe in one case (5%). One patient complained about transfer metatarsalgia with callus on the plantar area of the third metatarsal head (5%). There was no evidence of fixation failure, fracture of metatarsal, subluxation of the MTP joint, soft tissue irritation, nerve injury and nonunion or delayed union at final follow-up.

Table 1. Demographic Chart										
No.	Sex/age	Smillie	VAS		AOFAS		ROM (°)		Postoperative	S
			Preoperative	LFU	Preoperative	LFU	Preoperative	LFU	shortening (mm)	5
1	F/35	Ι	10	5	52	75	35	60	3.2	G
2	F/57		6	2	52	85	25	35	4.3	G
3	F/24	III	4	0	57	75	20	30	1.8	G
4	F/21		5	2	62	85	30	45	0.9	Е
5	F/25	V	6	0	70	80	40	60	5.8	Е
6	F/28	11	8	3	62	75	20	30	2	Е
7	F/20	V	6	1	57	80	30	30	1.5	G
8	F/25		6	1	75	85	30	50	5.8	Е
9	M/57		6	0	72	75	20	60	3.3	Е
10	M/23	IV	6	0	72	85	30	30	3.2	Е
11	F/28		5	2	80	80	40	55	1.3	G
12	F/62		8	4	75	75	30	40	5.6	F
13	F/17		6	1	72	75	40	60	5	G
14	F/29		5	1	62	80	25	60	5.2	Е
15	F/60	Ι	6	0	75	85	40	50	2.4	Е
16	F/22		6	2	72	85	60	60	4.1	G
17	F/18	IV	8	3	70	90	20	30	1.2	Е
18	M/42	Ι	6	0	27	72	20	60	5.6	Е
19	M/42	Ι	5	0	27	75	30	60	3.9	G
20	F/36	II	6	0	75	90	40	60	2.7	Е
	Mean ± SI)	6.2 ± 1.4	1.4 ± 1.5	63.3 ± 14.9	80.4 ± 5.6	31.3 ± 10.1	48.3 ± 13.0	3.4 ± 1.7	-

Smillie: Smillie's classification system, VAS: visual analogue scale, AOFAS: American Orthopaedic Foot and Ankle Society lesser metatarsophalangealinterphalangeal scale, ROM: range of motion, S: satisfaction, E: excellent, G: good, F: fair, LFU: last follow- up, SD: standard deviation.

Kim et al. Modified Weil Osteotomy for the Treatment of Freiberg's Disease Clinics in Orthopedic Surgery • Vol. 4, No. 4, 2012 • www.ecios.org

В

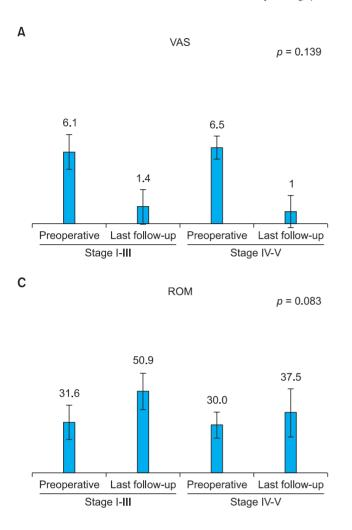

DISCUSSION

Freiberg's disease is not a common disease. Although various reports have described Freiberg's disease since 1914, classification and treatment methods thereof are not completely established.¹⁷⁾ Smillie²⁾ classified the appearance of the metatarsal head in Freiberg's disease into five stages in 1957.

In the early stages of the disease (Smillie stage I to III), fair evidence supports the use of the closing wedge osteotomy of the metatarsal head and neck.^{14,17)} On the other hand, Kinnard and Lirette^{11,12)} reported even with advanced cases there was sufficient plantar cartilage to perform the procedure. We divided our patients into early and late stages to compare the effectiveness of modified Weil osteotomy among the stages.^{11,12,17,22)} Upon investigation, improvement of VAS, AOFAS score and ROM of the MTP joint did not significantly differ between early stages and late stages. Modified Weil osteotomy can be a good treatment option in both early stages and late stages.

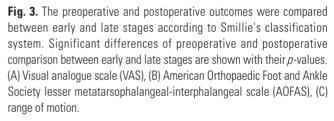

Modified Weil osteotomy involves open joint debridement and intra-articular dorsal closing wedge osteotomy. Open joint debridement allows removal of intraarticular pathology such as thickened synovium, loose bodies, delaminated articular cartilage and peripheral osteophytes and spurs.¹⁷⁾

Closing wedge osteotomy is a realignment osteotomy of metatarsal head and neck.¹⁸⁾ The aim of closing wedge osteotomy is to redirect the articular surface and theoretically, dorsal closing wedge osteotomy can restore the blood supply to the metatarsal head, preventing further deformity and collaps.^{8,17,21)}

Intra-articular dorsal closing wedge osteotomy enables less metatarsalgia than that of extra-articular osteotomy which often leads to excessive elevation of the metatarsal head.¹³⁾ Dorsal closing wedge osteotomy redirects articular surface allowing the intact plantar cartilage to articulate with the proximal phalanx. Also, dorsal closing wedge osteotomy offers similar results to extra-articular osteotomy in ROM of the MTP joint. Kinnard and Lirette¹¹⁾ reported that dorsiflexion osteotomy gave excellent



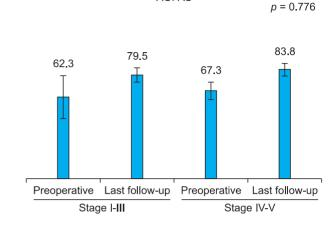

AOFAS

results with minimal loss of MTP joint motion and with an average of 2 to 5 mm metatarsal shortening.

Various fixation methods can be applied after completion of dorsiflexion osteotomy of the metatarsal, including cerclage wire,¹⁰⁾ temporary pins,¹⁰⁻¹²⁾ transosseous sutures,¹²⁾ metal screw,¹⁸⁾ dorsal T plate,⁹⁾ polyglycolide pins.¹⁴⁾ Gauthier and Elbaz¹⁰⁾ suggested intra-articular dorsal wedge osteotomy fixed with cerclage wire in 1979. The cerclage wire may cause tendinitis and temporary pins have to be removed before motion exercise. Because the remaining intact portion of the metatarsal head was too small for wire fixation, Kinnard and Lirette¹¹⁾ modified the intra-articular dorsal closing wedge osteotomy fixated with absorbable suture. Transosseous sutures can bring about loss of reduction, whereas metal screw or plate fixation after extra-articular osteotomy is more rigid. However, the metal screw or plate may be bulky and can reduce the ROM of the MTP joint. Recently, absorbable polyglycolide pins have been used that do not decrease the ROM of the MTP joint. After performing dorsal closing wedge osteotomy with absorbable pin fixation, Lee et al.¹⁴⁾ reported no loss and some gain in motion. Unfortunately, they are relatively weak and require multiple pinning.

In this study, we fixed metatarsal head with a single screw after dorsal closing wedge osteotomy. That being so, the ROM of MTP joint was significantly increased after surgery. Compared to other fixation devices such as temporary crossed Kirschner wires, patients were allowed to start motion exercise and bear weight relatively early. Also, the Spin Screw (Integra LifeScience Co.) with its low profile head, may reduce soft tissue irritation and has nonthreaded lag for more compression. By placing the apex of the wedge as proximal as possible, a less shortened metatarsal and an enlarged distal fragment can be achieved.¹⁴ Kinnard and Lirette^{11,12)} underwent an intra-articular dorsal closing wedge osteotomy in fifteen patients with predominantly late stage Freiberg's disease. They reported a minimal loss of joint motion and an average metatarsal shortening of 2.5 mm. In this study, we experienced favorable improvement of ROM after operation and even a floating toe occurred in 1 case. We achieved moderate shortening of metatarsal by dorsal closing wedge osteotomy.

After screw fixation, foreign body reaction, fixation failure, perioperative fracture and displacement of osteotomy may occur. In our study, we could not find any complication of the sort; however, confirmation of such would require a more cases and longer follow-up. Limitations of this study include being a retrospective study, as well as no control group for being compared with dorsal closing wedge osteotomy. The number of participants was too small to draw any solid conclusions. Some prospective and long term follow-up study with more patients and control group can prove the efficacy of dorsal closing wedge osteotomy in Frieberg's disease.

Through the modified Weil osteotomy, we can expect offloading of the metatarsal head and restoration of MTP joint congruency. This study provides great improvement in pain and function after the procedure with a screw fixation for Freiberg's disease. Modified Weil osteotomy is believed to be a useful method for the treatment of Freiberg's disease in both early stages and late stages.

CONFLICT OF INTEREST

No potential conflict of interest relevant to this article was reported.

REFERENCES

- 1. Freiberg AH. Infraction of the second metatarsal: a typical injury. Surg Gynecol Obstet. 1914;19:191-3.
- Smillie IS. Freiberg's infraction (Kohler's second disease). J Bone Joint Surg Br. 1957:39(3):580.
- Sproul J, Klaaren H, Mannarino F. Surgical treatment of Freiberg's infraction in athletes. Am J Sports Med. 1993; 21(3):381-4.
- Morandi A, Prina A, Verdoni F. The treatment of Kohler's second syndrome by continuous skeletal traction. Ital J Orthop Traumatol. 1990;16(3):363-8.
- 5. Freiberg AA, Freiberg RA. Core decompression as a novel

treatment for early Freiberg's infraction of the second metatarsal head. Orthopedics. 1995;18(12):1177-8.

- Freiberg JA. The diagnosis and treatment of common painful conditions of the foot. Instr Course Lect. 1957;14:238-47.
- Miyamoto W, Takao M, Uchio Y, Kono T, Ochi M. Latestage Freiberg disease treated by osteochondral plug transplantation: a case series. Foot Ankle Int. 2008;29(9):950-5.
- Helal B, Greiss M. Telescoping osteotomy for pressure metatarsalgia. J Bone Joint Surg Br. 1984;66(2):213-7.
- 9. Smith TW, Stanley D, Rowley DI. Treatment of Freiberg's disease: a new operative technique. J Bone Joint Surg Br.

306

1991;73(1):129-30.

- 10. Gauthier G, Elbaz R. Freiberg's infraction: a subchondral bone fatigue fracture: a new surgical treatment. Clin Orthop Relat Res. 1979;(142):93-5.
- 11. Kinnard P, Lirette R. Dorsiflexion osteotomy in Freiberg's disease. Foot Ankle. 1989;9(5):226-31.
- 12. Kinnard P, Lirette R. Freiberg's disease and dorsiflexion osteotomy. J Bone Joint Surg Br. 1991;73(5):864-5.
- Chao KH, Lee CH, Lin LC. Surgery for symptomatic Freiberg's disease: extraarticular dorsal closing-wedge osteotomy in 13 patients followed for 2-4 years. Acta Orthop Scand. 1999;70(5):483-6.
- Lee SK, Chung MS, Baek GH, Oh JH, Lee YH, Gong HS. Treatment of Freiberg disease with intra-articular dorsal wedge osteotomy and absorbable pin fixation. Foot Ankle Int. 2007;28(1):43-8.
- McGlamry ED, Ruch JA. Status of implant arthroplasty of the lesser metatarsophalangeal joints. J Am Podiatry Assoc. 1976;66(3):155-64.
- 16. Lui TH. Arthroscopic interpositional arthroplasty for Freiberg's disease. Knee Surg Sports Traumatol Arthrosc.

2007;15(5):555-9.

- 17. Carmont MR, Rees RJ, Blundell CM. Current concepts review: Freiberg's disease. Foot Ankle Int. 2009;30(2):167-76.
- Vandeputte G, Dereymaeker G, Steenwerckx A, Peeraer L. The Weil osteotomy of the lesser metatarsals: a clinical and pedobarographic follow-up study. Foot Ankle Int. 2000;21(5):370-4.
- 19. Huskisson EC. Measurement of pain. Lancet. 1974;2(7889): 1127-31.
- Kitaoka HB, Alexander IJ, Adelaar RS, Nunley JA, Myerson MS, Sanders M. Clinical rating systems for the anklehindfoot, midfoot, hallux, and lesser toes. Foot Ankle Int. 1994;15(7):349-53.
- 21. Hofstaetter SG, Hofstaetter JG, Petroutsas JA, Gruber F, Ritschl P, Trnka HJ. The Weil osteotomy: a seven-year follow-up. J Bone Joint Surg Br. 2005;87(11):1507-11.
- 22. Helal B, Gibb P. Freiberg's disease: a suggested pattern of management. Foot Ankle. 1987;8(2):94-102.
- 23. Jones S, Al Hussainy HA, Ali F, Betts RP, Flowers MJ. Scarf osteotomy for hallux valgus: a prospective clinical and pedobarographic study. J Bone Joint Surg Br. 2004;86(6):830-6.